with DVD



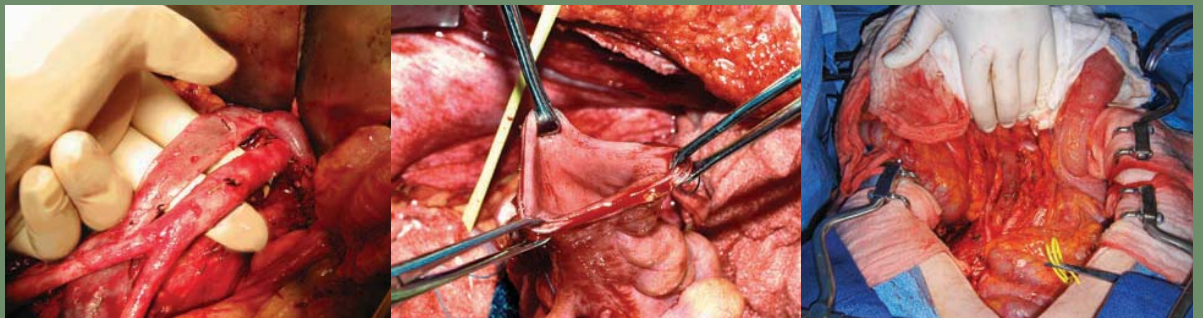

ATLAS OF PROCEDURES IN GYNECOLOGIC ONCOLOGY

SECOND EDITION

DOUGLAS A LEVINE
RICHARD R BARAKAT
NADEEM R ABU-RUSTUM

informa
healthcare

VISIT...

LANZAROTE
Caliente.COM

Atlas of Procedures in GYNECOLOGIC ONCOLOGY

SECOND EDITION

Douglas A Levine MD

Assistant Attending Surgeon

Department of Surgery

Memorial Sloan-Kettering Cancer Center

New York, NY

USA

Richard R Barakat MD

Chief, Gynecology Service

Department of Surgery

Memorial Sloan-Kettering Cancer Center

New York, NY

USA

Nadeem R Abu-Rustum MD

Associate Attending Surgeon

Department of Surgery

Memorial Sloan-Kettering Cancer Center

New York, NY

USA

informa
healthcare

© 2008 Informa UK Ltd

First edition published in the United Kingdom in 2003

Second edition published in the United Kingdom in 2008 by Informa Healthcare, Telephone House, 69–77 Paul Street, London EC2A 4LQ. Informa Healthcare is a trading division of Informa UK Ltd. Registered Office: 37/41 Mortimer Street, London W1T 3JH. Registered in England and Wales number 1072954.

Tel: +44 (0)20 7017 5000

Fax: +44 (0)20 7017 6699

Website: www.informahealthcare.com

All rights reserved. No part of this publication may be reproduced, stored in a retrieval system, or transmitted, in any form or by any means, electronic, mechanical, photocopying, recording, or otherwise, without the prior permission of the publisher or in accordance with the provisions of the Copyright, Designs and Patents Act 1988 or under the terms of any licence permitting limited copying issued by the Copyright Licensing Agency, 90 Tottenham Court Road, London W1P 0LP.

Although every effort has been made to ensure that all owners of copyright material have been acknowledged in this publication, we would be glad to acknowledge in subsequent reprints or editions any omissions brought to our attention.

Although every effort has been made to ensure that drug doses and other information are presented accurately in this publication, the ultimate responsibility rests with the prescribing physician. Neither the publishers nor the authors can be held responsible for errors or for any consequences arising from the use of information contained herein. For detailed prescribing information or instructions on the use of any product or procedure discussed herein, please consult the prescribing information or instructional material issued by the manufacturer.

A CIP record for this book is available from the British Library.

Library of Congress Cataloging-in-Publication Data

Data available on application

ISBN-10: 1 84184 498 5

ISBN-13: 978 1 84184 498 5

Distributed in North and South America by
Taylor & Francis
6000 Broken Sound Parkway, NW, (Suite 300)
Boca Raton, FL 33487, USA

Within Continental USA

Tel: 1 (800) 272 7737; Fax: 1 (800) 374 3401

Outside Continental USA

Tel: (561) 994 0555; Fax: (561) 361 6018

Email: orders@crcpress.com

Book orders in the rest of the world

Paul Abrahams

Tel: +44 207 017 4036

Email: bookorders@informa.com

Composition by Exeter Premedia Services Private Ltd., Chennai, India

Printed and bound in India by Replika Press Pvt Ltd

Dedication

For all of our trainees, who have worked tirelessly to learn these procedures and will share them with future generations.

Contents

List of contributors	vii
Preface to the first edition	viii
Preface to the second edition	ix
Acknowledgments	x

I Open Procedures

1 Surgical staging of gynecologic malignancies <i>Eric L Eisenhauer and Yukio Sonoda</i>	1
2 Radical abdominal hysterectomy <i>Mario M Leitao Jr and Carol L Brown</i>	33
3 Surgery for carcinoma of the vulva <i>Mary L Gemignani</i>	45
4 Surgical cytoreduction <i>Eric L Eisenhauer, Mario M Leitao Jr, and Dennis S Chi</i>	57
5 Pelvic exenteration <i>Douglas A Levine, Bernard H Bochner, and Dennis S Chi</i>	93
6 Retroperitoneal lymph node dissection <i>Oliver Zivanovic, Nadeem R Abu-Rustum, and Joel Sheinfeld</i>	117
7 Panniculectomy to facilitate pelvic surgery <i>Eric L Eisenhauer, Babak J Mehrara, and Nadeem R Abu-Rustum</i>	123
8 Fertility-sparing radical abdominal trachelectomy for cervical cancer <i>Sharyn N Lewin and Nadeem R Abu-Rustum</i>	129
9 Extended pelvic resection <i>John P Diaz, Patrick J Boland, Dennis S Chi, and Nadeem R Abu-Rustum</i>	137
10 Myocutaneous flap reconstruction <i>Anuja K Antony, Douglas A Levine, and Babak J Mehrara</i>	145

II Minimally Invasive Procedures

11 Laparoscopic staging procedures <i>Yukio Sonoda and Richard R Barakat</i>	153
12 Laparoscopic radical hysterectomy <i>Douglas A Levine and Richard R Barakat</i>	181
13 Laparoscopically assisted vaginal radical hysterectomy <i>Michel Roy, Marie Plante, and Marie-Claude Renaud</i>	209
14 Vaginal radical trachelectomy <i>Marie Plante, Marie-Claude Renaud, Yukio Sonoda, and Michel Roy</i>	221
15 Second-look laparoscopy with intraperitoneal catheter placement <i>Christopher S Awtrey and Nadeem R Abu-Rustum</i>	237
16 Extraperitoneal lymph node dissection <i>Yukio Sonoda, Denis Querleu, and Eric Leblanc</i>	249

17	Chest tube placement and video-assisted thoracoscopic surgery <i>Siobhan M Kehoe and Raja M Flores</i>	257
18	Hand-assisted laparoscopic splenectomy <i>John P Diaz and Dennis S Chi</i>	267
19	Robotically assisted laparoscopic surgery for gynecologic malignancies <i>Mario M Leitao Jr and Ginger J Gardner</i>	271
20	Sentinel lymph node identification for early-stage cervical and uterine cancer <i>Nadeem R Abu-Rustum and Mary L Gemignani</i>	289

III Related Surgical Procedures

21	Paracentesis <i>Douglas A Levine</i>	295
22	Percutaneous endoscopic gastrostomy tube placement <i>Mark Schattner and Moshe Shike</i>	303
23	Central venous catheter placement <i>Michelle Montemarano and Douglas A Levine</i>	309
24	Mediport placement <i>Anne Corey and George I Getrajdman</i>	315
25	Brachytherapy <i>Sang E Sim and Kaled M Alektiar</i>	321
26	Cystourethroscopy and ureteral catheterization <i>Siobhan M Kehoe and Nadeem R Abu-Rustum</i>	337
	Appendix: staging systems	341
	Index	345

Contributors

Nadeem R Abu-Rustum MD, Gynecology Service, Department of Surgery, Memorial Sloan-Kettering Cancer Center, New York, USA

Kaled M Alektiar MD, Department of Radiation Oncology, Memorial Sloan-Kettering Cancer Center, New York, USA

Anuja K Antony MD, Plastic and Reconstructive Service, Department of Surgery, Memorial Sloan-Kettering Cancer Center, New York, USA

Christopher S Awtrey MD, Division Gynecologic Oncology, Department of Obstetrics and Gynecology, Beth Israel Deaconess Medical Center, Boston, MA, USA

Richard R Barakat MD, Gynecology Service, Department of Surgery, Memorial Sloan-Kettering Cancer Center, New York, USA

Bernard H Bochner MD, Urology Service, Department of Surgery, Memorial Sloan-Kettering Cancer Center, New York, USA

Patrick J Boland MD, Orthopedics Service, Department of Surgery, Memorial Sloan-Kettering Cancer Center, New York, USA

Carol L Brown MD, Gynecology Service, Department of Surgery, Memorial Sloan-Kettering Cancer Center, New York, USA

Dennis S Chi MD, Gynecology Service, Department of Surgery, Memorial Sloan-Kettering Cancer Center, New York, USA

Anne Covey MD, Department of Radiology, Memorial Sloan-Kettering Cancer Center, New York, USA

John Diaz MD, Gynecology Service, Department of Surgery, Memorial Sloan-Kettering Cancer Center, New York, USA

Eric L Eisenhauer MD, Gynecology Service, Department of Surgery, Memorial Sloan-Kettering Cancer Center, New York, USA

Raja M Flores MD, Thoracic Service, Department of Surgery, Memorial Sloan-Kettering Cancer Center, New York, USA

Ginger J Gardner MD, Gynecology Service, Department of Surgery, Memorial Sloan-Kettering Cancer Center, New York, USA

Mary L Gemignani MD, Breast Service, Department of Surgery, Memorial Sloan-Kettering Cancer Center, New York, USA

George I Getrajdman MD, Department of Radiology, Memorial Sloan-Kettering Cancer Center, New York, USA

Siobhan M Kehoe MD, Gynecology Service, Department of Surgery, Memorial Sloan-Kettering Cancer Center, New York, USA

Robert J Korst MD, Department of Thoracic Surgery, New York Presbyterian Hospital, New York, USA

Eric Leblanc MD, Département de Cancérologie Gynécologique, Centre Oscar Lambret, Lille, France

Mario M Leitao Jr MD, Gynecology Service, Department of Surgery, Memorial Sloan-Kettering Cancer Center, New York, USA

Douglas A Levine MD, Gynecology Service, Department of Surgery, Memorial Sloan-Kettering Cancer Center, New York, USA

Sharyn N Lewin MD, Gynecology Service, Department of Surgery, Memorial Sloan-Kettering Cancer Center, New York, USA

Babak J Mehrara MD, Plastic and Reconstruction Service, Department of Surgery, Memorial Sloan-Kettering Cancer Center, New York, USA

Michelle Montemarano PA, Gynecology Service, Department of Surgery, Memorial Sloan-Kettering Cancer Center, New York, USA

Marie Plante MD, Department of Obstetrics and Gynecology, Laval University, Québec, Canada

Denis Querleu MD, Department of Surgery, Institut Claudius Regaud, Toulouse, France

Marie-Claude Renaud MD, Department of Obstetrics and Gynecology, Laval University, Québec, Canada

Michel Roy MD, Gynecologic Oncology, CHUQ-Hôtel-Dieu, Québec, Canada

Mark Schattner MD, Department of Medicine, G.I./Nutrition, Memorial Sloan-Kettering Cancer Center, New York, USA

Joel Sheinfeld MD, Urology Service, Department of Surgery, Memorial Sloan-Kettering Cancer Center, New York, USA

Moishe Shike MD, Department of Medicine, G.I./Nutrition, Memorial Sloan-Kettering Cancer Center, New York, USA

Sang E Sim MD, Radiation Oncology Service, Department of Regional Operations, Memorial Sloan-Kettering Cancer Center, Basking Ridge, NJ, USA

Yukio Sonoda MD, Gynecology Service, Department of Surgery, Memorial Sloan-Kettering Cancer Center, New York, USA

Oliver Zivanovic MD, Gynecology Service, Department of Surgery, Memorial Sloan-Kettering Cancer Center, New York, USA

Preface to the first edition

This atlas has been designed for the purpose of providing a detailed overview of the major procedures performed by gynecologic oncologists, using full color photographs, and is accompanied by a DVD of live surgical footage with spoken commentary. Creating the basis of this text exclusively from color images of actual surgical procedures offers the reader a vantage point similar to that seen by the operating surgeon. Owing to the sophisticated computer technology that is currently on hand, all the photographs were captured on digital film and digital videotape. We have made great effort, except where absolutely necessary, to preclude the use of sketches or black-and-white photographs throughout *Atlas of Procedures in Gynecologic Oncology*.

This book should be valuable for those beginning their surgical training, as well as for senior practitioners. For the medical student and house officer, it will provide an introduction to basic gynecologic oncology procedures such as surgical staging, vulvar surgery, radical hysterectomy, and others. There are also sections on paracentesis, chest tube placement and central venous access. For the fellow in training, procedures, such as laparoscopic lymph node dissection, intraoperative radiation therapy, inguino-femoral lymphadenectomy, and others, will be indispensable when acting as the first assistant. For the senior surgeon, the text will introduce new technologies and advanced minimally invasive procedures that are not part of the usual surgical armamentarium. Procedures such as laparoscopic radical hysterectomy, sentinel lymph node biopsy, radical vaginal trachelectomy, and others are not typically taught during normal subspecialty training. All these procedures are illustrated in such detail that any surgeon can appreciate the adaptation of currently practiced surgical procedures to the minimally invasive approach, which may be readily learned from selected specialists in the field.

The chapters in *Atlas of Procedures in Gynecologic Oncology* are purposely presented in great detail, giving the reader a complete working knowledge of each procedure. While we would be amiss in believing that one could actually perform a new procedure simply by reviewing this text, with proper instruction the procedure should be readily grasped. Expertise in a particular procedure can be acquired more quickly on account of having a detailed knowledge of the procedure prior to performing it or observing it for the very first time. When one studies procedures in gynecologic oncology without the benefit of detailed operative color photographs, it can be quite surprising

to see how different a real surgical procedure is from that depicted in sketches and diagrams; through the use of actual color photographs, the representations within this *Atlas* should approximate what is actually seen in the operating room.

Over one hour of actual surgical footage is included on an accompanying DVD with spoken commentary. The reader is able to review a procedure with full color photographs and then view selected procedures on video. The combination of photographs, written text, surgical footage, and spoken commentary is one of the most realistic approaches to understanding a complex surgical procedure without actually scrubbing into the case. Indeed, in some respects the material contained within may serve better to illustrate the procedures than actually being in the operating room as an observer: here, the reader will see the major portions of procedures without the surgical staff or the surgical drapes obstructing the view.

We have attempted to present all major procedures in our specialty. Some of the less frequently performed procedures are not illustrated owing to the lack of material or space within the text. Subsequent editions of this *Atlas* will replace some operations with new procedures and will expand as our specialty expands. Hopefully, we will have the opinions of our readers to allow each edition to be a better reference work than the preceding one. In addition to the commonly performed major procedures, we have also illustrated many advanced procedures currently performed only at specialized centers throughout the world. These procedures are likely to be practiced on a more widespread basis as physicians become sufficiently trained in minimally invasive surgery. We have tried to highlight important technical points for each step of the procedures in order to steer the reader away from potential complications.

The text here is limited to procedural descriptions and succinct introductory paragraphs explaining general indications without a comprehensive review of the literature. A discourse on the management of gynecologic malignancies is certainly readily available in many other well-written texts. This text is strictly focused on procedures, as will become apparent to the reader. We have attempted to design a high-quality, comprehensive *Atlas* and hope that the reader appreciates its distinctiveness and merit.

Douglas A Levine
Richard R Barakat
William J Hoskins

Preface to the second edition

In this second edition of *Atlas of Procedures in Gynecologic Oncology* we have expanded the subject area but tried to maintain the general design of providing a detailed overview of the major procedures performed by gynecologic oncologists using full color photographs. It has been said that ‘good judgment comes from bad judgment.’ We hope that by offering a photographic vantage point similar to that seen by the operating surgeon we can minimize the amount of trial and error required to obtain expertise in the operating theater. In this second edition we have updated or replaced over 30% of the material from the first edition. In this second edition as well, we welcome Nadeem R Abu-Rustum as a co-author, who has contributed greatly to the completion of the current work.

This book remains valuable for those beginning their surgical training, as well as for senior practitioners. For the medical student and house officer, it is an introduction to basic gynecologic oncology procedures, such as surgical staging, vulvar surgery, radical hysterectomy, and others. There are also sections on paracentesis, chest tube placement, and central venous access. For the fellow in training, procedures such as laparoscopic lymph node dissection, intraoperative radiation therapy, inguinofemoral lymphadenectomy, and myocutaneous flap reconstruction will be indispensable when acting as the first assistant. For the senior surgeon, the text will introduce new technologies and advanced minimally invasive procedures that are not part of the usual surgical armamentarium. In this edition we have added an extensive chapter on robotics in gynecologic oncology.

We have attempted to present all major procedures in our specialty. In this second edition we have added new procedures and expanded on some of the previously published work. We have a dedicated chapter on retroperitoneal lymph node dissection and a new chapter on panniculectomy to facilitate pelvic surgery. There is additional material on fertility-sparing

surgery and radical pelvic surgery. We have added short chapters illustrating unique procedures such as hand-assisted laparoscopic splenectomy and a general chapter on urologic procedures. In addition to the commonly performed major procedures, we have also illustrated many advanced procedures currently performed only at specialized centers throughout the world. These procedures are likely to become practiced on a more widespread basis as physicians become sufficiently trained in minimally invasive and fertility-sparing surgery.

We value the opinions of our readers and have received tremendously positive feedback on our first edition. As this second edition goes to press, we hope to maintain a dialogue with our readers through written and electronic correspondence. We continue to welcome both complimentary and critical responses to the second edition. We will be providing an electronic comment card on the *Atlas*’ dedicate website: www.gynatlas.org. Please visit this site to contact the authors or provide commentary.

This surgical guide offers a complete procedure-oriented manual in gynecologic oncology with full color photographs. We have taken every effort to eliminate the use of line drawings and sketches that only detract from a realistic presentation of actual surgery. The text is limited to procedural descriptions and introductory paragraphs explaining general indications without a comprehensive review of the literature. A discourse on the management of gynecologic malignancies is certainly readily available in many other well-written texts. This text is strictly focused on procedures, as will become apparent to the reader. We have attempted to design a high-quality, comprehensive atlas and hope that the reader appreciates its distinctiveness and merit.

Douglas A Levine
Richard R Barakat
Nadeem R Abu-Rustum

Acknowledgments

The authors are grateful to the staff of Informa Healthcare, including managing editor Kelly Cornish, editorial assistant Georgina Adams and senior production editor Kathryn Dunn, for their assistance and patience throughout the development of this book. We would also like to thank the editorial staff at Memorial Sloan-Kettering Cancer Center for their tremendous effort, including George Monemvasitis, who served as lead copyeditor, and his colleagues Alexandra MacDonald and Jennifer Grady, for their dedication and organizational skills. We also acknowledge the device and guidance of William J Hoskins MD who served as an author on the first edition and helped to lay the groundwork for the entire project. Above all, we are grateful to the contributing authors, many of whom were gracious contributors to the first edition of this atlas. They have provided not only their surgical expertise but also their patients and operating time to allow us to photograph ongoing procedures, without sacrificing the highest level of performance during the diagnosis and treatment of cancer and allied diseases.

1 Surgical staging of gynecologic malignancies

Eric L Eisenhauer and Yukio Sonoda

Thorough surgical staging is essential for the treatment of patients with early-stage endometrial and ovarian cancer, as accurate surgical staging is important to guide adjuvant chemotherapy and/or radiation therapy for patients with these cancers. In 1988, surgical staging replaced clinical staging for endometrial cancer due to the significant underreporting of extrauterine disease found in clinical Stage I patients. Surgical staging allows more specific reporting of tumor spread and is a more accurate guide for additional therapy. Similarly, comprehensive staging is necessary in patients with early-stage ovarian cancer, in order to determine which patients will benefit from further therapy following surgery. For patients with advanced ovarian cancer, optimal surgical cytoreduction is the standard of care and is discussed in detail elsewhere within this text. Surgical ‘staging’ is not a term used for the surgical procedures in these patients due to the advanced nature of their disease, although lymph node dissection may play a role in their management to ensure resection of all bulky tumor.

The standard procedure for surgical staging in early-stage ovarian carcinoma includes an adequate midline vertical incision, peritoneal washings, thorough exploration of the abdominal and pelvic cavities, biopsy of any suspicious lesions, random peritoneal biopsies from the pelvis, paracolic gutters and diaphragm, total abdominal hysterectomy, bilateral salpingo-oophorectomy, bilateral pelvic and paraaortic lymph node dissection, and infracolic omentectomy. When performing the aortic lymph node dissection, it is important to remember that the lymphatic drainage pattern of the ovary follows that of the ovarian vein, which empties into the vena cava on the right and the renal vein on the left. Thus, these high aortic nodes should be removed in order to accurately determine the extent of disease, and this often requires a generous incision. If a tumor of

mucinous histology is suspected or noted on frozen section, an appendectomy should also be performed. Many mucinous tumors presumed to originate in the ovary may in fact be metastases from the appendix or other gastrointestinal organs.

In endometrial carcinoma, surgical staging is nearly identical to the ovarian cancer staging procedure and for this reason they are presented together in this chapter. It includes a midline vertical incision, peritoneal washings, a thorough exploration of the abdomen and pelvis, a total abdominal hysterectomy, bilateral salpingo-oophorectomy and pelvic and paraaortic lymph node dissection. Certain practitioners may elect to eliminate the nodal dissection for patients with tumors of favorable histologic grade and subtype that do not invade into the myometrium due to the relatively low incidence of metastases. In general, this should be avoided since the frozen-section evaluation of depth of invasion is less reliable than permanent section, and endometrial biopsy is prone to sampling errors that may misrepresent final histologic grade or subtype. The risk of lymph node metastases in minimally invasive, low-grade endometrial tumors is approximately 3%, and the benefits of detecting metastases in these patients outweigh the risks of the procedure. If the endometrial tumor is predominantly serous or carcinosarcomatous, the aggressive nature of these tumors warrants additional staging procedures, including random peritoneal biopsies and subtotal omentectomy and lymph node dissection regardless of depth of invasion. In patients with significant medical co-morbidities, the overall risks of the procedure must be weighed, and eliminating or abbreviating the lymph node dissection may be warranted. Ultimately, the risks of lymph node sampling for an individual patient must be balanced against the risks of spread based upon depth of invasion and tumor aggressiveness.

Abdominal exploration and specimen removal



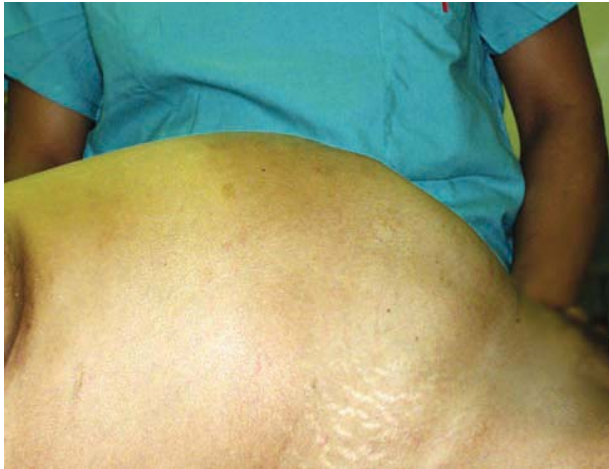

Figure 1.1. Large pelvic mass.

Ovarian tumors may have a wide variety of presenting signs and symptoms. Shown here is a common presentation of a large pelvic mass often seen in ovarian cancer. Note the protuberant, distended abdomen due to a large adnexal mass.



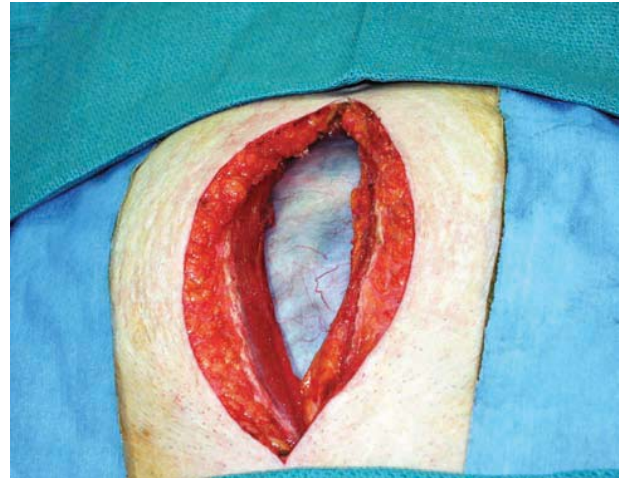

Figure 1.2. Abdominal entry.

A midline vertical incision is made in the skin using the scalpel. The subcutaneous fat and fascia are incised using either a scalpel or electrocautery. The linea alba between the two rectus abdominus muscles is identified, and the underlying peritoneum is grasped with hemostats or forceps and incised using Metzenbaum scissors or a scalpel. Shown is a large adnexal mass found upon entry into the abdomen.

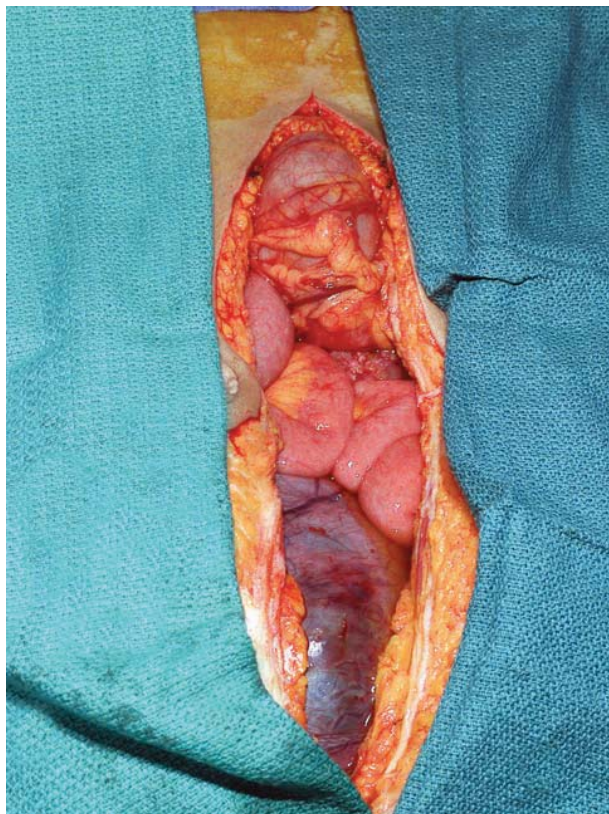

Figure 1.3. Extending the incision.

While a limited incision may be appropriate to determine the malignant potential of a suspicious adnexal mass, the incision will usually need to be extended beyond the umbilicus. This is necessary to gain adequate exposure to the upper abdomen and to perform a full aortic node dissection.

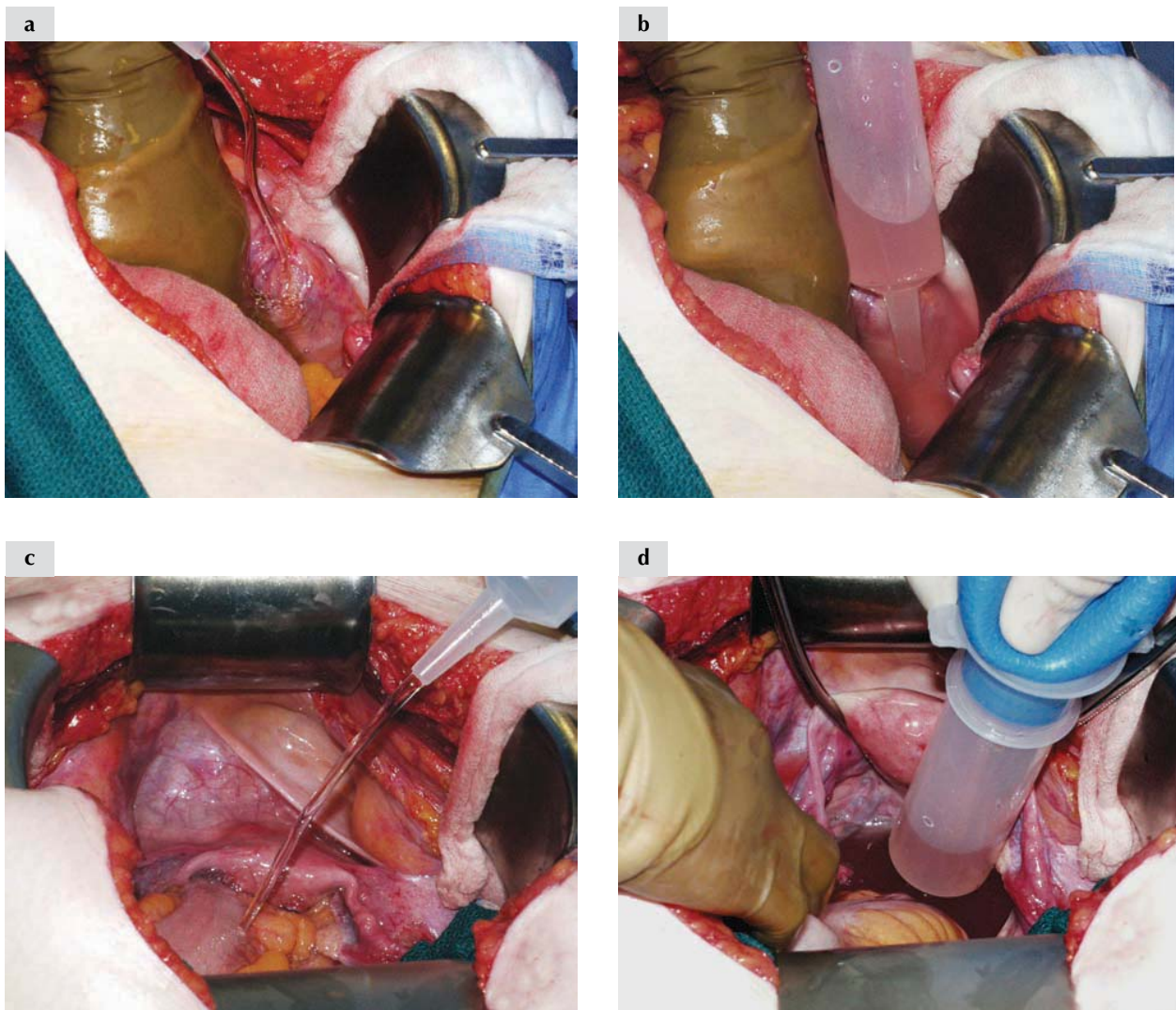

Figure 1.4. Peritoneal washings.

Immediately after entry into the abdomen, peritoneal washes are taken using warm saline and sent for cytology. Usually, washings are obtained from each diaphragm surface, each paracolic gutter, and from the pelvis. These may be combined prior to submitting them for cytologic evaluation. Shown in these figures are right paracolic gutter washings (**a** and **b**) and pelvic washings (**c** and **d**). The washings should be aspirated from the most dependent portion of the pelvis.



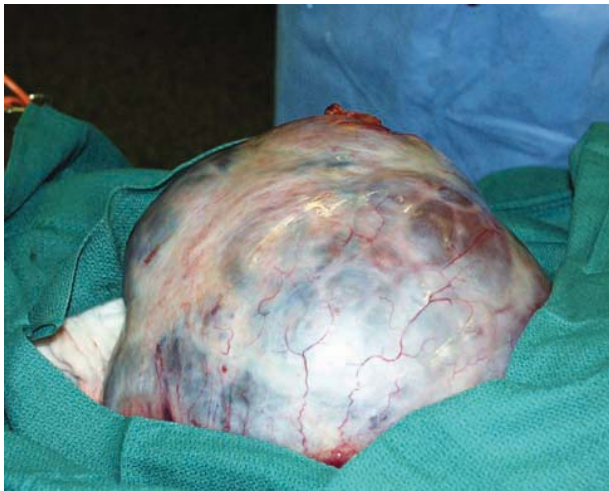

Figure 1.5. Delivery of the mass.

The mass is delivered through the incision in order to gain adequate mobility to perform the procedure.

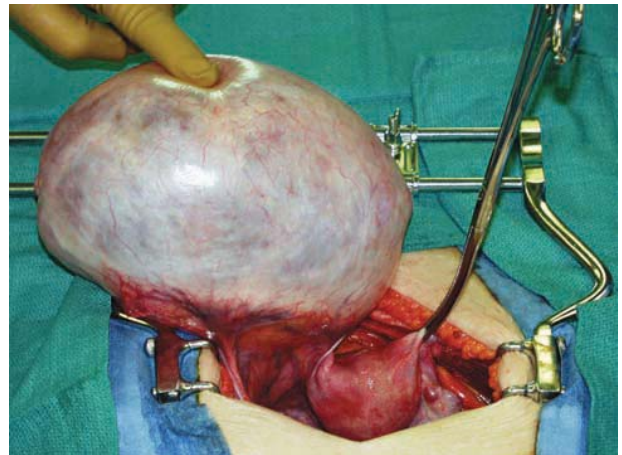

Figure 1.6. Placing the retractor.

A self-retaining retractor is placed into the abdomen. In a relatively thin patient, a Balfour retractor with extension may be adequate to perform the procedure. In obese patients, the Bookwalter retractor is preferred.

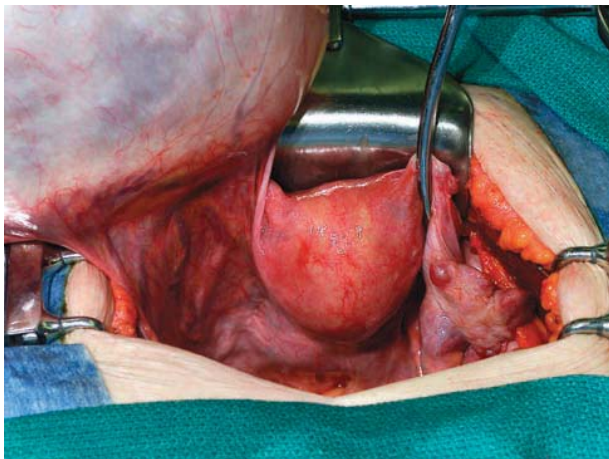

Figure 1.7. Obtaining exposure.

A large Kelly clamp is placed at the cornu of the uterus to provide traction on the uterus. The uterus and mass are elevated. The lower blade of the Balfour retractor is inserted to protect the bladder and provide additional traction.

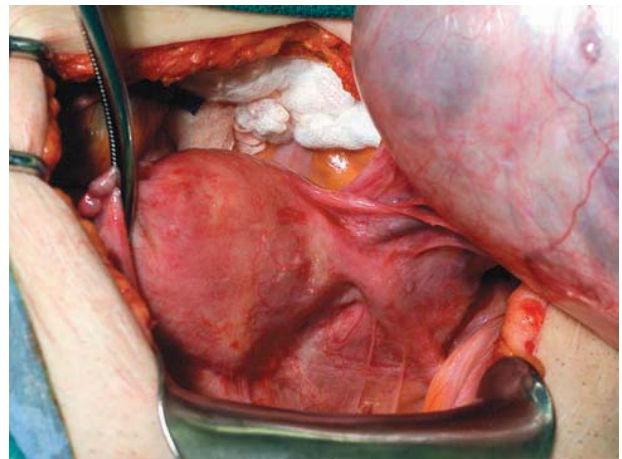

Figure 1.8. Specimen removal.

The small bowel is packed out of the operative field with large, moist lap sponges. This provides adequate exposure to identify the pelvic structures prior to removing the specimen. The steps of the technique are described in detail below.

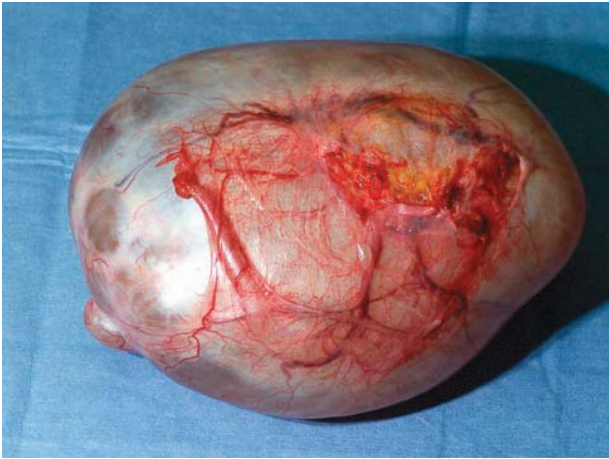

Figure 1.9. Detached mass.

Once the specimen is removed, it can be sent for intraoperative frozen section to determine the malignant potential. If a comprehensive staging procedure is required, the incision is extended and the remainder of the procedure is performed. Described below is the standard staging procedure. It may be appropriate to modify the procedure for young patients who desire to retain the potential for future fertility. The risks of performing a conservative procedure must be weighed carefully against the potential for recurrent or residual disease in the remaining organs. The patient, after being appropriately counseled, must be an integral part of the decision-making process.

Hysterectomy and contralateral salpingo-oophorectomy



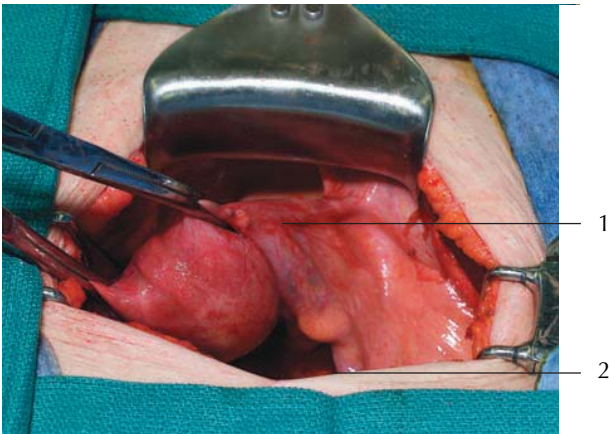

- 1 – Right round ligament
- 2 – Right infundibulopelvic ligament

Figure 1.10. Contralateral pelvic sidewall.

In the contralateral adnexa, the round ligament and infundibulopelvic ligament are identified.

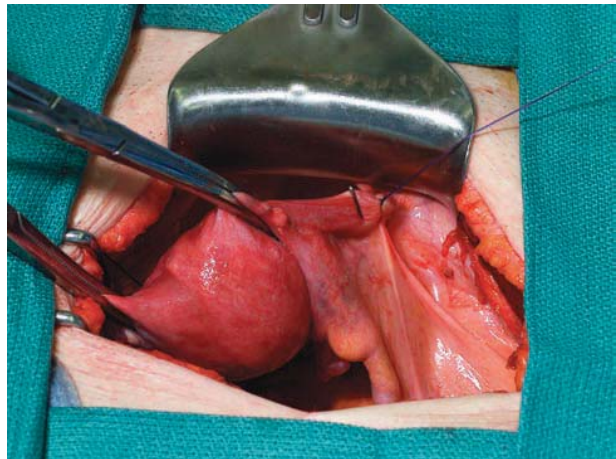

Figure 1.11. Ligating the round ligament.

A suture is securely placed around the distal portion of the round ligament. It is passed beneath and then through the round ligament to ensure that the round ligament vessels are completely occluded. A small branch of the uterine artery, Samson's artery, provides blood supply to the round ligament. A large clip is placed on the specimen side.

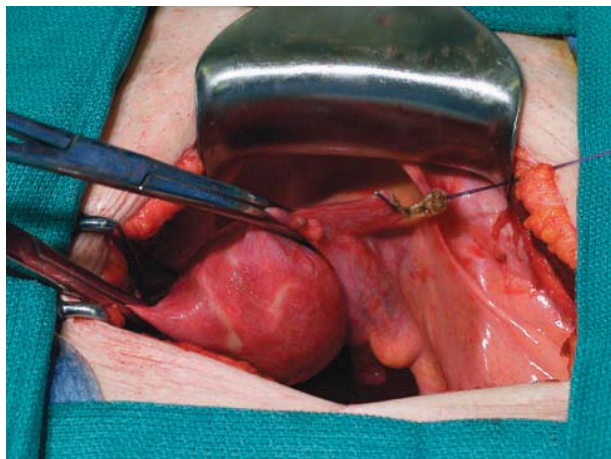

Figure 1.12. Transecting the round ligament.

The round ligament is then transected using electrocautery or scissors. The round ligament suture is held for traction, which is useful when opening the pelvic sidewall.

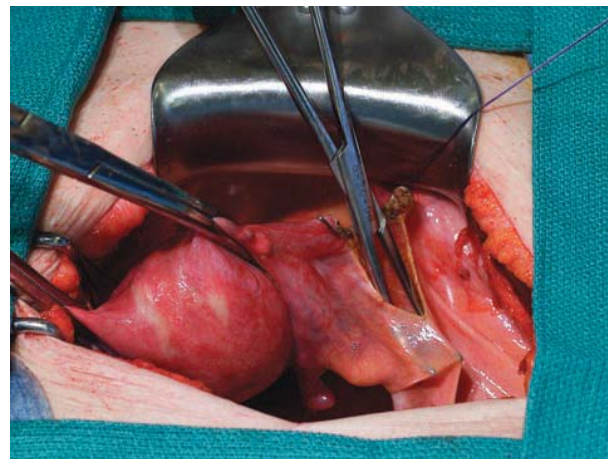

Figure 1.13. Opening the pelvic peritoneum.

The peritoneum is then dissected free from the underlying areolar tissue with a right-angled clamp or similar. The peritoneum is incised using electrocautery to skeletonize the infundibulopelvic ligament.



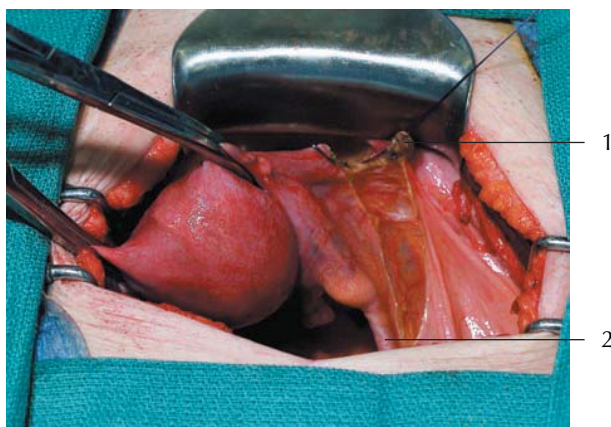

- 1 – Transected right round ligament
- 2 – Right infundibulopelvic ligament

Figure 1.14. Skeletonizing the infundibulopelvic ligament.

The peritoneum has been opened further. The parallel orientation of the peritoneal incision in relation to the infundibulopelvic ligament is clearly seen.



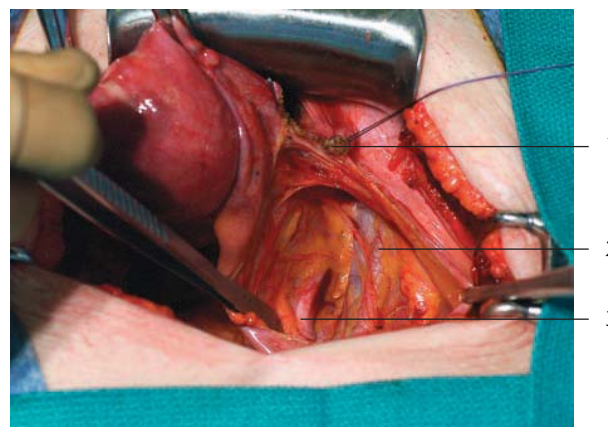

- 1 – Transected right round ligament
- 2 – Right external iliac vessels
- 3 – Right ureter

Figure 1.15. Identifying the ureter.

The back of a forceps can be used to gently dissect from lateral to medial toward the sacrum in order to locate the ureter. It is important not to dissect laterally as the iliac vessels may be inadvertently injured. At this level in the pelvis, the ureter can be identified on the medial leaf of the broad ligament medial to the external and internal iliac vessels.



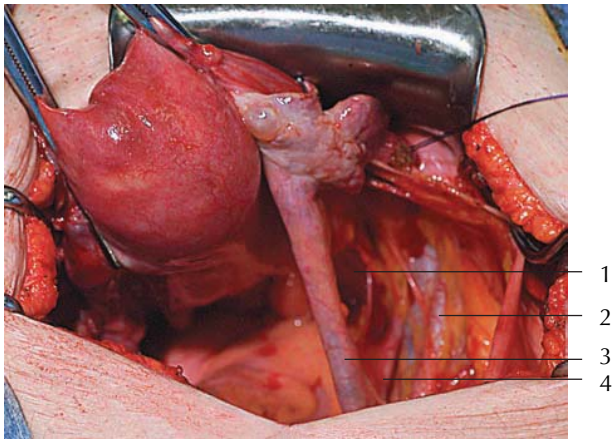

- 1 – Window in pelvic peritoneum
- 2 – Right external iliac vessels
- 3 – Right infundibulopelvic ligament
- 4 – Right ureter

Figure 1.16. Isolating the infundibulopelvic ligament. A window is created in the peritoneum beneath the infundibulopelvic ligament, which contains the ovarian artery and vein, and above the ureter, which has previously been identified.

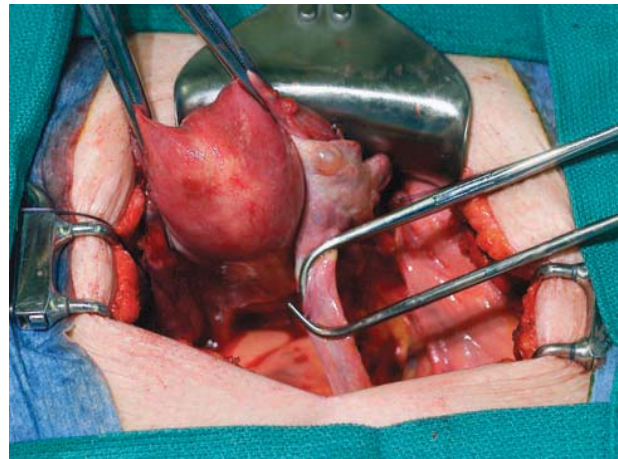

Figure 1.17. Clamping the infundibulopelvic ligament. Two right-angled clamps or similar are placed across the IP to completely occlude the ovarian vessels. Care is taken to ensure that no portion of the ovary is included in the clamp, as this could lead to an ovarian remnant where disease could recur or develop in the future.

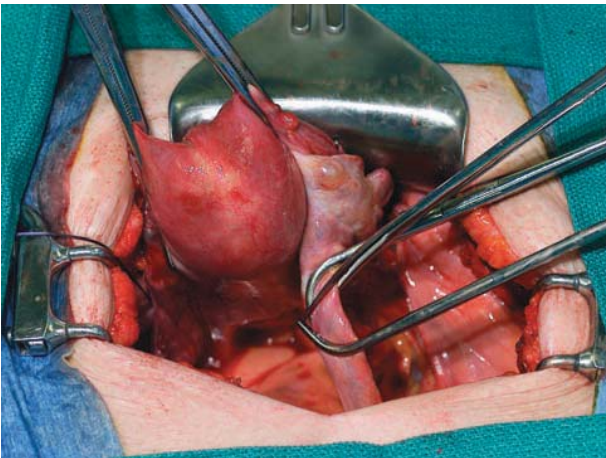

Figure 1.18. Transecting the infundibulopelvic ligament. The infundibulopelvic ligament is transected using a Metzenbaum scissors, scalpel, or cautery.

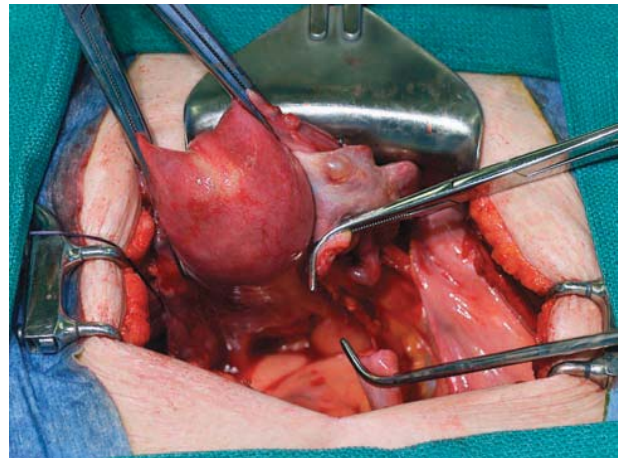

Figure 1.19. Ligating the infundibulopelvic ligament. The two ends of the infundibulopelvic ligament are now clearly separated. The distal side is ligated with a simple free tie, as it will be removed with the specimen. The proximal side of the infundibulopelvic ligament is first ligated with a free tie of delayed absorbable material and then a suture ligature on a CT-1 needle or smaller is placed above this free tie. It is important not to place the second suture below the first as this could result in the development of a retroperitoneal hematoma that may dissect along the ovarian vessels.

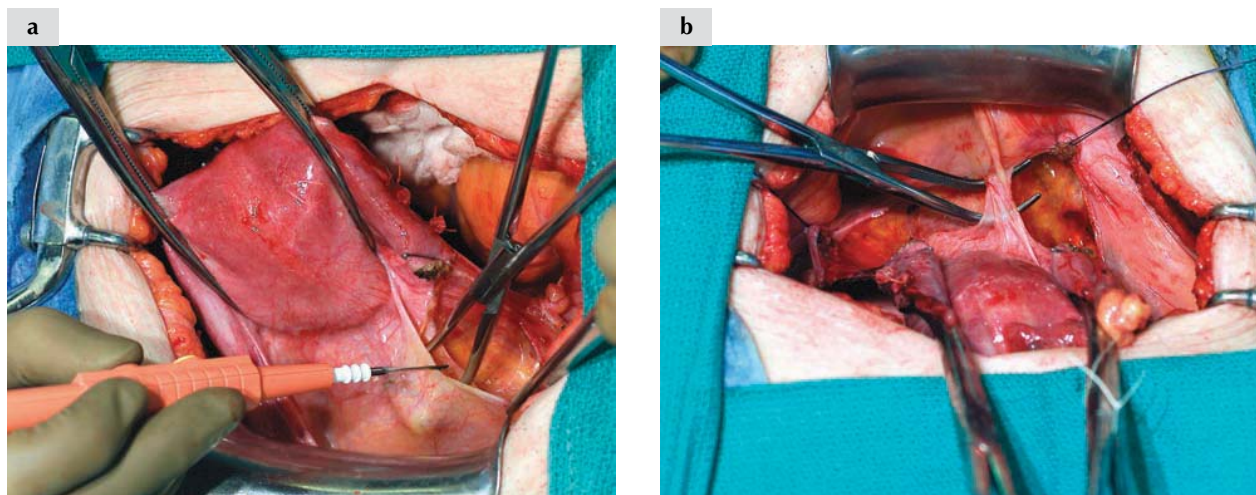

Figure 1.20a,b. Creating the bladder flap.

Anteriorly, the bladder flap is created by using a right-angled clamp or similar to define the correct plane in the vesicouterine peritoneum just superior to the bladder reflection. The lower uterine segment is separated from the bladder, and electrocautery is used to incise the vesicouterine peritoneum. Blunt dissection with fingers or sponge sticks should not be used as this can lead to inadvertent cystotomy, especially in those patients who have had previous pelvic surgery. The vesicouterine peritoneum is completely transected in order to allow for adequate caudad mobilization of the bladder.

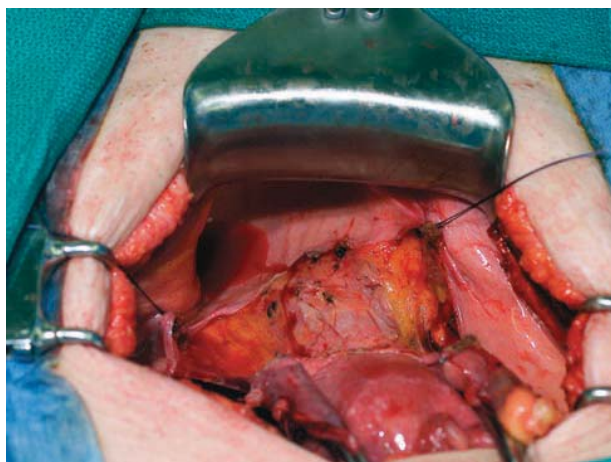

Figure 1.21. Completed bladder flap.

The bladder is now fully mobilized and away from the uterus and cervix to allow for ligation of the uterine arteries.

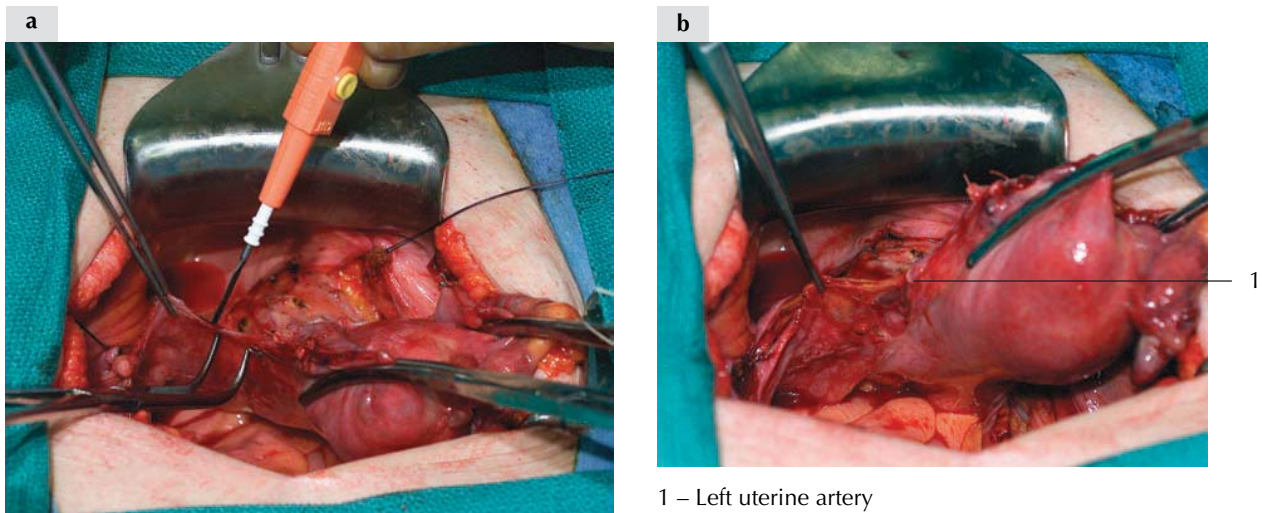

Figure 1.22a,b. Skeletonizing the uterine artery.

The uterine arteries are skeletonized by grasping the tissue laterally with a forceps in order to separate the tissue planes. The tissues of the cardinal ligaments are transected using electrocautery. Once fully isolated, the uterine artery is identified. If the uterine artery is not adequately skeletonized, excessive tissue may become incorporated when placing the clamp.

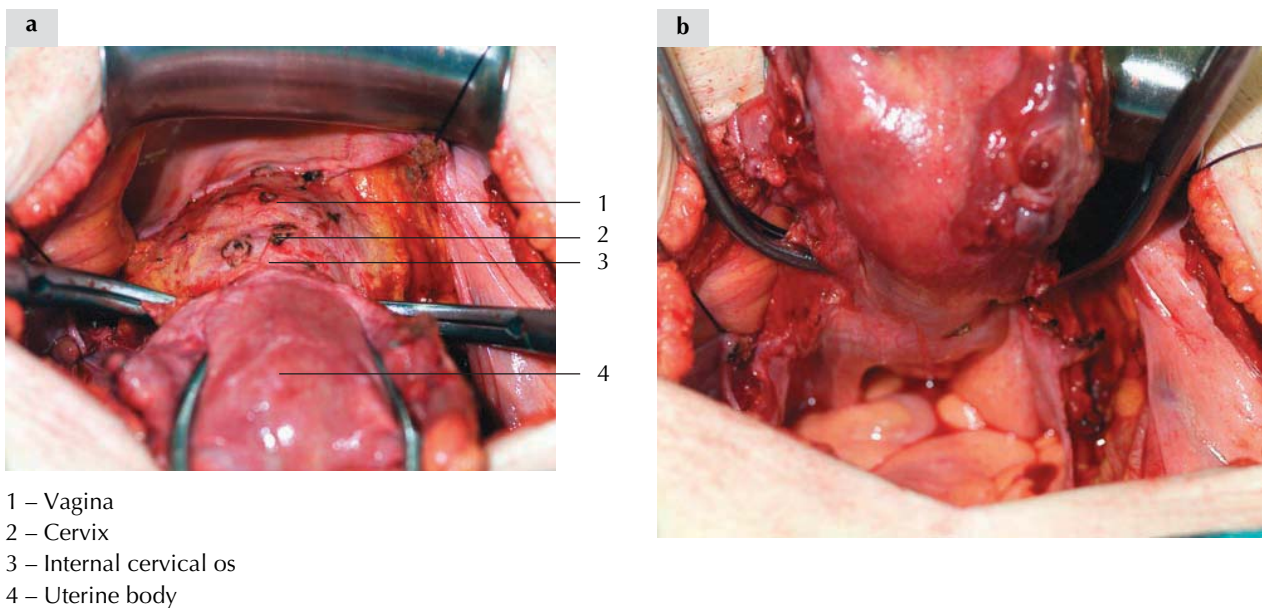

Figure 1.23. Transecting the uterine arteries.

The uterine arteries are clamped bilaterally with curved Zeppelin clamps at the level of the internal cervical os or the uterine isthmus. Both uterine arteries are clamped prior to transecting either in order to diminish the backbleeding that will occur due to the collateral uterine circulation. The pedicle is transected using scissors and then suture ligated with a delayed absorbable suture, such as polyglactin or polydioxanone. Anterior (a) and posterior (b) views are shown.

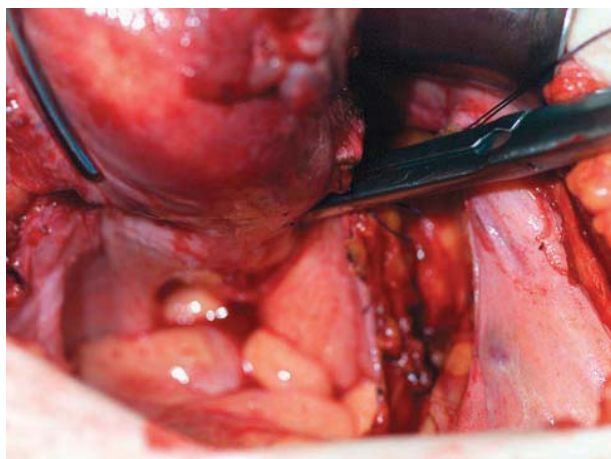

Figure 1.24. Clamping the cardinal ligament.

Once the uterine arteries have been ligated, the cardinal ligament is clamped with a straight Zeppelin clamp, transected, and suture ligated. Each successive clamp should be placed inside the previous one to allow transected tissues to fall away laterally. This will minimize the risk of injury to the ureter or other adjacent structures. When completely dissected in patients or cadavers, the uterine artery passes only several millimeters medial to the ureter at the level of the internal cervical os. Care should be taken to always place clamps as close to the uterine body as possible when performing a simple extrafascial hysterectomy.

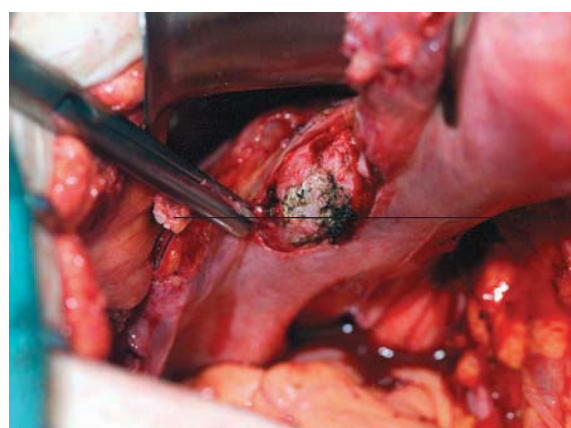

Figure 1.25. Transecting the cardinal ligament.

The cardinal ligaments are transected and suture ligated bilaterally. Shown here is the cut end of the left cardinal ligament, which will be suture ligated with the same material used on the uterine arteries. This clamp can be seen medial to and within the previous pedicle, which is the ligated uterine artery. A scalpel may be used to transect the tissues as Zeppelin clamps are designed to hold tissues without slippage.

1 – Ligated left uterine artery

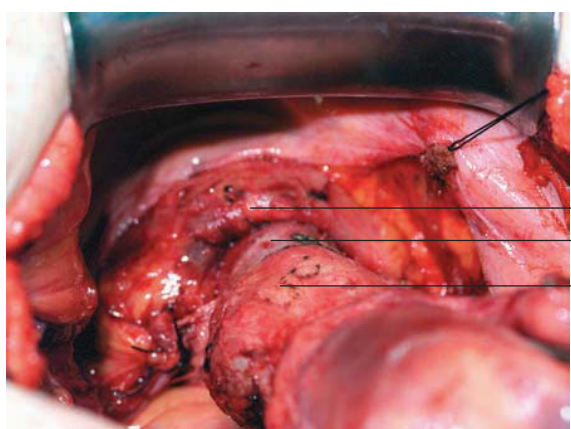

Figure 1.26. Preparation for removal.

Successive clamps are placed on the cardinal ligaments and uterosacral ligaments until the cervicovaginal junction is reached. The pelvic structures are then reassessed to ensure that the bladder is sufficiently mobilized to allow clamps to be placed below the cervix during the transection of the vagina.

1 – Bladder
2 – Vagina
3 – Cervix

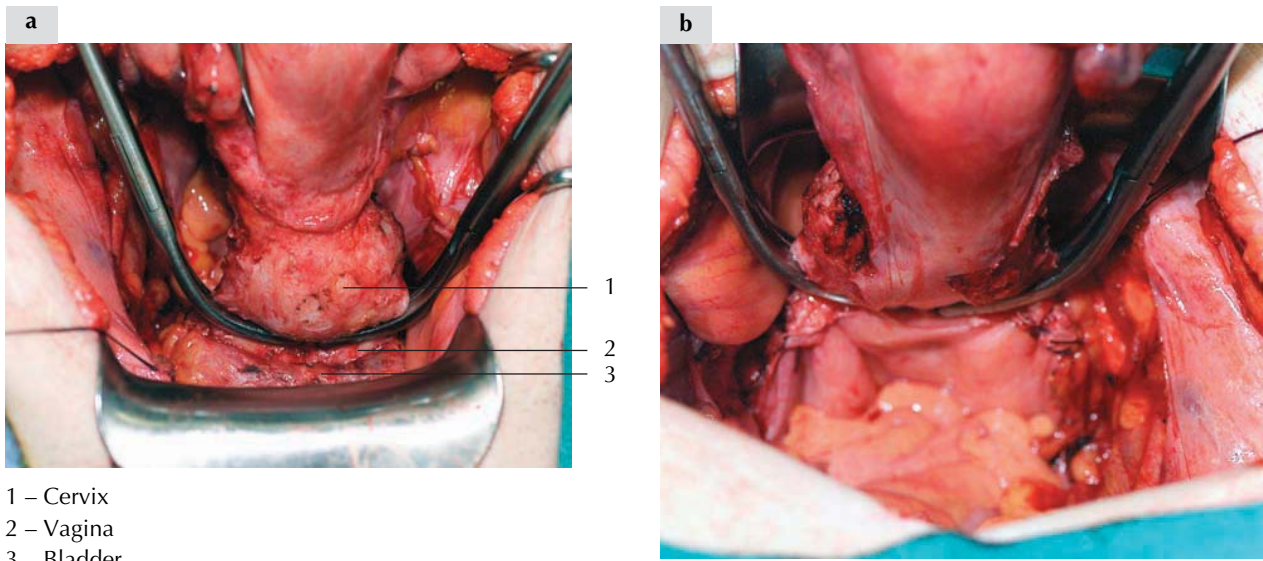

Figure 1.27. Clamping the vagina.

Curved Zeppelin clamps or similar are placed on the vagina at the cervicovaginal junction bilaterally. The clamps do not need to reach entirely across the vaginal apex, although, often will in patients with a normal-sized uterus and cervix. Shown are anterior (a) and posterior (b) views of the vaginal clamps.

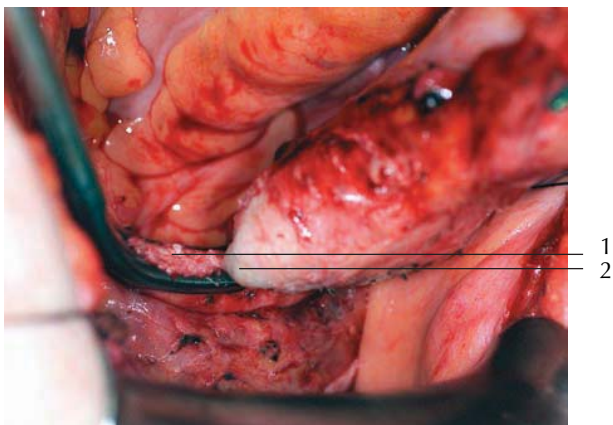

Figure 1.28. Transecting the vagina.

Figure 1.28. Transecting the vagina.

Heavy curved Jorgenson scissors are used to transect the vagina and remove the specimen.

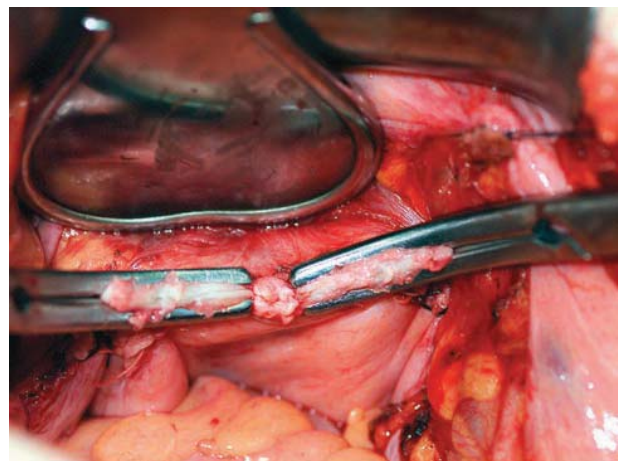

Figure 1.29. Securing the vaginal angles.

The specimen has been removed and the clamps remain on the vaginal angles. Each angle is suture ligated with delayed absorbable suture material. Transfixion or Heaney sutures are placed to secure the vaginal angles. These sutures are held for traction throughout the remainder of the hysterectomy. The remaining vaginal apex can be oversewn with a continuous running locked suture or interrupted figure-of-eight sutures.

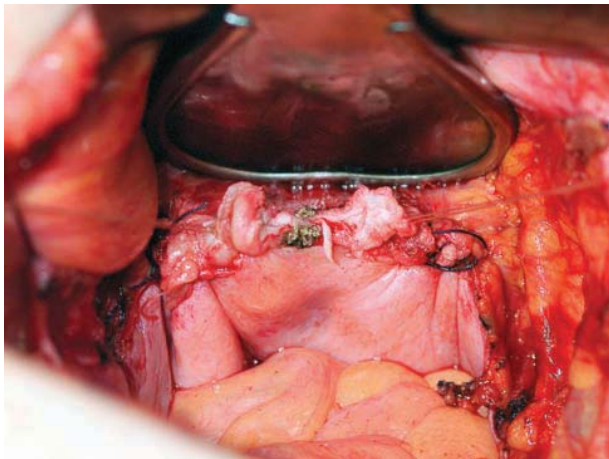

Figure 1.30. Closed vaginal cuff.

The vaginal cuff has now been closed and the pelvis is carefully examined to search for uncontrolled vascular pedicles or bleeding from the posterior aspect of the bladder.

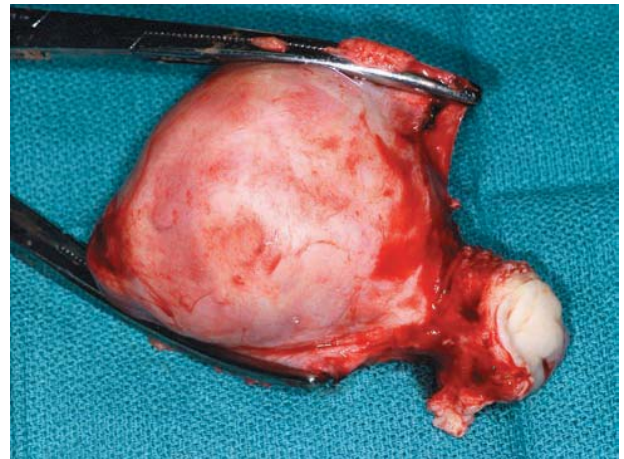

Figure 1.31. Specimen.

This particular specimen has had the adnexal structures removed previously. The specimen is either opened in the operating room or sent for intraoperative frozen section to determine depth of invasion for an endometrial carcinoma.

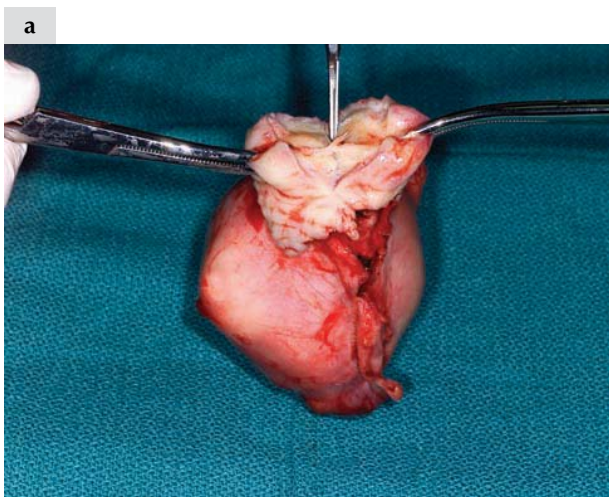

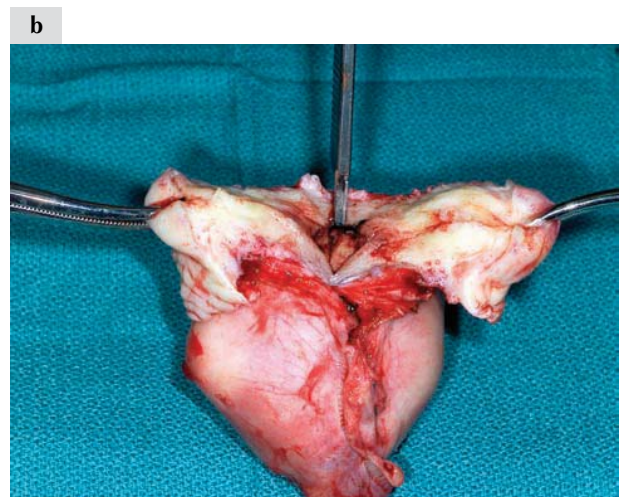

Figure 1.32a,b. Opening the uterus.

In the operating room, the specimen can be opened to assess depth of invasion for endometrial cancer. The uterus is bivalved from cervix to fundus along the lateral aspects in order to maintain orientation.

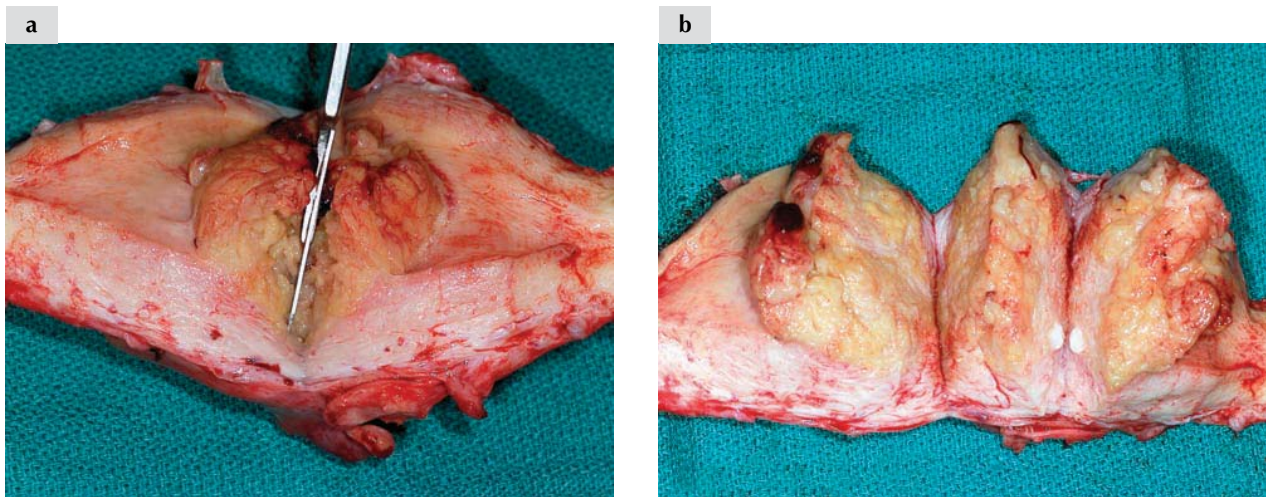

Figure 1.33a,b. Assessing the endometrium.

Once the uterus is bivalved, the endometrium should be bread-loafed to assess depth of invasion. This allows for multiple sections that can be visually inspected to find the location of greatest tumor burden. Opening the specimen in the manner described does not interfere with a subsequent complete pathologic evaluation.

Pelvic lymph node dissection



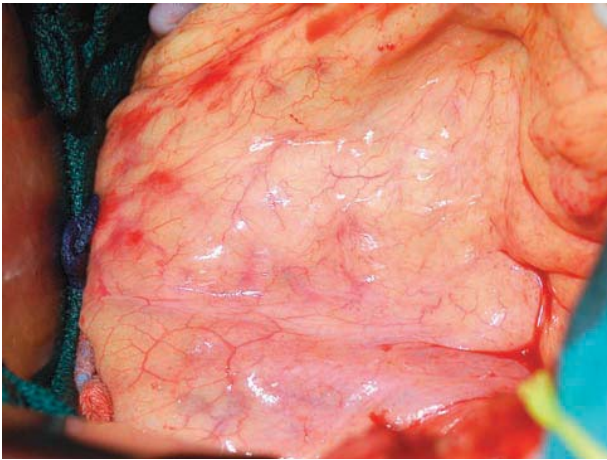

Figure 1.34. Pelvic peritoneum.

Prior to the start of the pelvic lymph node dissection, the pelvic peritoneum covers the pelvic sidewall and iliac vessels.

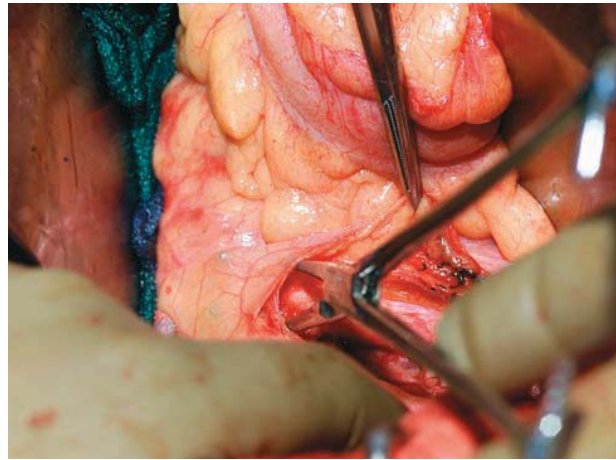

Figure 1.35. Opening of the pelvic peritoneum.

The pelvic peritoneum is opened over the external iliac artery with electrocautery or Metzenbaum scissors. The incision in the peritoneum is extended toward the paracolic gutter to allow for adequate exposure to perform the lymph node dissection.

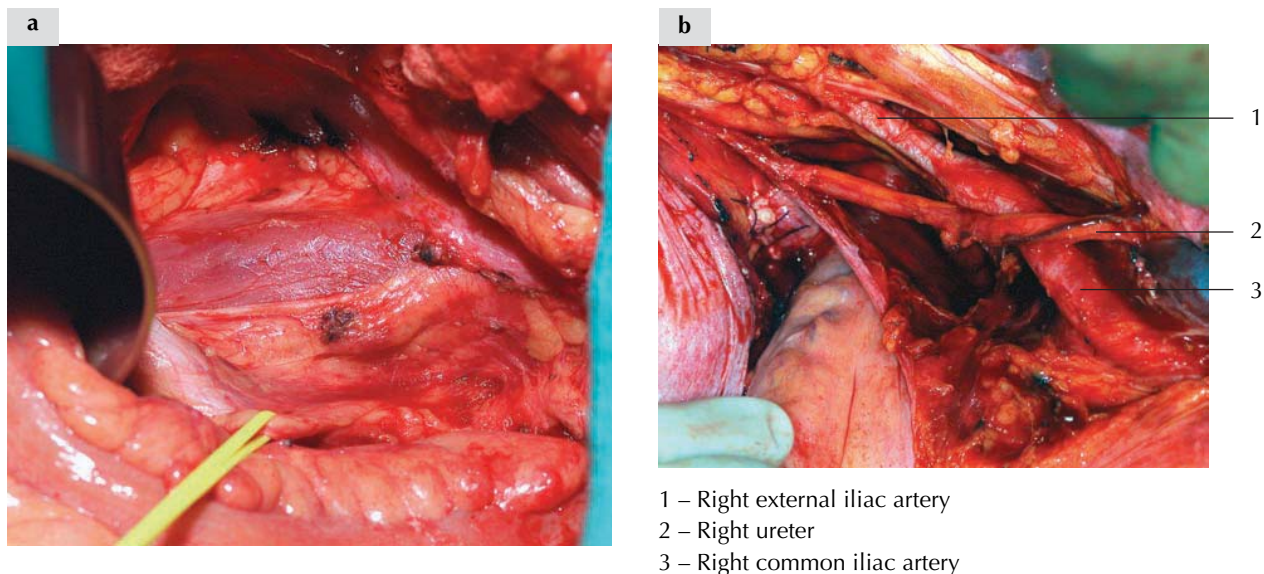

Figure 1.36. Identifying the ureter.

The ureter normally crosses over the iliac vessels at about the point where the common iliac artery bifurcates into the internal and external iliac artery. Alternatively, it can be found on the medial leaf of the broad ligament. It should be clearly identified and a vessel loop can be placed for clear identification throughout the procedure. (a) The ureter after it has been dissected free from the pelvic peritoneum. (b) The ureter crossing over the iliac vessels at the bifurcation of the common iliac artery.

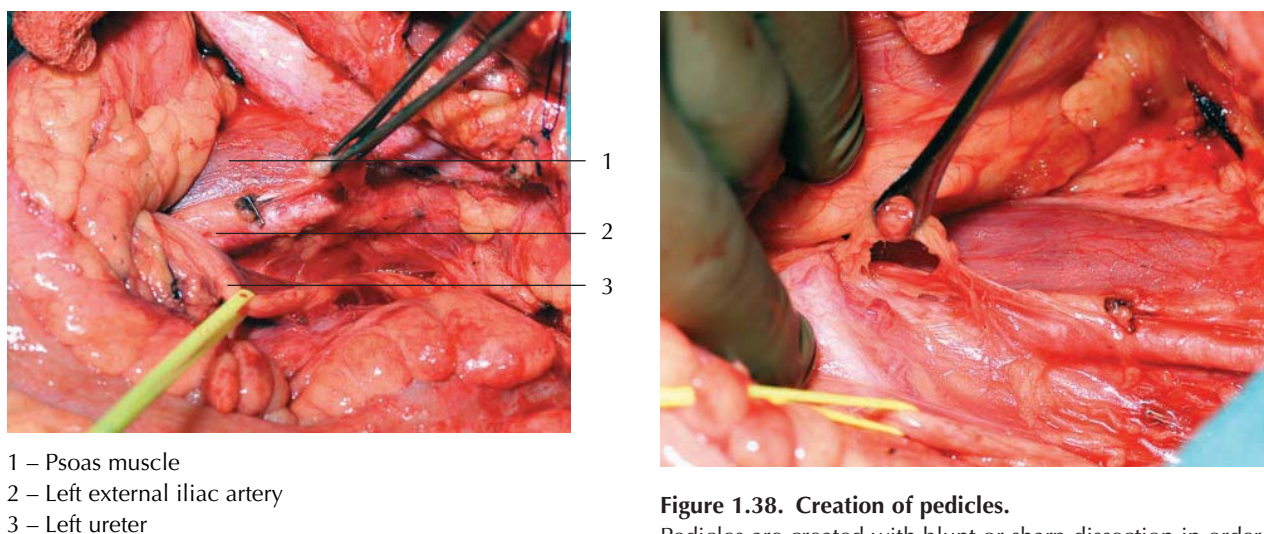

Figure 1.37. External iliac lymph node dissection.

The pelvic node dissection is started by grasping the lymphatic tissue overlying the external iliac artery. A Singley forceps is used to provide traction on the nodal tissue. The ureter is seen again in the foreground.

Figure 1.38. Creation of pedicles.

Pedicles are created with blunt or sharp dissection in order to delineate the nodal tissue to be removed.

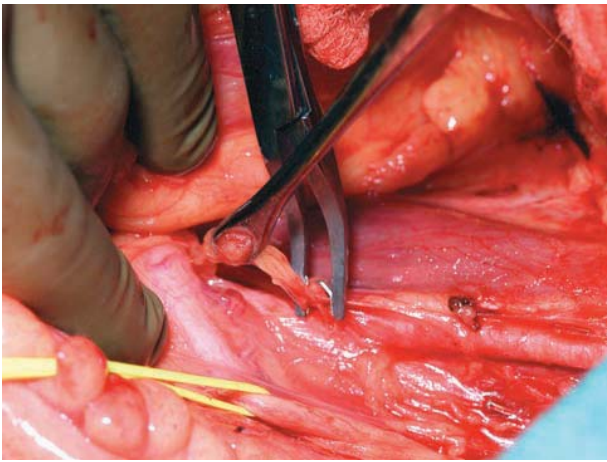

Figure 1.39. Clipping the pedicle.

Small perforating vessels and lymphatic channels should be occluded with hemostatic clips, as shown.

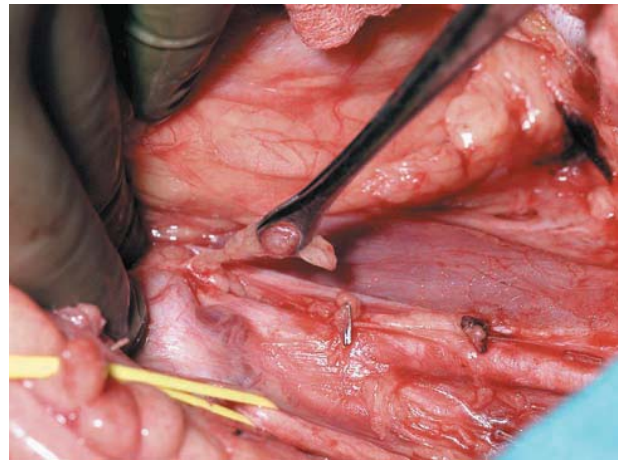

Figure 1.40. Excision of lymph node.

The pedicle has now been transected with Metzenbaum scissors. This process of creating pedicles, clipping, and excising is used throughout the nodal dissection.

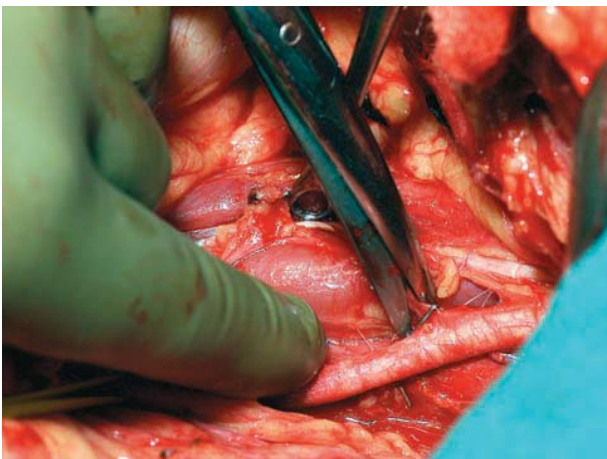

Figure 1.41. Further dissection.

Small perforators and lymphatics are clipped and cut in order to skeletonize the external iliac vessels and facilitate the dissection.



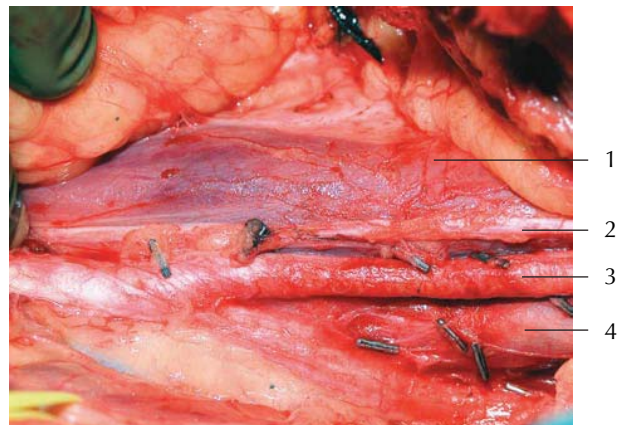

- 1 – Psoas muscle
- 2 – Left genitofemoral nerve
- 3 – Left external iliac artery
- 4 – Left external iliac vein

Figure 1.42. Protecting the genitofemoral nerve.

Throughout the dissection, care should be taken to avoid injury to the genitofemoral nerve, which courses along the medial aspect of the psoas muscle and just lateral to the external iliac artery. Injury to this nerve can result in paresthesias of the medial aspect of the upper thigh. The size of the nerve is variable, as the genital and femoral branches may run separately.

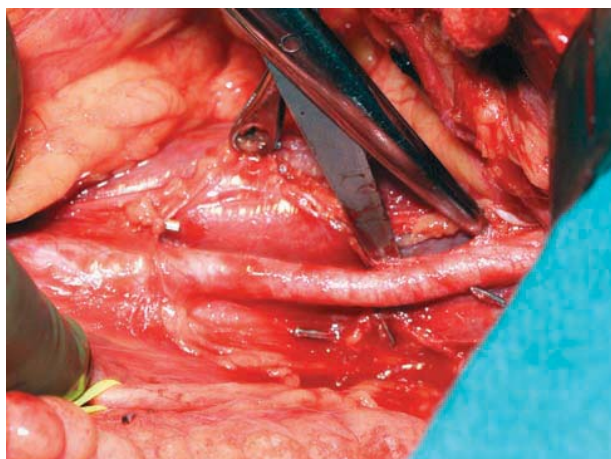

Figure 1.43. Entering the obturator space.

The obturator space may be entered medially or laterally to the external iliac vessels. For the lateral approach, the space between the external iliac artery and the psoas fascia is developed bluntly with the scissors or similar instrument, as shown in the figure.



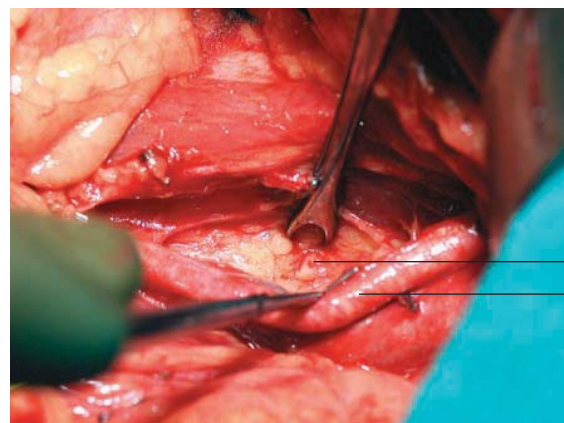

- 1 – Left obturator lymph nodes
- 2 – Left external iliac artery retracted medially

Figure 1.44. Obturator space.

Adequate exposure is obtained by retracting the psoas laterally and the external iliac artery and vein medially with a vein retractor or similar, as depicted in this figure. The superior aspect of the obturator fossa is seen with abundant lymphatic tissue.



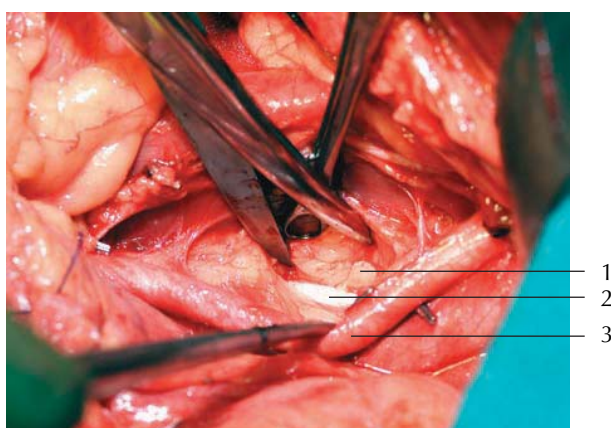

- 1 – Left obturator lymph nodes
- 2 – Left obturator nerve
- 3 – Left external iliac artery retracted medially

Figure 1.45. Identifying the obturator nerve.

Prior to performing the obturator lymph node dissection, the obturator nerve should be clearly identified. This should be done before removing any lymphatic tissue. The obturator nodal tissue can be dissected bluntly with a scissors or clamp. The nerve is identified using a slightly opened Metzenbaum scissors to separate it from the obturator fat-pad as shown here.

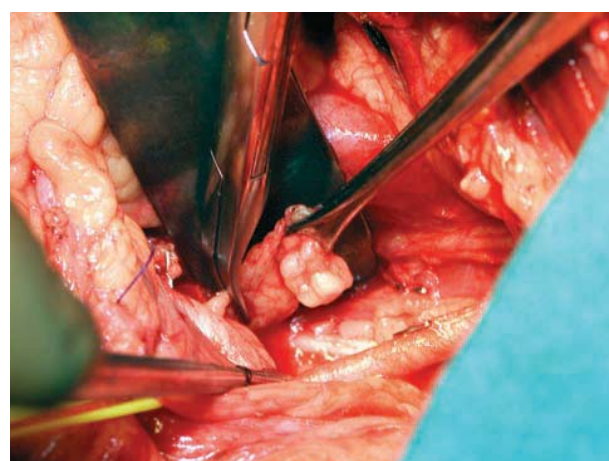

Figure 1.46. Dissecting the obturator nodes.

The obturator lymph nodes are often easily detached from the surrounding tissues. In areas where the nodes do not come free easily, a vessel or lymphatic channel is most likely present and a hemostatic clip should be placed. A combination of blunt dissection with clips as needed usually renders this portion of the procedure relatively bloodless.



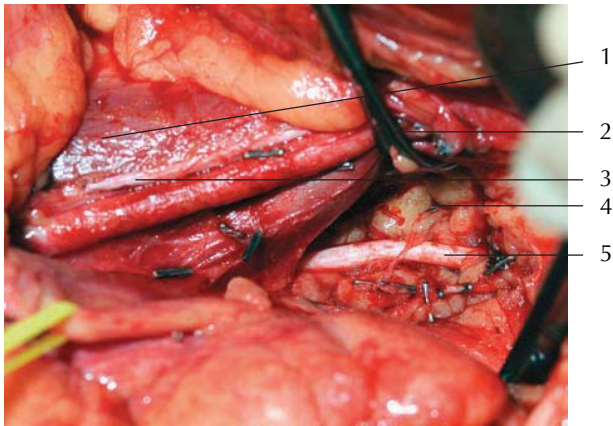

- 1 – Psoas muscle
- 2 – Left external iliac vessels retracted laterally
- 3 – Genitofemoral nerve
- 4 – Left obturator lymph nodes
- 5 – Left obturator nerve

Figure 1.47. Medial view.

The external iliac vessels are now retracted laterally and much of the lymphatic tissue above the obturator nerve has been removed. If possible, one should continue to remove additional lymphatic tissue beneath the obturator nerve. If all nodal tissue cannot be removed from a lateral approach, the medial approach will provide additional exposure.

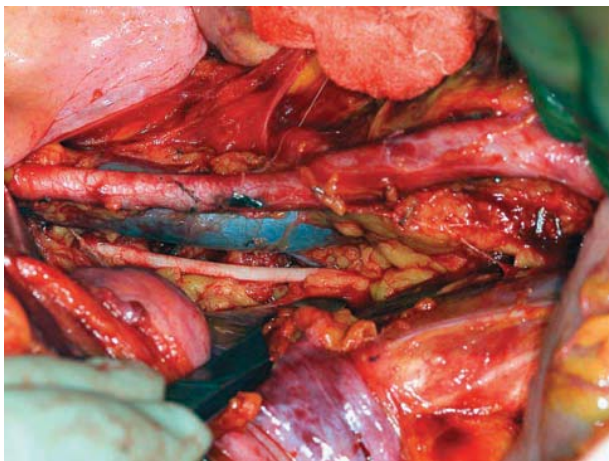

Figure 1.48. Obturator space.

After further dissection, the obturator space is mostly cleared of lymph-node-bearing tissue. While this should provide an adequate sampling of the lymph node basin, it has not yet removed all lymphatic tissue. Certain practitioners believe it is prudent to remove as many lymph nodes as possible, even during a staging procedure, as some recent data support survival advantages in patients with more extensive lymph node dissections at the time of surgical staging for both endometrial and ovarian cancer. Occasionally, it may be necessary to ligate the obturator vein and artery during the dissection in order to control or prevent hemorrhage. This will not lead to any clinically significant sequelae.



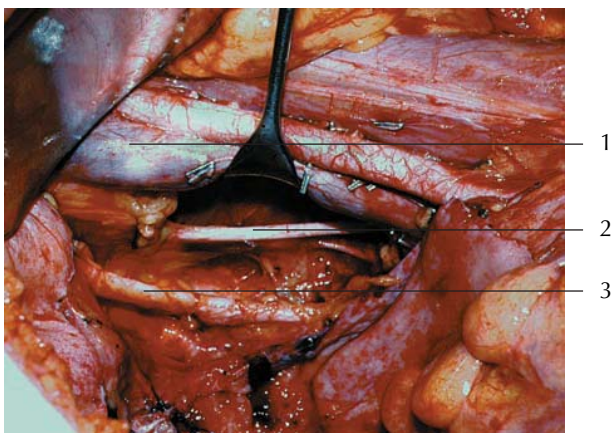

- 1 – Left external iliac vein
- 2 – Left obturator nerve
- 3 – Left superior vesical artery

Figure 1.49. Medial extent.

The obturator lymph nodes have been almost completely cleared at this point. The medial extent of the obturator lymph node dissection should not proceed medial to the superior vesical artery or the obliterated umbilical artery.

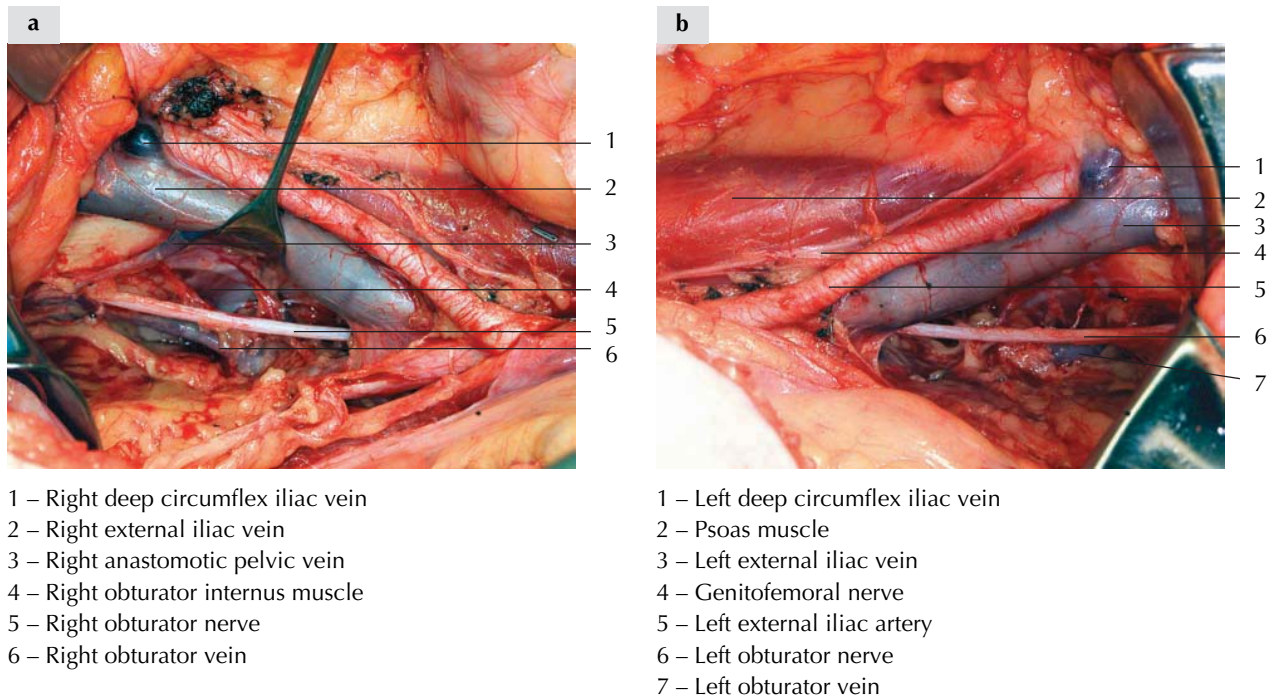

Figure 1.50. Extent of dissection.

The lateral extent of dissection is the psoas muscle, with care taken to preserve the genitofemoral nerve. Distally, the lateral dissection should also be conducted with care, as the superficial epigastric vessels can be encountered here.

Proximally, the pelvic nodes are removed up to the bifurcation of the common iliac artery at this point. The formal common iliac artery nodes can either be removed with the pelvic node dissection or the paraaortic node dissection. Internal iliac nodes are sampled, but usually run into the proximal extent of the obturator lymph node dissection.

The distal extent of the dissection for lymph node sampling or complete lymphadenectomy is the deep circumflex iliac vein, a branch of the external iliac vein. In general, the obturator fossa will yield a greater number of lymph nodes than the external iliac chain. Fully dissected right (**a**) and left (**b**) obturator fossas are shown. The anastomotic pelvic vein is quite variable in course and can originate from the external iliac vein or the obturator vein. It usually travels toward the pubic symphysis to join the contralateral pelvic vein and/or the inferior epigastric vein.

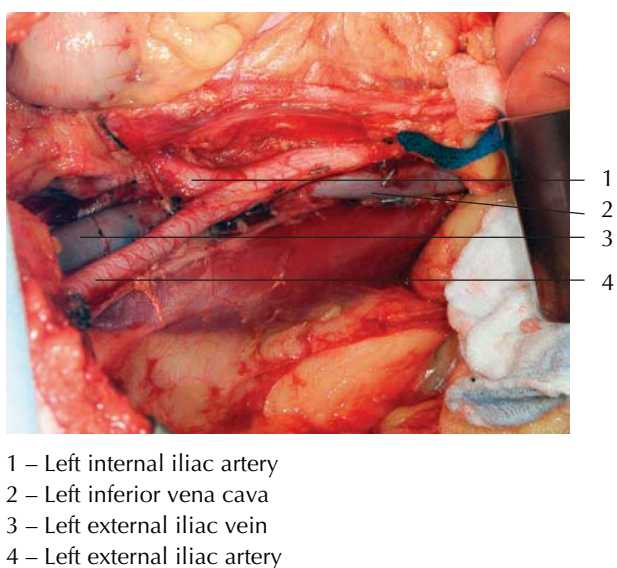

Figure 1.51. Vascular anomalies.

When operating in close proximity to major blood vessels, it is important to be cognizant of potential vascular anomalies. Shown here is an interesting patient who had a duplicated inferior vena cava. The common iliac artery is dissected to the level of the aortic bifurcation, but the left external iliac vein drains into the left inferior vena cava. Within the obturator fossa there is a plethora of vascular anomalies that can be present. Most commonly, the anastomotic pelvic vein can be inconsistent in course and frequently not present at all. The deep circumflex iliac vein can also be found passing beneath the external iliac artery.

Paraaortic lymph node dissection



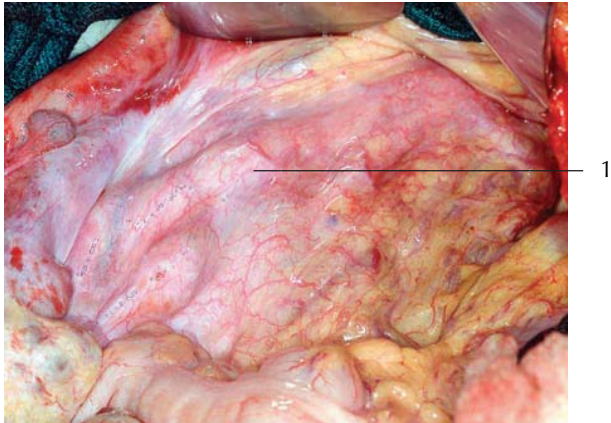

1 – Peritoneum overlying the right common iliac artery

Figure 1.52. Right peritoneal incision.

On the right side, the paraaortic node dissection begins by incising the peritoneum overlying the right common iliac artery. Alternatively, the incision used for the pelvic lymph node dissection can be extended over the common iliac artery to the aortic bifurcation. Care should be taken to identify the ureter as it crosses over the common iliac artery in order to minimize injury during the peritoneal opening.

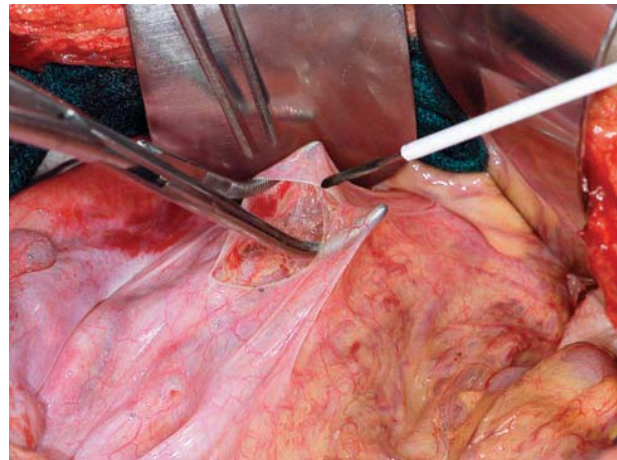

Figure 1.53. Opening the retroperitoneum.

A right-angled clamp or forceps can be used to separate the peritoneum from the underlying areolar tissue while electrocautery or scissors is used to transect it.



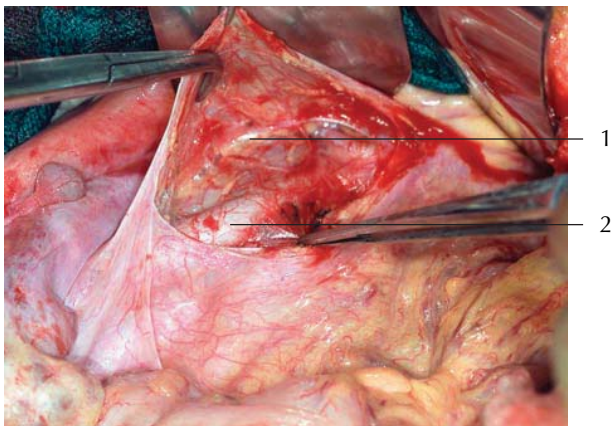

1 – Right ureter
2 – Right common iliac artery

Figure 1.54. Common iliac node dissection.

The ureter is identified lateral to the vena cava and common iliac artery. Next, the nodes overlying the common iliac vessels are removed. Pedicles are ligated with small clips if vessels or lymphatics are encountered.



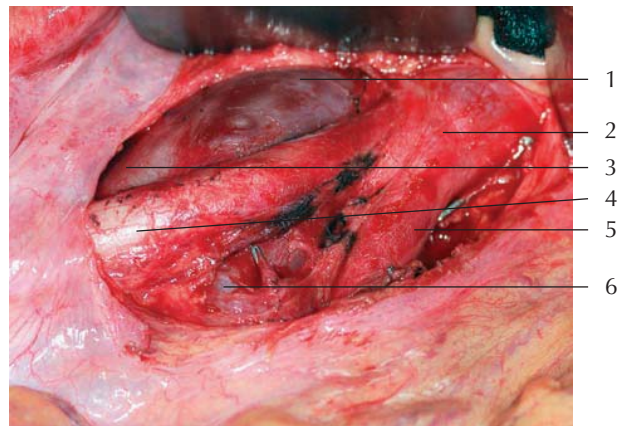

1 – Inferior vena cava
2 – Aortic bifurcation
3 – Right common iliac vein
4 – Right common iliac artery
5 – Left common iliac artery
6 – Left common iliac vein

Figure 1.55. Additional dissection.

Once the common iliac vein is encountered, a nodal sheath is removed longitudinally along the vessel up to the vena cava. The lymph nodes overlying the distal portion of the bifurcation can be removed at this point, as illustrated.

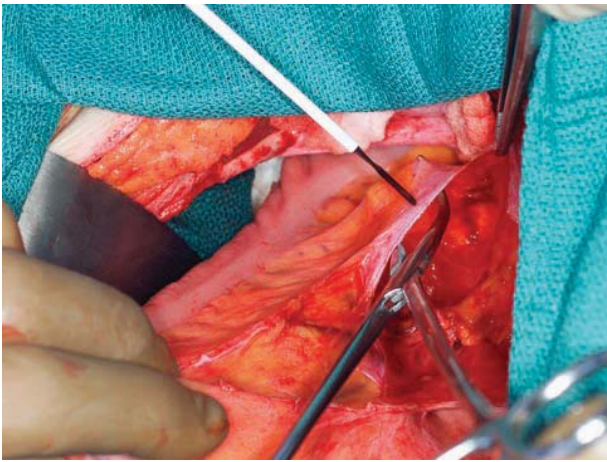

Figure 1.60. Reflection of descending colon.

The peritoneum is opened using electrocautery along the white line of Toldt in order to reflect the colon medially. This incision is carried up as high as possible, usually limited by the abdominal incision. Otherwise it could be continued to the tip of the spleen, although this is usually not necessary.

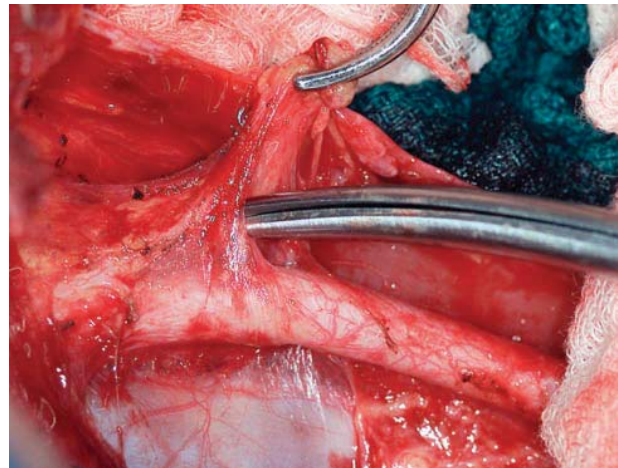

Figure 1.61. Medial approach.

As mentioned, left paraaortic lymph nodes can be obtained by crossing over the aorta after completing the right-sided dissection. Lymphatic tissue can be freed from the aorta with sharp and blunt dissection. Shown here is lymphatic tissue being gently separated from the aorta with the use of Metzenbaum scissors. All pedicles in this region are clipped prior to transection with the scissors. The scissors is mostly used in an opening and closing fashion to free the lymph nodes from the vessel.

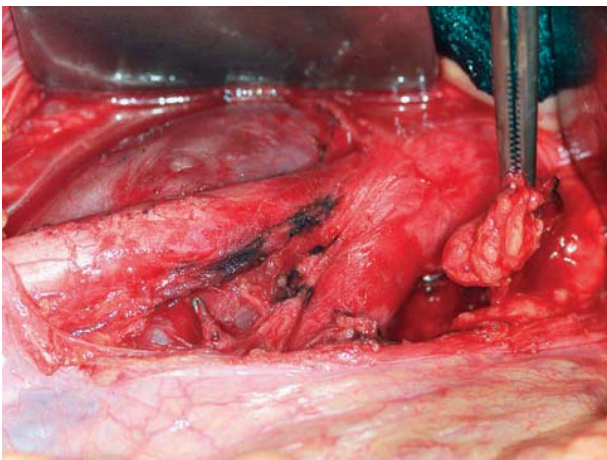

Figure 1.62. Low, left paraaortic nodes.

Low, left paraaortic nodes can readily be obtained in the region between the inferior mesenteric artery and the left aspect of the aorta. Shown here are lymph nodes being removed from this area.



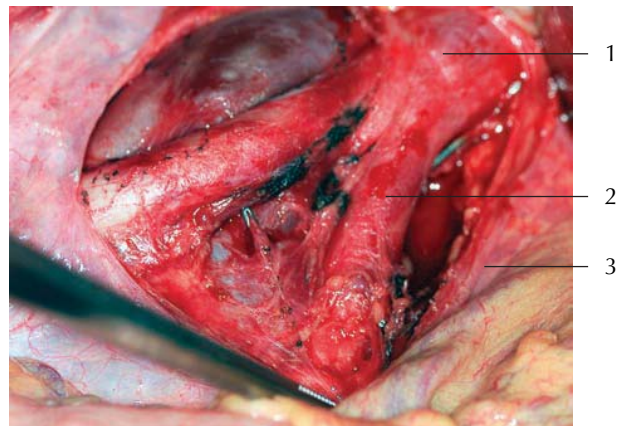

- 1 – Aorta
- 2 – Left common iliac artery
- 3 – Inferior mesenteric artery

Figure 1.63. Low, left nodal basin.

After removal of the lymph node package, the boundaries of this particular dissection can be seen, including the inferior mesenteric artery. The region can also be easily reached from a lateral approach, as described above. Often, the lateral approach will be used to dissect the lower left paraaortic nodes and the medial approach will be used to dissect the higher paraaortic nodes.



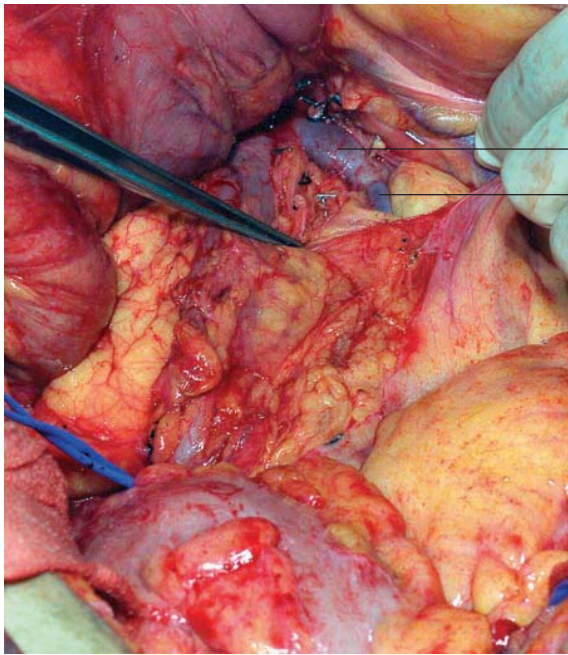

1 – Left renal vein
2 – Left ovarian vein

Figure 1.64. High, left paraaortic dissection.

Many practitioners will perform the low paraaortic dissections first, using the standard approach for the right side and the lateral approach for the left side, and then perform both sides of the higher paraaortic nodes sequentially. To fully sample the lymph node basins for ovarian cancer, the dissection needs to extend to the renal veins. As mentioned previously, the right ovarian vein drains directly into the vena cava and the left ovarian vein drains into the left renal vein. It is sometimes more logical to begin the dissection at the level of the renal veins and work downwards, depending on the approach used for the lower paraaortic nodes, the size of the abdominal incision, and the patient's body habitus. Here, the left ovarian vein is seen joining the left renal vein. If desired, it can be ligated at its origin to minimize bleeding should injury occur during the dissection. Care must be taken to definitively identify the ovarian vein, as its insertion can be confused with an accessory renal vein in certain patients.

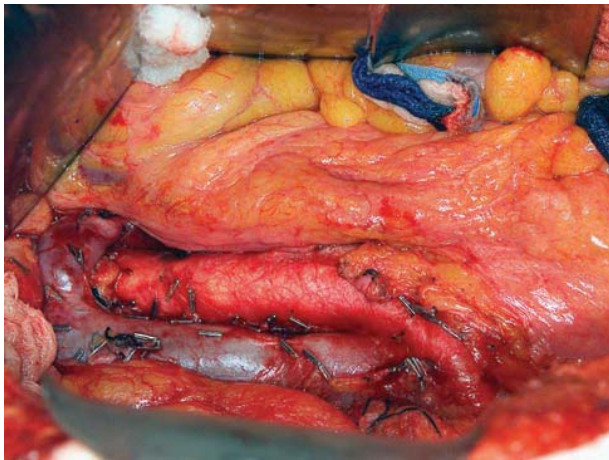

Figure 1.65. High, paraaortic dissection.

The nodal tissue surrounding the vena cava and the aorta has been nearly completely removed. The left renal vein can clearly be seen crossing over the aorta. This is the proximal extent of the dissection.

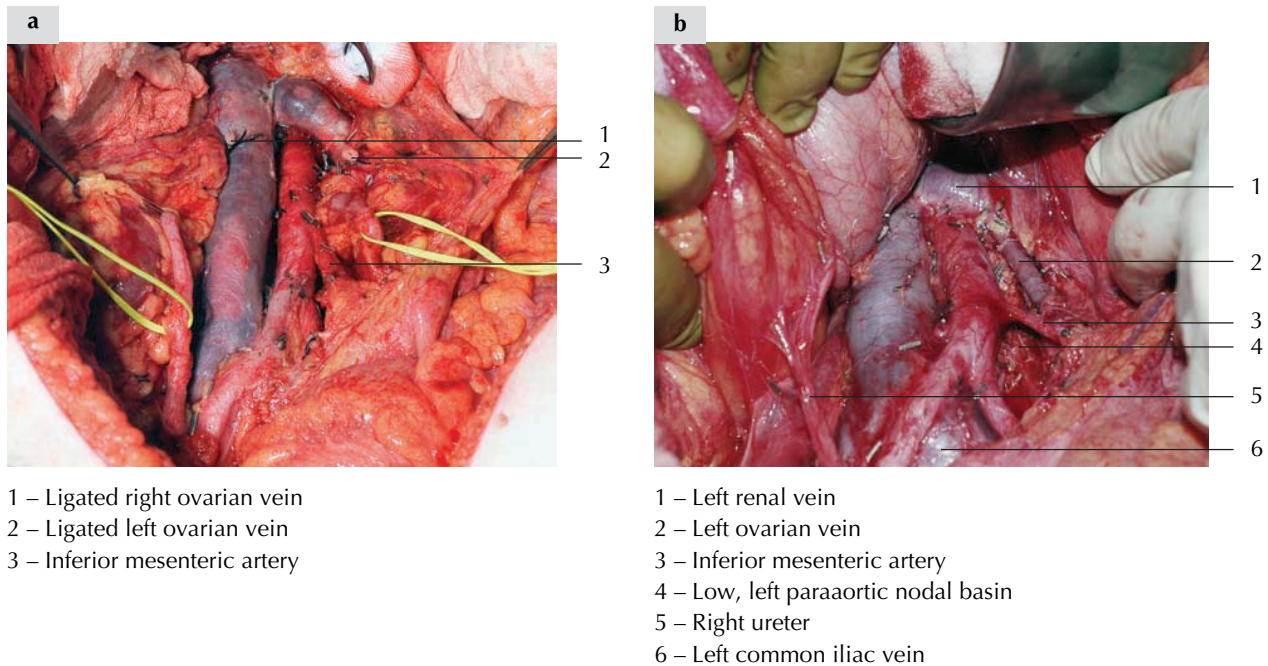

Figure 1.66. Completed paraaortic dissection.

The paraaortic nodal dissection has now been completed. **(a)** Both ureters are tagged with yellow vessel loops, and both ovarian veins have been ligated at their origin. The inferior mesenteric artery and the bifurcation of the aorta are also demonstrated. **(b)** Many of the same structures seen in **(a)** are shown. Additionally, the left common iliac vein can be found passing just distal to the aortic bifurcation. When removing subaortic nodes, this anatomical relationship must be noted to prevent laceration of the left common iliac vein. When this vein is injured, troublesome bleeding is the rule. The course of the left ovarian vein is well delineated, as it has not been ligated. The ovarian veins always appear engorged during this procedure, which can be attributed to the fact that they have been transected and ligated within the infundibulopelvic ligament. This results in an increased level of hemostatic pressure within an already low-pressure venous system. The low, left paraaortic basin is found between the inferior mesenteric artery and the aorta. The inferior mesenteric artery can be ligated at its origin if injured or if additional exposure to the left side of the aorta is needed. Clinically significant sequelae usually do not occur except in patients who either have had previous colonic surgery or who have vascular disease that may compromise collateral flow to the descending and sigmoid colon.

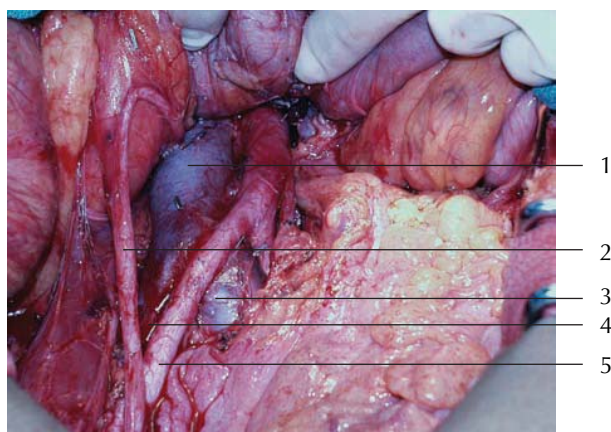

Figure 1.67. Course of the right ureter.

This figure is included to demonstrate the course of the right ureter. It can be seen traveling through the retroperitoneum and then crossing over the right common iliac artery. It is important to be cognizant of the ureters throughout the paraaortic lymph node dissection.

Omentectomy and biopsies

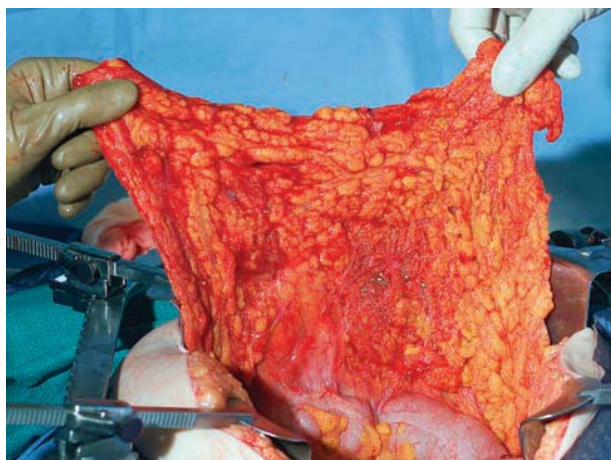

Figure 1.68. Infracolic omentum.

The omentum is elevated and spread out to determine the interface with the transverse colon and evaluate the normal anatomical relationships. The entire infracolic omentum will be removed.



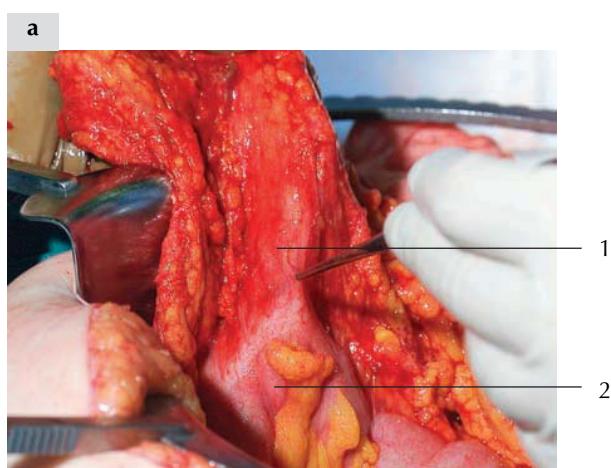

- 1 – Posterior leaf of omentum
- 2 – Transverse colon



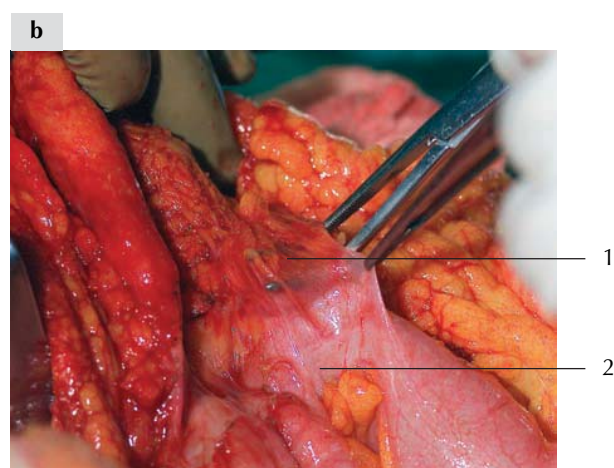

- 1 – Posterior leaf of omentum
- 2 – Transverse colon

Figure 1.69. Infracolic omentectomy.

(a) An avascular area between the posterior leaf of the omentum and the colon is identified. (b) It is then entered sharply with the tip of a clamp, as shown, or with scissors. For the surgical staging of early-stage ovarian cancer or high-risk endometrial cancer, an infracolic omentectomy provides sufficient material to determine if microscopic seeding has occurred.

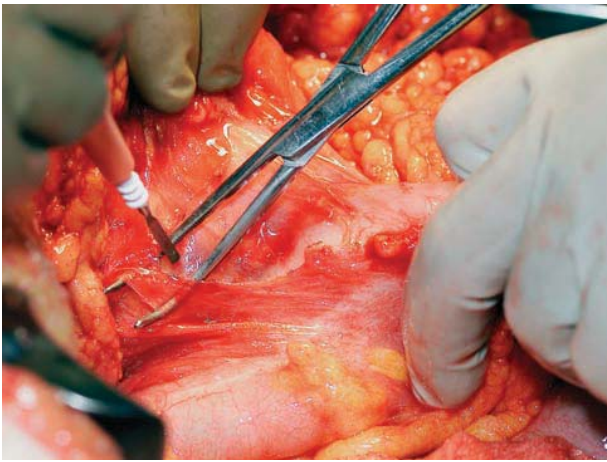

Figure 1.70. Dissecting the omentum.

Electrocautery is used to divide the posterior leaf of the omentum from the transverse colon, as depicted in this figure. To perform a complete infracolic omentectomy, the omentum should be divided close to the transverse colon. Nonetheless, sufficient distance should be maintained to prevent lateral thermal spread from the electrocautery onto the colon. By dissecting between the posterior leaf and anterior leaf of the omentum, the lesser sac is entered. Care should be taken to avoid carrying the anterior dissection onto the mesentery of the transverse colon, as the middle colic artery can be easily injured. The dissection should be carried out from the hepatic flexure to the splenic flexure.

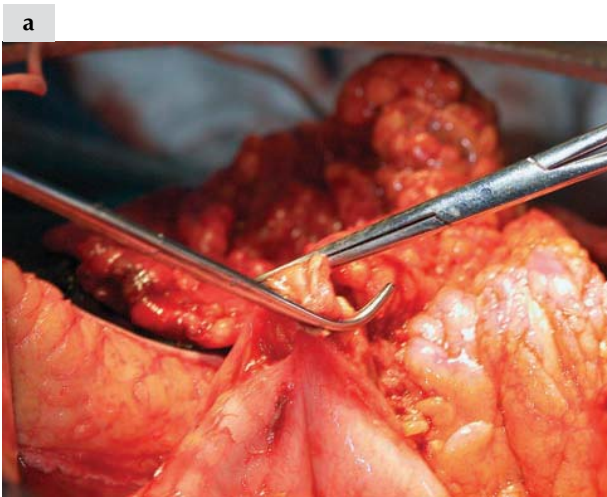

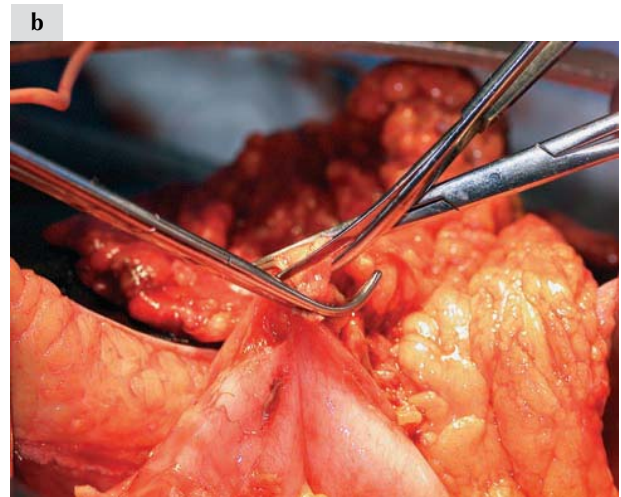

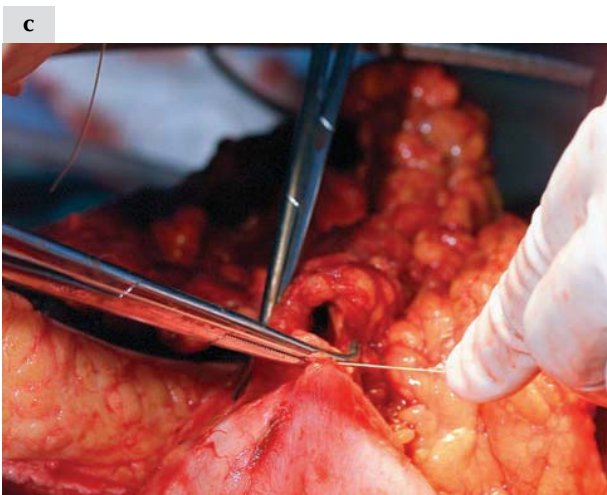

Figure 1.71a–c. Clamping pedicles.

Once the omentum has been mobilized off the transverse colon, the gastrocolic ligament is incised. Avascular areas are incised with electrocautery or scissors. Vascular pedicles are doubly clamped with right-angled clamps, Kelly clamps, Halstead clamps, or similar. A series of clamps are placed, with each set being transected at the time of placement. Ligation with free ties is done successively after several clamps have been placed in order to conduct the procedure as efficiently as possible. Recent advances in surgical instrumentation have provided a wide array of alternative instruments with which to perform the omentectomy. Currently, options include the use of the endoscopic stapler, handheld harmonic scalpel, handheld LigaSure (Valleylab, Boulder, CO), the argon-beam coagulator, and the LDS stapler. Operator experience will dictate which device is most suitable for a particular patient or procedure.

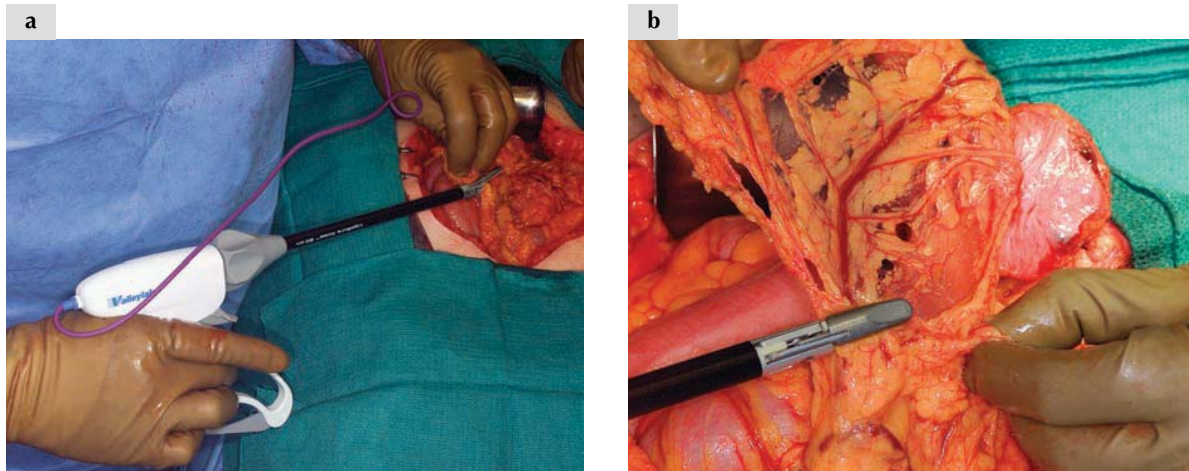

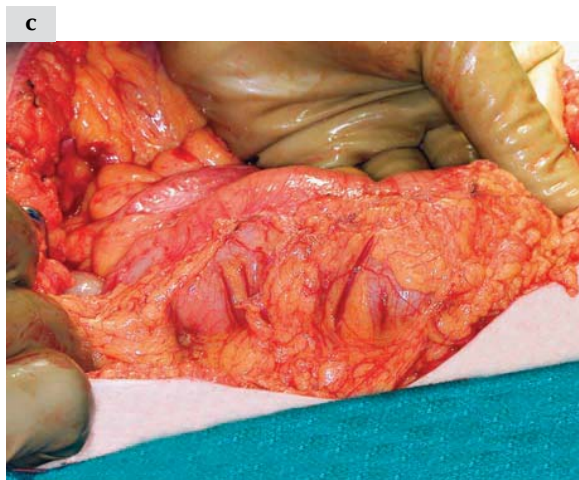

Figure 1.72. LigaSure.

The LigaSure is a device that can coagulate and transect tissue in a rapid manner. The device shown here is the short handheld LigaSure Atlas (a). The jaws are closed by squeezing the handle until it locks. A foot pedal is then depressed to activate the bipolar electrocautery, which effectively seals the tissue and/or vessels up to 7 mm in diameter. The lever just above the handle is then depressed to activate a blade within the device that will transect the cauterized tissue. Squeezing the handle once again then opens the jaws. The gastroepiploic artery, which is the main blood supply to the omentum, can easily be cauterized with the LigaSure (b). Thermal spread is minimal and the resulting resection leaves a hemostatic, uninjured segment of transverse colon (c).

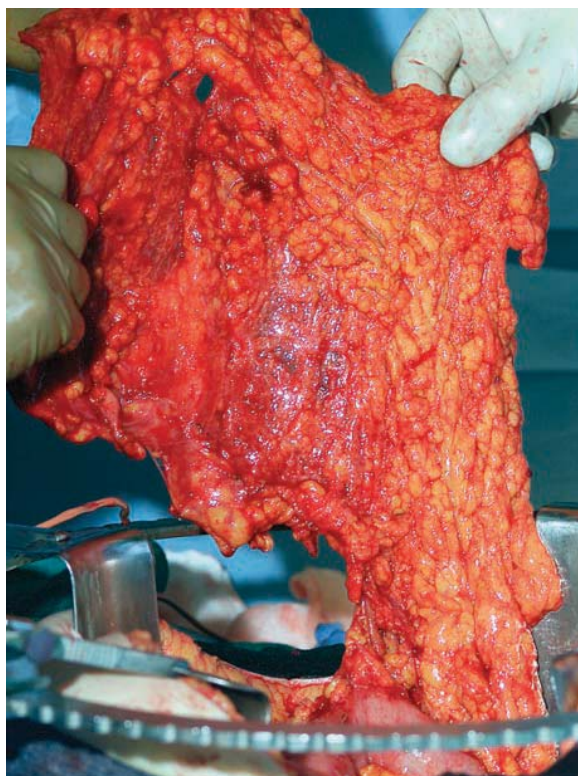

Figure 1.73. Omentectomy specimen.

The entire omentum is displayed. It has been almost completely separated from its surrounding attachments. Once the dissection is finished, it will be sent for routine pathologic evaluation. If clinically suspicious areas are noted during the procedure, the specimen should be sent for immediate intraoperative frozen section if the findings would alter the remainder of the operation.

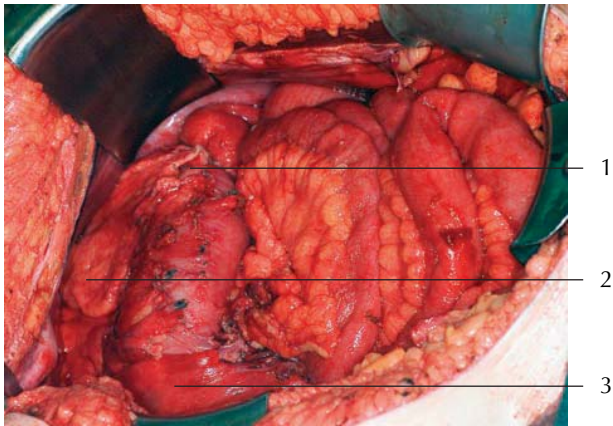

Figure 1.74. Transverse colon.

The entire infracolic omentum has been removed and the transverse colon can be seen cleared from hepatic to splenic flexure.

- 1 – Splenic flexure
- 2 – Supracolic omentum
- 3 – Hepatic flexure

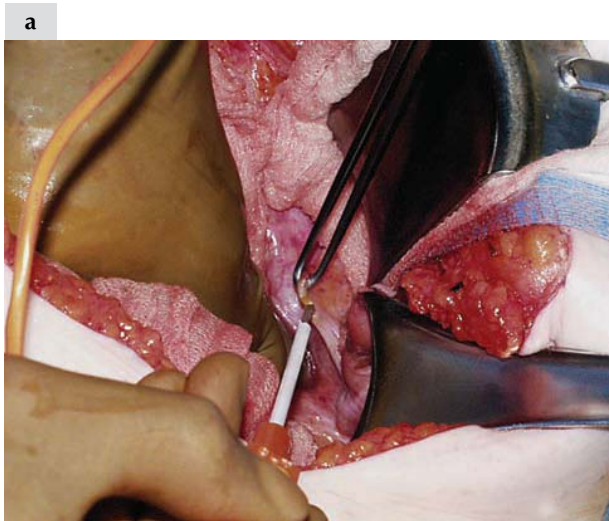

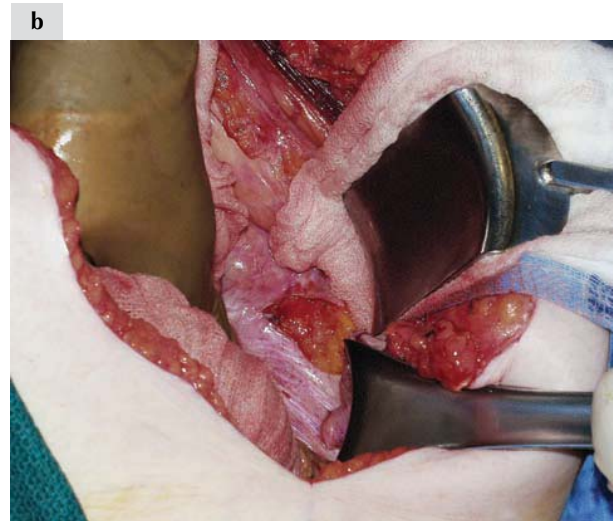

Figure 1.75a,b. Random biopsies.

If disease is not found outside of the pelvis at laparotomy, random biopsies are taken in search of microscopic disease. At least eight sites within the abdomen and pelvis should be sampled. These include the diaphragm bilaterally, the paracolic gutters bilaterally, the right pelvis, the left pelvis, the anterior cul-de-sac, and the posterior cul-de-sac. Any suspicious areas should also be biopsied. The biopsy specimens should be 2–3 cm in diameter to provide an adequate specimen for pathologic analysis. Shown is a biopsy from the right paracolic gutter.

Appendectomy



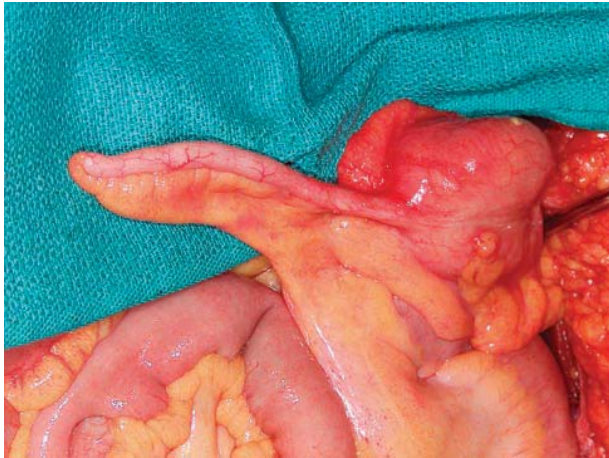

Figure 1.76. Appendix.

The appendix may be removed at the time of staging laparotomy for a variety of reasons. An inflamed, erythematous, or suppurative appendix should be removed. If it is thought to be involved with tumor it should be removed as well. Importantly, an appendectomy should be performed whenever a mucinous ovarian neoplasm is diagnosed or suspected. All too frequently, mucinous ovarian tumors, particularly borderline tumors, are thought to be primarily from the ovary when in fact they are metastases from primary appendiceal tumors or other gastrointestinal tumors.



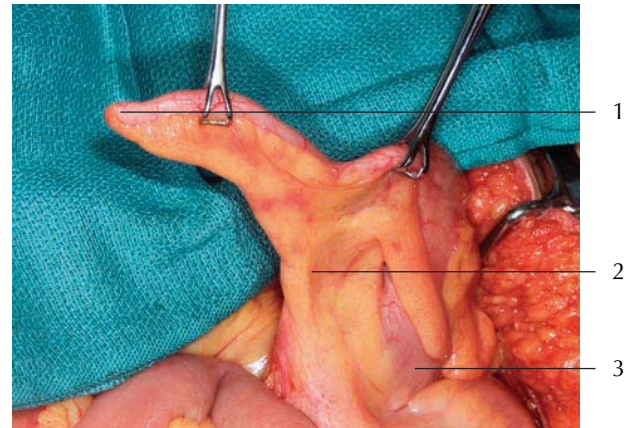

- 1 – Appendix
- 2 – Appendiceal mesentery
- 3 – Cecum

Figure 1.77. Traction.

One or two Babcock clamps are placed on the appendix to provide traction and mobility throughout the procedure. These particular clamps are useful since they are atraumatic when used in the manner demonstrated.



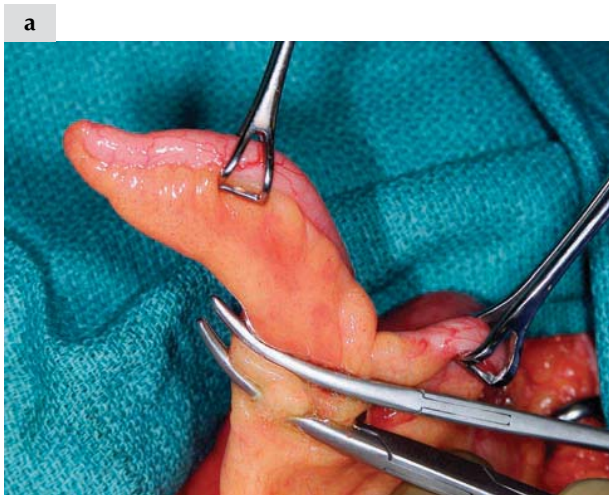

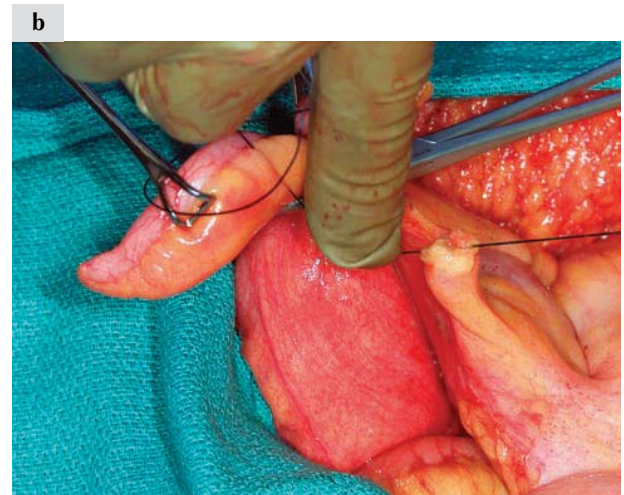

Figure 1.78a,b. Appendiceal mesentery.

The mesentery of the appendix contains small branches of the appendiceal artery. It should be doubly clamped, transected, and suture ligated. By initially transecting the mesentery of the appendix, mobility will be gained, which will be useful during the later steps of the procedure.

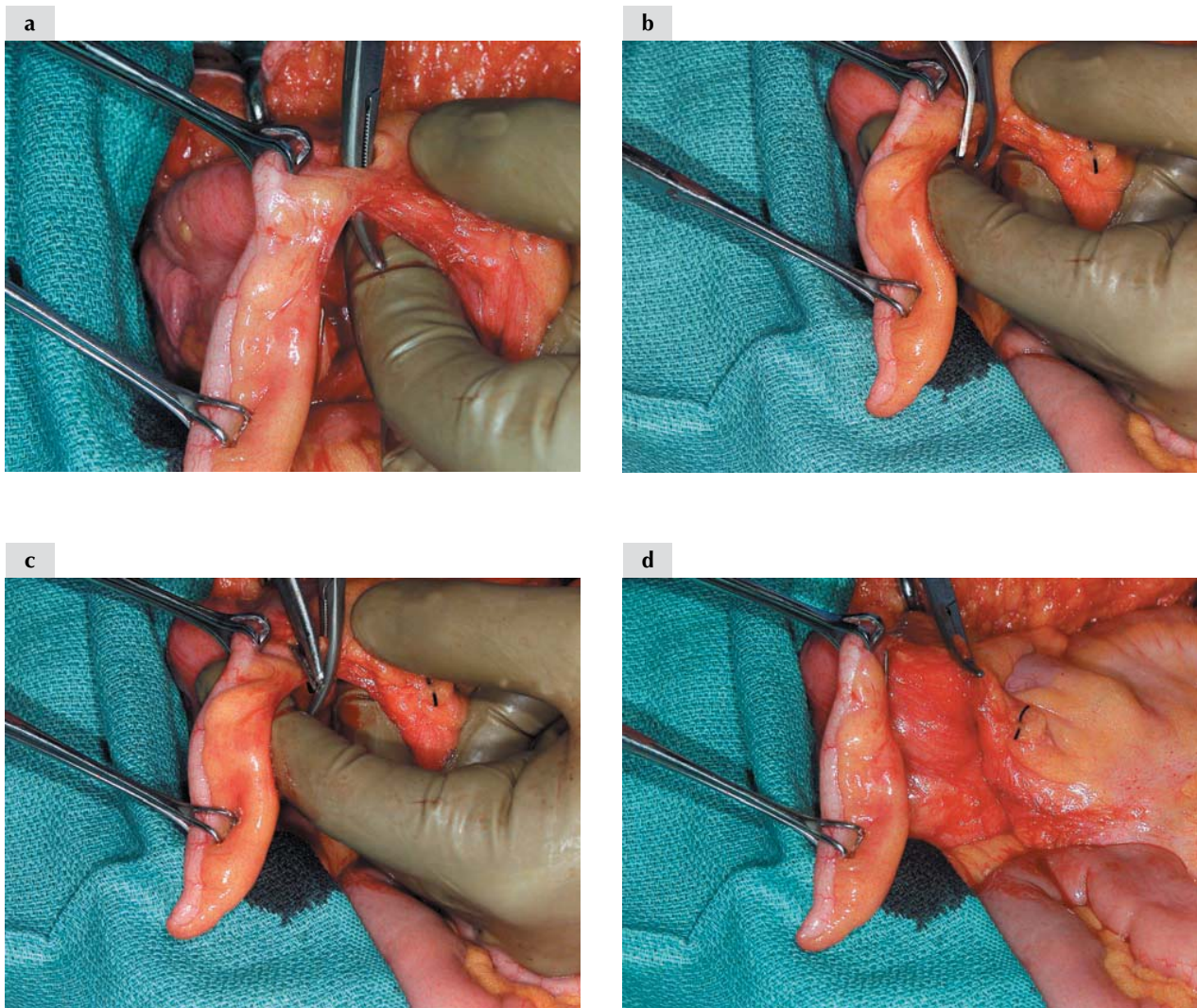

Figure 1.79. Appendiceal artery.

The main blood supply to the appendix is the appendiceal artery. The appendiceal artery usually enters the mesentery of the appendix near its base. As mentioned, small branches travel through the mesentery of the appendix. The appendiceal artery is isolated with blunt dissection using the tip of a fine clamp (**a**). It is then clamped and transected (**b, c**). A hemostatic clip may be placed on the distal side since it will be removed with the specimen. The proximal end is securely ligated with a permanent or delayed absorbable suture (**d**).

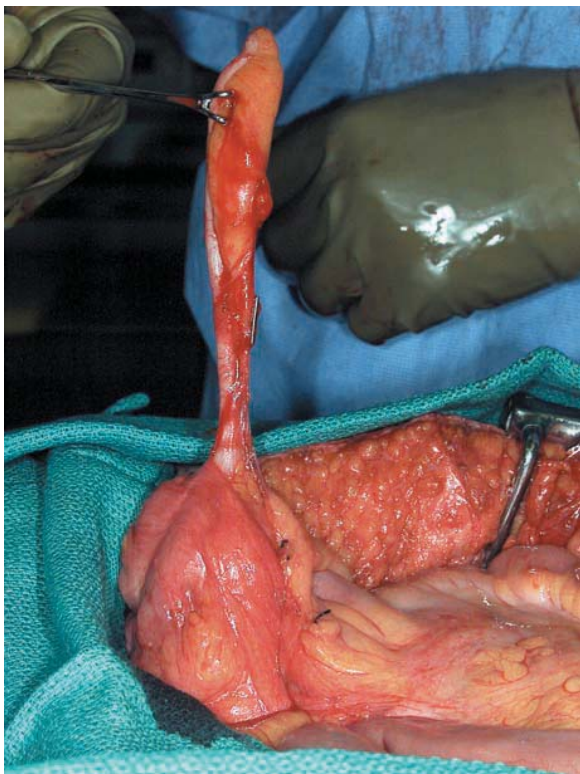

Figure 1.80. Specimen.

Once the mesentery and artery have been dissected free from the appendix itself and securely ligated, the specimen is ready for removal. It is elevated perpendicular to the cecum in order to determine the level at which it should be transected.



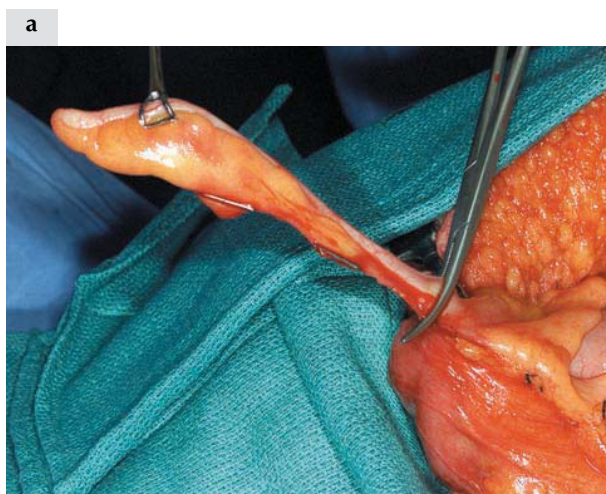

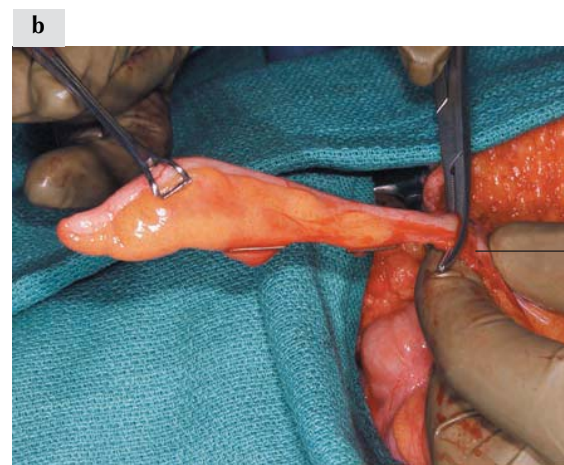

1 – Crushed appendiceal base

Figure 1.81. Crushing the base.

The base of the appendix is clamped with a Halsted clamp or similar (a). Care should be taken to excise the appendix in its entirety while not compromising the cecum. If too much appendix is left attached to the cecum, not only will this portion be unavailable for pathologic evaluation but also it could be the site of future inflammation. Once the base of the appendix is crushed, the clamp is moved upwards several millimeters (b).

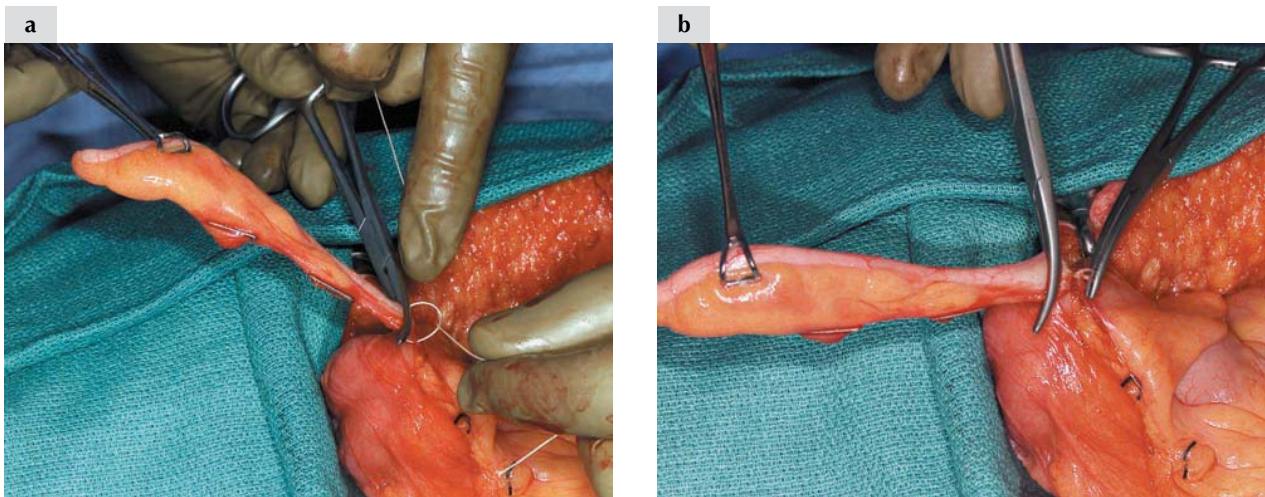

Figure 1.82. Ligating the appendix.

The appendix is ligated with a permanent or delayed absorbable suture tie. The tie is placed around the base of the appendix at the site where it was previously crushed (**a**). Once the suture is cut, a small clamp is placed on the end of the suture (**b**). This will be used to bury the appendiceal stump.

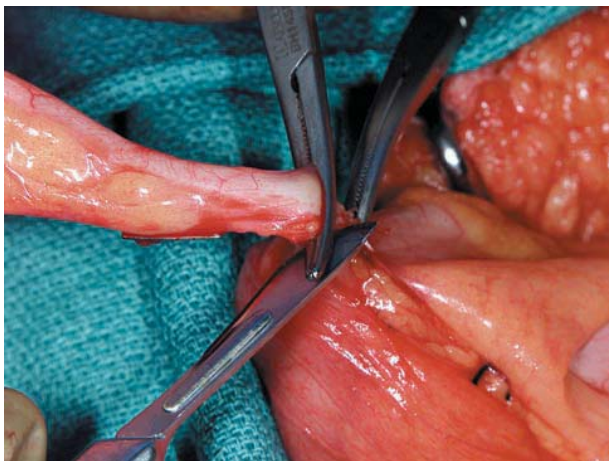

Figure 1.83. Transecting the appendix.

A small space is now present between the ligated base of the appendix and the small clamp that remains on the appendix. A scalpel is used to transect the appendix just **below** the clamp. The clamp will prevent spillage from the specimen and the tie secures the cecum.



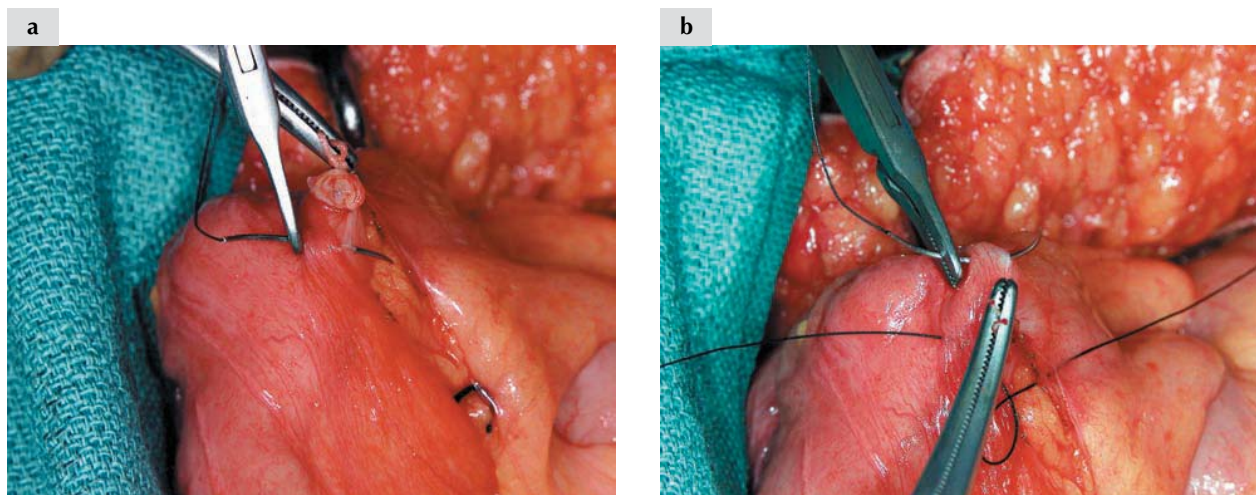

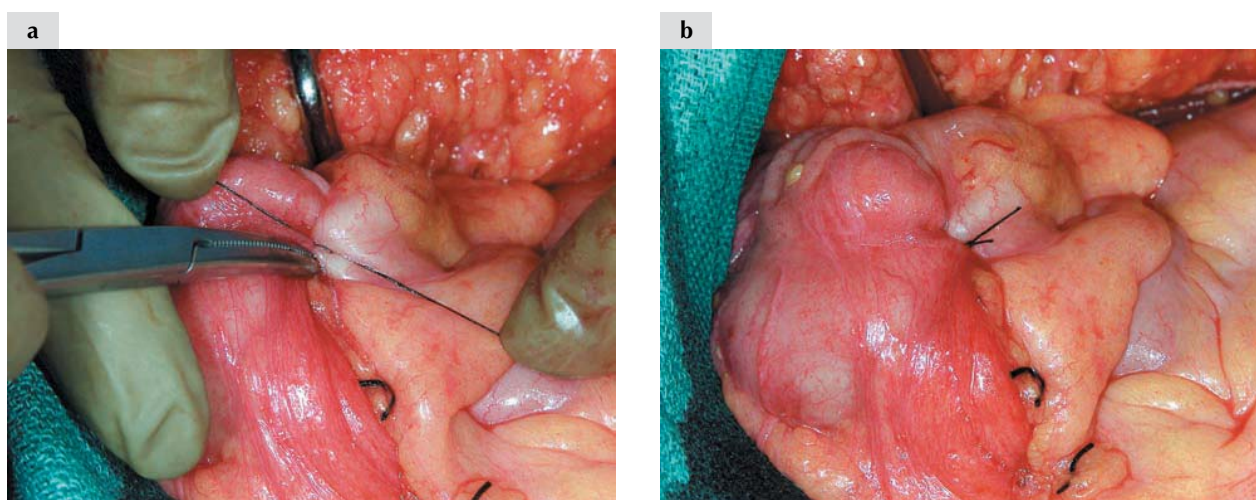

2 Radical abdominal hysterectomy

Mario M Leitao Jr and Carol L Brown

Radical abdominal hysterectomy has been the standard of care for surgical management of early-stage cervical carcinoma since its development and refinement in the late 1800s and early 1900s.¹ It is a procedure that was initially fraught with significant morbidity and mortality. However, developments in the use of antibiotics, surgical techniques, anesthesia, and pre- and postoperative care have significantly reduced the morbidity and mortality associated with this procedure.^{1–3}

The most common indication for radical hysterectomy is early-stage [International Federation of Gynecology and Obstetrics (FIGO) Stages IA2–IIA] invasive cervical carcinoma. Radical hysterectomy is also indicated in patients with Stage IA1 invasive cervical cancers that have lymph–vascular invasion. Further indications include selected cases of early-stage (FIGO Stages I and II) invasive vaginal cancer limited to the upper third of the vagina, selected cases of endometrial cancer with gross cervical involvement (FIGO Stage II), and selected cases of persistent or recurrent cervical cancers, which after radiotherapy are limited to the cervix or proximal vaginal fornix.^{1,4,5} Radiotherapy has always been considered equivalent to surgery for the definitive treatment of early-stage cervical carcinoma. However, the combination of radical surgery and radiotherapy is associated with significant morbidity.³ Surgery offers the possibility of primary tumor removal, a shorter treatment time, more limited tissue injury, a specimen for pathologic evaluation from which to tailor adjuvant treatments, the potential to preserve ovarian function, and, in certain cases, the potential to maintain reproductive function (see Chapter 12).^{1,2,5} Patients with Stages IIB–IVA are best treated with concurrent chemoradiation.^{6–8} Recent reports have also suggested that patients with Stage IB2 and IIA cervical carcinoma benefit most from chemoradiation;⁹ however, this approach has never been directly compared to radical hysterectomy followed by appropriate adjuvant therapies.

In 1974, Piver et al described five classes, or types, of hysterectomy (Table 2.1).¹⁰ The Class III hysterectomy, or radical hysterectomy, is the most commonly performed, although some authors feel that a Class II hysterectomy, or modified radical hysterectomy, is as effective.¹¹ The main difference between these two types of hysterectomy is the amount of parametrial tissue taken along with the hysterectomy specimen and the degree of ureteral dissection. The choice of abdominal incision is based on the patient habitus and desire for cosmesis. Low transverse incisions (Maylard, Cherney, or Pfannenstiel) may provide sufficient exposure in certain cases.^{1,12} Abdominopelvic washings are not needed since they provide little information in the setting of cervical carcinoma.¹³ Upon opening the abdomen, the paraaortic nodal region is inspected and palpated. Gross paraaortic nodal disease usually requires abandonment of the procedure, although some benefit to complete resection of grossly involved nodes has been reported.¹⁴ Involved pelvic nodes are not an absolute contraindication to the procedure if they can be completely resected. The two most crucial initial steps of the procedure are the development of the pelvic spaces and mobilization of the bladder. Opening the pelvic spaces permits inspection and palpation of the parametria. Mobilization of the bladder confirms that disease has not penetrated anteriorly through the cervix and that an adequate parametrial and vaginal resection should be possible. Unresectable parametrial disease or inability to sufficiently mobilize the bladder is an indication to abandon the procedure.

Radical hysterectomy involves removal of the uterus, cervix, and upper one-third to one-half of the vagina along with the parametrial tissue. The uterine artery is divided at its origin from the anterior division of the internal iliac artery, and the ureter is completely unroofed to its insertion into the bladder allowing for resection of the entire parametrial tissue. Resection of the uterosacral ligaments near their distal-most attachments is also performed. Removal

Table 2.1 Five classes of hysterectomy.¹⁰

Type	Name	Vagina	Bladder	Ureter	Uterine artery	Parametria	Uterosacral ligament
I	Extrascial	Minimal tissue removed	Partially mobilized	Not mobilized	Ligated at uterus	Resected at uterus	Transected at uterus
II	Modified radical	Upper 1–2 cm removed	Partially mobilized	Unroofed in parametrial tunnel	Ligated medial to ureter	Resected medial to ureter	Transected at midpoint of ligament
III	Radical	Upper 1/3 to 1/2 removed	Completely mobilized	Completely dissected until entry into bladder	Ligated at origin from hypogastric artery	Resected at pelvic sidewall	Transected at distal attachment
IV	Extended radical	Same as Class III	Completely mobilized, but not resected	All periureteral tissue removed	Ligation at origin and ligation of superior vesical artery	Same as Class III	Same as Class III
V	Partial exenteration	Same as Class III	Portion of bladder resected	Distal ureter removed	Same as Class IV	Same as Class III	Same as Class III

of uninvolved ovaries is not a required part of the procedure and should be performed based upon independent considerations. If adjuvant radiation therapy is anticipated, the ovaries can be transposed above the iliac crests to help reduce the risk of radiation-induced menopause. This procedure is typically accompanied by a bilateral pelvic lymphadenectomy, which may be performed before or after the hysterectomy. The pelvic lymph nodes should be closely examined to determine resectability. Unresectable lymph nodes would lead to abandoning the radical hysterectomy. Although some practitioners place pelvic drains at the conclusion of the procedure, a recently published, prospective, randomized trial from the EORTC-GCG comparing the use of drains versus no drains after radical hysterectomy demonstrated no difference in incidence of postoperative lymphocyst formation or complications between the two study arms.¹⁵ For the few patients who require prolonged bladder catheterization after radical hysterectomy, intermittent self-catheterization or placement of a suprapubic catheter can be performed. The abdomen is closed in a fashion appropriate to the chosen type of incision.

The extent of dissection associated with a Class III radical hysterectomy results in greater morbidity as compared to a Class II hysterectomy. The most common morbidities include bladder and rectal dysfunction, vesicovaginal fistulae, ureteral obstruction, hemorrhage, infection, and nerve injury. Improvements in antibiotics and surgical technique have greatly reduced the incidence of these complications.

New surgical approaches are emerging that may become acceptable alternatives to the radical abdominal hysterectomy in select patients. Among these are the radical vaginal hysterectomy (Schauta–Amreich) and the laparoscopic radical hysterectomy, both described in other sections of this text. Also, radical vaginal trachelectomy can offer the potential to preserve fertility in very select groups of patients.¹⁶ The use of robotic technology may improve the surgeon's ability to perform a radical hysterectomy using minimally invasive techniques. Nonetheless, abdominal radical hysterectomy remains the current gold standard to which all other techniques should be compared.

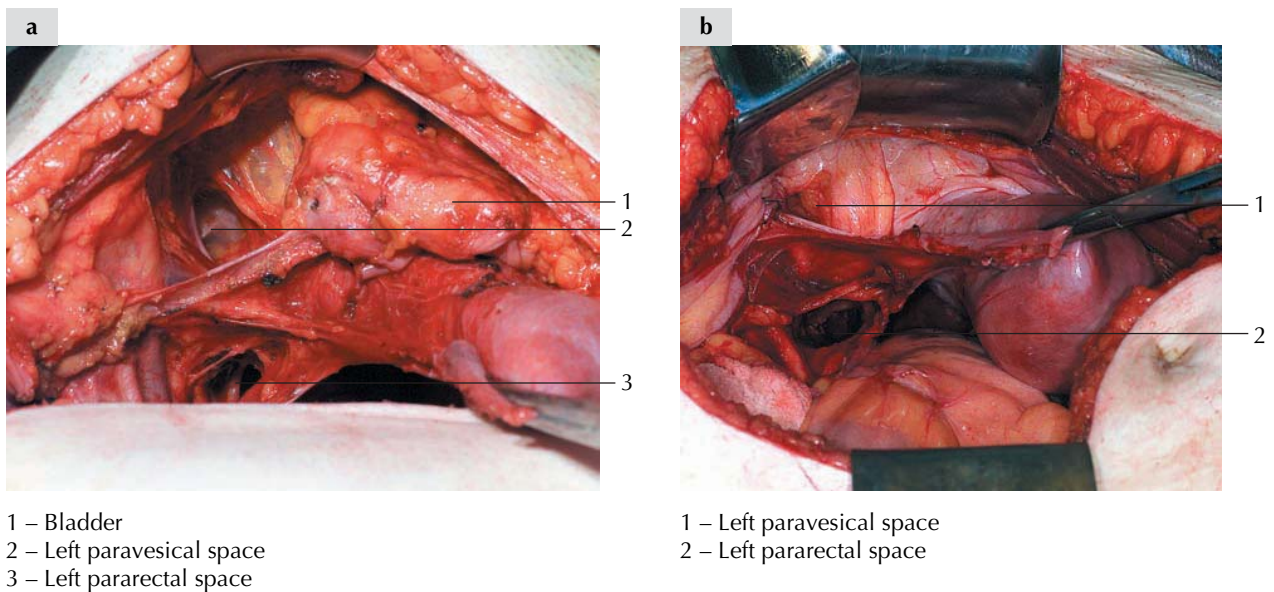

Figure 2.1. Entering retroperitoneal spaces.

The procedure begins by opening the pelvic spaces. The round ligament is grasped, ligated, and divided close to the pelvic sidewall. The peritoneum is incised exposing the retroperitoneal spaces. At this time, a salpingo-oophorectomy may be performed if indicated. The paravesical and pararectal spaces are then developed.

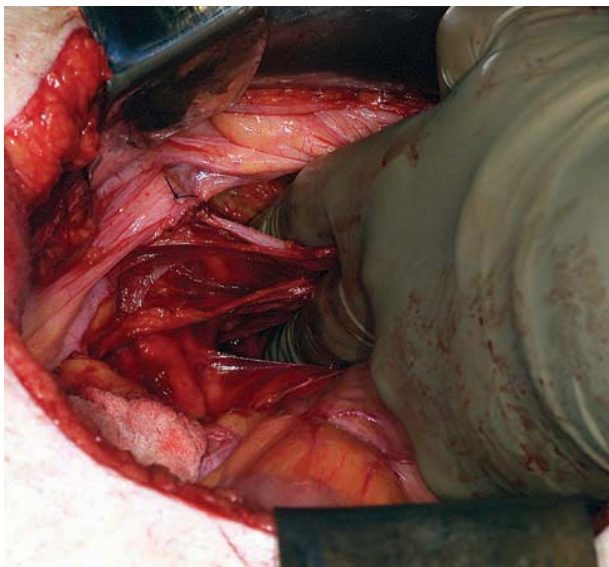

Figure 2.2. Developing paravesical and pararectal spaces.

The paravesical and pararectal spaces are developed with blunt dissection using a finger, scissors, or clamp. Here, the surgeon's gloved fingers are within the paravesical space anteriorly and the pararectal space posteriorly. This permits palpation of the parametrium, which lies between the surgeon's fingers, in order to assess for possible tumor involvement.

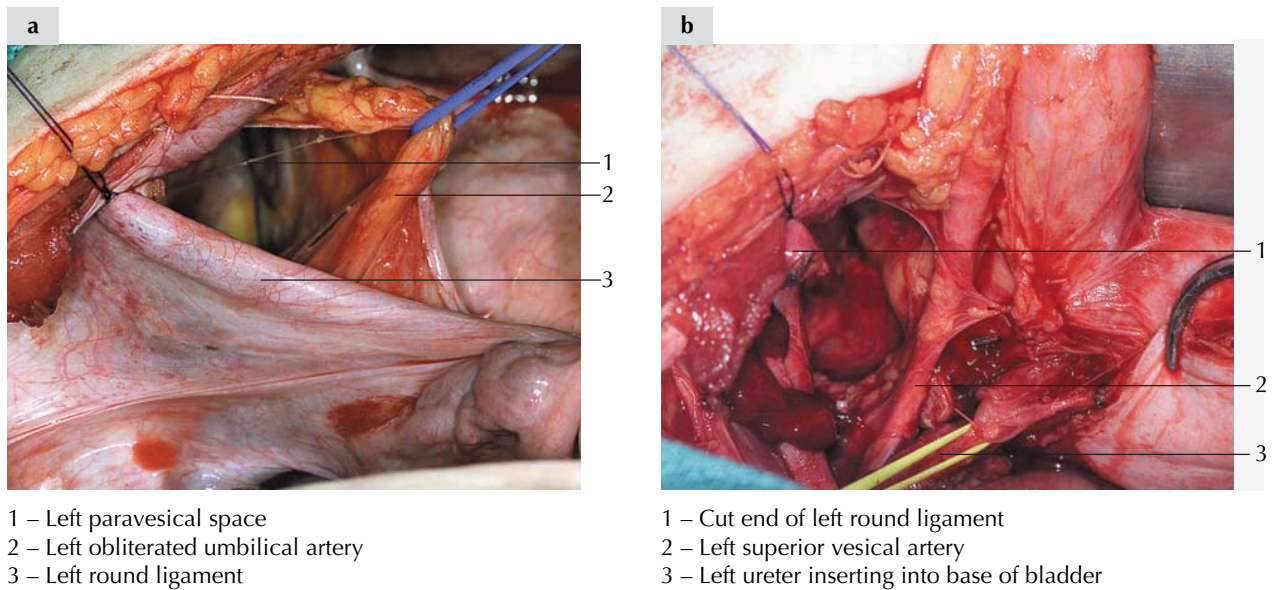

Figure 2.3. Paravesical space.

Alternatively, the paravesical space can be developed prior to transection of the round ligament. Here, the left round ligament is ligated close to the pelvic sidewall but not yet transected. The paravesical space is entered and developed bluntly anterior to the round ligament. (a) The boundaries of the paravesical space are the bladder and obliterated umbilical artery medially (blue vessel loop), the ventral aspect of the cardinal ligament posteriorly, the obturator fossa and muscle inferiorly, and the external iliac vessels laterally. (b) Visualization of the base of the left paravesical space after extensive dissection.

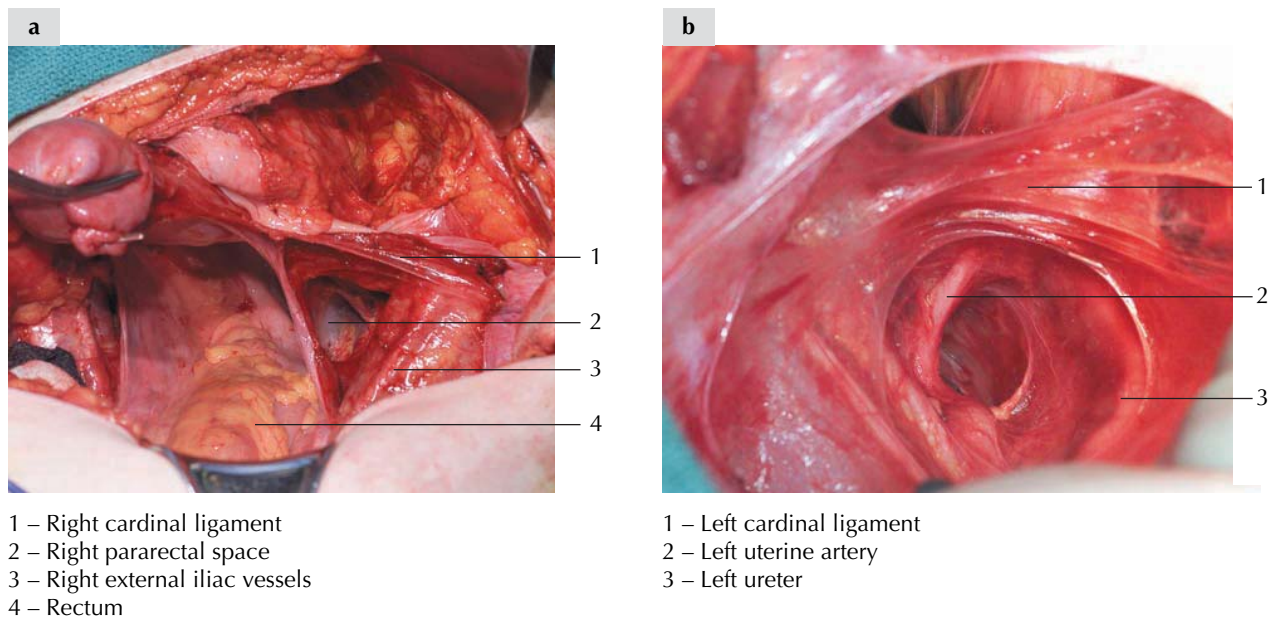

Figure 2.4. Pararectal space.

The pararectal space is bounded medially by the rectum and ureter, ventrally by the sacrum, laterally by the pelvic sidewall and internal iliac vessels, and anteriorly by the cardinal ligament. (a) Right pararectal space after blunt dissection; (b) left pararectal space with the uterine artery arising from the anterior division of the internal iliac artery and the ureter, which has not yet been completely unroofed.

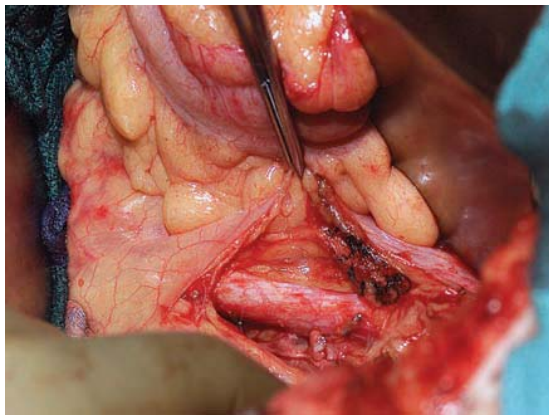

Figure 2.5. Pelvic lymphadenectomy.

The pelvic lymphadenectomy may be performed before or after the radical hysterectomy (this part of the procedure is described in more detail in Chapter 1). The pelvic lymphadenectomy begins by incising the peritoneum overlying the external iliac artery. It proceeds with complete removal of all visible lymphatic tissue. This is considered a diagnostic and therapeutic procedure.



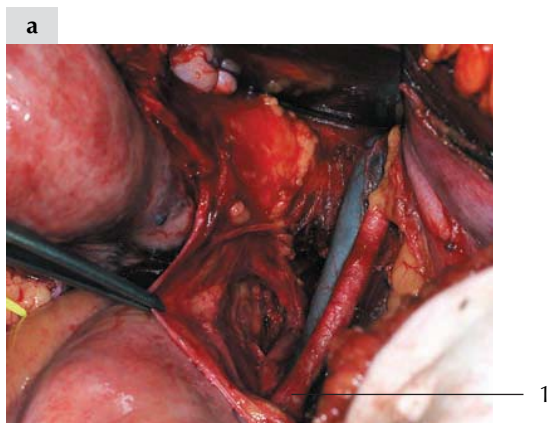

1 – Right common iliac artery bifurcation



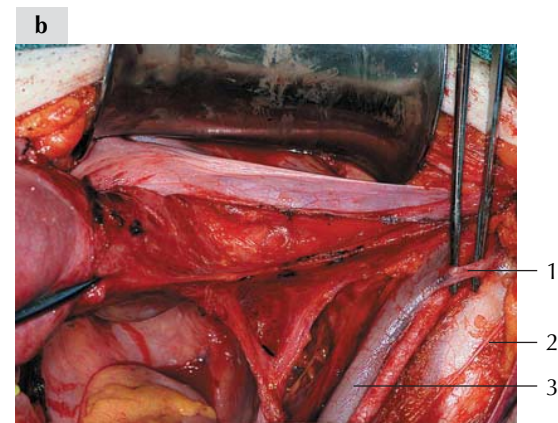

1 – Right deep circumflex iliac vein
2 – Right genitofemoral nerve
3 – Right external iliac vein



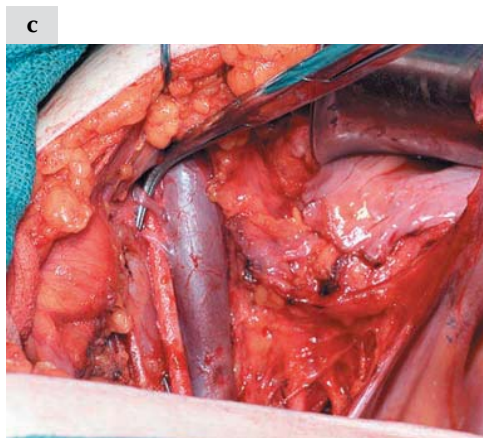

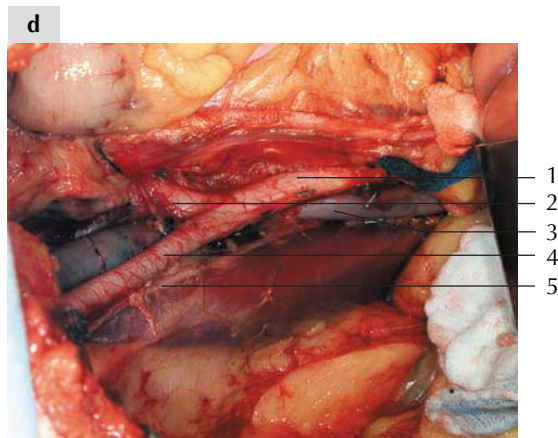

1 – Left common iliac artery
2 – Left internal iliac artery
3 – Left inferior vena cava
4 – Left external iliac artery
5 – Left genitofemoral nerve

Figure 2.6. Extent of dissection.

The lymphadenectomy begins proximally at the common iliac artery and proceeds distally until the deep circumflex iliac vein crosses over (or under in certain cases) the external iliac artery. (a) Bifurcation of the right common iliac artery into the external and internal (hypogastric) arteries is demonstrated. (b) Distal extent of the dissection, where the right external iliac vein gives off the deep circumflex iliac vein that crosses over the right external iliac artery. (c) The left deep circumflex iliac vein is seen crossing over the left external iliac artery. All visible lymphatic tissue surrounding these vessels has been removed. Care is taken to preserve the genitofemoral nerve, which runs in close proximity to the lateral aspect of the external iliac artery. (d) The proximal extent of dissection: here, the dissection is carried up to the top of the left common iliac artery. Care should be taken during any lymphadenectomy, as many patients may have vascular anomalies. This particular patient had the unusual anomaly of a duplicated inferior vena cava. Thus, the left inferior vena cava is seen lateral to the aortic bifurcation.



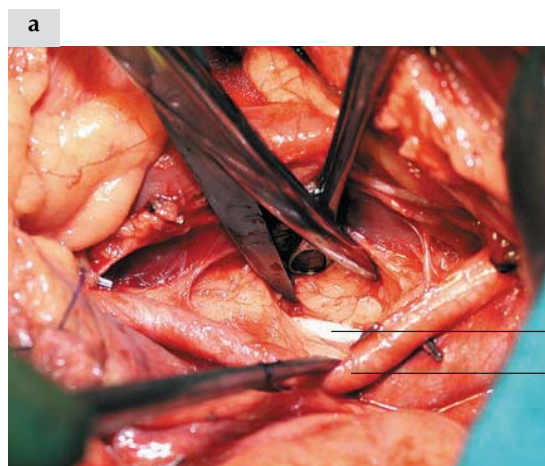

- 1 – Right obturator nerve
- 2 – Right external iliac artery



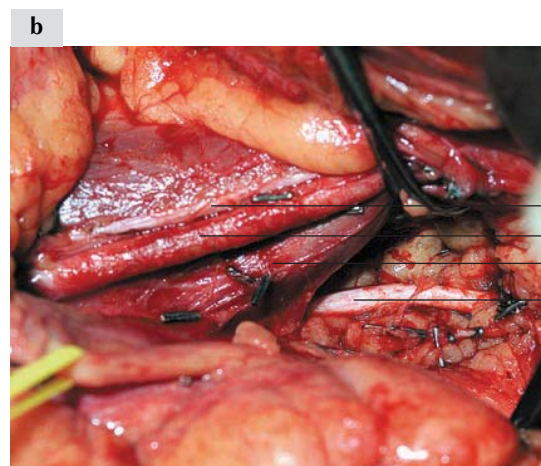

- 1 – Left genitofemoral nerve
- 2 – Left external iliac artery
- 3 – Left external iliac vein
- 4 – Left obturator nerve



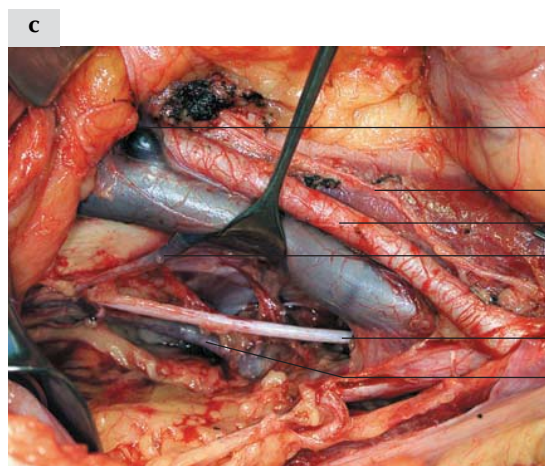

- 1 – Right deep circumflex iliac vein
- 2 – Right genitofemoral nerve
- 3 – Right external iliac artery
- 4 – Anastomotic pelvic vein
- 5 – Right obturator nerve
- 6 – Right obturator vein



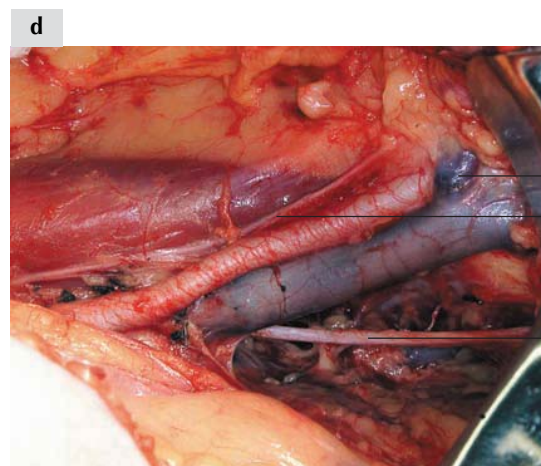

- 1 – Left deep circumflex iliac vein
- 2 – Left genitofemoral nerve
- 3 – Left obturator nerve

Figure 2.7. Obturator lymphadenectomy.

The obturator space can be entered laterally or medially to the external iliac vessels. (a) The right obturator nerve is identified laterally to the right external iliac artery, which is being retracted medially. Care should be taken to always locate the obturator nerve prior to excising any obturator lymph nodes. Transection of the obturator nerve will lead to some sensory loss of the upper medial aspect of the thigh and difficulty adducting the leg, which is often first noted while getting into bed or into a car. (b) The obturator nerve is now seen laterally to the external iliac artery, and some obturator lymph nodes have been removed: further dissection will remove additional lymphatic tissue. Typically, all lymphatic tissue is removed superiorly to the obturator nerve, although many practitioners will clean out the entire obturator fossa, removing all visible nodal tissue and exposing the obturator internus muscle. The right (c) and left (d) obturator fossae are shown after removal of all lymph-node-bearing tissue. Both the obturator vein and the anastomotic pelvic vein can be seen in the right obturator dissection.

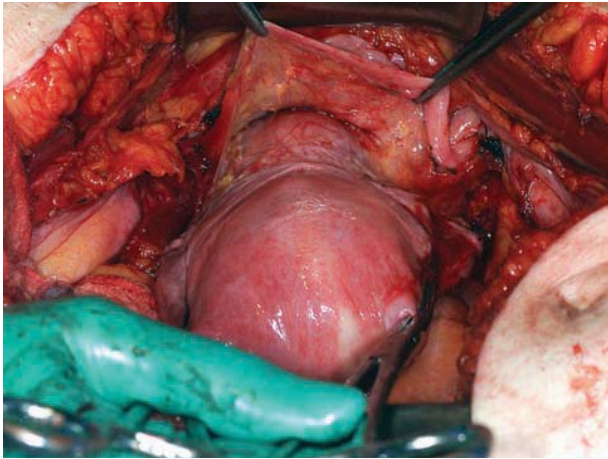

Figure 2.8. Bladder dissection.

After developing the pelvic spaces and transecting the round ligament, the vesicouterine peritoneum is incised in order to mobilize the bladder off of the uterus, cervix, and upper vagina. This dissection can be accomplished sharply with either scissors or electrocautery. Blunt dissection with sponges should be avoided as this may increase the risk of vesicovaginal fistulae. The dissection is carried down so as to incorporate the upper 1–2 cm of the vagina. Dissection of this space also allows for assessment of possible tumor extension anteriorly. Here, the vesicouterine peritoneum is elevated and the bladder, with associated adipose tissue, has been dissected from the uterus, cervix, and vagina.



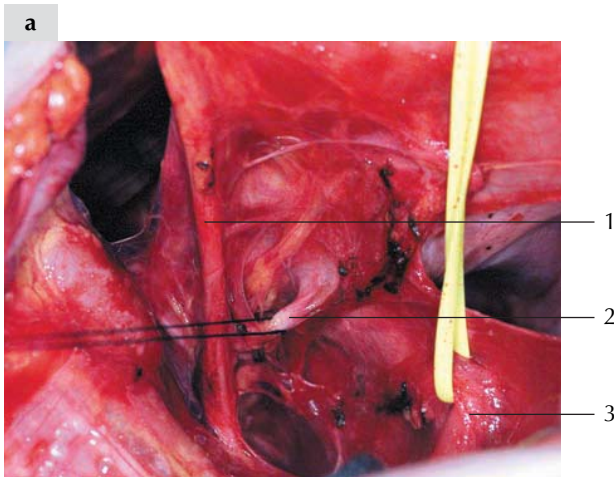

- 1 – Left superior vesical artery
- 2 – Left uterine artery
- 3 – Left ureter



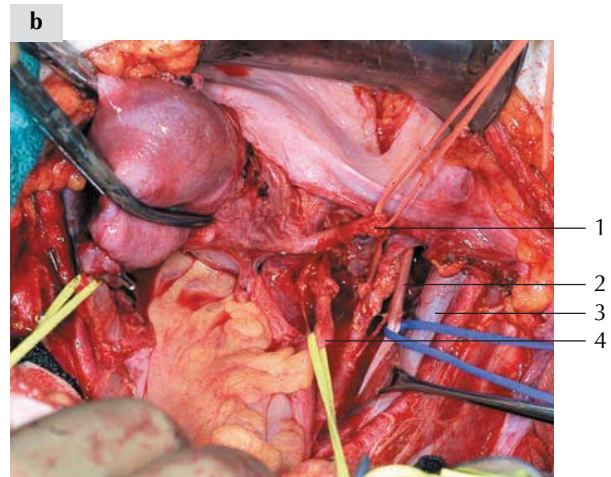

- 1 – Right uterine artery
- 2 – Right obturator nerve
- 3 – Right external iliac vessels
- 4 – Right ureter

Figure 2.9. Uterine artery.

The uterine artery is dissected to its origin from the anterior division of the internal iliac artery. Although the uterine artery arises independently from the anterior division of the internal iliac artery in the majority of cases, anomalous origins may be seen. The uterine artery may arise from the internal iliac artery prior to its division or it may have common origins with the inferior vesical, middle rectal, internal pudendal, or vaginal arteries. It is important to note that the ureter courses inferior to the uterine artery in close proximity. (a) The left uterine artery, with a suture around it, is skeletonized to its origin. The ureter is illustrated by a yellow vessel loop and can be clearly seen heading beneath the uterine artery. (b) The right uterine artery (red vessel loop) has been further dissected to show its course toward the lateral aspect of the uterus. The ureter (yellow vessel loop) is again seen traveling directly underneath the artery. The lymphadenectomy has been completed and the obturator nerve (blue vessel loop) is seen in this image medially to the external iliac vessels and laterally to the internal iliac artery.

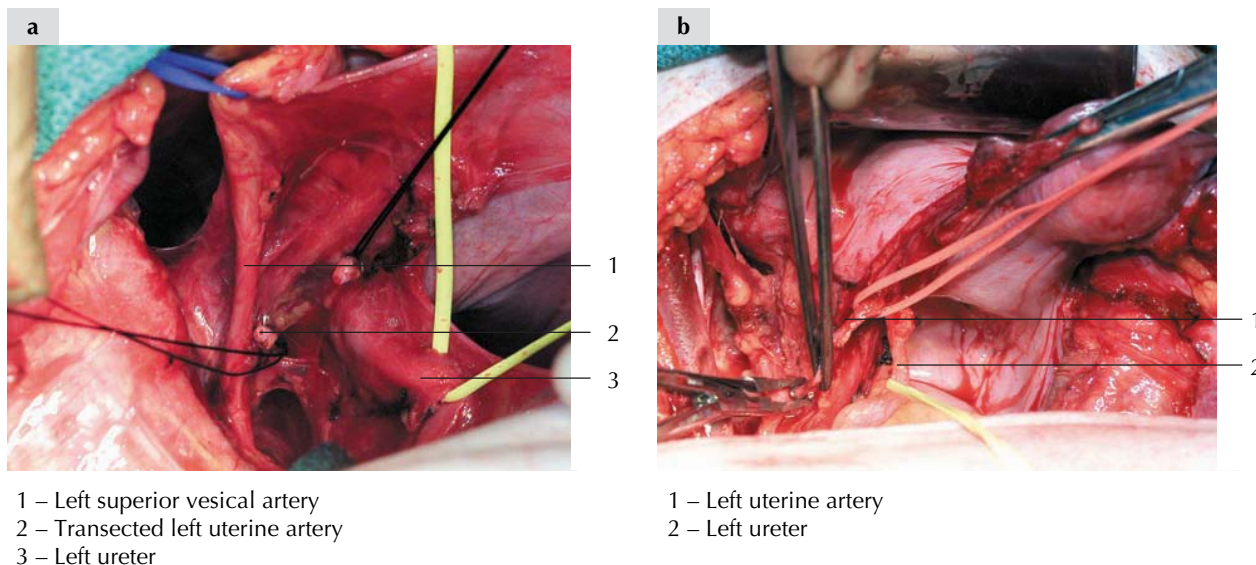

Figure 2.10. Uterine artery divided.

(a) The left uterine artery is divided at its origin from the internal iliac artery with 3-0 silk sutures. In a simple hysterectomy, the artery would be taken at its insertion into the uterus instead of at its origin. Division of the uterine artery at its origin will allow the parametrium to be completely dissected. The uterine artery may be ligated by a variety of techniques including sutures, clamps, hemoclips, stapling devices, or bipolar coagulators. The ureter (yellow vessel loop) is again seen in its normal anatomic location beneath the uterine artery; the superior vesical artery has been identified with a blue vessel loop. (b) The left uterine artery is illustrated by a red vessel loop, and a hemoclip can be seen being applied at the origin from the internal iliac artery. Usually two to three hemoclips are placed proximally and one hemoclip is placed distally. The ureter is again illustrated with a yellow vessel loop.

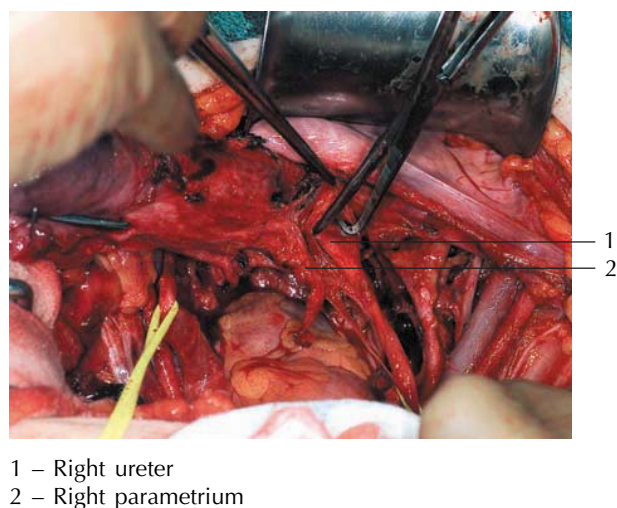

Figure 2.11. Unroofing the ureter.

The ureter is unroofed through the parametrial tunnel to its insertion into the bladder. This is accomplished with blunt and sharp dissection using a right-angled clamp and suture ligatures as needed. Unroofing the ureter allows complete mobilization of the parametrium toward the specimen. The parametrial tissue can be seen attached to the cervix. Care should be taken during this dissection, and small vessels should be ligated with suture ligatures or hemoclips, since significant blood loss can occur during this part of the procedure. Electrocautery should be avoided, since the dissection is in such close proximity to the ureter.

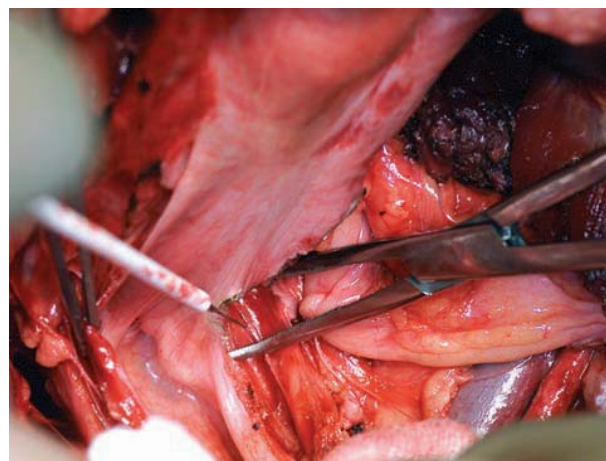

Figure 2.12. Dissection of the rectovaginal space.

The rectovaginal peritoneum is incised with electrocautery, and the rectovaginal space is developed with sharp or blunt dissection. Care should be taken to avoid injury to the rectum. Once the peritoneum is incised, the vagina is separated from the rectum.

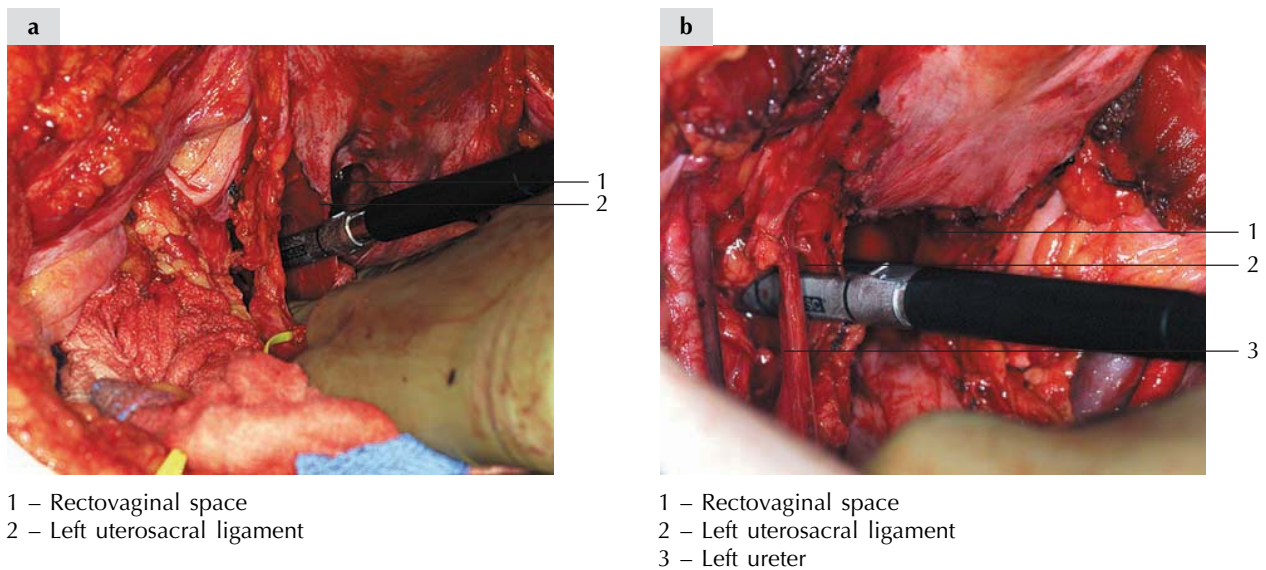

Figure 2.13. Transection of the uterosacral ligaments.

(a) The surgeon's hands are in the developed rectovaginal space, and the rectum is retracted posteriorly toward the sacrum and medially toward the opposite side of the pelvis. The ureter has been mobilized from the medial aspect of the broad ligament and separated from the uterosacral ligament. The uterosacral ligament is seen between the surgeon's fingers with an endoscopic stapler applied. The uterosacral ligament can be transected with stapling devices, clamps, suture ligatures, or cautery. The uterosacral ligaments are transected close to their distal attachments in a Class III hysterectomy. In a Class II hysterectomy, the uterosacral ligaments would be transected more proximally. (b) The rectovaginal space has been further developed and the ureter has been cleaned off to show its relationship to the uterosacral ligament (grasped with the endoscopic stapler).



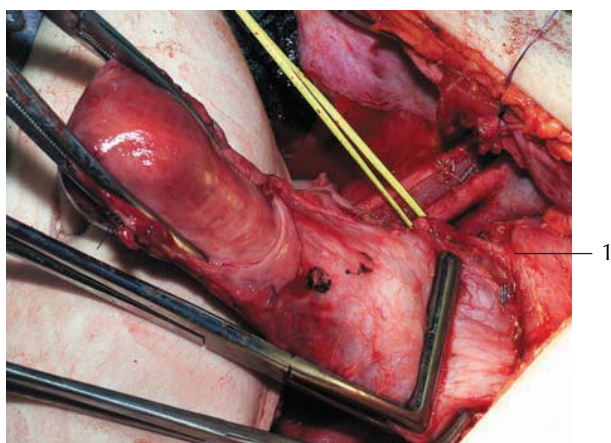

1 – Left ureteral insertion into bladder

Figure 2.14. Dividing the vagina (clamp technique).

After the uterosacral ligaments are transected and the bladder is adequately mobilized off the anterior vagina, the vagina is transected. This is typically accomplished by placing a Wertheim clamp, as shown here, to incorporate the upper 1–2 cm of the vagina and ensure that the tumor is contained with the specimen. Zeppelin clamps or similar are used to secure the vaginal angles. Care should be taken when applying the Wertheim or Zeppelin clamps to avoid clamping, ligating, or transecting the ureter, which lies in close proximity as it enters the bladder. The vagina is then incised with a scalpel, scissors, or electrocautery.

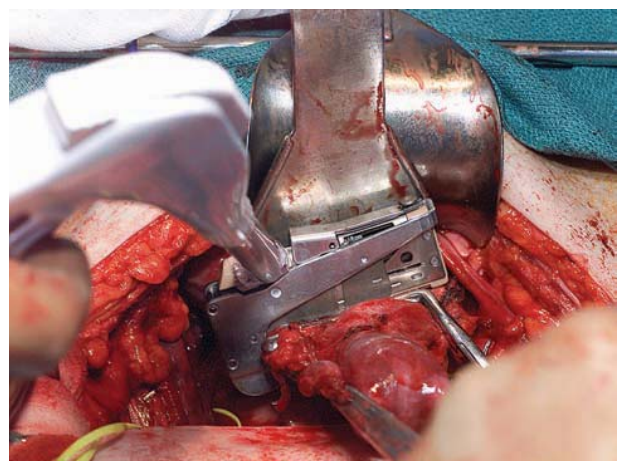

Figure 2.15. Dividing the vagina (stapler technique).

The vagina may also be divided with a thoracoabdominal (TA) stapling device, which divides the vagina and also staples the cut ends with synthetic absorbable staples. The use of stapling devices for transecting the vagina and the uterosacral ligaments can reduce blood loss and operative time.



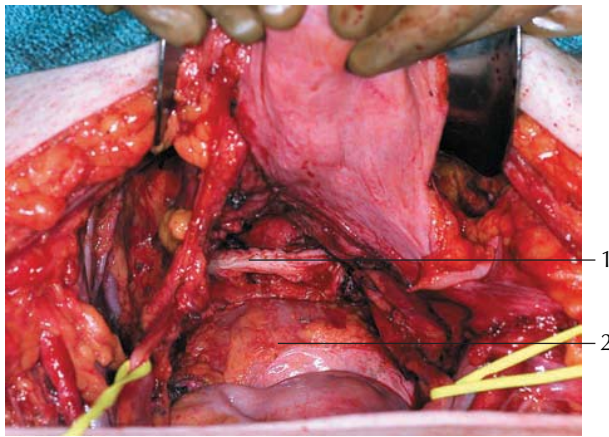

1 – Stapled vaginal cuff
2 – Rectum

Figure 2.16. Pelvis after specimen removal.

The specimen (uterus, cervix, parametria, and upper vagina) has been removed. The ureters (yellow vessel loops) can be seen along their course into the bladder, which is lifted out of the pelvis and retracted anteriorly. The vaginal cuff has been approximated with the thoracoabdominal stapler. If a stapling device is not used, the vaginal cuff is approximated with hemostatic sutures. Hemostasis at all sites should be ensured prior to completion of the procedure. Pelvic drains and closure of the pelvic peritoneum is not required. The abdomen is closed in standard fashion.



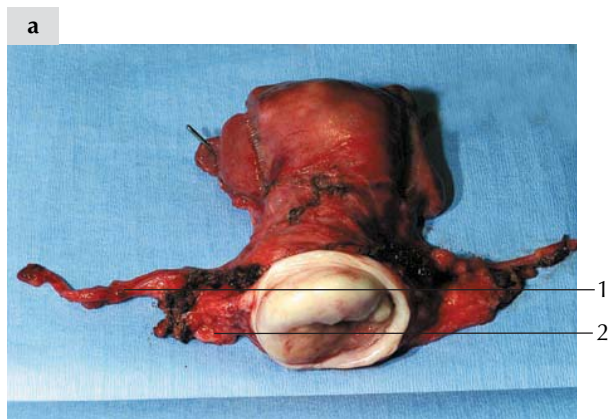

1 – Right uterine artery
2 – Right parametrium

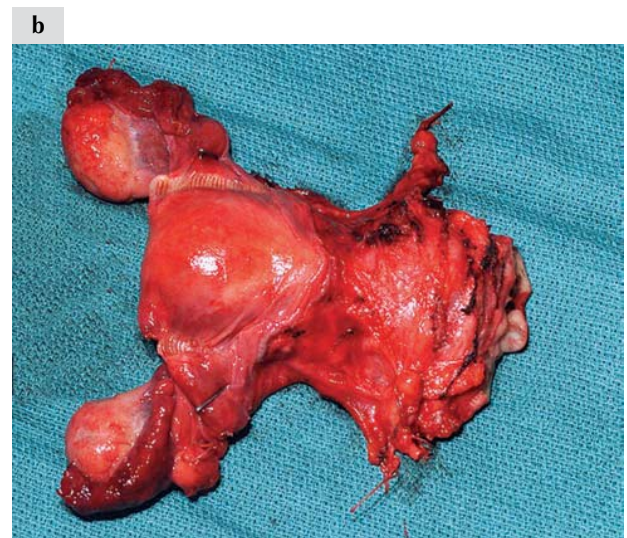

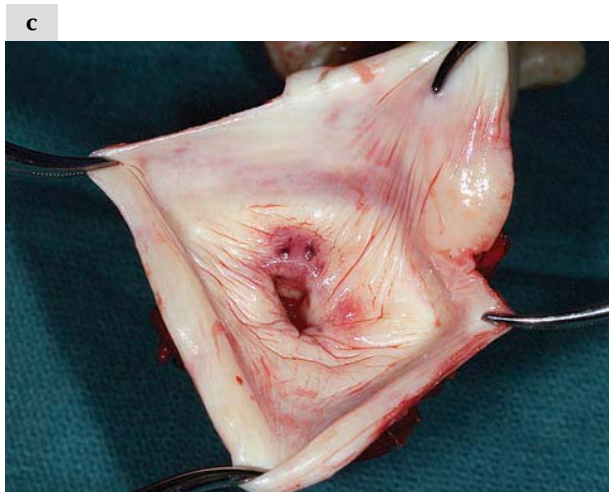

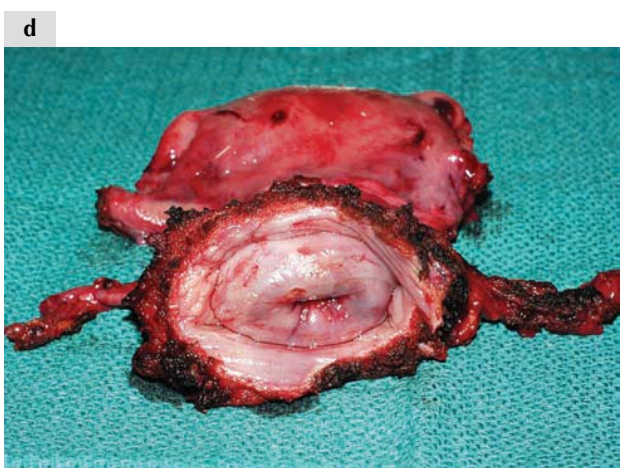

Figure 2.17. Radical hysterectomy.

(a) The entire uterine artery is shown, as well as substantial parametrial tissue; the upper 1–2 cm of the vagina can also be seen; the ovaries were not removed in this case. (b) A specimen is shown with ovaries and tubes attached; adequate parametrial tissue is also seen in this specimen. (c) The vaginal cuff is splayed open to demonstrate adequate margins of resection; the lesion can be seen at the anterior cervicovaginal junction. (d) A specimen with the vaginal cuff transected by electrocautery; sufficient vaginal tissue is obtained and cautery artifact is evident. Were the lesion to be in the upper vagina, the cautery could obscure delineation of surgical margins.

References

1. Abu-Rustum NR, Hoskins WJ. Radical abdominal hysterectomy. *Surg Clin North Am* 2001;52:815–28.
2. Chi DS, Lanciano RM, Kudelka AP. Cervical cancer. In: Pazdur R, Coia LR, Hoskins WJ, Wagman LD (eds). *Cancer management: a multidisciplinary approach*, 5th edn. Melville, NY: PRR, 2001:359–84.
3. Landoni F, Maneo A, Colombo A et al. Randomised study of radical surgery versus radiotherapy for stage Ib–IIa cervical cancer. *Lancet* 1997;350:535–40.
4. Hoskins WJ, Perez CA, Young RC (eds). *Principles and practice of gynecologic oncology*, 3rd edn. Philadelphia: Lippincott, Williams & Wilkins, 2000.
5. Chi DS, Gemignani ML, Curtin JP, Hoskins WJ. Long-term experience in the surgical management of cancer of the uterine cervix. *Semin Surg Oncol* 1999;17:161–7.
6. Rose PG, Bundy BN, Watkins EB et al. Concurrent cisplatin-based radiotherapy and chemotherapy for locally advanced cervical cancer. *N Engl J Med* 1999;340:1144–53.
7. Morris M, Eifel PJ, Lu J et al. Pelvic radiation with concurrent chemotherapy compared with pelvic and paraaortic radiation for high-risk cervical cancer. *N Engl J Med* 1999;340:1137–43.
8. Whitney CW, Sause W, Bundy BN et al. Randomized comparison of fluorouracil plus cisplatin versus hydroxyurea as an adjunct to radiation therapy in stage IIB–IVA carcinoma of the cervix with negative paraaortic lymph nodes: a Gynecologic Oncology Group and Southwest Oncology Group study. *J Clin Oncol* 1999;17:1339–48.
9. Keys HM, Bundy BN, Stehman FB et al. Cisplatin, radiation, and adjuvant hysterectomy for bulky stage IB cervical carcinoma. *N Engl J Med* 1999;340:1154–61.
10. Piver SM, Rutledge F, Smith JP. Five classes of extended hysterectomy for women with cervical cancer. *Obstet Gynecol* 1974;44:265–72.
11. Landoni F, Maneo A, Cormio G et al. Class II versus class III radical hysterectomy in stage IB–IIA cervical cancer: a prospective randomized study. *Gynecol Oncol* 2001;80:3–12.
12. Scribner DR, Kamelle SA, Gould N et al. A retrospective analysis of radical hysterectomies done for cervical cancer: is there a role for the Pfannenstiel incision? *Gynecol Oncol* 2001;81:481–4.
13. Estape R, Angioli R, Wagman F et al. Significance of intraperitoneal cytology in patients undergoing radical hysterectomy. *Gynecol Oncol* 1998;68:169–71.
14. Potish RA, Downey GO, Adcock LL et al. The role of surgical debulking in cancer of the uterine cervix. *Int J Radiat Oncol Biol Phys* 1989;17:979–84.
15. Franchi M, Trimbos JB, Zanaboni F et al. Randomised trial of drains versus no drains following radical hysterectomy and pelvic lymph node dissection: a European Organisation for Research and Treatment of Cancer–Gynaecological Cancer Group (EORTC-GCG) study in 234 patients. *Eur J Cancer* 2007;43:1265–8.
16. Dargent D, Martin X, Sacchetoni A, Mathevet P. Laparoscopic vaginal radical trachelectomy: a treatment to preserve the fertility of cervical carcinoma patients. *Cancer* 2000;88:1877–82.

3 Surgery for carcinoma of the vulva

Mary L Gemignani

Vulvar cancer is relatively rare among the female genital tract cancers. In 2007, an estimated 3490 cases of cancer of the vulva were diagnosed in the USA.¹ The surgical procedures performed for this cancer have changed drastically over the past several decades. Initially, the surgical treatment was an en-bloc removal of the vulva to include bilateral inguofemoral lymphadenectomy. The morbidity associated with this radical approach included wound complications and lymphedema in almost all patients.

Currently, less radical approaches and improvements in perioperative techniques have resulted in fewer complications, without a compromise in outcome. The en-bloc removal of the vulva and inguofemoral nodes has been replaced by lymphadenectomy, performed through separate incisions from those of the radical vulvectomy. Depending on tumor location and size, often this can be accomplished by a partial radical vulvectomy and ipsilateral inguofemoral lymphadenectomy. A midline lesion is treated with bilateral inguofemoral lymphadenectomy.

The majority of the complications still associated with treatment of this disease are a direct consequence of the lymphadenectomy. Investigative work into the use of sentinel node procedures holds promise in this area. The sentinel node concept has been validated in melanoma and breast cancer.^{2,3} The sentinel node is predictive of the status of the regional lymphatic basin.⁴ In breast cancer and melanoma, if the sentinel node is examined and does not demonstrate metastatic disease, a regional lymphadenectomy is not routinely performed. The sentinel node procedure holds promise in the treatment of vulvar carcinoma by reducing the need for a complete lymphadenectomy in all patients.⁵ This could be accomplished without compromising adequate staging and allowing for lymphadenectomy in only those patients with positive nodes.

In this chapter, the anatomical and surgical techniques of radical vulvectomy, skinning vulvectomy, inguofemoral lymphadenectomy, and sentinel node biopsy will be demonstrated.

Radical vulvectomy

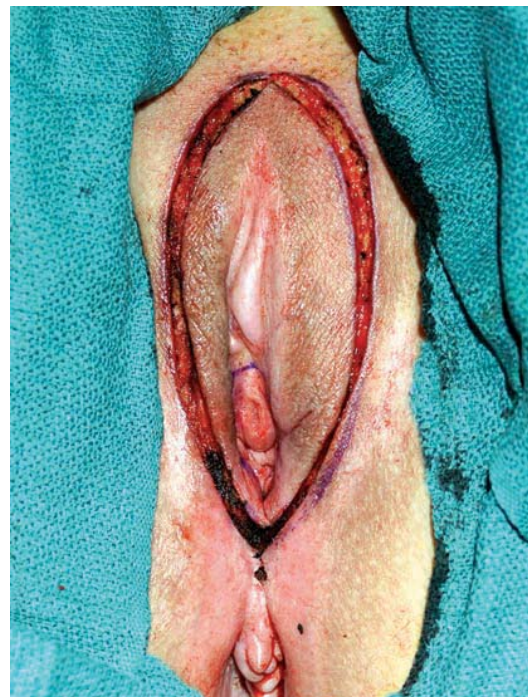

Figure 3.1. Radical vulvectomy incision.

The radical vulvectomy incisions are placed according to the location and size of the primary tumor. The surgeon should attempt to obtain a 2-cm margin of normal tissue around the tumor in all directions. However, a 1-cm margin is reasonable around the urethral meatus, clitoris, and anus: in these areas, this is necessary to preserve the structures and their function.

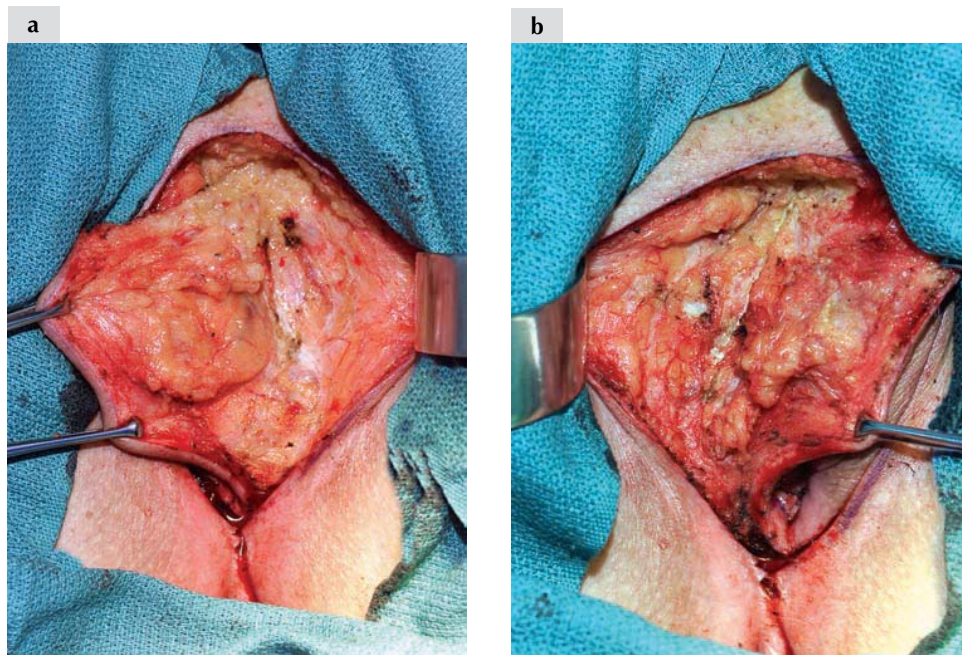

Figure 3.2a,b. Deep fascia of the urogenital diaphragm.

The labiocrural incisions are carried through the fatty tissue bilaterally; extension through the tissue is necessary to the level of the deep fascia of the urogenital diaphragm bilaterally, and this is usually performed with electrocautery. Care should be taken to identify the internal pudendal vessels at about the 4 o'clock and 8 o'clock positions during this part of the dissection; these can be individually clamped, transected, and ligated. Inferiorly, the perineal body and posterior vulvar tissue are dissected away from the anus.



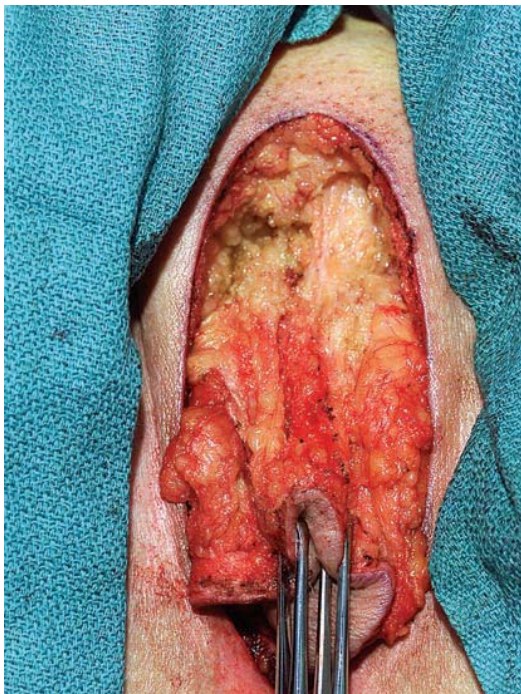

Figure 3.3. Dissection off the pubic periosteum.

Superiorly, the specimen is dissected off the pubic periosteum and adductor fascia; the dissection is continued in this manner inferiorly. The lateral portions of this part of the procedure are also taken deeply until the adductor fascia is encountered.

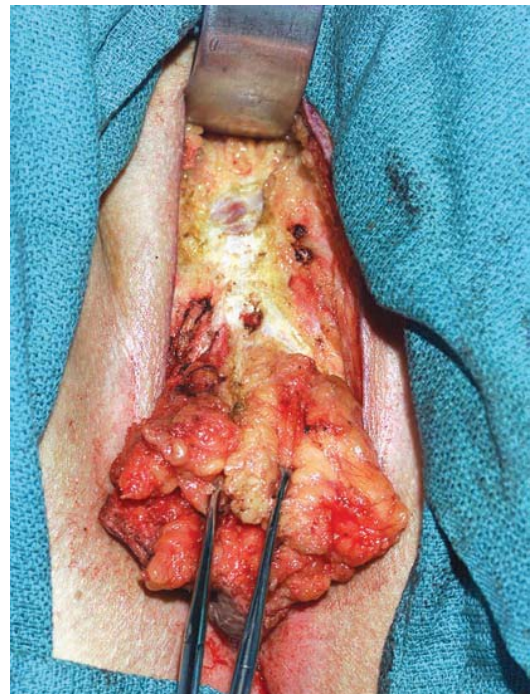

Figure 3.4. Dissection base of the clitoris.

The dissection of the superior portion of the vulva continues medially and laterally to expose the pubic periosteum and adductor fascia (bilaterally). The base of the clitoris is identified, clamped, transected, and ligated at this point. The dissection is completed and joined medially by making a transvestibular mucosal incision above the urethra.

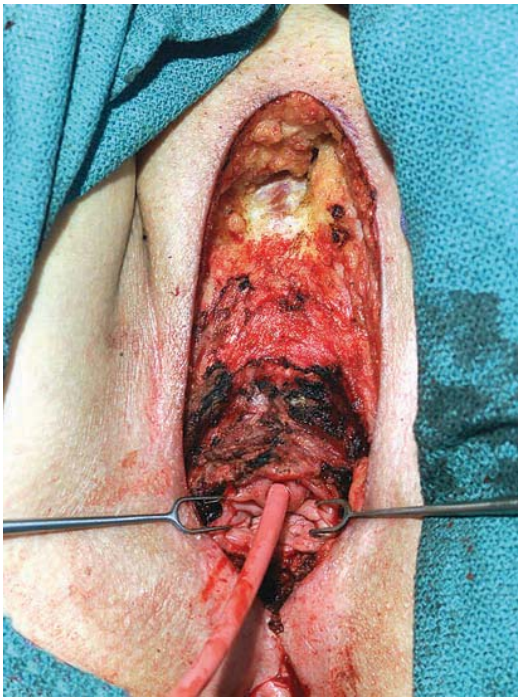

Figure 3.5. Removal of the specimen.

Inferiorly, the portions of the vulvar tissue along the perineum are dissected upward to the vagina; care should be taken to avoid injury to the rectum. The vascular vestibular tissue along the vagina is clamped and transected; the specimen is now free both superiorly and inferiorly, and removal of the vulva is complete. A Foley catheter is placed in the urethral meatus, and the vaginal opening is noted. The wound is irrigated and hemostasis is obtained.

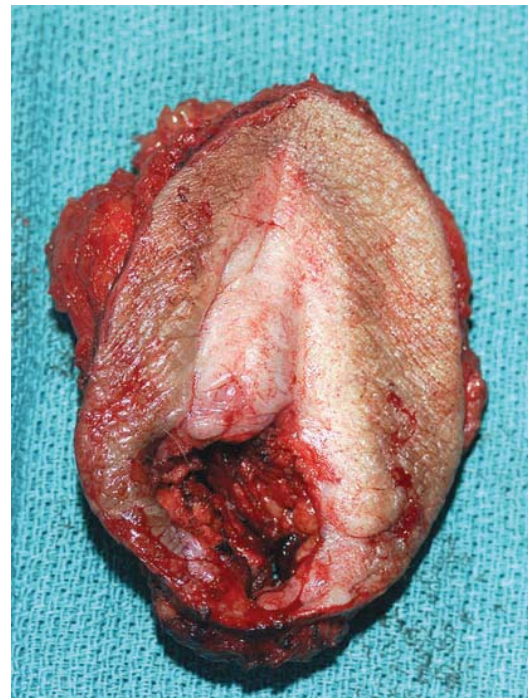

Figure 3.6. Vulvectomy specimen.



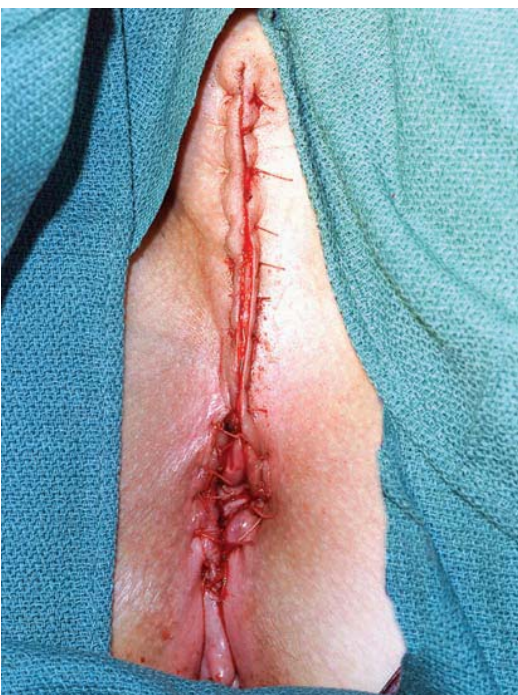

Figure 3.7. Closure of the radical vulvectomy wound.

Closure of the wound needs to be performed without tension to minimize wound breakdown. Any ischemic-appearing skin should be excised prior to closure. The edges of the wound and the perineum are closed with vertical mattress sutures. The urethra should be secured on a straight course without tension; a hood of skin above the urethra should be avoided because this can obstruct the urinary stream. The vaginal edges should be everted over the perineum and anus. It is important to avoid suturing the edges laterally over the perineum.

In some instances, such as when a large defect is present or the patient has had prior radiation, a primary tension-free closure is not possible. Incorporation of reconstructive techniques, including utilization of a myocutaneous flap, may be necessary to provide healthy tissue with adequate blood supply.

Skinning vulvectomy



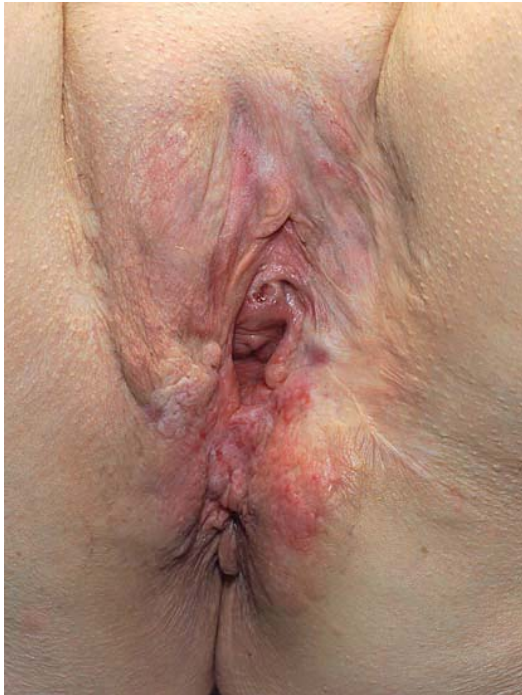

Figure 3.8. Skinning vulvectomy.

In select patients with extensive disease such as Paget's disease or vulval intraepithelial neoplasia (VIN), a vulvectomy incorporating all the skin/superficial tissue of the vulva may be indicated. In elderly patients with marked atrophy of the vulva, the demarcation of the labia minora and majora is unclear.

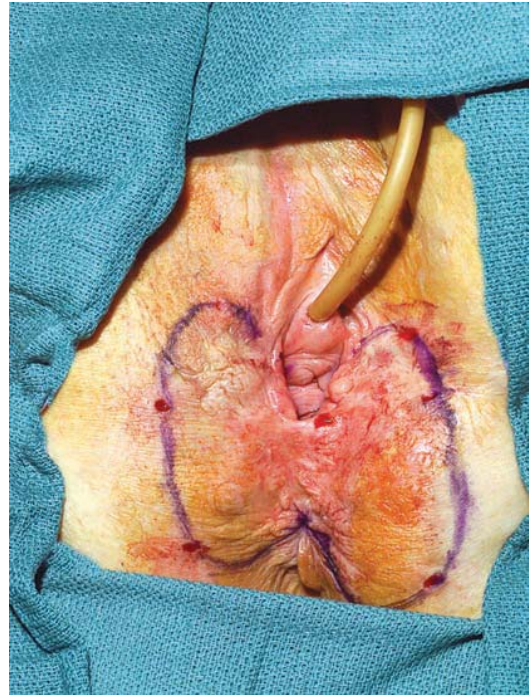

Figure 3.9. Skinning vulvectomy incision.

The incision lines are marked on the vulva. The incision is made to allow for adequate margins around the lesion(s).

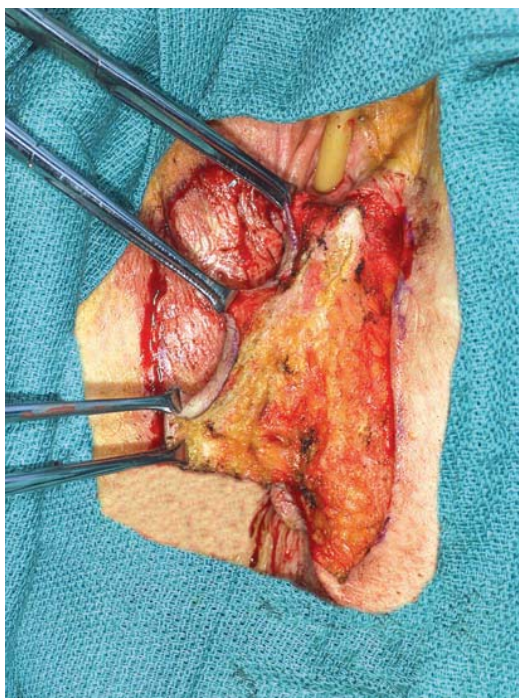

Figure 3.10. Superficial dissection.

The skin incision is made with a knife and remains a superficial dissection – it does not extend down to the deep fascia or the muscles of the urogenital diaphragm. Dissection can be accomplished with electrocautery or sharp instrumentation. Although it is unnecessary to remove the bulbocavernosus and ischiocavernosus muscles, it may be difficult not to do so in patients with an atrophic vulva. The incision can be carried almost to the anal orifice. Care should be taken around the anus to avoid damage to the external anal sphincter.

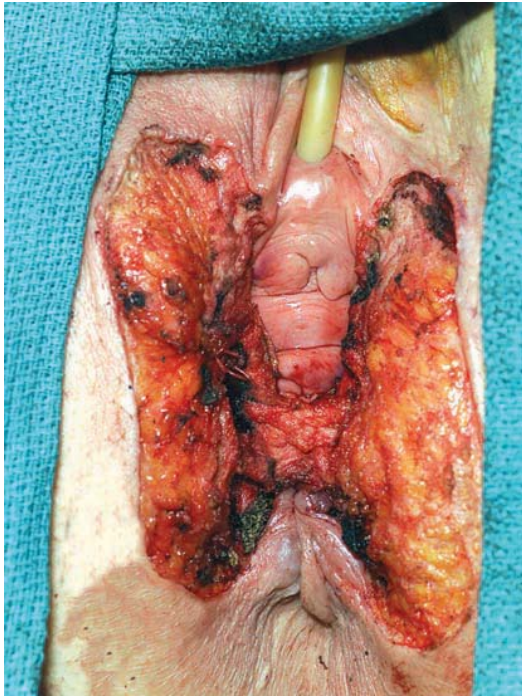

Figure 3.11. Removal of the specimen.

After removal of the specimen, it is evident that some of the mucosa along the anus has been dissected off the external anal sphincter anteriorly, and removed to allow for adequate tumor-free margins. The wound is irrigated and checked for hemostasis.

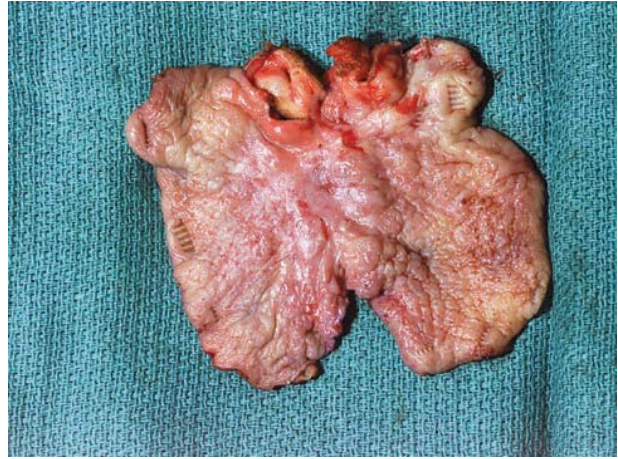

Figure 3.12. The skinning vulvectomy specimen.

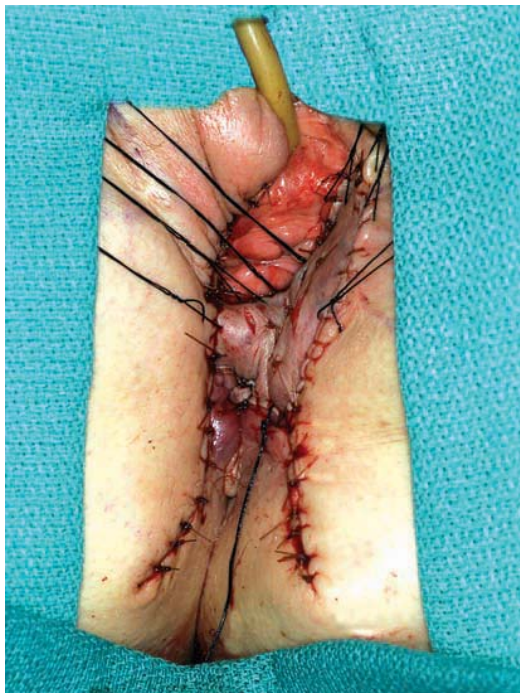

Figure 3.13. Wound closure.

The wound is closed primarily with delayed absorbable sutures. Closure of the perineal defect above the anal orifice requires everting the vaginal epithelium in this area. Lateral closure of skin edges across the posterior fourchette should be avoided. The wound is closed with interrupted sutures. A Foley catheter is left in the urinary bladder.

In cases where a primary tension-free closure is not possible, reconstructive options, such as utilization of a skin graft, are appropriate.

Inguinofemoral lymphadenectomy

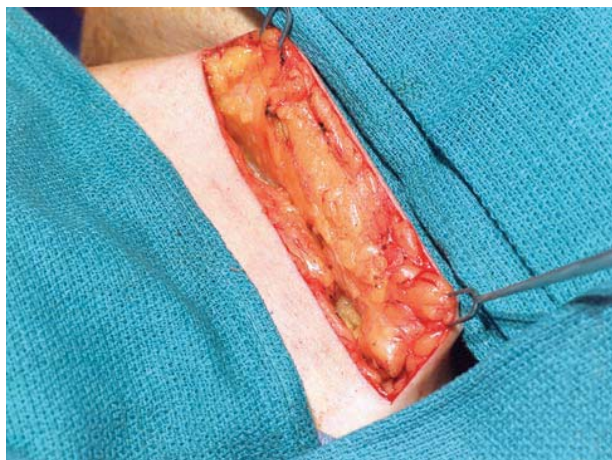

Figure 3.14. Skin incision.

The patient is placed in the dorsolithotomy position, with minimal flexion at the hip to allow the groin area to be as flat as possible. The skin incision is 8–10 cm long, is made parallel to the inguinal ligament, and is carried down to Camper's fascia. This is not a true fascia and can be easily transected if not carefully identified. Skin hooks are used to elevate the skin and facilitate the creation of flaps, which separates the fat pad containing lymph nodes from the skin subcutaneous tissue. It is important not to make the skin flaps too thin, as doing so may lead to necrosis of the flaps. Either a knife or electrocautery is used during this part of the dissection.

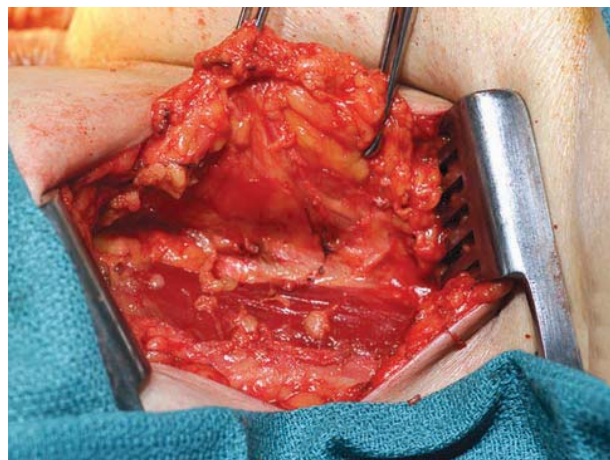

Figure 3.15. Identification of the boundaries of the dissection.

It is important to identify the boundaries of the dissection. The adductor longus muscle is palpated medially and the incision is carried down to, but not through, the fascia of this muscle. Laterally, the sartorius muscle, shown in this figure, is identified. The upper dissection border consists of the mons pubis and pubic tubercle medially and the external oblique aponeurosis overlying the inguinal canal superiorly.

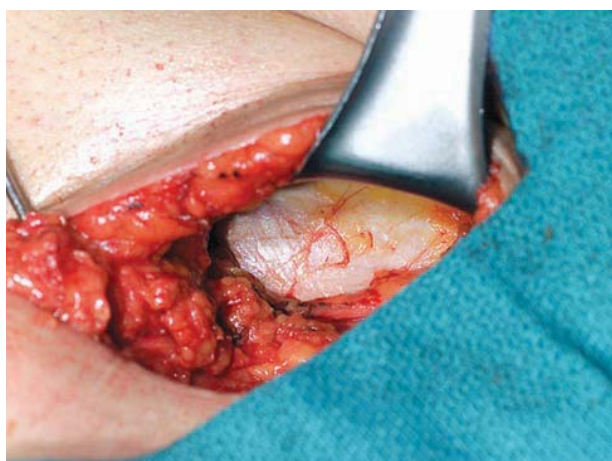

Figure 3.16. Clearing the external oblique aponeurosis.

Beginning superiorly, the fat pad is elevated from the external oblique aponeurosis. The fat pad is mobilized down to the inferior margin of the inguinal ligament. Medially, the external inguinal ring and the diverticular process containing the round ligament are identified. Branches of the superficial external pudendal and the superficial circumflex iliac vessels traverse over the inguinal ligament at the medial and lateral limits of the upper flap, respectively. This part of the dissection is carried superficial to the fascia lata; thus, the femoral vessels and nerve are not encountered.



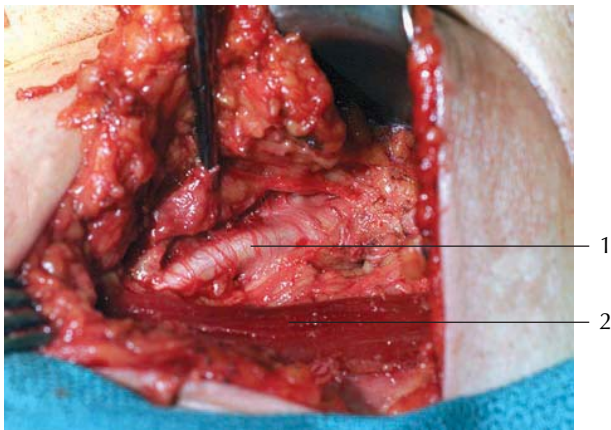

- 1 – Left femoral artery
2 – Sartorius muscle

Figure 3.17. Opening the cribriform fascia.

The dissection is carried deeper in the direction of the femoral triangle. Feeling for the pulsation of the femoral artery is helpful, and the femoral artery is identified by opening the cribriform fascia. The cribriform fascia should be opened along the anterior aspect of the femoral artery. The content of the fossa ovalis is noted. The dissection performed over the top of the artery is continued over the anterior surface of the vein, mobilizing the specimen to the medial aspect of the femoral vein. There is no need to dissect under the artery or between the femoral artery and vein.



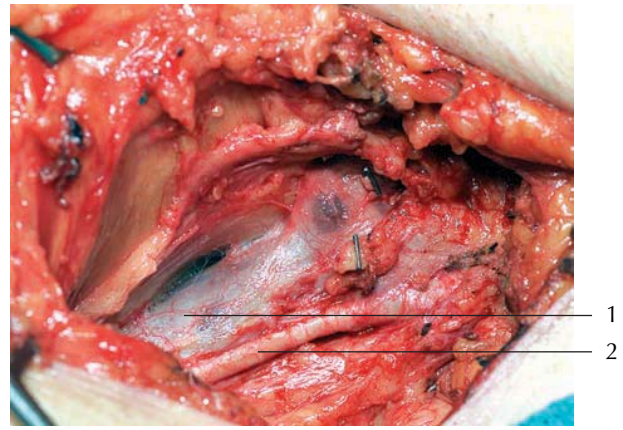

- 1 – Left femoral vein
2 – Left femoral artery

Figure 3.18. The common femoral vein.

Small tributaries of the saphenous vein are ligated as they are encountered during the medial part of the dissection. Dissection and clearing of the nodal tissue continues over the anterior surface of the common femoral vein with a combination of blunt and sharp dissection, using electrocautery and hemoclips as needed. Removal of the fat pad from the femoral triangle begins laterally and continues medially; the structures encountered laterally to medially are nerve, artery, vein, and lymphatics. The femoral nerve is best identified close to the inguinal ligament because it begins to branch more distally.



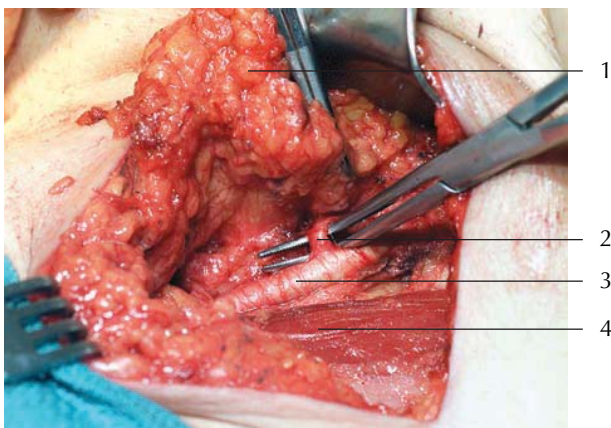

- 1 – Specimen
2 – Left superficial external pudendal artery
3 – Left femoral artery
4 – Sartorius muscle

Figure 3.19. External pudendal artery.

While clearing the femoral artery proximally, the most proximal branches are the superficial external pudendal artery, the superficial epigastric artery, and the superficial circumflex iliac artery. The superficial external pudendal artery, shown here, is the most medial proximal branch of the femoral artery. This small branch should be identified, isolated, and ligated.



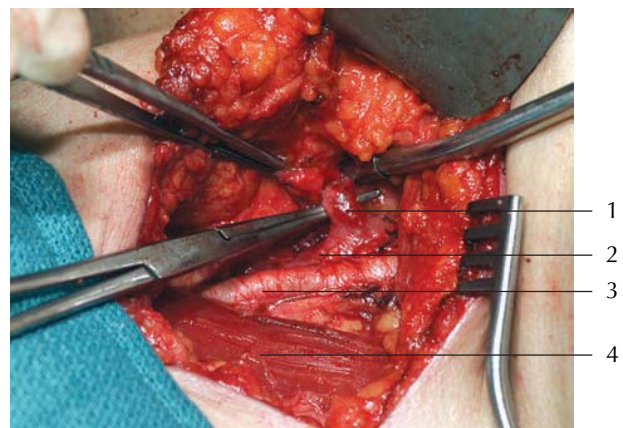

- 1 – Great saphenous vein
2 – Left femoral vein
3 – Left femoral artery
4 – Sartorius muscle

Figure 3.20. Saphenous vein identified at the saphenofemoral junction.

The great saphenous vein enters the common femoral vein cephalad at the point at which the external pudendal artery crosses the common femoral vein. The proximal 1–2 cm of the saphenous vein is isolated and ligated with permanent sutures at the level of the common femoral vein wall, and transected. It is important not to compromise the lumen of the femoral vein while ligating the saphenous vein.



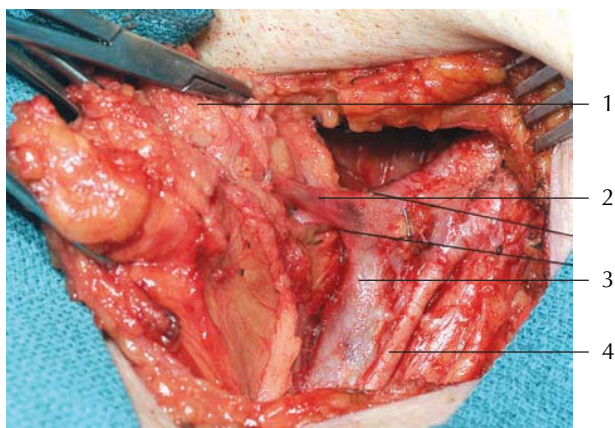

- 1 – Specimen
- 2 – Great saphenous vein
- 3 – Left femoral vein
- 4 – Left femoral artery

Figure 3.21. Saphenous vein.

The specimen side of the saphenous vein should also be ligated to avoid backbleeding.

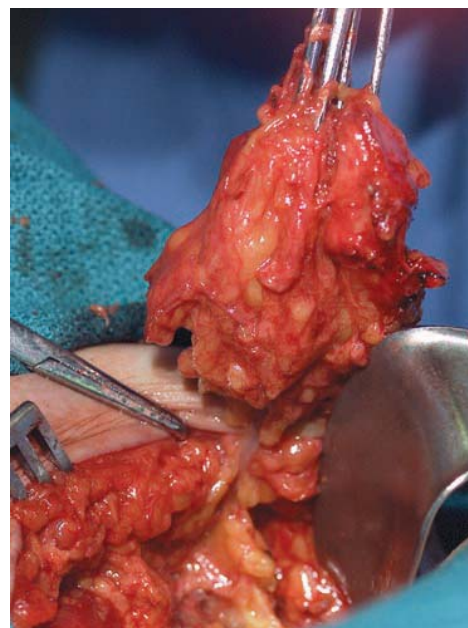

Figure 3.22. Removal of the specimen.

The bridge of tissue over the femoral vessels between the lateral and medial dissection is now ligated and divided. The specimen is freed from any remaining attachments and removed.

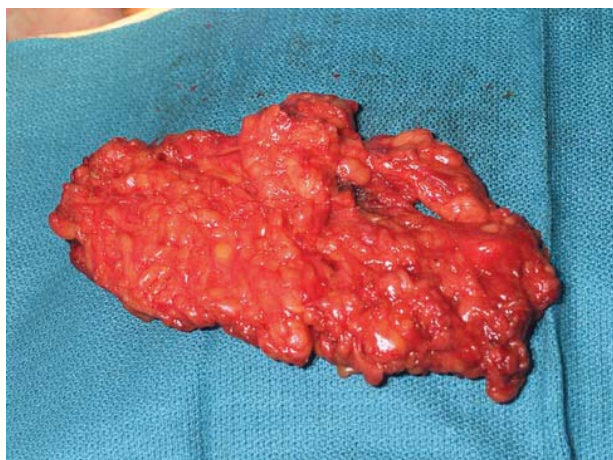

Figure 3.23. Specimen containing the inguofemoral lymph nodes.



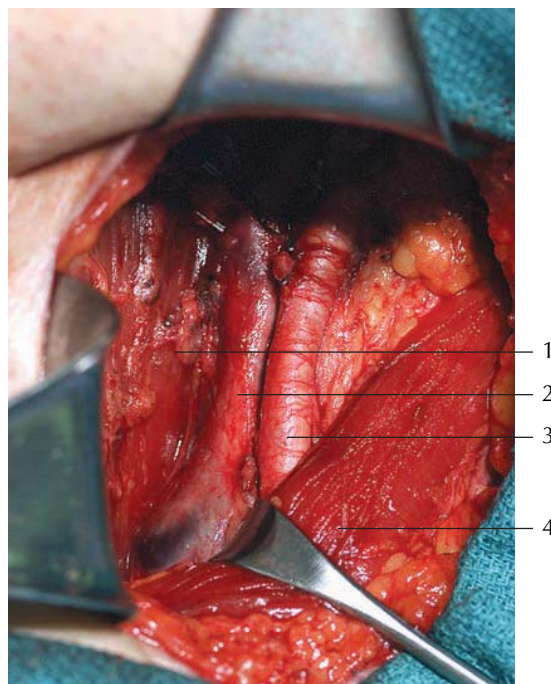

- 1 – Adductor longus muscle
- 2 – Left femoral vein
- 3 – Left femoral artery
- 4 – Sartorius muscle

Figure 3.24. Femoral triangle.

The anatomy of the femoral triangle is shown after removal of the specimen. At this point, the wound is checked for hemostasis. The sartorius can be transposed by transecting it with electrocautery at its tendinous attachment to the anterior superior iliac spine. It is then used to cover the vessels by suturing it to the inguinal ligament and pectineal fascia with interrupted delayed absorbable sutures.

Sentinel node biopsy

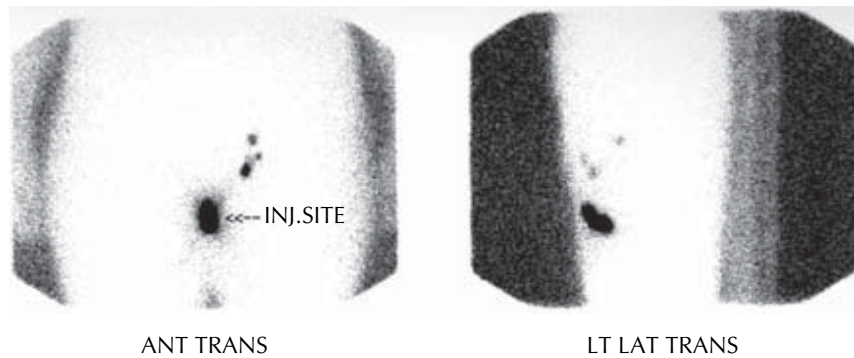

Figure 3.25. Lymphoscintigram.

In patients undergoing sentinel node biopsy, both radioisotope and blue dye are used to help in accurate localization of the sentinel node. In the Nuclear Medicine Department, an injection with filtered technetium-99m sulfur colloid is performed. Injection of 0.1–0.5 mCi of the radiolabeled colloid is given at the leading edge of the vulvar lesion. A preoperative lymphoscintigram is shown: the scan demonstrates the localization of the sentinel ‘hot’ nodes to the ipsilateral groin. There can be one or more sentinel nodes. The radioisotope concentrates in the sentinel nodes and remains there for at least 2–6 hours after injection.



Figure 3.26. Gamma probe.

Shown here is the neo2000 intraoperative gamma probe (Neoprobe Corporation, Dublin, OH). The probe identifies the sentinel lymph nodes by localizing the radioisotope signal that has concentrated in the nodes.

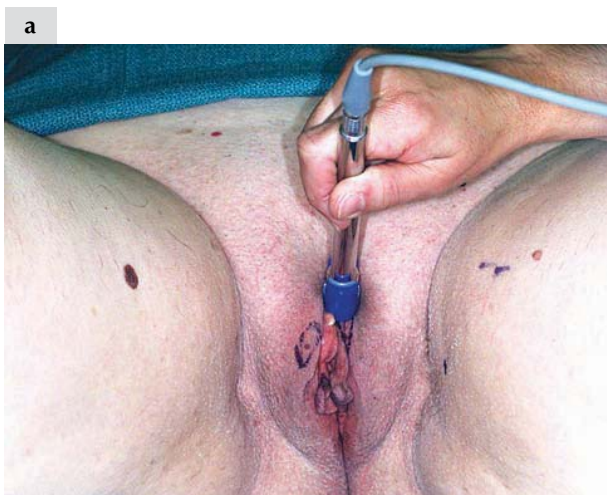

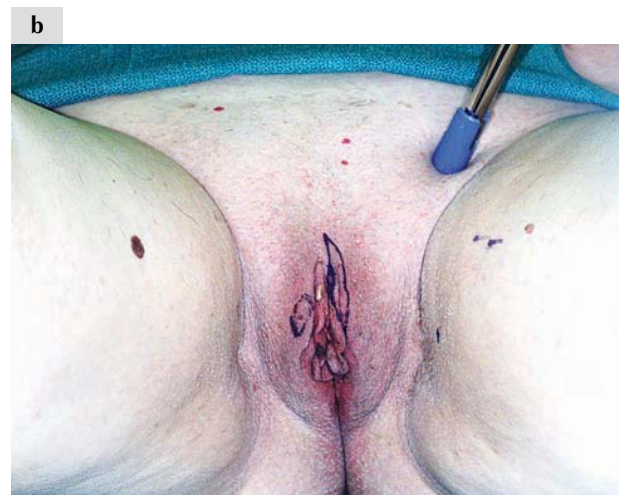

Figure 3.27. Radioisotope counts.

(a) Radioisotope counts are obtained over the injection site (primary lesion) and (b) the site of the sentinel lymph node (groin) as seen on the lymphoscintigram. These are recorded for later use.



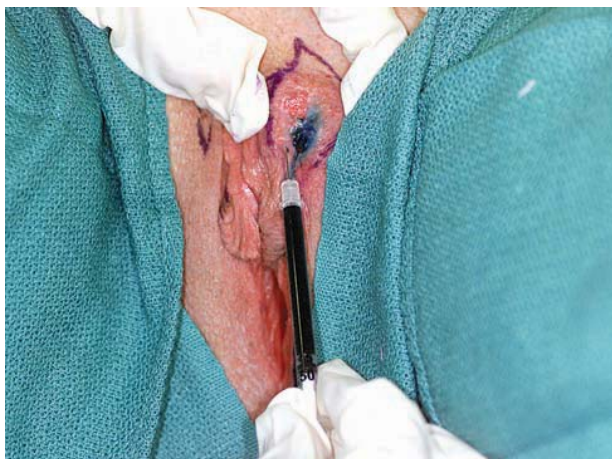

Figure 3.28. Isosulfan blue dye.

After the patient is anesthetized, 4 ml of isosulfan blue dye is circumferentially injected around the lesion. The injection is given at the normal skin interface around the lesion, and not directly into the lesion. The injection is mostly intradermal; however, intraparenchymal injection is also effective, particularly in larger lesions. The injection should be given at least 10 minutes before the groin incision is made. The sentinel lymph node biopsy is performed before the excision of the primary vulvar lesion.

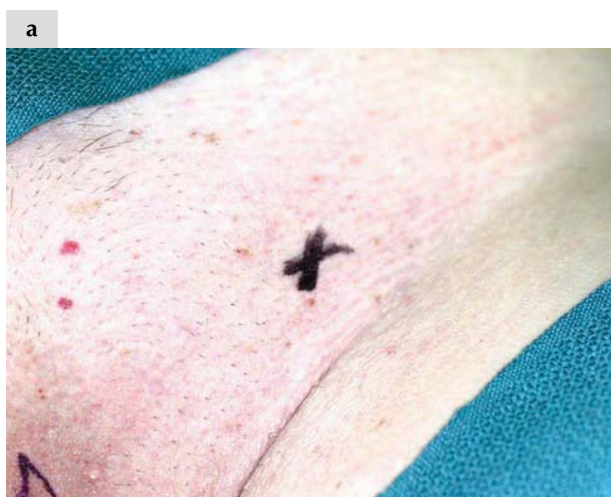

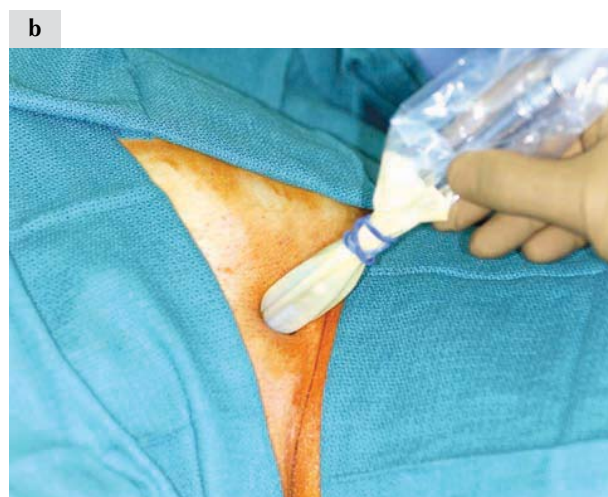

Figure 3.29. Marking the skin for groin incision.

(a) A small incision will be made in the groin directly over the point of maximum radioactivity, so the area with the highest radioisotope counts is initially marked. (b) The area is then prepped and draped in the usual sterile fashion, and the counts are obtained again under sterile conditions.

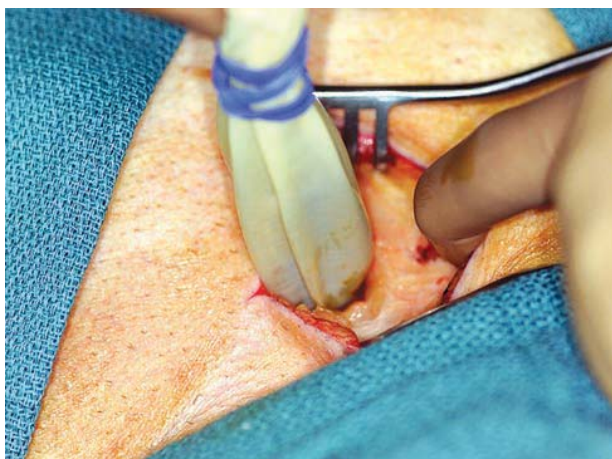

Figure 3.30. Intraoperative lymphatic mapping.

The gamma probe is used to help identify the 'hot' nodes, guiding the surgeon to the sentinel nodes. An incision is made parallel to the inguinal ligament. In cases where an inguofemoral lymphadenectomy is planned, the incision can be extended after the sentinel node procedure is completed. The fatty tissue is carefully dissected through this area for identification of blue channels.

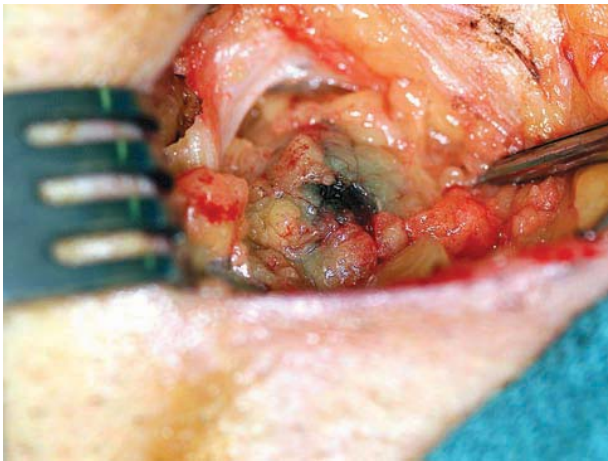

Figure 3.31. Blue lymphatic channels.

Blue lymphatics are noted leading to the sentinel node. The use of both isosulfan blue dye and radioisotope helps steepen the learning curve and increases the success in identification of the sentinel node.

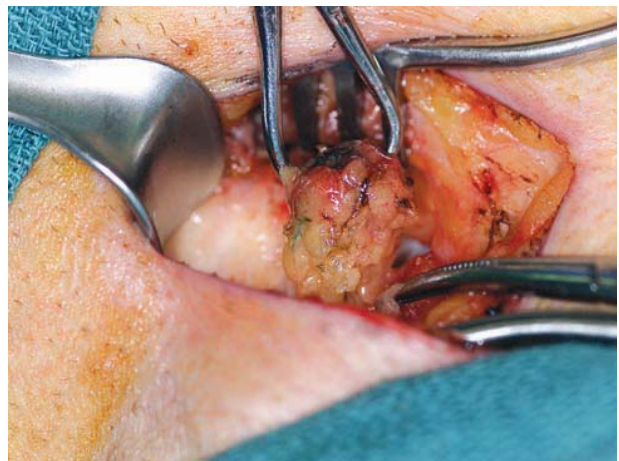

Figure 3.32. Sentinel node.

An Adair clamp is used to grasp the node – blue lymphatics are seen. The lymphatic tissue around the node is dissected with a hemostat and electrocautery.



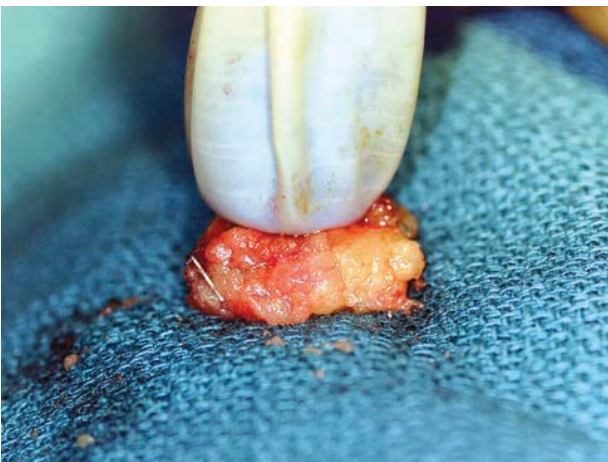

Figure 3.33. Ex vivo counts.

The node is removed and checked for radioactivity: counts are recorded for each node that is removed. Data sheets are available to record whether the nodes are blue and/or 'hot'.

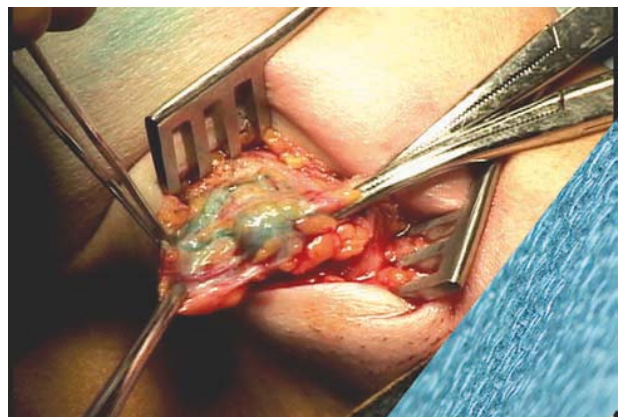

Figure 3.34. Sentinel node identification.

Any node that exhibits radioactivity or blue dye is removed.



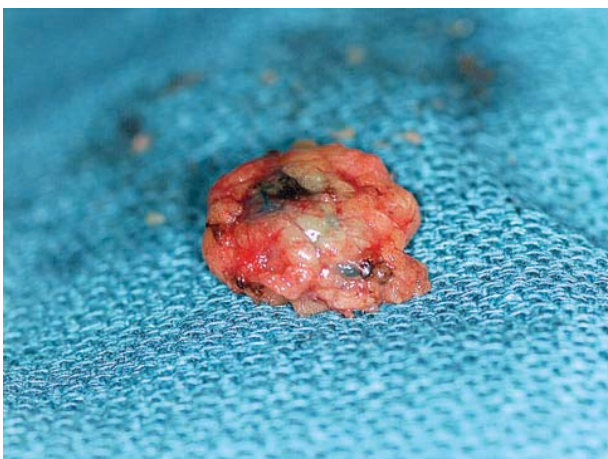

Figure 3.35. Specimen showing a blue sentinel node.

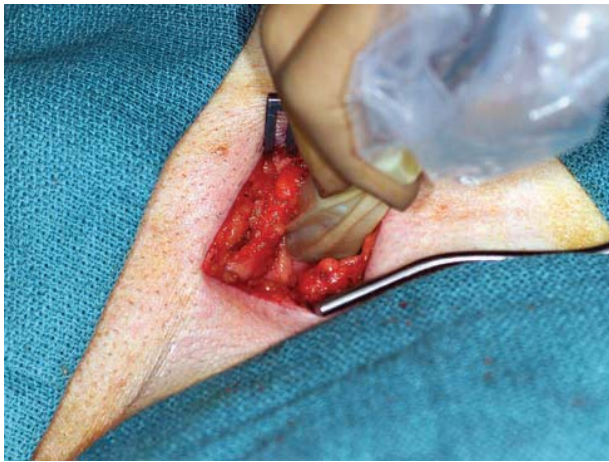

Figure 3.36. Postexcision counts.

The lymphatic basin is checked for residual radioactivity after removal of the sentinel node, and any discrete residual radioactivity is pursued. The counts should be minimal, with a more than 4- to 10-fold reduction over the maximum counts obtained at that site at the outset of the procedure. If significant counts remain, it is important to search the basin carefully for the possible presence of another sentinel node.



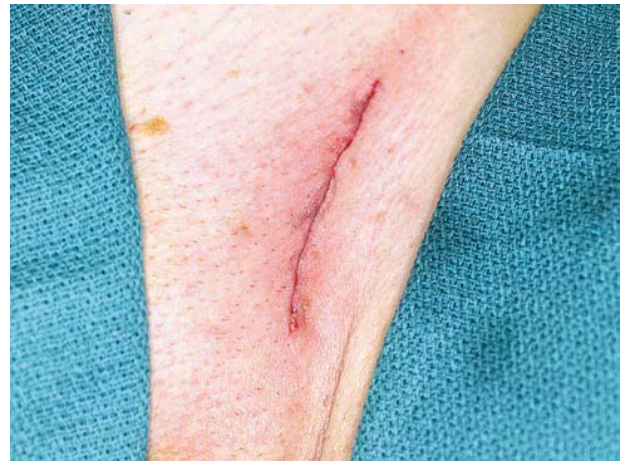

Figure 3.37. Closure.

The incision can be closed primarily with a rapidly dissolving suture in a subcuticular fashion. If an inguinofemoral lymphadenectomy is to follow, the incision can be extended, and the procedure completed as described previously.

References

1. Jemal A, Siegel R, Ward E et al. Cancer statistics, 2007. *CA Cancer J Clin* 2007;57:43–66.
2. Albertini JJ, Lyman GH, Cox C et al. Lymphatic mapping and sentinel lymph node biopsy in the patient with breast cancer. *JAMA* 1996;276:1812–22.
3. Thompson JF, McCarthy WH, Bosch CM et al. Sentinel lymph node status as an indicator of the presence of metastatic melanoma in regional lymph nodes. *Melanoma Res* 1995;5:255–60.
4. Cody HS III, Borgen PI. State-of-the-art approaches to sentinel node biopsy for breast cancer: study design, patient selection, technique, and quality control at Memorial Sloan-Kettering Cancer Center. *Surg Oncol* 1999;8:85–91.
5. Levenback C, Coleman RL, Burke TW et al. Intraoperative lymphatic mapping and sentinel node identification with blue dye in patients with vulvar cancer. *Gynecol Oncol* 2001;83:276–81.

4 Surgical cytoreduction

Eric L Eisenhauer, Mario M Leitao Jr, and Dennis S Chi

Ovarian cancer is the fifth most common malignancy in women and the second most common gynecologic malignancy, but it is the leading cause of death of all gynecologic malignancies in the USA.¹ There were an estimated 22430 new cases of ovarian cancer in 2007 and an estimated 15280 deaths in the USA.¹ Early-stage ovarian cancer has a high cure rate with surgery and chemotherapy. Unfortunately, 75% of patients will present with disease that is no longer confined to the ovary (FIGO Stage II–IV), in which long-term survival is poor.² Ovarian cancer can be thought of as a ‘chronic’ disease in the sense that many patients develop multiple recurrences that can often be induced into remission with further surgery and/or chemotherapy. Also, complications such as bowel obstruction are often a result of advanced, persistent, or recurrent ovarian cancer. Surgery is an essential modality in the treatment of ovarian cancer, and its role may be either therapeutic or palliative.

Advanced ovarian cancer is initially treated with a combination of surgery and chemotherapy. Surgery is most often performed prior to the initiation of chemotherapy. The goal of surgery in this setting should be to achieve a complete gross resection (complete cytoreduction) of all visible disease. Griffiths³ first demonstrated the value of surgical cytoreduction in 1975. Many retrospective studies and reviews since have confirmed that the amount of residual tumor strongly correlates with survival.^{4–10} The adequacy of surgical cytoreduction is based on the maximum diameter of the largest residual tumor after cytoreduction and has been defined by specific cut-off levels. Older studies reported that cytoreduction to <2 cm provided a significant survival advantage.⁴ Recent studies, however, have demonstrated that cytoreduction to no visible disease offers the greatest survival benefit, and that cytoreductive surgery offers no survival benefit unless residual disease can be reduced to ≤ 1 cm.^{4,5,11,12} Based on these and other recent analyses, the Gynecologic Oncology Group (GOG) currently defines optimal cytoreduction as

that in which the maximum diameter of residual tumor is ≤ 1 cm. The benefit of optimal cytoreduction has also been reported for patients with Stage IV disease (i.e. parenchymal liver metastases, distant metastases, and/or malignant pleural effusions).^{13–16} Currently, there are no accurate or validated methods of preoperatively predicting optimal cytoreduction. Active research endeavors include using a combination of computed tomography (CT) scanning, CA-125 levels, and physical examination to determine if the success of surgical cytoreduction can be predicted.

The rate of optimal cytoreduction varies between institutions, and to some degree depends on specialty training, philosophy, and surgical aggressiveness.^{17,18} It is essential that the surgeon is able to make a reasonable judgment as to the feasibility that any aggressive procedure will lead to optimal cytoreduction. The surgical morbidities must always be considered. Most often for the gynecologic oncologist, the extent of upper abdominal disease and bowel/mesenteric involvement may limit the ability to perform optimal cytoreduction. Aggressive attempts at tumor resection may require radical hysterectomy, omentectomy, resection of either small or large intestine, splenectomy, diaphragmatic peritonectomy, hepatic resection, or other related procedures. Splenectomy, diaphragmatic peritonectomy, and hepatectomy, as well as the elimination of peritoneal implants, can be safely performed in carefully selected patients with upper abdominal disease.^{11,17,19–21} These procedures should be considered if they would result in an optimal cytoreduction, since patients with optimally resected upper abdominal disease have similar outcomes to other patients who are optimally cytoreduced.²² Bowel resection is often necessary, is safe to perform, and will offer a survival benefit if the end result is optimal cytoreduction.^{9,23} Ovarian cancer rarely progresses below the pelvic peritoneal reflection and therefore it is possible to safely perform low colorectal anastomoses in the majority of cases.²³

Patients who develop recurrent disease, or those with disease noted at the time of surgical reassessment procedures, will also benefit from cytoreduction.^{6,19,24–27} These secondary cytoreductive procedures offer the best survival benefits in patients with long disease-free intervals, solitary lesions, initial optimal cytoreduction, and who have responded well to prior chemotherapy.^{25–27} In carefully selected patients, complete cytoreduction may be possible and appears to offer the best survival benefit if performed prior to the initiation of salvage chemotherapy.²⁷ The degree to which tumor must be cytoreduced to offer a benefit varies among reports. The goal in this setting should be to resect to no visible disease, but cytoreduction to <1 cm may also be beneficial. Surgical cytoreduction has also been shown to benefit patients with advanced or recurrent ovarian and endometrial cancer.^{28–30} Therefore, the techniques and theories behind the procedures described in this chapter apply to properly selected patients with ovarian or endometrial cancer.

The role of palliative surgery for patients with persistent or recurrent ovarian cancer is not as well defined. A common manifestation of persistent or recurrent ovarian cancer is intestinal obstruction. These patients often have few remaining chemotherapy options. Patients should be thoroughly counseled that surgery in this setting will not be curative. Palliative surgery for intestinal obstruction has been shown to provide patients with symptomatic relief, prolonged survival, and the ability to ingest liquids and solids.⁶ Since surgical morbidity can be high, patients should understand that the benefits of palliative surgery are not realized in all patients. The option of placing a percutaneous gastrostomy tube and receiving intravenous hydration should be discussed.

Successful surgical cytoreduction requires thorough knowledge of pelvic and abdominal anatomy. Normal anatomical structures and relations are often distorted in advanced ovarian cancer. The patient can be placed in the supine position if preoperative imaging and physical examination indicate the bulk of disease

to be in the upper abdomen and radical pelvic surgery is unlikely. More commonly, radical pelvic and colorectal surgery must be anticipated, and the patient should be placed in the low lithotomy position. The skin should be antiseptically prepared from the breasts to the mid-thigh and perineum. A Foley catheter is placed in the urinary bladder. All patients undergoing abdominal or pelvic surgery for gynecologic cancer should have pneumatic compression devices placed on the calves prior to the induction of anesthesia and should receive postoperative deep venous thrombosis prophylaxis with subcutaneous low-molecular-weight or unfractionated heparin.

A large vertical midline incision is critical. The peritoneal cavity is then entered carefully and any ascites suctioned. Omental tumor is generally removed first to aid in visualization. Then, resection of the pelvic and abdominal disease is performed. Retroperitoneal nodal disease is usually assessed and resected after gross pelvic and abdominal disease has been removed. Entering the retroperitoneum and identifying the ureters and aortoiliac vessels early is essential in accomplishing successful cytoreduction and minimizing complications. If isolated disease is the target of resection, this is carried out after thorough evaluation of the abdomen and pelvis to identify unexpected sites of disease. A vigorous preoperative bowel regimen is not necessary and may increase postoperative morbidity in some patients.

In this chapter, after a brief overview of advanced ovarian cancer, the procedures commonly performed for surgical cytoreduction of advanced and recurrent ovarian and endometrial cancers will be presented. Some procedures, such as the radical hysterectomy, omentectomy, and lymphadenectomy, are described elsewhere in this *Atlas* and will therefore only be briefly touched upon in this chapter. Other specific procedures, such as the partial hepatectomy, will not be presented here and may be found described in general surgical atlases and texts. Most procedures are equally applicable to widely disseminated advanced disease and to isolated recurrences.

Advanced ovarian cancer

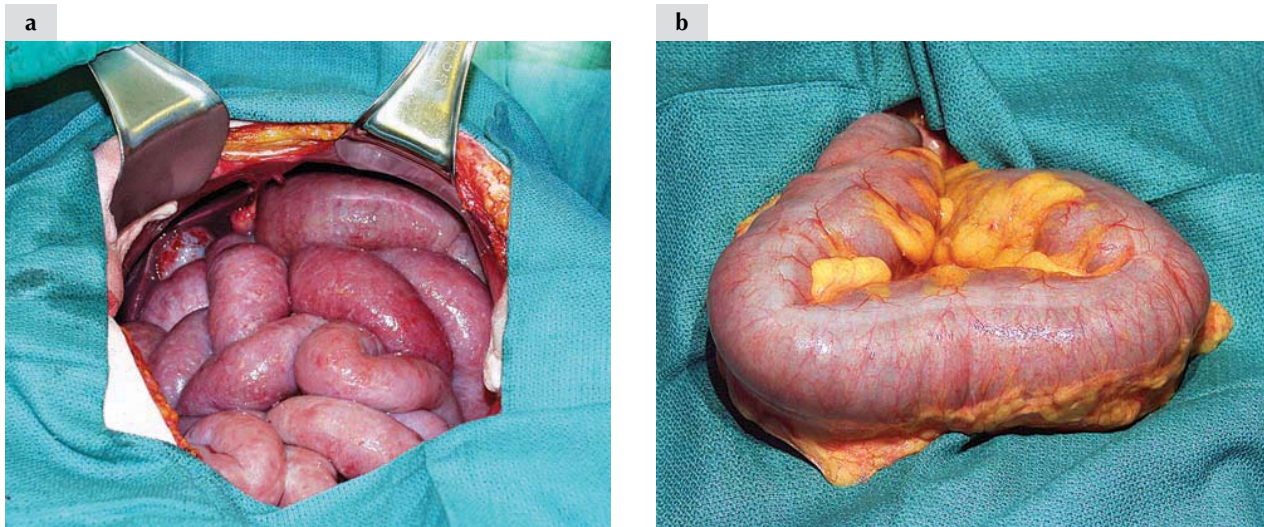

Figure 4.1. Bowel distention.

Patients with advanced or recurrent ovarian cancer often develop signs and symptoms of intestinal obstruction. This may be a result of tumor causing a point obstruction, diffuse mesenteric carcinomatosis, or adhesive disease. The patient may present with diffuse small bowel (a) or large bowel (b) distention depending on the point of obstruction. An intestinal resection and/or bypass may be required in order to relieve the obstruction.

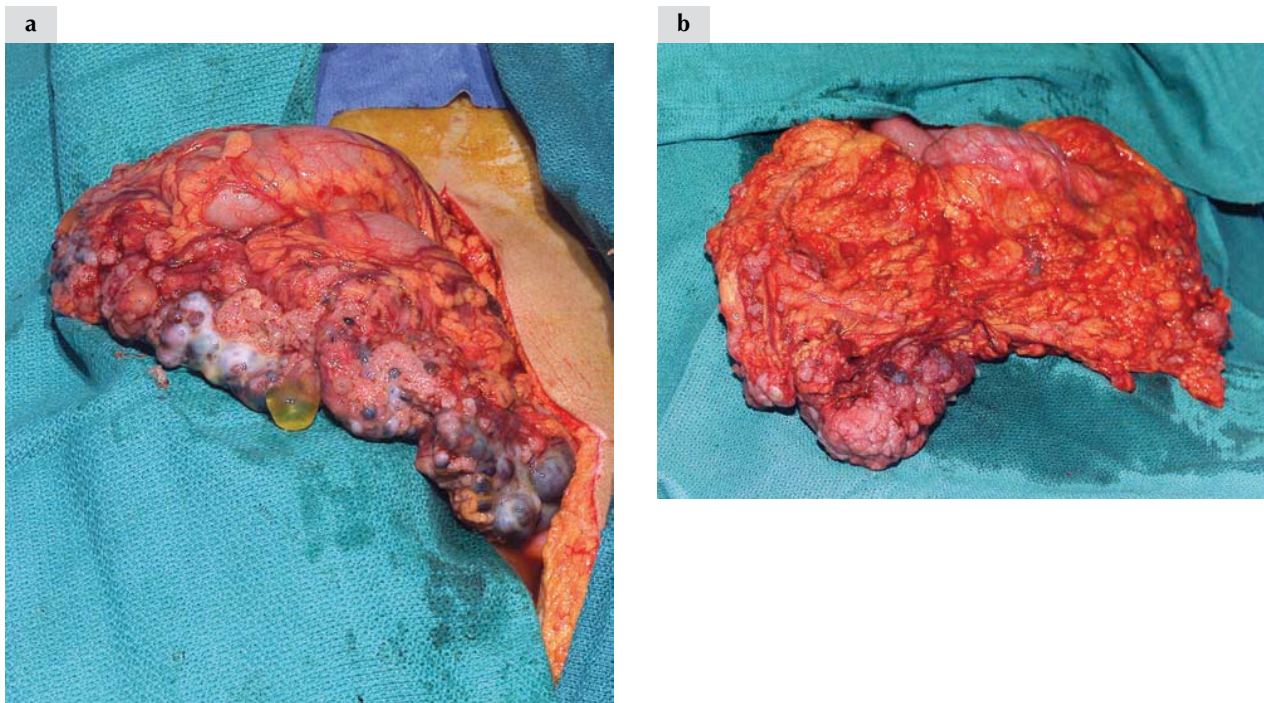

Figure 4.2a,b. Nodular omental tumor.

Extensive involvement of the omentum is common in advanced ovarian cancer. Here, diffuse nodular involvement of the omentum is observed. This is often referred to as an omental 'cake'. A gastrocolic omentectomy is necessary in such patients to remove all omental disease. If the omental disease is not growing onto the transverse colon or stomach, the removal is relatively straightforward. This type of omentectomy is described in the chapter on staging laparotomy (Chapter 1).

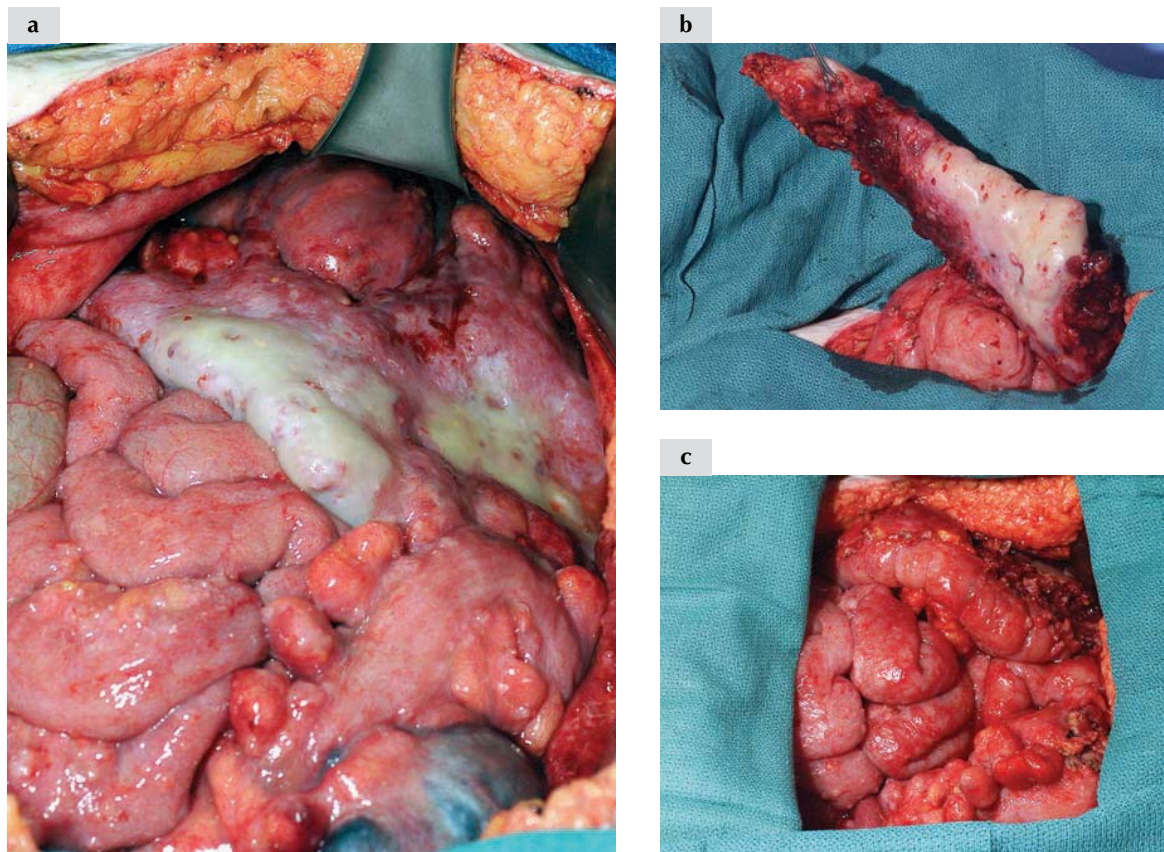

Figure 4.3. Solid omental tumor.

Some ovarian cancers form more solid and sheet-like masses. These tumors are not easily resected off the transverse colon and stomach. Careful dissection is mandated to avoid injury to the transverse colon, and segmental bowel resection may occasionally be required. This solid omental 'cake' is seen in situ (**a**), after partial removal (**b**), and after complete resection (**c**). Residual tumor remains in the gastrocolic ligament and will be subsequently excised. Additionally, tumor nodules can be seen along the sigmoid colon in this patient, who ultimately required a low anterior resection to accomplish optimal cytoreduction.

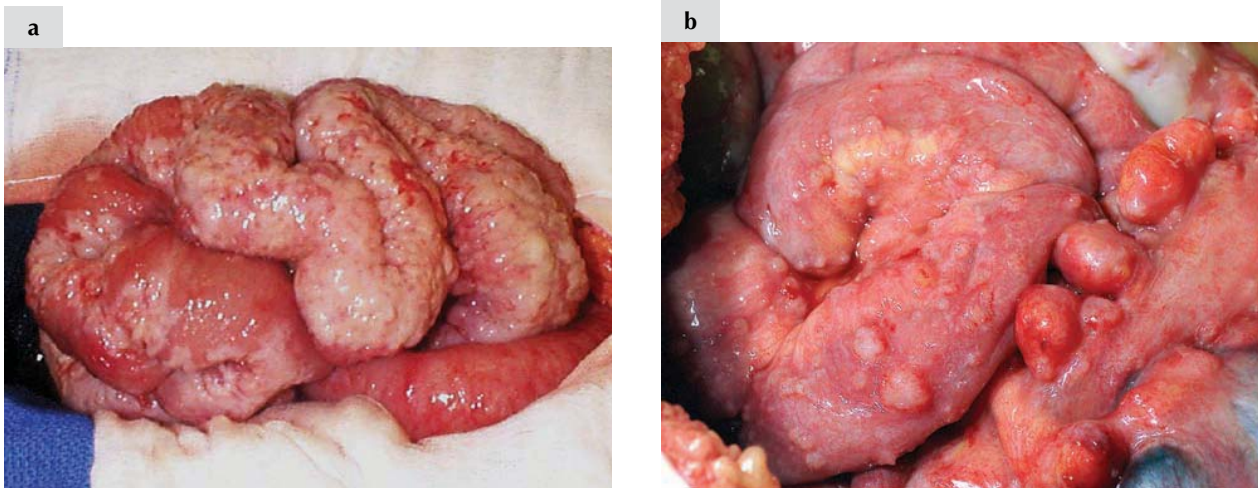

Figure 4.4. Intestinal carcinomatosis.

(a) Diffuse carcinomatosis of the small intestine may be seen in advanced ovarian cancer; (b) the large intestine may also be involved in a similar fashion – this frequently leads to obstructive symptoms. Resection of involved portions of the small or large intestine may be necessary to relieve the obstruction or to achieve an optimal cytoreduction. Judgment must be used to prevent the removal of excessive small intestine, which may lead to short bowel syndrome. In certain settings, more extensive bowel resection is appropriate. Factors to consider are the potential for prolonged disease-free survival, chemotherapy options available for a given patient, and the extent of intraabdominal disease. These factors guide the surgeon in determining the appropriate level of aggressiveness.

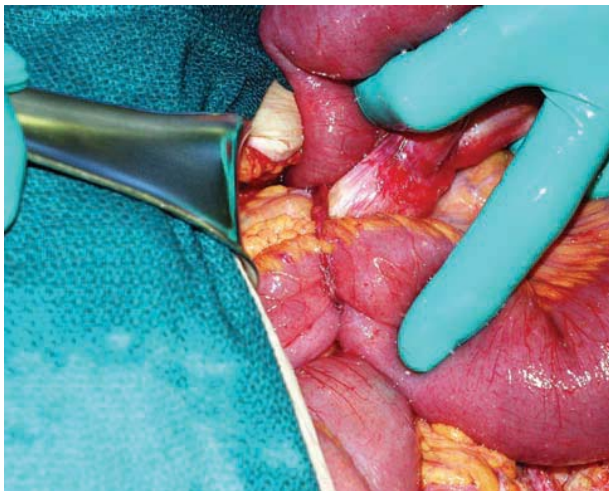

Figure 4.5. Adhesive disease.

Adhesive disease is often seen in the setting of advanced or recurrent ovarian cancer. Adhesive bands may be formed from inflammatory processes stimulated by prior surgery or by the cancer itself; simply releasing these bands may relieve the obstruction. The small bowel should be carefully inspected to ensure its integrity and viability. Necrotic or unhealthy-appearing intestine should be resected. Occasionally, intestinal obstruction is due to adhesive bands in the absence of suspected recurrent disease, and both the surgeon and patient are pleasantly surprised. It can be difficult to determine from preoperative imaging whether the blockage is from adhesions or small-volume disease. Usually, carcinomatosis or large-volume disease is readily detectable from radiographic studies.

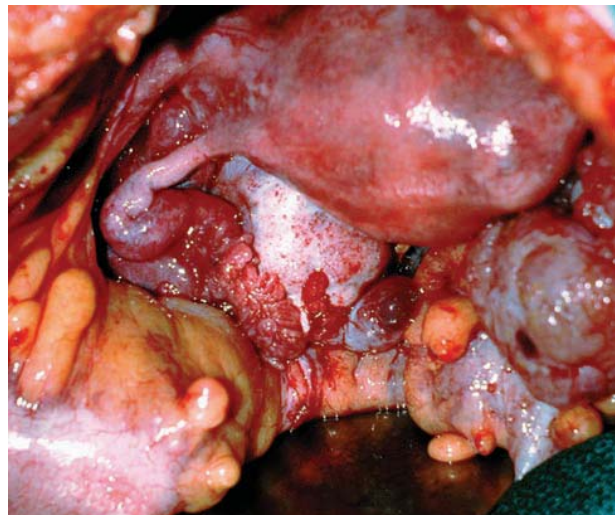

Figure 4.6. Pelvic tumor.

The primary ovarian mass seen here completely encompasses the posterior cul-de-sac. A radical hysterectomy and oophorectomy is needed to remove pelvic disease that is adherent to the cul-de-sac and pelvic sidewall. The procedure for standard radical hysterectomy is described elsewhere in this text. A radical pelvic resection usually requires techniques from radical hysterectomy and low anterior resection combined into a modified posterior exenteration, which is discussed later in this chapter.

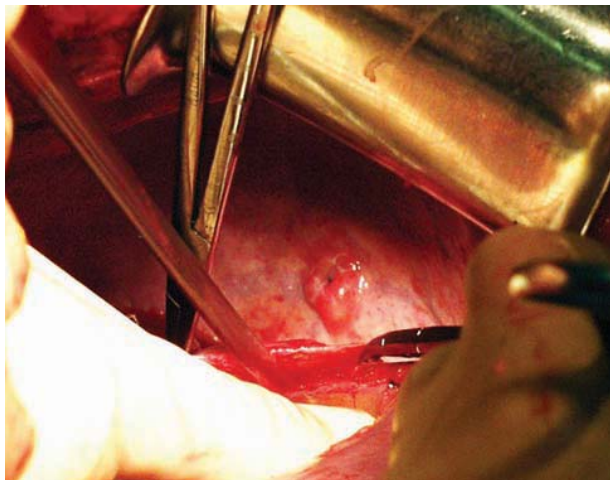

Figure 4.7. Diaphragmatic tumor.

Nodular or plaque-like implants may be encountered on the diaphragmatic surfaces. The peristaltic action of the intestines and the motion of the diaphragm accounts for tumor deposits being found more often on the right hemidiaphragm than on the left. Removal of diaphragmatic nodules may be accomplished by using electrocautery, argon-beam coagulation, or a Cavitron ultrasonic surgical aspirator. Diaphragmatic peritonectomy or 'stripping' is required for extensive involvement of the diaphragm and is discussed in detail in this chapter.

Entering the abdomen



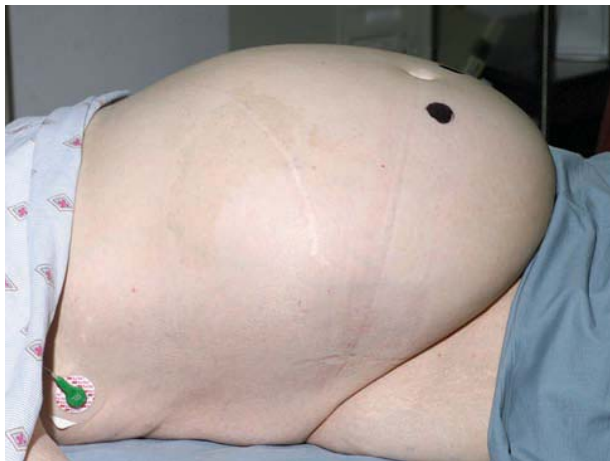

Figure 4.8. Advanced ovarian cancer.

Patients with advanced ovarian cancer often present with significant abdominal distention secondary to massive ascites. Shown is a patient with marked abdominal distention. It is prudent to drain the ascites slowly to avoid sudden hemodynamic changes. This patient has been marked in both lower quadrants for possible colostomy or ileostomy. The main reason for preoperatively marking a patient for potential colostomy is to ensure that the colostomy is not placed directly at the waistline or in a subcutaneous fold, which would lead to compression when the patient flexes at the hip.

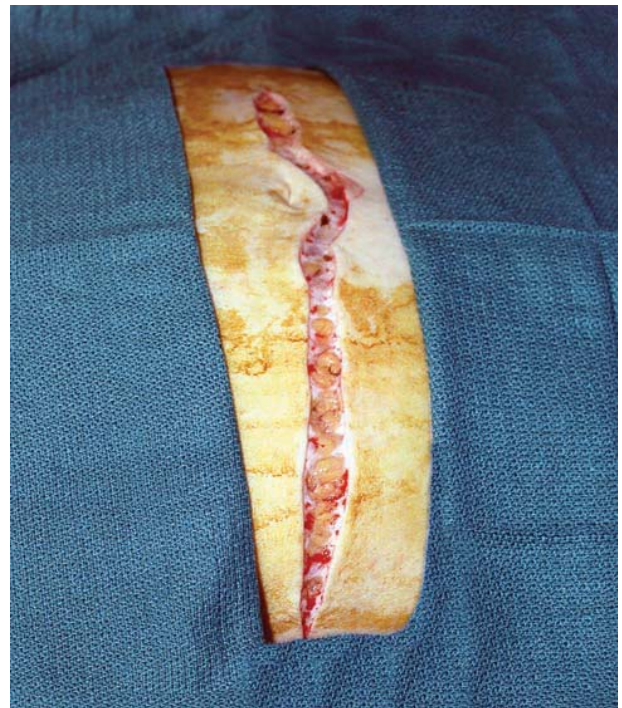

Figure 4.9. Abdominal incision.

A large vertical midline incision is necessary. If large-volume disease is not expected, the initial abdominal incision can be less generous and extended later in the procedure if needed. The amount of abdominal distention and ascites in this patient was consistent with the patient's preoperative imaging studies; therefore, a fairly large incision extending from the symphysis pubis to around and superior to the umbilicus was made. Occasionally, it may be necessary to excise the umbilicus if it is infiltrated with tumor.

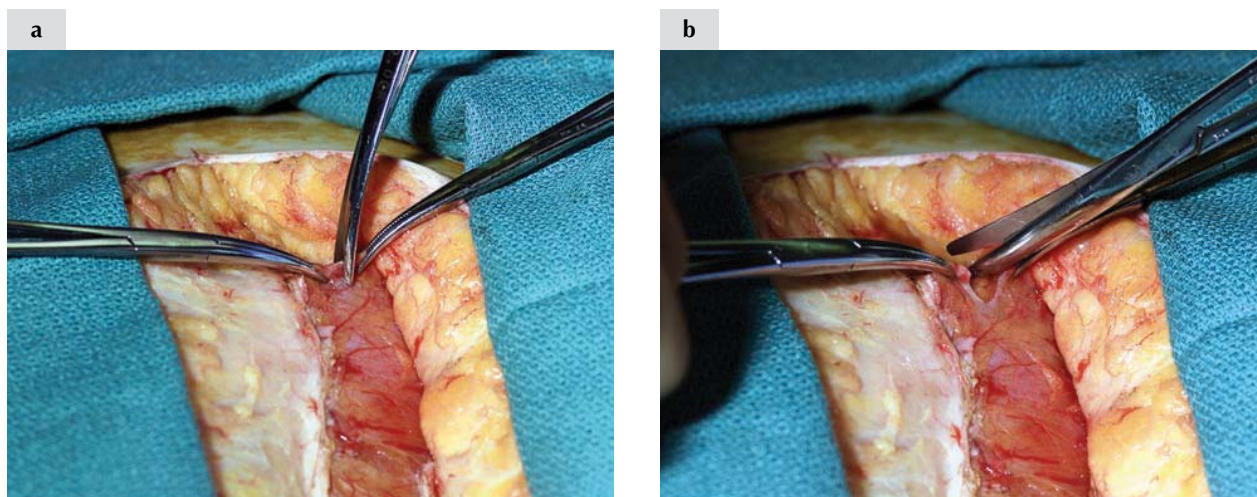

Figure 4.10. Entering the peritoneum.

The peritoneal cavity is entered carefully to prevent spillage of ascites. In this figure, the abdominal incision has been taken down to the level of the peritoneum. (a) A hyperemic peritoneum is grasped with clamps in the midline and incised using Metzenbaum scissors. (b) The clamps are left in place to provide gentle traction on the peritoneum to prevent spillage during aspiration of the ascites. This peritoneal incision is then extended just enough to allow entry of a pool suction tip.

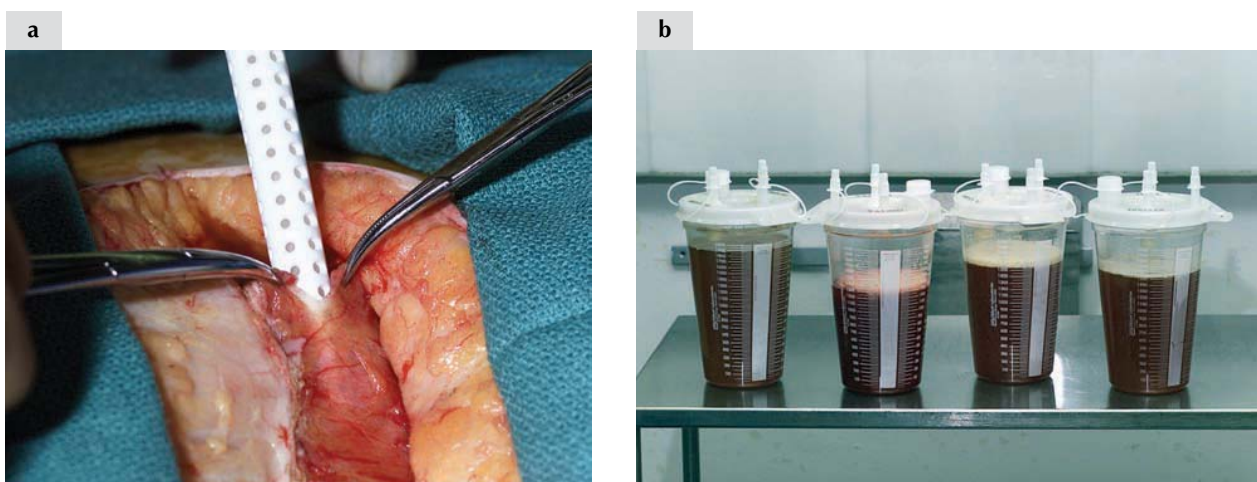

Figure 4.11. Drainage of ascites.

(a) The pool suction tip is passed through the newly created peritoneal incision while still grasping the peritoneum with clamps. The peritoneum is then sharply incised, using either scissors or electrocautery, along the full length of the abdominal incision after all the ascites has been drained. In cases with large-volume ascites, two suction apparatuses set up prior to entering the peritoneum are useful in preventing spillage and in preventing delays when changing the suction canisters. (b) Nearly 8 L of ascites were drained from this patient. The color of the ascitic fluid can vary from clear to straw-colored or blood-tinged. Occasionally, the ascites will contain frank blood, which is usually due to recent bleeding from tumor implants.

Diaphragmatic stripping

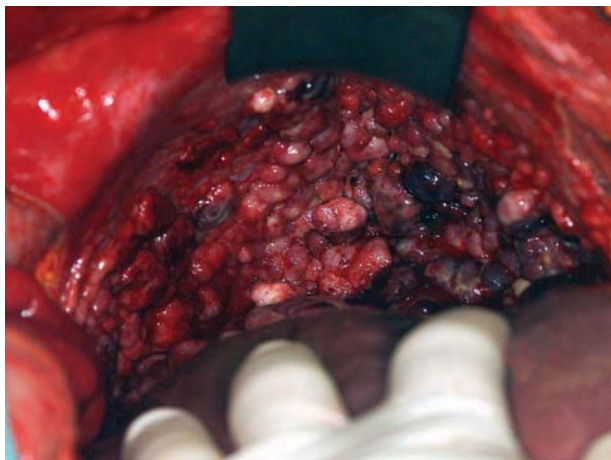

Figure 4.12. Diaphragmatic plaque.

The right diaphragm is most often involved, and may have either nodular or plaque-like metastatic tumor implants, as can be seen in this image. Initially, the liver is mobilized solely by the caudal retraction with the surgeon's hands. This is adequate for focal, limited, superficial anterior nodules, or for small plaques. The midline abdominal incision usually needs to be extended to the xiphoid process in order to reach the diaphragm. It may be necessary to extensively mobilize the liver in order to completely strip all disease off the diaphragm. The falciform ligament should be transected all the way to the coronary ligament and held for traction. Dividing the right triangular ligament can provide additional medial mobilization and access to the posterior aspect of the diaphragm. Fixed retraction and adequate lighting are invaluable during this part of the procedure. A well-positioned Bookwalter retractor is often sufficient; however, the Goligher retractor, with or without a Balfour retractor, or the Omni retractor, provides excellent exposure.

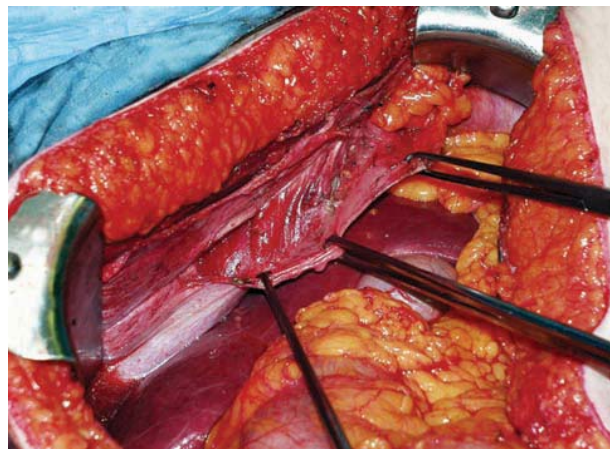

Figure 4.13. Entering the retroperitoneum.

The peritoneum overlying the anterior diaphragm is incised along the costal margin or more proximally if necessary. Allis clamps are then used to grasp the free peritoneal edge, and the plane between the peritoneum and diaphragm is developed sharply with electrocautery or scissors. This dissection can occasionally be accomplished with blunt dissection using a free hand, while traction on the peritoneum is maintained with the other hand. This may not be possible if the tumor has extended into or through the diaphragm.

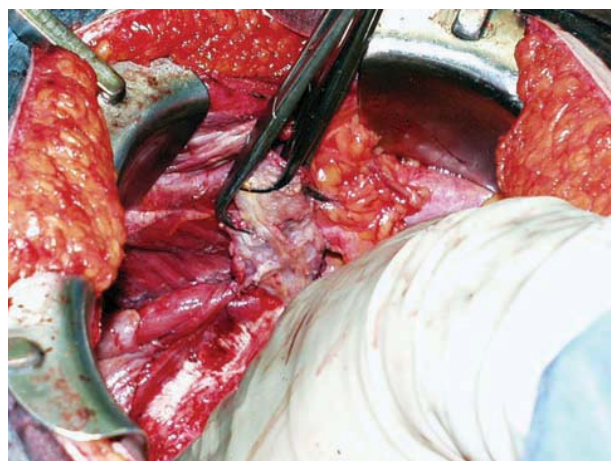

Figure 4.14. Diaphragm peritonectomy.

The involved peritoneum is excised once it is completely dissected off the diaphragm: care should be taken to ensure hemostasis. Allis clamps or right-angled clamps help to maintain traction on the specimen during dissection. The specimen can be removed en bloc if feasible; however, segmental resection is appropriate to improve visualization. A partially resected specimen may impair access to the remainder of the diaphragmatic disease.

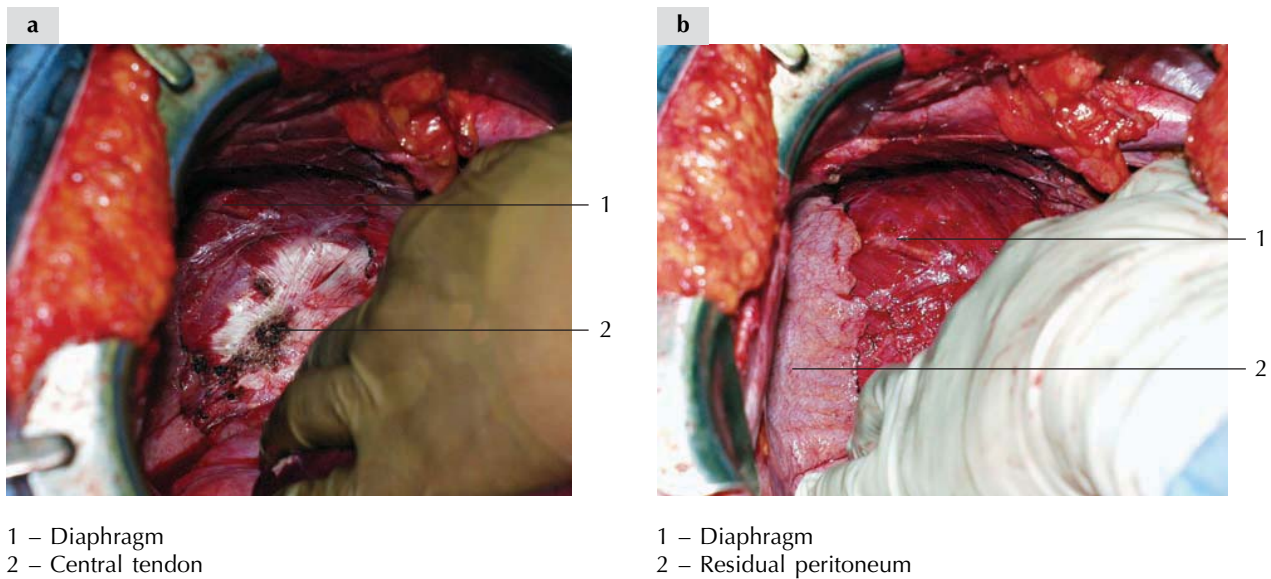

Figure 4.15. Stripped diaphragm.

(a) After the involved diaphragmatic peritoneum is completely removed, the muscular and tendinous portions of the diaphragm can be seen. The white portion is the central tendon of the diaphragm and is the most common area for perforation into the chest. (b) A partial peritoneal resection is appropriate for more limited disease. The integrity of the diaphragm can be checked visually for any obvious defects. Furthermore, saline placed in the area of dissection will help check for air bubbles during inspiration. If a hole is detected, a #14 Red Robinson or Foley catheter can be placed through the hole and a purse-string suture applied. The purse string is tied down as the catheter is removed. Alternatively, a chest tube may be placed in the operating room to clear the pneumothorax and drain any subsequent effusion. Hemostasis on the liver should be assured prior to completion of the procedure.

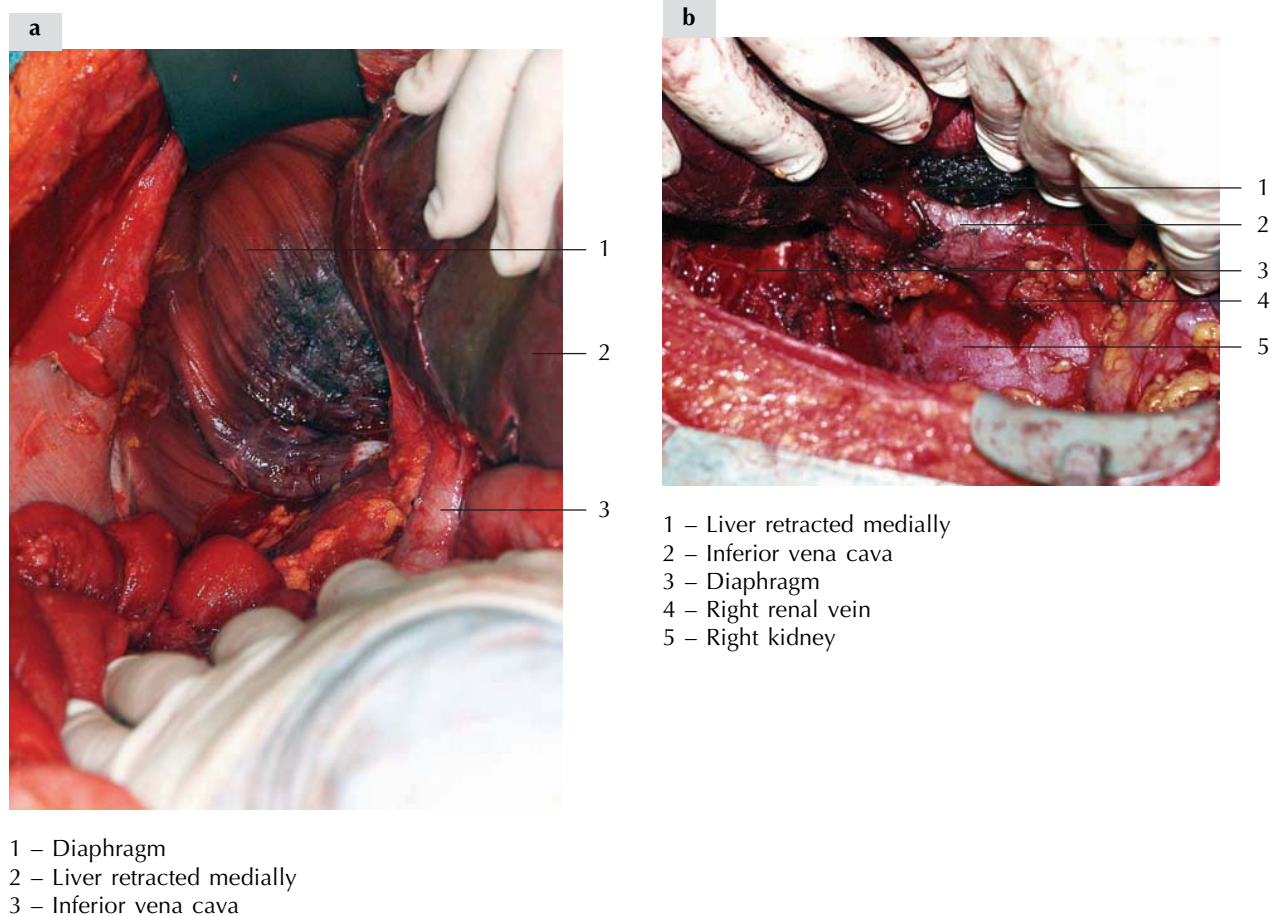

Figure 4.16. Hepatorenal recess.

(a) The liver has undergone extensive mobilization in order to reach the most posterior and lateral aspect of the diaphragm. The inferior vena cava can be seen entering the posterior aspect of the liver. (b) The dissection has been carried through Gerota's fascia, and the right renal vein can be seen entering the hilum of the right kidney. This patient had tumor extending from the diaphragmatic peritoneum onto Gerota's fascia. At the conclusion of the procedure, the patient had no gross residual disease.

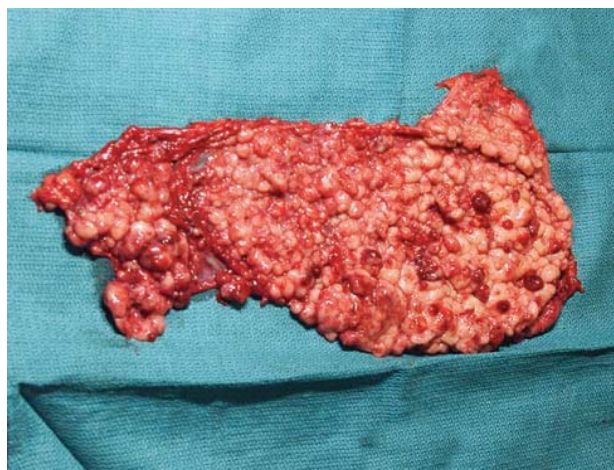

Figure 4.17. Specimen removed.

The involved diaphragmatic peritoneum is sent for routine pathologic analysis.

Low anterior resection and modified posterior exenteration



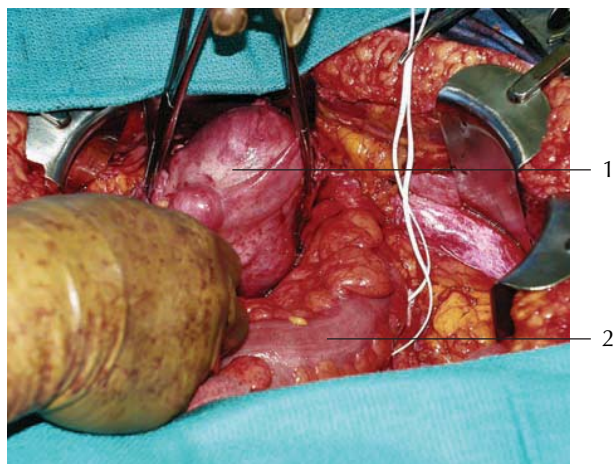

- 1 – Uterus
- 2 – Sigmoid

Figure 4.18. Initiating the resection.

The uterus and rectosigmoid are targeted for removal. Removal of the uterus en bloc with the rectosigmoid is referred to as a 'modified posterior exenteration'. Removal of the rectosigmoid by itself is a 'low anterior resection'. If the resection does not progress below the peritoneal reflection, then it is simply an 'anterior resection'. In ovarian cancer, the resection is almost always limited to above the pelvic diaphragm, resulting in sufficient rectal length to perform a stapled low rectal anastomosis. The development of the retroperitoneal space is the first part of the procedure. After entering the retroperitoneum, the ureters are identified and the infundibulopelvic ligaments are divided if the ovaries have not been previously removed.



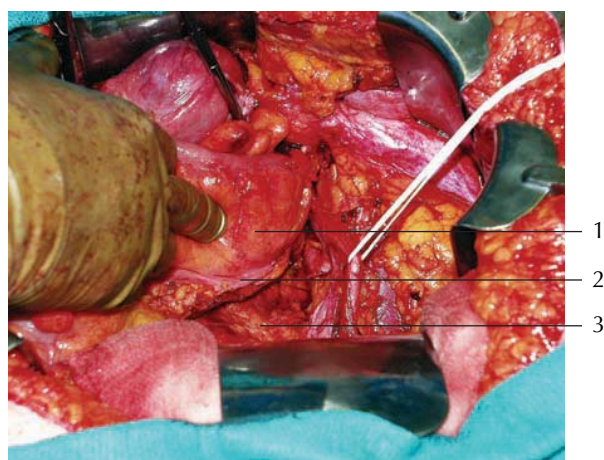

- 1 – Sigmoid
- 2 – Peritoneal reflection
- 3 – Presacral space

Figure 4.19. Developing the presacral space.

The presacral space is then developed with care to mobilize the sigmoid colon. Sharp dissection is used to ensure that the dissection takes place in the proper plane and the risk of presacral bleeding is minimized. If the plane of dissection remains above Waldeyer's fascia, presacral bleeding can easily be avoided. Bleeding from the sacral veins can be difficult to manage, as the vessels may retract into the sacral foramina. Sterile tacks or bone cement may be used to control such bleeding. Here, the rectosigmoid is seen being retracted anteriorly, with the ureter identified with a white vessel loop and the presacral space developed.

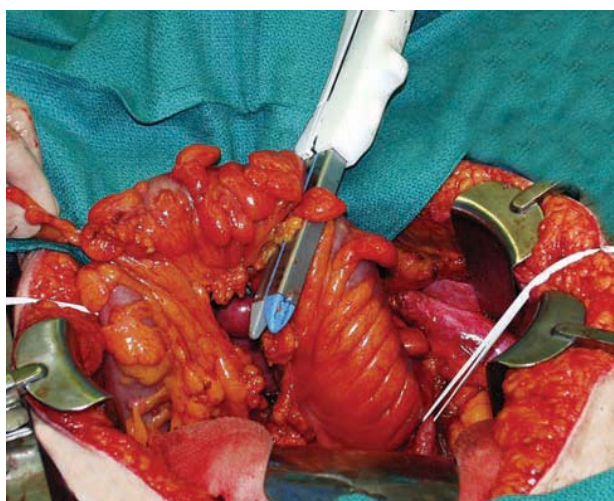

Figure 4.20. Transecting the bowel.

Usually, the vascular supply to the rectosigmoid is ligated and transected prior to dividing the colon. The inferior mesenteric artery can be ligated; however, it is our preference to selectively ligate the sigmoid branches and the superior hemorrhoidal artery, while leaving the left colic artery patent. If tumor is obscuring the sigmoid mesentery, this may not be possible. The sigmoid colon is freed of its peritoneal attachments and transected using a disposable stapling device. The point of transection should be proximal to the pelvic tumor and free of disease itself.

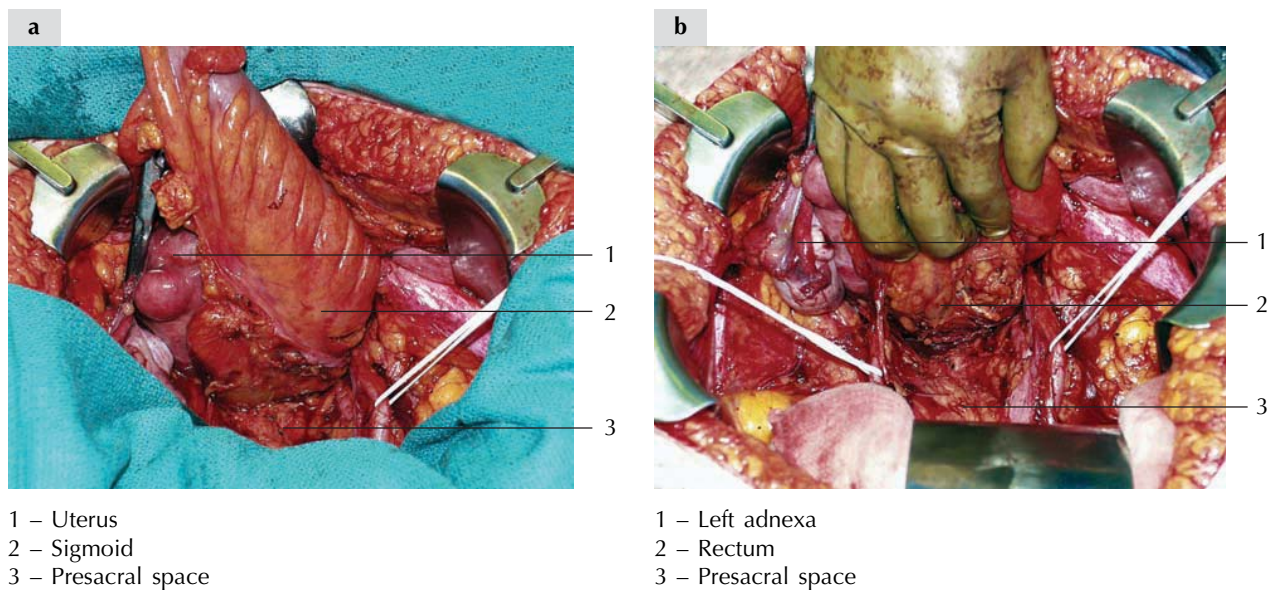

Figure 4.21. Presacral space.

Mobilizing the rectum from the sacral hollow further develops the presacral space. Once the major vascular pedicles have been ligated in the sigmoid mesentery, the presacral dissection is relatively bloodless if the correct plane has been found. The lateral rectal pillars do not contain perforating blood vessels. Continuing the dissection with electrocautery is sufficient, as only rarely will a vessel be encountered. (a) Elevating the sigmoid sharply will locate the areolar tissue to keep the dissection in the proper plane. (b) The ureters can serve as a guide for dissection as they should continually be released laterally.

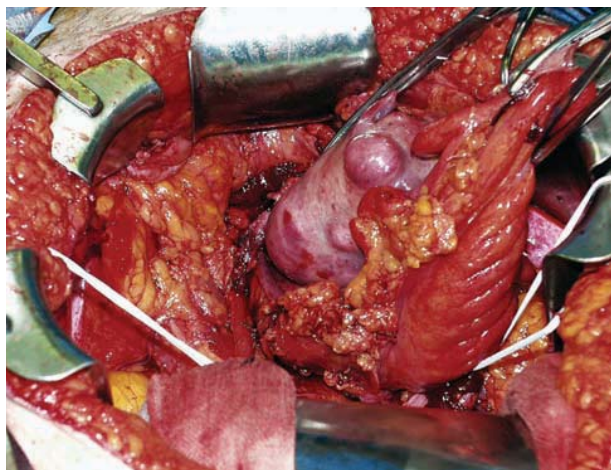

Figure 4.22. En bloc resection.

The uterus and colon are treated as a single unit. The uterus is freed from its surrounding attachments as described previously. When performing a modified posterior exenteration the uterine arteries are usually encountered as they traverse the ureters; they can be clamped, ligated, and transected at this level. The vesicouterine peritoneum is incised in the usual fashion and the bladder is mobilized as far caudally as possible.



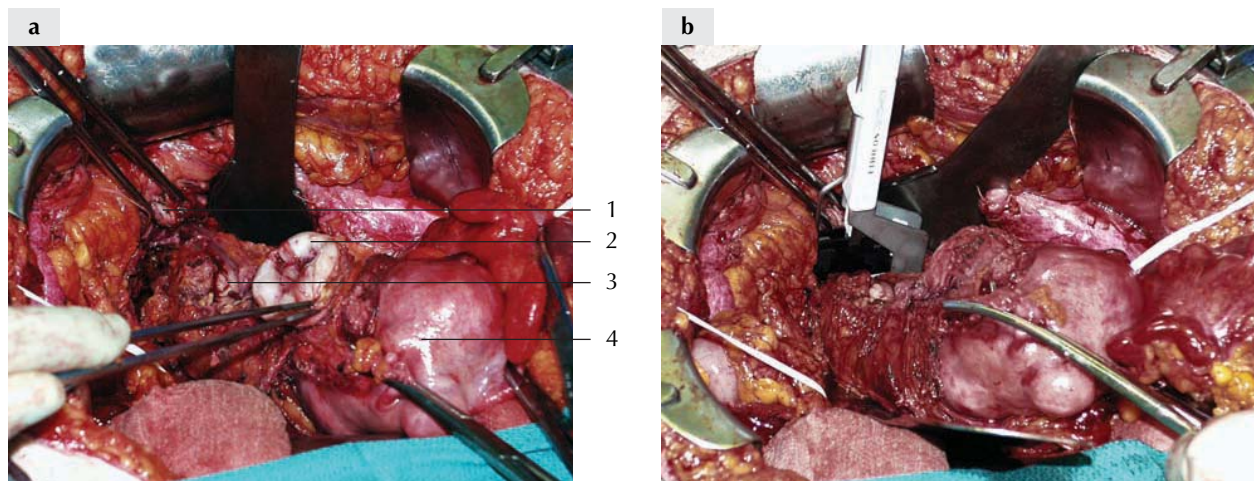

- 1 – Vaginal apex
- 2 – Cervix rotated cranially
- 3 – Cul-de-sac tumor
- 4 – Uterus

Figure 4.23. Modified posterior exenteration.

Once the bladder has been mobilized off the vagina and the rectum has been dissected below the tumor, the specimen can be removed. The rectal tube should be cleared of its mesenteric fat to allow for easier placement of the stapler. The rectal transection is the last part of the specimen removal and therefore a retrograde hysterectomy is performed. (a) The vagina is entered and the cervix is brought into the pelvis. Straight clamps are placed on the vaginal mucosa, which can be closed at this point or after the entire specimen is removed. (b) The rectum is then divided above the pelvic diaphragm with a linear stapler.

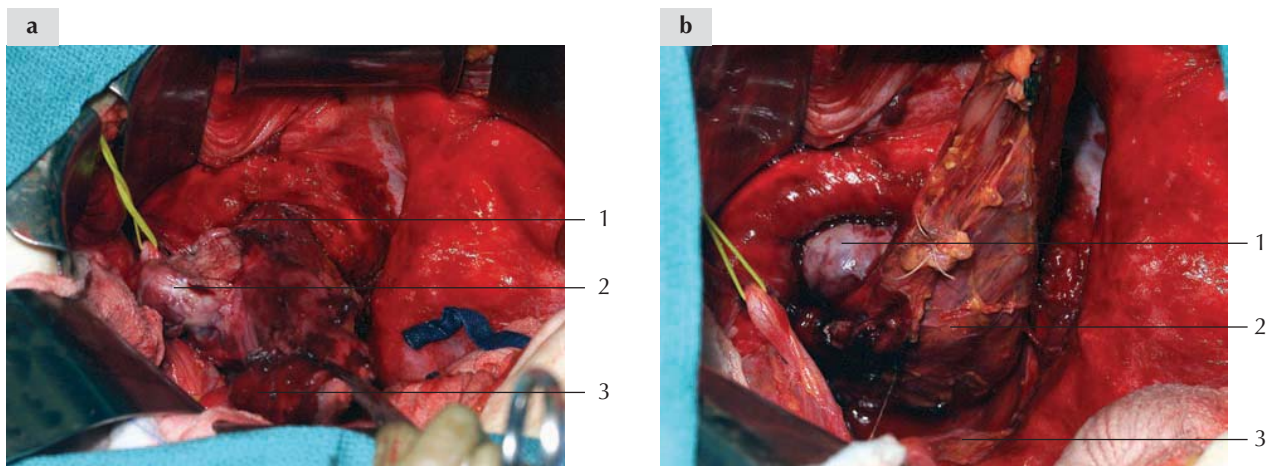

- 1 – Rectum
- 2 – Cul-de-sac tumor
- 3 – Sigmoid

- 1 – Cul-de-sac tumor
- 2 – Rectum
- 3 – Presacral space

Figure 4.24. Low anterior resection.

If the rectosigmoid resection is being performed for recurrent disease, the uterus and adnexa will have been removed previously. Shown here are anterior (a) and posterior (b) views of recurrent cul-de-sac tumor that is invading the rectosigmoid colon.



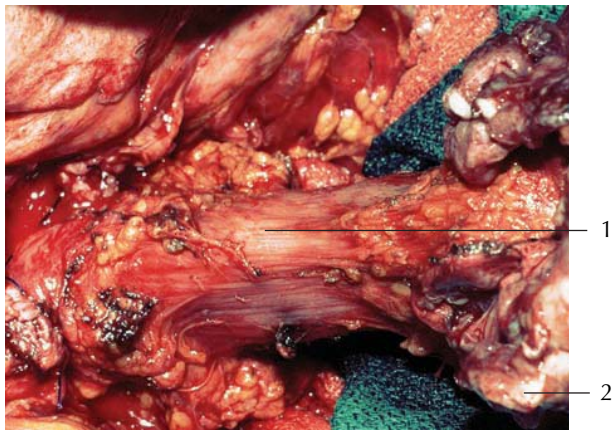

1 – Rectum
2 – Recurrent tumor

Figure 4.25. Prepared rectum.

The rectum is cleared of its mesenteric fat so that a stapler will fit across it without difficulty.

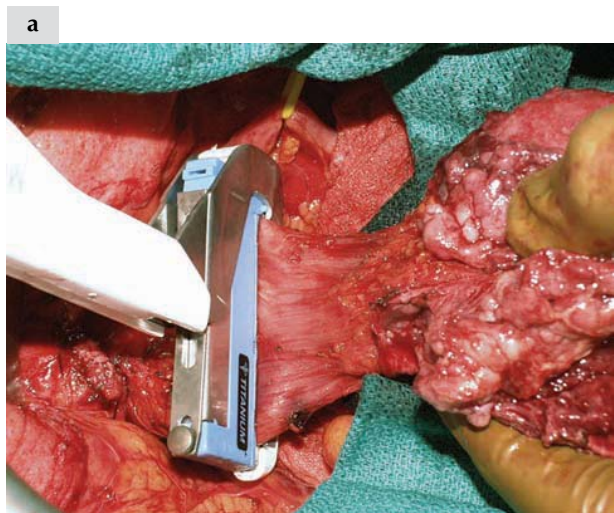

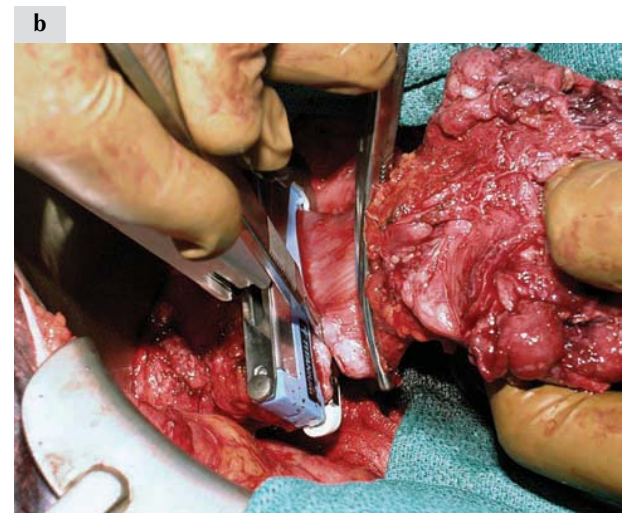

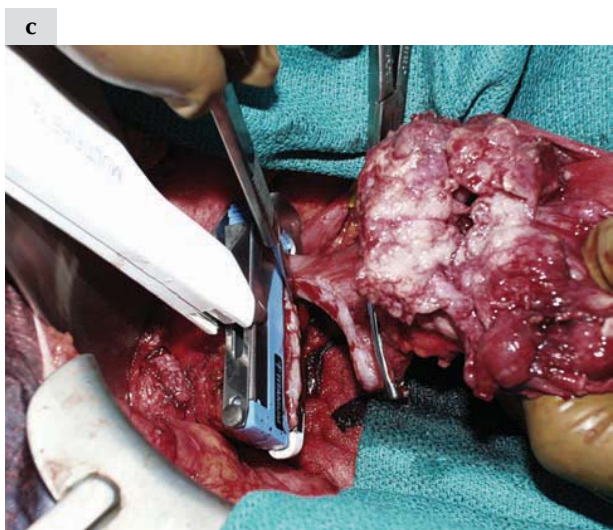

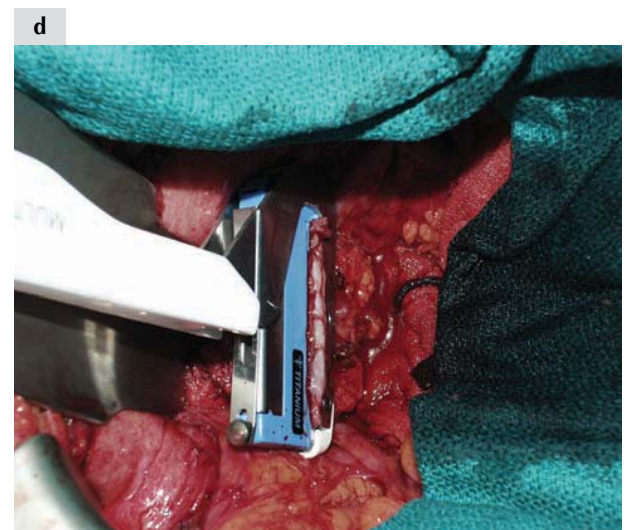

Figure 4.26. Dividing the rectum.

(a) The linear stapler is placed across the rectum and closed. (b) A large Kocher clamp or similar is placed across the proximal rectum to prevent spillage. The stapler is fired but not released. (c) The rectum is then incised using a scalpel along the superior edge of the stapler. The specimen is removed and placed off the operative field. (d) The stapler can then be released.

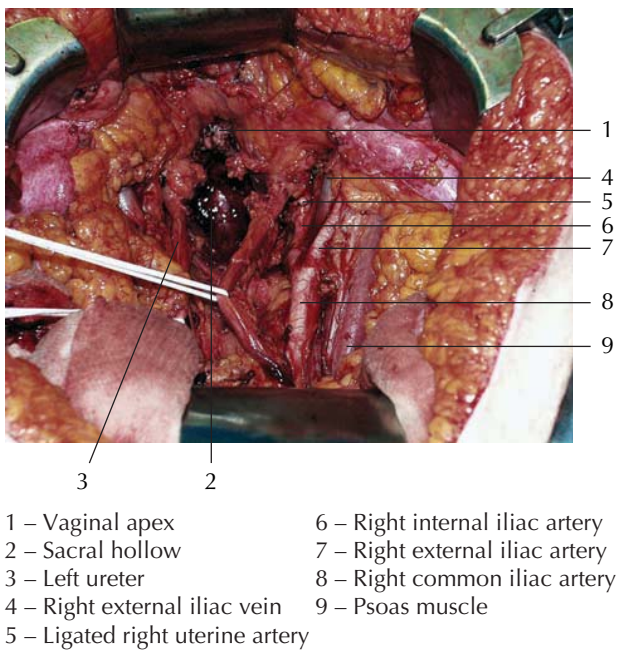

Figure 4.27. Pelvis.

Here, the pelvis is seen as it appears after removal of the specimen. The ureter is retracted medially and the normal pelvic anatomy is exposed.

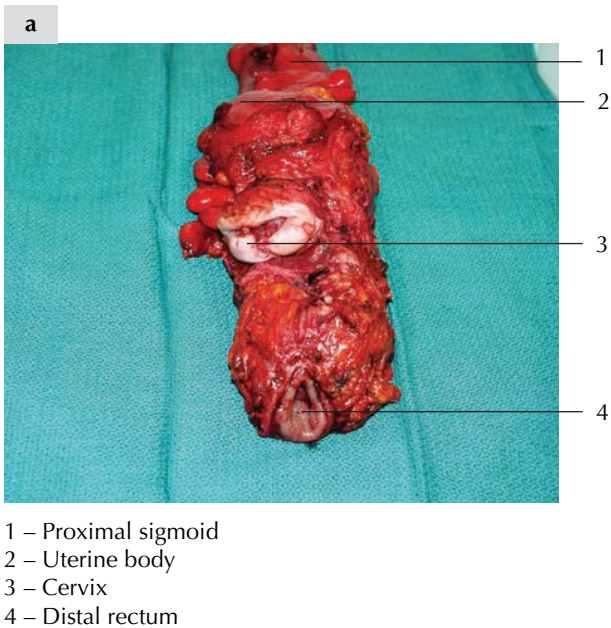

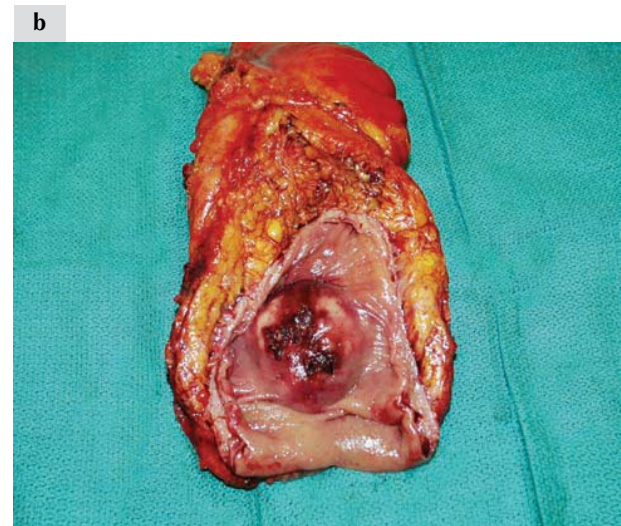

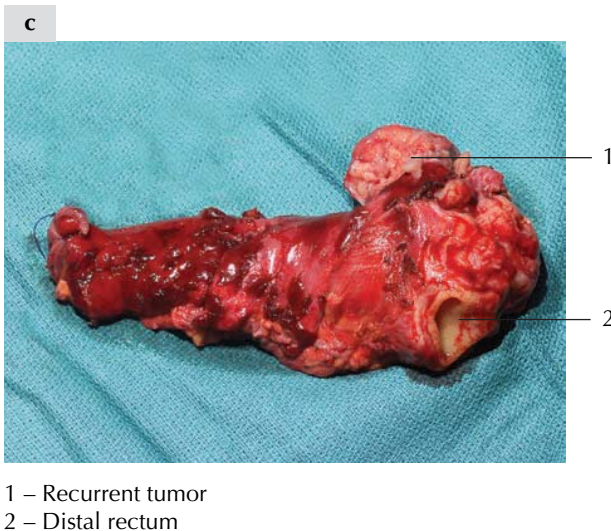

Figure 4.28. Modified posterior exenteration and low anterior resection specimens.

(a) Shown is the en bloc modified posterior exenteration specimen consisting of the uterus and rectosigmoid. (b) The distal rectum opened with tumor invading from the posterior cul-de-sac through the rectal mucosa. (c) In a low anterior resection, the uterus has been previously removed and the tumor can be seen within the diseased rectosigmoid.

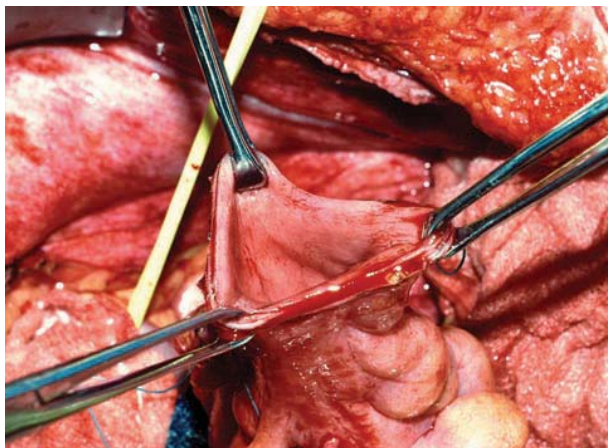

Figure 4.29. Opening the bowel.

The previously stapled end of the sigmoid is opened by excising the staple line with a knife or scissors. The opened bowel should be healthy, appearing with viable mucosal tissue.

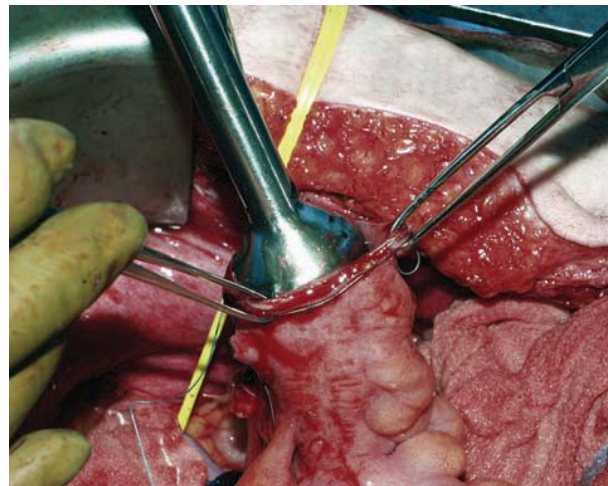

Figure 4.30. Rectal sizing.

A purse-string suture is placed around the open sigmoid with either a hand suture or an auto-purse-string device. A non-absorbable 2-0 suture on a small needle should be used. Rectal sizing is then used to determine the proper stapler diameter. The largest sizer that will fit without difficulty should be used.



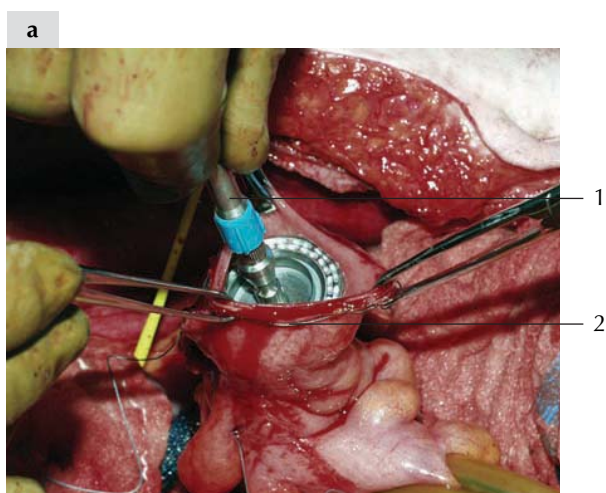

- 1 – Anvil
- 2 – Purse string

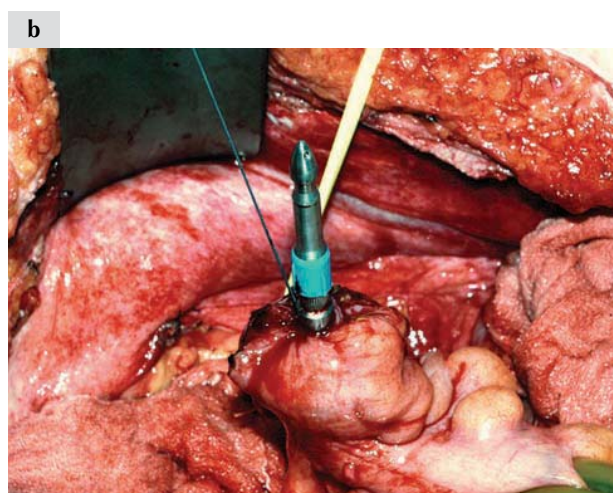

Figure 4.31. Placing the anvil.

(a) The anvil is placed into the open end of the sigmoid colon. (b) The previously placed purse-string suture is securely tied to the shaft of the anvil to bring in the edges of the colon. If the suture is not tied tightly, the bowel edge may retract when compressed by the stapler, leading to a defective anastomosis.



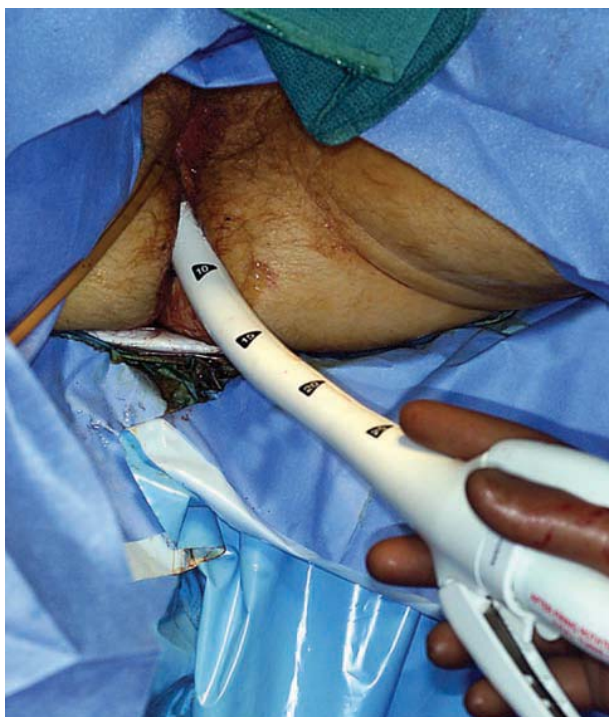

Figure 4.32. Transrectal stapler.

The shaft of the circular end-to-end anastomosis (EEA) stapler is lubricated after the removable trocar has been inserted into the cartridge head and fully retracted. It is then passed through the anus and advanced to the staple line of the distal rectum. The trocar is then advanced until it pierces through the rectal staple line. Once fully extended, the trocar is grasped and removed with a clamp through the abdomen. The trocar and clamp should be placed off the operative field as they are contaminated from passage through the rectum.

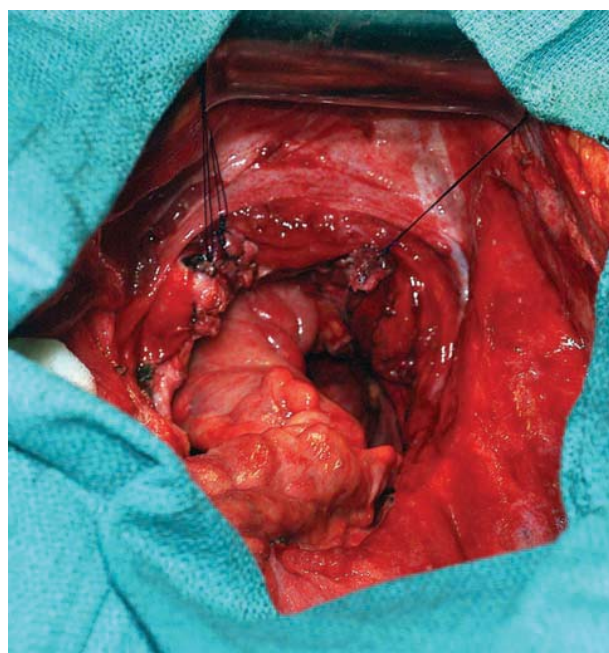

Figure 4.33. Anastomosing the bowel.

The trocar is passed through the rectal staple line and engaged with the cartridge head. The stapler is then locked and fired, simultaneously stapling the anastomosis and removing the intraluminal tissue. Once the fired stapler is removed, the colorectal anastomosis is complete. The anastomosis can be examined with a rigid proctoscope and insufflated with air to check for leaks. If the pelvis is filled with saline, any air leak will result in bubbles through the saline.



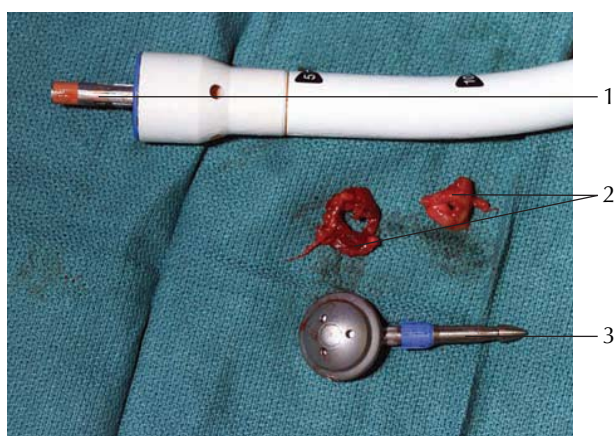

- 1 – Retractable stalk for disposable trocar
- 2 – Complete doughnuts
- 3 – Anvil

Figure 4.34. Colorectal anastomosis.

A colorectal anastomosis is commonly performed with a circular end-to-end anastomosis (EEA) stapler. The EEA stapler consists of a handle with safety release (not shown), a cartridge head, and an anvil with a trocar. There are centimeter markings on the shaft to help determine the level of the anastomosis. The stapler simultaneously staples and excises excess tissue from the inverted anastomosis. The two excised specimens are referred to as 'doughnuts' and should be examined for completeness. If they are complete, it is unlikely that there is any unopposed tissue at the anastomosis site. The use of disposable stapling instruments has made performing such anastomoses more rapid and efficient. These benefits are particularly appreciated when they are conducted as one of several radical procedures in the surgical cytoreduction of an individual patient.

End colostomy



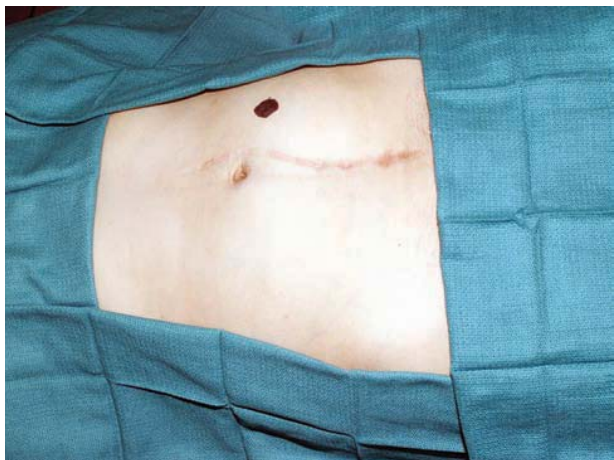

Figure 4.35. Stoma.

An enterostomal therapist preoperatively marks the patient to serve as a guide when creating the stoma. Generally, the stoma is placed midway between the umbilicus and the anterior superior iliac spine: it should come out through the rectus muscles. It is helpful to mark the patient prior to surgery, with the patient in a variety of positions. This will allow the patient to participate in the location of the stoma and allow her to meet the enterostomal therapist prior to the procedure. If the patient does not have a prior midline incision that goes around the umbilicus, it is prudent to place the incision to the right of the umbilicus so that the left-sided colostomy is ultimately further away from the incision. If the patient has a previous high midline incision, it is not a good idea to create a second scar on the opposite side of the umbilicus.



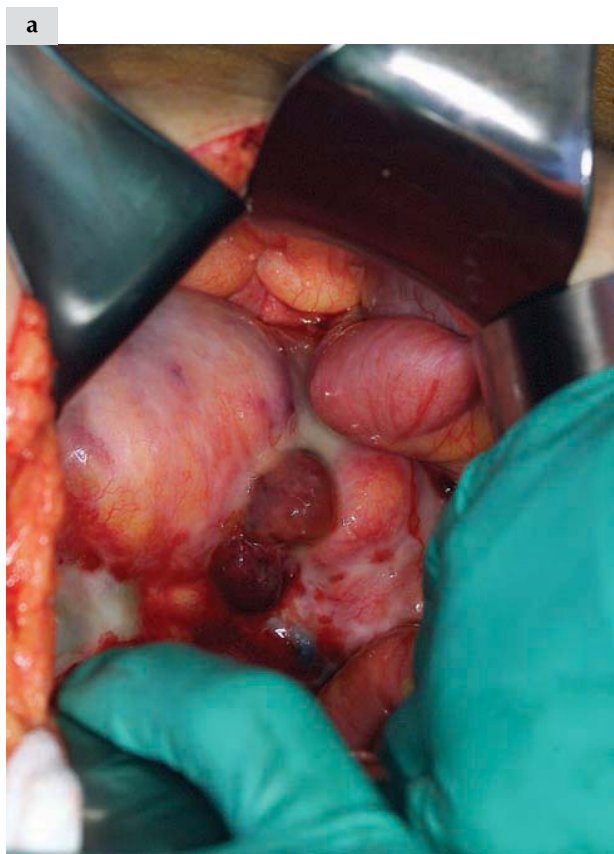

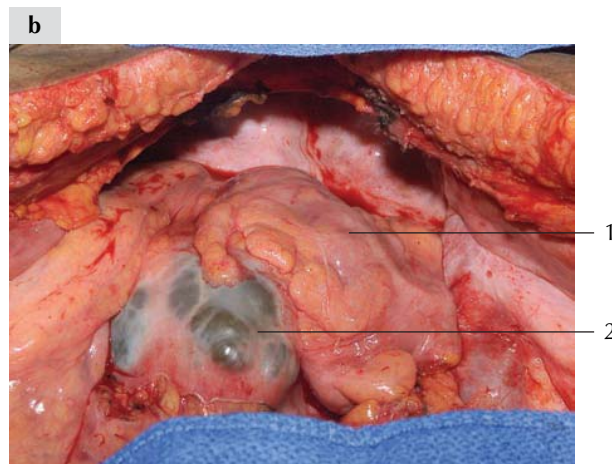

- 1 – Sigmoid
- 2 – Recurrent pelvic tumor

Figure 4.36a,b. Pelvic tumor.

In advanced ovarian cancer, an end colostomy is created when a low rectal anastomosis is not technically feasible. Reasons to create an end colostomy at the time of primary surgery would include inadequate mobilization of the sigmoid colon to allow for a tension-free anastomosis, inadequate bowel preparation, the need to limit operative time due to significant medical co-morbidities or instability under anesthesia, or poor vascular supply to the anastomosis. In recurrent ovarian cancer, an end colostomy is often created when a large unresectable pelvic tumor is the cause of a large-bowel obstruction, as shown here. Thus, an end colostomy may be part of a modified posterior exenteration, a low anterior resection, secondary cytoreduction, or surgery for large-bowel obstruction.

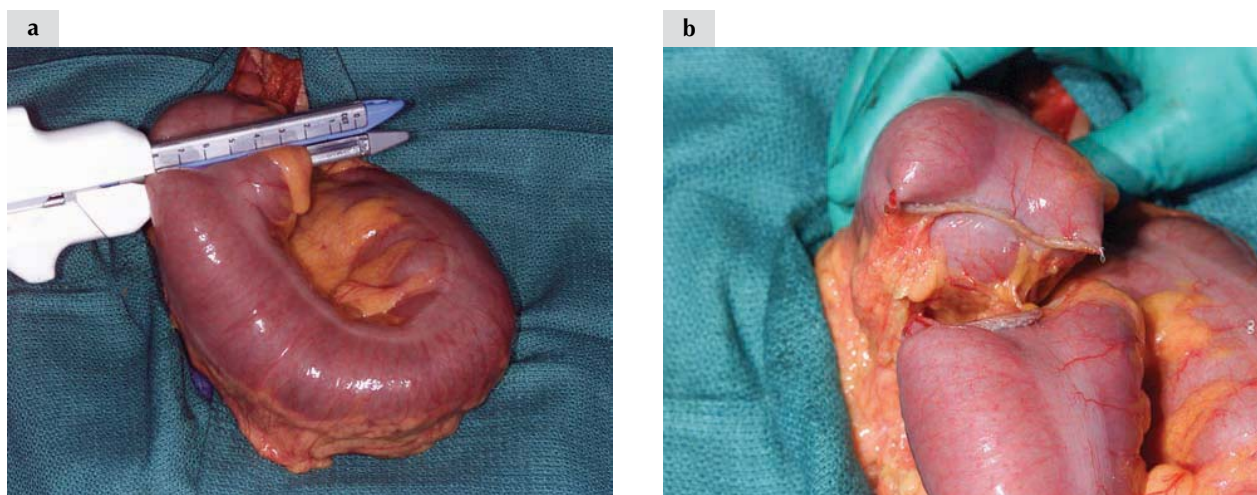

Figure 4.37. Transecting the colon.

A disease-free area for dividing the colon is chosen. A small defect is created in the mesentery close to the colon. Any excess fat or epiploicae can be removed at this point or prior to maturing the colostomy. The colon is then transected with a disposable stapler. This procedure can be easily accomplished with a scalpel to transect the bowel and a non-crushing clamp to prevent spillage. With current technology, however, a disposable stapler results in a faster and safer procedure for the patient and the surgeon. (a) An 80-mm gastrointestinal anastomosis (GIA) stapler is placed across the large intestine and then closed with the colon completely within the cut line on the instrument. The stapler is fired in a firm continuous motion, which simultaneously staples and divides the colon. (b) The divided ends are then inspected for defects and hemostasis.

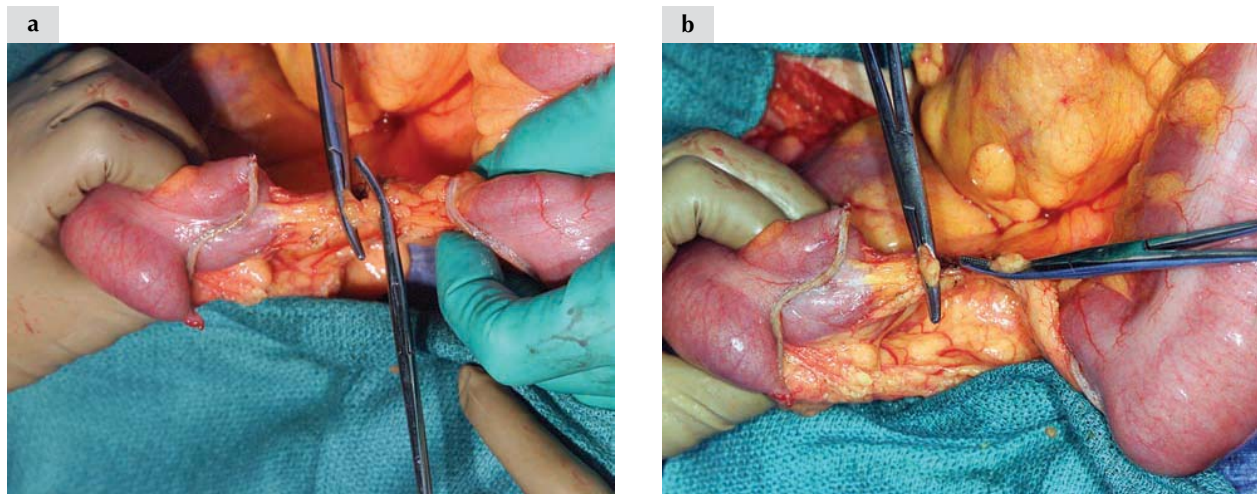

Figure 4.38a,b. Mobilization.

The mesentery is divided to reduce any tension on the portion of the colon that will be brought through the skin. Tension on the colostomy can lead to subsequent stomal retraction. Mobilization is accomplished by successively clamping, cutting, and ligating the colonic mesentery.

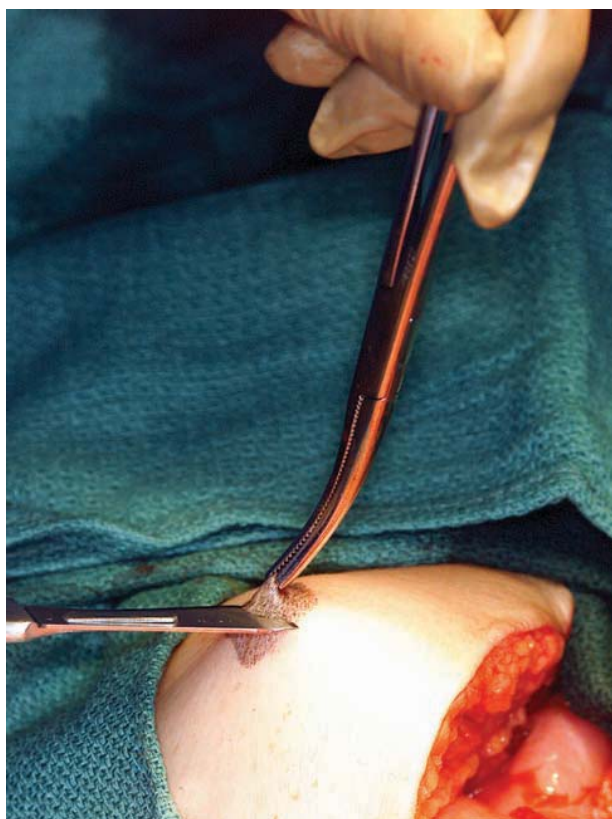

Figure 4.39. Making the stoma.

The skin is grasped with a Kocher or similar traumatic clamp. A 2–2.5 cm circle of skin in the center of the previously marked spot is excised using a knife. The scalpel is held parallel to the abdominal wall in order to create a symmetric ostomy. This site should overlie the rectus muscle so that the bowel can be brought out through the belly of the rectus. Often, the preoperative marking is useful to determine the vertical positioning of the stoma to avoid placing it at the waistline or in body folds; however, the horizontal placement of the stoma should be determined at the time of the procedure so that it is through the rectus muscle and not too close to the incision. By placing the bowel through the rectus muscle, the risks of prolapse and herniation are minimized. The resulting defect should be about the size of a US quarter, which is 2.5 cm in diameter. In general, the stoma site ends up being larger than expected. Should the site be too small to fit the colon through, it can always be enlarged, which is much easier than trying to taper a stoma site that is too large from the outset. Furthermore, the colon is usually edematous from handling any manipulation, so a snug ostomy is preferred to prevent subsequent prolapse when the edema resolves.



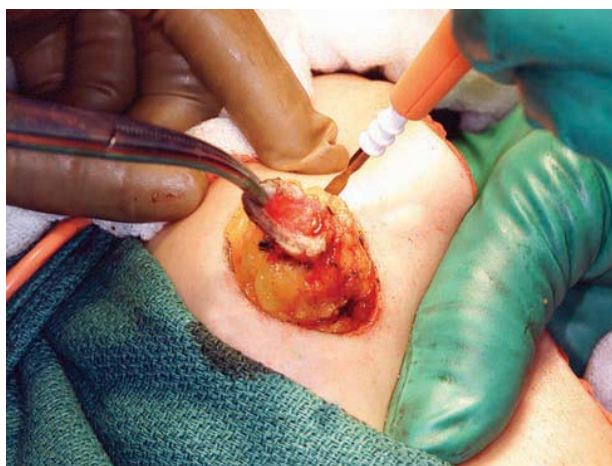

Figure 4.40. Removing the subcutaneous tissue.

The subcutaneous tissue and fat can be bluntly dissected, especially in thin patients. Here, the subcutaneous tissue is excised down to the anterior rectus fascia using electrocautery as traction is maintained with the clamp. Clearing the subcutaneous tissue is not absolutely necessary, but will help to mature the colostomy and facilitate suture placement.



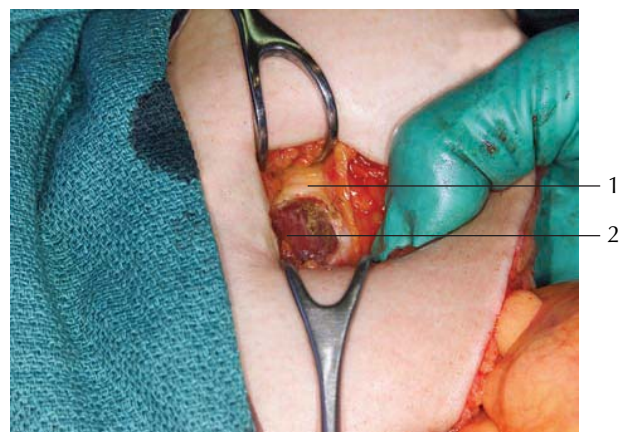

- 1 – Anterior rectus sheath
- 2 – Rectus abdominus

Figure 4.41. Incising the anterior rectus fascia.

A cruciate incision is made in the anterior rectus fascia. This incision should also be made conservatively, as it can easily be stretched with instruments or manually as needed to result in the proper side stoma. When completed, the rectus muscle is seen through the defect in the fascia.

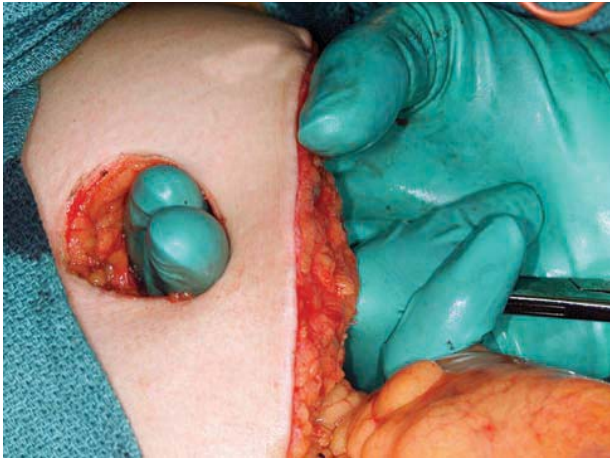

Figure 4.42. Sizing the stoma.

The rectus muscle is separated bluntly, and the posterior fascia (if present) and the peritoneum are incised sharply or bluntly. It is important to align the skin and fascia from the abdominal incision at the level of the stoma to prevent angulation of the colon as it traverses the anterior abdominal wall. The stoma site can be stretched bluntly until it accommodates two normal-sized fingers. If this is not possible to accomplish bluntly, additional fascia can be incised or additional skin can be excised.

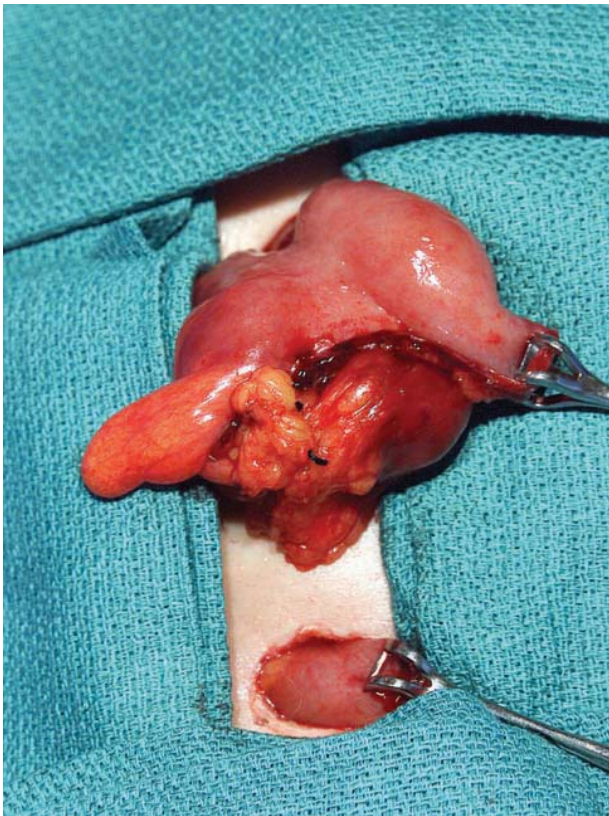

Figure 4.43. Exteriorizing the colon.

Using a Babcock clamp, the afferent limb of the divided colon is brought through the newly created abdominal passage. In general, the bowel should be pushed rather than pulled through the abdominal wall. If the bowel does not come through the stoma easily, the mesentery may be too short or the ostomy may be too small. If the bowel comes through the stoma too easily, tapering may be required to prevent subsequent prolapse or herniation. Excessively redundant fat or epiploicae can be excised, but it is important not to clean the bowel too much as this may lead to devascularization. If a small, unobstructed distal rectum is present, it can be left closed as a Hartmann pouch. Usually, a non-absorbable monofilament suture is placed at the apex of the rectal stump and left very long. This is helpful when searching for the rectal stump at the time of rectal reanastomosis. If operating for a large-bowel obstruction, the distal rectosigmoid may be obstructed. In this case, a mucous fistula should be brought out through a small circular incision in the lower quadrant. Only the corner of the distal bowel needs to come through the abdominal wall to create a mucous fistula.

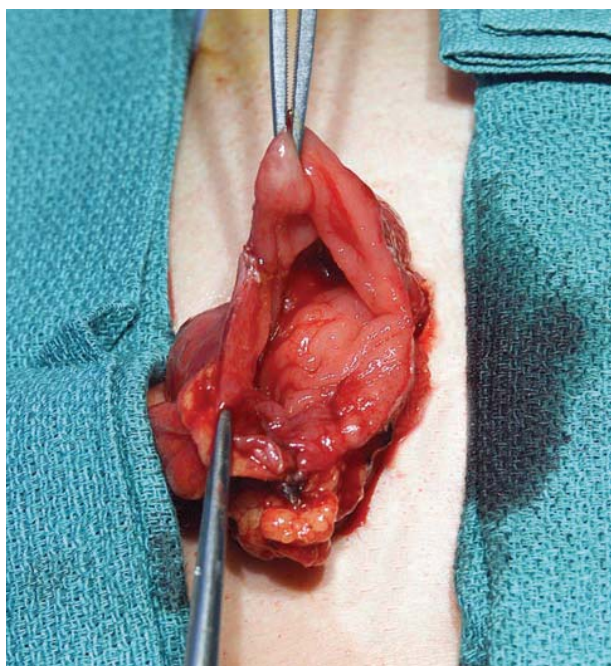

Figure 4.44. Opening the colon.

Towels or laparotomy pads are placed around the exteriorized colon. The entire staple line of the colon is excised sharply with a scalpel or scissors. Electrocautery is not used to open the colon due to the small risk of combustion from methane gas that can accumulate within the large intestine. A pool suction tip should be ready in case bowel contents begin to spill. They can be suctioned and/or collected with towels and pads. For this reason, the colon is opened only after the abdominal incision has been closed. The distal edge should be pink to ensure that the vascular supply has not been compromised. If a small portion is dusky, it can usually be excised; however, if a major portion is very dark, the entire colostomy may need to be revised.



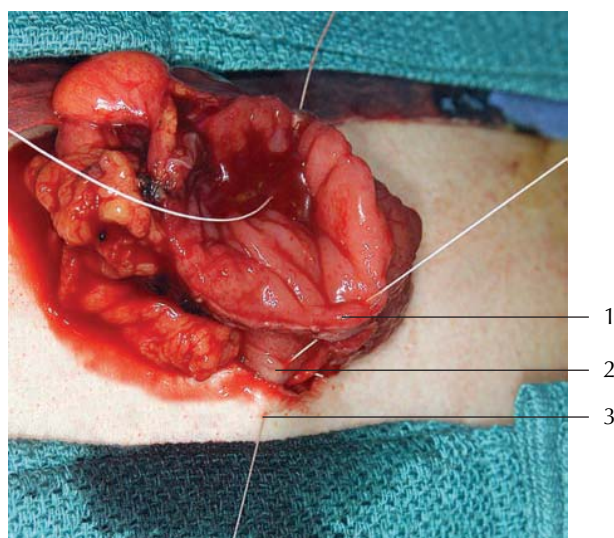

- 1 – Suture through full thickness of bowel
- 2 – Suture through seromuscular layer only
- 3 – Suture through full thickness of skin

Figure 4.45. Suturing the stoma.

The stoma can be secured using a 4–0 absorbable suture. The first sutures are used to evert the colostomy. The suture is passed through the full thickness of the distal colonic mucosa, a seromuscular portion of colon is then incorporated approximately 1–2 cm from the distal edge, and finally the suture is brought through the skin. The suture brought through the skin can be placed either subcuticularly or at full thickness. If it is placed through the full thickness of the skin, it should be very close to the stomal site. When tied, the colonic mucosa should overlie the skin edge. If the skin overlies the colonic mucosa, a fibrotic ridge may form. Typically, four everting sutures are placed in a circumferential manner at equal distances. Usually, one or two simple sutures are placed in between the everting sutures. These incorporate the full thickness of the bowel and the skin only. The deeper seromuscular portion that was included in the everting sutures is excluded at this point. If the full thickness of the bowel is not included, the peritoneum may sink into the stoma and lead to an uneven mucosal–cutaneous bridge. The final product has sutures that are approximately 1 cm apart.



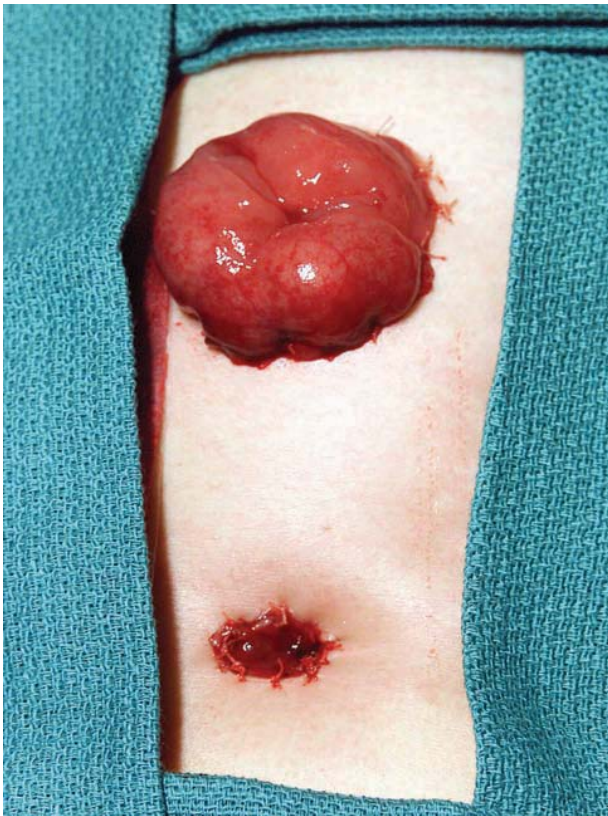

Figure 4.46. Completed stoma.

Placement of the sutures as described above leads to the formation of a protruding stoma often referred to as a 'rosebud'. The completed stoma is viable and patent. Patency should be assessed by gently introducing a small finger into the stoma. It should pass down to and through the level of the fascia. If it is constricted, the vascular supply may be compromised. The colonic mucosa should be pink. The mucous fistula is opened and sutured to the skin with simple sutures. No eversion of the mucous fistula is necessary. Usually, the mucous fistula has minimal output for several weeks and then will dry up and often close spontaneously. After several weeks, nothing more than a small adhesive bandage is required to cover the mucous fistula.

Small-bowel resection and ileostomy



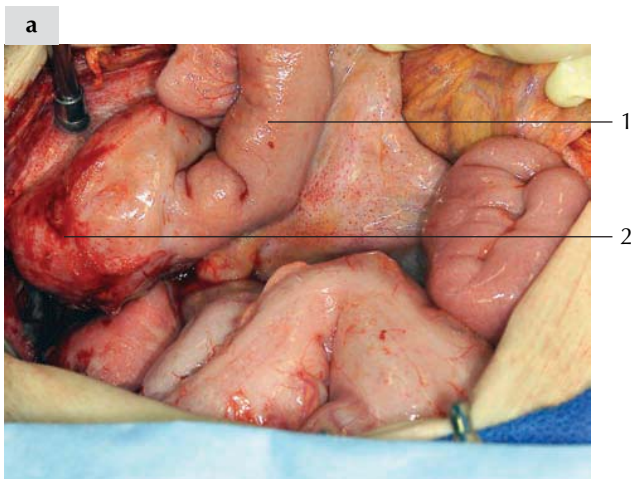

- 1 – Small bowel
- 2 – Recurrent tumor



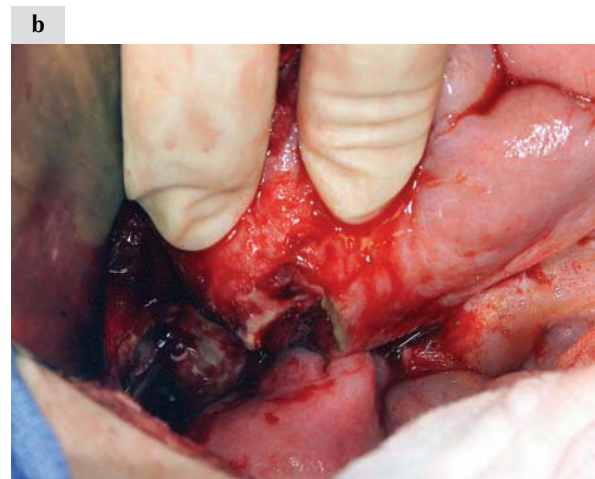

Figure 4.47a,b. Small-bowel tumor.

Tumor can be seen on the small bowel. In this patient, it was causing a chronic partial small-bowel obstruction, and extensive abdominal disease was also present. Choices for therapeutic intervention include small-bowel resection with reanastomosis or end ileostomy. If the distal bowel is not obstructed, reanastomosis is usually the treatment of choice. Occasionally, with very advanced disease, an ileostomy needs to be created. If a distal small or large bowel is present, a mucous fistula should be made.

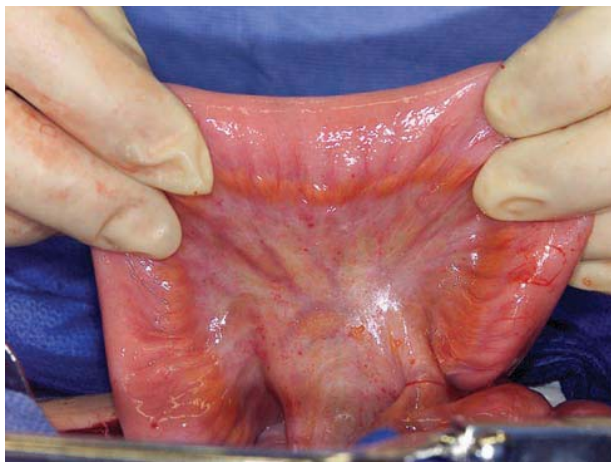

Figure 4.48. Selecting a site for transection.

A portion of small bowel proximal to the disease is selected for transection. The selected area should contain healthy bowel with sufficient mobility to reach the anterior abdominal wall without tension for the creation of an ileostomy or to allow the approximation of both bowel ends. These are more significant issues in obese patients.

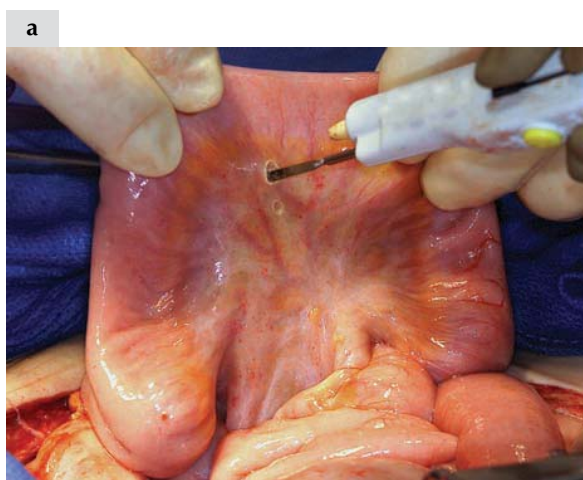

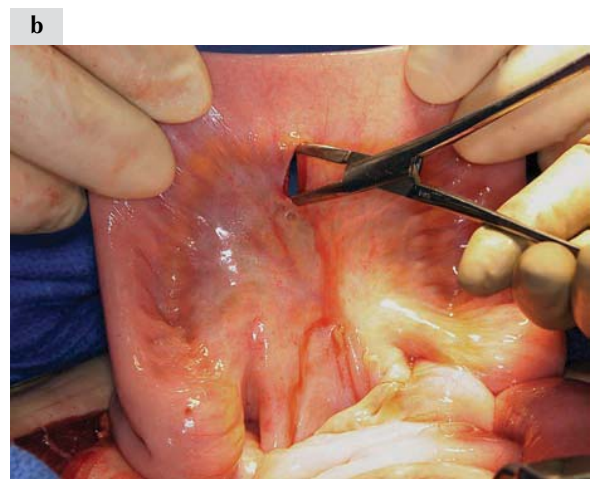

Figure 4.49. Creating an enteromesenterotomy.

(a) A defect is created in the mesentery just adjacent to the mesenteric border of the bowel. This can be accomplished using scissors, electrocautery, or a fine-tipped clamp. (b) The defect is then bluntly developed to allow for the introduction of a stapling device. To perform a bowel resection, a second site distal to the obstruction is created and the intervening bowel is then removed after resecting the mesentery.

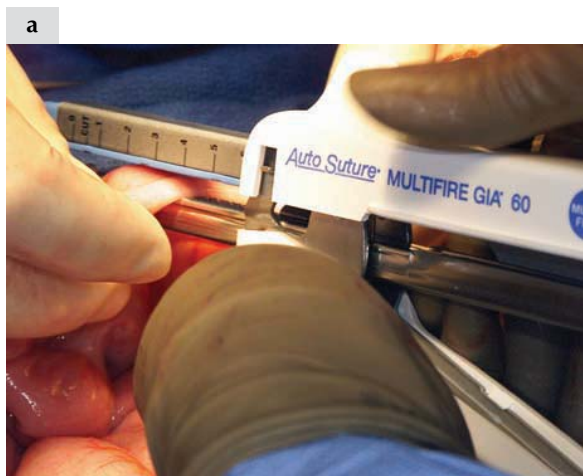

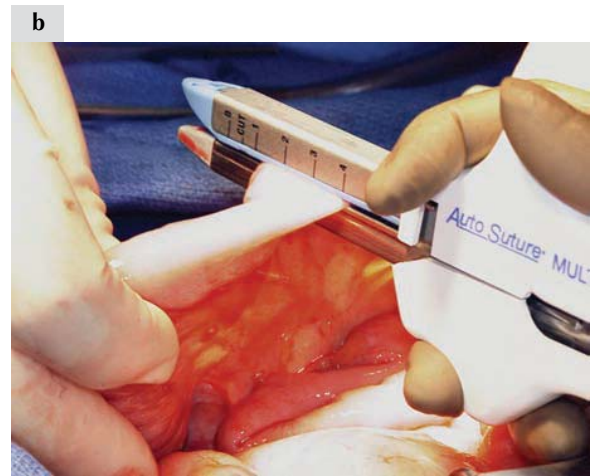

Figure 4.50. Transecting the bowel.

(a) A multifire stapling device can then be placed around the bowel through the newly developed mesenterotomy. Generally, a 60-mm device is sufficient to transect the small intestine. The standard staple height for small or large bowel is 3.8 mm. (b) The stapling device is then closed with the bowel lying within the cut line. The stapler is fired, which simultaneously divides and staples the bowel.

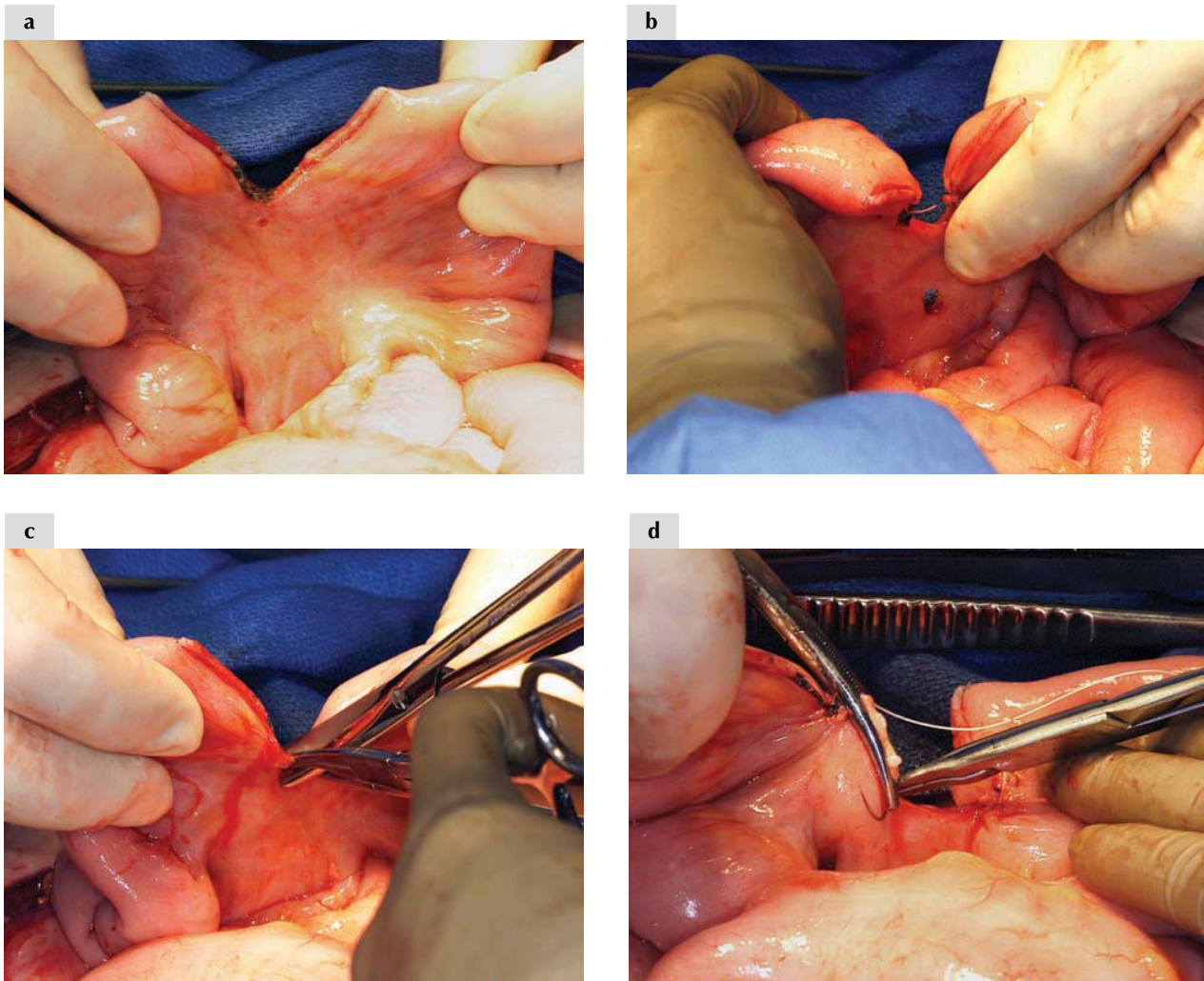

Figure 4.51. Dividing the mesentery.

(a) The stapled ends of the bowel are inspected for hemostasis and enterotomy. (b) Small windows are created in the mesentery to place clamps without causing bleeding. (c) The mesentery is sequentially doubly clamped and transected, as it has a rich vascular anastomosis. (d) The cut ends of the mesentery are suture ligated with absorbable synthetic suture. The division of the mesentery is continued until sufficient mobility is achieved to allow the stapled ends to reach each other or through the abdominal wall without tension. Successive clamping, cutting, and ligation are employed as needed.

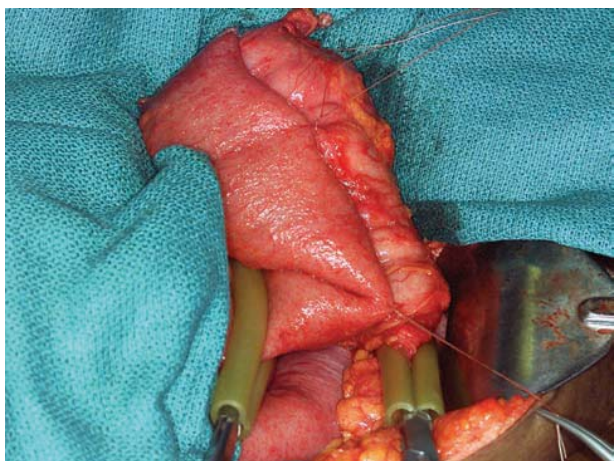

Figure 4.52. Approximating the bowel.

After resecting the diseased portion of small bowel, the stapled ends are approximated. Ultimately, the enteroenterostomy will be created along the antimesenteric edges of the small bowel. The bowel is appropriately aligned, and one to two stay sutures are placed to maintain orientation. The small bowel is clamped with non-crushing clamps to prevent spillage of the small-bowel contents when the bowel is opened.

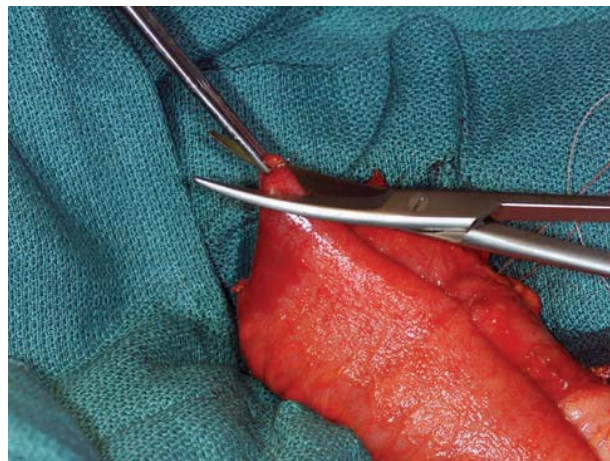

Figure 4.53. Opening the bowel.

The antimesenteric corners of the previous staple line are excised from each limb of the bowel. If too much tissue is excised, bowel contents may spill and the created enterotomy may be too large to close in the standard fashion.



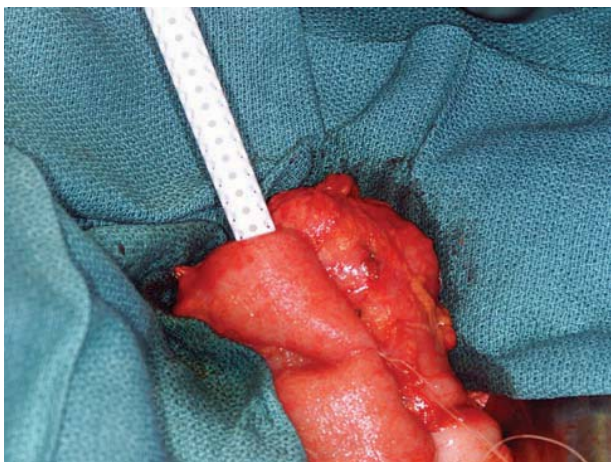

Figure 4.54. Decompressing the bowel.

Each limb is emptied with pool suction in order to prevent spillage of small intestinal contents. If bowel obstruction is present, the non-crushing clamp is slowly released to decompress the proximal bowel with the pool suction.

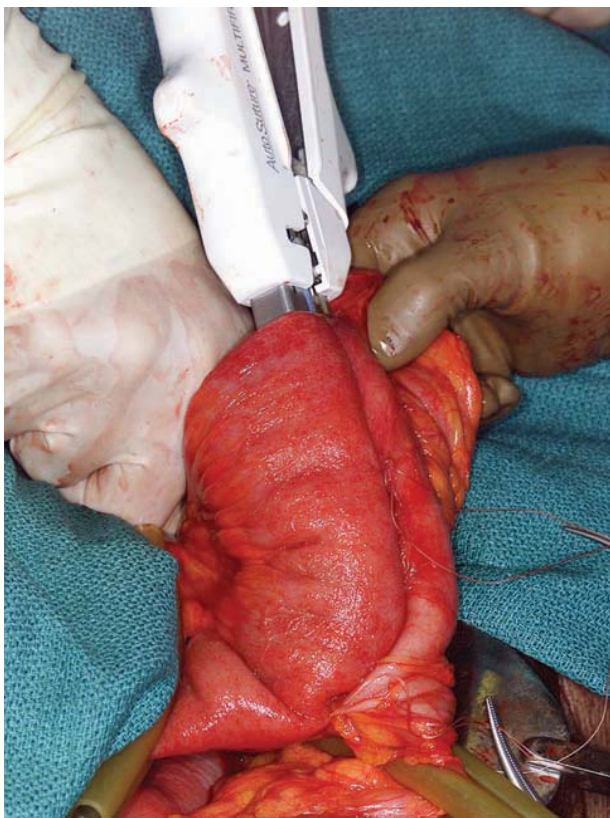

Figure 4.55. Creating the anastomosis.

A disposable linear cutting stapler is used to approximate and anastomose the two small-bowel ends. One side of the stapler is inserted into each side of the bowel; it is then closed and fired. The lumen of the bowel is inspected for hemostasis while removing the stapler.

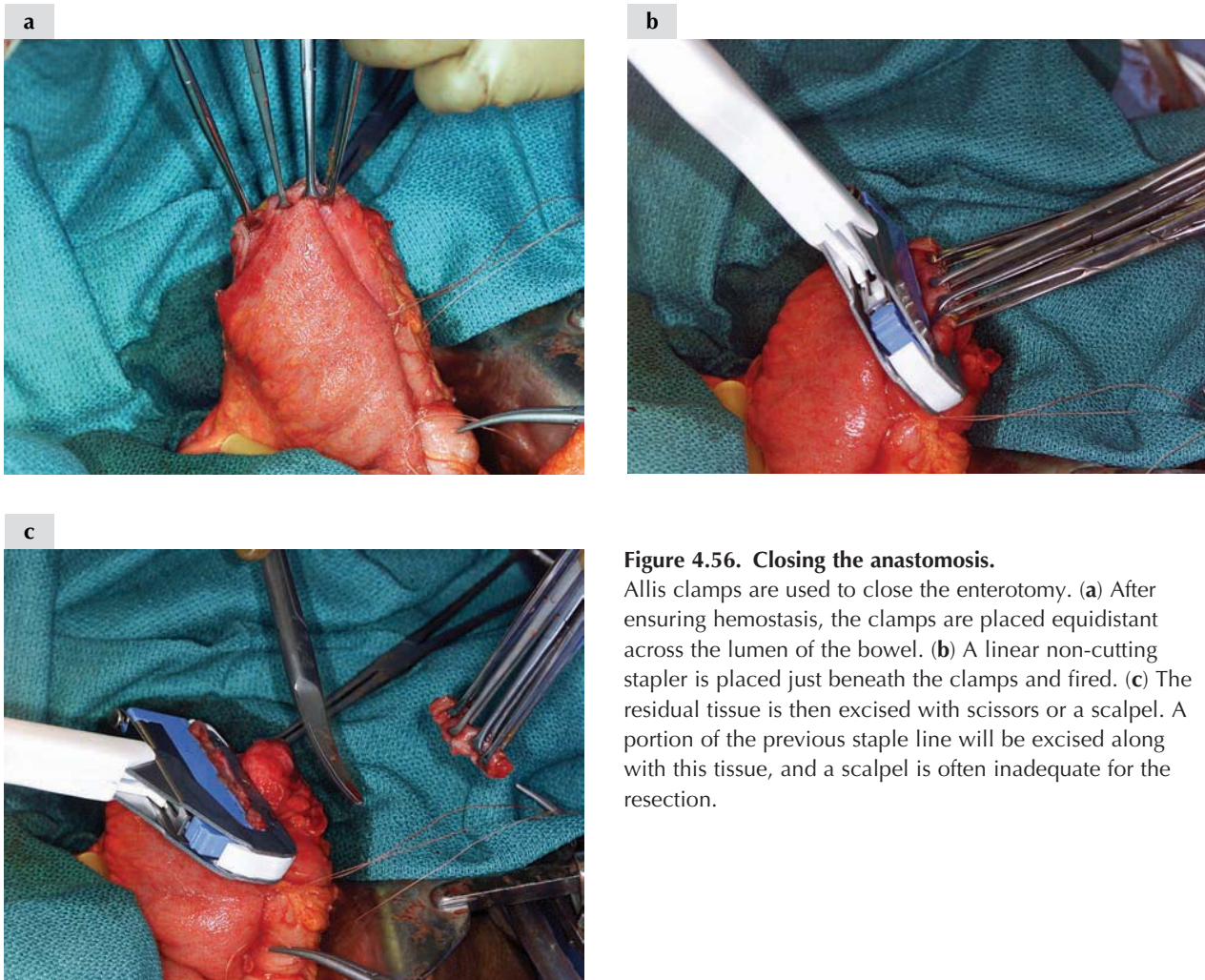

Figure 4.56. Closing the anastomosis.

Allis clamps are used to close the enterotomy. (a) After ensuring hemostasis, the clamps are placed equidistant across the lumen of the bowel. (b) A linear non-cutting stapler is placed just beneath the clamps and fired. (c) The residual tissue is then excised with scissors or a scalpel. A portion of the previous staple line will be excised along with this tissue, and a scalpel is often inadequate for the resection.

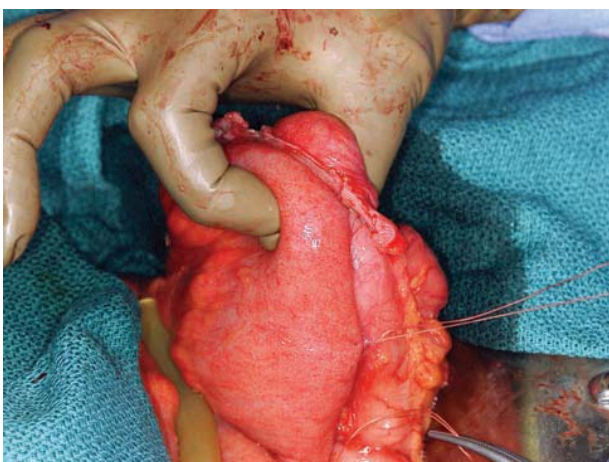

Figure 4.57. Assessing the lumen.

The lumen of the new anastomosis can be palpated and is usually much larger than the width of an index finger. Since small-bowel contents are liquid, a particularly wide anastomosis is not required. The mesenteric defect should be closed with absorbable sutures; the stay sutures placed previously may be left in place or removed.

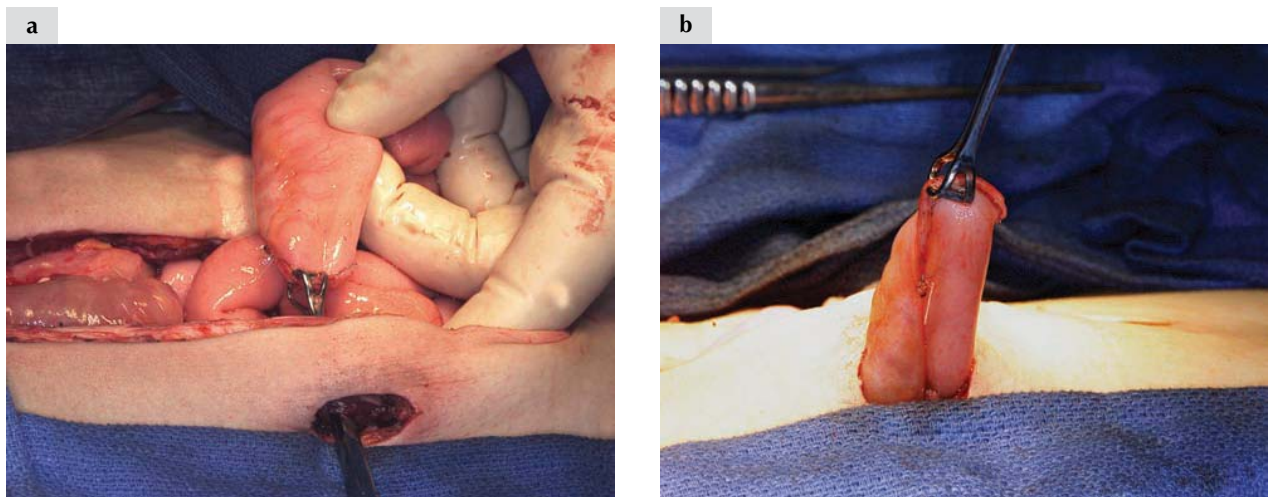

Figure 4.58. Exteriorizing the bowel.

If an end ileostomy is created, the stoma is approximately 2 cm in diameter. For an end ileostomy, the stoma is generally smaller than that of an end colostomy due to the smaller-caliber intestine that will pass through the site. **(a)** A Babcock clamp is passed through the abdominal stoma site. The stapled line is then grasped with the Babcock clamp and brought through the abdominal wall. **(b)** An ileostomy should have sufficient length so that it will evert nicely. If not enough bowel is brought through the abdominal wall, the stoma will not evert adequately.

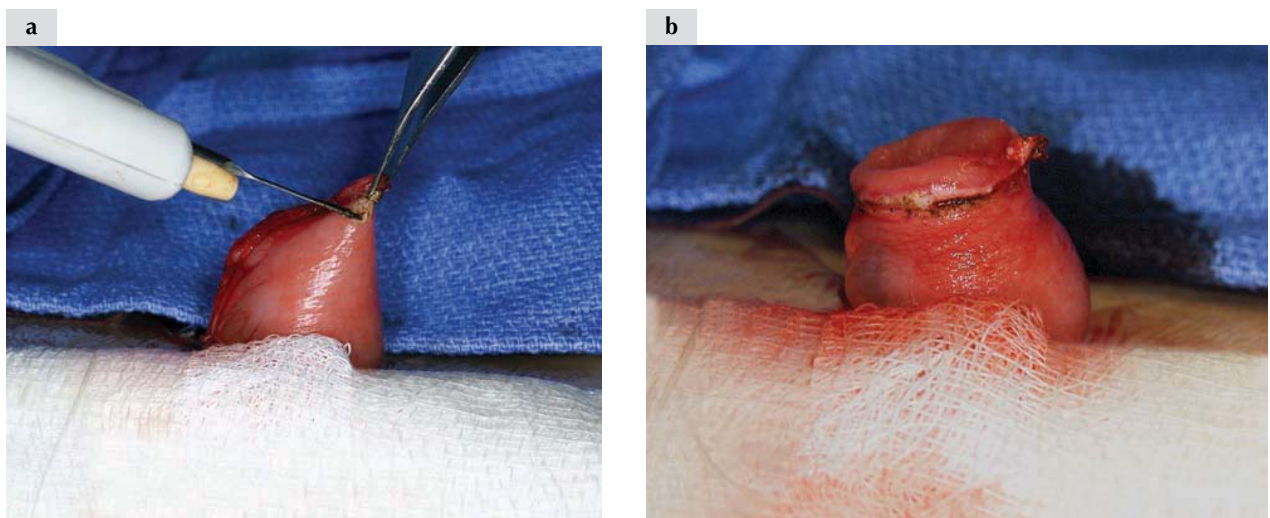

Figure 4.59. Maturing the stoma.

The abdominal incision is closed prior to maturing the stoma. **(a)** The line of staples is excised with scissors, a scalpel, or electrocautery. Small-bowel contents are thought to be sterile and, if necessary, may be opened prior to abdominal closure. Electrocautery can provide good hemostasis. **(b)** The staple line needs to be excised in its entirety.

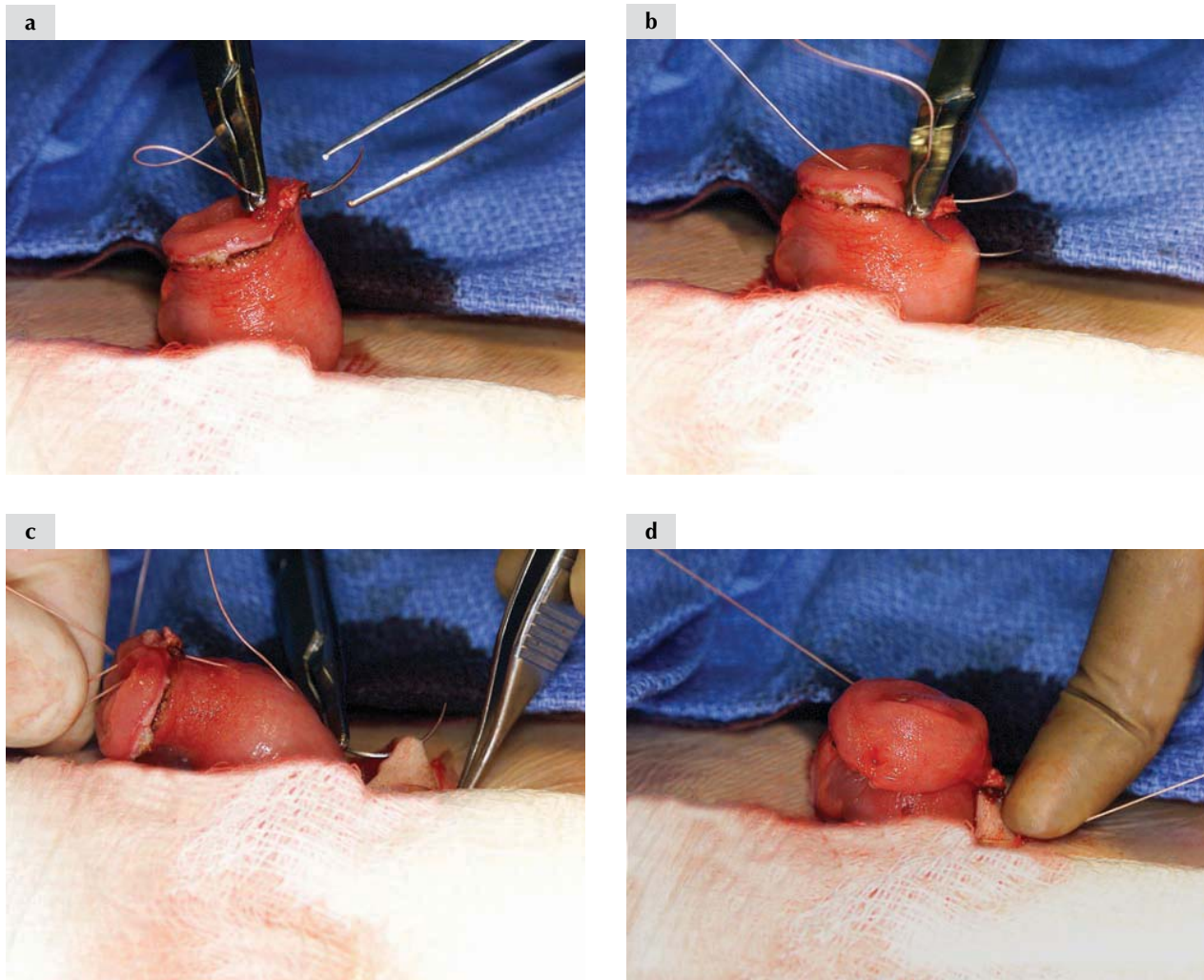

Figure 4.60. Securing the stoma.

The stoma is secured with 4-0 absorbable sutures. (a) The suture is first passed full thickness through the cut edge of the bowel; (b) it is then passed through the seromuscular layer approximately 1 cm from the opened edge of the bowel; (c) finally, it is passed through the skin. The skin suture may be placed subcuticularly or through the entire thickness of the skin. (d) The suture is then tied parallel to the skin. This creates a prominent 'rosebud' and offers the best likelihood that the small-bowel mucosa will overlie the skin rather than vice versa.

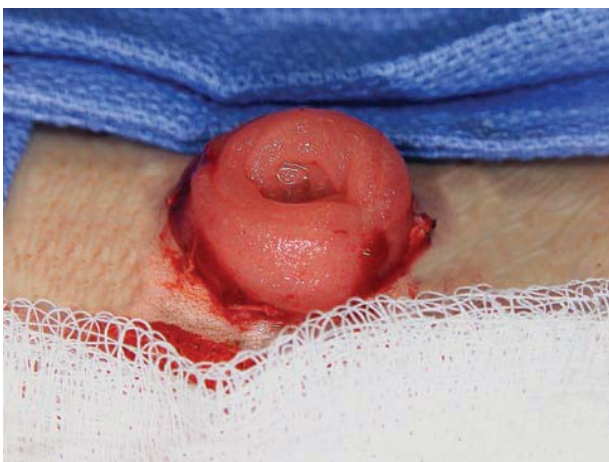

Figure 4.61. Completed stoma.

The completed stoma is protuberant and has healthy pink viable mucosa. The gauze seen in the foreground is used to protect the closed abdominal incision from potential contamination while maturing the ileostomy. Adhesive tape and a formal dressing may be placed prior to maturing the ileostomy.



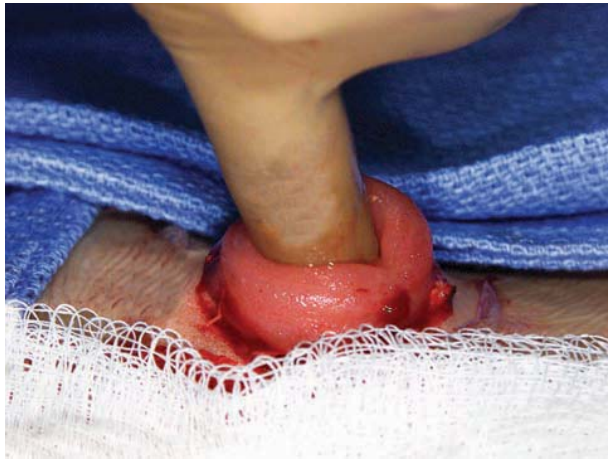

Figure 4.62. Checking stoma patency.

The patency of the stoma is checked by passing a small, gloved finger through the ostomy. There should be little resistance down to and through the fascia.

Recurrent nodal disease



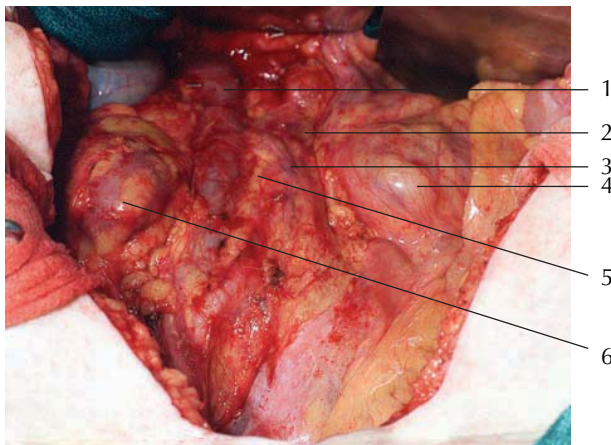

- 1 – Inferior vena cava
- 2 – Left renal vein
- 3 – Left ovarian vein
- 4 – Left kidney
- 5 – Recurrent tumor
- 6 – Right kidney

Figure 4.63. Recurrent paraaortic disease.

One of the most common sites of recurrent nodal disease in ovarian cancer patients is the high paraaortic region. It is hypothesized that if paraaortic nodes are systematically removed at the time of initial staging or debulking, recurrence in this area may be less likely. This emphasizes the importance of sampling or removing nodal tissue all the way up to the renal vessels due to the known lymphatic and venous drainage patterns.



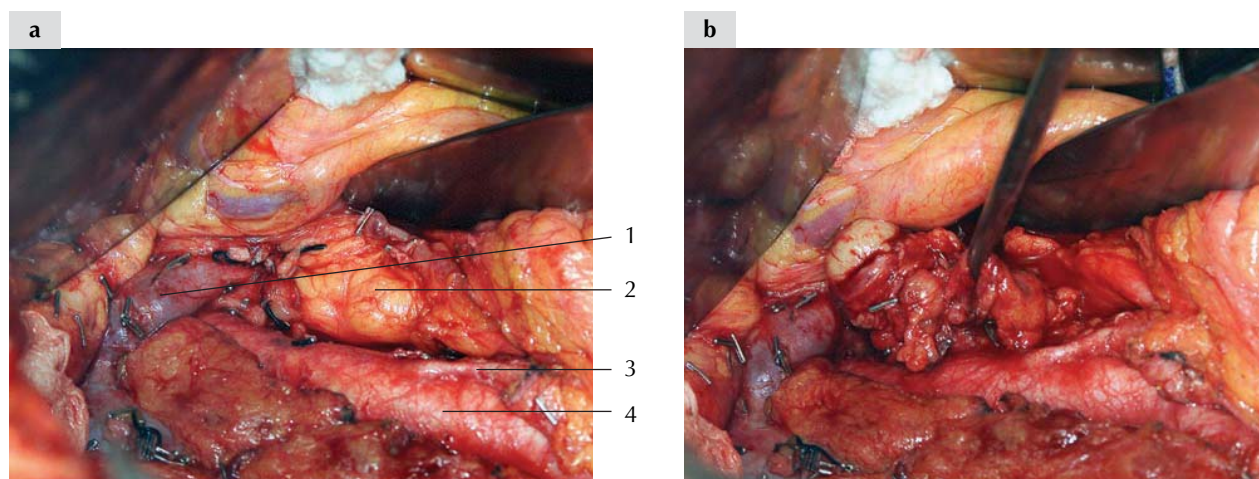

- 1 – Left renal vein
- 2 – Recurrent tumor
- 3 – Inferior mesenteric artery
- 4 – Aorta

Figure 4.64. Left paraaortic recurrence.

(a) After exposing the retroperitoneal vessels, the left paraaortic nodal recurrence can be seen. Left-sided recurrences are more common since the landing zone is higher on the left than the right due to venous and lymphatic drainage patterns. (b) After further dissection, the node is ready for removal.



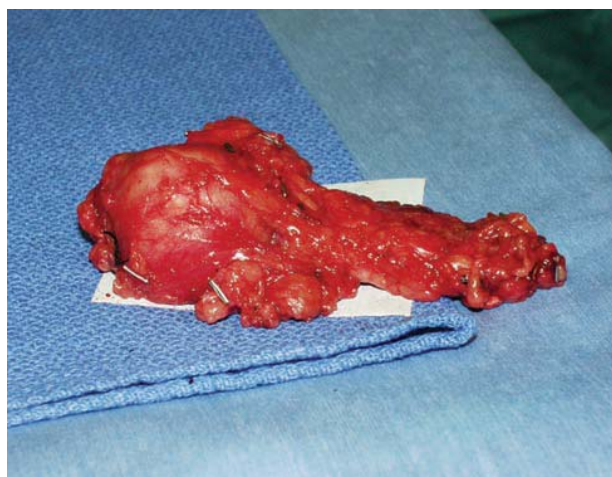

Figure 4.65. Lymph node specimen.

The enlarged lymph node has been completely removed, and the tumor is well circumscribed; this node was approximately 5 × 3 cm at its maximum dimensions.



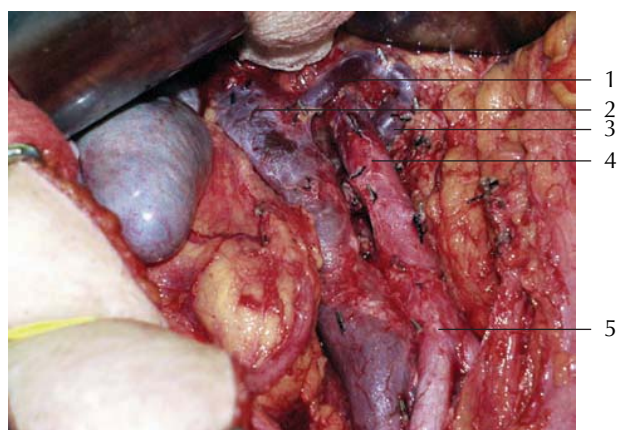

- 1 – Anterior limb of left renal vein
- 2 – Inferior vena cava
- 3 – Posterior limb of left renal vein
- 4 – Aorta
- 5 – Aortic bifurcation

Figure 4.66. Renal vein anomalies.

Vascular anomalies can occur anywhere along major blood vessels. Shown here is the passage of the left renal vein anterior and posterior to the aorta. This bifurcated renal vein can easily be detected on preoperative imaging and is a normal variant. It should be noted prior to embarking on a retroperitoneal lymph node dissection so that vascular injury does not occur.

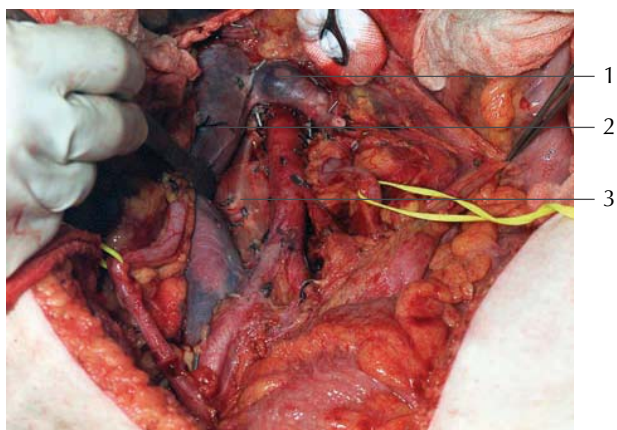

- 1 – Left renal vein
- 2 – Inferior vena cava
- 3 – Anterior spinous ligament

Figure 4.67. Anterior spinous ligament.

To remove interaortocaval lymph nodes, the vena cava and aorta are separated. The resulting dissection will usually mandate ligating and transecting the lumbar arteries and veins. At the conclusion of this type of extensive dissection, the anterior spinous ligament overlying the vertebrae can be seen.

Splenectomy



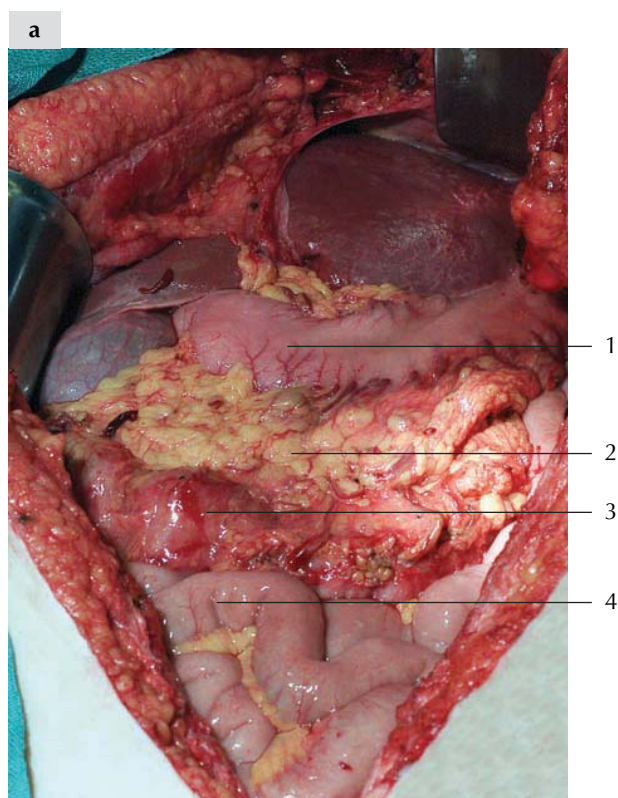

- 1 – Stomach
- 2 – Gastrocolic ligament
- 3 – Transverse colon
- 4 – Small intestine



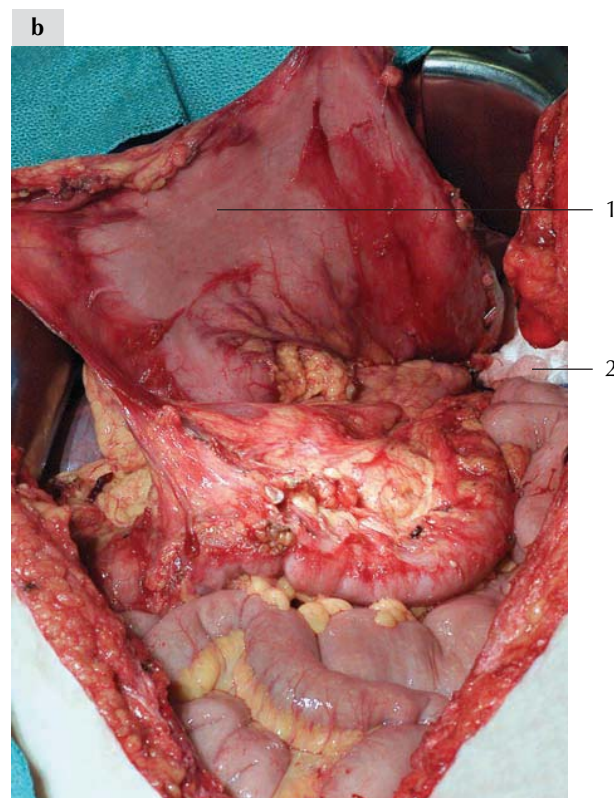

- 1 – Stomach reflected cranially
- 2 – Laparotomy pad covering spleen

Figure 4.68a, b. Splenic tumor.

The spleen can be approached laterally from the left paracolic gutter, which will permit transection of the lateral ligamentous attachments. Once the spleen has been mobilized, the lesser sac is entered through the gastrocolic ligament to identify the pancreas and splenic vessels.

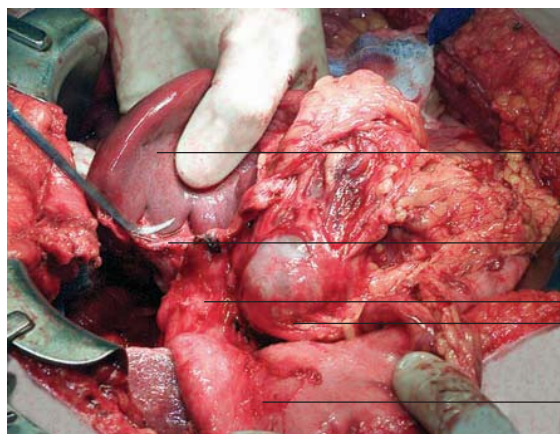

Figure 4.69. Splenic tumor.

The spleen has been freed of most of the surrounding ligamentous attachments. Typically, the splenophrenic ligament is transected first. The splenocolic and splenorenal ligaments are then transected. These are usually avascular and may be transected simply with electrocautery. The gastrosplenic ligament is then sequentially clamped, transected, and suture ligated. This ligament contains the short gastric vessels that need to be meticulously controlled. Shown here is a tumor in the hilum of the spleen; a portion of the gastrosplenic ligament remains.

- 1 – Spleen retracted laterally
- 2 – Transected gastrosplenic ligament
- 3 – Residual gastrosplenic ligament
- 4 – Tumor in splenic hilum
- 5 – Stomach retracted medially



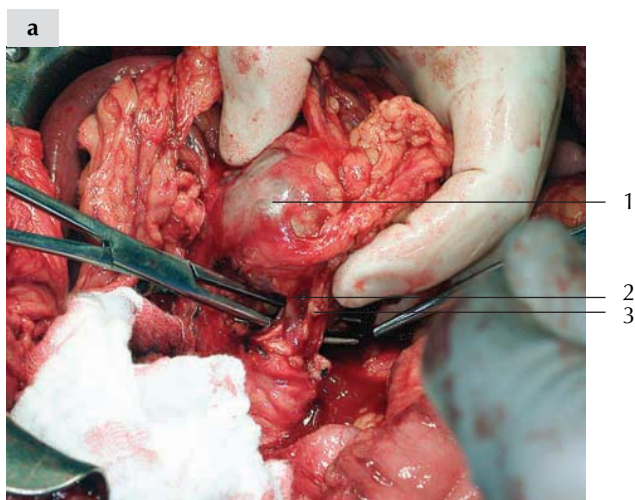

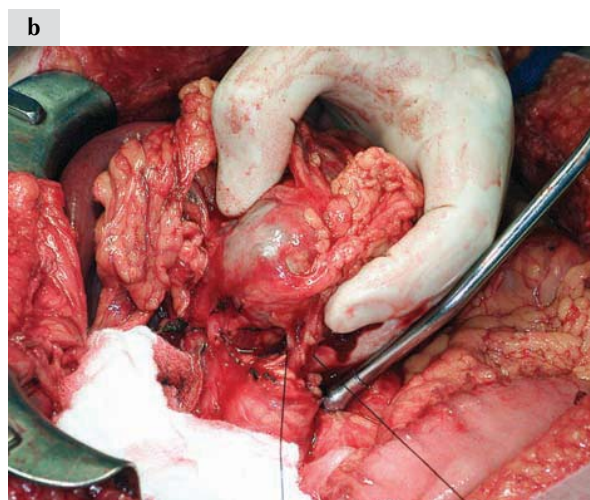

- 1 – Tumor
- 2 and 3 – Splenic artery branches

Figure 4.70. Splenic artery.

The splenic artery frequently branches as it gets close to the hilum of the spleen. Therefore, care should be taken to ligate it before it branches, or to secure each branch of the artery. The artery is ligated separately and before the splenic vein. This will reduce the pressure within the vein when it is ligated and will also allow additional blood sequestered within the spleen to return to the circulation. (a) The splenic artery is carefully isolated; (b) a permanent silk suture is passed around the vessel. Distally, the artery may be clipped or tied, as it will be removed with the specimen.



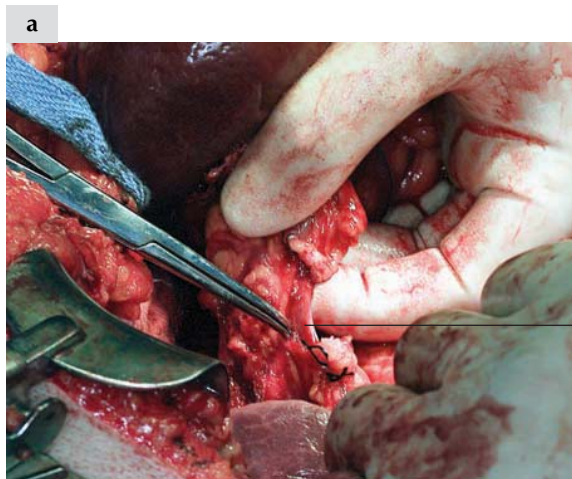

1 – Splenic vein



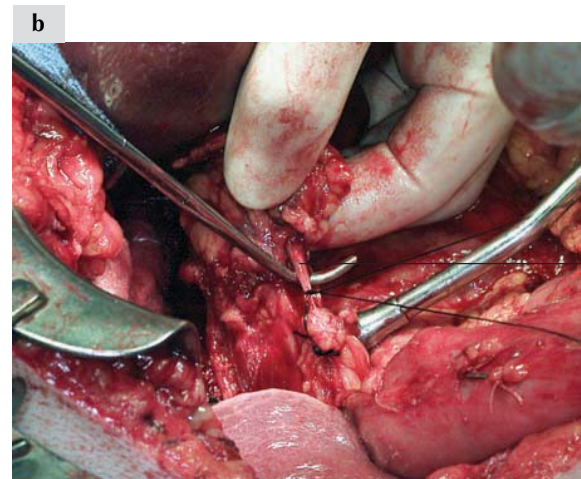

1 – Splenic vein

Figure 4.71. Splenic vein.

(a) The splenic vein is carefully isolated from the surrounding tissues. Often, the tail of the pancreas will be in close proximity to the splenic vein, and a distal pancreatectomy can be performed if it is involved with tumor. (b) The splenic vein is also ligated with a permanent suture. Again, distal control may be obtained with a tie or clip, as appropriate.



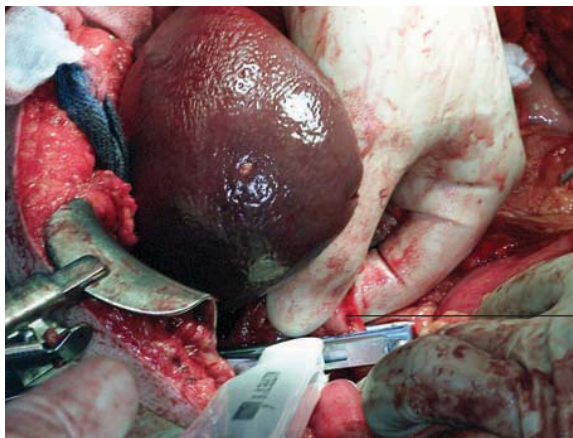

1 – Tail of pancreas

Figure 4.72. Distal pancreatectomy.

In this case, the tail of the pancreas was intimately involved with the hilum of the spleen since the recurrent tumor had altered the normal anatomic relationships. The tail of the pancreas is isolated, and a linear stapler is placed across the distal pancreas. After it is fired, a scalpel is used to transect the pancreas on the outer edge of the stapler.


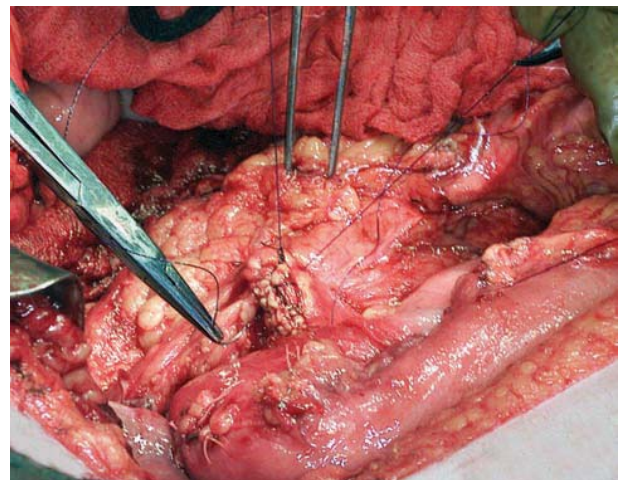

Figure 4.73. Securing the pancreas.

The staple line on the transected border of the pancreas is then oversewn with a small delayed absorbable suture. This will help to minimize the risk of postoperative pancreatic leak, which can lead to postoperative collection or abscess formation. A JP drain may be left in the splenic bed to drain any postoperative leakage of pancreatic contents.

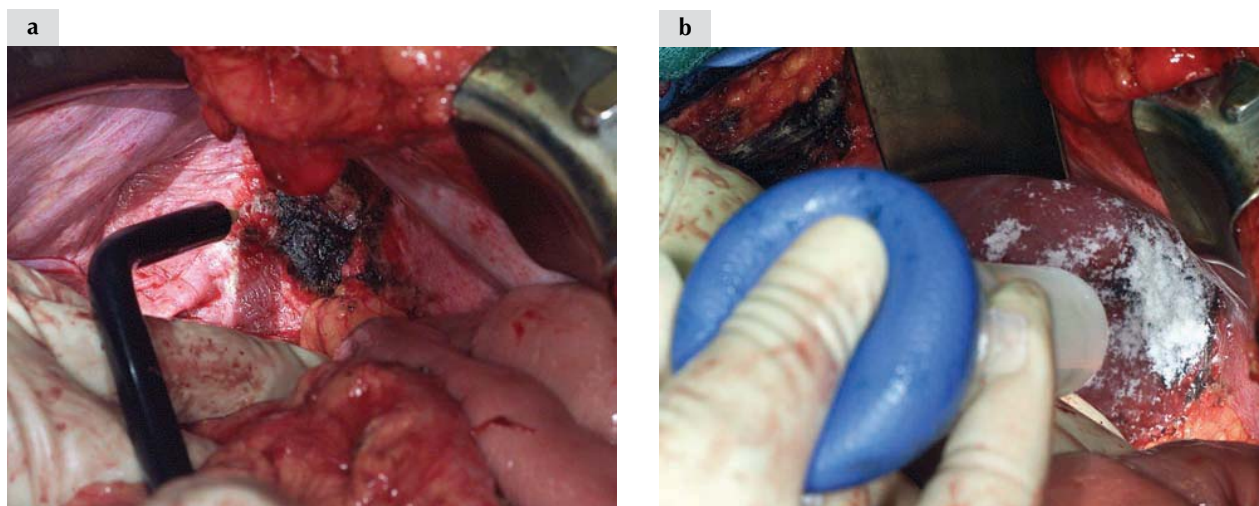

Figure 4.74. Hemostasis.

Large bleeding vessels need to be secured with sutures, ties, or hemostatic clips. However, there can often be minimal oozing or small-vessel bleeding in the splenic bed. Once the spleen is removed, it is much easier to visualize the exact sites of bleeding. If not amenable to sutures or clips, they can be readily controlled by electrocautery, argon-beam coagulation (**a**), or with a synthetic hemostatic agent such as Avitene (**b**). Avitene is a microfibrillar collagen hemostat manufactured by Davol, Inc. (Cranston, RI).



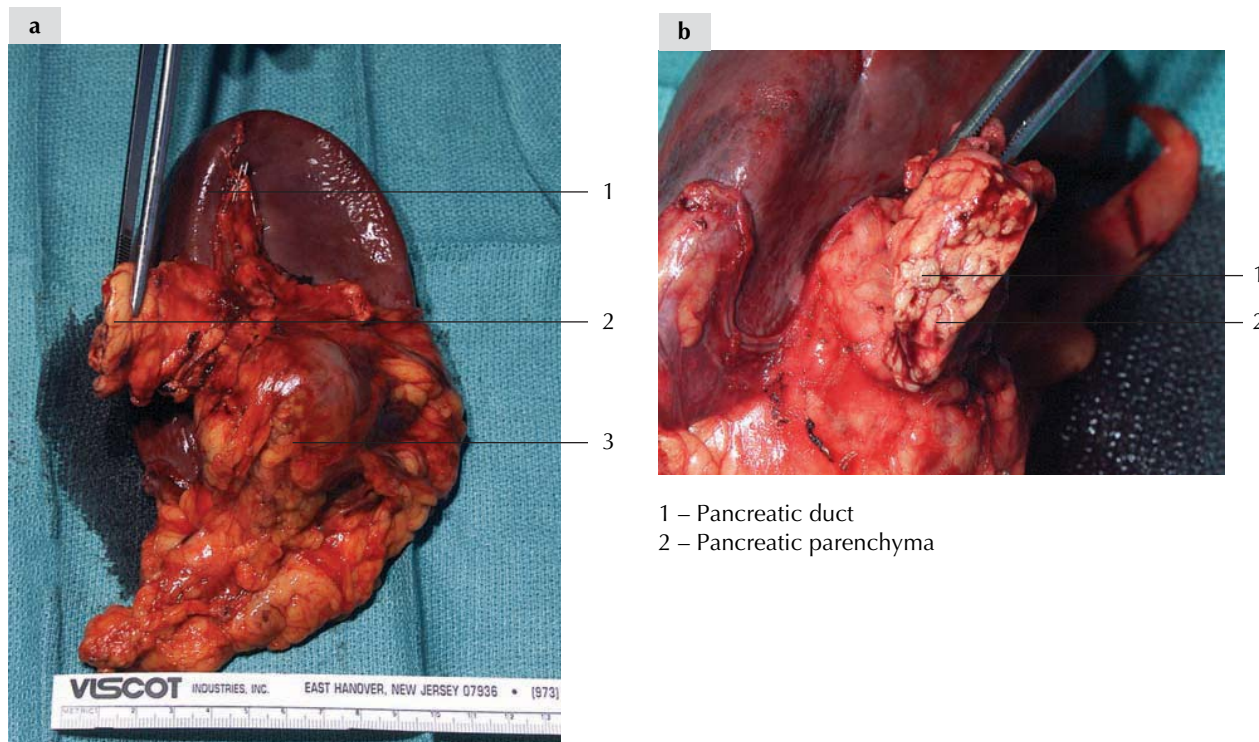

- 1 – Spleen
- 2 – Resected distal pancreas
- 3 – Tumor in splenic hilum

Figure 4.75. Specimen.

(**a**) The recurrent tumor involving the splenic hilum is clearly visible. The forceps are grasping the tail of the pancreas, which was removed with the specimen. (**b**) A closer view of the pancreas shows the transected pancreatic duct.

References

1. Jemal A, Siegel R, Ward E et al. Cancer Statistics, 2007. *CA Cancer J Clin* 2007;57:43–66.
2. Ozols RF, Rubin SC, Thomas GM et al. In: Hoskins WJ, Perez CA, Young RC (eds). *Principles and practice of gynecologic oncology*, 3rd edn. Philadelphia: Lippincott, Williams & Wilkins, 2000.
3. Griffiths CT. Surgical resection of tumor bulk in the primary treatment of ovarian carcinoma. *Natl Cancer Inst Monogr* 1975;42:101–4.
4. Hoskins WJ, McGuire WP, Brady MF et al. The effect of diameter of largest residual disease on survival after primary cytoreductive surgery in patients with suboptimal residual epithelial ovarian carcinoma. *Am J Obstet Gynecol* 1994;170:974–80.
5. Eisenkop SM, Friedman RL, Wang HJ. Complete cytoreductive surgery is feasible and maximizes survival in patients with advanced epithelial ovarian cancer: a prospective study. *Gynecol Oncol* 1998;69:103–8.
6. Hoskins WJ, Chi DS, Boente MP, Rubin SC. State of the art surgical management of ovarian cancer. *Cancer Res Ther Control* 1999;9:373–82.
7. Marsden DE, Friedlander M, Hacker NF. Current management of epithelial ovarian carcinoma: a review. *Semin Surg Oncol* 2000;19:11–9.
8. Holschneider CH, Berek JS. Ovarian cancer: epidemiology, biology, and prognostic factors. *Semin Surg Oncol* 2000;19:3–10.
9. Scarabelli C, Gallo A, Franceschi S et al. Primary cytoreductive surgery with rectosigmoid colon resection for patients with advanced epithelial ovarian carcinoma. *Cancer* 2000;88:89–97.
10. Chi DS, Liao JB, Leon LF et al. Identification of prognostic factors in advanced epithelial ovarian carcinoma. *Gynecol Oncol* 2001;82:532–7.
11. Eisenkop SM, Nalick RH, Wang HJ, Teng NNH. Peritoneal implant elimination during cytoreductive surgery for ovarian cancer: impact on survival. *Gynecol Oncol* 1993;51:224–9.
12. Chi DS, Eisenhauer EL, Lang J et al. What is the optimal goal of primary cytoreductive surgery for bulky stage IIIC epithelial ovarian carcinoma (EOC)? *Gynecol Oncol* 2006;103:559–64.
13. Curtin JP, Malik R, Venkatramann ES et al. Stage IV ovarian cancer: impact of surgical debulking. *Gynecol Oncol* 1997;64:9–12.
14. Liu PC, Benjamin I, Morgan MA et al. Prognostic significance of residual disease in patients with stage IV epithelial ovarian cancer. *Gynecol Oncol* 1997;64:4–8.
15. Munkarah AR, Hallum AV, Morris M et al. Prognostic significance of residual disease in patients with stage IV epithelial ovarian cancer. *Gynecol Oncol* 1997;64:13–17.
16. Bristow RE, Montz FJ, Lagasse LD et al. Survival impact of surgical cytoreduction in stage IV epithelial ovarian cancer. *Gynecol Oncol* 1999;72:278–87.
17. Eisenkop SM, Spirtos NM. Procedures required to accomplish complete cytoreduction of ovarian cancer: is there a correlation with “biological aggressiveness” and survival? *Gynecol Oncol* 2001;82:435–41.
18. Eisenkop SM, Spirtos NM. What are the current surgical objectives, strategies, and technical capabilities of gynecologic oncologists treating advanced epithelial ovarian cancer? *Gynecol Oncol* 2001;82:489–97.
19. Chen L, Leuchter RS, Lagasse LD, Karlan BY. Splenectomy and surgical cytoreduction for ovarian cancer. *Gynecol Oncol* 2000;77:362–8.
20. Chi DS, Fong Y, Venkatraman ES, Barakat RR. Hepatic resection for metastatic gynecologic carcinomas. *Gynecol Oncol* 1997;66:45–51.
21. van Dam PA, Tjalma W, Weyler J et al. Ultraradical debulking of epithelial ovarian cancer with the ultrasonic surgical aspirator: a prospective randomized trial. *Am J Obstet Gynecol* 1996;174:943–50.
22. Eisenhauer EL, Abu-Rustum NR, Sonoda Y et al. The addition of extensive upper abdominal surgery to achieve optimal cytoreduction improves survival in patients with stages IIIC–IV epithelial ovarian cancer. *Gynecol Oncol* 2006;103:1083–90.
23. Obermair A, Hagenauer S, Tamandl D et al. Safety and efficacy of low anterior en bloc resection as part of cytoreductive surgery for patients with ovarian cancer. *Gynecol Oncol* 2001;83:115–20.
24. Hoskins WJ, Rubin SC, Dulaney E et al. Influence of secondary cytoreduction at the time of second-look laparotomy on the survival of patients with epithelial ovarian carcinoma. *Gynecol Oncol* 1989;34:365–71.
25. Segna RA, Dottino PR, Mandeli JP et al. Secondary cytoreduction for ovarian cancer following cisplatin therapy. *J Clin Oncol* 1993;11:434–9.
26. Munkarah A, Levenback C, Wolf JK et al. Secondary cytoreductive surgery for localized intra-abdominal recurrences in epithelial ovarian cancer. *Gynecol Oncol* 2001;81:237–41.
27. Eisenkop SM, Friedman RL, Spirtos NM. The role of secondary cytoreductive surgery in the treatment of patients with recurrent epithelial ovarian carcinoma. *Cancer* 2000;88:144–53.
28. Chi DS, McCaughy K, Diaz JP et al. Guidelines and selection criteria for secondary cytoreductive surgery in patients with recurrent, platinum-sensitive epithelial ovarian carcinoma. *Cancer* 2006;106:1933–9.
29. Chi DS, Welshinger M, Venkatraman ES, Barakat RR. The role of surgical cytoreduction in Stage IV endometrial carcinoma. *Gynecol Oncol* 1997;67:56–60.
30. Scarabelli C, Campagnutta E, Giorda G et al. Maximal cytoreductive surgery as a reasonable therapeutic alternative for recurrent endometrial carcinoma. *Gynecol Oncol* 1998;70:90–3.

5 Pelvic exenteration

Douglas A Levine, Bernard H Bochner, and Dennis S Chi

Pelvic exenteration is one of the most radical surgical procedures performed by gynecologic oncologists. The most common indication is for a central pelvic recurrence of cervical cancer. Alexander Brunschwig first described the procedure in 1948 as ‘the most radical surgical attack so far described for pelvic cancer’.¹ The initial report described the en bloc removal of the pelvic organs with the creation of a ‘wet colostomy’ by implanting the ureters into the sigmoid colon, which was then brought out as an end colostomy. Today, reconstruction after a total pelvic exenteration consists of separate bowel and urinary conduits. A total pelvic exenteration consists of the en bloc removal of the bladder, rectum, vagina, and tumor. In an anterior exenteration, the rectum is not removed. In a posterior exenteration, the bladder and ureters remain intact. In all cases the uterus and adnexa are removed if they have not been previously removed as part of primary therapy or for unrelated reasons. A pelvic exenteration may be further subclassified into a supralelevator or infralevator exenteration, depending on whether or not the perineum is excised as part of the operation. At the conclusion of the procedure, the colon is either reanastomosed or brought out as an end colostomy. There are many techniques to create a neovagina, the most common being bilateral gracilis flaps or a rectus abdominus flap. The details of this reconstruction are described elsewhere in this text and are also readily available elsewhere in more detail for the interested reader.

The urinary system may be reconstructed into a continent or non-continent conduit. The most common non-continent conduit is created from a segment of distal ileum into which the ureters are inserted and then brought out through a lower quadrant ostomy. Other segments of the intestinal tract may also be used as a conduit, the most common alternatives being a portion of the jejunum, transverse colon, or sigmoid colon. Generally, the distal ileum is the easiest portion to use since it is usually not involved

by tumor, has not been subject to previous surgery, has adequate mobility, and a rich vascular supply. The major drawback to using the distal ileum is that it may have been included in the previous radiation field. A continent conduit is created by establishing an intestinal reservoir and an efferent limb, which is brought out through the abdominal wall. Depending on the type of continent conduit created, the ureters are either directly inserted into the intestinal reservoir or into an afferent limb that drains into this reservoir. The most commonly performed continent conduits are the Miami and the Indiana pouches. The ureters are inserted into a detubularized segment of ascending colon that serves as a low-pressure, high-capacity reservoir. The appendix is removed and the distal ileum is brought out as a urostomy. The reported incidence of early and late complications is approximately 60%, with the most common complications being ureteral obstruction, difficult catheterization, or pyelonephritis.^{2,3} A modified Penn pouch offers certain attractive advantages over the more standard pouches and will be described in this chapter.

The most common indication for pelvic exenteration is a central recurrence of cervical cancer. The intent of the procedure is usually curative, although a palliative exenteration may be appropriate for selected patients with unmanageable symptoms such as intractable pain, uncontrollable bleeding, or gross disfigurement. It can also be performed for selected recurrences of other pelvic malignancies including endometrial, vulvar, vaginal, and colorectal cancers. Current surgical practices, including the use of antibiotics, modern anesthesia techniques, exceptional intensive care units, meticulous surgical technique, blood banking, and advances in interventional radiology, have all contributed to a reduction in perioperative morbidity and mortality. Surgical mortality in recent reports has ranged from 2% to 5% and post-operative major morbidity ranges from 30% to 60%.⁴⁻⁶ In certain centers, a multidisciplinary approach, with

an urologist, radiation oncologist, plastic surgeon, and colorectal surgeon, may be useful in achieving optimal surgical outcomes. The 5-year survival for patients undergoing pelvic exenteration for recurrent cervical cancer is between 30% and 50%.^{7,8} The largest review of exenterative surgery for recurrent endometrial cancer reported a 5-year survival of 20%.⁹ In each of these series, the patients who underwent these procedures were highly selected using various non-standardized criteria.

Due to the radicality of the procedure, patients must be appropriately counseled regarding the chance for cure and the physical alterations that can be expected after surgery, as well as the extended postoperative recovery time. For these reasons, exenterative surgery is usually performed in patients who have had full pelvic irradiation either as part of initial treatment or for the management of recurrent disease. Unfortunately, the previous pelvic irradiation renders the surgery and recovery more difficult. For patients who have either suspected positive margins or confirmed

positive margins on frozen section, intraoperative radiation therapy offers an attractive technique to help reduce the risk of recurrence.¹⁰ Typically, 1500–2000 cGy are given to the tumor bed with a linear accelerator or a high-dose-rate afterloader. Some practitioners believe that a laterally extended endopelvic resection is a practical treatment for recurrent disease that involves the pelvic sidewall.¹¹

This chapter will highlight the major aspects of pelvic exenteration. Although it is not possible to illustrate all of the varied techniques available to the practicing surgeon, important differences will be highlighted. We have elected to illustrate the ileal conduit and a modified Penn pouch as techniques in urinary diversion, representing a common technique and a relatively novel technique for the gynecologic oncologist. Many of the technical aspects of pelvic exenteration overlap with the other radical surgical procedures presented in Chapter 4. Similar techniques will be referred to, but are not thoroughly illustrated to avoid repetition.

Exenteration

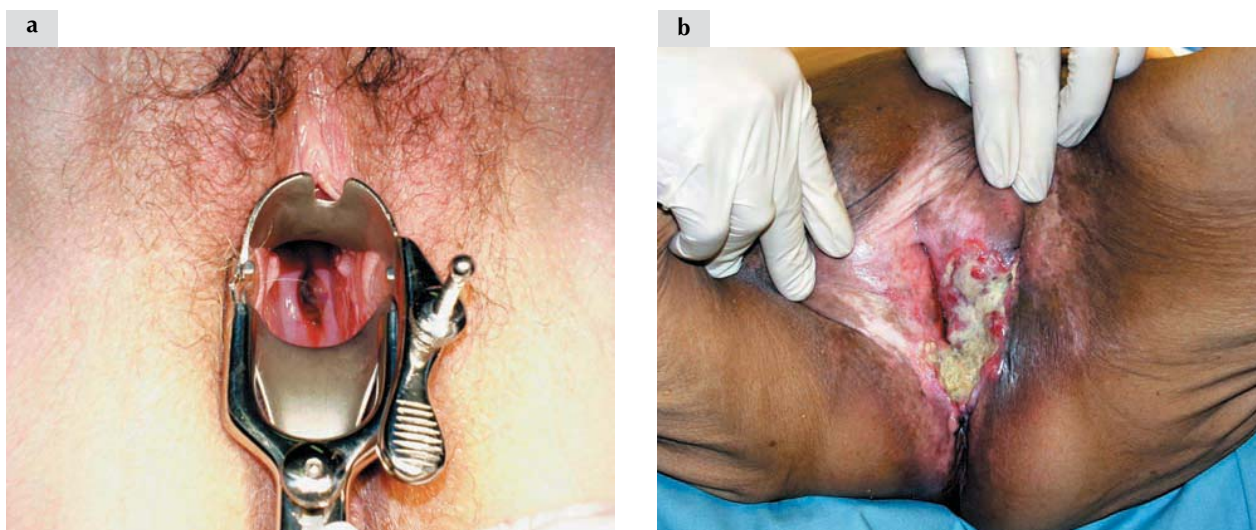

Figure 5.1. Tumors.

Most recurrent tumors are not visible prior to abdominal exploration due to their location, deep within the central pelvis. (a) Shown here is a view of a centrally recurrent cervical cancer that can be seen in the endocervical canal. (b) Also shown is a recurrent vulvar cancer that was causing intractable perineal pain. Prior to beginning a total pelvic exenteration the rectum is sewn closed with a #0 permanent suture.

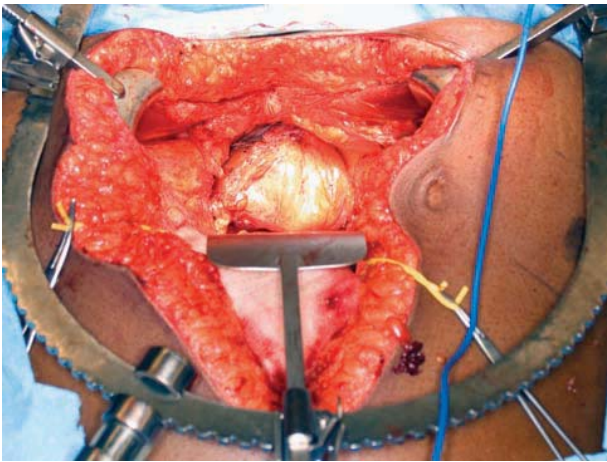

Figure 5.2. Pelvic mass.

Shown here is a mass filling the pelvis that was thought to be isolated and completely resectable; therefore, a total pelvic exenteration was performed.

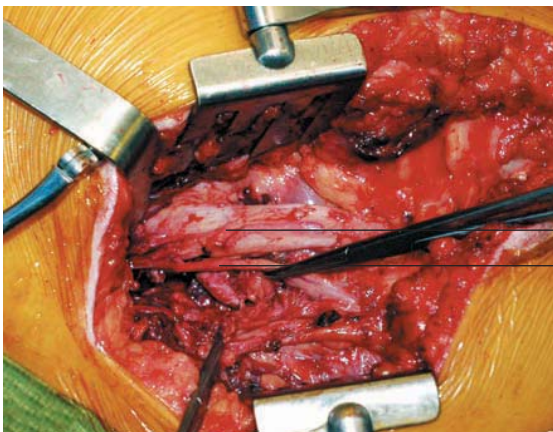

Figure 5.3. Lateral approach.

For a patient with a sidewall recurrence, a lateral approach may be considered. The patient shown here had a recurrent tumor involving the obturator internus muscle. In order to protect the sciatic nerve and to gain control of the gluteal vessels, a posterior thigh incision was made to perform a sciatic neuroplasty. After fully mobilizing the sciatic nerve, the thigh was closed and the patient was placed in a dorsal lithotomy position to perform the pelvic exenteration.

1 – Right sciatic nerve

2 – Right posterior femoral cutaneous nerve

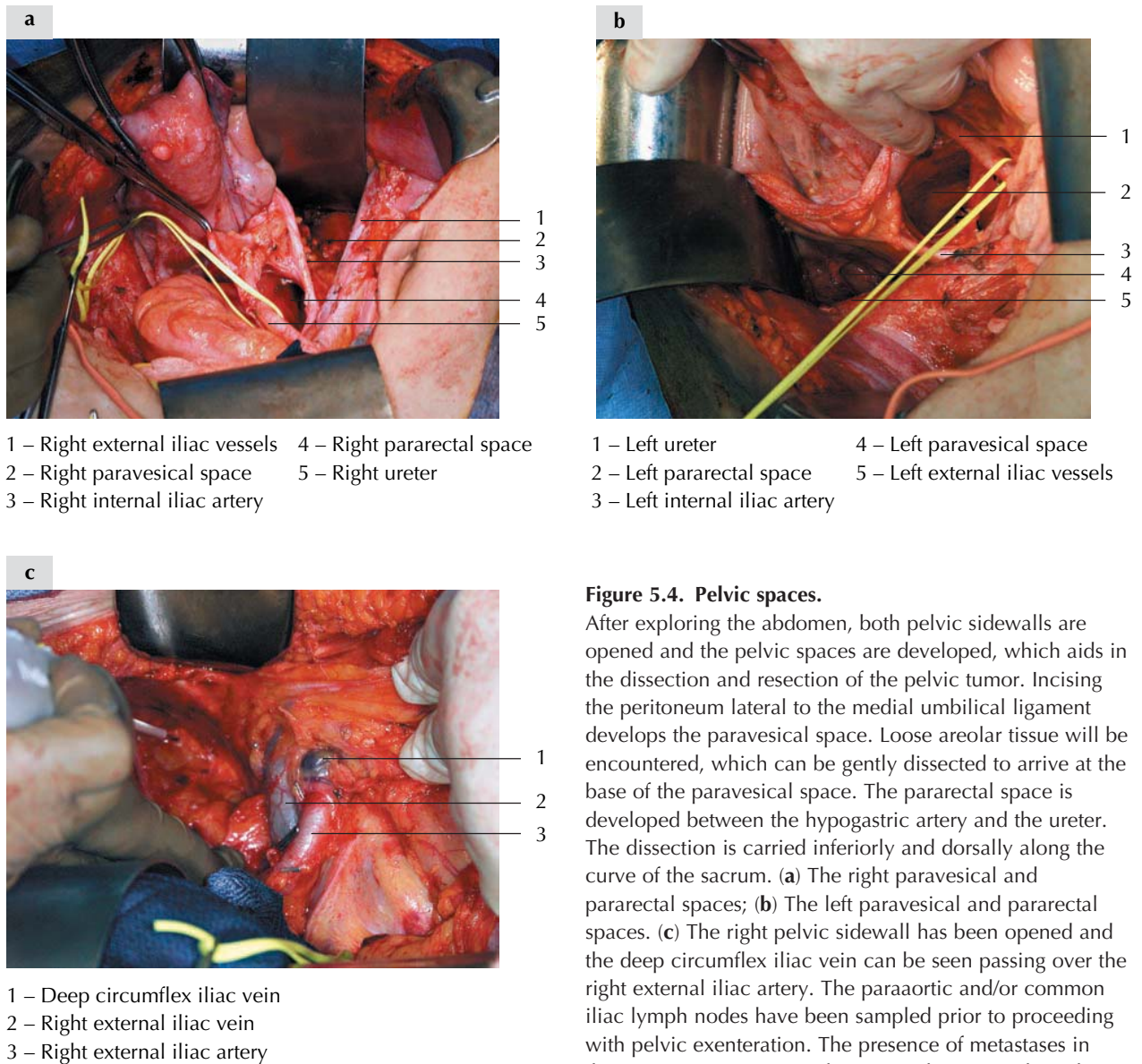

Figure 5.4. Pelvic spaces.

After exploring the abdomen, both pelvic sidewalls are opened and the pelvic spaces are developed, which aids in the dissection and resection of the pelvic tumor. Incising the peritoneum lateral to the medial umbilical ligament develops the paravesical space. Loose areolar tissue will be encountered, which can be gently dissected to arrive at the base of the paravesical space. The pararectal space is developed between the hypogastric artery and the ureter. The dissection is carried inferiorly and dorsally along the curve of the sacrum. (a) The right paravesical and pararectal spaces; (b) The left paravesical and pararectal spaces. (c) The right pelvic sidewall has been opened and the deep circumflex iliac vein can be seen passing over the right external iliac artery. The paraaortic and/or common iliac lymph nodes have been sampled prior to proceeding with pelvic exenteration. The presence of metastases in these areas is suggestive of systemic disease, making the possibility of cure after exenteration unlikely.



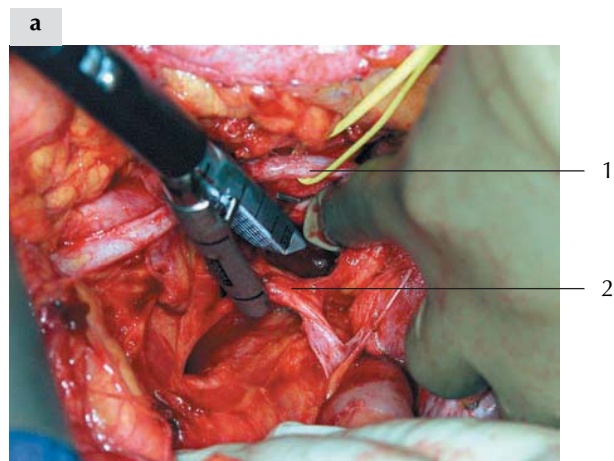

- 1 – Left ureter
2 – Left hypogastric vessels



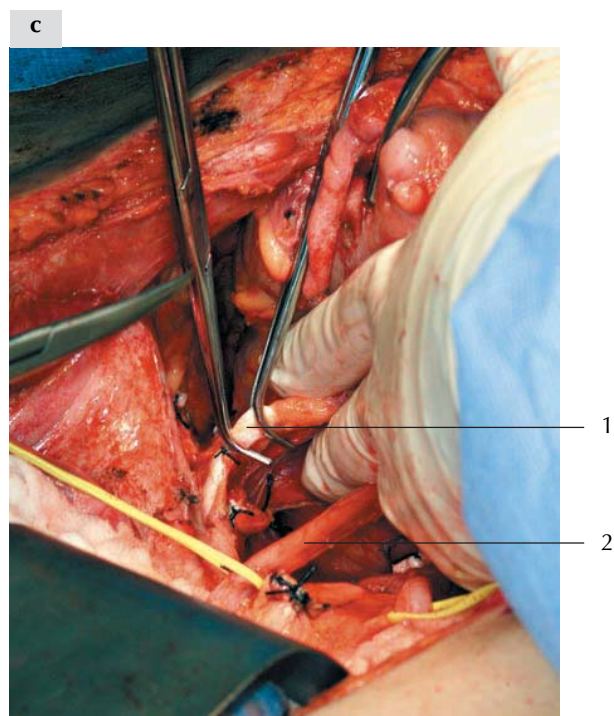

- 1 – Left hypogastric artery
2 – Left ureter



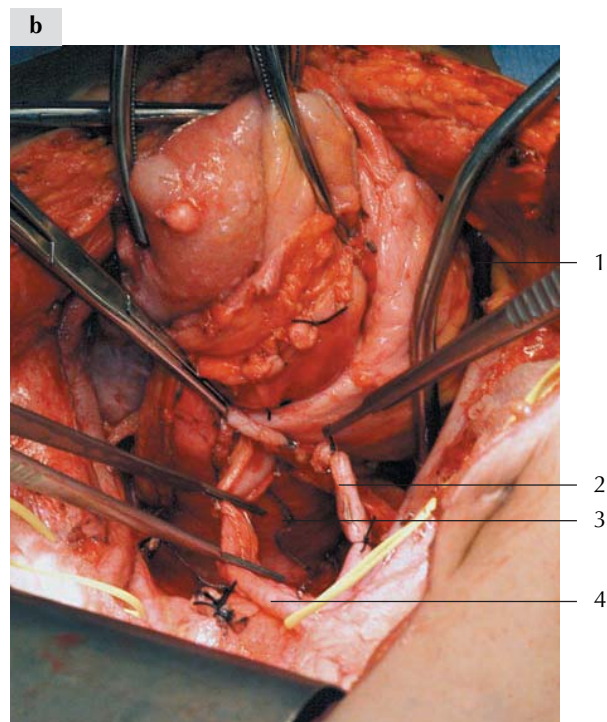

- 1 – Right paravesical space
2 – Ligated right hypogastric artery
3 – Right pararectal space
4 – Right ureter

Figure 5.5. Internal iliac vessels.

The anterior division of the internal iliac vessels are skeletonized and ligated to reduce blood flow to the pelvis and minimize blood loss. The vessels may or may not be transected after they are ligated. (a) The endoscopic stapler is used to transect and ligate the left hypogastric artery and vein. The use of stapling devices helps to decrease operative time and reduce blood loss. (b) Alternatively, the vessels may be simply ligated and not transected. The hypogastric vessels may also be transected in the traditional fashion. (c) A proximal tie has been placed prior to introducing the right-angled clamps onto the vessel, which will subsequently be transected and ligated again.

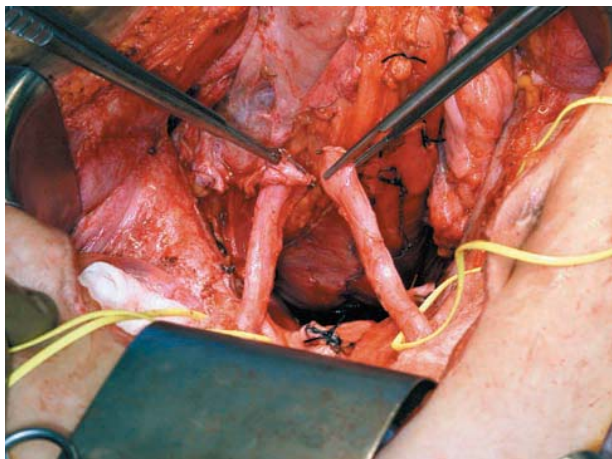

Figure 5.6. Transecting the ureters.

The ureters are transected close to the pelvic brim. They are examined closely and cut back to try to resect any portion that has been irradiated so that an unirradiated segment can be used for the ureteral anastomosis. In this picture, the ureters have been transected but will be trimmed prior to creating the uretero–ileal anastomosis.



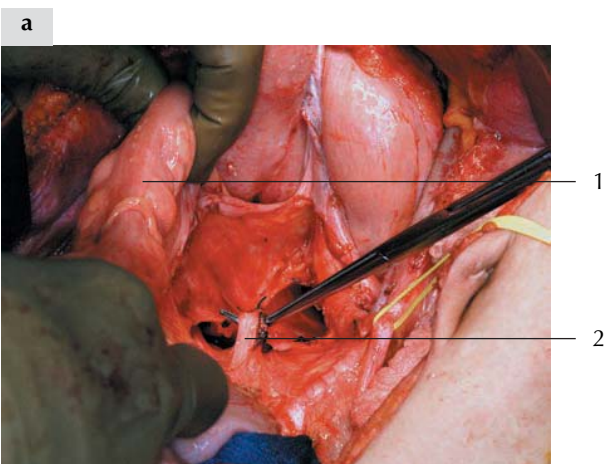

- 1 – Sigmoid colon
- 2 – Superior rectal artery



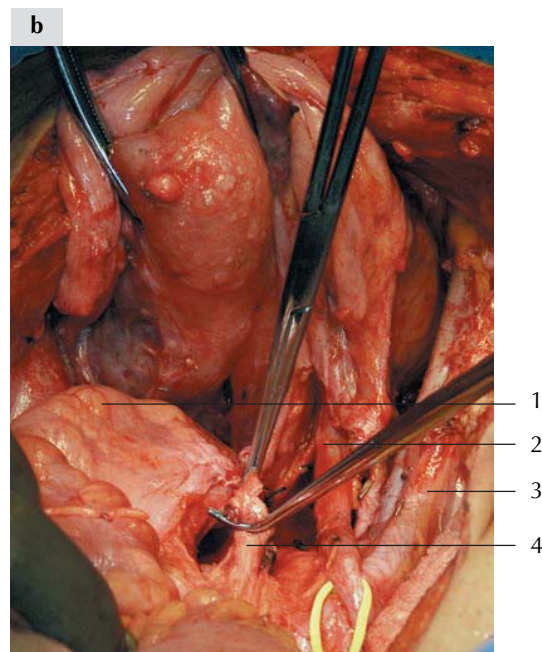

- 1 – Sigmoid colon
- 2 – Right ureter
- 3 – Right external iliac vessels
- 4 – Superior rectal artery

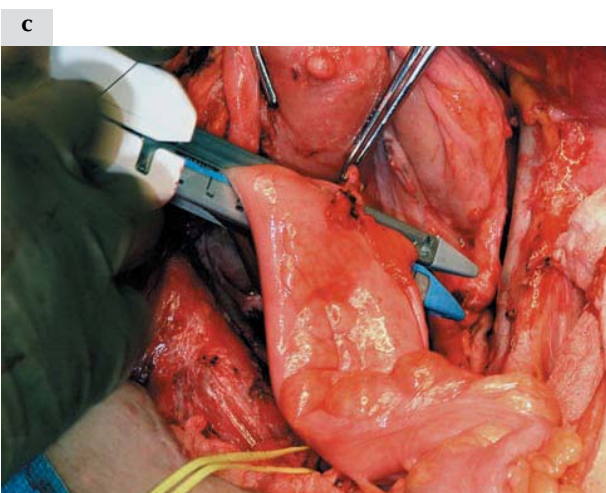

Figure 5.7. Dividing the colon.

(a) The colonic mesentery is incised to identify the superior rectal artery. (b) The artery is isolated and transected with right-angled clamps. Alternatively, the artery can be transected with the LigaSure vessel-sealing system (Covidien) or a disposable stapler with vascular loads. (c) The colon is then transected at the pelvic brim so that most of the irradiated bowel will be included with the final specimen. Usually, the left colic artery and some sigmoid branches can be preserved.

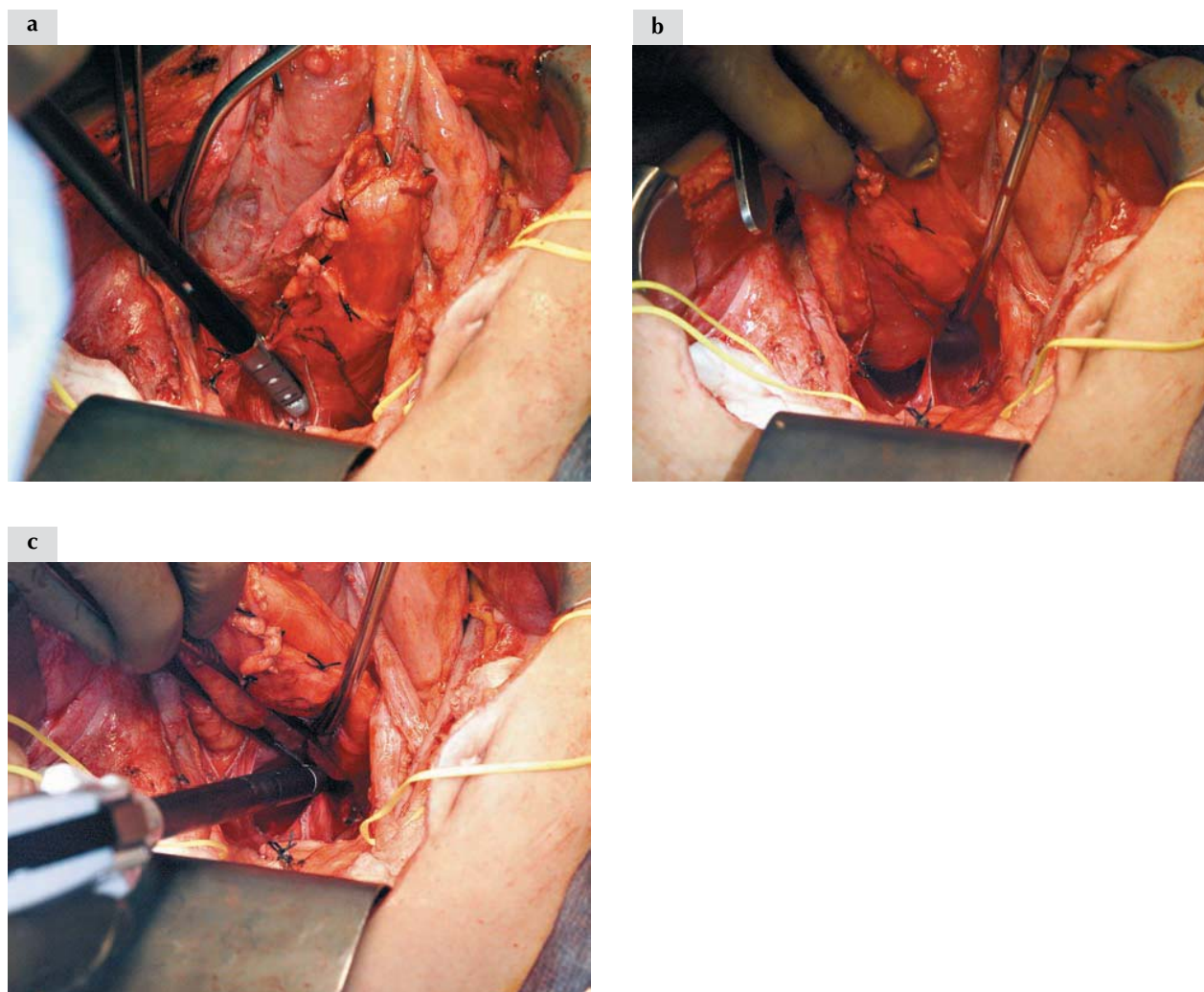

Figure 5.8. Mesorectal excision.

The distal colon is placed on traction and the presacral space is dissected. Areolar tissue can be incised with electrocautery, and the endoscopic stapler is used to transect the mesorectum. Care must be taken not to injure the sacral veins when placing the stapler, as this can lead to troublesome bleeding. (a) The sigmoid is elevated and the remaining mesenteric attachments are transected with the endoscopic stapler with vascular loads. (b) The rectosigmoid has been further mobilized and the hollow of the sacrum is now apparent. (c) Successive fires of the stapler are required to completely transect the mesorectum and gain access to the pelvic floor. The dissection from above should continue distal to the tip of the coccyx to facilitate the perineal dissection. If a supralelevator exenteration is planned, the dissection must be continued far enough to resect the tumor with an adequate negative margin.

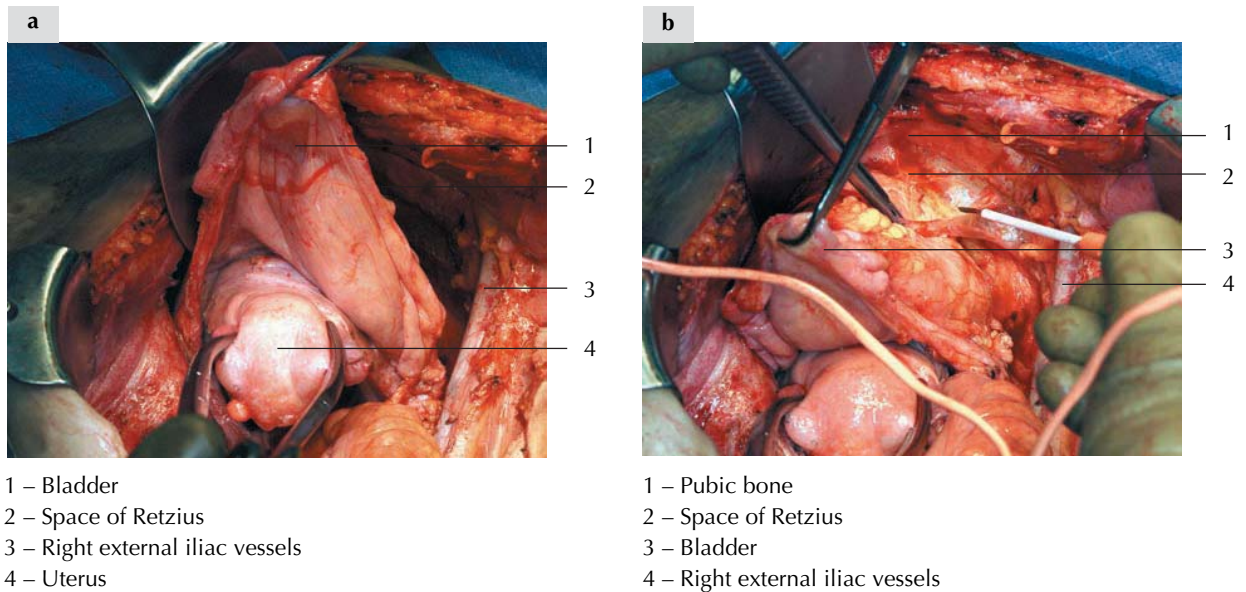

Figure 5.9. Space of Retzius.

(a) The lateral dissection is continued anteriorly until the bladder is reached. The bladder is then retracted posteriorly and the space of Retzius is entered. The anterior and lateral dissections are joined. (b) The space of Retzius is dissected along the undersurface of the pubic symphysis. Venous bleeding from the plexus of Santorini can be avoided if the dissection is performed close to the pubic bone. If a perineal phase is not performed, the urethra should be securely clamped prior to transection to avoid difficult bleeding. The transurethral urinary catheter should be removed prior to transecting the urethra. Otherwise, the dissection continues to the perineum with the urethra being dissected off the pubic bone as the last step, since bleeding can occur in this location and obscure the operative field.

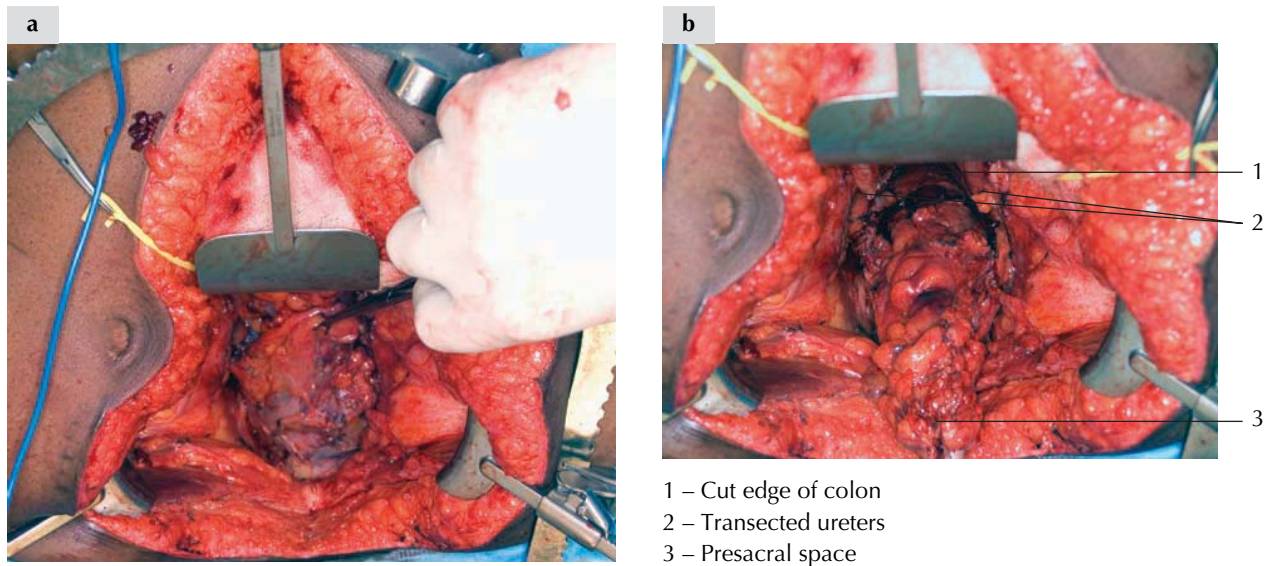

Figure 5.10. Completed pelvic dissection.

The pelvic dissection continues to the pelvic floor and the levator plate. (a) Anterior view of the completed pelvic dissection. (b) Posterior view of the completed pelvic dissection. The colon and ureters have been divided, and the perineal phase will begin from below.

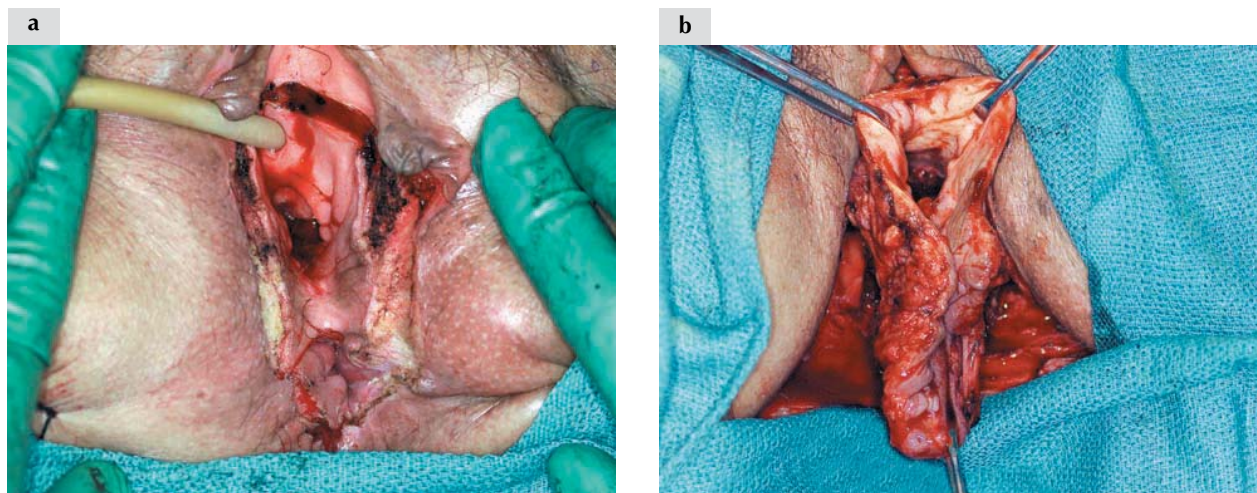

Figure 5.11. Perineal incision.

Once the pelvic dissection is complete, the surgeon or assistant moves between the patient's legs with a separate set of instruments to perform the perineal phase. (a) The perineum is incised circumferentially to delineate the portion that needs to be resected. In this case, the urethra, vagina, and rectum will all be removed. (b) The incision is then carried into the underlying subcutaneous tissues, working from posterior to anterior, to aid with visualization.



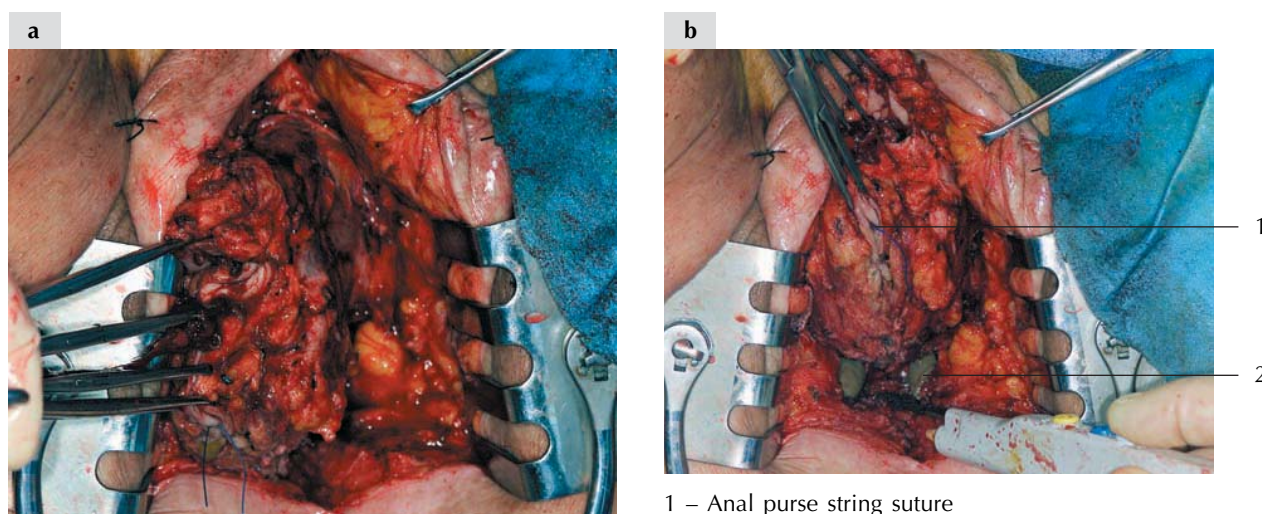

1 – Anal purse string suture
2 – Assistant's finger in the pelvis

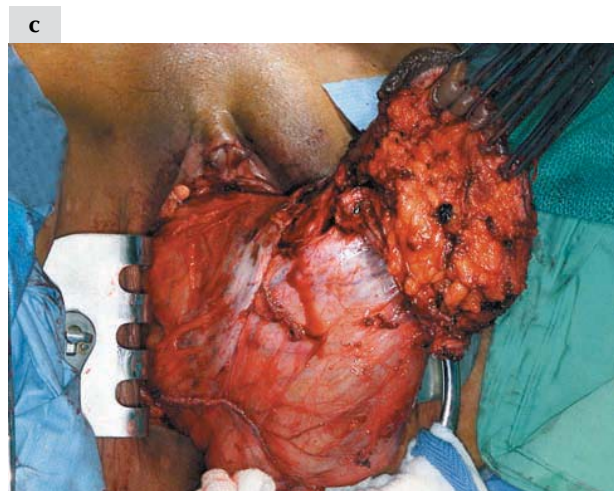

Figure 5.12. Perineal resection.

Allis clamps are used to evert the perineum. The labia majora can be temporarily sutured to the medial thigh to improve exposure if they do not need to be resected. The specimen is elevated, and the posterior incision is continued until it meets the pelvic dissection. (a) A surgeon performing the perineal phase can work with an assistant whose hand is in the pelvis to serve as a guide for depth and orientation during the perineal dissection. (b) The specimen is then retracted laterally and the incision is continued circumferentially. A Lace self-retaining retractor is shown providing additional exposure. (c) Once the specimen is free, it can be delivered through the perineum.

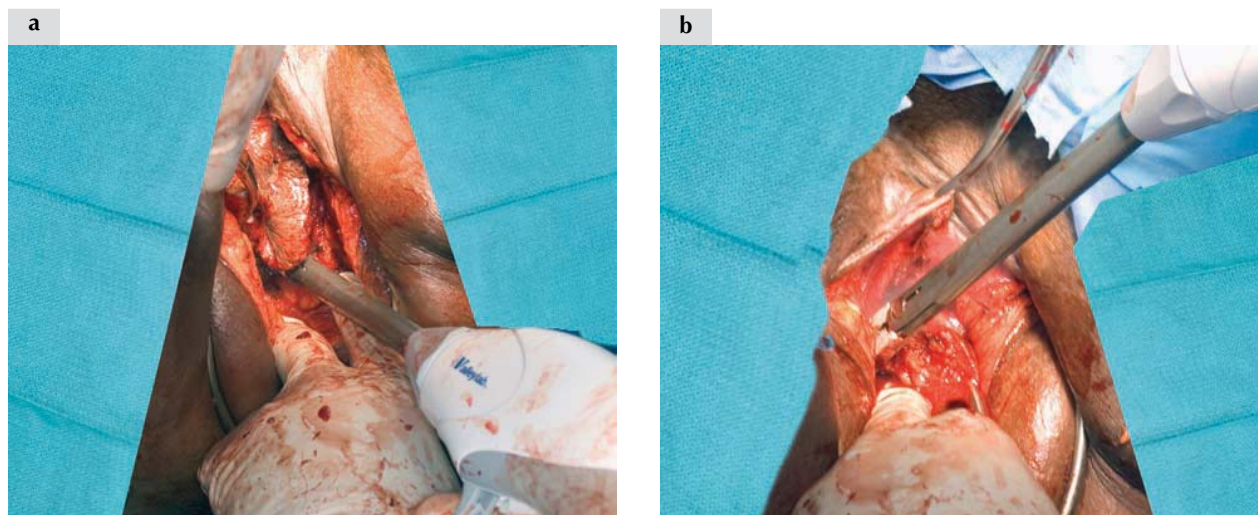

Figure 5.13. Perineal phase.

New surgical devices can be applied to the pelvic exenteration procedure. Shown here is the LigaSure device being used to dissect the pelvic floor from the perineal approach. This device and others can help to reduce both operative time and surgical blood loss. **(a)** Posterior attachments are divided using the LigaSure. **(b)** Anterior attachments near the often bloody plexus of Santorini are divided with minimal blood loss.

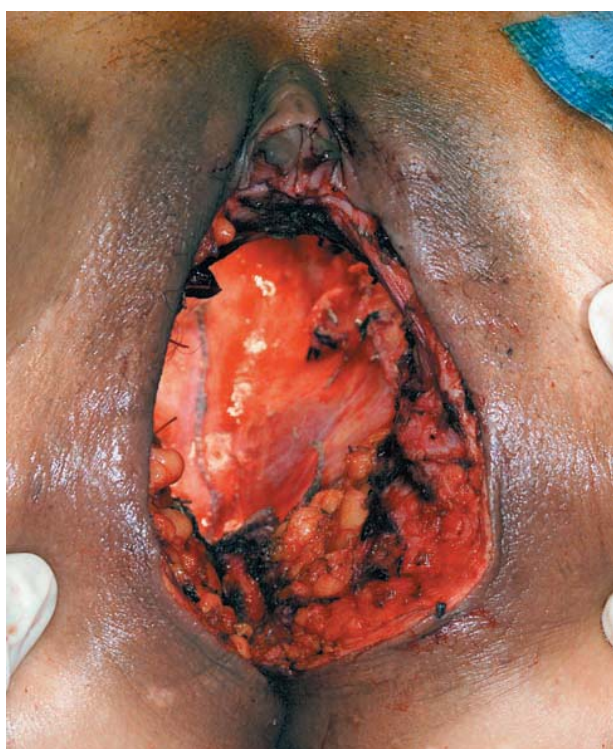

Figure 5.14. Perineal defect.

After the removal of the specimen, a large perineal defect remains. Options for closing the defect include primary closure with interrupted delayed absorbable suture or one of a variety of vascular pedicle flaps. The most commonly used flaps are the gracilis and the rectus abdominus. The gracilis flap may be unilateral or bilateral depending on whether the intent is to fill the pelvis or to create a neovagina. The rectus abdominus flap provides a large amount of tissue to fill the pelvic defect, and may also be used to create a neovagina. Since many of these patients have had prior surgery, one drawback with a rectus flap is that the main blood supply from the inferior epigastric vessels may have been previously interrupted.

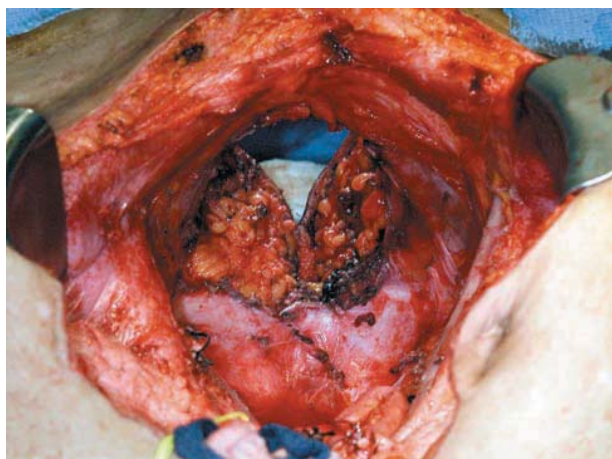

Figure 5.15. Pelvic defect.

After completing the exenterative procedure, all pelvic organs have been removed. The sidewall vessels and nerves remain, but the sacral hollow is empty and the perineal defect can be seen transabdominally. Often many staple lines can be seen, reflecting the heavy use of the endoscopic stapler, as a means to perform the exenteration in a more efficient manner.

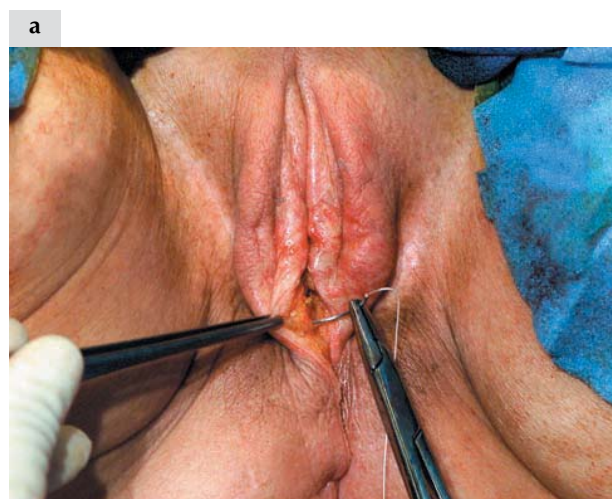

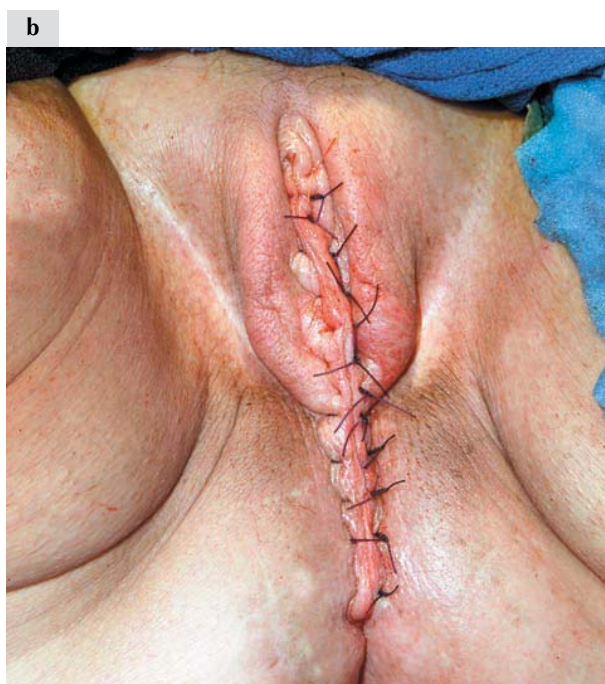

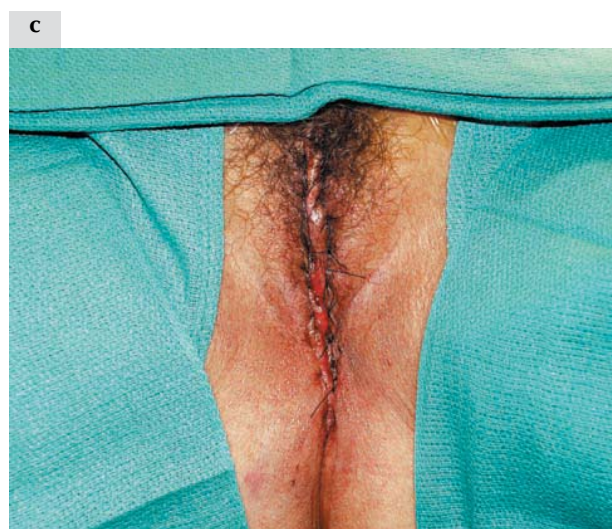

Figure 5.16. Perineum.

(a) The perineum is closed in multiple layers of interrupted delayed absorbable suture. Larger-caliber suture is used in the deeper layers, and a finer suture is used on the skin. The final appearance of the perineum will depend on the extent of perineal resection (contrast (b) and (c)). At the conclusion of the procedure a sterile dressing is placed on the perineum and held in place with a pelvic binder.



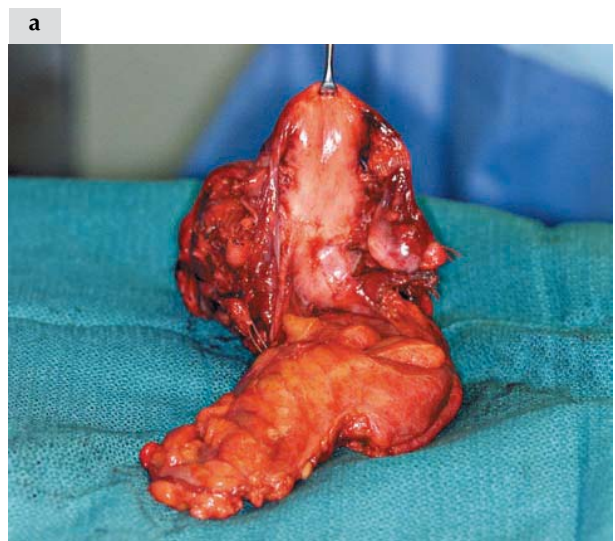

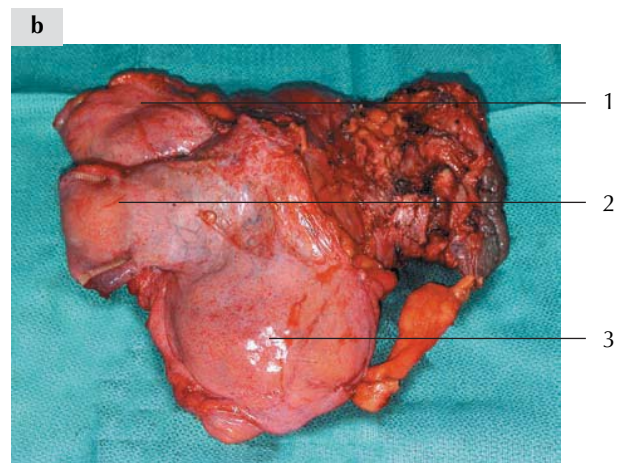

- 1 – Sigmoid
- 2 – Uterus
- 3 – Bladder



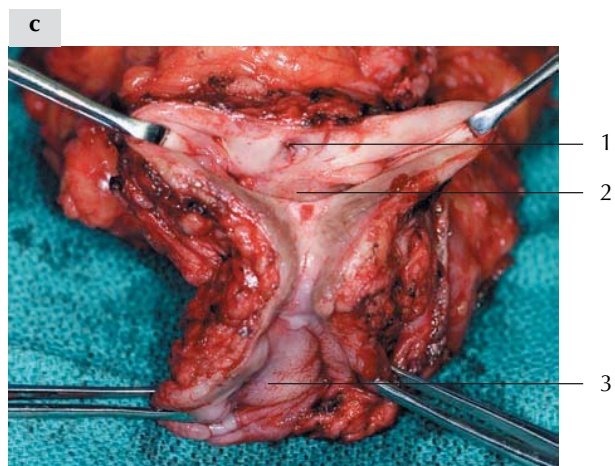

- 1 – Urethra
- 2 – Vagina
- 3 – Rectum

Figure 5.17. Specimen.

(a) The posterior view of the specimen shows the distal sigmoid in relation to the uterus, which is elevated with a clamp. (b) The superior view shows the bladder in relation to the uterus, with the sigmoid seen posteriorly. (c) The anterior view shows the relations within the perineum.

Non-continent urinary conduit (ileal conduit)

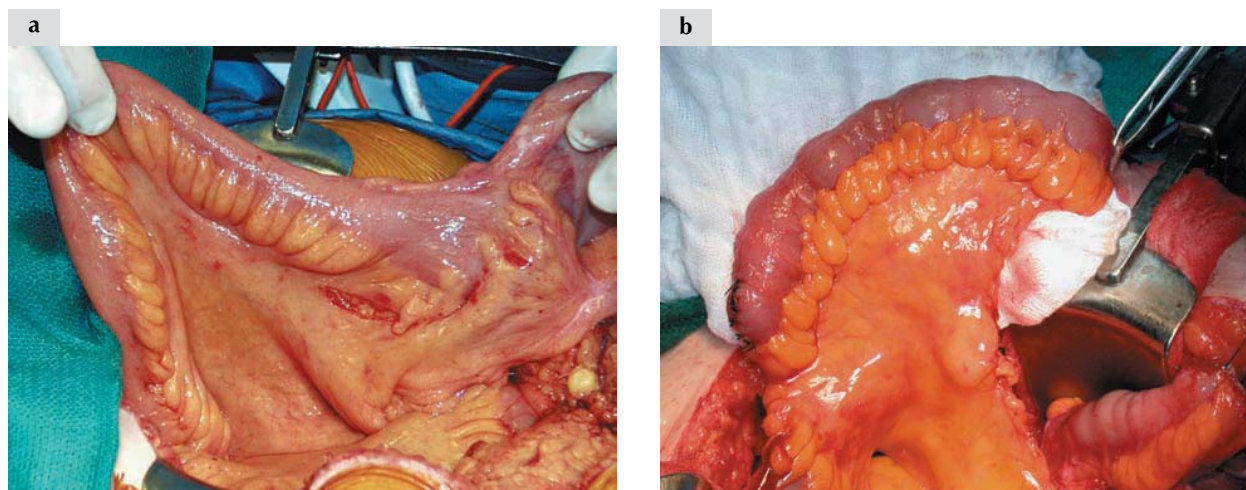

Figure 5.18. Dividing the bowel.

(a) An 8–10-cm segment of ileum is chosen approximately 10 cm proximal to the cecum. The ileum is manipulated to ensure that it will span from the ureters to the abdominal wall. If ureteral mobility is a problem, the conduit may be made longer to provide adequate length for a tension-free uretero–ileal anastomosis. (b) The bowel is transected in two sites to create a defunctionalized segment of ileum, with care taken not to disrupt the mesenteric blood supply to this area. The proximal and distal ilea are reanastomosed in the usual fashion (described in Chapter 4). The butt-end of the ileal conduit may remain closed with the stapler or excluded with permanent silk suture.

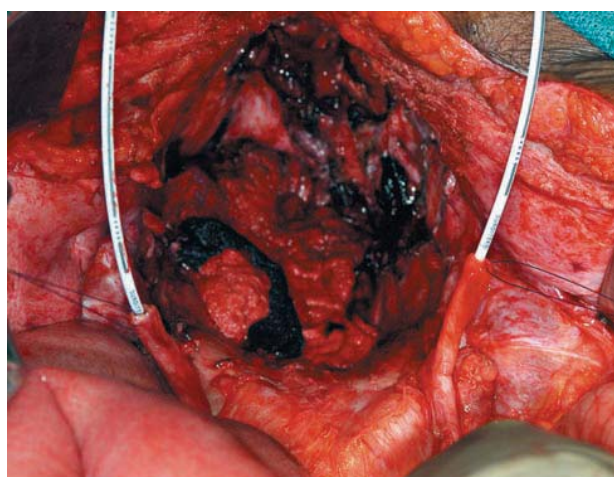

Figure 5.19. Ureters.

The ureters are transected at approximately the level of the pelvic brim to resect the distal portion that may have been previously irradiated. This will reduce the likelihood of leakage and stricture from the uretero–ileal anastomosis. They are mobilized only enough so that adequate length is obtained for a tension-free anastomosis. Aggressive mobilization or skeletonization of the periurethral tissues increases the risk of devascularization and subsequent stricture formation. It is prudent to intentionally leave some tissue attached to the ureters as the blood supply runs longitudinally. Single-J ureteral stents may be placed at the discretion of the operator to bridge the uretero–ileal anastomosis, though they are not required.

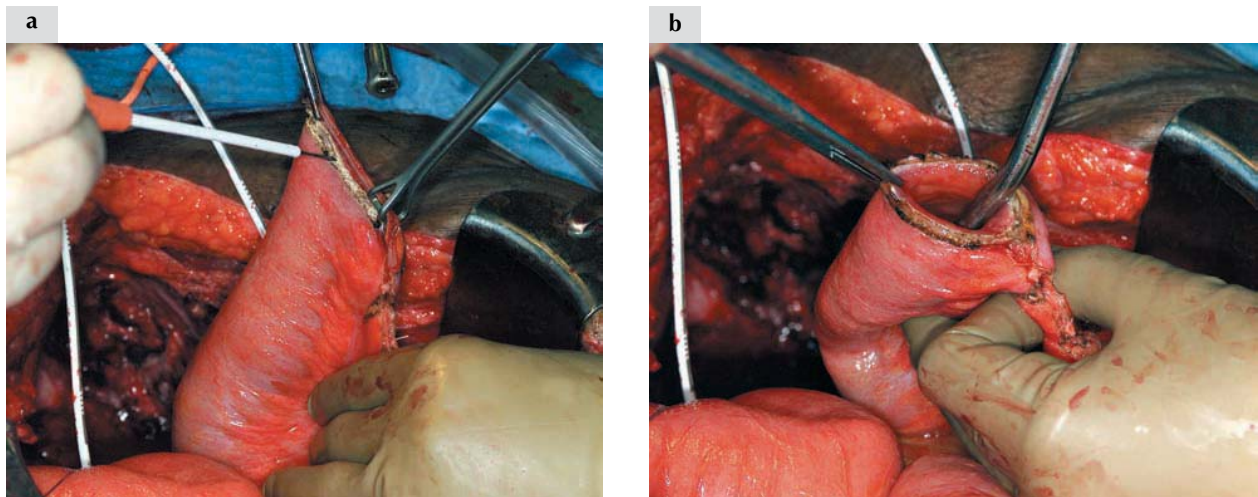

Figure 5.20. Opening the ileum.

(a) The distal end of the conduit is opened with electrocautery or scissors to completely excise the staple line. (b) The lumen is then suctioned to remove residual small-bowel contents. If the non-continent conduit is created with a different segment of intestine, such as the sigmoid or transverse colon, it too should be thoroughly cleaned prior to the anastomosis.

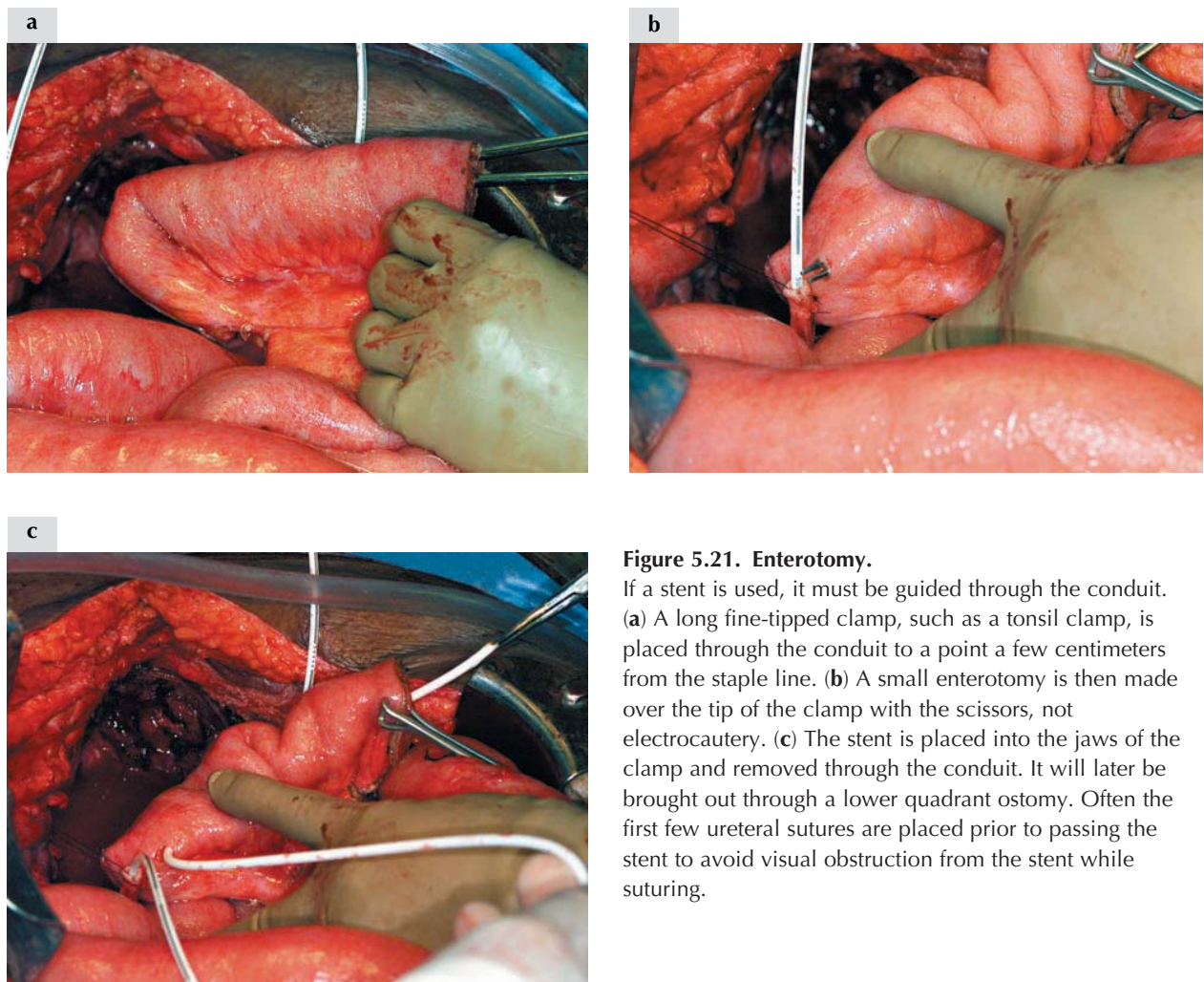

Figure 5.21. Enterotomy.

If a stent is used, it must be guided through the conduit. (a) A long fine-tipped clamp, such as a tonsil clamp, is placed through the conduit to a point a few centimeters from the staple line. (b) A small enterotomy is then made over the tip of the clamp with the scissors, not electrocautery. (c) The stent is placed into the jaws of the clamp and removed through the conduit. It will later be brought out through a lower quadrant ostomy. Often the first few ureteral sutures are placed prior to passing the stent to avoid visual obstruction from the stent while suturing.

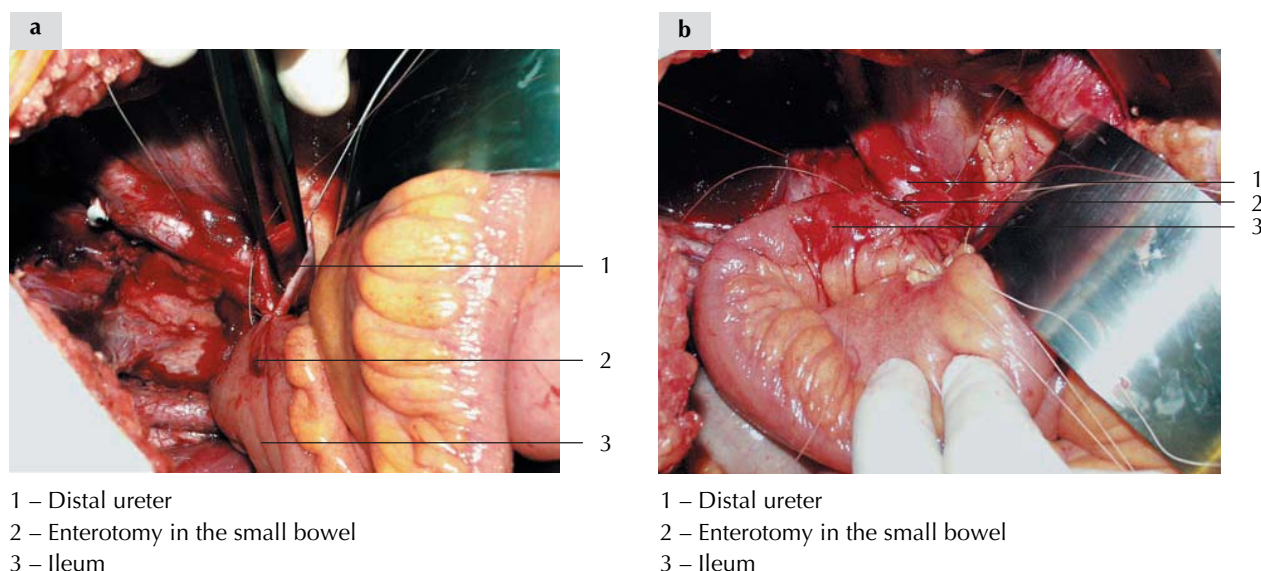

Figure 5.22. Beginning the anastomosis.

The uretero–ileal anastomosis begins from posterior to anterior. **(a)** The initial suture is placed at the most inferior part of the planned anastomosis. If a stent is used, it is placed into the renal pelvis prior to beginning the anastomosis. Fluoroscopy is not necessary to place the stent; however, a postoperative radiograph should be obtained to confirm placement in the renal pelvis and to serve as a baseline for comparison against future films. In this case, the ureter was widely patent, and a stent was not passed. If the ureter has not been subject to chronic dilation, it is spatulated with a Potts–Smith scissors. The first few sutures are placed and tied. **(b)** The remaining sutures are laid into place and tied sequentially at the same time. The placement of sutures begins posteriorly and moves anteriorly. Usually six to eight sutures of 4–0 polyglactin are required to complete the anastomosis.

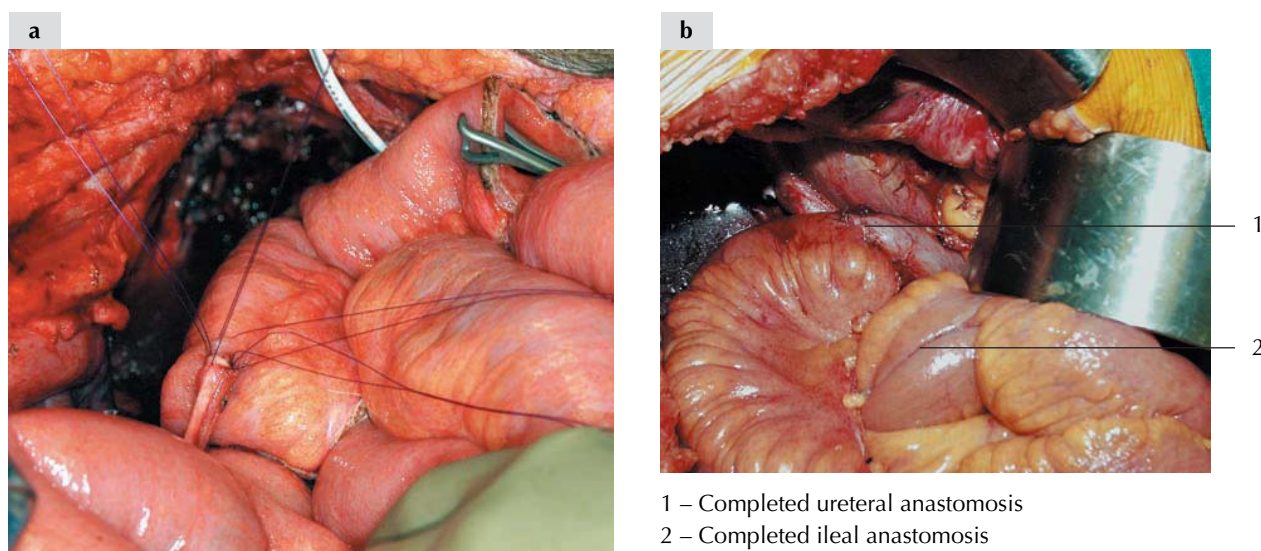

Figure 5.23. Completing the anastomosis.

(a) The remaining sutures are placed, and the ureter is seen in close approximation to the ileum. These sutures are then carefully tied. The identical procedure is performed on the contralateral ureter. Again, if a stent is used, a clamp should be placed through the conduit to serve as a guide. If a stent is not used, the ileum may be opened directly over the site of anastomosis. **(b)** A completed right uretero–ileal anastomosis and the reanastomosed small bowel are seen. The distal portion of the ileum is then brought to the abdominal wall. It is not our practice to suture the proximal end of the conduit to the sacral promontory.

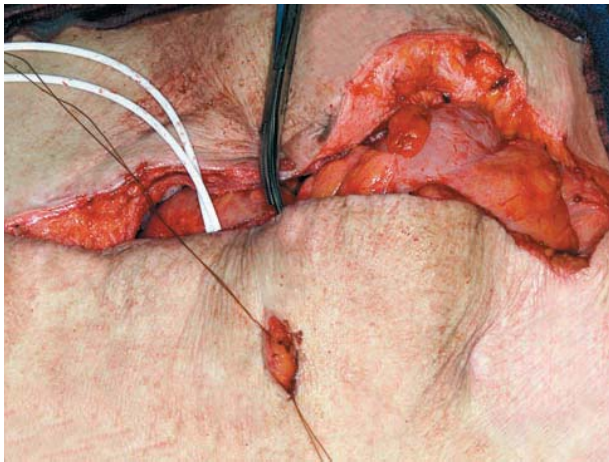

Figure 5.24. Creating the stoma.

An ostomy is created in the right lower quadrant. It is recommended that an enterostomal therapist evaluates the patient preoperatively and marks the appropriate ostomy sites. The site should be chosen in a location that will not be cumbersome for the patient to change the appliance or interfere with the normal position of clothing. If the site has not been previously marked, it should be placed two-thirds from the anterior iliac spine toward the umbilicus. It is important that the ileum is brought through the rectus abdominus muscle to minimize the risk of stomal herniation.

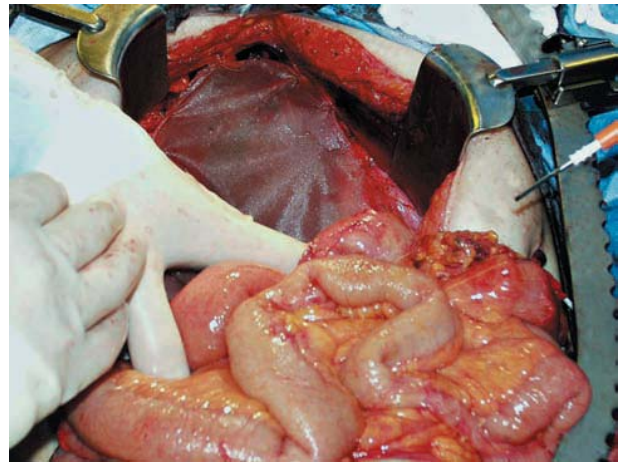

Figure 5.25. Filling the pelvis.

Prior to closing the abdomen, it is prudent to fill the pelvis with some sort of material. If a neovagina is created, this will provide bulk in the pelvis. Otherwise, an omental pedicle flap may be placed to fill in this defect. A delayed absorbable mesh offers an attractive alternative to a tissue flap in the pelvis. It will keep the small bowel from prolapsing into the pelvis and decrease the likelihood of small-bowel obstruction and fistula formation. In comparison to a permanent mesh, it has a lower likelihood of resulting in a serious pelvic infection that would require mesh removal. Closed suction drains are placed in the pelvis and beneath the ureteral anastomoses.

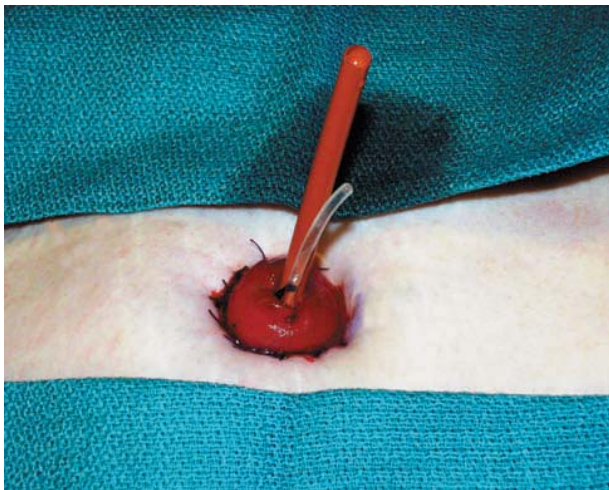

Figure 5.26. Completed conduit.

The completed ileal conduit is shown after closure of the abdomen and prior to placement of the stomal appliance. The rosebud is created with delayed absorbable suture (described in Chapter 4), and any catheters protruding through the conduit are sutured in place to prevent accidental dislodging or migration. An 18 French (18F) fenestrated catheter is placed through the stoma, beyond the fascia, to prevent obstruction of urine at the fascial level during initial healing. In this case, the anatomical circumstances dictated that only one ureter be stented. The stents are usually left in place for 7–10 days, and radiologic imaging is not required.

Continent urinary conduit (modified Penn pouch)



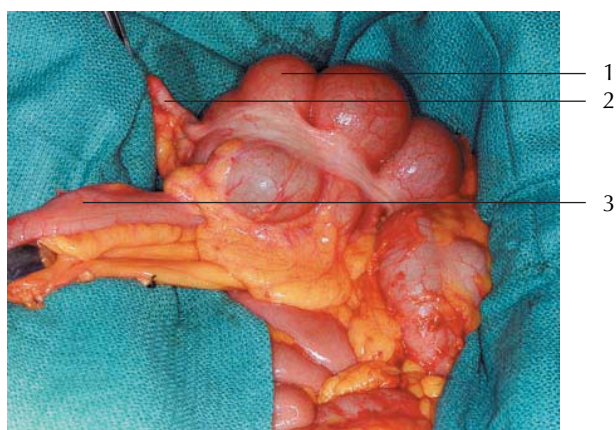

- 1 – Cecum
- 2 – Appendix
- 3 – Terminal ileum

Figure 5.27. Anatomy.

The appendix serves as the perfect source for the catheterizable limb of the continent urinary conduit if it has not been previously removed, demonstrates no significant radiation damage, and has an adequate lumen. If the appendix has been removed, alternative configurations should be considered, including the Miami or Indiana pouch. In this section, a modification of the Penn pouch will be described. For this technique, the ureters are implanted into a segment of distal ileum approximately 10 cm from the ileocecal valve; the appendix serves as the catheterizable limb and continence valve, and the ascending colon functions as the reservoir. A longer segment of terminal ileum can be used if additional length is needed to replace excised or irradiated ureters. The ureters are not tunneled, but implanting them proximal to the ileocecal valve prevents reflux, which is more likely to occur in a pouch that uses the ascending colon as both the reservoir and the site of ureteral implantation. The appendix is placed into a submucosal tunnel in situ to provide a short efferent limb that is easy to catheterize. Traditional ileocecal pouches that use the terminal ileum as the efferent limb have demonstrated higher revision rates for difficult catheterization or stomal incontinence.

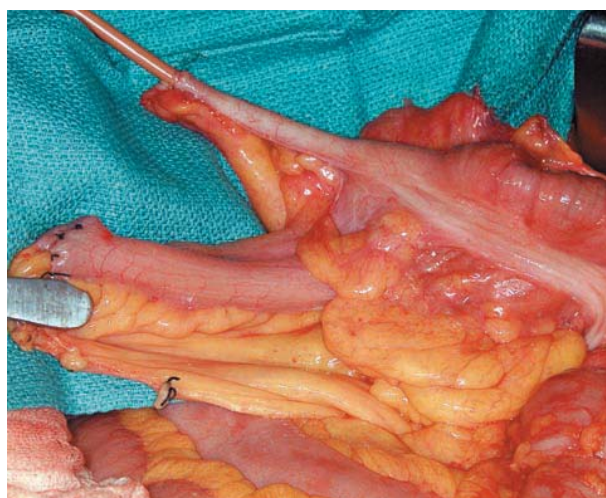

Figure 5.28. Cannulating the appendix.

The mesentery of the appendix is carefully mobilized, taking care not to disrupt the appendiceal artery as this will lead to subsequent ischemia and necrosis. The tip of the appendix is resected, and the appendix is cannulated first with a fine probe or an 8F pediatric feeding catheter. Subsequently, the appendix is dilated to accommodate a 12–14F red rubber catheter.

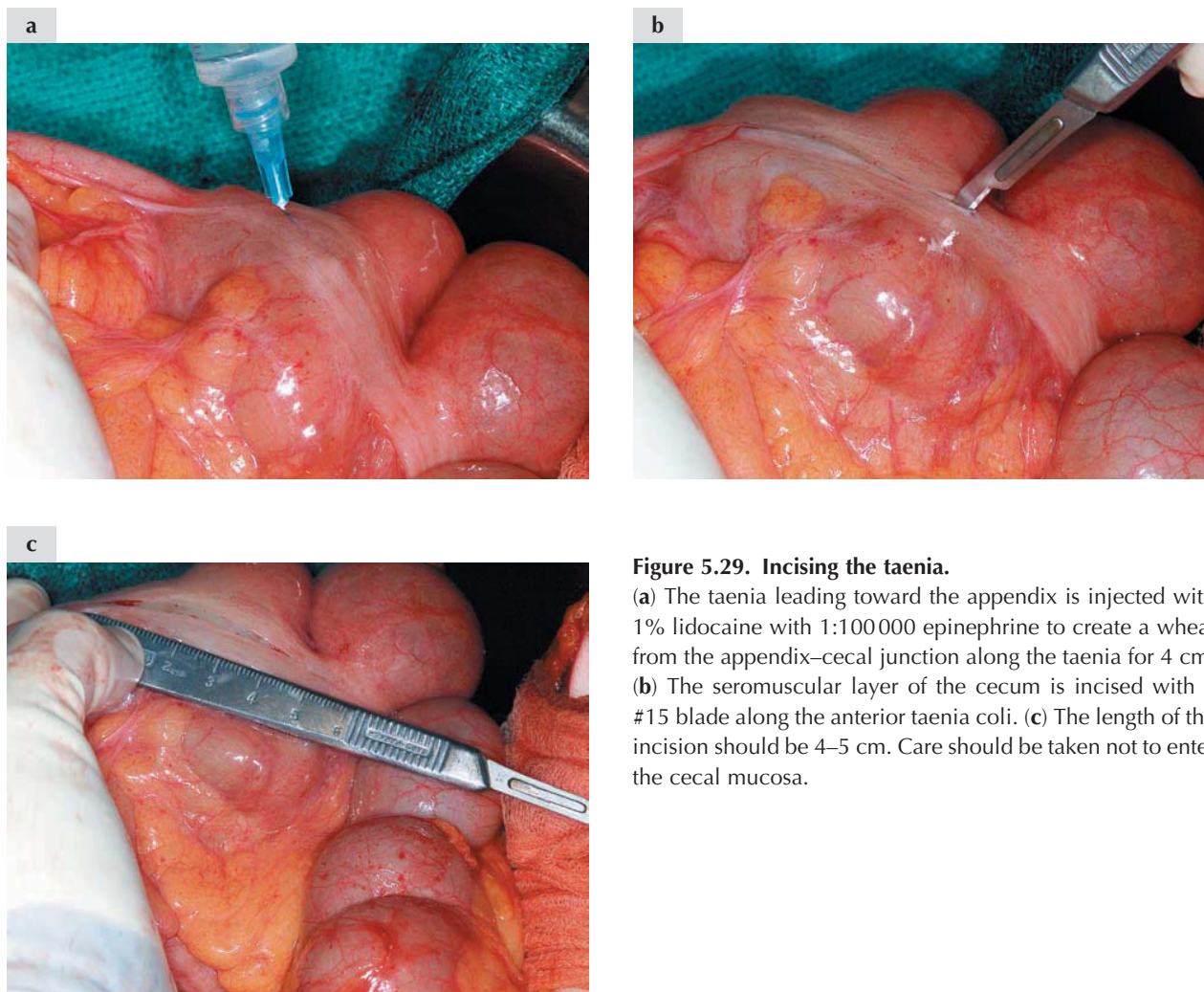

Figure 5.29. Incising the taenia.

(a) The taenia leading toward the appendix is injected with 1% lidocaine with 1:100 000 epinephrine to create a wheal from the appendix–cecal junction along the taenia for 4 cm. (b) The seromuscular layer of the cecum is incised with a #15 blade along the anterior taenia coli. (c) The length of the incision should be 4–5 cm. Care should be taken not to enter the cecal mucosa.

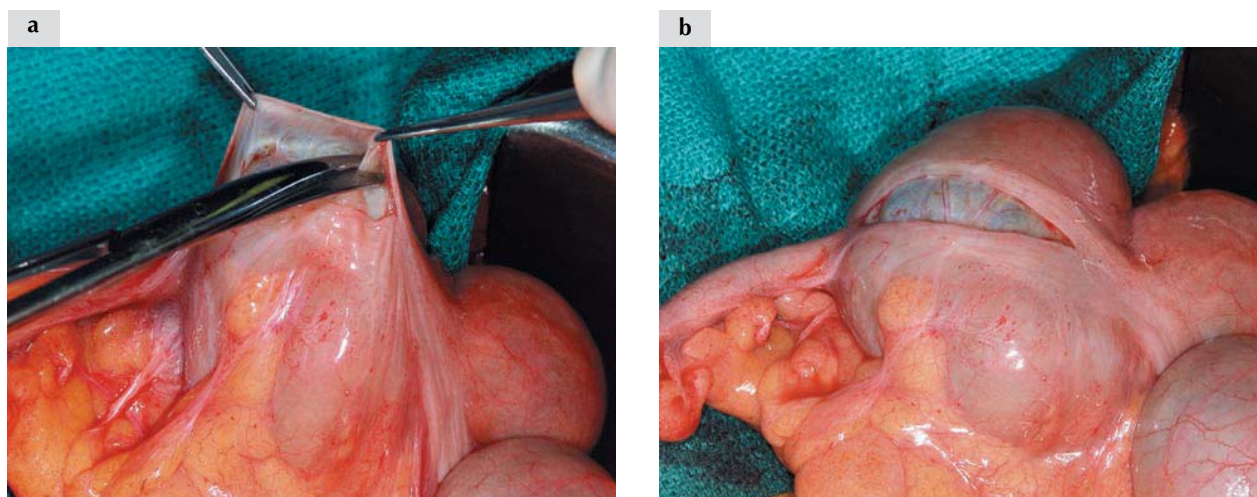

Figure 5.30. Undermining the cecum.

(a) The seromuscular incision is undermined with the Metzenbaum scissors to create a trough for subsequent embedding of the appendix. (b) When complete, the mucosa of the cecum is readily apparent.

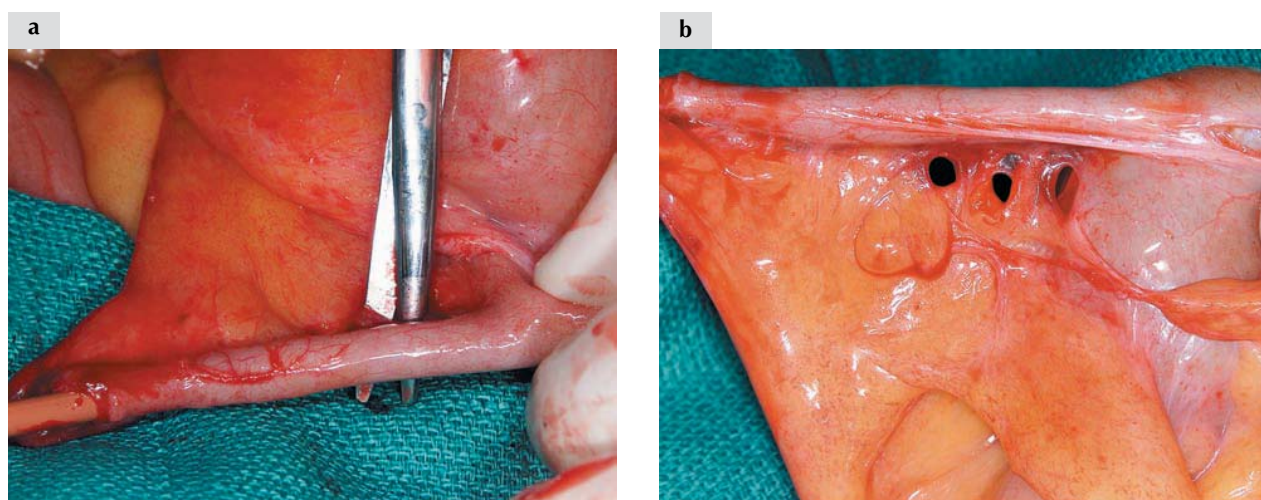

Figure 5.31. Creating windows of Deaver.

Several windows are created beneath the appendix, which will subsequently be used to tunnel and secure the appendix.

(a) Scissors are used to carefully identify avascular windows of Deaver beneath the appendix. Care should again be taken not to disrupt the appendiceal artery or its branches. Staying very close to the appendix is useful in avoiding these vessels. (b) Usually, three windows will provide adequate ability to tunnel and secure the appendix.

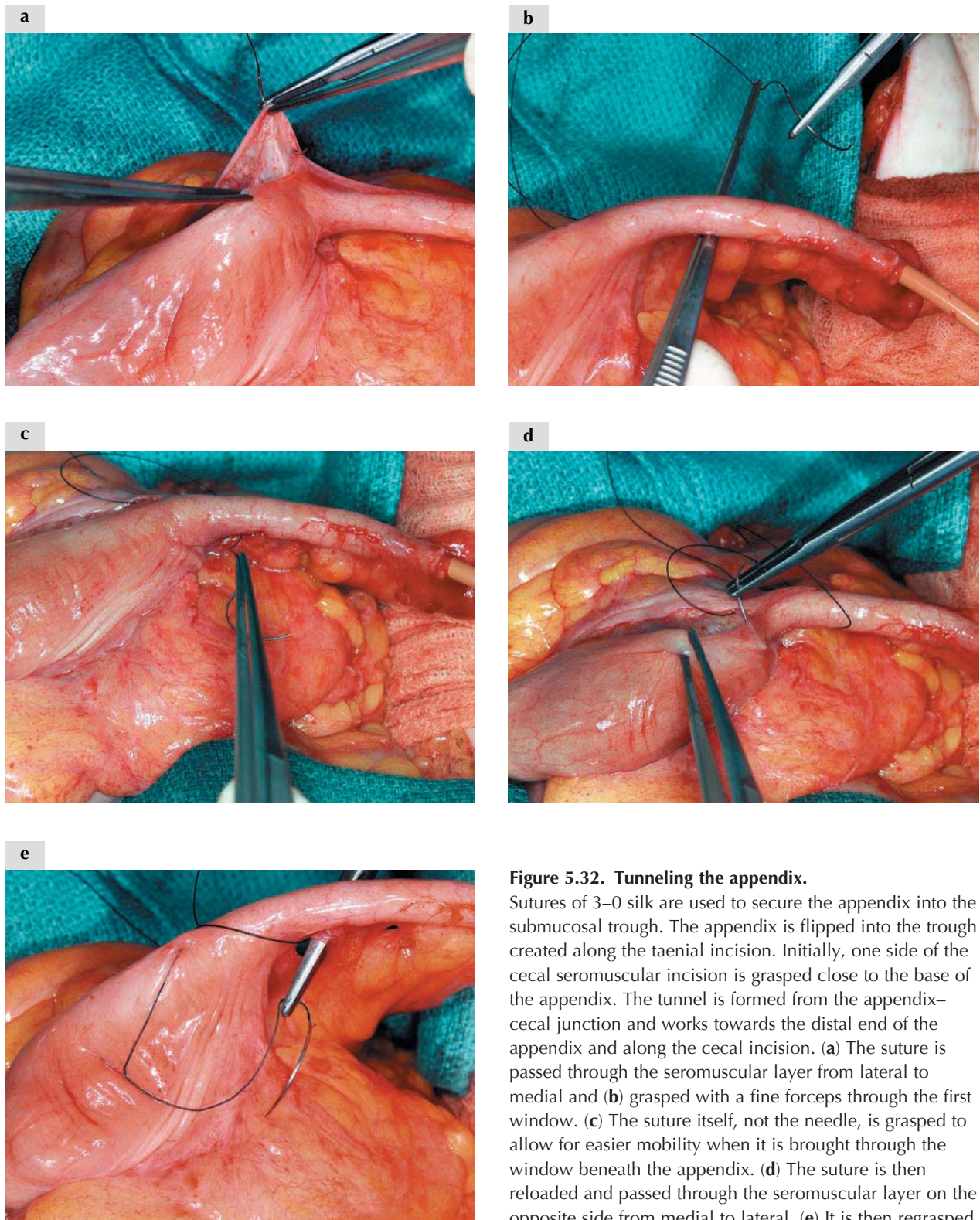

Figure 5.32. Tunneling the appendix.

Sutures of 3–0 silk are used to secure the appendix into the submucosal trough. The appendix is flipped into the trough created along the taenial incision. Initially, one side of the cecal seromuscular incision is grasped close to the base of the appendix. The tunnel is formed from the appendix–cecal junction and works towards the distal end of the appendix and along the cecal incision. (a) The suture is passed through the seromuscular layer from lateral to medial and (b) grasped with a fine forceps through the first window. (c) The suture itself, not the needle, is grasped to allow for easier mobility when it is brought through the window beneath the appendix. (d) The suture is then reloaded and passed through the seromuscular layer on the opposite side from medial to lateral. (e) It is then regrasped through the window to be brought back beneath the appendix in the opposite direction. The appendix is secured into the trough as this suture reopposes the serosa of the cecal flaps.

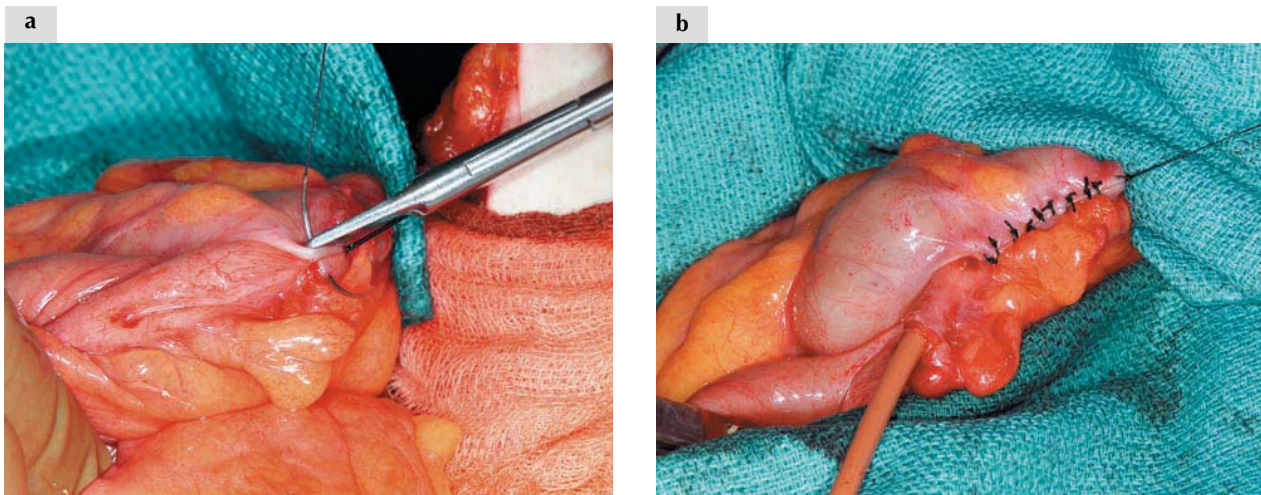

Figure 5.33. Completing the embedment.

(a) The additional sutures are placed from one seromuscular layer through the window to the other side, which is then sutured, passed back, and tied. The subsequent stitches are not quite as complex since the appendix has already been inverted. (b) After completing the suturing through the windows, the remainder of the undermined cecal serosa is reapproximated over the appendix with interrupted permanent silk sutures.

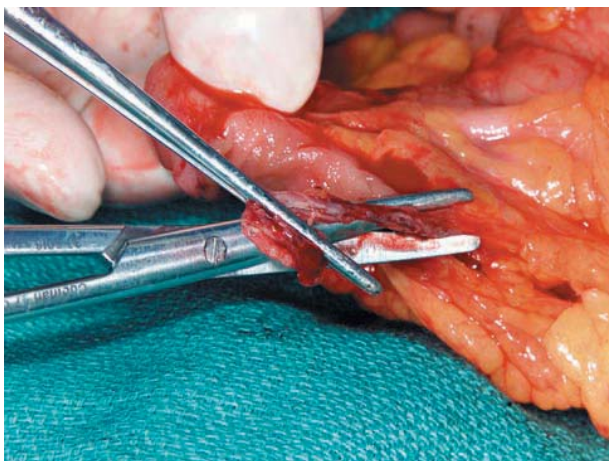

Figure 5.34. Creating the reservoir.

The reservoir is created from approximately 25 cm of ascending colon with care taken not to disrupt the middle colic vessels. The colon is divided with a disposable stapler (described in Chapter 4). The hepatic flexure needs to be mobilized to gain adequate length for the reservoir and mobility to perform the ileocolic anastomosis. The first step in creating the reservoir is to excise the entire staple line so that the colon can be opened and cleaned. The purpose of detubularizing the colon is to eliminate the normal peristaltic activity of the colon, which provides a low-pressure, high-capacity reservoir.

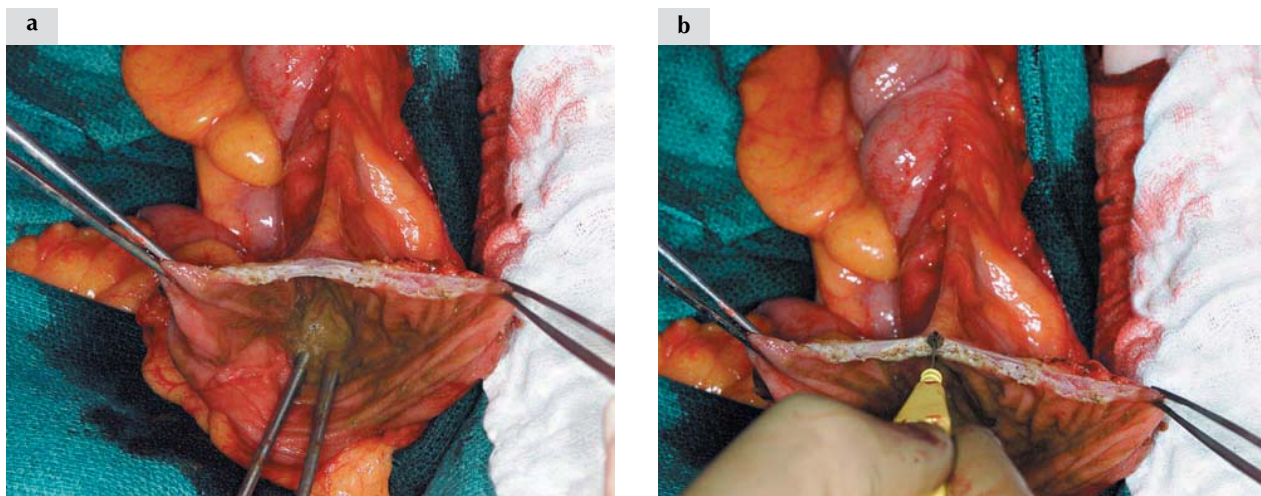

Figure 5.35a,b. Opening the colon.

The colon is grasped lateral to the anterior taenia coli. It is opened longitudinally along the taenia with electrocautery. A forceps or clamp can serve as a guide to assist in opening the colon, which is opened all the way to the cecum. When performing a modified Penn pouch the incision stops prior to reaching the base of the cecum near the appendiceal trough.

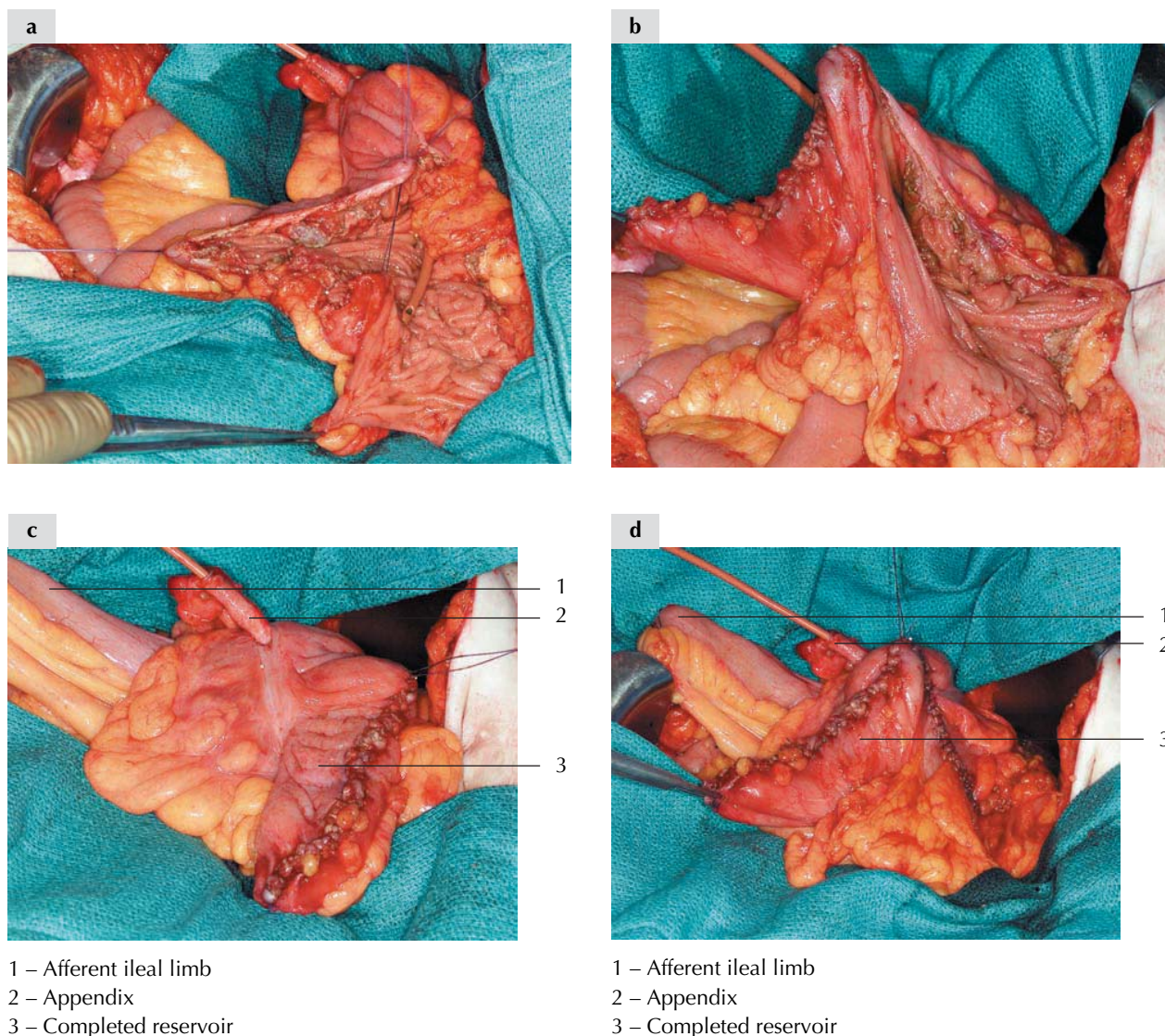

Figure 5.36. Suturing the reservoir.

The reservoir is created with two layers of continuous 3-0 polyglactin sutures. The red rubber catheter is adjusted to lie in the base of the pouch. (a) The entire ascending colon has been opened and thoroughly rinsed with normal saline to remove as much of the colonic contents as possible. A stay suture is placed to align the edges of the bowel. In this case, since the cecum has not been completely divided, the bowel will be closed with two adjoining suture lines. (b) One side of the reservoir had been closed, and the lumen can still be seen on the other side. (c) The embedded in situ appendix as it protrudes from the reservoir. This is the posterior view of the appendiceal limb, whereas previously, the anterior view was seen during its creation. (d) The completed pouch. The ureters are now inserted into the proximal end of the ileal afferent limb in the manner described above for the ileal conduit. The ureters are placed end to side into the terminal ileum without tunneling.



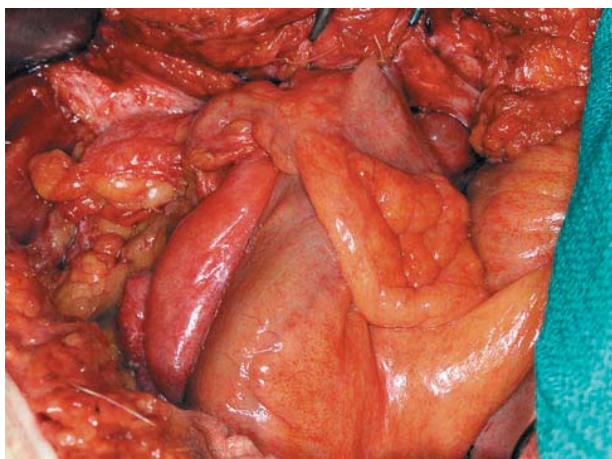

Figure 5.37. Fixation.

The appendiceal limb is usually anastomosed to the base of the umbilicus, though it may also come out through the right lower quadrant. The completed pouch is fixed to the anterior abdominal wall just lateral and superior to the umbilicus. When beginning the pelvic exenteration it is prudent to extend the skin and fascial incisions to the left side of the umbilicus so that a 2-cm edge of fascia is available for closure. Care is taken so that the pouch and appendix are not injured during the fascial closure. It is wise to use interrupted sutures through this area so that the pouch can be thoroughly interrogated prior to final abdominal closure.

References

1. Brunschwig A. Complete excision of pelvic viscera for advanced carcinoma. *Cancer* 1948;1:177–83.
2. Penalver MA, Angioli R, Mirhashemi R, Malik R. Management of early and late complications of ileocolonic continent urinary reservoir (Miami pouch). *Gynecol Oncol* 1998;69:185–91.
3. Ramirez PT, Modesitt SC, Morris M et al. Functional outcomes and complications of continent urinary diversions in patients with gynecologic malignancies. *Gynecol Oncol* 2002;85:285–91.
4. Crozier M, Morris M, Levenback C et al. Pelvic exenteration for adenocarcinoma of the uterine cervix. *Gynecol Oncol* 1995;58:74–8.
5. Matthews CM, Morris M, Burke TW et al. Pelvic exenteration in the elderly patient. *Obstet Gynecol* 1992;79:773–7.
6. Morley GW, Hopkins MP, Lindenauer SM, Roberts JA. Pelvic exenteration, University of Michigan: 100 patients at 5 years. *Obstet Gynecol* 1989;74:934–43.
7. Shingleton HM, Soong SJ, Gelder MS et al. Clinical and histopathologic factors predicting recurrence and survival after pelvic exenteration for cancer of the cervix. *Obstet Gynecol* 1989;73:1027–34.
8. Stanhope CR, Webb MJ, Podratz KC. Pelvic exenteration for recurrent cervical cancer. *Clin Obstet Gynecol* 1990;33: 897–909.
9. Barakat RR, Goldman NA, Patel DA et al. Pelvic exenteration for recurrent endometrial cancer. *Gynecol Oncol* 1999;75:99–102.
10. Gemignani ML, Alektiar KM, Leitao M et al. Radical surgical resection and high-dose intraoperative radiation therapy (HDR-IORT) in patients with recurrent gynecologic cancers. *Int J Radiat Oncol Biol Phys* 2001;50:687–94.
11. Hockel M. Laterally extended endopelvic resection: surgical treatment of infrailiac pelvic wall recurrences of gynecologic malignancies. *Am J Obstet Gynecol* 1999;180:306–12.

6 Retroperitoneal lymph node dissection

Oliver Zivanovic, Nadeem R Abu-Rustum, and Joel Sheinfeld

Anatomy

The aorta enters the abdominal cavity from the thorax through the hiatus of the diaphragm. Upon entering the abdomen, the aorta descends in a midline position and bifurcates into the common ilial arteries at the level of the L4–L5 interspace (Figure 6.1). The paraaortic lymph nodes are part of the lumbar lymph node group. There are three subgroups: preaortic, retroaortic, and lateral aortic (right and left). The preaortic group drains the abdominal part of the gastrointestinal tract down to the mid-rectum, whereas the retroaortic group has no special area of lymphatic drainage. The lateral group receives the lymphatic drainage from the iliac lymph nodes, ovaries, and other pelvic viscera, and therefore it is this group of nodes that are commonly sampled in the surgical staging of gynecologic malignancies. There are typically 15–20 lateral aortic nodes per side. They are located adjacent to the aorta, anterior to the lumbar spine, extending bilaterally to the medial margins of the psoas muscles, and up to the diaphragmatic crura. The lateral nodes usually dissected in gynecologic oncology span the region from the aortic bifurcation up to either the inferior mesenteric artery (IMA) or the renal veins. The first major blood vessel encountered during a caudad-to-cephalad paraaortic node dissection is the IMA. The IMA originates from the anterior surface of the abdominal aorta approximately 3–4 cm above the aortic bifurcation and supplies the descending colon

and rectum. Caudad to the IMA, several pairs of lumbar arteries arise from the posterolateral surface of the aorta until, finally, the middle sacral artery arises from the posterior side of the aorta just proximal to the bifurcation. Above the IMA, the right and left ovarian arteries arise from the anterior surface of the aorta about 5–6 cm above the bifurcation and about 2–3 cm below the level of the renal arteries. The ovarian arteries course over the ureters on their way toward the pelvis. Anomalies of the ovarian arteries are relatively frequent. These vessels may arise from the renal vessels, from a single trunk or from an aberrant location on the aorta. The right ovarian vein inserts into the right side of the inferior vena cava (IVC) approximately 1 cm below the right renal vein. However, in 3–22% of cases, this vein inserts into the right renal vein (Figure 6.2), while the left ovarian vein empties into the left renal vein following a path close to the left ureter (Figure 6.3). Similar to the arteries, several sets of lumbar veins also enter the IVC. These veins are highly variable and often drain into the left renal vein. The lumbar veins, typically 3–4, are connected with ascending lumbar veins that course parallel to the IVC (Figure 6.4). The renal arteries insert into the aorta at the level of L2. The right renal artery usually runs dorsal to the IVC in its course to the right kidney (Figure 6.5). The renal veins enter the IVC at the same level. The left renal vein crosses under the superior mesenteric artery and over the anterior surface of the aorta before draining into the IVC (Figure 6.6).



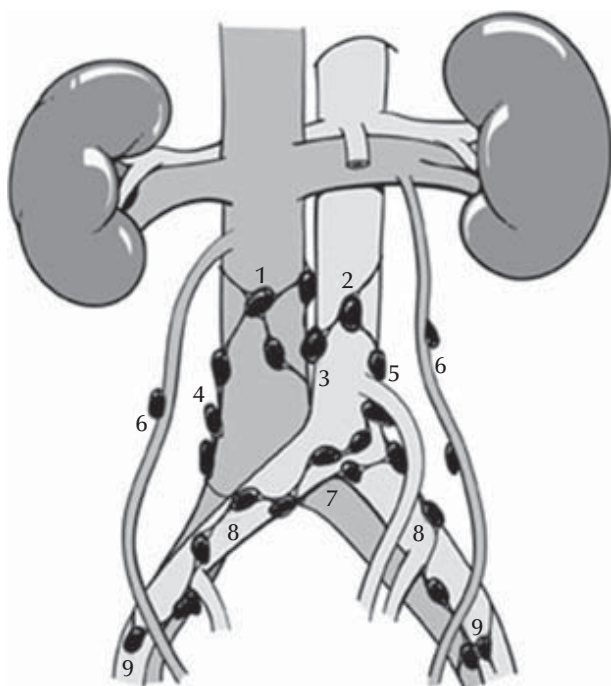

- | | |
|----------------|--------------------|
| 1 – Precaval | 6 – Ovarian |
| 2 – Preaortic | 7 – Presacral |
| 3 – Intercaval | 8 – Common iliac |
| 4 – Paracaval | 9 – External iliac |
| 5 – Paraaortic | |

Figure 6.1. The anatomical description of the retroperitoneum.

(© Memorial Sloan-Kettering Cancer Center 2002.)



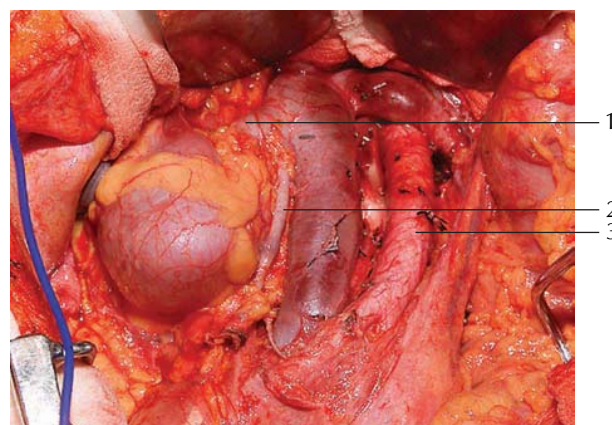

- 1 – Right renal vein
2 – Right ovarian vein
3 – Aorta

Figure 6.2. Insertion of the right ovarian vein into the right renal vein.



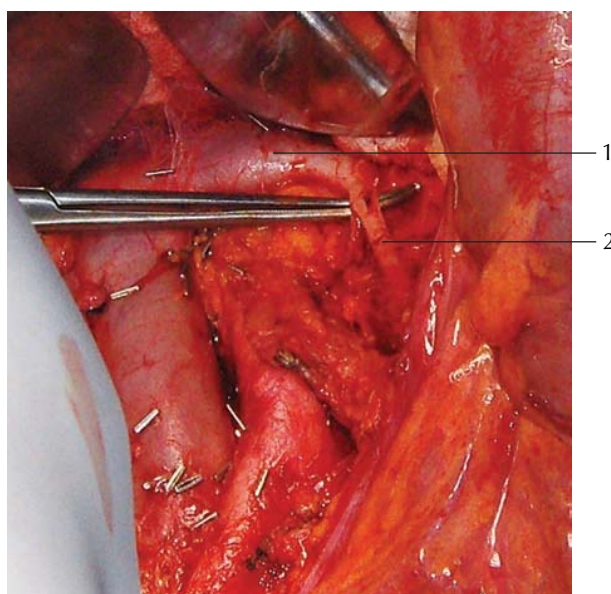

- 1 – Left renal vein
2 – Left ovarian vein

Figure 6.3. Insertion of the right ovarian vein into the left renal vein.



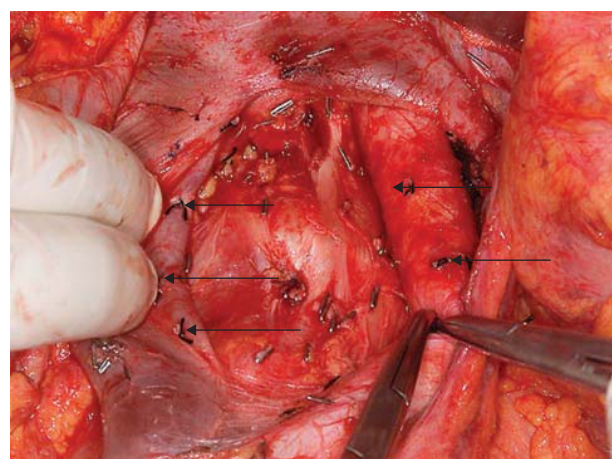

- 1 – Lumbar veins (arrows on left)
2 – Lumbar arteries (arrows on right)

Figure 6.4. The anatomy of the lumbar veins.



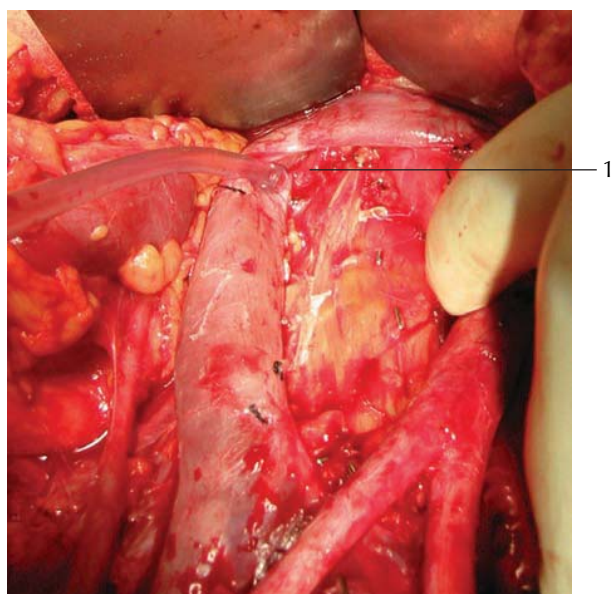

1 – Right renal artery

Figure 6.5. The anatomic location of the right renal artery dorsal to the IVC.



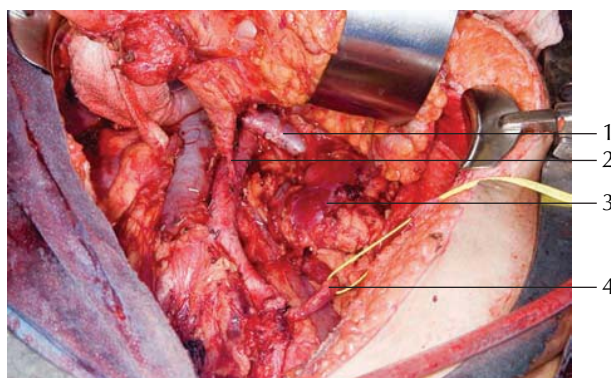

1 – Left renal vein
2 – Inferior mesenteric artery
3 – Left kidney
4 – Ureter

Figure 6.6. The left renal vein crossing over the aorta.



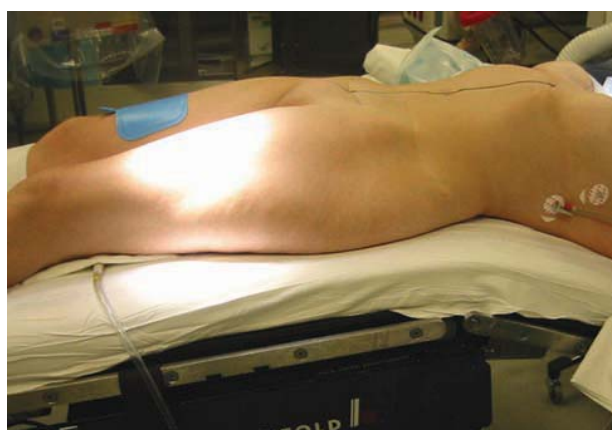

Figure 6.7. The patient is positioned in the supine position with the table extended slightly.

This position facilitates exposure of the retroperitoneum.

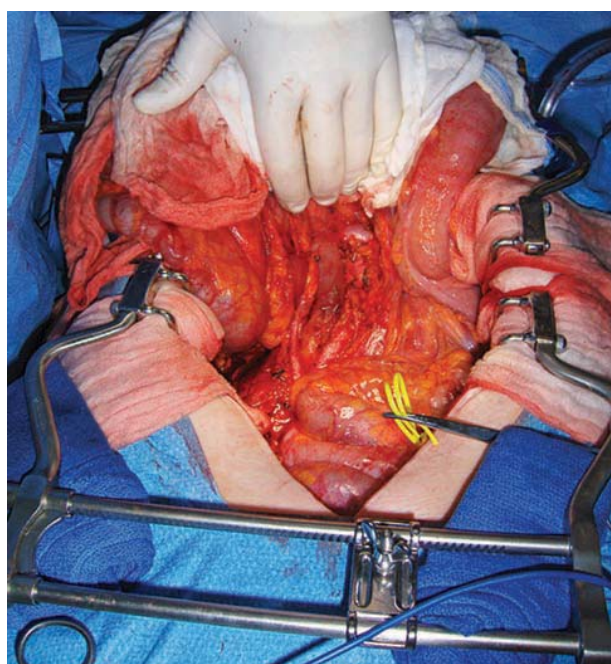

Figure 6.8. A large midline vertical incision is carried through the skin and subcutaneous tissue from the symphysis to the xiphoid process.

The falciform ligament is ligated, divided, and excised. This facilitates exposure and closure of the abdomen. Two self-retaining Balfour-type lateral abdominal wall retractors are placed – one in the pelvis and one in the abdomen to facilitate exposure. A self-retaining Goligher-type retractor is also placed on the head of the bed and will be used later to keep the intestine and its mesentery retracted out of the operative field.

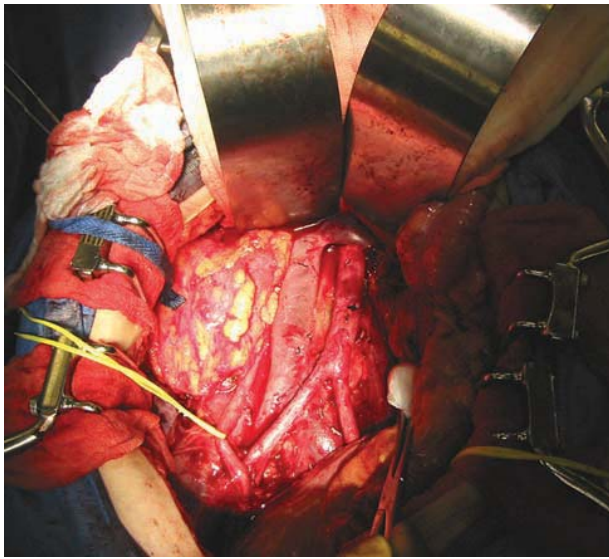

Figure 6.9. Exposure to the retroperitoneum is achieved by incising the posterior parietal peritoneum overlying the right common iliac artery to the duodenum, and the duodenum is mobilized superiorly to expose the left renal vein.

Using blunt dissection, the ureter is mobilized laterally. The avascular plane lateral to the root of the mesentery is then mobilized using sharp and blunt dissection until the inferior aspect of the third portion of the duodenum is reached at the ligament of Treitz. The right colon and small bowel are mobilized by incising the lateral white line of Toldt on the right side of the patient and then moved out of the field and off the right renal fascia. The fibroadipose tissue between the undersurface of the duodenum and pancreas as well as the anterior surface of the left renal vein are then clipped and divided in order to provide adequate exposure to the retroperitoneum. Hemoclips can be used to obtain hemostasis. Two wide Deaver-type blades are then attached to the self-retaining Goligher retractor, acting as gentle retractors to the small- and large-bowel contents, which are elevated outside the abdomen, placed on the chest wall, and covered with moist laparotomy sponges. Care must be taken to prevent undue traction to the pancreas and undersurface of the duodenum as well as injury to the superior mesenteric artery. The right and left ureters are then identified and encircled with vessel loops and gently retracted laterally. The right ovarian vein is then ligated at its insertion into the IVC. The right ovarian artery is ligated at its origin from the right anterior surface of the aorta.



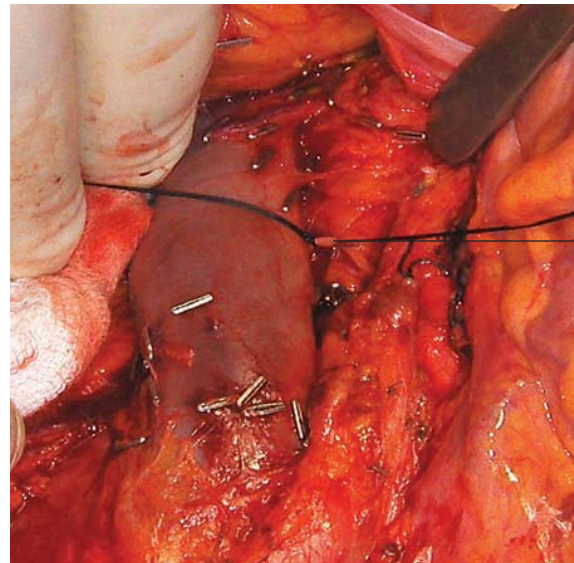

1 – Lumbar vein

Figure 6.10. The lymph node dissection then proceeds in a caudad-to-cephalad direction.

The goal of the operation is to isolate and mobilize the great vessels (ligate the lumbar vessels) and then remove the nodal tissue between and around the vena cava and abdominal aorta. The lateral extent of the dissection is the fat plane on the lateral border of the IVC. The fatty tissue overlying the right common iliac artery is identified and elevated. The tissue over the right common iliac artery is then incised and mobilized. The incision is extended cephalad along the anterior surface of the aorta until the origin of the IMA is reached. Sharp dissection is used to mobilize the sheath laterally. The majority of the right paraaortic lymph nodes overlie the IVC and are in the interaortocaval region. There is a fairly constant small perforating vein within the lymphatics that inserts just above the bifurcation of the IVC. If care is not taken to identify and ligate this so-called 'fellow's vein', it can easily be torn, with resultant heavy bleeding. Using the 'split and roll' technique, all tissue within the bilateral template is divided. The vena cava is gently rolled medially and laterally. The lumbar veins (usually 3–4) are then doubly ligated and transected. Ligation of the lumbar veins allows for safe dissection behind the IVC and complete removal of the pericaval and retrocaval nodes.



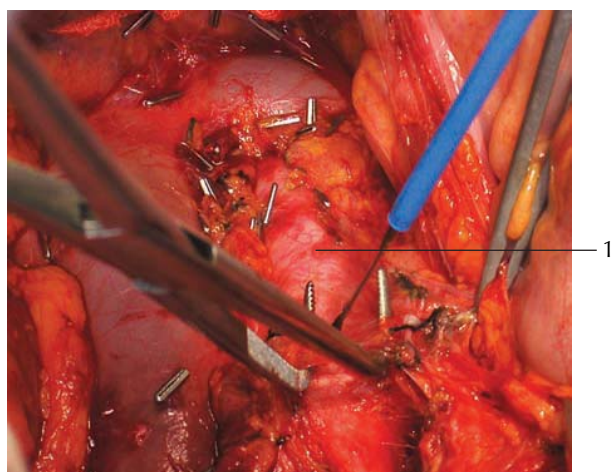

1 – Anterior surface of the aorta

Figure 6.11. The split along the anterior surface of the aorta is then performed, the lumbar arteries are doubly ligated (usually 3), and then transected.

Ligation of the lumbar arteries allows safe dissection behind the aorta and complete removal of the periaortic and retroaortic nodes up to the level of the renal hilum and the crus of the diaphragm. The posterior limit of the dissection is the anterior spinous ligament. The dissection is carried cephalad anterior to the spinous ligament to remove all lymphatic tissue to the level of the renal vein.



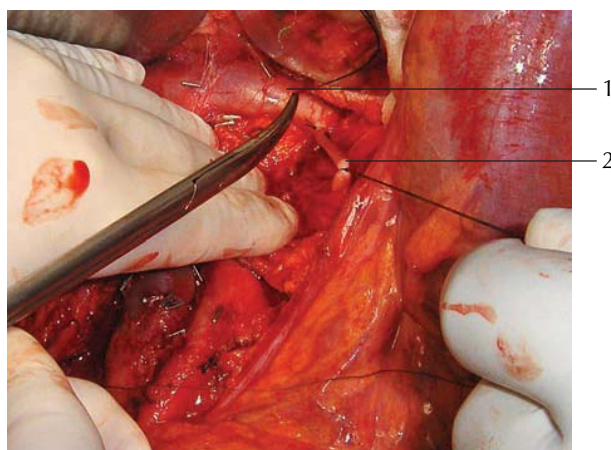

1 – Left renal vein
2 – Left ovarian vein

Figure 6.12. On the left side of the aorta, the ovarian artery is found and ligated.

With the specimen on traction, the lymphatic tissue is then divided. Any lumbar vessels arising from the left edge of the aorta are then ligated. This is performed from the level of the left renal vein to the level of the left common iliac artery. At this point, the specimen is put on traction and the insertion of the left ovarian vein into the left renal vein is identified and ligated.



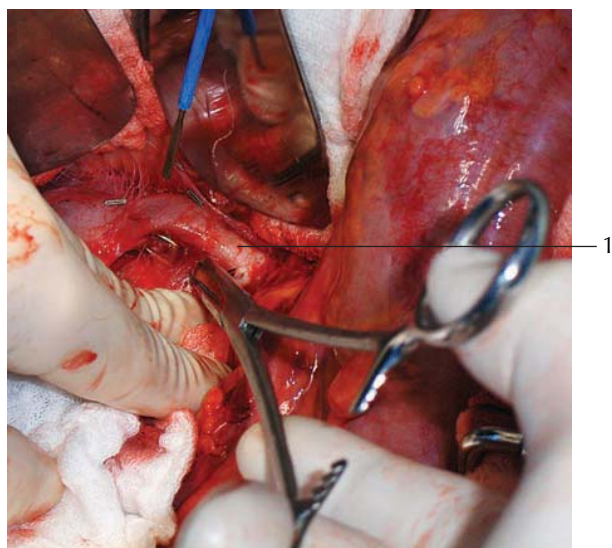

1 – Left renal vein

Figure 6.13. The renal artery is protected and the nodal package is resected from the undersurface of the left renal vein and renal artery.

Multiple clips are placed at the superior border of the resection. The remaining lymphatic channels are divided and ligated as needed.

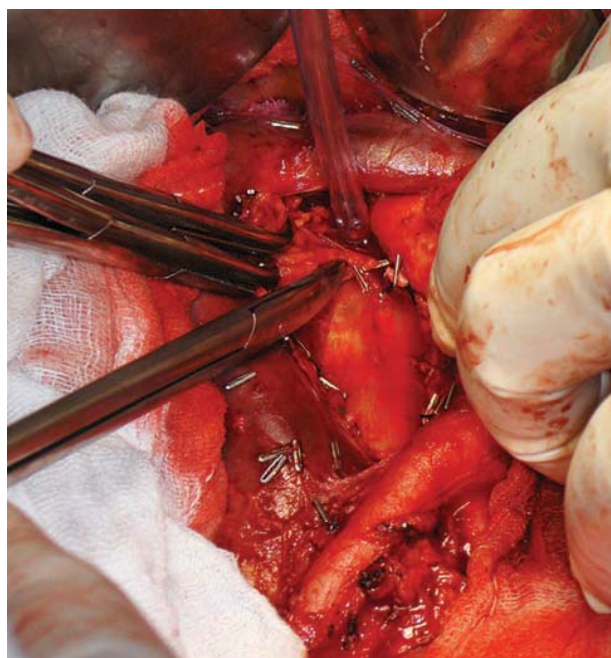

Figure 6.14. Attention is then drawn to any interaortocaval lymph nodes, and these are resected completely between the edges of the IVC and the aorta.

The dissection is carried to the left renal vein. The lymphatic bundles are divided at the undersurface of the left renal vein. This completes the dissection of the superior part of the interaortocaval lymph node.

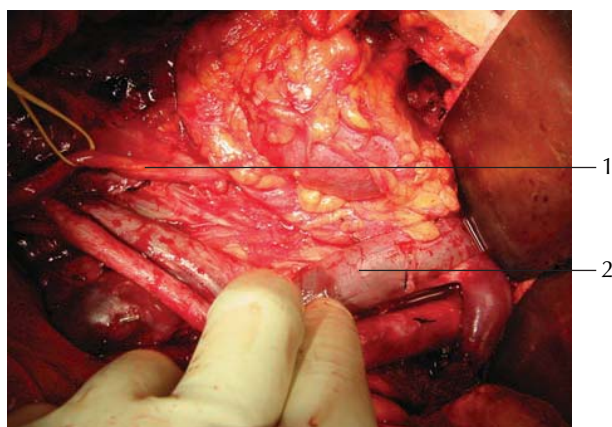

Figure 6.15. On the right side of the IVC any remaining lymph nodes are removed in a similar manner to the level of the right common iliac artery.

- 1 – Right ureter
- 2 – Inferior vena cava



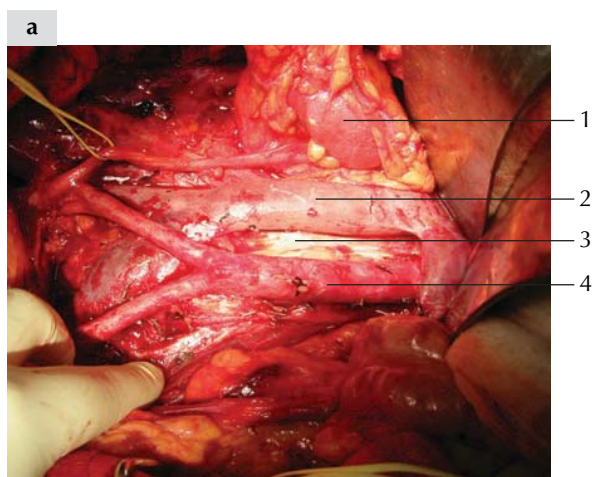

- 1 – Right kidney
- 2 – Inferior vena cava
- 3 – Anterior longitudinal ligament
- 4 – Aorta



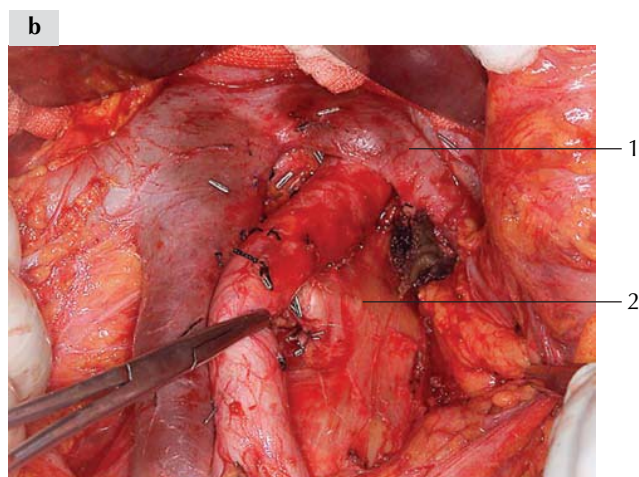

- 1 – Left renal vein
- 2 – Lumbar region of the vertebral column showing the anterior longitudinal ligament

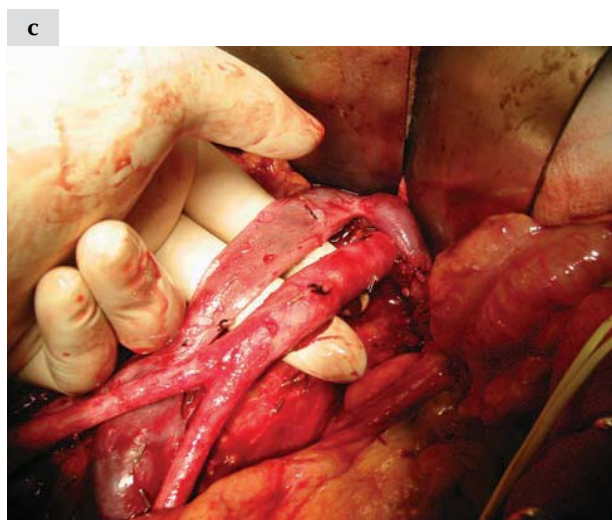

Figure 6.16a–c. This completes the retroperitoneal lymph node dissection exposing the left renal vein, the left renal artery, the aorta, and the IVC.

7 Panniculectomy to facilitate pelvic surgery

Eric L Eisenhauer, Babak J Mehrara, and Nadeem R Abu-Rustum

Surgical procedures in morbidly obese patients are technically challenging. The combination of a prodigious anterior abdominal wall to gain access, compromised exposure during the case, and an incision in which healing is hindered by increased dead space and poor blood supply can be daunting even for seasoned surgeons. Increases in blood loss, operative time, wound infection rates, and operative injuries are well-documented in obese patients and are probably related to compromised operative exposure.¹⁻⁴ Contributing to these factors is the high incidence of co-morbid medical conditions in these patients that can further hinder recovery when complications occur. Preoperative planning, intraoperative technique, and close postoperative management can reduce the number of complications. However, wound complications still represent a significant cause of postoperative morbidity in these patients.

Obese women are frequently seen by gynecologic oncologists for surgical care due to the direct relationship between increasing body mass index (BMI) and endometrial cancer risk.⁵⁻⁷ Consistent with findings in normal-weight women, almost one-fourth of morbidly obese women with endometrial cancer may have evidence of extrauterine disease.⁸ It is essential,

therefore, that the staging operation in obese patients is not abbreviated. With the increasing incidence of obesity in the US population, the necessity of designing and standardizing surgical approaches that allow adequate staging with low morbidity is paramount.

Panniculectomy to facilitate pelvic access is commonly performed in morbidly obese patients, and has been previously described in multiple reports.^{4,9-15} For gynecologic procedures confined to the pelvis and lower abdomen, excising this portion of the abdominal wall provides excellent operative access while allowing a more uniform abdominal closure. Reported benefits of panniculectomy in series comparing it to standard laparotomy include decreased incisional complications and increased lymph node count.^{16,17}

In this chapter we present our technique for performing panniculectomy. Details of the procedures for which the panniculectomy is performed (hysterectomy, staging, etc.) are found elsewhere in this text. Although we have performed panniculectomy most often in our patients with endometrial cancer, the steps described are equally applicable to any surgical procedures requiring access to the pelvis and lower abdomen.



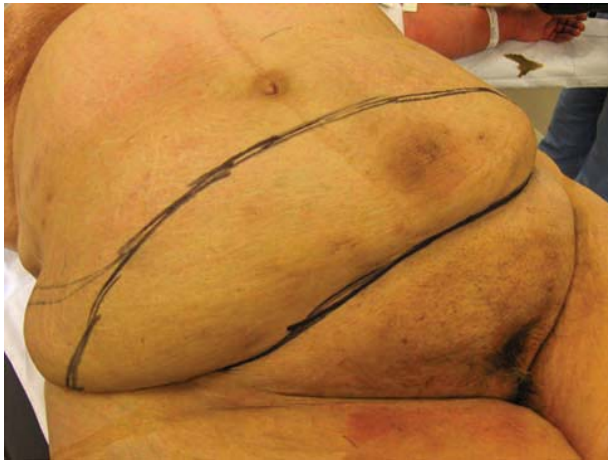

Figure 7.1. Identify and mark the pannus.

Although the incision site is marked in the operating room, it is essential to examine the patient *while standing* so that the dependent pannus can be accurately marked. Generally, an infraumbilical panniculectomy provides adequate access for pelvic and low paraaortic surgery, although in cases requiring a supraumbilical panniculectomy, the skin around the umbilicus can be incised and the umbilicus repositioned. The subcutaneous tissue along the marked border is infiltrated with epinephrine hydrochloride, 1 mg in 500 ml saline, for added hemostasis. Approximately 1 L of this solution is injected circumferentially along the marked incision using a 60 cc syringe with a long 18-gauge needle.



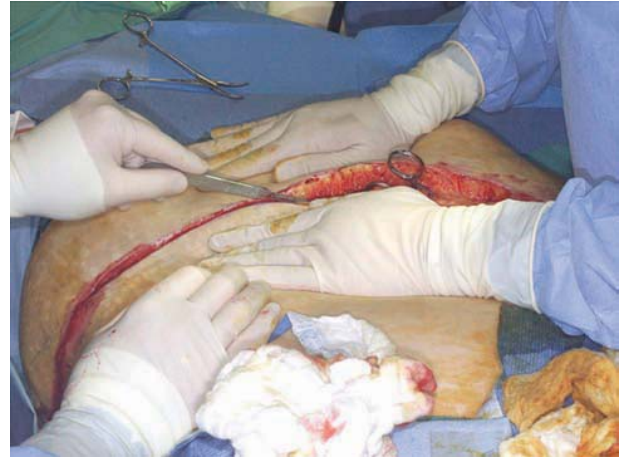

Figure 7.2. Abdominal incision.

A scalpel is then used to make the skin incision, which is carried down to the anterior abdominal wall fascia. The entire resection is performed with the scalpel, and we avoid using cautery in this part of the operation to decrease the amount of tissue and fat necrosis.

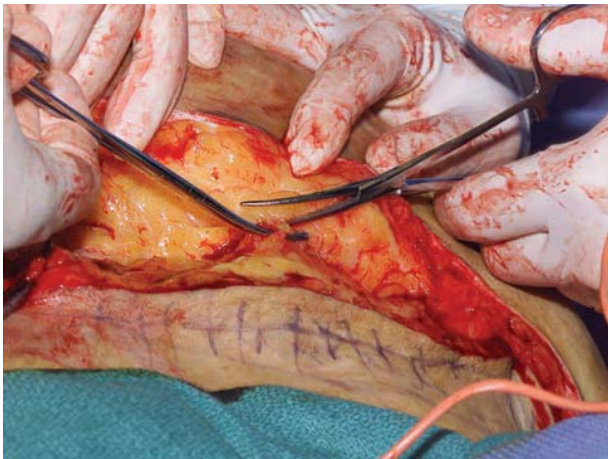

Figure 7.3. Securing vascular perforators.

Many perforating vascular branches will be identified as the panniculectomy specimen is developed. These are carefully clamped, ligated, and divided, as cut vessels that retract into the surrounding adipose tissue can be difficult to control.

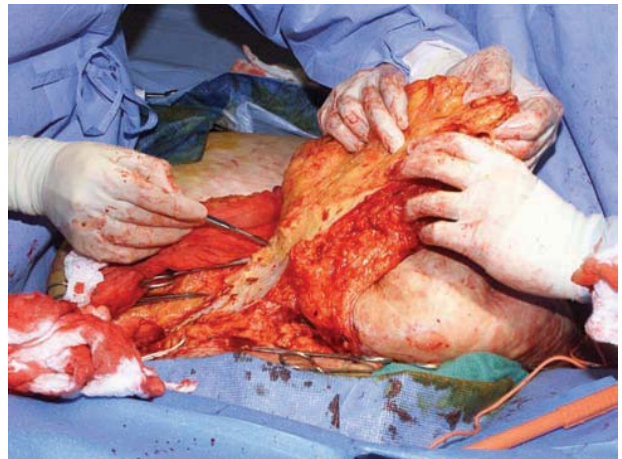

Figure 7.4. Separating the specimen from the fascia.

The incision has been beveled inward so that the specimen at the fascia is narrower than the wider skin incision. The base of the specimen often contains vascular perforators which can be successively clamped and divided to remove the pannus specimen. The surrounding fascia is not completely cleared in order to not further devascularize it.



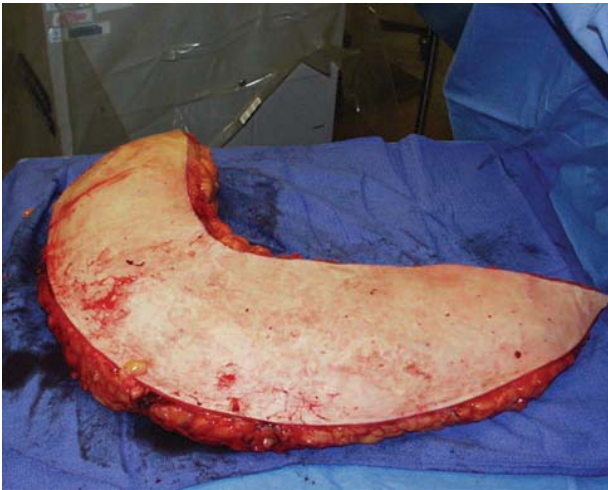

Figure 7.5. Resected pannus specimen.

Once the specimen is removed, it is weighed and sent to Pathology.

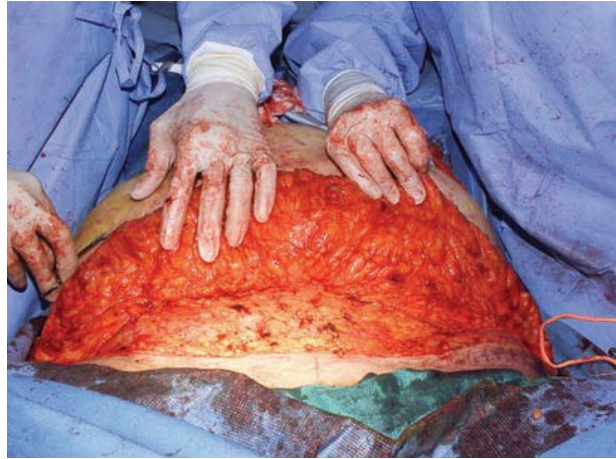

Figure 7.6. Preparing and dividing the midline fascia.

The superior and inferior adipose tissue in the midline is mobilized to identify the site where the vertical midline incision will be made. The superior edge of the incision is tacked to the anterior abdominal wall skin with surgical staples or penetrating towel clamps, and the inferior part of the incision tacked to the abdominal wall drapes in a similar fashion. Moist towels are used to cover the exposed subcutaneous tissue, so as not to dry it out during the remainder of the procedure. The midline fascia is then divided vertically in a standard fashion.

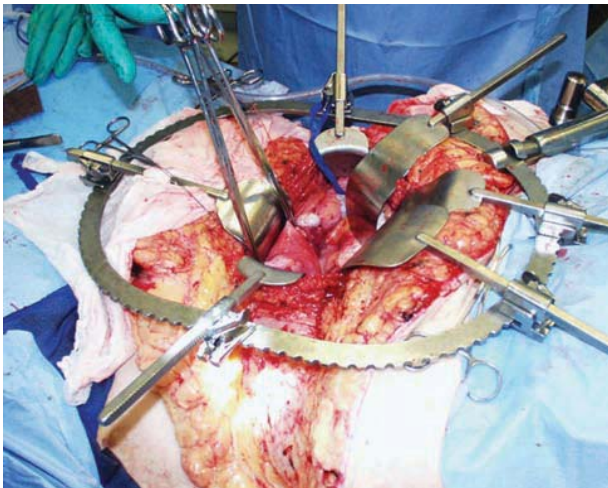

Figure 7.7. Bookwalter retractor placement.

Once the peritoneal cavity is entered and washings obtained, a self-retaining Bookwalter-type retractor is placed, and the peritoneal contents packed into the upper abdomen.

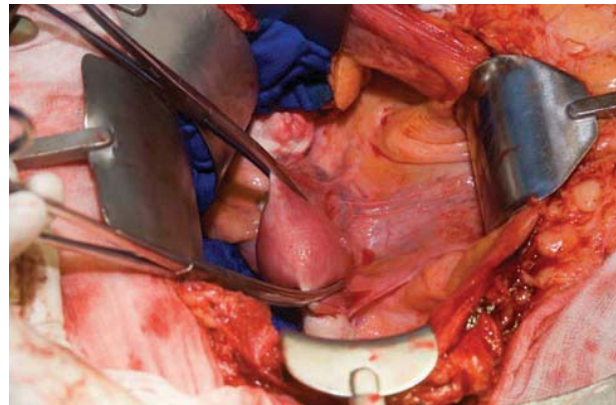

Figure 7.8. Pelvic exposure.

The uterus is at the level of the surgical field, and the exposure to the pelvic organs has been improved by reducing the bulk of the subcutaneous tissue. This will facilitate the hysterectomy as well as the lymphadenectomy, and the procedure is performed in the usual manner.



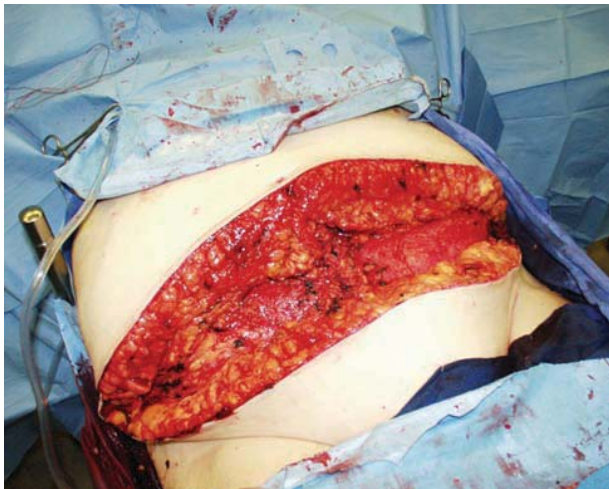

Figure 7.9. Fascial closure and subcutaneous irrigation.

Once the resection and staging have been completed, the bowel is returned to its normal position, adhesion barriers are placed, and the vertical incision is closed with a No. 1 looped polydioxanone suture. After fascial closure, irrigation of the subcutaneous tissue is performed with 2 L of dilute bacitracin solution with the Simpulse Solo irrigation system (Davol, Cranston, RI).

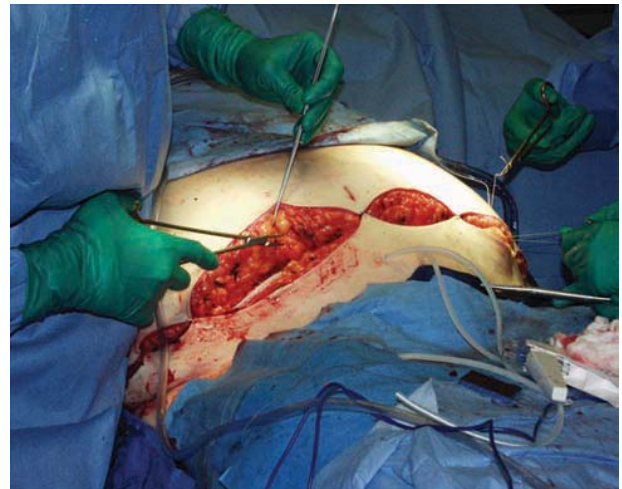

Figure 7.10. Drain placement and subcutaneous tissue closure.

Drainage of the subcutaneous dead space is accomplished by placing two closed-suction Jackson-Pratt (JP) drains along the fascia, one on each side of the incision. We prefer to bring the drains out in the midline below the incision to ensure that the medial part of the incision is adequately drained. The remaining dead space is closed with two to three layers of interrupted 2-0 polyglactin sutures.



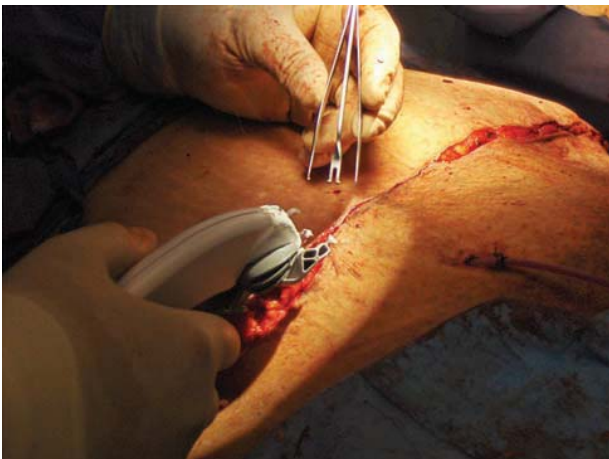

Figure 7.11. Subcuticular skin closure.

The subcuticular layer is closed with either a running 4-0 poliglecaprone suture or the INSORB subcuticular stapler (Incisive Surgical, Inc., Plymouth, MN), as shown here.



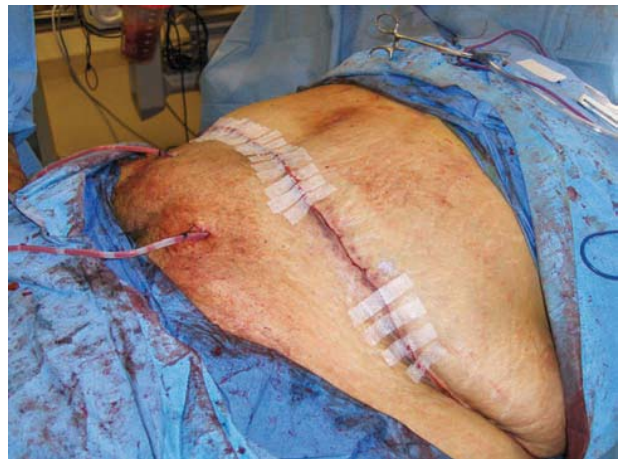

Figure 7.12. Closed incision and dressing application.

Steri-strips are placed over the incision and a sterile dressing applied. JP drains are secured with stay sutures.



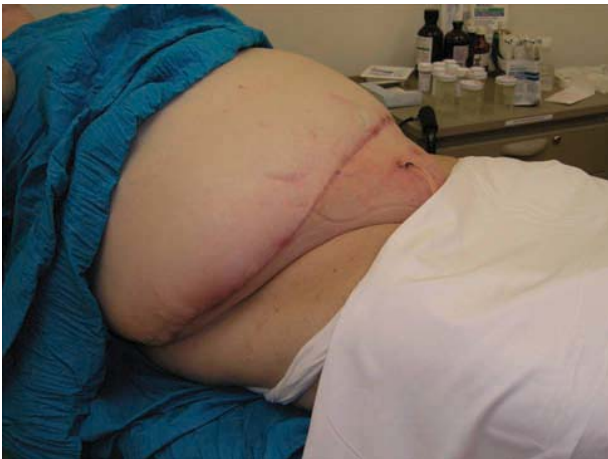

Figure 7.13. Healed incision.

A patient's incision on postoperative day 14. The skin has almost completely healed and one JP drain has been removed. Drains generally remain in place until drainage is less than 10–15 cc/day. The patient is continued on an oral first-generation cephalosporin or second-generation fluoroquinolone until the drains are removed.

References

1. Meyerowitz BR, Gruber RP, Laub DR. Massive abdominal panniculectomy. *JAMA* 1973;225(4):408–9.
2. Grazer FM, Goldwyn RM. Abdominoplasty assessed by survey, with emphasis on complications. *Plast Reconstr Surg* 1977;59(4):513–17.
3. Pitkin RM. Abdominal hysterectomy in obese women. *Surg Gynecol Obstet* 1976;142(4):532–6.
4. Voss SC, Sharp HC, Scott JR. Abdominoplasty combined with gynecologic surgical procedures. *Obstet Gynecol* 1986;67(2):181–5.
5. Tretli S, Magnus K. Height and weight in relation to uterine corpus cancer morbidity and mortality. A follow-up study of 570,000 women in Norway. *Int J Cancer* 1990;46(2):165–72.
6. Parazzini F, La Vecchia C, Bocciolone L, Franceschi S. The epidemiology of endometrial cancer. *Gynecol Oncol* 1991;41(1):1–16.
7. Tornberg SA, Carstensen JM. Relationship between Quetelet's index and cancer of breast and female genital tract in 47,000 women followed for 25 years. *Br J Cancer* 1994;69:358–61.
8. Everett E, Tamimi H, Greer B et al. The effect of body mass index on clinical/pathologic features, surgical morbidity, and outcome in patients with endometrial cancer. *Gynecol Oncol* 2003;90(1):150–7.
9. Cosin JA, Powell JL, Donovan JT, Stueber K. The safety and efficacy of extensive abdominal panniculectomy at the time of pelvic surgery. *Gynecol Oncol* 1994;55(1):36–40.
10. Blomfield PI, Le T, Allen DG, Planner RS. Panniculectomy: a useful technique for the obese patient undergoing gynecological surgery. *Gynecol Oncol* 1998;70(1):80–6.
11. Micha JP, Rettenmaier MA, Francis L, Willenberg R, Brown JV. 'Medically necessary' panniculectomy to facilitate gynecologic cancer surgery in morbidly obese patients. *Gynecol Oncol* 1998; 69(3):237–42.
12. Pearl ML, Valea FA, Chalas E. Panniculectomy and supraumbilical vertical midline incisions in morbidly obese gynecologic oncology patients. *J Am Coll Surg* 1998;186(6):649–53.
13. Powell JL, Kasperek DK, Connor GP. Panniculectomy to facilitate gynecologic surgery in morbidly obese women. *Obstet Gynecol* 1999;94(4):528–31.
14. Hopkins MP, Shriner AM, Parker MG, Scott L. Panniculectomy at the time of gynecologic surgery in morbidly obese patients. *Am J Obstet Gynecol* 2000;182(6):1502–5.
15. Tillmanns TD, Kamelle SA, Abudayyeh I et al. Panniculectomy with simultaneous gynecologic oncology surgery. *Gynecol Oncol* 2001;83(3):518–22.
16. Wright JD, Powell MA, Herzog TJ et al. Panniculectomy: improving lymph node yield in morbidly obese patients with endometrial neoplasms. *Gynecol Oncol* 2004;94(2):436–41.
17. Eisenhauer EL, Wypych KA, Mehrara BJ et al. Comparing surgical outcomes in obese women undergoing laparotomy, laparoscopy, or laparotomy with panniculectomy for the staging of uterine malignancy. *Ann Surg Oncol* 2007;14(8):2384–91.

8 Fertility-sparing radical abdominal trachelectomy for cervical cancer

Sharyn N Lewin and Nadeem R Abu-Rustum

The traditional surgical management for women with early-stage cervical carcinoma has been radical abdominal hysterectomy and pelvic lymphadenectomy. While high cure rates and favorable quality of life endpoints may be achieved, loss of future reproductive capacity occurs in nearly all cases. The rare exception is seen when modern assisted-reproductive techniques are used. With such techniques, the patient's oocytes may be used to generate embryos carried by a surrogate mother. Recent data suggest approximately 40% of Stage I cervical cancers are diagnosed before 40 years of age.¹ Many of these women may be eligible for a fertility-sparing approach.²

The concept of conserving the uterine fundus through a radical abdominal trachelectomy was first described by Aburel.³ This innovative approach mirrors trends found in the surgical management of other solid tumor types aimed at favorable oncologic outcomes with preservation of organ function.⁴ This technique only recently gained notoriety, many years after the description of the radical vaginal trachelectomy by Professor Daniel Dargent in 1987.⁵ Since that time, several authors have described their surgical technique as well as the resultant oncologic outcomes.^{6–9} Furthermore, these reports describe normal menstrual function and successful pregnancies, illustrating that preserved uterine function is possible after bilateral uterine artery ligation as long as the utero-ovarian blood supply is maintained.^{6,7}

The eligibility criteria for a radical vaginal trachelectomy, as described by Professor Dargent, are highlighted in Chapter 14 and include women ≤ 40 years of age who desire fertility preservation, lesion size ≤ 2 cm, Stages IA–IB1, negative lymph nodes, and no involvement of the upper endocervical canal.⁶ Although these criteria also apply to the radical abdominal approach, it is noteworthy that many centers perform radical abdominal hysterectomies for Stage IBI tumors ≤ 4 cm or even Stage IB2 lesions < 6 cm in size.⁶ The radical abdominal trachelectomy, therefore, may be a viable option for selected patients with larger Stage IB lesions: namely, 2–4 cm. Ungar et al reported the largest series of radical abdominal trachelectomies to date. Of the 30 patients described, 5 (17%) had Stage IB2 tumors.⁷ Thus, the radical abdominal trachelectomy may be employed in the treatment of larger tumors or in patients not amenable to vaginal surgery due to anatomic factors or from scarring due to prior procedures.⁶

With relatively short-term follow-up, the pooled published recurrence and death rates (4.2% and 2.8%, respectively) following radical vaginal trachelectomy appear comparable to the traditional radical abdominal hysterectomy.¹⁰ Moreover, a 70% pregnancy rate has been described in women trying to conceive.¹⁰ With a radical abdominal trachelectomy, the parametrial resection is identical to the traditional Type III radical hysterectomy. Oncologic outcomes should also be comparable; however, longer follow-up with a larger patient population is needed.

Technique of fertility-sparing radical abdominal trachelectomy

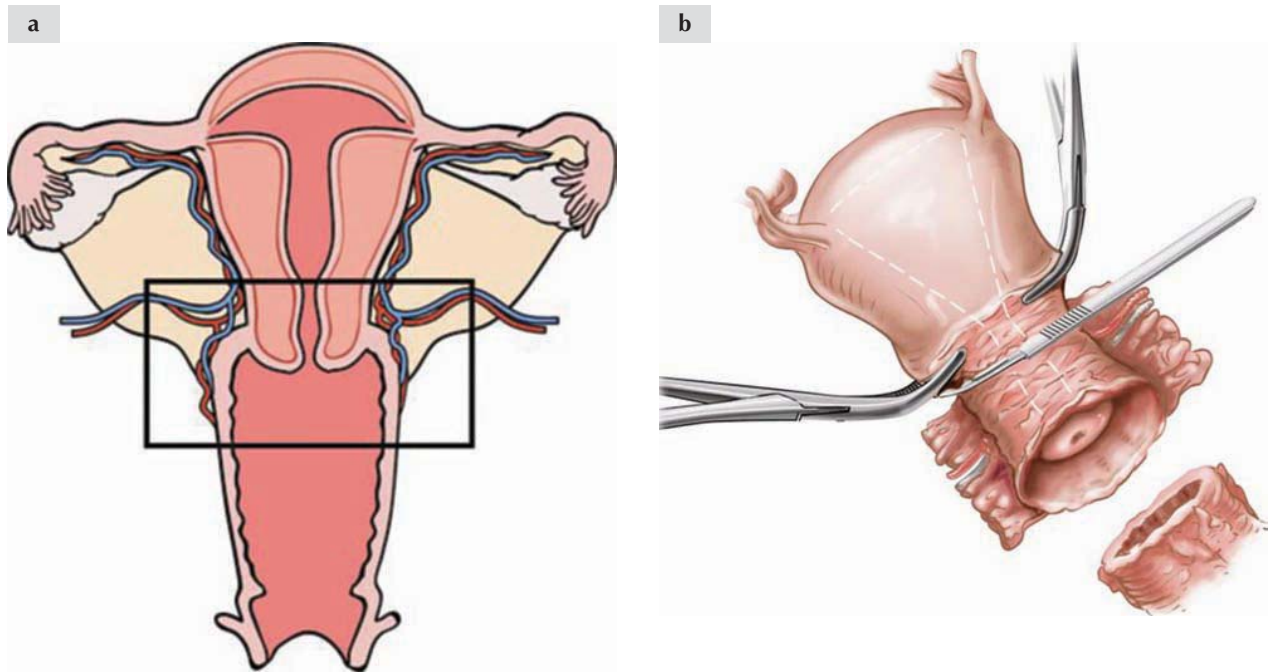

Figure 8.1a,b. Intent of radical abdominal trachelectomy.

The intent of the radical abdominal trachelectomy is to resect the cervix, upper 1–2 cm of the vagina, parametrium, and paracolpos in a similar manner to a Type III radical abdominal hysterectomy but sparing the uterine fundus or corpus. First, a laparotomy and a bilateral complete pelvic lymphadenectomy are performed, usually via a transverse lower abdominal incision in a similar manner to patients undergoing a radical abdominal hysterectomy (see Chapter 2). The limits of nodal dissection are the deep circumflex iliac vein caudally and the proximal common iliac artery cephalad. Any suspicious lymph nodes are sent for frozen-section analysis. A fertility-sparing approach should probably be abandoned if positive lymph nodes are identified. Sentinel lymph node identification is also a reasonable option and may allow for pathologic ultra-staging of these sentinel nodes. The removal of paraaortic nodes is also considered for lesions Stage IB1 or greater. (Reproduced with permission from Memorial Sloan-Kettering Cancer Center, 2006.)

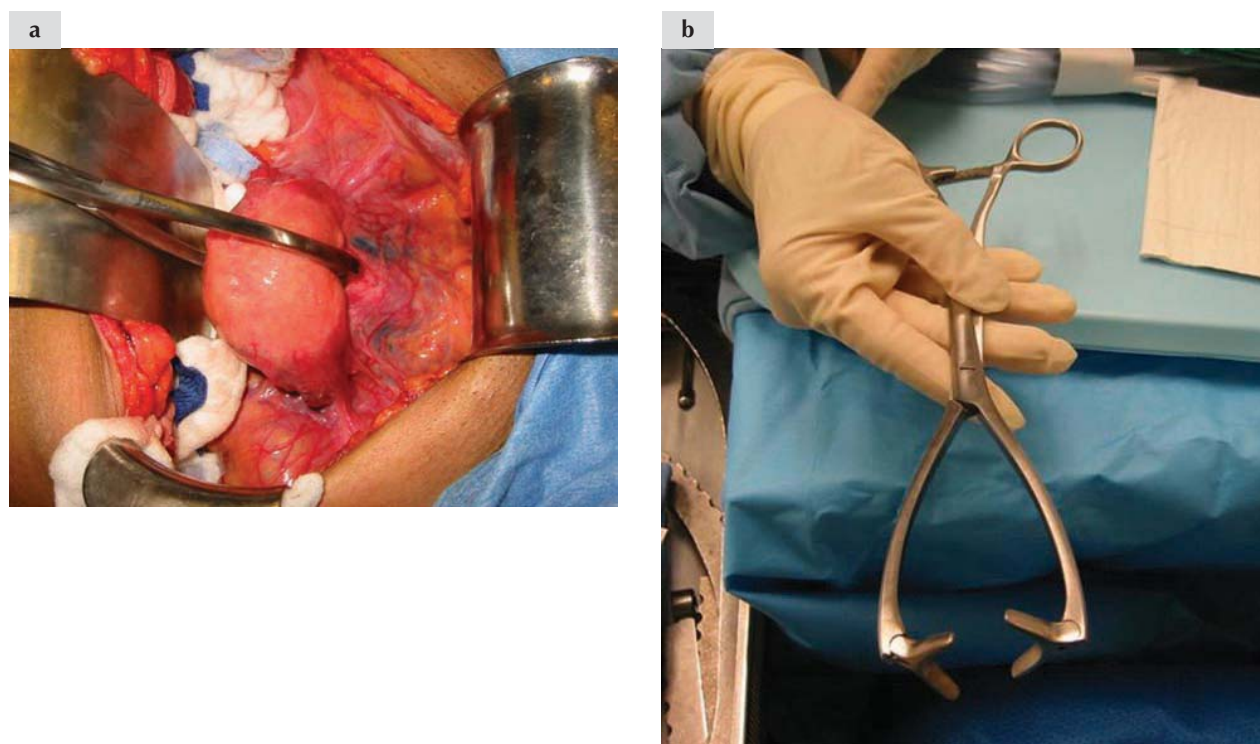

Figure 8.2. Developing the paravesical and pararectal spaces.

(a) The procedure is started by developing the paravesical and pararectal spaces and dissecting the bladder caudal to the mid vagina. The round ligaments are divided, and large Kelly clamps are placed on the medial round ligaments to manipulate the uterus. Care is taken not to destroy the cornu or the utero-ovarian pedicles. The infundibulopelvic ligaments with ovarian blood supply are kept intact. Care is also taken not to injure the fallopian tubes or disrupt the utero-ovarian ligament. (b) The uterus is manipulated with clamps at the round ligaments; alternatively, a Collin-Buxton-type clamp can be utilized.



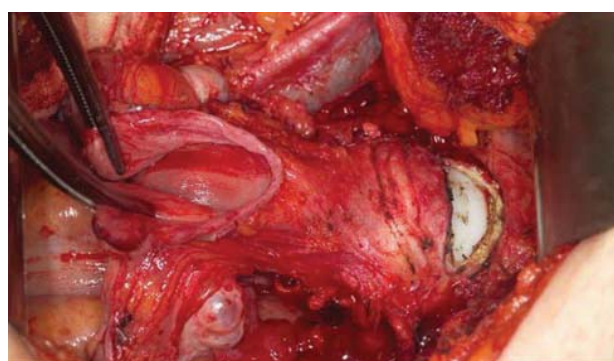

Figure 8.3. Anterior colpotomy using a vaginal cylinder.

The uterine vessels are then ligated and divided at their origin from the hypogastric vessels. The parametria and paracolpos with uterine vessels are mobilized medially with the specimen, and a complete ureterolysis is performed similar to a Type III radical abdominal hysterectomy. The posterior cul-de-sac peritoneum is incised and the uterosacral ligament divided; similarly, the parametria and paracolpos are divided. Using a vaginal cylinder (Apple Medical Corporation, Marlborough, MA), the desired length of vaginectomy is performed, and the specimen is completely separated from the vagina and placed in the mid pelvis, keeping its attachment to the utero-ovarian ligaments.

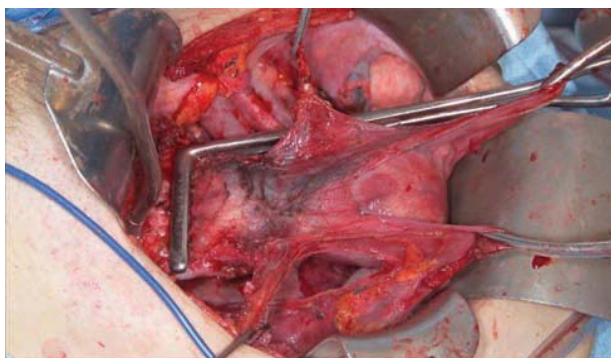

Figure 8.4. Anterior colpotomy using a Wertheim clamp. Alternatively, a Wertheim clamp can be placed at the desired length of the vagina and the specimen separated.

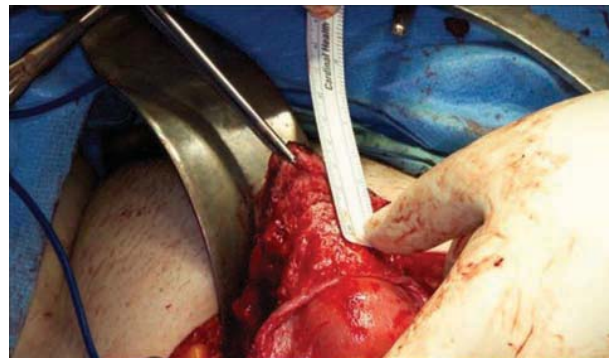

Figure 8.5. Measuring the lower uterine segment. The lower uterine segment is then estimated and clamps are placed at the level of the internal os.

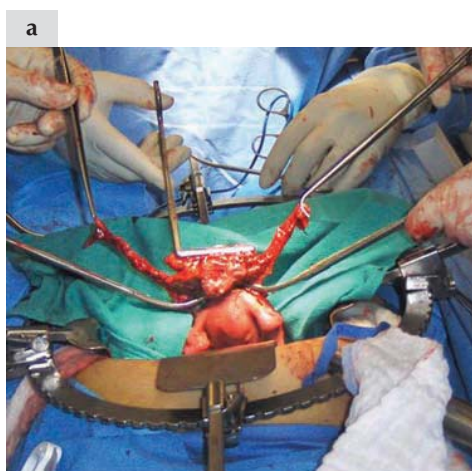

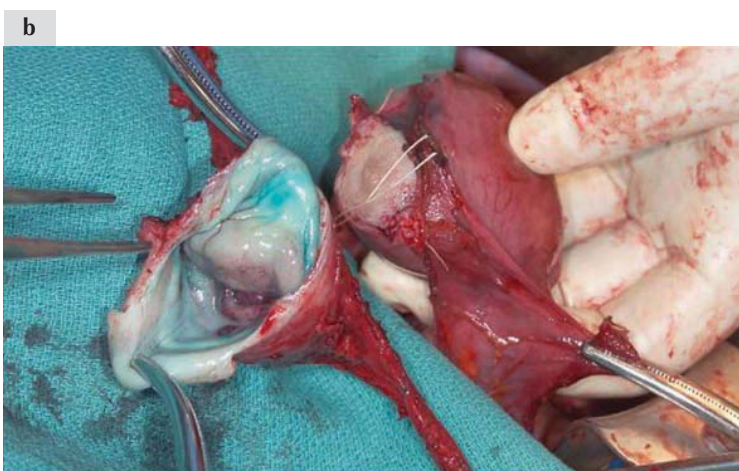

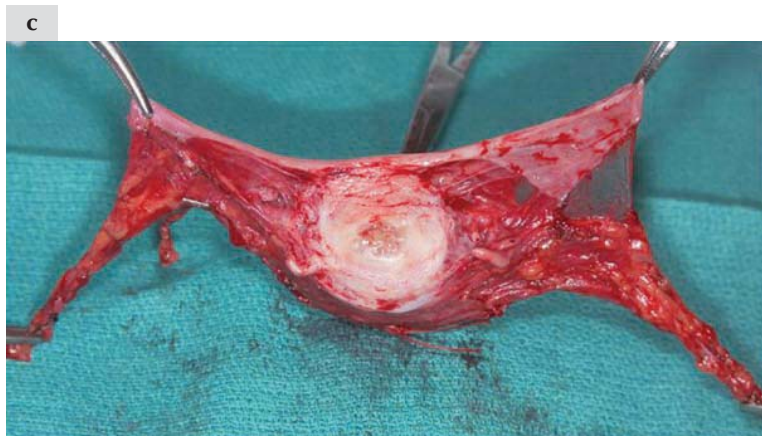

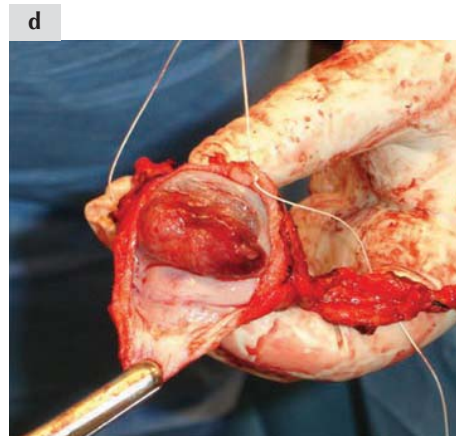

Figure 8.6. Completing the radical trachelectomy.

Using a knife, the radical trachelectomy is completed by separating the fundus from the isthmus or upper endocervix at approximately 5 mm below the level of the internal os, if possible (a). The uterine fundus with preserved attachments to the utero-ovarian ligaments, placed in the superior part of the pelvis (b) and the specimen, consisting of radical trachelectomy and parametria with suture marking the vaginal cuff at 12 o'clock, is sent for frozen-section evaluation of its endocervical margin (c, d).



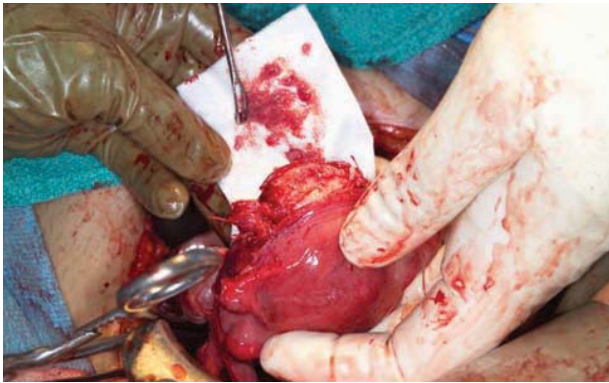

Figure 8.7. Verifying margins prior to reconstruction.

The uterine fundus is inspected, and curettage of the endometrial cavity is performed as well as a shave disc margin on the remaining cervical tissue, which is sent for frozen-section analysis. This is performed to ensure that the reconstructed uterus to vagina is disease free. A frozen-section analysis is also obtained on the distal vaginal margin, if clinically indicated.

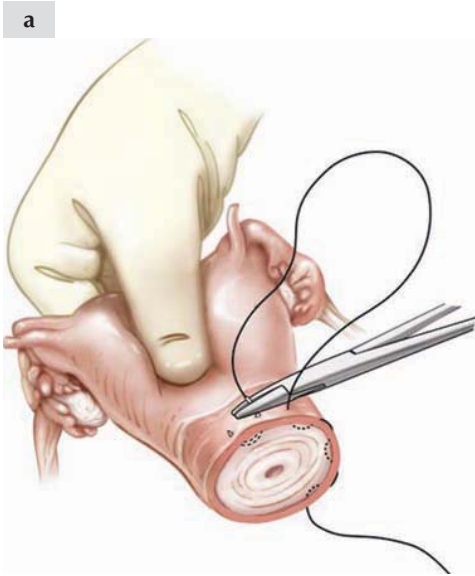

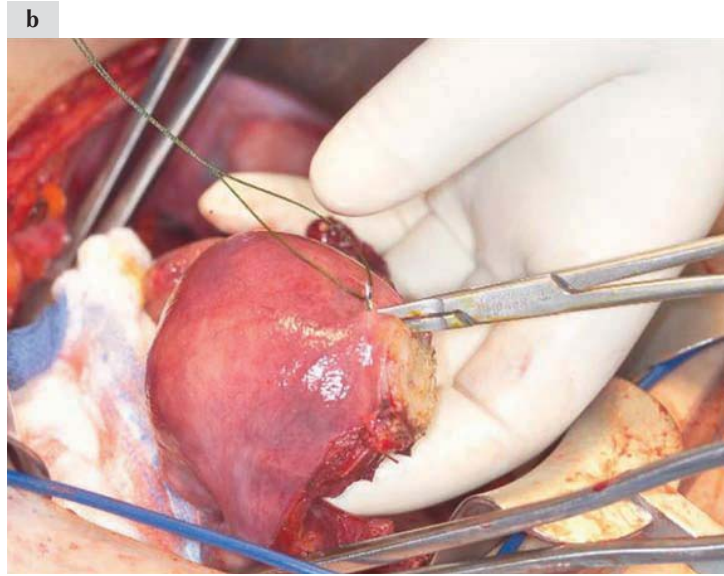

Figure 8.8a,b. Placing a cerclage.

If all frozen sections tested are benign and at least a 5 mm clear margin is obtained on the endocervical edge, a permanent cerclage with #0 Ethibond on a free Ferguson needle (knot tied posteriorly) may be placed prior to the reconstruction.

(Figure 8.8a reproduced with permission from Memorial Sloan-Kettering Cancer Center, 2006.)

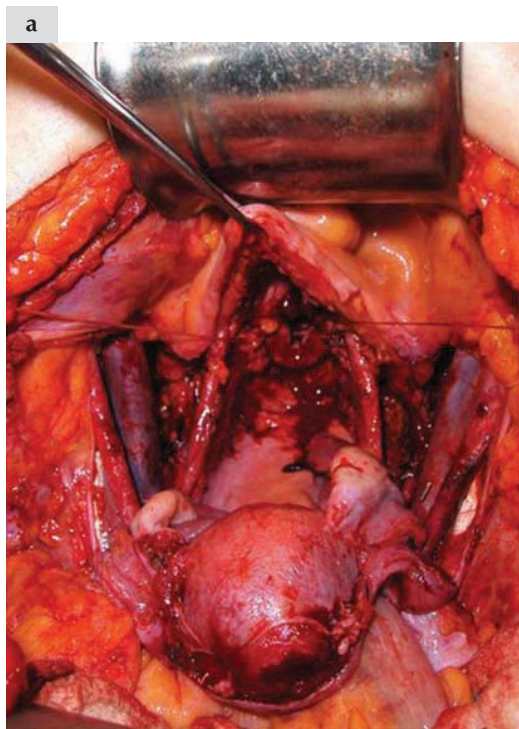

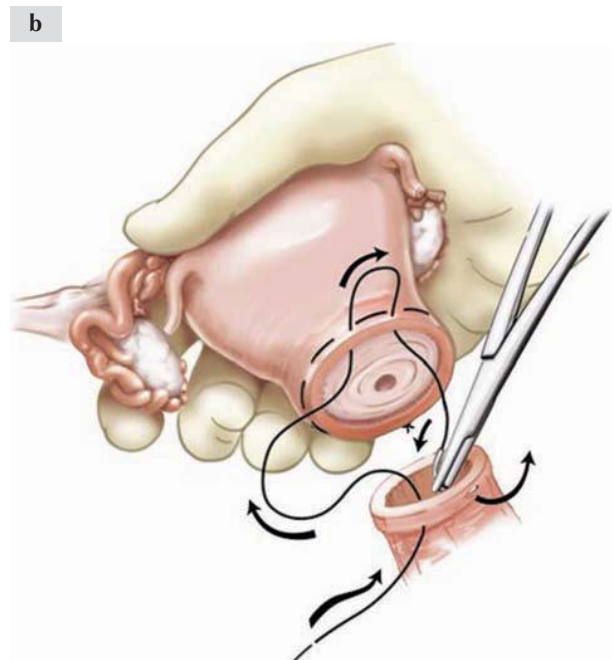

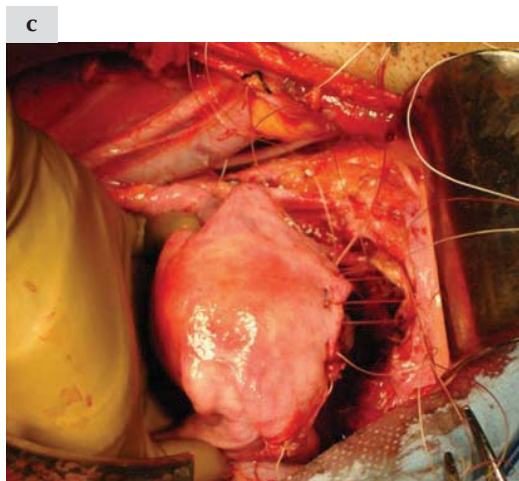

Figure 8.9. Reconstructing the uterine corpus to upper vagina.

(a) The detached uterine corpus and residual upper vagina prior to reconstruction. (b) The uterus is then reconstructed to the upper vagina with six to eight #2-0 absorbable sutures in a circumferential manner. (Reproduced with permission from Sloan Memorial Sloan-Kettering Cancer Center, 2006.) (c) The reconstructed uterine corpus to the upper vagina prior to securing the sutures.

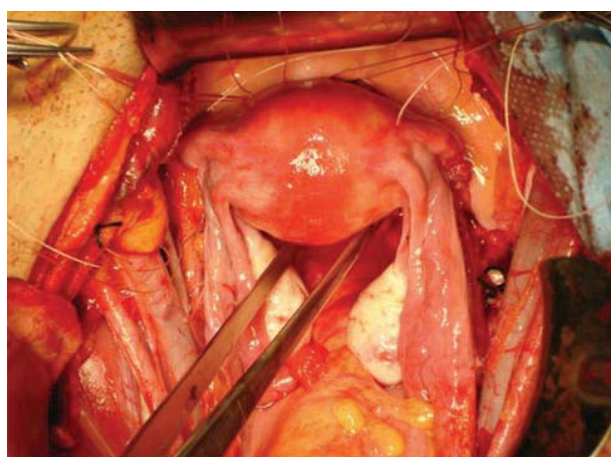

Figure 8.10. Reconstructed fundus.

The reconstructed fundus with remaining blood supply from the intact utero-ovarian ligaments. Note that the uterine serosa has no evidence of fundal ischemia. No drains are placed. Standard antibiotic prophylaxis and routine postoperative care are prescribed.

An alternative approach would be to separate the fundus from the cervix prior to the colpotomy, pack the fundus with the intact utero-ovarian blood supply in the upper pelvis, place retraction clamps on the

cervix, and perform the radical trachelectomy. The role of cystourethroscopy with bilateral temporary ureteral catheterization in fertility-sparing radical surgery for cervical cancer is optional.¹¹

References

1. Plante M, Renaud MC, Francois H, Roy M. Vaginal radical trachelectomy: an oncologically safe fertility-preserving surgery. An updated series of 72 cases and review of the literature. *Gynecol Oncol* 2004;94:614–23.
2. Sonoda Y, Abu-Rustum NR, Gemignani ML et al. A fertility-sparing alternative to radical hysterectomy: how many patients may be eligible? *Gynecol Oncol* 2004;95(3):534–8.
3. Aburel E. Colpohysterectomy largita subfundica. In: Sirbu P (ed.). *Chirurgica gynecologica*. Bucharest, Romania: Editura Medicala, 1981:714–21.
4. Covens A, Shaw P, Murphy J et al. Is radical trachelectomy a safe alternative to radical hysterectomy for patients with stage IA-B carcinoma of the cervix? *Cancer* 1999;86(11):2273–9.
5. Dargent D, Martin X, Sacchetoni A, Mathevet P. Laparoscopic vaginal radical trachelectomy: a treatment to preserve the fertility of cervical carcinoma patients. *Cancer* 2000;88:1877–82.
6. Abu-Rustum NR, Sonoda Y, Black D et al. Fertility-sparing radical abdominal trachelectomy for cervical carcinoma: technique and review of the literature. *Gynecol Oncol* 2006;103(3):807–13.
7. Ungar L, Palfalvi L, Hogg R et al. Abdominal radical trachelectomy: a fertility-preserving option for women with early cervical cancer. *BJOG* 2005;112:366–9.
8. Smith JR, Boyle DCM, Corless DJ et al. Abdominal radical trachelectomy: a new surgical technique for the conservative management of cervical carcinoma. *BJOG* 1997;104:1196–200.
9. Abu-Rustum NR, Su W, Levine DA et al. Pediatric radical abdominal trachelectomy for cervical clear cell carcinoma: a novel surgical approach. *Gynecol Oncol* 2005;97: 296–300.
10. Dursun P, Leblanc E, Nogueira MC. Radical vaginal trachelectomy (Dargent's operation): a critical review of the literature. *Eur J Surg Oncol* 2007;33(8): 933–41.
11. Abu-Rustum NR, Sonoda Y, Black D et al. Cystoscopic temporary ureteral catheterization during radical vaginal and abdominal trachelectomy. *Gynecol Oncol* 2006;103(2):729–31.

9 Extended pelvic resection

John P Diaz, Patrick J Boland, Dennis S Chi, and Nadeem R Abu-Rustum

Tumor persistence or local recurrence in a previously irradiated pelvis usually indicates a dismal prognosis. Until now, salvage was only possible in a few selected patients with centrally located disease who had undergone a successful pelvic exenteration. Patients with a pelvic sidewall recurrence, representing a more common situation of local failure, are traditionally considered ineligible for curative surgical therapy. Pelvic sidewall involvement, suggested by the clinical triad of hydronephrosis, leg edema, and sciatic nerve pain, has been considered a contraindication to pelvic exenteration.¹ The scope of pelvic exenteration is changing. Advances in imaging enable us to select more appropriate surgical candidates, and the definition of a radical surgical resection has expanded, allowing us to offer pelvic exenteration to patients previously deemed inoperable. Resection of nerve, muscle, and bone has been incorporated in an attempt to obtain clear resection margins. Patient selection is of paramount importance. For selected patients with gynecologic tumors fixed at the pelvic sidewall, a laterally extended endopelvic resection (LEER) may be considered if the following four criteria are met:

1. R0 resection of the tumor is achievable.
2. Local tumor control can lead to cure or at least prolongation of life.
3. The patient's general performance status is compatible with the extensive operation and its consequences.
4. No equally effective alternative treatment is available.

With extended endopelvic resections involving the resection of pelvic sidewall muscles and major vessels in the lesser pelvis, Hockel included 24 of his patients with recurrent cervical cancer and found a 5-year disease-free and overall survival of 41% and 44%, respectively.² This approach enables those women with pelvic sidewall disease a chance of cure, with an acceptable associated morbidity.

The objective of this chapter is to illustrate the techniques utilized in resections of pelvic bone,

sidewall muscle, and major nerves in those women undergoing surgery for recurrent gynecologic malignancies. We hope these advances will translate into increased utilization of surgical resection of pelvic recurrences in these highly selected cases.

SURGICAL TECHNIQUES

Laterally extended endopelvic resection (LEER)

Proper exposure is achieved with a vertical midline laparotomy circumventing the umbilicus. All peritoneal adhesions are lysed, and the abdominal and pelvic intraperitoneal compartment is systematically explored by inspection and palpation. Biopsy specimens are taken from all suspected intraperitoneal sites. The bowel contents are removed from the field by placement and use of a self-retaining retractor. Following exposure of the entire tumor area, the retroperitoneal pelvic and midabdominal compartments are opened. On both sides the paracolic gutters and pelvic parietal peritoneum along the psoas muscles are incised and the round ligaments are separated. The anterior visceral peritoneum of the bladder is incised, and the space of Retzius is opened. Both paravesical and pararectal spaces and the presacral space are developed. Similarly, the space between the external iliac vessels and the medial aspect of the psoas muscle is opened. Based on the location of the recurrent tumor, these spaces may be only partially opened. Gross intralesional dissection must be avoided. Bilateral uterolysis is performed. Selective periaortic and pelvic lymph node dissection may be performed as required, taking into consideration prior operations and intraoperative findings.

If needed, the infundibulopelvic ligaments are divided and the ureters are cut as low as possible in the pelvis. Biopsy specimens of the distal ureters are

examined by frozen sections in selected cases. The mesosigmoid is skeletonized and the blood vessels are ligated at the rectosigmoid transition. The bowel continuity is interrupted at the site by the use of the GIA instrument.

At the tumor-free pelvic wall, the visceral branches of the internal iliac vessels, the pelvic autonomic nerve plexus, the cardinal and pubocervical ligaments, and the paracolpium are completely divided between clamps.

The internal iliac artery at the side of the pelvic side-wall lesion is ligated and divided at the site of branching off from the common iliac artery. Thereafter, all parietal branches of the iliac vessel system are transected between ligatures or clips: the ascending lumbar vein, superior gluteal artery and vein, inferior gluteal artery and vein, and internal pudendal artery and vein. The internal iliac vein can now be divided at the bifurcation as well. The left lumbosacral plexus and the piriformis muscle are exposed by this maneuver.

Ventral incision of the obturator internus muscle is carried out with the Bovie tip at the site of the obturator nerve, which is either elevated or divided if it is incorporated from the acetabulum and the obturator membrane by use of a periosteal dissector. Below the level of the ischial spine, the obturator muscle, which is leaving the endopelvis through the smaller sciatic foramen, is divided again and the muscle stump is ligated. The separated endopelvic part of the obturator muscle, in continuity with the attached iliococcygeus and pubococcygeus muscles, is retracted medially to expose the ischiorectal fossa.

A superior incision below the sacral plexus, between the ischial spine and the fourth sacral body and the elevation of the coccygeus muscle from the sacrospinous ligament, is performed with a periosteal dissector.

Medially to the ischiorectal fossa, the lateral vaginal wall is identified and incised. The anterior vaginal

wall and urethra are transected along strong curved clamps. The anal canal is mobilized from the posterior vaginal wall, which is divided after clamping as well. The anorectal transition is separated with a stapling instrument. Now the complete specimen of the laterally extended resection, consisting of the urethra, bladder, vagina, uterus, adnexa, and rectum at the left side, en bloc with the complete endopelvic urogenital mesentery and the coccygeus, iliococcygeus, pubococcygeus, and obturator internus muscles, can be removed and examined with multiple frozen sections for tumor margins.

Depending on the location of the recurrent tumor at the pelvic sidewall, the extent of visceral and parietal resection can be reduced in comparison with the maximum version described herein. Infrailiac sacrococcygeal recurrence may allow the bladder and the obturator internus muscle to be spared. With infrailiac ischiopubic relapse, the rectum and the coccygeus muscle may remain in situ.

If the pelvic sidewall recurrence has been resected with clean margins by laterally extended endopelvic resection, as demonstrated with multiple frozen sections, the ablative part of the operation is finished. To improve wound healing in the irradiated pelvis, the surgeon elevates an omentum majus flap nourished by the ipsilateral gastroepiploic gutter, and fixes it to the pelvic surface. The inclusion of the anus and anal canal into the laterally extended pelvic evisceration necessitates the reconstruction of the pelvic floor to avoid a perineal hernia. This can be done by means of a transversus and rectus musculo-peritoneal flap, which may also be used for vaginal reconstruction. For supravescical urinary diversion, either a conduit or a continent pouch is constructed from non-irradiated colon segments (ascending, transverse, or descending colon) with the Mainz technique. Bowel continuity is accomplished with a stapled deep colorectal anastomosis; otherwise, an end colostomy is made for fecal diversion. If microscopic tumor extends to the lateral resection margins, the combined operative and radiation treatment is applied.

Extended pelvic resection of iliacus muscle and femoral nerve

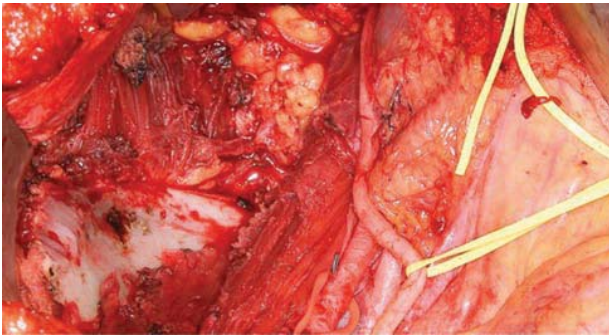

Figure 9.1. Cut iliacus muscle to expose bone.

After proper exposure with a vertical skin incision, access to the peritoneal cavity is obtained and the bowel contents are removed from the field by placement and use of a self-retaining retractor. Following exposure of the entire tumor area in the pelvis, the dissection is first carried out by cutting the iliacus muscle down to the bone.

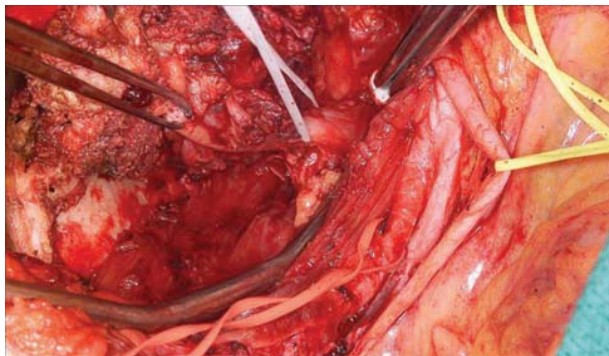

Figure 9.2. Identification of the femoral nerve superiorly (white marker).

The iliacus muscle is cut down to the bone, and adhesion to the muscle or the bone is carefully dissected and cut. If tumor involves the muscle or bone extensively, dissection is carried out proximally, where the femoral nerve may be encountered. In some cases, the femoral nerve may be involved by tumor, and neurolysis of the femoral nerve may be needed. When the femoral nerve is not involved, the iliacus muscle is cut proximally, and the nerve is isolated superiorly, identified, and resected inferiorly. The supplying vessels are subsequently tied and ligated.

Superior pubic rami resection

Resection of tumor involving the pubic bone

Following mobilization of tumor from the pelvis, using either an en-bloc resection or an exenterative procedure, involvement of the tumor with pelvic bone is examined. Once it is determined that the tumor mass is densely adherent to bone and deep connective tissue, the decision is made to proceed with bony resection. The bones most likely to be involved include, but are not limited to, bones constituting the pelvic girdle. An example of this type of resection may involve the pubic rami.

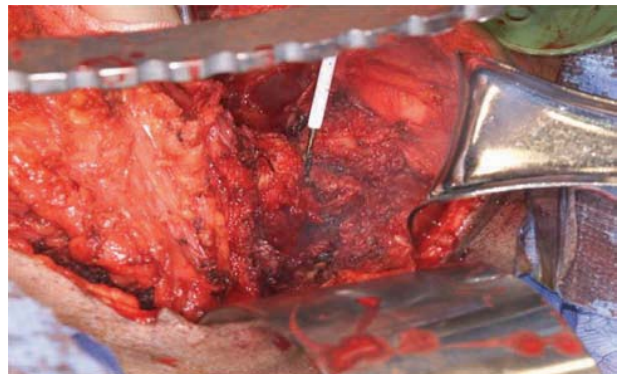

Figure 9.3. Soft tissue dissection of the superior pubic rami.

The superior pubic ramus is identified, and all soft tissue is cleared from the bone by using a Bovie tip.

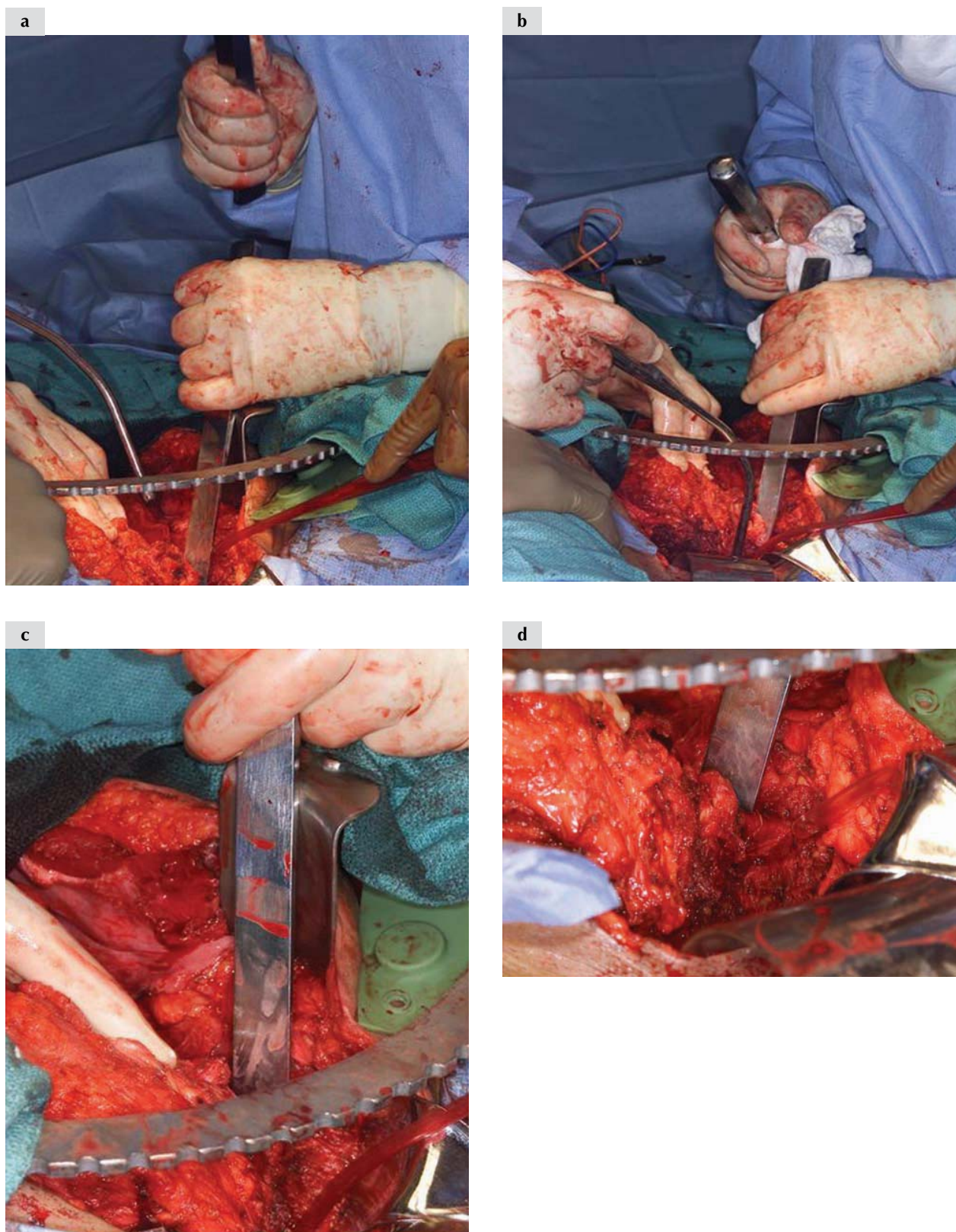

Figure 9.4. Use of the osteotome.

The obturator vessels are ligated as required. Then, using the osteotome, the pubic bone is divided at the anteromedial margin of the obturator foramen. The osteotome is passed into the pubic arch and the entire bone is divided from the pelvis, which is still connected to the tumor. (a, b) Intraoperative images of the osteotome used for dissection of portions of pubic ramus. (c) The osteotome is close to the pubic bone in dissecting the tumor bed. (d) The osteotome is used on pubic bone.

Dividing the superior pubic rami

In cases where the tumor densely adheres to the posterior body of the pubic bone and inferior portions of the pubic ramus, dissection over the fascia overlying the bone can be accomplished again by using the Bovie tip. The goal of this type of dissection is to divide the retropubic area of the pubic bone. The dissection is carried out laterally, where the obturator internus is identified and divided. Posteromedially, the anterior pubic ramus can be identified and, with the use of an osteotome, the inferior half of the pubic ramus can be divided. Both soft tissue and bony dissection are carried out laterally into the obturator foramen. The inferior pubic ramus is then traced posteriorly and divided with bone-cutting forceps proximal to the ischial tuberosity. The remaining soft tissue connections are divided until the tumor is free from the area.

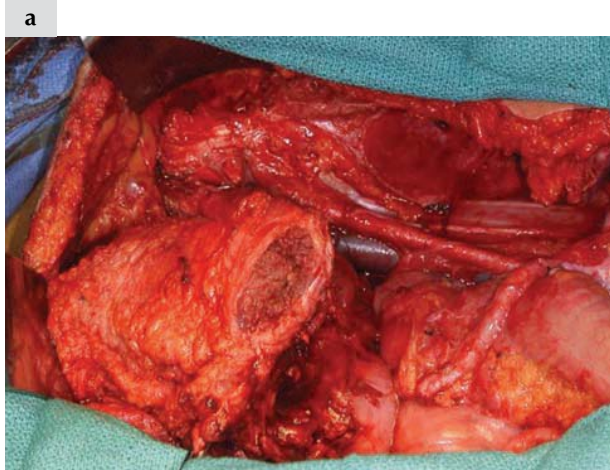

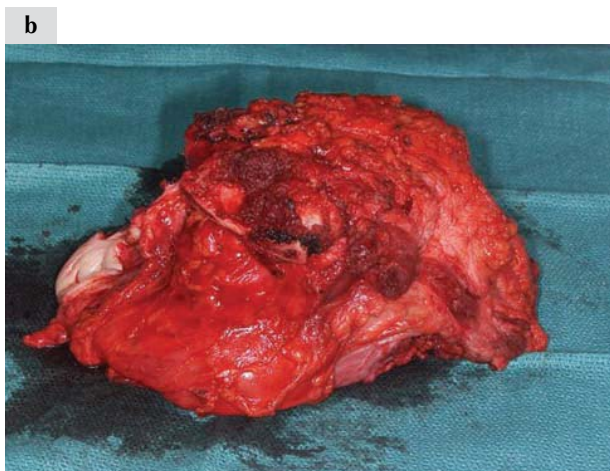

Figure 9.5. Divided specimen.

- (a) The external iliac vessels and divided pubic rami.
 (b) The specimen with attached pubic bone.

Abdominal sacral resection

Posterior pelvic recurrence that involves the sacrum and/or sacral nerves presents challenging clinical problems. The conditions are difficult to treat, and chemotherapy provides only minimal benefits at present. Radiation therapy may give pain relief but its effectiveness is limited and temporary. Conventional abdominal–perineal resection or local excision is only palliative. Abdominal sacral resection (ASR) was described by Brunschwig and Barber³ in 1969, and although published data on this operation are still limited and there have been few long-term follow-up studies, this operation provides pain control, prolongation of survival, and possibly cure.^{4,5}

Utilizing a midline vertical incision, and packing the bowel as described above, the dissection begins at the aortic bifurcation, and the common and external iliac vessels. The internal iliac vessels are divided at their root or beyond the superior gluteal artery. Adipose tissue, lymphatics, and the nodes surrounding these vessels, including obturator nodes, are removed completely, and the muscular pelvic sidewalls and the sacral nerve roots are exposed. The upper limit of the tumor is identified, and the anterior surface of the sacrum is dissected down to the planned level of sacral transection. When the tumor adheres to or invades urogenital organs, the remaining rectum, pelvic nerves or muscles, and involved organs are all resected en bloc to avoid incomplete resection and cancer cell spillage. To facilitate resection and hemostasis and to shorten operating time, a combined abdominal and perineal approach is used.



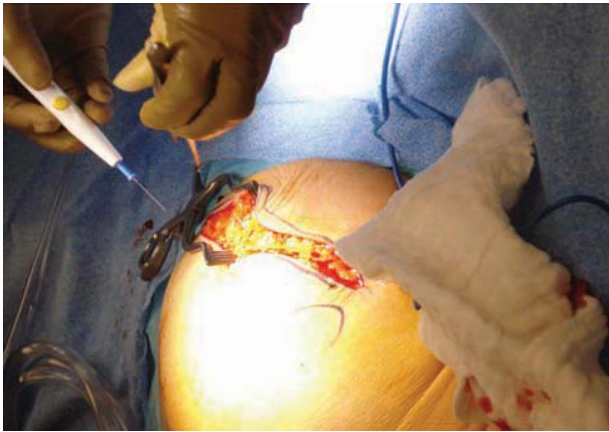

Figure 9.6. Incision and dissection of the gluteus maximus muscle.

After dissection of the lateral, cephalad, anterior, and caudal aspects of the tumor with surrounding organs to be resected is accomplished, the patient is placed in a semiprone position with flexed and abducted thighs. A longitudinal incision is made, starting above the sciatic notch, about two-thirds of the distance between the greater trochanter and the midline of the sacrum. The incision is extended down and laterally towards the ischial tuberosity.

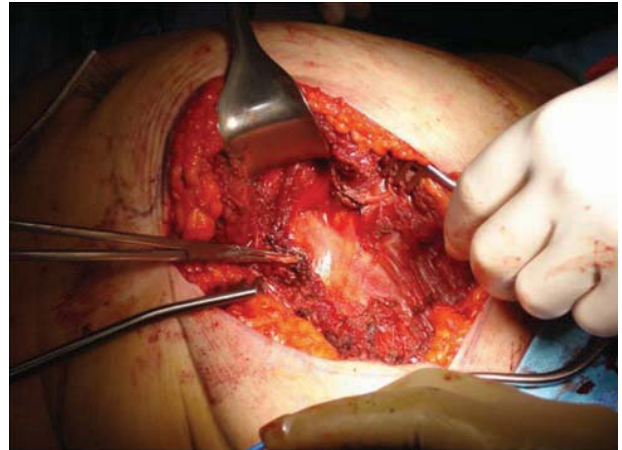

Figure 9.7. Ligation of the inferior gluteal vessels.

The subcutaneous tissues are cut and the gluteus muscle is divided along the line of its fibers. This procedure exposes the underlying piriformis, and the sciatic nerve is immediately identified. The inferior gluteal vessels are identified, divided, and ligated. The gluteal muscles, sacrotuberous ligament, sacrospinous ligaments, and piriformis muscles are divided as far from the tumor as possible.

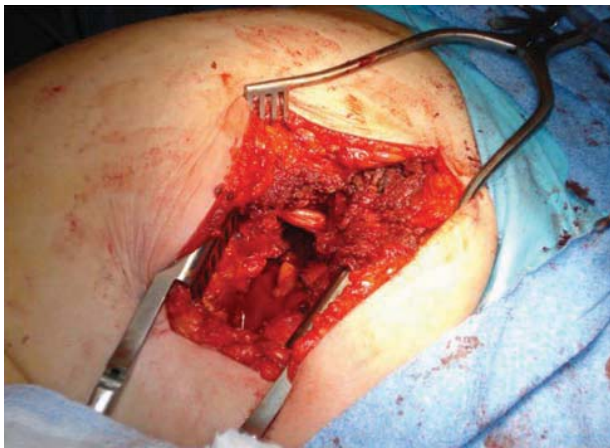

Figure 9.8. En-bloc resection of the tumor.

After the level of the abdominal dissection and the extent of the tumor are confirmed by hand in the pelvic cavity, a laminectomy proximal to the planned level of sacral transection is performed to preserve the non-involved sacral nerve roots and ligated dura. The sacrum is transected by an osteotome, and en-bloc resection of the tumor with the sacrum and the surrounding organs is accomplished.

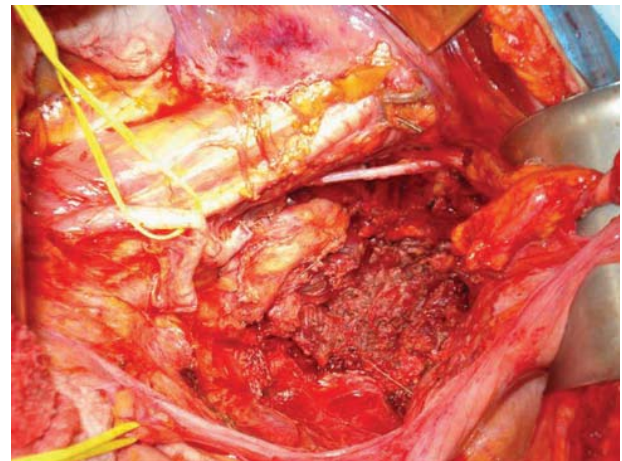

Figure 9.9. Completed abdominosacral resection.

The gluteal muscles and skin are closed primarily. Again, the patient is returned to a supine position with flexed and abducted thighs. A colostomy and an ileal conduit are made.

References

1. Barber HR. Relative prognostic significance of preoperative and operative findings in pelvic exenteration. *Surg Clin North Am* 1969;49:431–47.
2. Hockel M. Laterally extended endopelvic resection. Novel surgical treatment of locally recurrent cervical carcinoma involving the pelvic side wall. *Gynecol Oncol* 2003;91:369–77.
3. Brunschwig A, Barber HR. Pelvic exenteration combined with resection of segments of bony pelvis. *Surgery* 1969;65:417–20.
4. Akasu T, Yamaguchi T, Fujimoto Y et al. Abdominal sacral resection for posterior pelvic recurrence of rectal carcinoma: analyses of prognostic factors and recurrence patterns. *Ann Surg Oncol* 2007;14:74–83.
5. Yamada K, Ishizawa T, Niwa K et al. Pelvic exenteration and sacral resection for locally advanced primary and recurrent rectal cancer. *Dis Colon Rectum* 2002;45:1078–84.

10 Myocutaneous flap reconstruction

Anuja K Antony, Douglas A Levine, and Babak J Mehrara

The management of patients with gynecologic cancer is complex and requires careful planning. Vaginal and pelvic floor reconstruction is most commonly performed as a coordinated approach involving gynecologic surgical oncologists, radiation oncologists, and reconstructive surgeons. In recent years, these procedures have become more commonplace as the techniques have become more reliable to allow for improved closure and healing after radical, disabling gynecologic cancer surgery. Familiarity with these procedures may help guide operative resection and understanding of the methods utilized to carry out reconstruction.

The most common types of reconstruction employ flaps composed of regional muscle and soft tissue into the area of the defect. Larger defects may require free tissue transfer with microsurgical techniques; however, with the wide array of regional options available, these procedures are rarely necessary. The most common flaps in the plastic surgeon's armamentarium include the rectus flap with the overlying vertically oriented skin and soft tissue (VRAM or vertical rectus abdominis flap) and the gracilis myocutaneous flap.

Vaginal or pelvic reconstruction is indicated for achieving stable skin closure, obliterating dead space, transferring vascularized healthy tissues to the wound bed to accelerate healing, isolating small bowel from the perineum, and restoring sexual function/genital anatomy. Such reconstructions can also provide psychological benefit by restoring body image and sexual function for the patient. Many studies have demonstrated that pelvic reconstruction

using myocutaneous flaps decrease wound healing complications following pelvic exenteration compared with those patients who did not have any reconstruction.¹⁻³

Soper et al in 2007 compared gracilis flaps vs VRAM flaps after total pelvic exenteration and found similar rates of vaginal stenosis and no significant difference in donor site complications. The gracilis patients experienced 31% of any degree of flap loss (skin or muscle loss of 50% requiring operative debridement occurred in only 14% of patients) compared with 5% of VRAM patients. They reported similar rates of vaginal coitus in both patient groups.⁴

Cordeiro et al in 2002 proposed a classification scheme for partial or total vaginal defects.⁵ In general, VRAM flaps were used for partial large-volume defects involving the posterior wall of the vagina (most commonly rectal cancers invading the vagina and treated with abdominal perineal resection). In addition, the VRAM flap is useful for coverage of partial vaginal defects involving circumferential resections of the cervix and upper vagina. In contrast, bilateral gracilis flaps are most useful for complete circumferential vaginal resections (e.g. pelvic exenteration). Both flaps are most useful in patients with small to moderate amounts of subcutaneous fat, as excessive flap bulk and wound healing complications at the donor site can occur in morbidly obese patients. Decisions with regards to flap choice typically are based on viability of available tissues and its associated blood supply, previous operations or co-morbidities, defect size and location, and personal experience.

Gracilis myocutaneous flap

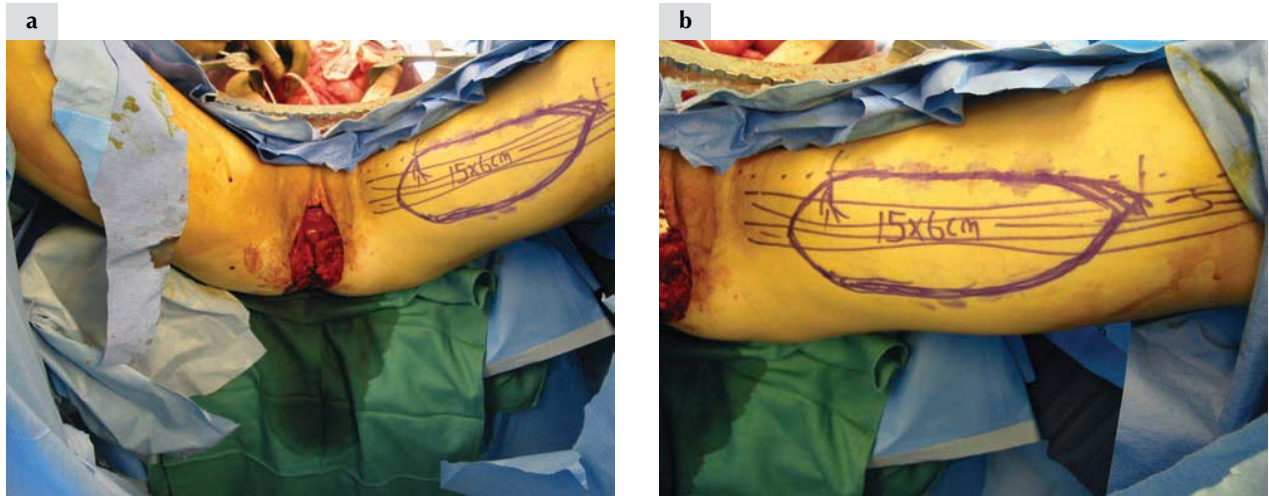

Figure 10.1. Marking the donor site.

The adductor longus tendon is identified and used as a reference. The gracilis muscle lies immediately posterior to the adductor longus. The vascular pedicle, the medial circumflex femoral artery, lies approximately 10 cm from the pubis between the fascia of adductor longus and brevis tendons. **(a)** The vaginal defect is also shown. The overlying skin paddle can be designed 6–8 cm in width and 25 cm in length. The skin located approximately 10 cm proximal to the medial patella is usually reliable. Typically, for a total vaginal reconstruction, skin paddles measuring at least 7.5 cm in width are required to obtain a reasonable vaginal volume. Wider skin paddles may be necessary if excess subcutaneous fat is present at the donor site. **(b)** The donor site should be designed to close primarily.

The distal incision is made first and the gracilis muscle is identified posterior to the sartorius muscle. The distal portion of the muscle is tendinous and traction on the muscle will highlight its course, thereby enabling the surgeon to confirm placement of the proposed skin paddle centered directly over the gracilis muscle. The muscle tendon is encircled with a Penrose drain and the assistant applies gentle pressure while the surgeon makes the anterior incision through the skin, subcutaneous tissues, and fascia overlying the adductor magnus and sartorius muscles. The dissection is initiated from distal to proximal while staying deep to the gracilis muscle to prevent damage to the perforating vessels to the skin that wrap around

the muscle. The dissection proceeds proximally rapidly until the pedicle is identified underneath the adductor longus muscle. Oftentimes, an accessory pedicle is identified distally in the leg and care should be taken not to injure this pedicle until the proximal, dominant pedicle is definitively identified. The proximal muscle dissection is performed and adductor longus muscle is retracted. Perforating vessels from the gracilis pedicle to the adductor longus muscle are dissected and ligated and the pedicle dissection is continued proximally to the vessel origin. Once the anterior dissection is performed and the muscle is completely encircled, the posterior skin incision is made and the flap is circumferentially elevated.



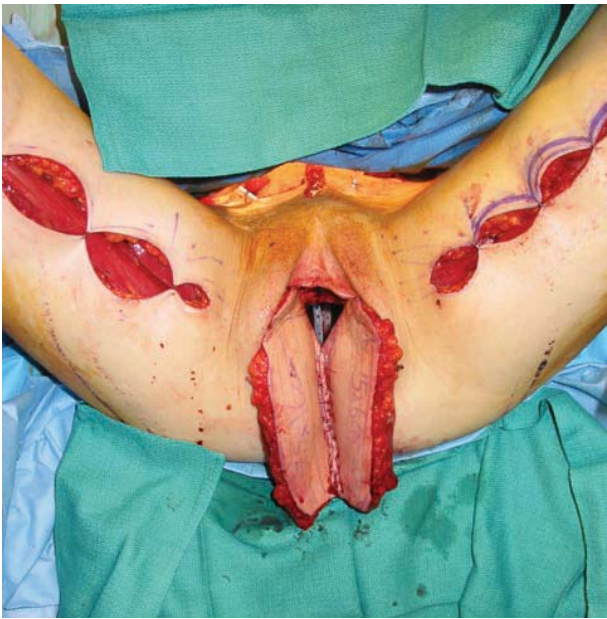

Figure 10.2. Tunneling the flaps.

A subcutaneous tunnel is made in the medial thigh between the upper portion of the skin incision used to harvest the gracilis muscle and the vagina. The tunnel should measure at least 4 finger breadths in width and should allow comfortable transfer of the flap. In most cases the gracilis muscle is disinserted proximally to allow rotation of the flap into the vaginal defect. This should be performed with *extreme* care, as it results in an 180° rotation of the pedicle vessels. For this reason, the vessels should be completely dissected in most cases to prevent venous or arterial kinking during flap transposition. The flap is passed through the tunnel and the portion of the skin paddle that is necessary for vaginal reconstruction is marked. The excess skin (i.e., skin that is in the subcutaneous tunnel) is de-epithelialized and thinned carefully. The contralateral gracilis flap is harvested in an identical fashion and tunneled into the vaginal defect.

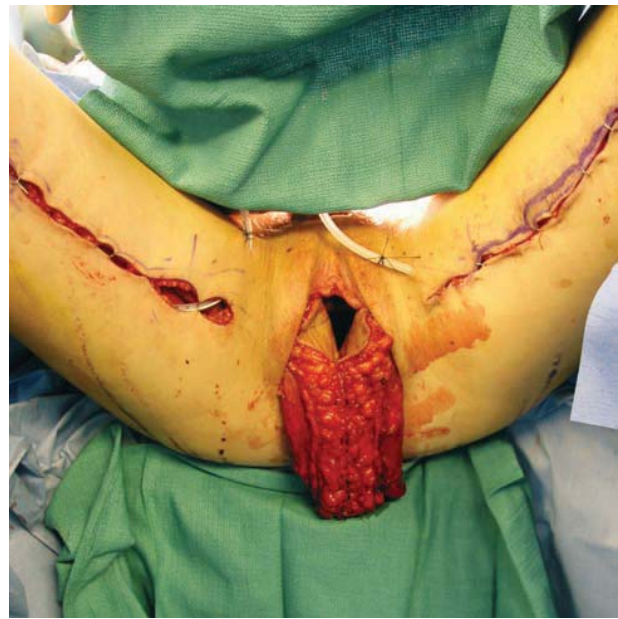

Figure 10.3. Creating the neovagina.

The edges of the two flaps are then sutured together to form a tube and the neovagina is placed in the pelvis. Generally, no tacking sutures are required, as fibrosis occurs rapidly and prevents herniation of the newly formed vagina.



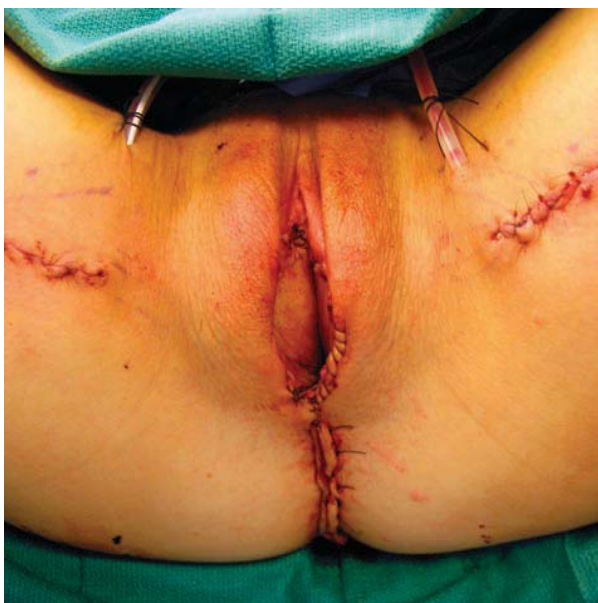

Figure 10.4. Completed neovagina.

The skin edges are sutured to the labia and the donor sites are closed in a layered manner over drains. The patient is kept at bedrest for 24–48 hours and sitting is forbidden for 4–6 weeks until complete healing has occurred.

Vertical rectus abdominis flap

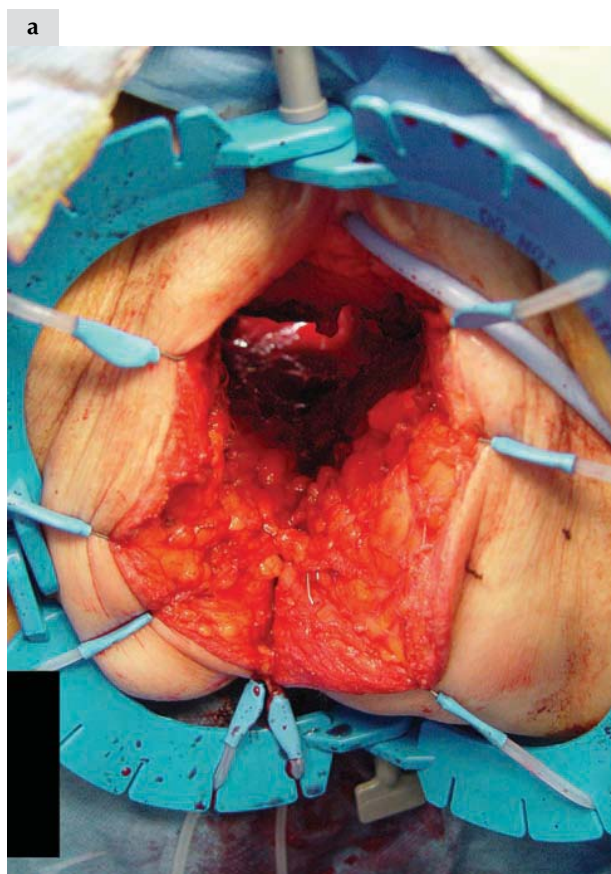

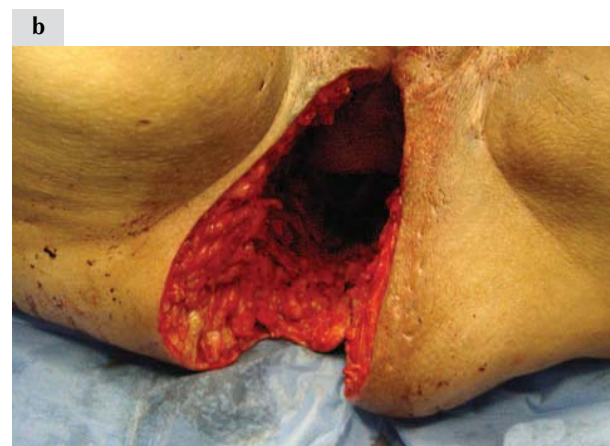

Figure 10.5a,b. Recipient site.

The rectus abdominis flap can be used to close a variety of pelvic defects. Shown here are images from two different radical pelvic resections, each with a sizable pelvic defect that requires a myocutaneous flap for reconstruction.



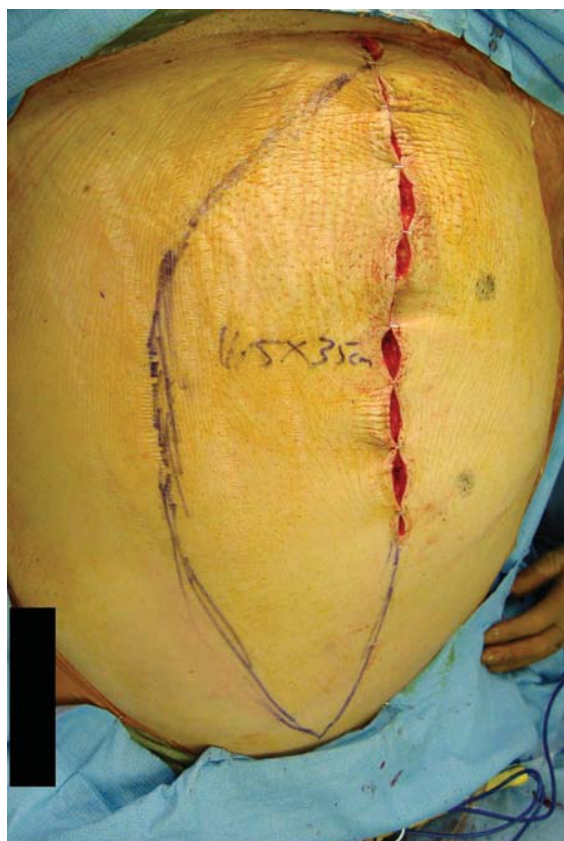

Figure 10.6. Marking the donor site.

The skin paddle for the rectus abdominis flap can be oriented vertically or transversely. However, for the pelvic reconstructions, generally the vertically oriented rectus abdominis flap or VRAM is employed. The skin paddle is designed over the rectus muscle with the medial incision designed at or just over the midline. The skin paddle in general measures 7.5–10 cm in width and 18–25 cm in length. Care should be taken to avoid marking narrow flaps, as this can result in obliteration of the lateral row perforators during flap harvest.

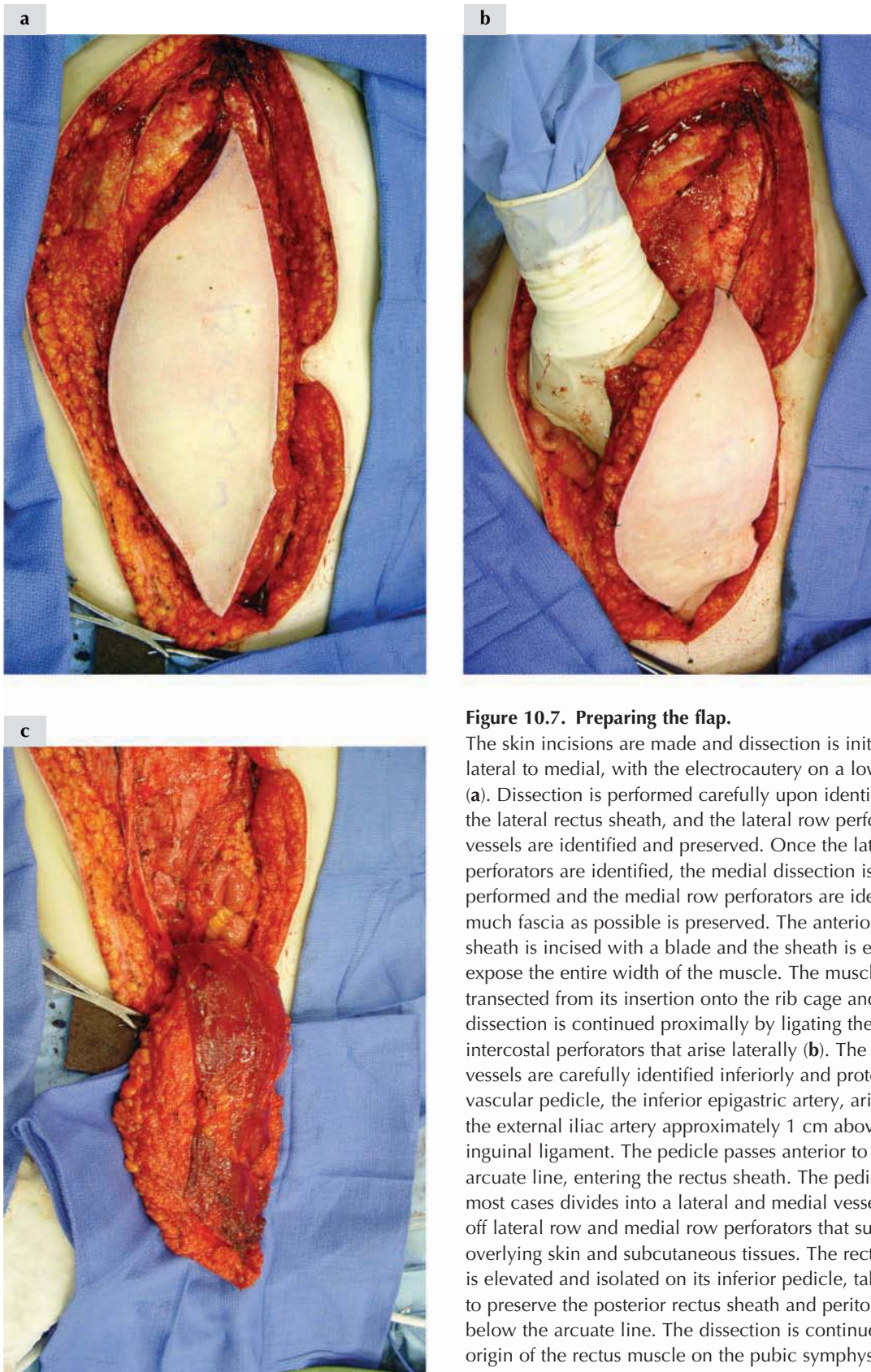

Figure 10.7. Preparing the flap.

The skin incisions are made and dissection is initiated from lateral to medial, with the electrocautery on a low setting (a). Dissection is performed carefully upon identification of the lateral rectus sheath, and the lateral row perforating vessels are identified and preserved. Once the lateral row perforators are identified, the medial dissection is performed and the medial row perforators are identified. As much fascia as possible is preserved. The anterior rectus sheath is incised with a blade and the sheath is elevated to expose the entire width of the muscle. The muscle is then transected from its insertion onto the rib cage and the dissection is continued proximally by ligating the intercostal perforators that arise laterally (b). The pedicle vessels are carefully identified inferiorly and protected. The vascular pedicle, the inferior epigastric artery, arises from the external iliac artery approximately 1 cm above the inguinal ligament. The pedicle passes anterior to the arcuate line, entering the rectus sheath. The pedicle in most cases divides into a lateral and medial vessel, giving off lateral row and medial row perforators that supply the overlying skin and subcutaneous tissues. The rectus muscle is elevated and isolated on its inferior pedicle, taking care to preserve the posterior rectus sheath and peritoneal layer below the arcuate line. The dissection is continued to the origin of the rectus muscle on the pubic symphysis (c).

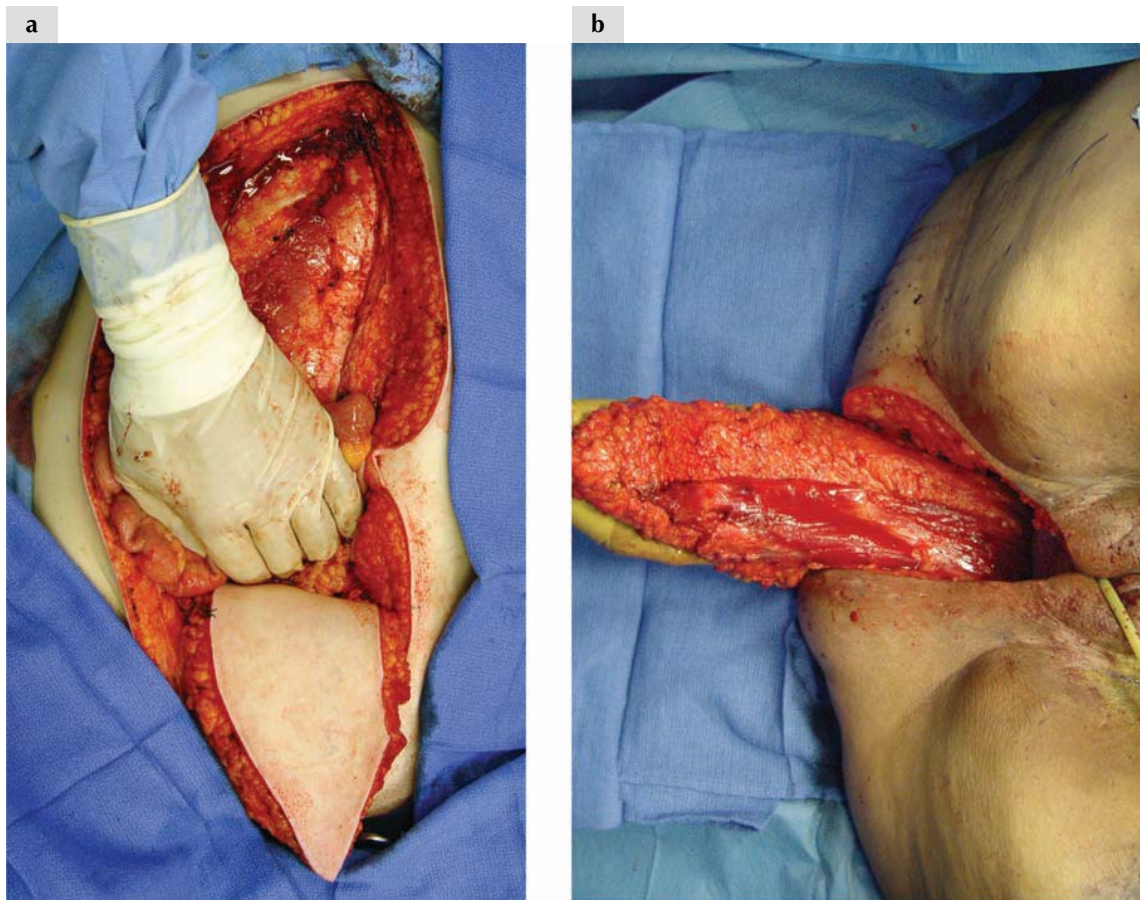

Figure 10.8. Tunneling the flap.

For passage of the flap into the abdomen, the peritoneum is incised proximally, taking care to avoid injury to the bladder, and the flap is passed through the abdomen into the pelvic defect. The rectus muscle is rarely disinserted, as this maneuver increases the odds of tension on the flap pedicle with subsequent vascular compromise (**a**). The flap can easily be rotated upon itself 180° to provide coverage for posterior vaginal defects. Alternatively, the flap can be transposed in its normal orientation and used to obliterate the anus and vagina if vaginal reconstruction is not desired or otherwise contraindicated. Excess portions of the flap (i.e. intraabdominal portions of the skin) are de-epithelialized (**b**).



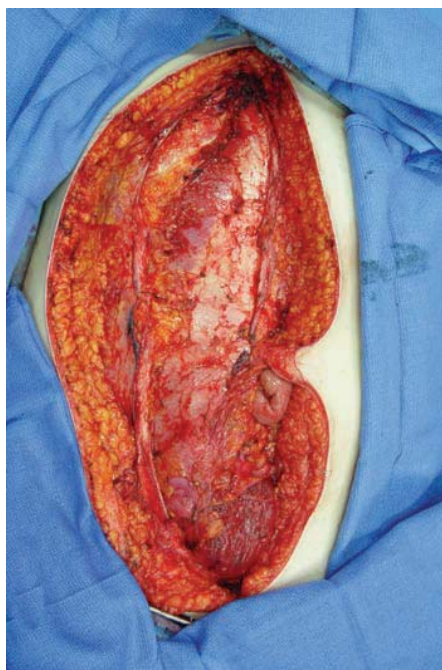

Figure 10.9. Fascial closure.

The anterior abdominal fascia is then closed meticulously to prevent postoperative bulges/hernia formation. Shown here is the fascia with a defect that is yet to be closed. The skin is undermined and closed over drains with multilayered sutures.



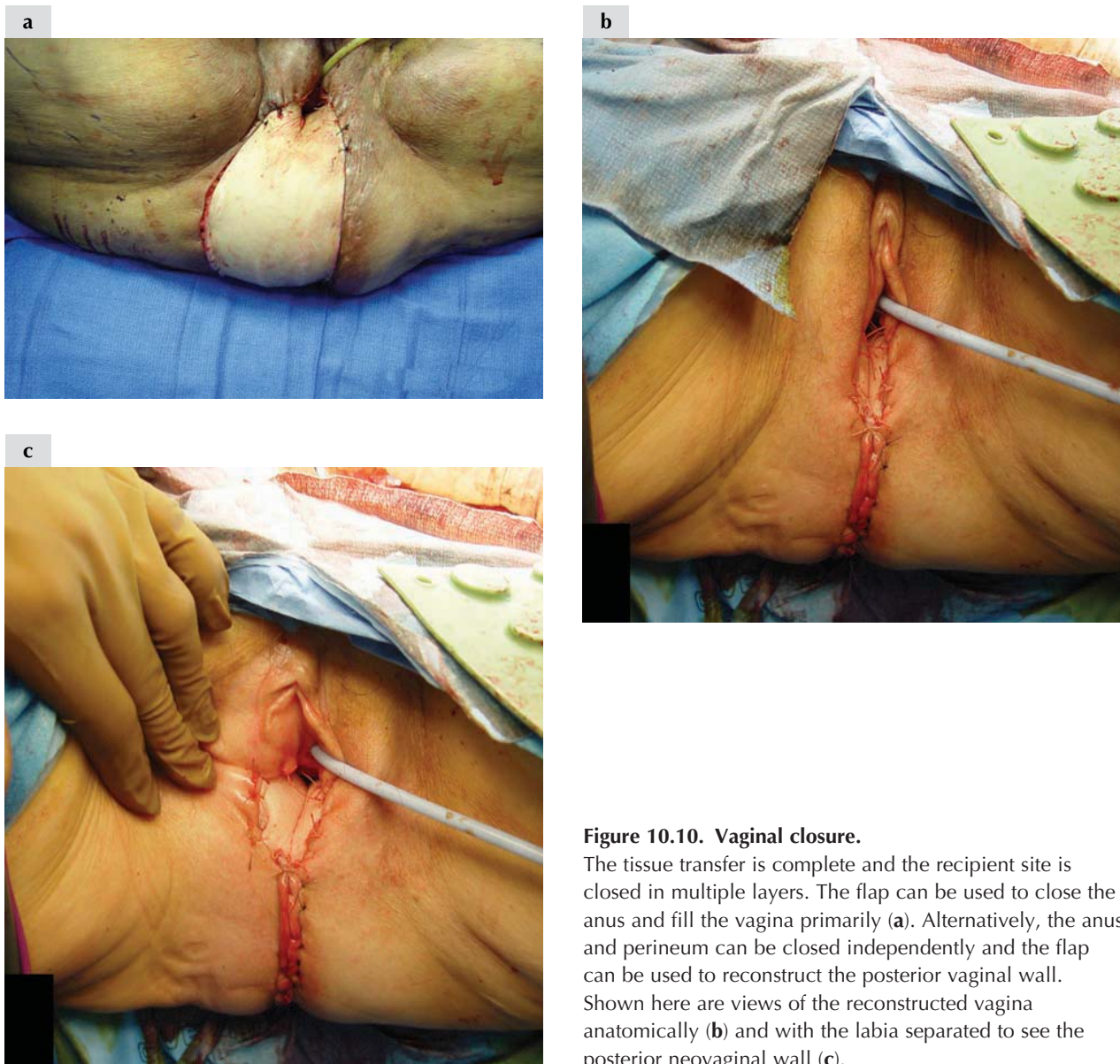

Figure 10.10. Vaginal closure.

The tissue transfer is complete and the recipient site is closed in multiple layers. The flap can be used to close the anus and fill the vagina primarily (a). Alternatively, the anus and perineum can be closed independently and the flap can be used to reconstruct the posterior vaginal wall. Shown here are views of the reconstructed vagina anatomically (b) and with the labia separated to see the posterior neovaginal wall (c).

References

1. Jurado M, Bazan A, Elejabeitia J et al. Primary vaginal and pelvic floor reconstruction at the time of pelvic exenteration: a study of morbidity. *Gynecol Oncol* 2000;77:293–7.
2. Carlson JW, Soisson AP, Fowler JM et al. Rectus abdominis myocutaneous flap for primary vaginal reconstruction. *Gynecol Oncol* 1993;51:323–9.
3. de Haas WG, Miller MJ, Temple WJ et al. Perineal wound closure with the rectus abdominis musculocutaneous flap after tumor ablation. *Ann Surg Oncol* 1995;2:400–6.
4. Soper JT, Secord AA, Havrilesky LJ et al. Comparison of gracilis and rectus abdominis myocutaneous flap neovaginal reconstruction performed during radical pelvic surgery: flap-specific morbidity. *Int J Gynecol Cancer* 2007;17:298–303.
5. Cordeiro PG, Pusic AL, Disa JJ. A classification system and reconstructive algorithm for acquired vaginal defects. *Plast Reconstr Surg* 2002;110:1058–65.

11 Laparoscopic staging procedures

Yukio Sonoda and Richard R Barakat

Surgical staging remains the gold standard by which spread of malignant gynecologic tumor is measured. Surgical staging relies on the evaluation of the pelvic and paraaortic lymph nodes. Due to the close proximity of these nodes to the underlying vascular structures, surgical removal can be technically challenging. The ability to perform such an evaluation using minimally invasive surgery has opened the door for the acceptance of laparoscopy in the gynecologic oncology community.

Professor Daniel Dargent can be credited for much of the laparoscopic movement in gynecologic oncology. His first use of laparoscopy to evaluate the pelvic nodes¹ soon prompted others like Querleu et al² to incorporate this new staging technique into the management of cervical cancer.

Reports of the use of laparoscopic staging for the management of endometrial cancer and ovarian cancer soon followed.^{3,4} The use of minimally invasive surgery for the management of gynecologic malignancies seems ideal for surgical staging. Avoiding the morbidity associated with traditional laparotomy in the early-stage patient is the primary goal of the laparoscopic staging procedure. Yet, this must be performed without a loss of accuracy. The comparable precision of the two approaches to staging has been demonstrated in terms of lymph node counts in both humans and porcine models.^{5,6} Additional benefits to the laparoscopic approach include decreased length of stay, overall costs, and postoperative adhesions.⁵⁻⁷ Recently, the results from the largest randomized trial comparing traditional open surgery to laparoscopy for early-stage endometrial cancer has demonstrated improved quality of life in the initial 6-month postoperative period.⁸

The potential value of operative laparoscopy in the surgical staging of gynecologic malignancies has become apparent. Feasibility has been demonstrated and prospective randomized trials are now starting to

validate the place of laparoscopy in the management of gynecologic malignancies. If these two approaches prove to be equal, the skills required to perform laparoscopic staging should become part of the gynecologic oncologist's armamentarium. This chapter illustrates the different components of the laparoscopic staging procedure.

The procedures described in this chapter are those used for the comprehensive staging of ovarian and endometrial cancers. Patients with cervical cancer are currently staged clinically, and the laparoscopic management for this disease is described in Chapter 12 (Laparoscopic radical hysterectomy). The techniques described in this chapter are intended for use in patients who have organ-confined disease. Although laparoscopy may be appropriate in selected circumstances where disease has spread out of the pelvis, the procedures described within are not meant for that purpose. There are differences in the staging procedures performed for primary ovarian and endometrial cancer, but the overwhelming similarities warrant them to be presented together. The general outline of this chapter applies to the comprehensive laparoscopic staging of ovarian cancer. This laparoscopic staging procedure includes a thorough survey of the abdomen and pelvis, bilateral pelvic and paraaortic lymph node dissections, an infracolic omentectomy, pelvic and peritoneal washings, random biopsies, a hysterectomy, and bilateral salpingo-oophorectomy. For endometrial cancer, a similar procedure is conducted except that the paraaortic lymph node dissection is terminated at the level of the inferior mesenteric artery instead of continuing to the level of insertion of the ovarian veins, and an omentectomy is only performed in selected cases. An omentectomy is indicated for patients with serous or clear-cell histologic subtypes of endometrial cancer. Some practitioners perform an omentectomy for any high-grade endometrioid endometrial cancer, as these tumors are part of the spectrum of high-risk lesions that include serous and

clear-cell histologies. The lymphadenectomy depicted in this chapter is the standard way that the authors perform a lymph node dissection for all early-stage ovarian and endometrial cancers. Some practitioners may elect to perform a more limited lymph node sampling; however, there are no specific criteria to determine the adequacy of a lymph sampling vs formal dissection. A number of reports in the

peer-reviewed literature suggest a therapeutic advantage to performing a complete lymphadenectomy in patients with early-stage disease. Additionally, it is often less complicated to remove all lymphatic tissue, rather than only selected packages, since these nodal packets are frequently adherent and laden with small blood vessels. Thus, a formal lymphadenectomy is demonstrated in this chapter.

Entering the abdomen, survey and washings

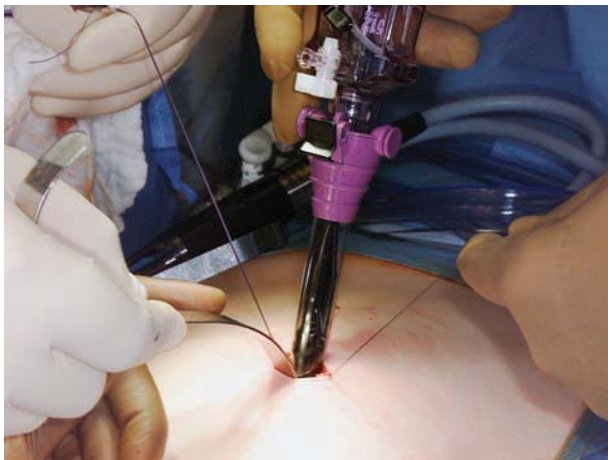

Figure 11.1. Abdominal entry.

The laparoscopic staging procedure begins with the introduction of the laparoscope. Techniques for placement of the initial trocar (open vs direct insertion vs pneumoperitoneum) vary depending on surgeon preference, but, in general, the laparoscope is placed through an umbilical port. Some practitioners believe that the open laparoscopic technique can minimize the risk of injury to underlying tissues, particularly in the patient who has undergone prior abdominal or pelvic surgery.



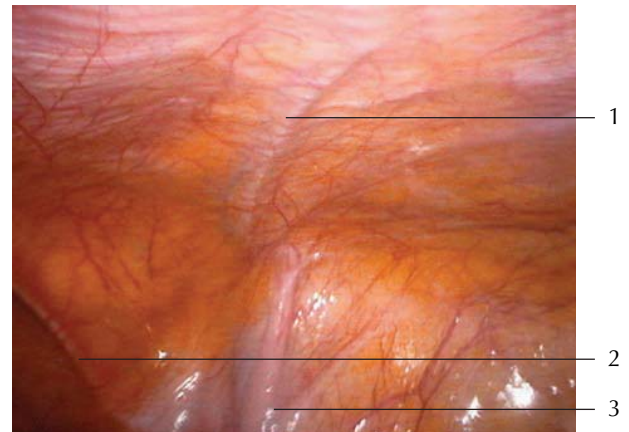

- 1 – Right inferior epigastric artery
- 2 – Right medial umbilical ligament
- 3 – Distal portion of right round ligament

Figure 11.2. Inferior epigastric vessels.

After the introduction of the laparoscope, accessory trocars must be placed. The placement of the lateral accessory trocars is crucial, since improper placement can make the procedure difficult. Given that the staging procedure requires access to both the abdomen and the pelvis, accessory trocars are usually placed lateral to the inferior epigastric vessels and rectus muscles. These vessels should be visualized before introduction of the lateral trocars. Visualization of the inferior epigastric vessels can be aided by simple external pressure applied in the inguinal region. This distends the vessels and aids in their identification.

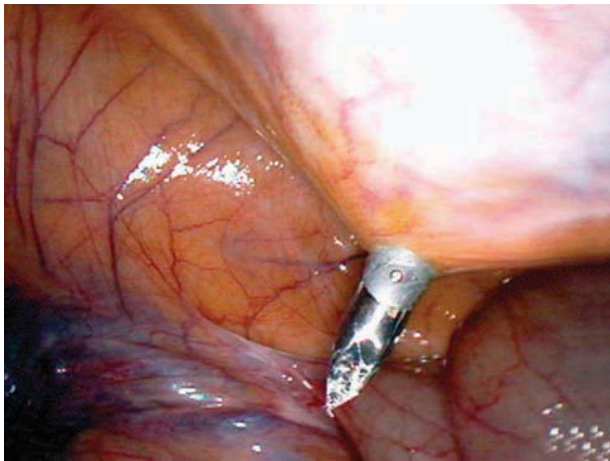

Figure 11.3. Placement of accessory trocars.

The size of the accessory trocar depends on the diameter of instruments that the surgeon prefers to use. Several fundamental principles should be adhered to when placing any sized trocar. The insertion should be under direct visualization and the direction of insertion should be perpendicular to the abdominal wall to avoid 'tunneling'.

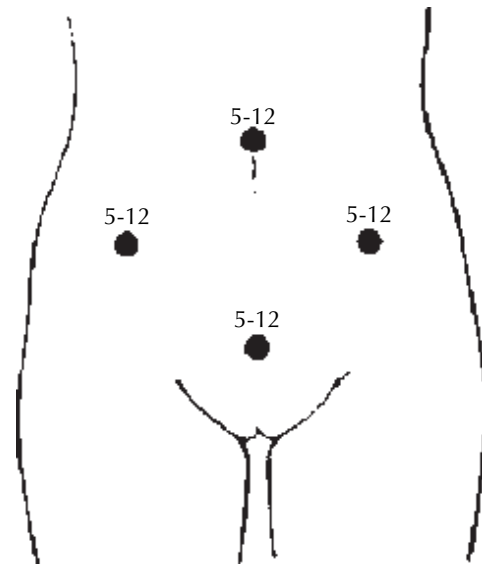

Figure 11.4. Trocars in situ.

The standard 'diamond' trocar configuration is shown here. The specific trocar size varies, depending on surgeon preference. Many of the disposable trocars are now designed with more user-friendly features such as stabilization mechanisms, and they also allow the use of multiple-sized instruments. 'Bladeless' trocar systems are now available to minimize the fascial defect. (© Memorial Sloan-Kettering Cancer Center 2002.)

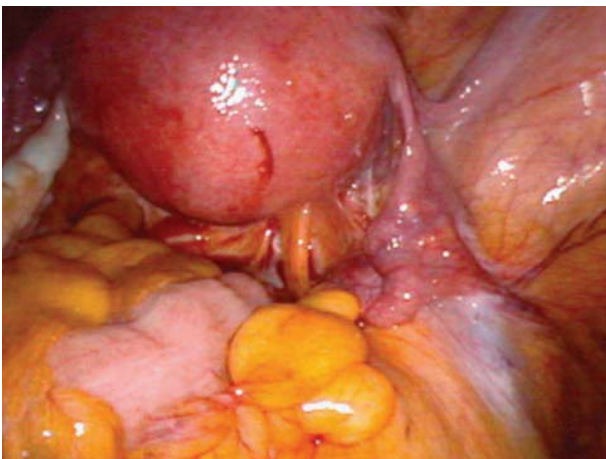

Figure 11.5. Laparoscopic inspection of the pelvis.

The staging procedure begins with a thorough exploration of the pelvic structures. The pelvic organs and peritoneal surfaces should be carefully examined. Laparoscopy is helpful for examining these surfaces since the surgeon's view is magnified.

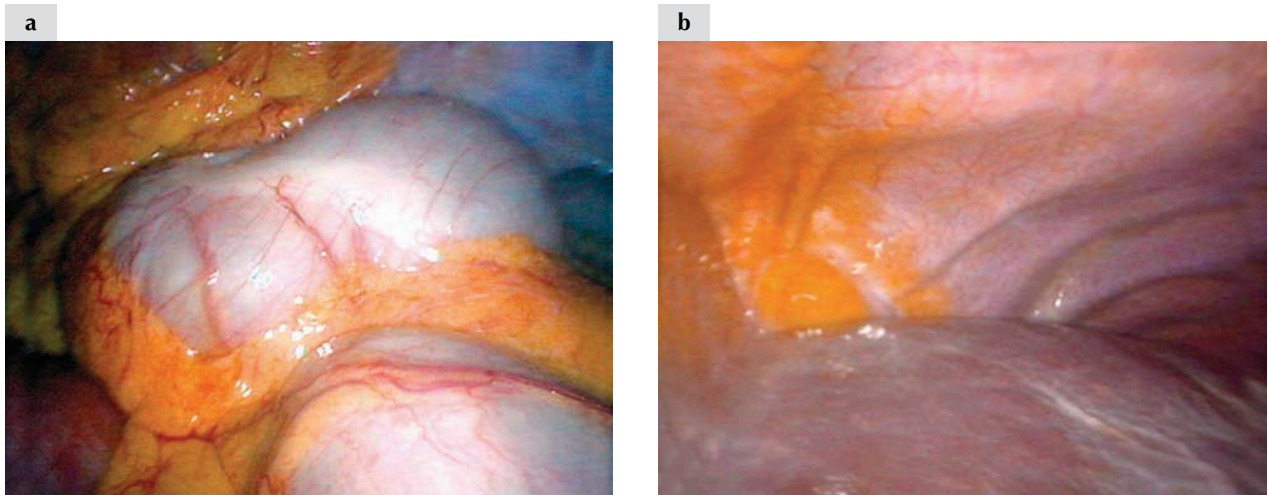

Figure 11.6. Survey of the abdomen.

Once the pelvic inspection is completed, the upper abdomen should be inspected for metastatic disease. This should be done systematically, usually starting from the cecum in the right lower quadrant and working up the paracolic gutter toward the hepatic flexure where the gallbladder can be inspected. Next, the transverse colon and omentum should be examined, followed by the descending colon, left paracolic gutter, and the sigmoid colon. The small bowel should also be inspected in its entirety. (a) The intestinal surfaces are examined closely. Both the right and left diaphragms and the liver surface should be scrutinized for evidence of disease. The laparoscopic view facilitates this portion of the exploration of the upper abdomen. (b) A magnified view of the left lobe of the liver and the left diaphragm. Angled and flexible laparoscopes may also be useful when surveying the abdomen.

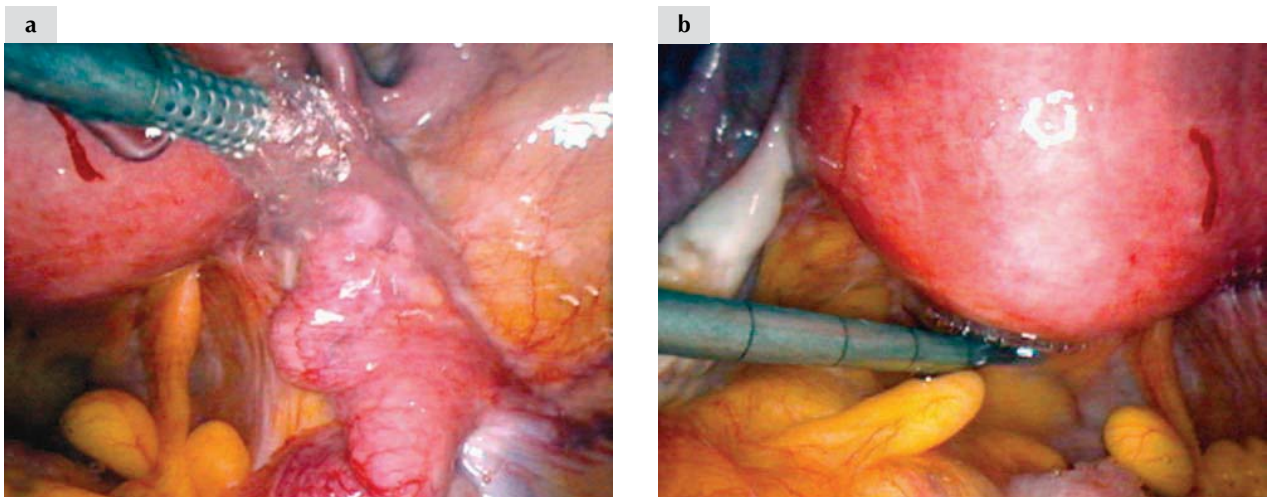

Figure 11.7. Peritoneal washings.

Prior to commencing any portion of the dissection, peritoneal cytology should be obtained. If peritoneal fluid is present, this can be aspirated. If there is no obvious peritoneal fluid, washings should be obtained by irrigating the abdomen and pelvis (a) and then aspirating the fluid (b). The fluid is aspirated from the most dependent portion of the pelvis in order to completely remove the irrigation and obtain a representative sample. Collection traps connected to the suction tubing can be used to accumulate the specimen while aspirating.

Paraaortic lymphadenectomy.



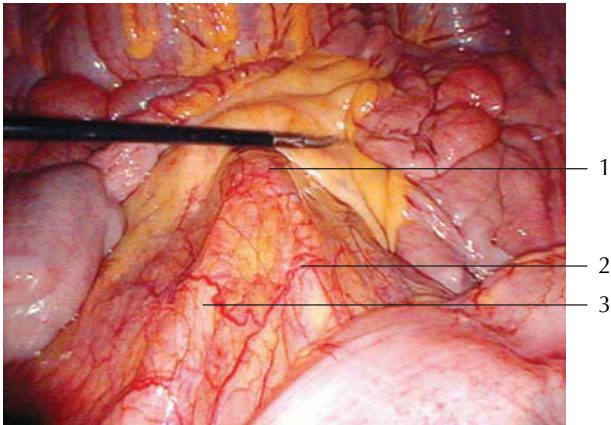

- 1 – Aortic bifurcation
- 2 – Left common iliac artery
- 3 – Right common iliac artery

Figure 11.8. Preparation of the paraaortic lymph node dissection.

We typically perform the paraaortic dissection before the pelvic dissection since this is the more challenging portion of the staging procedure. In preparation for the paraaortic lymph node dissection, the small bowel should be packed into the left upper quadrant to expose the aortic bifurcation. Meticulous packing of the bowel will facilitate the dissection.

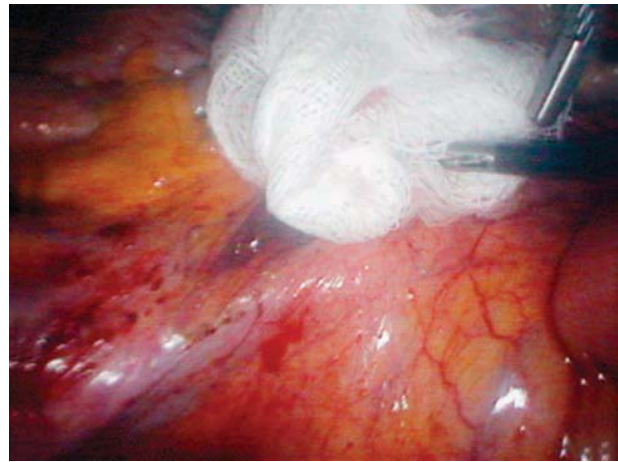

Figure 11.9. Insertion of a gauze sponge.

Prior to beginning the lymph node dissection, a radiopaque gauze sponge can be inserted into the abdominal cavity. Unfolding the gauze completely will permit it to be placed through a 10-mm trocar. It can be used to blot the operative field or to tamponade any bleeding in a similar fashion to that in which a laparotomy pad is used for open cases. It is important to keep track of these sponges, so that one does not inadvertently remain in the patient postoperatively.

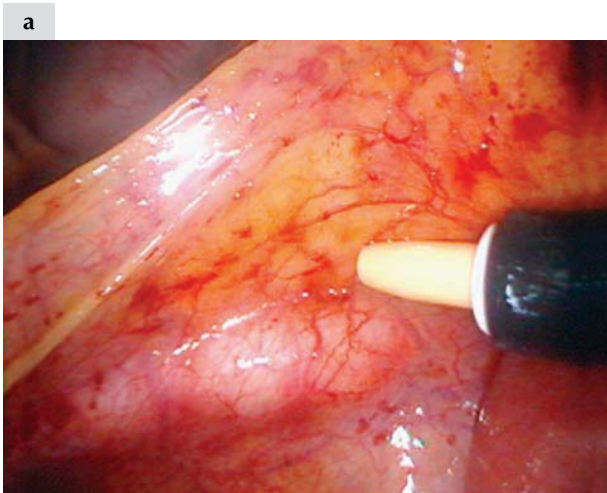

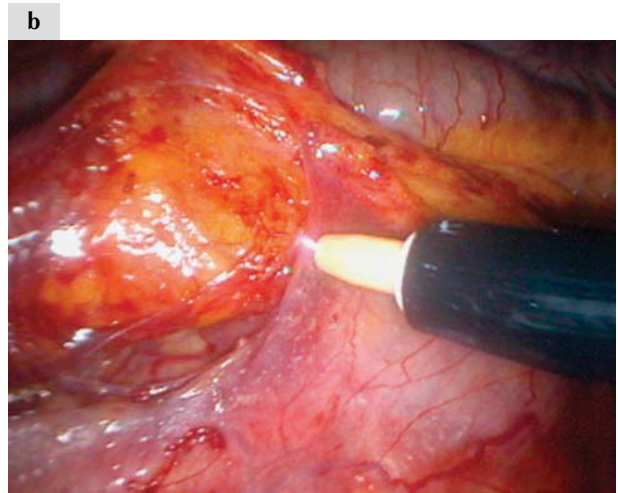

Figure 11.10. Opening the peritoneum.

The transperitoneal paraaortic lymph node dissection is begun by identifying the right common iliac artery.

(a) The peritoneum over the artery is tented up with a grasper and the peritoneum is incised with the argon-beam coagulator or similar instrument. (b) Once the peritoneum has been incised, the incision is extended cephalad from the right common iliac artery to the bifurcation of the aorta. The pneumoperitoneum may help with the dissection: as gas enters the retroperitoneal space, it helps elevate the posterior peritoneum off the underlying vessels.

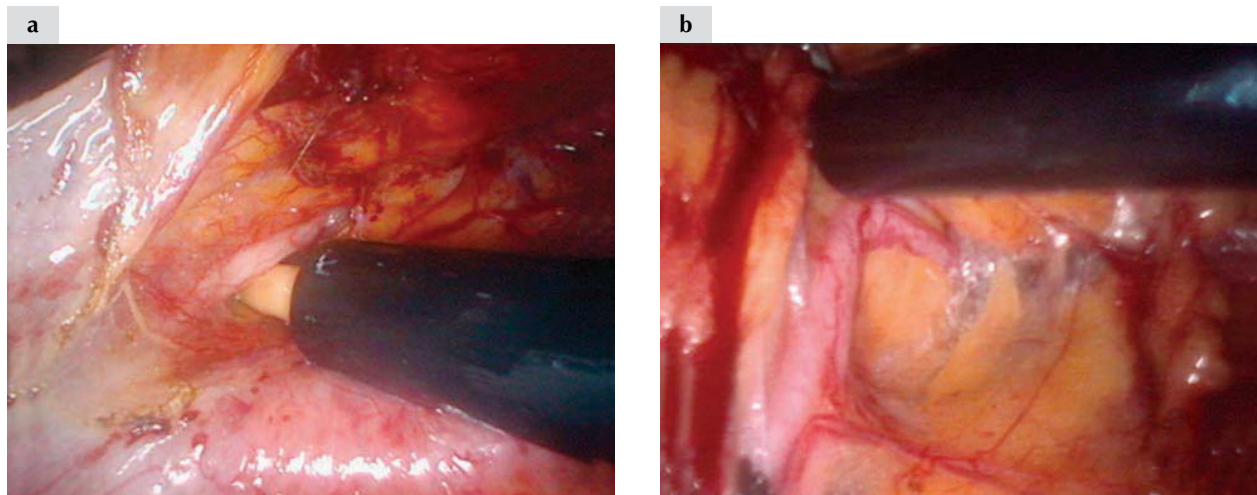

Figure 11.11. Identification of the right ureter.

Prior to beginning the right paraaortic dissection, the right ureter must be identified and retracted laterally. This entails elevating the posterior peritoneum while exploring with blunt dissection the retroperitoneal space lateral to the right common iliac artery. Once the ureter is identified (a) it can be elevated off the psoas muscle and moved out of the operative field (b).

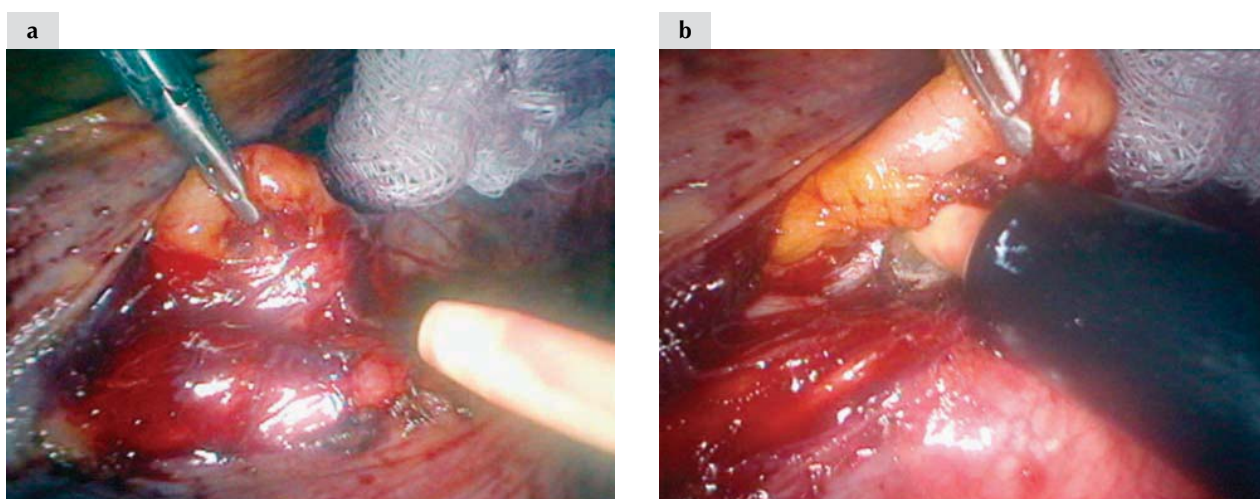

Figure 11.12. Removing the right paraaortic lymph nodes.

The nodal tissue overlying the vena cava is grasped and elevated. Using gentle blunt dissection this tissue is separated from the underlying vessel. The vena cava should be clearly identified before any attempt is made to remove the lymphatic tissue. Once the vena cava has been identified, the process of removing the overlying lymphatic tissue can begin. This region has many perforating vessels from the vena cava to the lymphatic tissue. These small vessels should be coagulated prior to removing the nodal package. The lymphatic tissue is elevated with a laparoscopic grasper (a), and pedicles are created with the argon-beam coagulator or other blunt-tipped instrument (b). The base of these nodal packets is then transected with cautery. The gauze placed previously into the peritoneum is used to pack the duodenum away from the area of dissection.

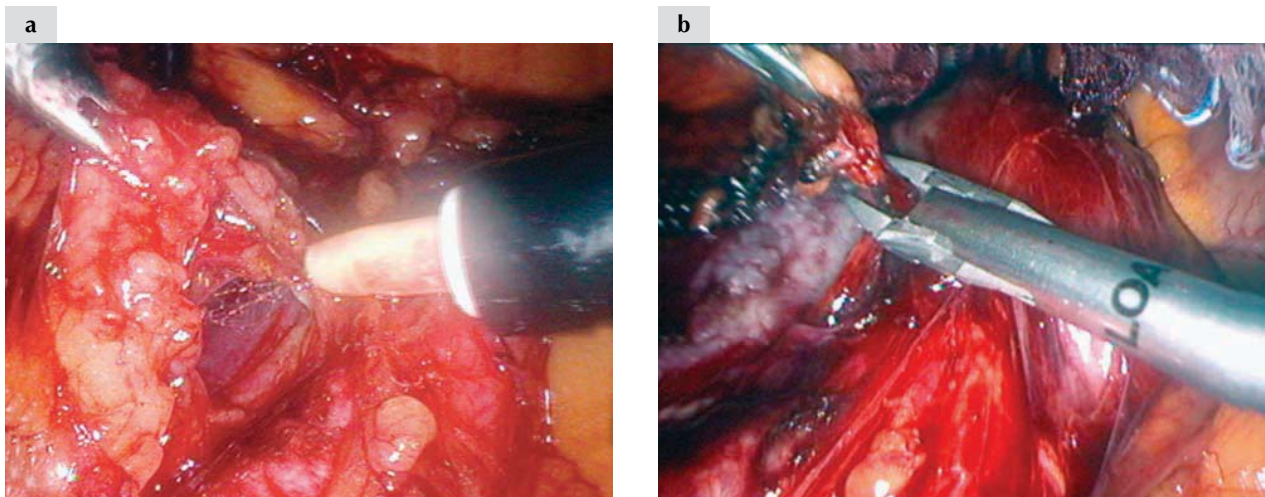

Figure 11.13. Identifying the 'fellow's vein'.

The precaval lymphatic package contains the 'fellow's vein'. Avulsing this vessel can lead to profuse bleeding that may be difficult to control laparoscopically. (a) As the nodal package is dissected from the vena cava, the surgeon must note the presence of this vein. (b) Once this vein is identified, it should be clipped or coagulated and cut.

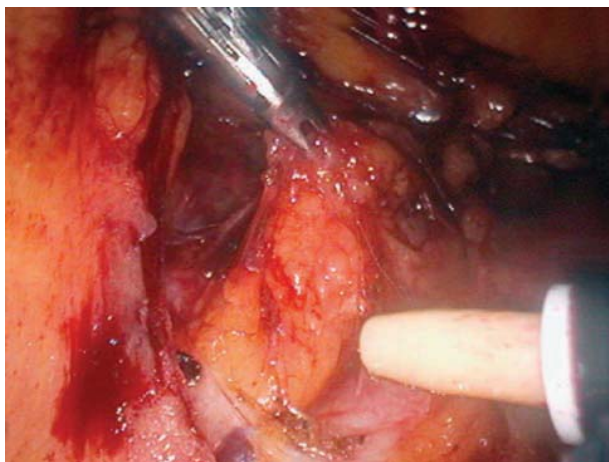

Figure 11.14. Removing the lateral caval nodes.

Lymph nodes lateral to the vena cava are removed in similar fashion. They are grasped and dissected off the vena cava using blunt dissection and coagulation with the ABC. Careful attention should be given to the location of the ureter and underlying lumbar veins.



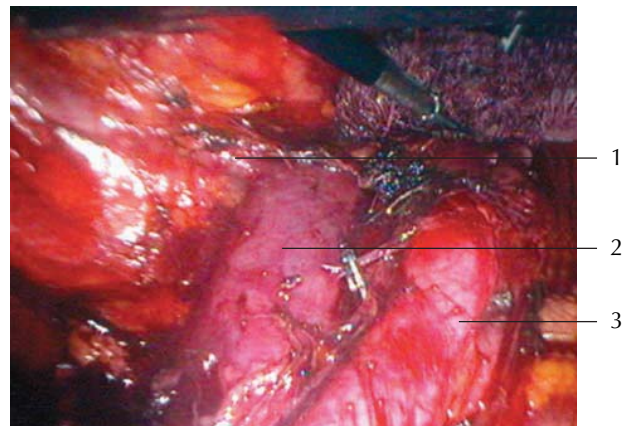

- 1 – Right ovarian vein
- 2 – Inferior vena cava
- 3 – Aorta

Figure 11.15. Identification of the right ovarian vein.

The precaval and lateral caval lymph nodes are removed to the level of the right ovarian vein. This is important given the drainage pattern of the right ovary. The lymphatic tissue typically runs in the same direction as venous drainage. The insertion of the ovarian veins is the prime landing zone for nodal metastases. If the dissection is not carried up to this level, important sites of metastatic disease may be overlooked.

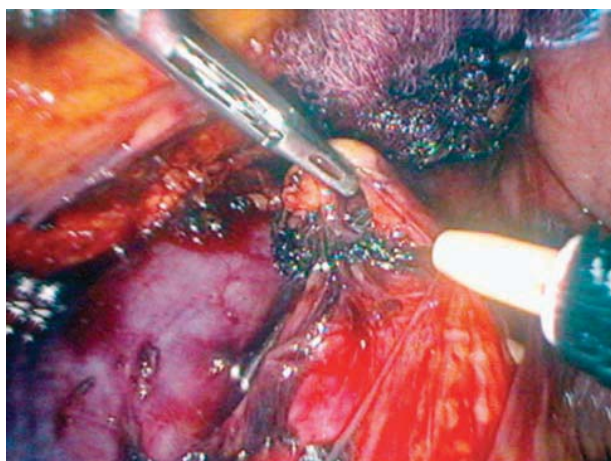

Figure 11.16. Removing interaortocaval lymph nodes. The interaortocaval lymph nodes are removed in similar fashion. They are grasped and elevated off the aorta. The aorta is visualized, and the nodes are removed using a combination of blunt dissection and coagulation. The surgeon must be aware of the lumbar vessels and right renal artery which lie deep to the lymphatic tissue and may be difficult to visualize.

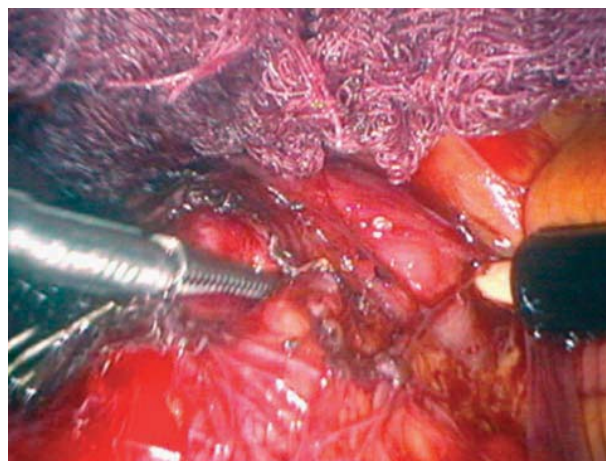

Figure 11.17. Beginning the left paraaortic dissection. The left-sided dissection can be more challenging. This is in part due to the presence of the inferior mesenteric artery. Prior to beginning, it is helpful to assure that the posterior parietal peritoneum is well incised to allow for added mobility when retracting the sigmoid laterally. The left ureter should initially be identified in similar fashion by elevating all structures off the left psoas muscle. After identifying the ureter, it can be retracted laterally away from the nodal tissue.

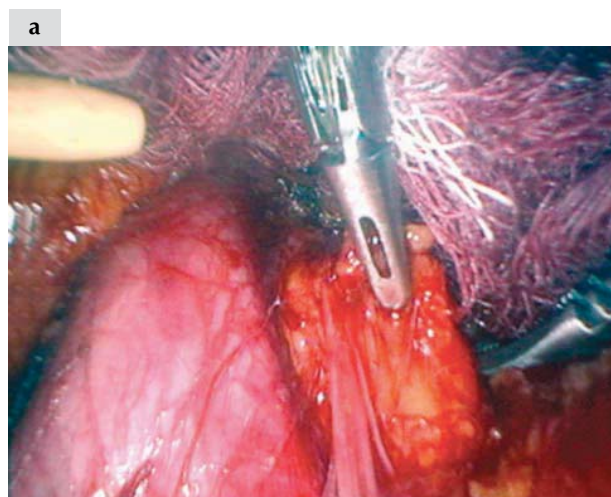

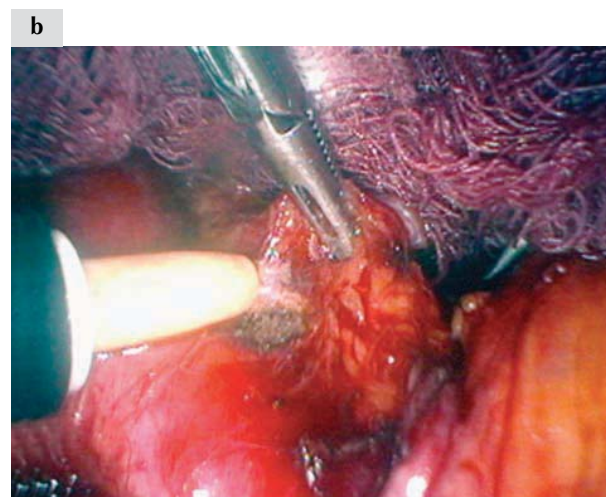

Figure 11.18. Removing the left paraaortic lymph nodes.

After retracting the ureter laterally, dissection of the left paraaortic nodes can be undertaken. (a) The nodal packages are elevated with laparoscopic grasping forceps as described previously. (b) The argon-beam coagulator or other coagulating device can be used to create pedicles that can then be detached from the aorta.



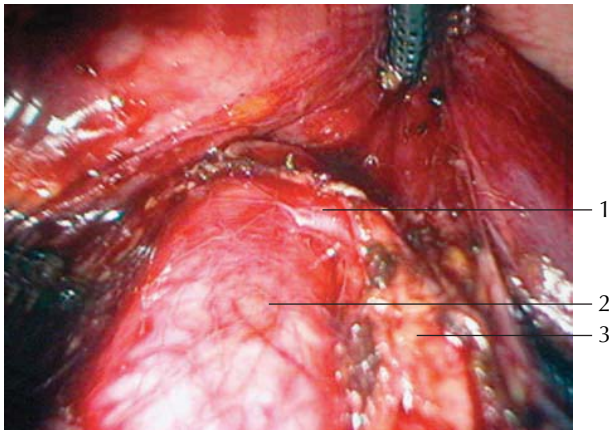

- 1 – Inferior mesenteric artery
- 2 – Aorta
- 3 – Lymph nodes surrounding the IMA

Figure 11.19. Superior aspect of the dissection.

The lymph nodes should be removed to the level of the inferior mesenteric artery (IMA) for cases of endometrial cancer. The IMA is usually surrounded by lymphatic tissue and should be cleared to unmistakably identify the IMA in order to avoid injuring this vessel, and to ensure that the dissection is carried high enough. In cases of ovarian cancer, the upper limit of the dissection is the left renal vein.



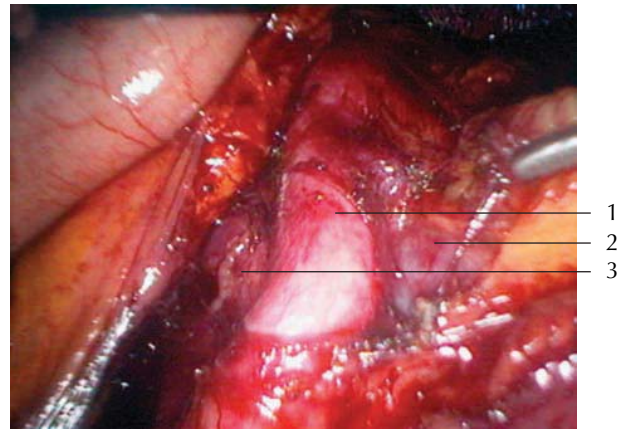

- 1 – Right common iliac artery
- 2 – Left common iliac vein
- 3 – Right common iliac vein

Figure 11.20. Removing the subaortic lymph nodes.

The subaortic lymph nodes can be removed using a similar technique. This nodal package overlies the left common iliac vein. There may be some vascular connections to the nodal package and, thus, this area must be approached with caution. The lymph nodes should be fully freed from the vein to prevent tearing during nodal removal. The dissection should be performed carefully so that the underlying vascular structure is not punctured or lacerated. Not being aware of this anatomic relationship can result in serious injury to the left common iliac vein, resulting in potential life-threatening hemorrhage.

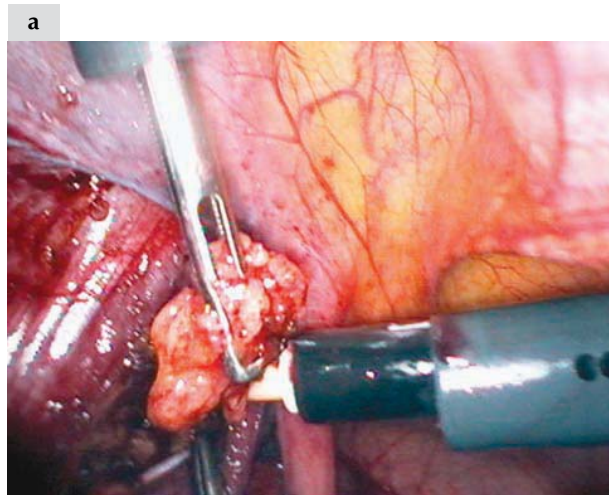

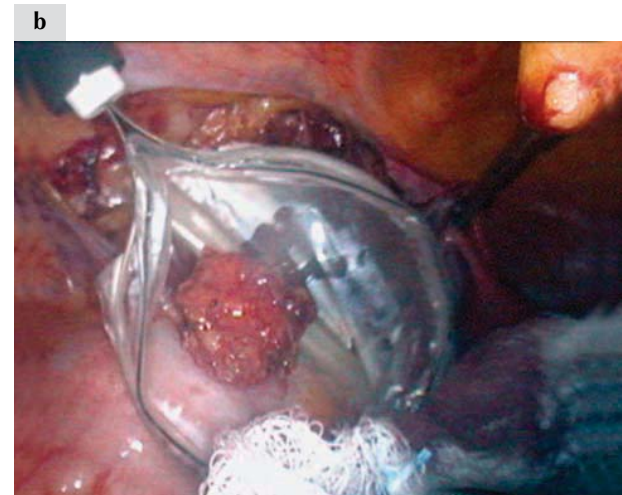

Figure 11.21. Removing the specimens.

(a) The harvested lymph nodes may be removed directly through the trocar using a strong, reliable grasper. (b) Larger lymph node packets, or those suspicious for metastatic disease, may be removed in an endoscopic bag. The bag can be removed through a large-diameter trocar (10 or 12 mm) or, if a hysterectomy is to be performed as part of the staging procedure, placed into the pouch of Douglas and removed at the time of vaginal colpotomy.



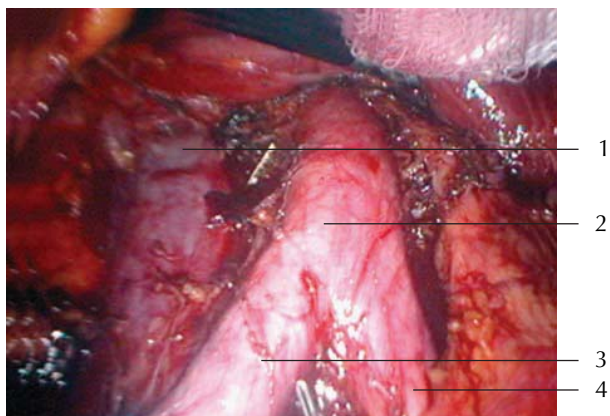

- 1 – Inferior vena cava
- 2 – Aorta
- 3 – Right common iliac artery
- 4 – Left common iliac artery

Figure 11.22. Completed inframesenteric dissection.

This image illustrates the completed paraaortic dissection to the level of the inferior mesenteric artery (IMA). Note that left paraaortic lymph nodes will be found between the IMA and the aorta, as well as lateral to the IMA.

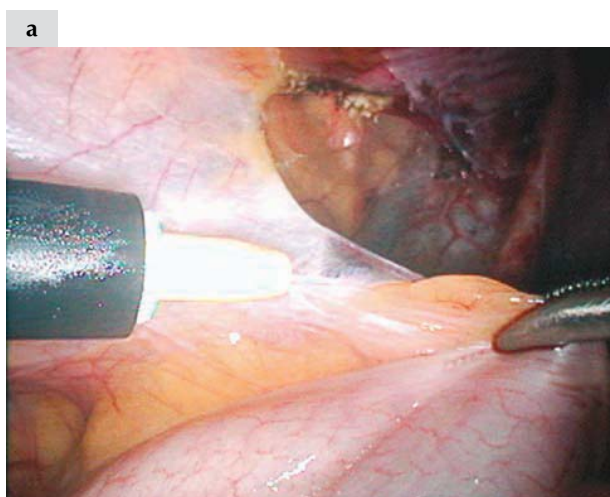

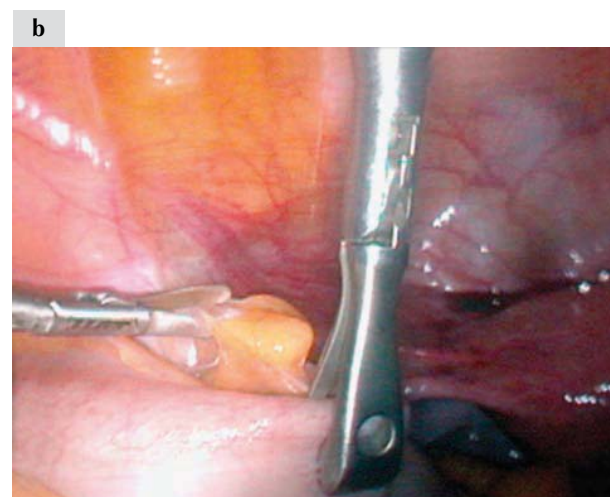

Figure 11.23. Freeing the sigmoid adhesions.

It is helpful to leave any sigmoid adhesions intact for the paraaortic lymph node dissection, since this will help keep the sigmoid out of the operative field. However, to perform the pelvic dissection, the sigmoid colon often needs to be mobilized to completely expose the left pelvic sidewall. The argon-beam coagulator can be used to lyse any filmy attachments (a). Countertraction should be applied using atraumatic forceps on the sigmoid. When lysing adhesions closer to the intestinal wall, it is often safer to employ sharp dissection with scissors (b).

Pelvic lymphadenectomy



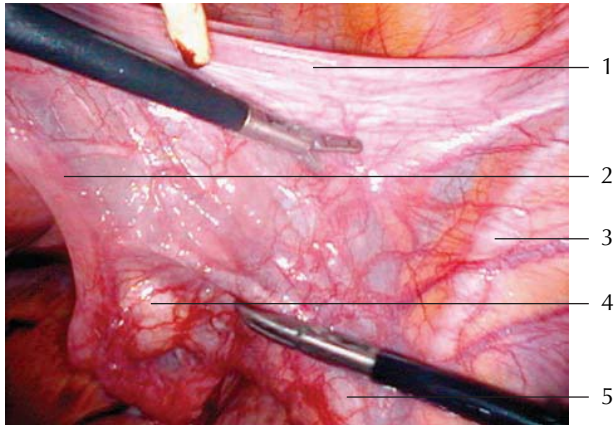

- 1 – Right round ligament
- 2 – Right fallopian tube
- 3 – Right external iliac artery
- 4 – Right ovary
- 5 – Right infundibulopelvic ligament

Figure 11.24. Beginning the pelvic lymph node dissection.

The dissection for the laparoscopic staging procedure begins with the pelvic lymph node dissection. We perform these staging procedures with the argon-beam coagulator; however, other forms of energy (bipolar, monopolar, and ultrasonic) can be used. The pelvic lymph node dissection begins by identifying the round ligament. This is grasped with a forceps to tent the posterior leaf of the broad ligament. A uterine manipulator may also be used to retract the uterus and create tension on the broad ligament.



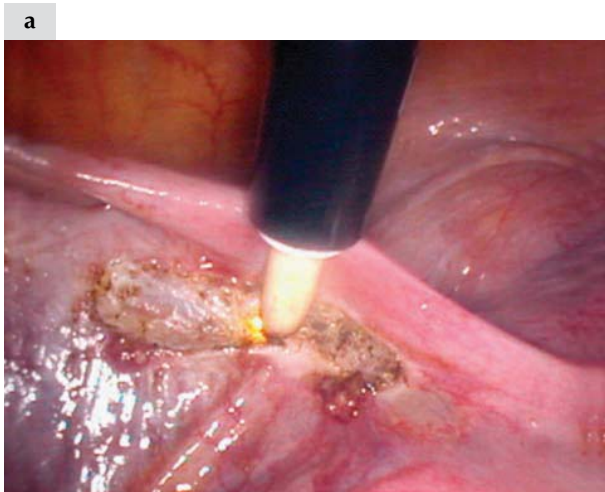

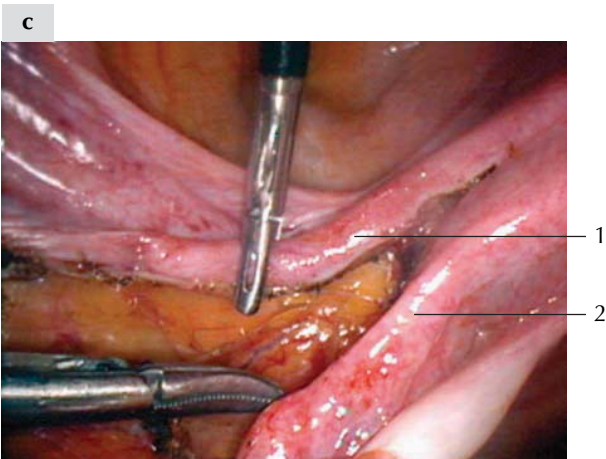

- 1 – Left round ligament
- 2 – Left fallopian tube



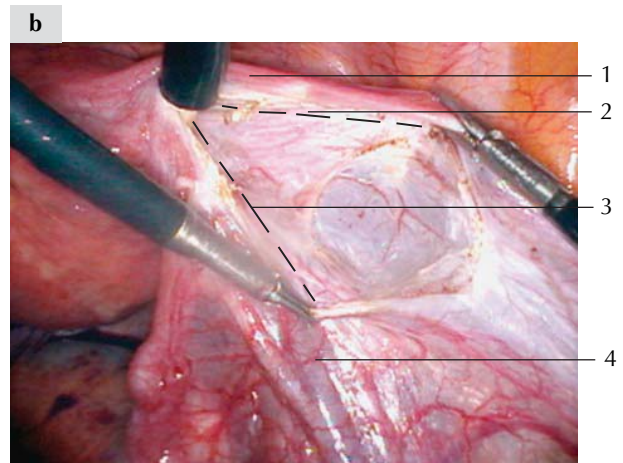

- 1 – Right round ligament
- 2 – Broken line indicating first incision parallel to round ligament
- 3 – Broken line indicating second incision parallel to infundibulopelvic ligament
- 4 – Right infundibulopelvic ligament

Figure 11.25. Opening the posterior leaf of the broad ligament.

(a) Making an incision parallel to the round ligament opens the posterior leaf of the broad ligament. This incision is started laterally and continued medially towards the uterus. (b) A second incision is made parallel to the infundibulopelvic ligament. This two-incision technique provides ample access to the retroperitoneum. (c) When complete, all intervening peritoneum has been dissected from between the round ligament and the infundibulopelvic ligament.

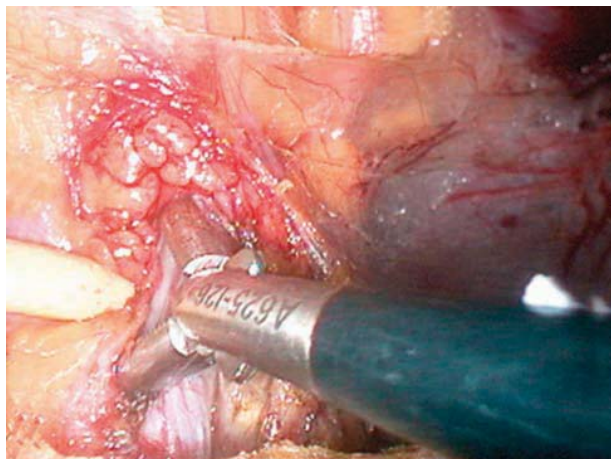

Figure 11.26. Identifying the external iliac artery.

Prior to removing the lymphatic tissue, the external iliac artery should be clearly identified. This can be done with gentle blunt dissection using atraumatic forceps or the tip of the argon-beam coagulator. Identifying normal anatomic structures should be performed first to minimize any vascular complications during pelvic or paraaortic lymph node dissections.

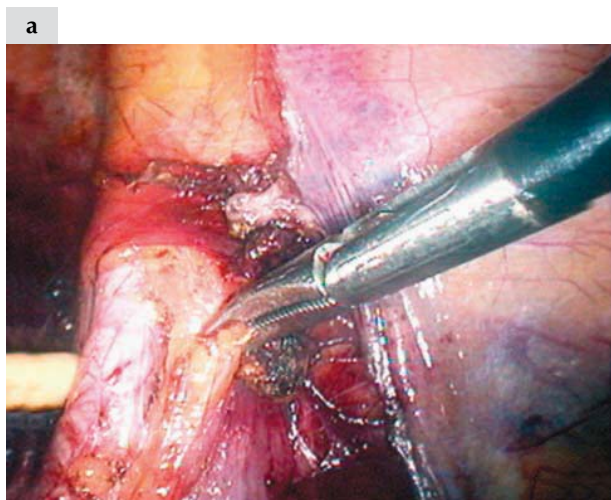

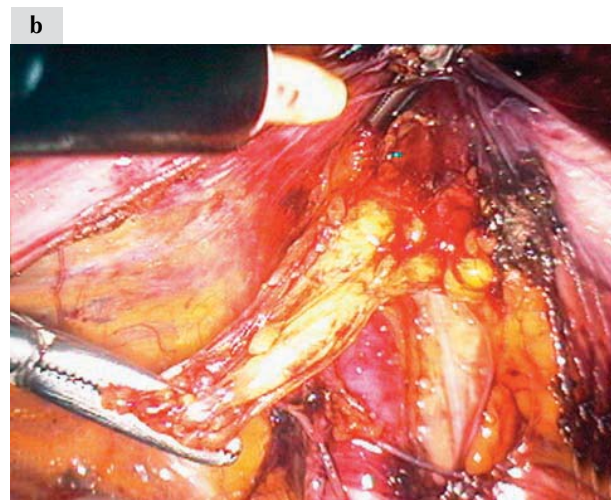

Figure 11.27. Dissecting the external iliac lymph nodes.

The lymphatic tissue can be dissected off the underlying vessels by grasping the tissue and placing it under tension. The argon-beam coagulator is used as a dissector to bluntly free the lymphatic tissue and apply coagulation when hemostasis is required. The lymphatic tissue may be retracted laterally (a) or medially (b) to provide the best orientation for lymph node removal. This will be dependent upon the location of the lymphatic tissue, as well as the orientation of the instruments.

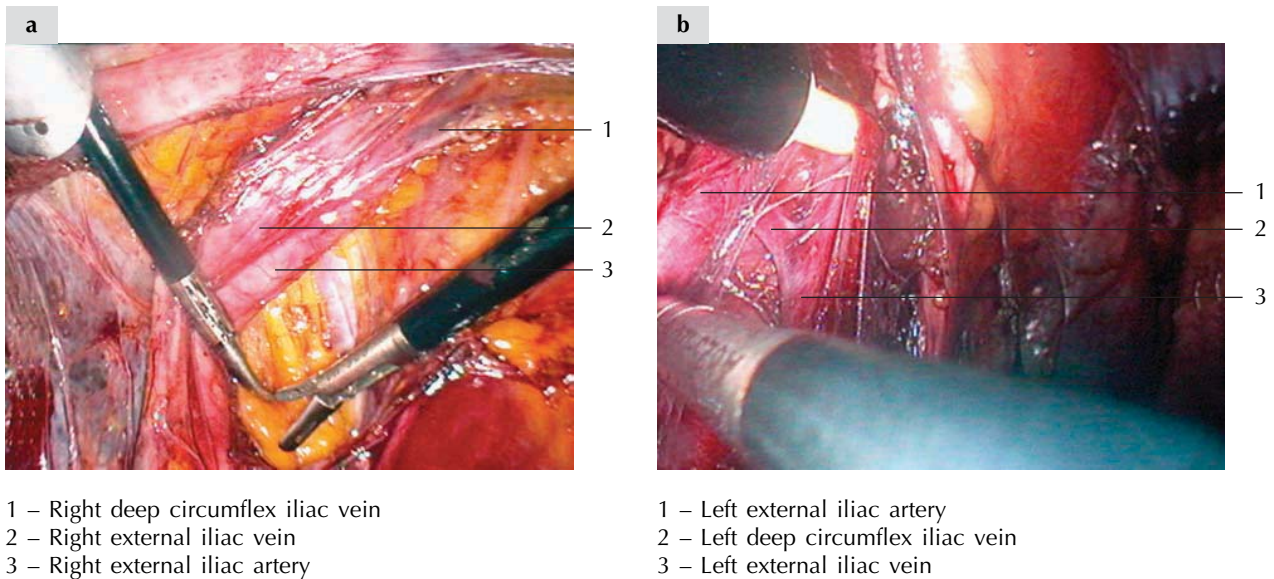

Figure 11.28. Distal limit of the external iliac dissection.

The distal extent of the external iliac dissection is the deep circumflex iliac vein. Normally, the deep circumflex iliac vein passes over the external iliac artery (**a**), but in certain cases the vein may pass beneath the artery (**b**). Removal of the nodal tissue surrounding the external iliac vessels should proceed with caution in this region as injury to this vessel may be difficult to control.

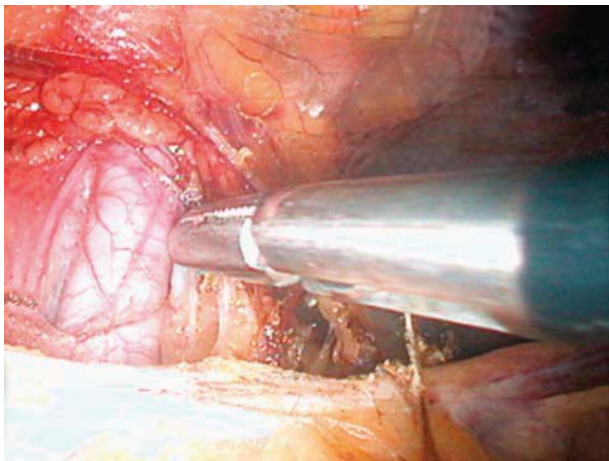

Figure 11.29. Identifying the external iliac vein.

After the nodal tissue from the external iliac artery has been removed, the external iliac vein should be identified. Once again, this can be done with careful blunt dissection using atraumatic forceps or the tip of the argon-beam coagulator. This image illustrates the identification of the left external iliac vein.

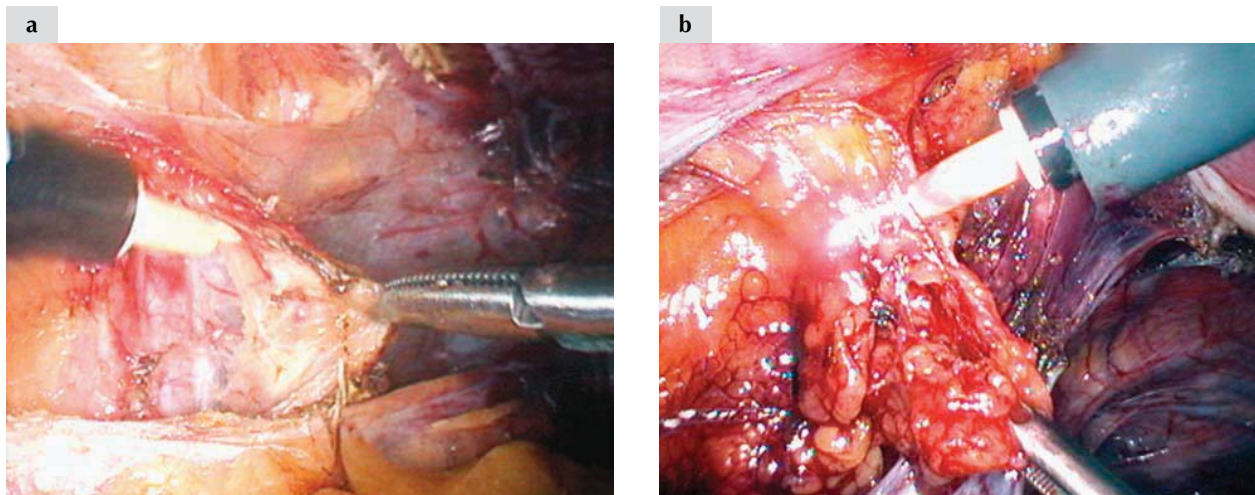

Figure 11.30. Removing nodal tissue from the external iliac vein.

After identifying the external iliac vein, the surrounding nodal tissue can be grasped and dissected free using the argon-beam coagulator (a). Since the wall of the vein is pliable, it can easily be damaged if one is not careful during the dissection. Additionally, carbon dioxide gas that has been used to insufflate the peritoneum often compresses the vein. Care should be taken when using any form of energy around the delicate vascular structures (b).

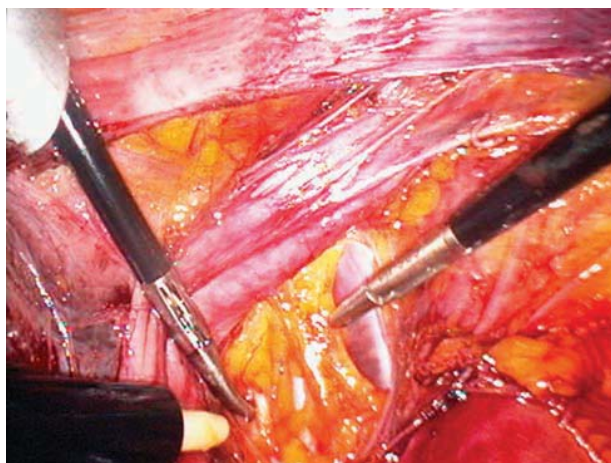

Figure 11.31. Exposing the obturator space – lateral approach.

After the external iliac vessels have been cleaned of the surrounding lymphatic tissue, they can be retracted medially to expose the obturator space. This must be done carefully, so as not to disrupt any accessory vessels that may lie in the obturator space. If the external vessels have been thoroughly cleaned from the bifurcation of the common iliac vessels down to the deep circumflex iliac vein, they will have sufficient mobility to provide adequate access to the obturator space.



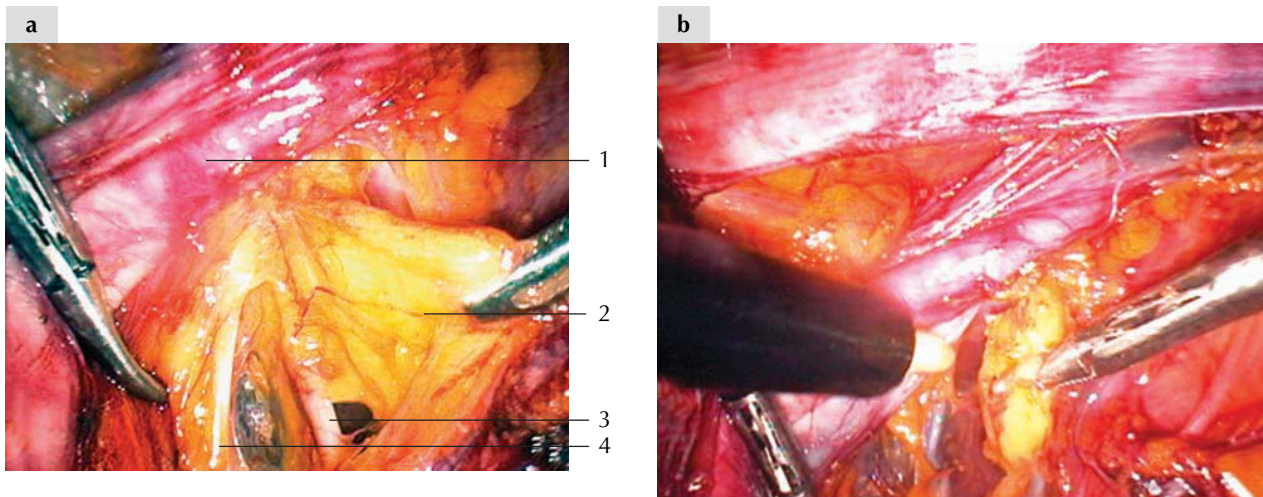

- 1 – Right external iliac artery
- 2 – Right obturator lymph nodes
- 3 – Right obturator nerve
- 4 – Right superior vesical artery

Figure 11.32. Identifying the obturator nerve.

After exposing the obturator space, the obturator nerve must be identified before attempting to remove any lymphatic tissue. The lymphatic tissue can first be freed from the obturator internus muscle. Afterwards, gentle blunt dissection of the lymphatic tissue will reveal the obturator nerve. Once this vital structure has been identified, the lymphatic tissue can be grasped and elevated away from the obturator nerve (a). The argon-beam coagulator can now be used to safely free the nodal package from its attachments (b).



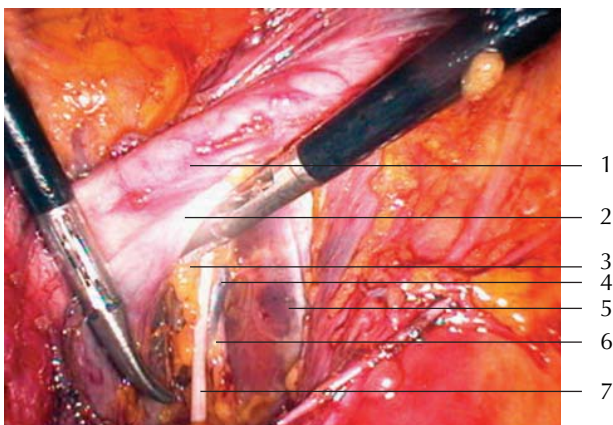

- 1 – Right external iliac artery
- 2 – Right external iliac vein
- 3 – Remaining obturator lymph nodes
- 4 – Right obturator vein
- 5 – Right obturator internus muscle
- 6 – Right obturator artery
- 7 – Right obturator nerve

Figure 11.33. Final dissection of the obturator space.

This is the lateral view after the lymphatic tissue has been removed from the obturator space. The obturator nerve and obturator internus muscle are visualized. The obturator artery and vein lie below the obturator nerve, so caution must be used when dissecting in this region.

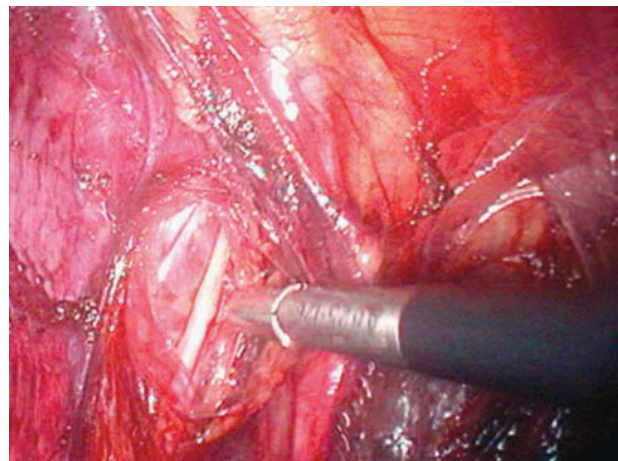

Figure 11.34. Medial approach to the obturator nodes.

Depending on the pelvic anatomy, a medial approach to removing the obturator nodes may be technically easier. This is done by compressing the iliac vessels against the psoas muscle and gently dissecting under the external iliac vein to identify the obturator nerve. If the nerve is difficult to identify by one approach (medial or lateral), the alternative approach may prove more fruitful.



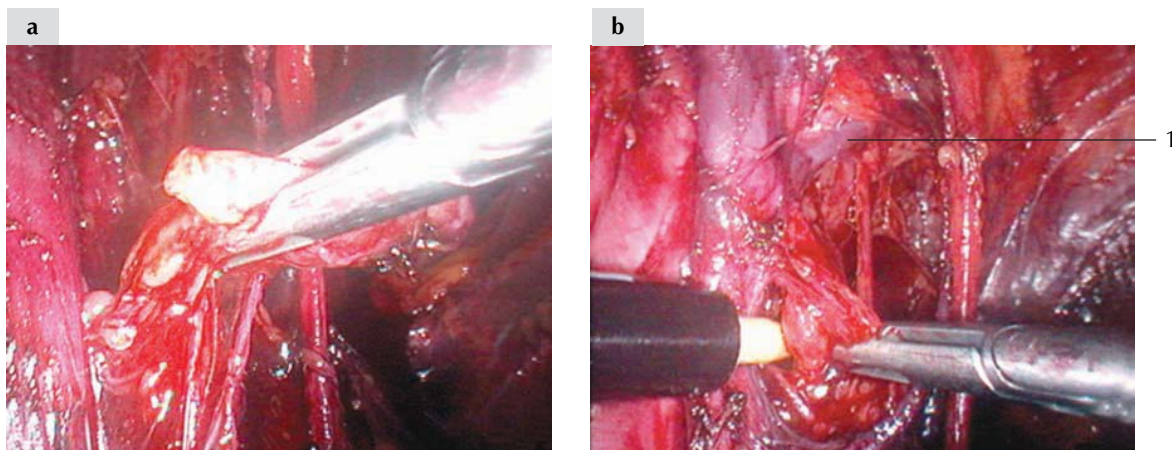

1 – Accessory obturator vein

Figure 11.35. Removing the obturator nodes by a medial approach.

(a) The lymph nodes above the obturator nerve and below the external iliac vein can be grasped and dissected using a combination of blunt dissection and coagulation. (b) This should be done carefully since the presence of an accessory obturator vein, also known as the anastomotic pelvic vein, may not be initially apparent.



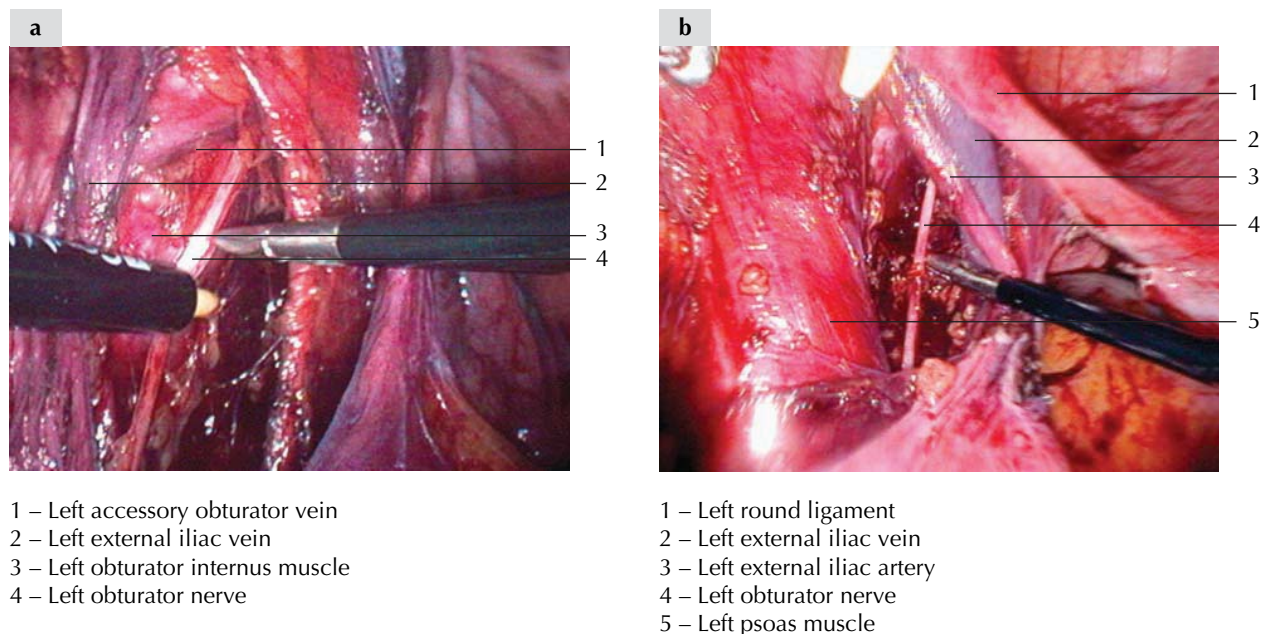

1 – Left accessory obturator vein
2 – Left external iliac vein
3 – Left obturator internus muscle
4 – Left obturator nerve

1 – Left round ligament
2 – Left external iliac vein
3 – Left external iliac artery
4 – Left obturator nerve
5 – Left psoas muscle



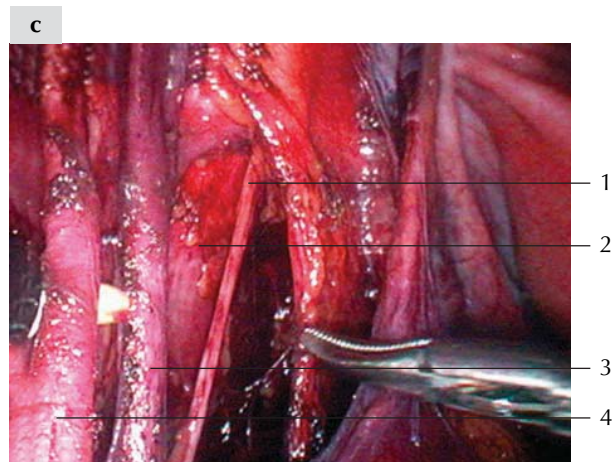

1 – Left obturator nerve
2 – Left obturator internus
3 – Left external iliac vein
4 – Left external iliac artery

Figure 11.36. Completed pelvic lymphadenectomy.

Once the pelvic lymphadenectomy is complete, no further lymph node tissue is visible. (a) The medial view of the obturator space dissection shows that all the nodal tissue has been removed and the normal anatomic structures remain. (b) From the lateral approach, many of the same structures are visible; however, the most lateral aspect of the deep pelvic sidewall is not seen. (c) A view showing the external iliac dissection, as well as the obturator space dissection, demonstrates that after completely removing all lymphatic tissue, the external iliac artery and vein are completely separated from one another.

Laparoscopic omentectomy

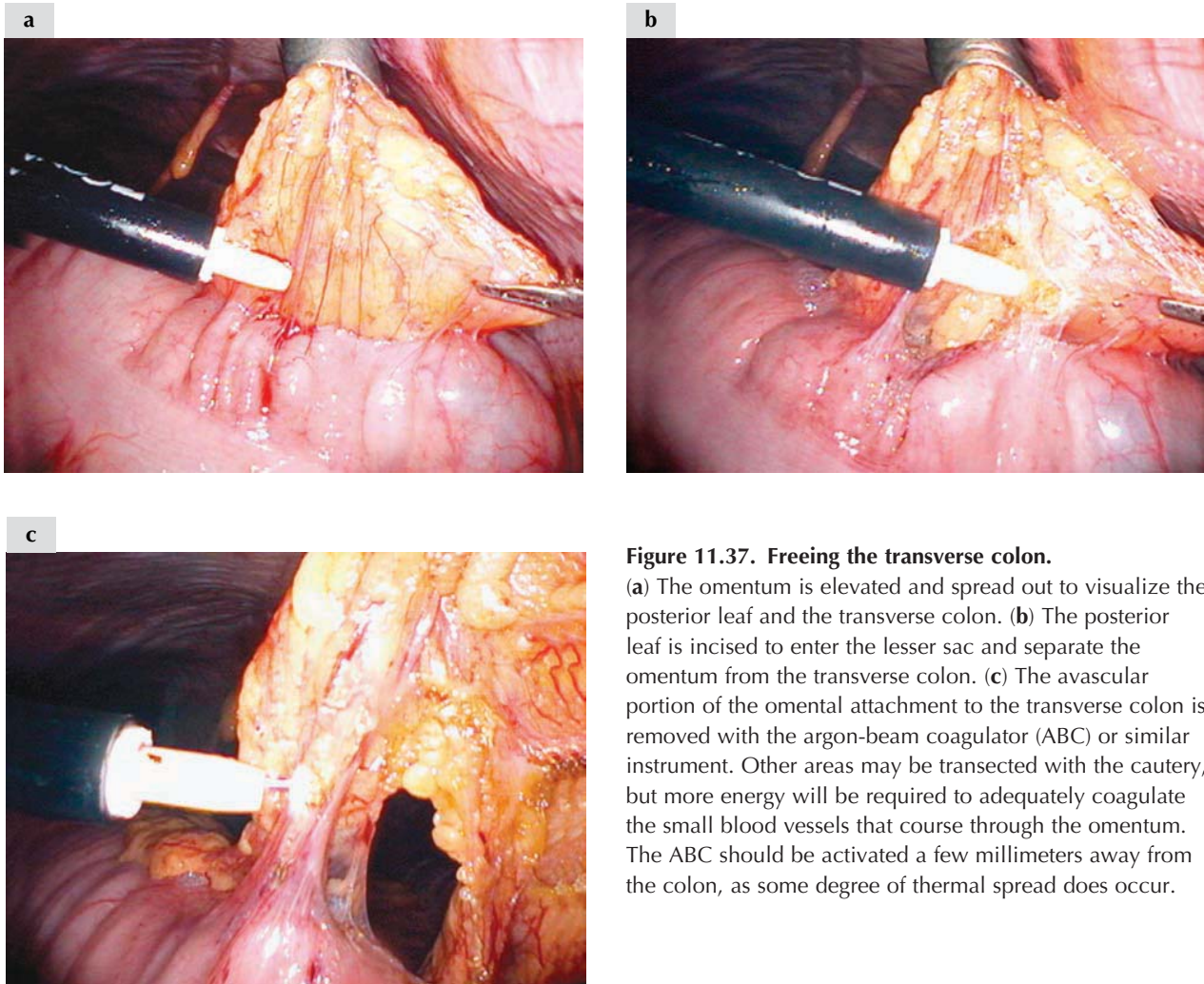

Figure 11.37. Freeing the transverse colon.

(a) The omentum is elevated and spread out to visualize the posterior leaf and the transverse colon. (b) The posterior leaf is incised to enter the lesser sac and separate the omentum from the transverse colon. (c) The avascular portion of the omental attachment to the transverse colon is removed with the argon-beam coagulator (ABC) or similar instrument. Other areas may be transected with the cautery, but more energy will be required to adequately coagulate the small blood vessels that course through the omentum. The ABC should be activated a few millimeters away from the colon, as some degree of thermal spread does occur.

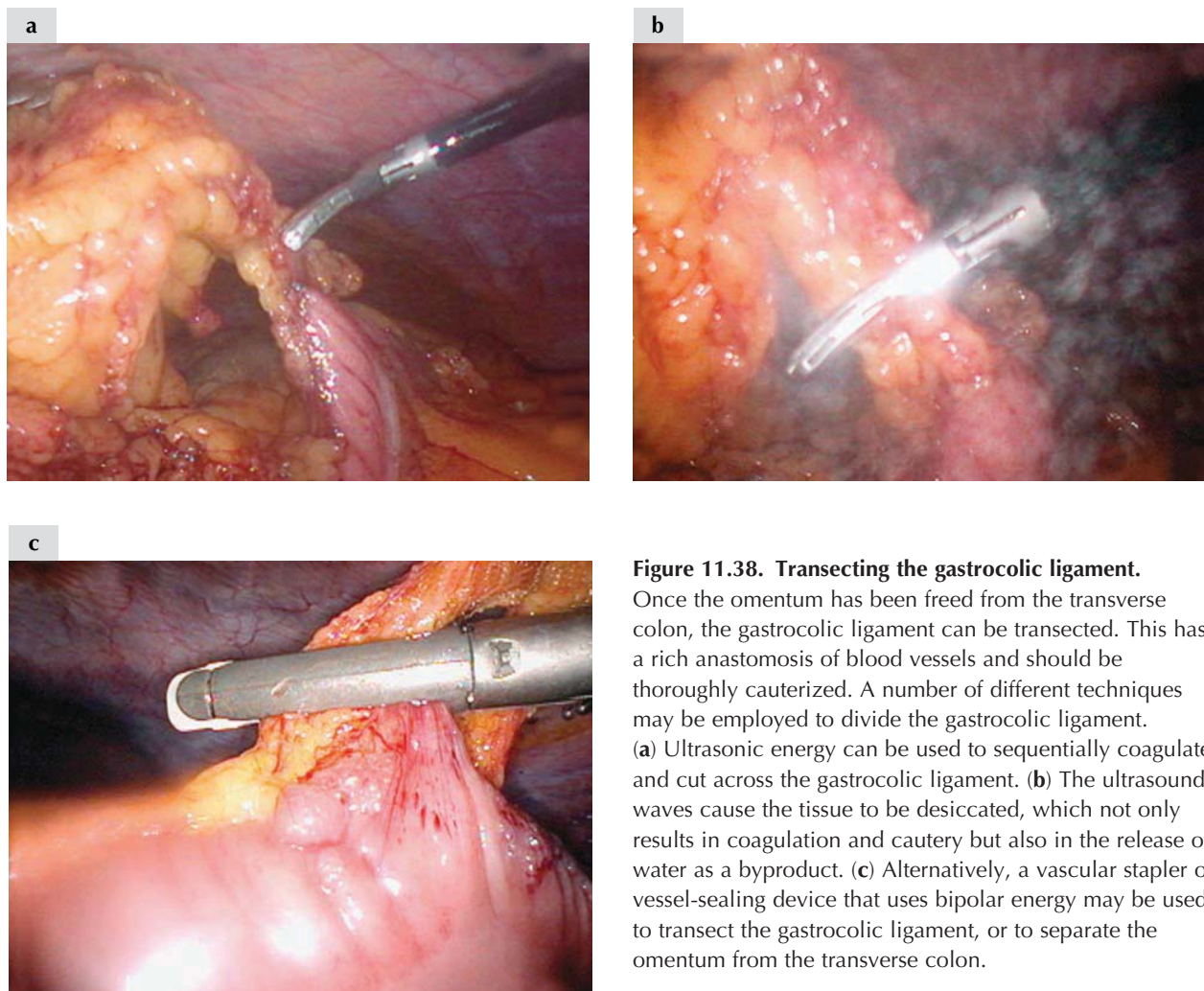

Figure 11.38. Transecting the gastrocolic ligament.

Once the omentum has been freed from the transverse colon, the gastrocolic ligament can be transected. This has a rich anastomosis of blood vessels and should be thoroughly cauterized. A number of different techniques may be employed to divide the gastrocolic ligament.

(a) Ultrasonic energy can be used to sequentially coagulate and cut across the gastrocolic ligament. (b) The ultrasound waves cause the tissue to be desiccated, which not only results in coagulation and cautery but also in the release of water as a byproduct. (c) Alternatively, a vascular stapler or vessel-sealing device that uses bipolar energy may be used to transect the gastrocolic ligament, or to separate the omentum from the transverse colon.

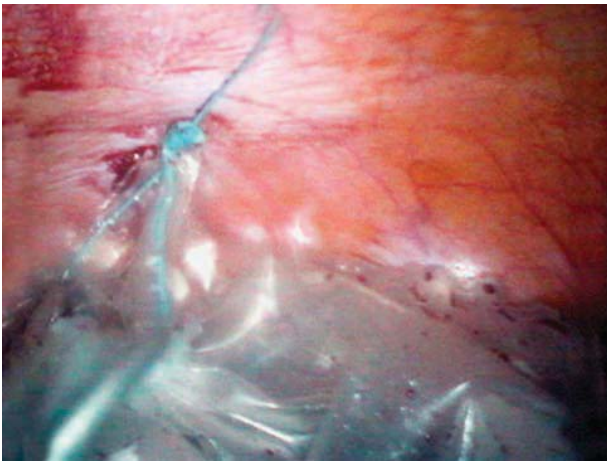

Figure 11.39. Specimen removal.

Once freed, the omentum can be placed into an endoscopic bag for removal. A very large omentum may need to be divided into parts to be removed, or a larger bag may need to be used. If a vaginal hysterectomy is to be performed as part of the staging procedure, the bag can be placed into the posterior cul-de-sac and removed at the time of vaginal colpotomy. Otherwise, one of the abdominal trocar sites should be extended slightly to remove the bag through the abdomen. The omentum is never removed by itself, to prevent potential tumor contamination that may occur if it is brought through the abdominal wall without a bag.

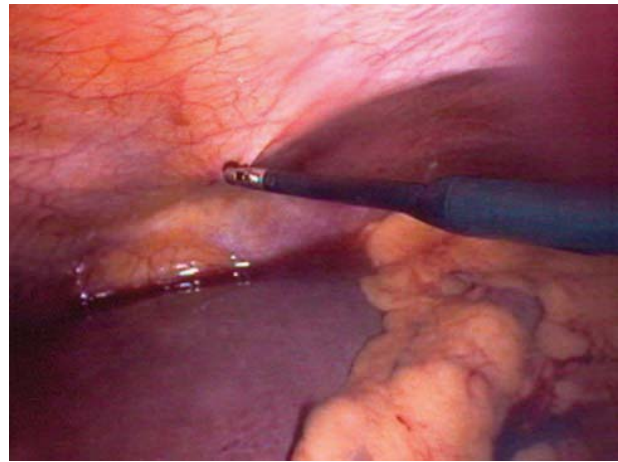

Figure 11.40. Peritoneal biopsies.

Random peritoneal biopsies are obtained using biopsy forceps. Both diaphragms, the paracolic gutters, the pelvic sidewalls, the posterior cul-de-sac, and the bladder peritoneum are routinely sampled. If any suspicious nodules are found, these should be sampled or resected as well.

Laparoscopic portion of the hysterectomy



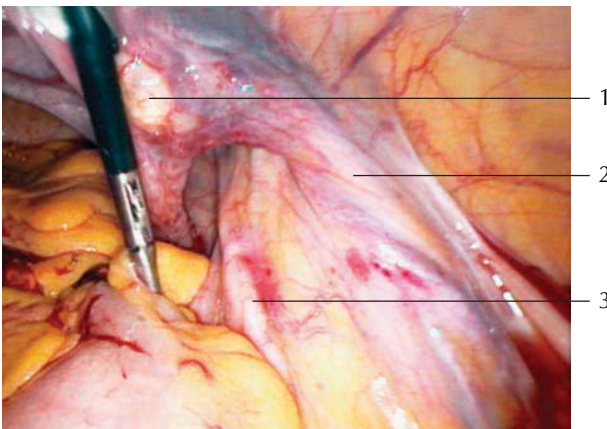

- 1 – Right ovary
- 2 – Right infundibulopelvic ligament
- 3 – Right ureter

Figure 11.41. Identification of the ureter.

Prior to beginning the hysterectomy and bilateral salpingo-oophorectomy, it is important to visualize the course of the ureter. This can often be done transperitoneally by observing the ureter at the pelvic brim, where it crosses over the common iliac artery near its bifurcation, and tracing it down into the pelvis.

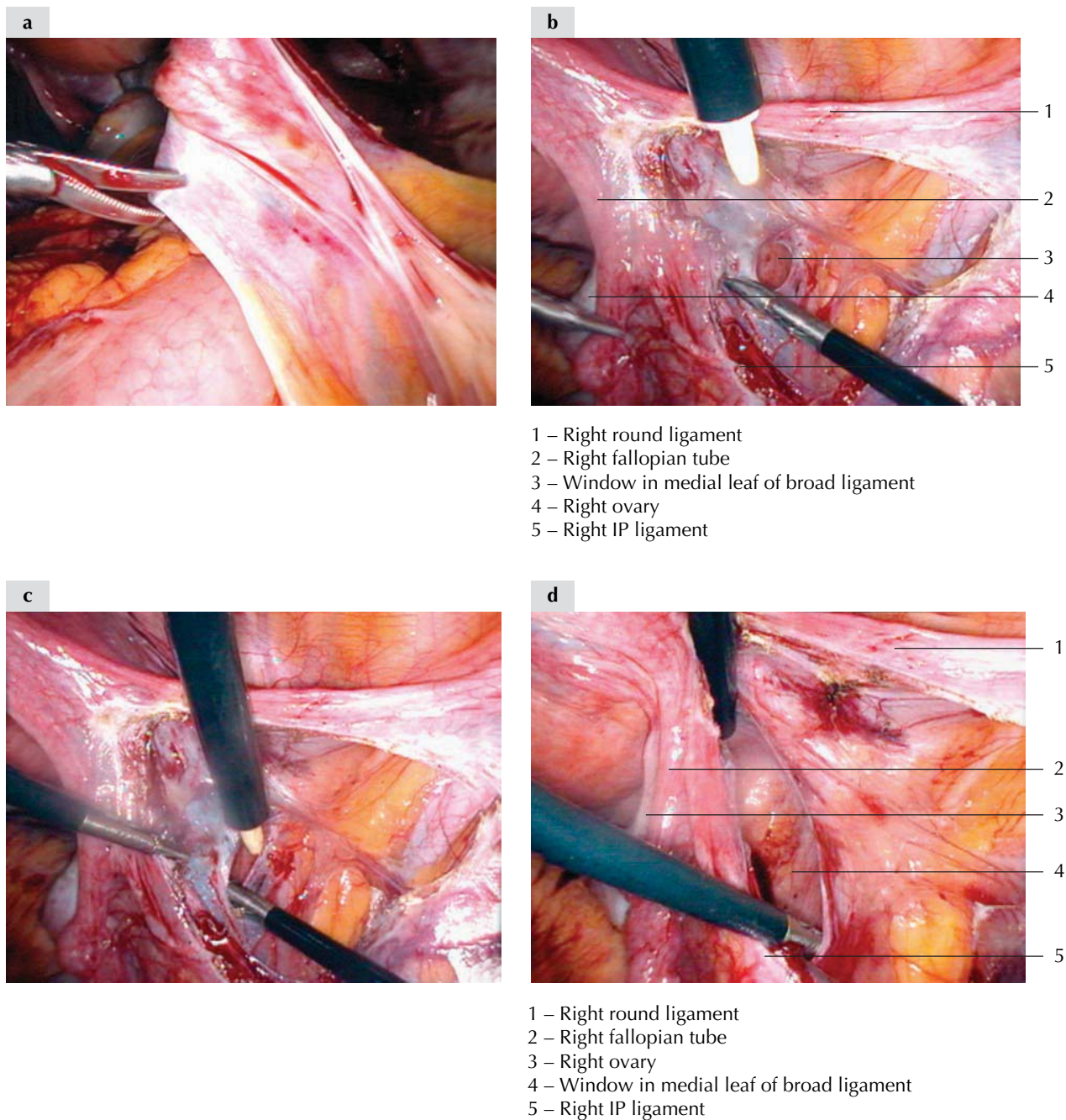

Figure 11.42. Isolating the infundibulopelvic ligament.

Since the broad ligament has been previously opened from the pelvic lymph node dissection, the infundibulopelvic (IP) ligament can be easily isolated. Once the location of the ureter has been noted, a window is made in the medial leaf of the peritoneum with a grasper, a scissors, or the argon-beam coagulator (**a,b**). Creating countertraction with two instruments can easily extend this opening to adequately isolate the IP ligament (**c,d**).



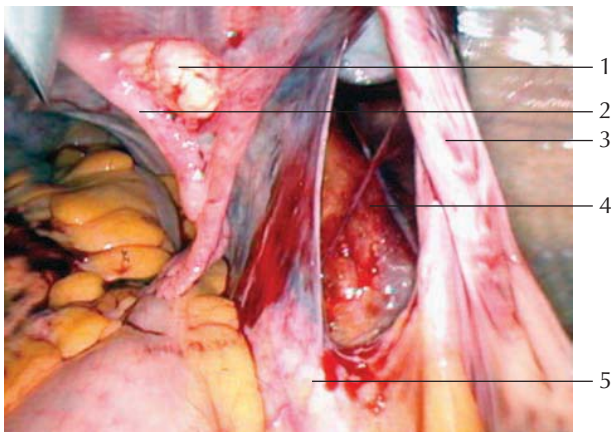

- 1 – Right ovary
- 2 – Right fallopian tube
- 3 – Right infundibulopelvic ligament
- 4 – Window in medial leaf of broad ligament
- 5 – Right ureter

Figure 11.43. Rechecking the position of the ureter.

After creating the window in the medial leaf of the broad ligament, the ureter is separated from the infundibulopelvic (IP) ligament. This should prevent it from being accidentally grasped when transecting the IP ligament. The image illustrates the IP ligament after it has been isolated from the ureter.

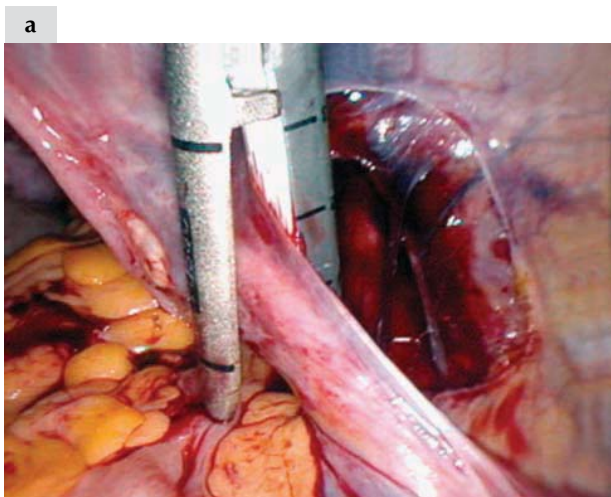

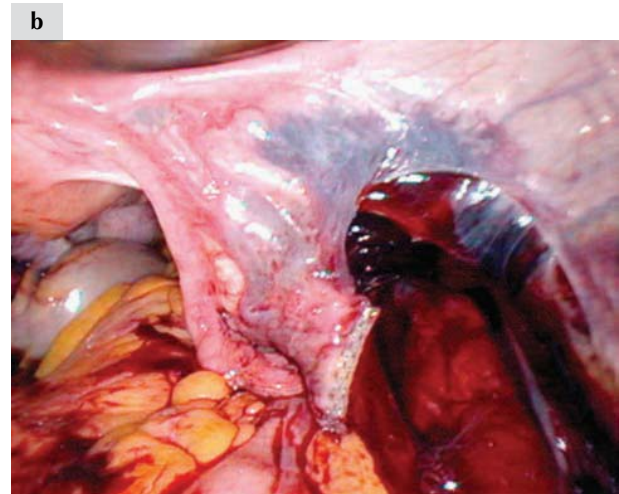

Figure 11.44. Transecting the infundibulopelvic ligament.

Once the infundibulopelvic (IP) ligament has been isolated from the ureter and surrounding structures, it can be safely transected. This can be accomplished with a stapling device (a), bipolar electrocautery (Kleppinger forceps, LigaSure, etc.), or endoscopic sutures. The tips of both jaws of the stapler should be visualized to assure the ureter is not inadvertently included in the jaws. The entire ligament should be within the cut lines on the stapler to prevent bleeding when the tissue is released (b). It is also imperative that no ovarian tissue is captured in the stapling device, as this can leave an ovarian remnant.

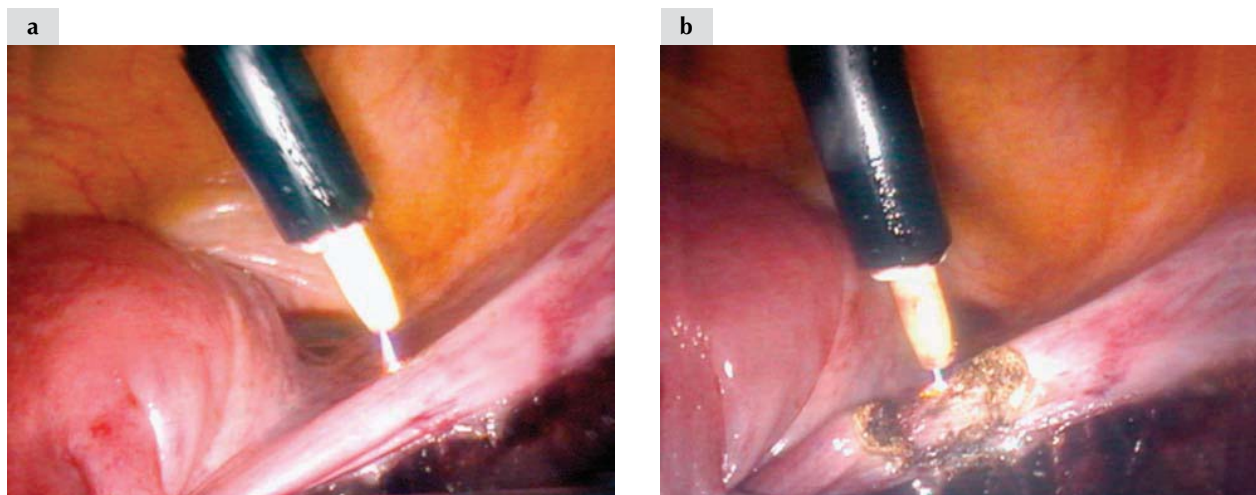

Figure 11.45a,b. Transecting the round ligament.

The development of a bladder flap begins with transecting the round ligament. The round ligament is placed on tension, and the argon-beam coagulator or similar device is used to divide the ligament. If the ligament is transected without sufficient cautery, bleeding may occur from Samson's artery, which runs just beneath the round ligament proper.

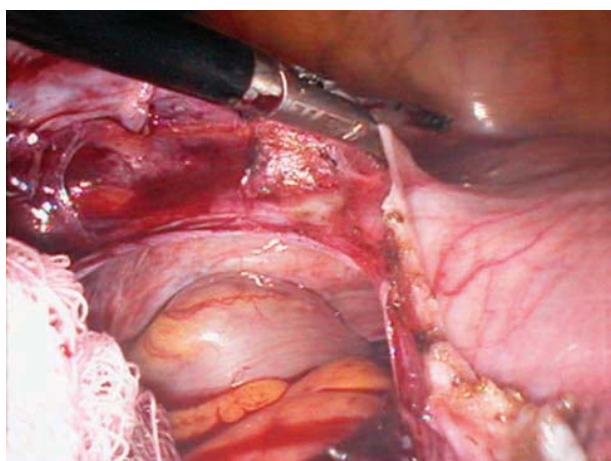

Figure 11.46. Creating the bladder flap.

The division of the round ligament provides access to the lateral border of the vesicouterine peritoneum. Using sharp dissection, the vesicouterine peritoneum can be incised to begin mobilizing the bladder.

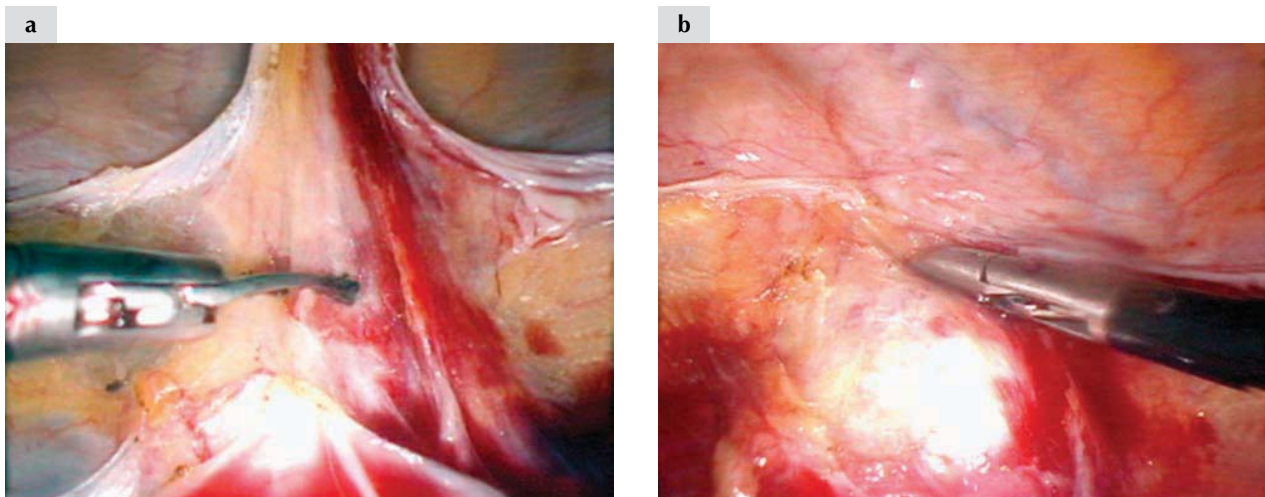

Figure 11.47. Mobilization of the bladder.

(a) The free edge of the bladder flap is elevated and the bladder is dissected from the underlying cervix using sharp dissection. Once the peritoneum has been transected, additional mobilization can be achieved by pushing the perivesical tissue caudad. (b) When the bladder has been fully mobilized off of the cervix the anterior intraperitoneal portion of the vagina will appear white and fibrous. This concludes the laparoscopic portion of the hysterectomy.

Vaginal portion of the hysterectomy

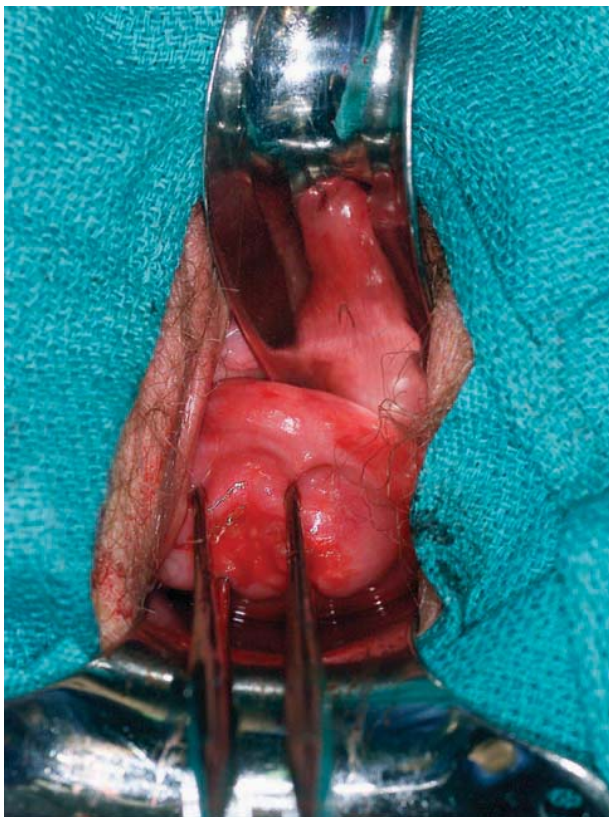

Figure 11.48. Beginning the vaginal hysterectomy.

The vaginal portion of the procedure begins by inserting retractors into the vagina to expose the cervix. Typically, a weighted speculum is placed posteriorly and a Sims' retractor or right-angled retractor is placed anteriorly. The cervix is grasped with two single-toothed tenacula or similar instruments.



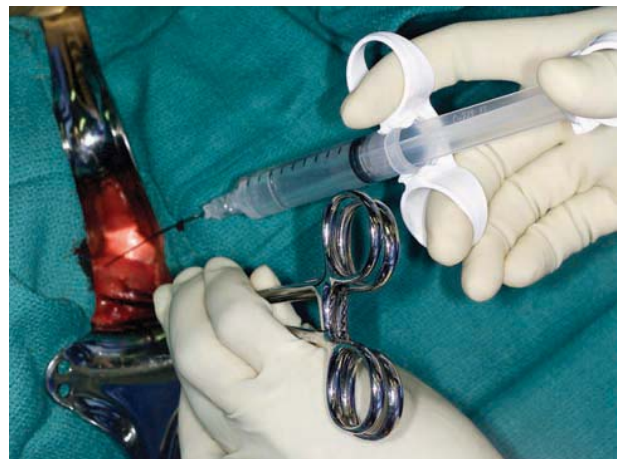

Figure 11.49. Injecting the cervix.

The cervix is circumferentially injected at the cervico-vaginal junction with saline or a dilute solution of vasopressin (1 unit/ml). The vasopressin helps minimize bleeding when the vaginal cuff is incised, and both solutions help to separate the planes of dissection.

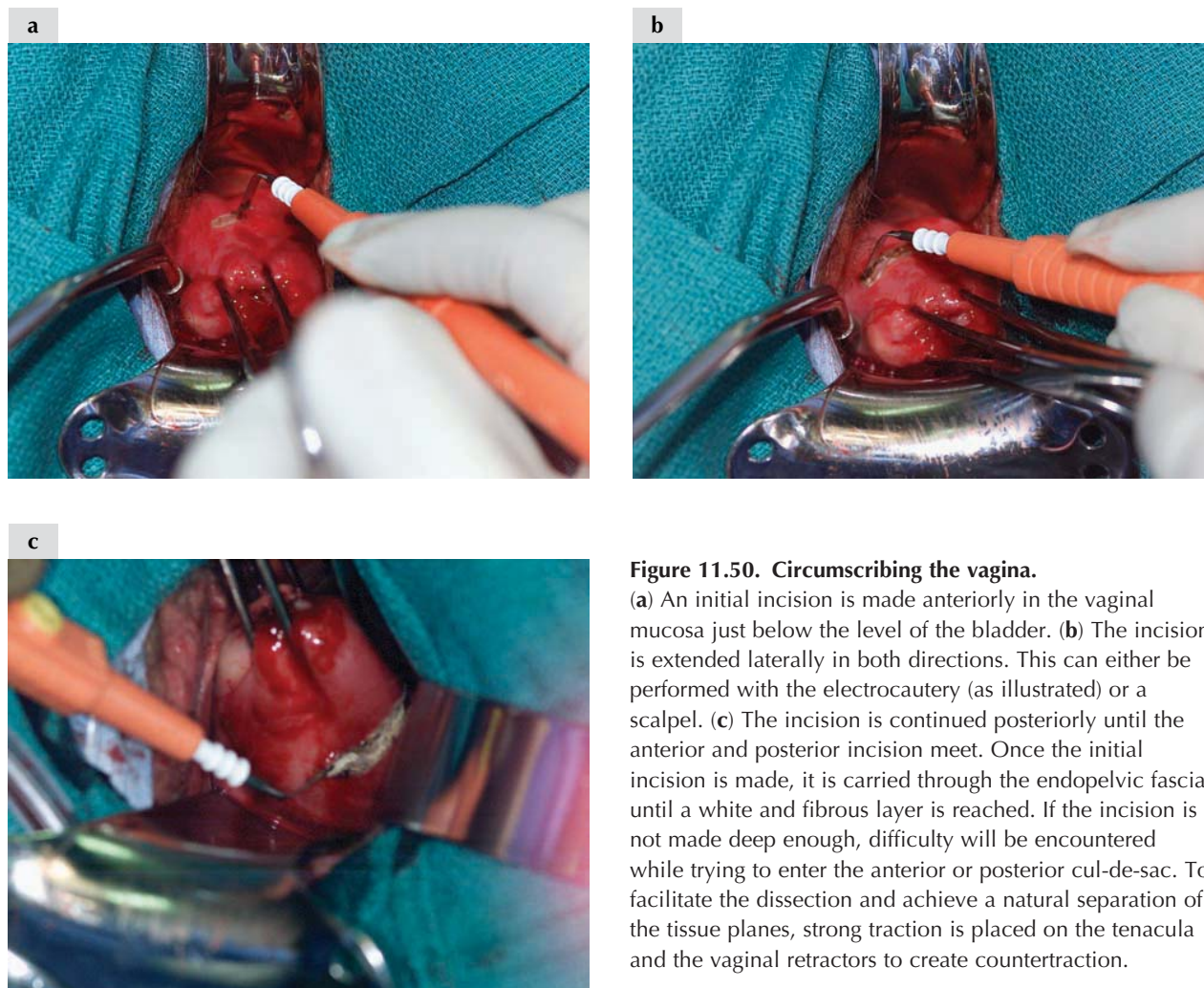

Figure 11.50. Circumscribing the vagina.

(a) An initial incision is made anteriorly in the vaginal mucosa just below the level of the bladder. (b) The incision is extended laterally in both directions. This can either be performed with the electrocautery (as illustrated) or a scalpel. (c) The incision is continued posteriorly until the anterior and posterior incision meet. Once the initial incision is made, it is carried through the endopelvic fascia until a white and fibrous layer is reached. If the incision is not made deep enough, difficulty will be encountered while trying to enter the anterior or posterior cul-de-sac. To facilitate the dissection and achieve a natural separation of the tissue planes, strong traction is placed on the tenacula and the vaginal retractors to create countertraction.

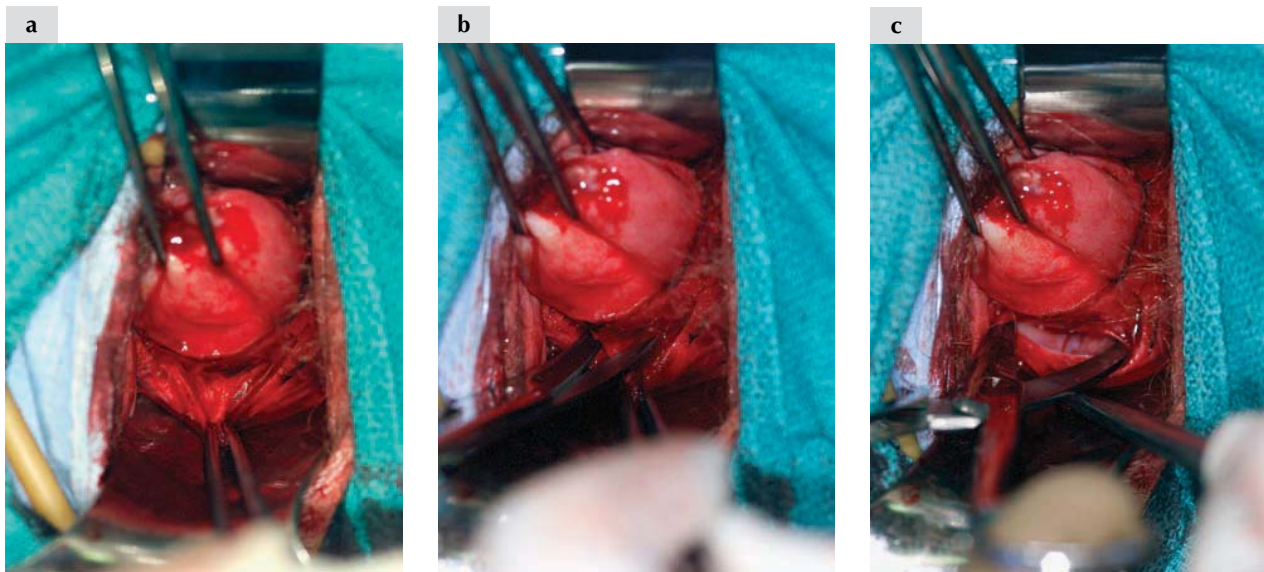

Figure 11.51. Posterior colpotomy.

(a) The cervix is pulled upward and the posterior vaginal mucosa is retracted inferiorly with forceps or the vaginal retractors. This allows the posterior peritoneum to be visualized and grasped. (b) The posterior cul-de-sac is entered by incising the posterior peritoneum with the Mayo scissors. One broad cut with the scissors should be made to facilitate entry on the first attempt. If small cuts are made with the scissors, entry may not be achieved and the tissue planes will be disrupted, making further dissection more difficult. (c) Once the pouch of Douglas has been entered, the incision is enlarged bluntly with the Mayo scissors. The posterior peritoneum is tagged with a suture and the weighted speculum is replaced with a Steiner retractor (long-weighted speculum). This helps to keep the rectum out of the operative field during this portion of the procedure.

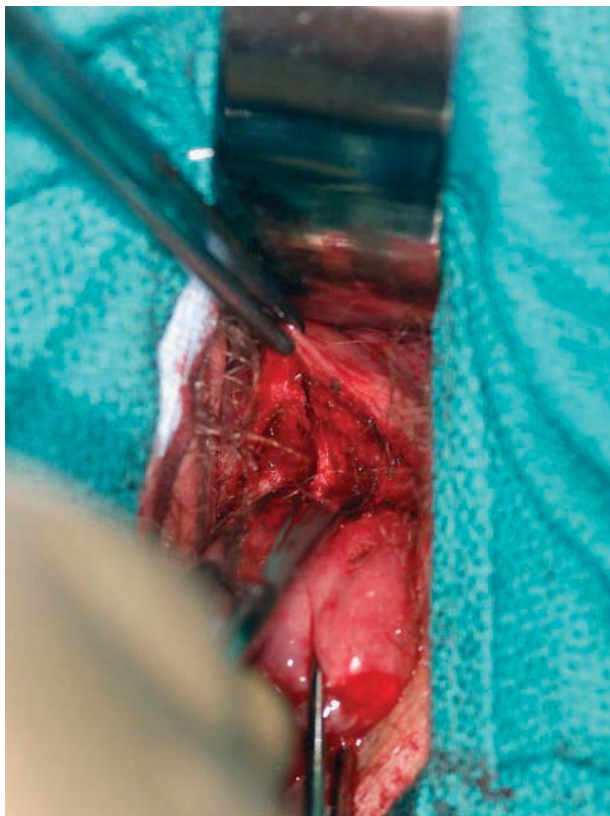

Figure 11.52. Dissecting the vesicouterine space.

The peritoneum overlying the anterior cul-de-sac is grasped with a toothed forceps. The peritoneum is incised in a manner similar to that described for the posterior colpotomy. Once the peritoneum is entered, a narrow curved Deaver retractor is inserted beneath the bladder. The peritoneum should be entered in the midline to avoid injury to the bladder pillars. Concern for a cystotomy should be raised if urine begins to leak or the catheter or balloon is seen.

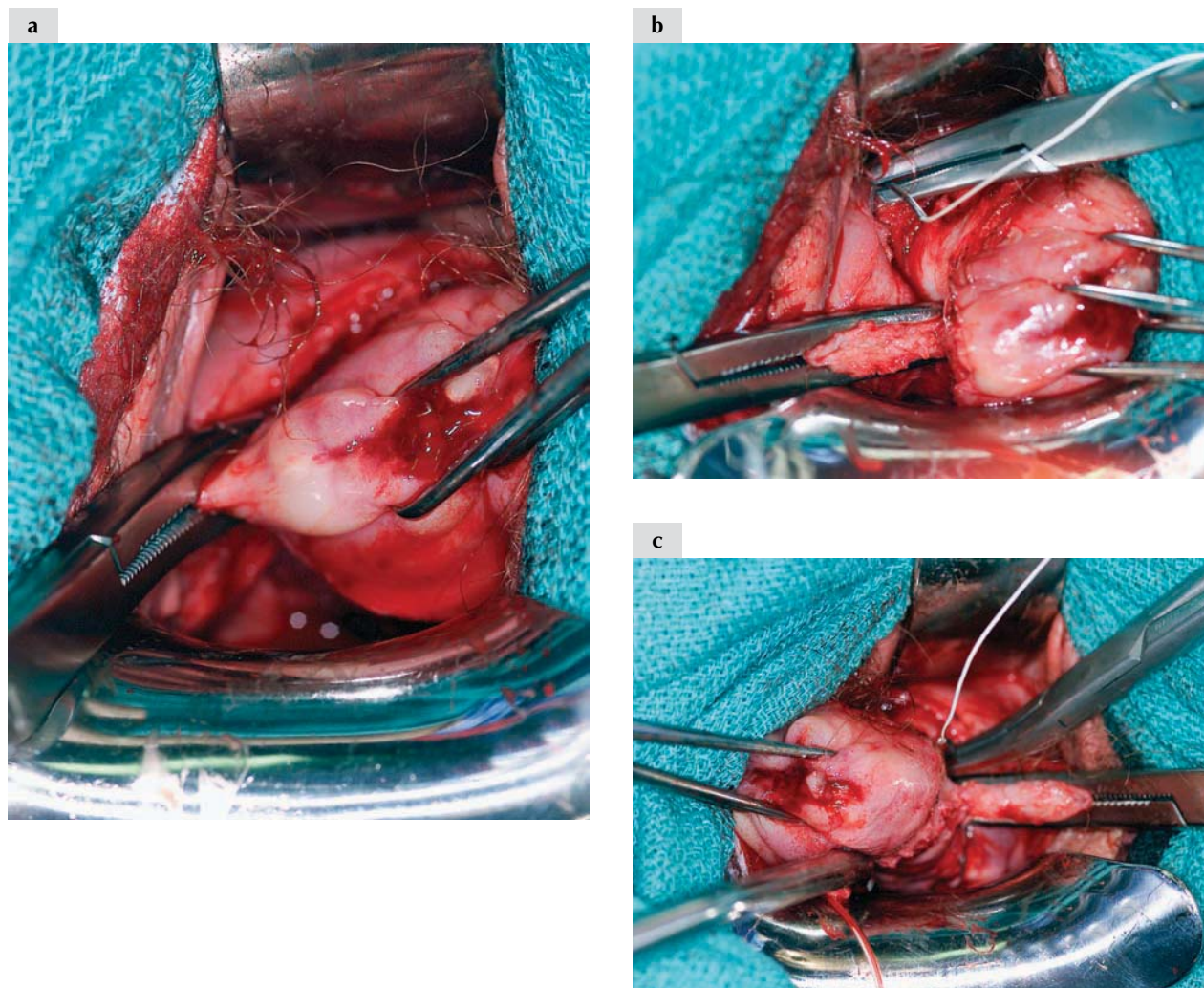

Figure 11.53. Transecting the uterosacral ligaments.

Once the posterior cul-de-sac has been entered, the uterosacral ligaments can be transected. (a) Traction is applied to the cervix to help expose the ligaments as a heavy clamp, such as a Heaney or Zeppelin, is placed. (b) The ligament is then transected with a Mayo scissors and suture ligated with a delayed absorbable suture (c). The identical procedure is performed on the contralateral side.



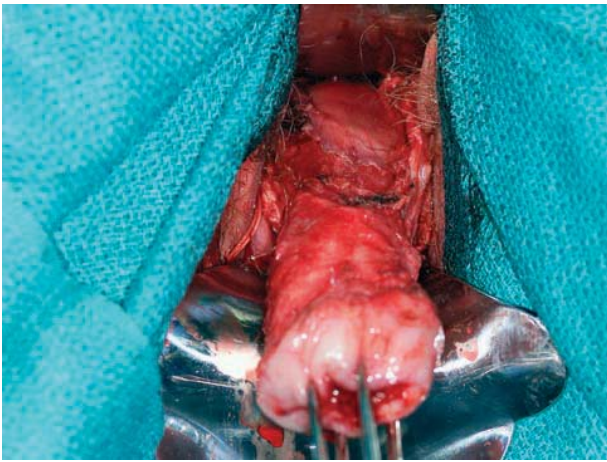

Figure 11.54. Cardinal ligaments.

Alternating side to side, the remainder of the cardinal ligaments and lower portion of the broad ligaments are clamped, cut, and suture ligated. The uterine arteries are ligated during this step. The potential for bleeding is decreased if the uterine arteries have been previously ligated at their origin during the laparoscopic portion of the procedure. Once the lateral attachments have been released, the cervix and lower uterine segment appear free from the surrounding tissue.

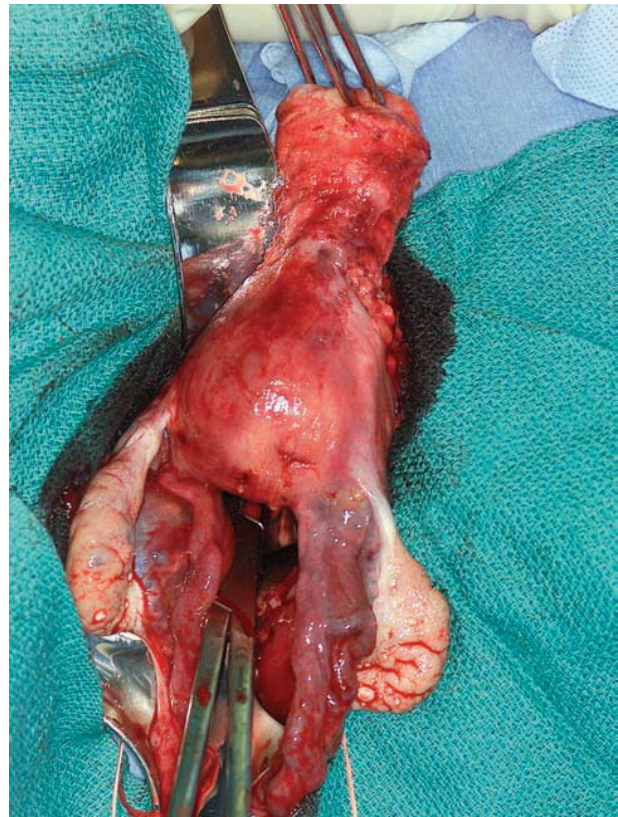

Figure 11.55. Delivering the uterus.

Once the uterine arteries have been secured and the lateral attachments released, the uterine fundus can be delivered through the posterior cul-de-sac. The adnexa are then retrieved with the surgeon's finger, if they are scheduled for removal. Usually, a small portion of the broad ligament will remain and it should be clamped, cut, and ligated. The specimen is then sent for routine pathology.

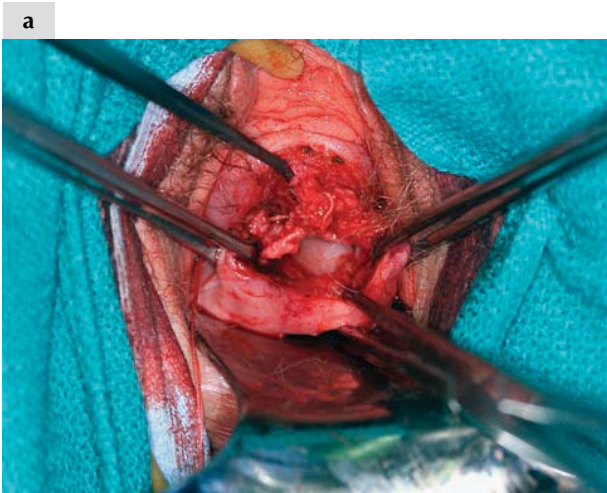

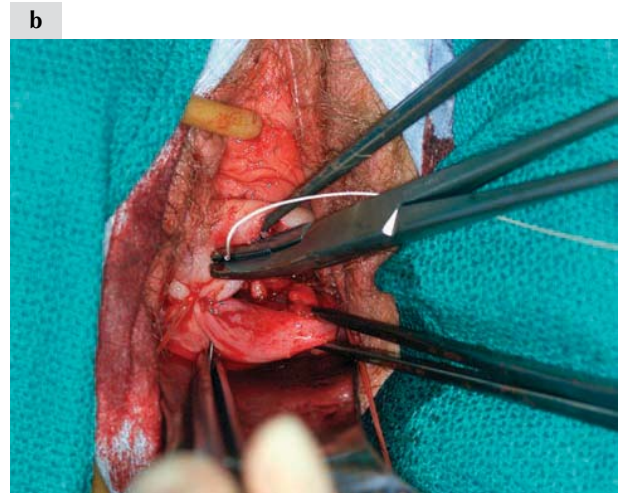

Figure 11.56. Closing the vaginal cuff.

(a) The vaginal cuff is grasped at the angles, anteriorly and posteriorly. Delayed absorbable sutures are placed and held at the vaginal angles. Classically, a Heaney-type suture is placed in this position. The remainder of the vaginal cuff is closed, based upon surgeon preference. (b) The vaginal cuff is closed from anterior to posterior using a continuous running locked suture.



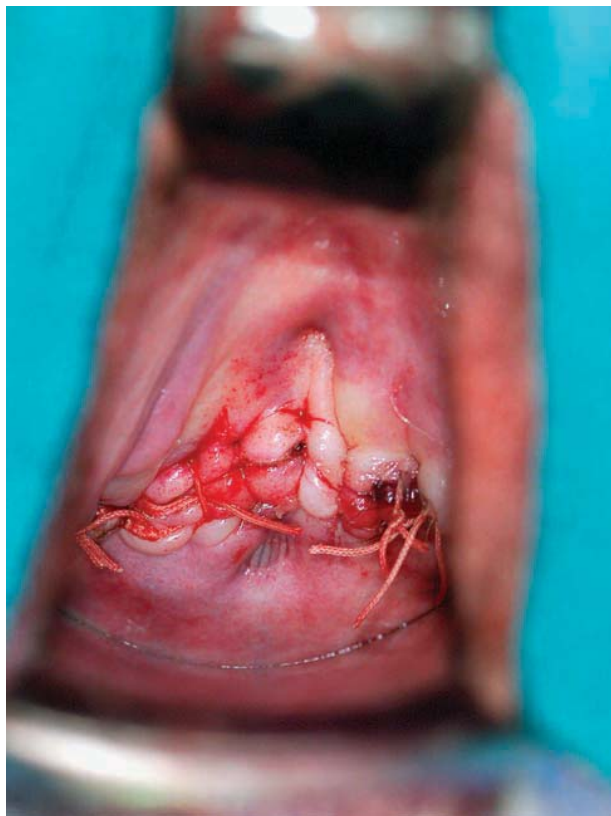

Figure 11.57. Closed vaginal cuff.

Once the vaginal cuff has been closed, the pneumoperitoneum is re-established and the peritoneal cavity is checked for adequate hemostasis. Copious irrigation and suction is used to inspect all vascular pedicles and lymph node basins. The fascia is closed for all trocar sites ≥ 10 mm, and the skin is closed in the usual fashion.

References

1. Dargent D, Salvat J. L'Envahissement ganglionnaire pelvien. Paris: McGraw-Hill, 1989.
2. Querleu D, Leblanc E, Castelain B. Laparoscopic pelvic lymphadenectomy in the staging of early carcinoma of the cervix. *Am J Obstet Gynecol* 1991;164(2):579–81.
3. Childers JM, Surwit EA. Combined laparoscopic and vaginal surgery for the management of two cases of stage I endometrial cancer. *Gynecol Oncol* 1992;45(1):46–51.
4. Querleu D, LeBlanc E. Laparoscopic infrarenal paraaortic lymph node dissection for restaging of carcinoma of the ovary or fallopian tube. *Cancer* 1994;73(5):1467–71.
5. Scribner DR Jr, Mannel RS, Walker JL, Johnson GA. Cost analysis of laparoscopy versus laparotomy for early endometrial cancer. *Gynecol Oncol* 1999;75(3):460–3.
6. Lanvin D, Elhage A, Henry B et al. Accuracy and safety of laparoscopic lymphadenectomy: an experimental prospective randomized study. *Gynecol Oncol* 1997;67(1):83–7.
7. Gemignani ML, Curtin JP, Zelmanovich J et al. Laparoscopic-assisted vaginal hysterectomy for endometrial cancer: clinical outcomes and hospital charges. *Gynecol Oncol* 1999;73(1):5–11.
8. Kornblith A, Walker J, Huang H, Cella D. Quality of life (QOL) of patients in a randomized clinical trial of laparoscopy (scope) vs. open laparotomy (open) for the surgical resection and staging of uterine cancer: a Gynecologic Oncology Group (GOG) study. Presented at the Society of Gynecologic Oncologists 37th Annual Meeting, Palm Springs, CA, March 22–26, 2006. Abstract #46.

12 Laparoscopic radical hysterectomy

Douglas A Levine and Richard R Barakat

Laparoscopic radical hysterectomy is an alternative method to radical hysterectomy via laparotomy for the treatment of early invasive cervical cancer and, to a lesser extent, endometrial cancer. Patients with Stage IA2 and IB1 cervical cancers should be treated by radical hysterectomy and pelvic lymphadenectomy with or without adjuvant radiation therapy based upon pathologic findings.^{1,2} Patients with Stage IA1 tumors and lymph-vascular space invasion (LVSI) should also undergo radical hysterectomy. The management of patients with Stage IB2 lesions is more controversial. Standard management had been either radical hysterectomy or radiation therapy, with the understanding that the two treatments were equally effective. With the discovery that chemoradiation is superior treatment for patients with cervical cancer than radiation alone, there is a bias toward chemoradiation for Stage IB2 lesions instead of radical surgery.³ Nonetheless, chemoradiation has never been directly compared to radical surgery for Stage IB2 tumors and definitive recommendations will have to await the results of randomized trials. Several recent studies have reported that radical hysterectomy for the treatment of Stage II endometrial cancer is associated with improved long-term survival.^{4,5} Radical hysterectomy should be considered for endometrial cancer patients with preoperatively known cervical involvement.

The benefits of laparoscopic radical hysterectomy instead of traditional radical hysterectomy reflect the general benefits of laparoscopy. In particular, laparoscopic procedures for gynecologic malignancies result in decreased hospitalization, reduced blood loss, faster recovery, diminished overall hospital charges, and less postoperative pain.^{6,7} The additional magnification of the laparoscope can be useful when performing complex parts of the procedure, such as ligating the uterine artery at its origin and dissecting the ureter from the parametrial tunnel. Nezhat et al first described the laparoscopic radical hysterectomy

in 1992.⁸ Since that time many reports have appeared in the peer-reviewed literature regarding the outcomes of patients undergoing laparoscopic radical hysterectomy for early invasive cervical cancer. One of the largest series to date was published by Spirtos et al in 2002.⁹ They reported on 78 patients with Stage IA2 or IB cervical cancers who had negative paraaortic nodes, clinically normal pelvic nodes, and no evidence of extracervical disease. The operative time, estimated blood loss, and intraoperative complications compare very favorably to reports on radical hysterectomy via laparotomy. A more recent report from China confirms that this procedure can be performed safely.¹⁰ Whereas the identical surgical procedure can be performed laparoscopically, there are no randomized data to prove the equivalence of laparoscopic and open radical hysterectomy. Future studies will need to determine if this procedure results in the similarly high cure rates seen when early-stage cervical cancer is treated by conventional radical surgery. The recurrence rates reported to date suggest that the two procedures have similar efficacy.

In this chapter, the technique of laparoscopic radical hysterectomy will be described in detail. One of the benefits for gynecologic oncologists wishing to learn these techniques is that the same procedure already performed via laparotomy is tailored to laparoscopic instrumentation. The laparoscopic procedure requires a mastery of the standard radical hysterectomy followed by an adaptation to laparoscopic techniques in order to accomplish the required surgical objectives. There are variations in technique, and illustrated here is the use of the argon-beam coagulator for dissection and hemostasis, along with the endoscopic stapler and hemostatic clips. The argon-beam coagulator is set on 70 W of energy with a gas flow of 2–4 L/min. The endoscopic stapler is always used with vascular loads, and hemoclips can be placed with a 5- or 10-mm clip applier. Other cautery instrumentation such as the LigaSure or ultrasonic energy devices can also be used.

As mentioned above, this procedure is intended for patients with early invasive cervical cancer (Stage IA1 with LVSI, Stage IA2, and Stage IB1). The treatment of Stage IB2 lesions is controversial and a full discussion, outside of what has already been mentioned, is beyond the scope of this text. Large lesions may be difficult to extract while following the strict principles of cancer surgery. Gross lesions <2 cm in greatest dimension should be readily amenable to laparoscopic radical hysterectomy, but larger lesions should be carefully evaluated for resectability via the laparoscopic approach. An abdominal procedure may be more successful for patients with large lesions or lesions involving the upper vagina. The laparoscopic procedure may be contraindicated in patients with severe pulmonary disease or other co-morbid conditions in which steep Trendelenburg position, increased intraabdominal pressure, or extended operative time would not be well tolerated. Other relative contraindications to laparoscopy include multiple prior abdominal procedures, previous pelvic irradiation, abdominal wall defects, or bleeding diatheses. There are no weight restrictions for performing a laparoscopic radical hysterectomy, but many practitioners will not offer this approach to patients with a Quetelet index >35.

The management of the ovaries at the time of radical hysterectomy has been the subject of many reports. The incidence of ovarian metastases is low enough that oophorectomy is not a standard part of the procedure.^{11,12} The ovaries should be managed as they

would be for any woman undergoing a hysterectomy for benign indications. However, recent reports suggest a higher incidence of ovarian metastases in women with adenocarcinoma of the uterine cervix. In these cases, the benefits of oophorectomy must be carefully weighed against the risks.^{13,14} If the ovaries are left in situ, they may be transposed out of the pelvis in an attempt to reduce the exposure to postoperative radiation. However, only 40–50% of patients who undergo ovarian transposition and receive postoperative radiation therapy retain ovarian function.^{15,16} Approximately 20% of patients with transposed ovaries will require additional surgery to manage symptomatic adnexal masses.^{17,18} Furthermore, in those patients who underwent ovarian transposition and did not receive postoperative radiation therapy, the average age of menopause occurred 5 years earlier. Therefore, the decision to perform ovarian transposition should be carefully considered as it does not protect ovarian function after radiation in the majority of patients, can increase the risk for subsequent adnexal surgery, and can reduce overall endocrine function. Finally, it was once thought that pelvic drains should be placed at the time of radical hysterectomy. Multiple studies have established that pelvic drains do not alter the incidence of postoperative lymphocyst formation.^{19,20} In fact, febrile morbidity may actually be increased in patients who have had pelvic drains placed. Standard practice does not include the placement of pelvic drains to reduce lymphocyst formation or febrile morbidity.

Cystoscopy

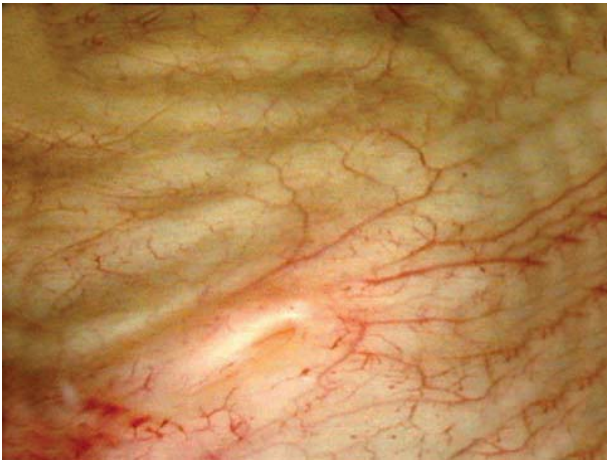

Figure 12.1. Cystoscopy.

The patient is placed in a dorsal lithotomy position and draped for cystoscopy. The preparation for the laparoscopic radical hysterectomy and cystoscopy can be done at the same time with separate drapes for each procedure, or two preparations can be performed. Placing ureteral stents before the laparoscopic radical hysterectomy facilitates the ureteral dissection and may minimize injury to the ureters. This can usually be accomplished in 10–15 minutes and therefore adds little to the overall time under anesthesia. After introducing the cystoscope through the urethra, the ureteral orifice is identified. Shown here is the left ureteral orifice. If the ureteral orifice is difficult to locate, intravenous indigo carmine can be given to detect efflux through the ureteral orifice.



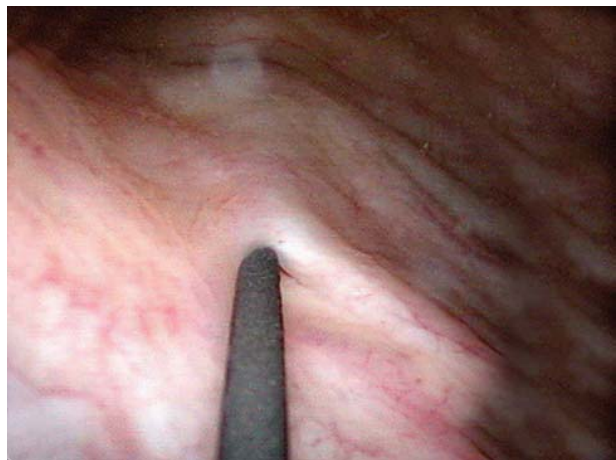

Figure 12.2. Guidewire.

Ureteral catheters are usually placed preoperatively and removed at the end of the procedure. If the ureter is damaged or excessively manipulated during the procedure, the catheters can be changed over a wire, and stents may be left in for several days. Alternatively, double-J ureteral stents may be placed from the outset. Stents should be placed under fluoroscopy to ensure proper positioning, and a plain radiograph should be obtained at the conclusion of the procedure to ensure that operative manipulations have not resulted in stent migration. To place a ureteral stent, a guidewire is initially inserted through the ureteral orifice.

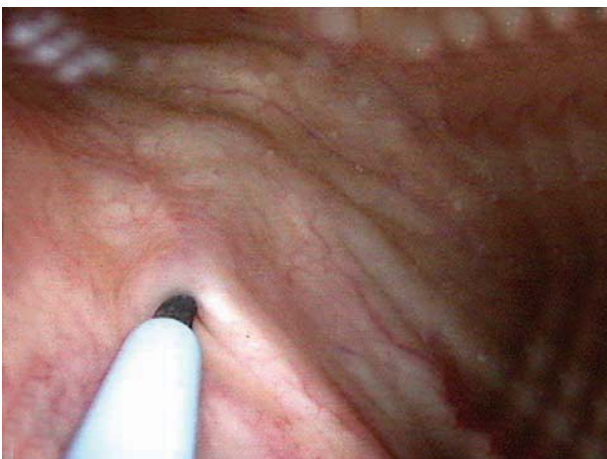

Figure 12.3. Ureteral stent.

The stent is placed over the guidewire and gently passed through the ureteral orifice. It is important to insert the stent slowly so that ureteral bleeding is not created, which will interfere with additional cystoscopy and increase postoperative hematuria. If available, fluoroscopy is used to confirm that the stent has reached the renal pelvis, prior to withdrawing the guidewire. A 20-cm stent is used for women ≤ 62 inches in height and a 30-cm stent is used for women ≥ 72 inches in height. For women taller than 62 inches but shorter than 72 inches, the following formula can be used as a guide to determine the proper length for the stent: height (inches) minus 42. If an odd number is returned, round up to the closest even number, as stents only come in even lengths.

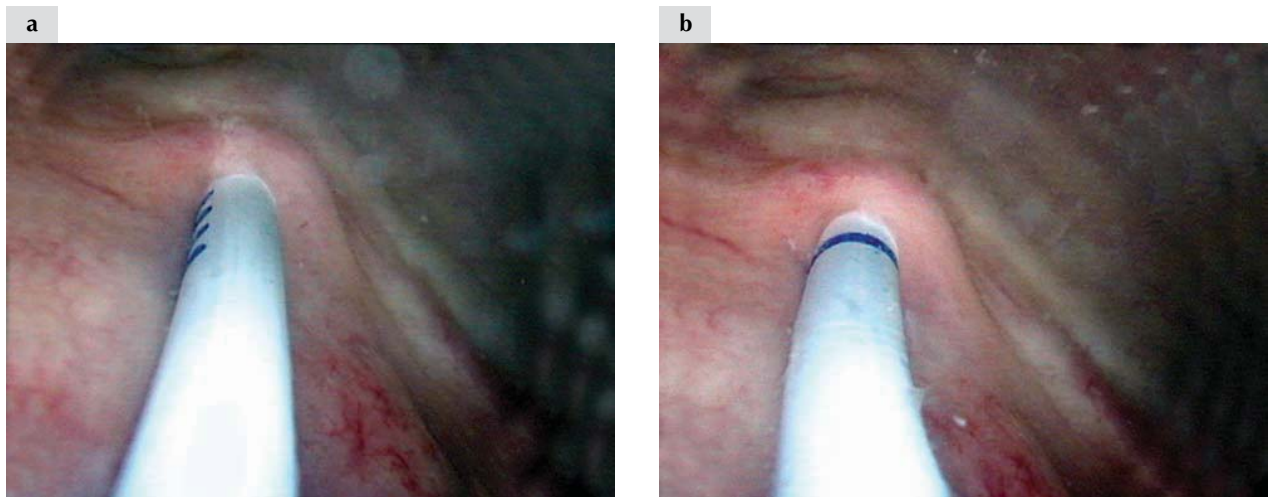

Figure 12.4. Advancing the stent.

A stent pusher (not shown) is used to advance the stent over the guidewire once it has entered the cystoscope. Usually, a 0.035-inch guidewire and a 6F stent are used in adult females. The stents have markings every 5 cm to serve as a guide during placement. **(a)** The 20-cm marking is approaching the ureteral orifice. Each 5-cm marking has an additional band. Therefore, the four bands seen in the figure confirm that the stent has been advanced 20 cm. The measurements do not include the pigtail portions of the catheter. **(b)** If the proper-length stent has been chosen, a single circumferential band will reside at the ureteral orifice when the stent has been fully inserted into the ureter and can be used later as a reference to determine if the stent has migrated. The procedure is repeated on the contralateral side.

Opening the spaces

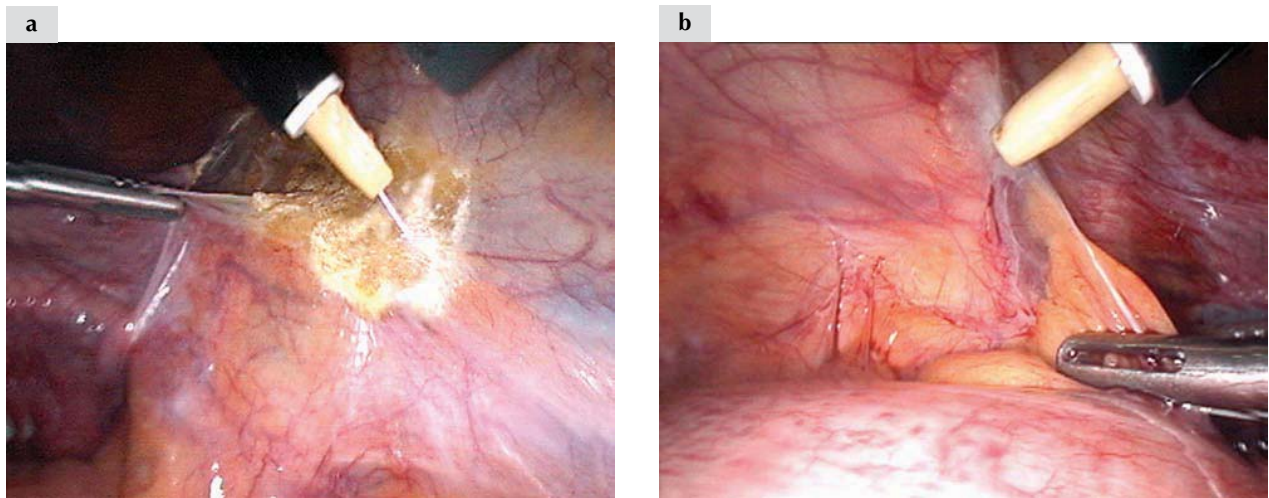

Figure 12.5. Entering the retroperitoneum.

Access is gained to the abdomen and pelvis in the usual manner for laparoscopy. A combination of 10- and 12-mm trocars is used, based upon operator preference. After completing a brief survey of the abdomen, the retroperitoneum is opened. **(a)** The argon-beam coagulator (ABC) is used for this step and throughout the procedure. The pelvic peritoneum is incised between the infundibulopelvic ligament and the external iliac vessels. This incision is extended from the round ligament to the pelvic brim. On the left side, the sigmoid is often adherent to the pelvic sidewall. **(b)** These adhesions need to be incised in order to gain access to the left pelvic retroperitoneum. The first step of the procedure is to define the paravesical and the pararectal spaces.

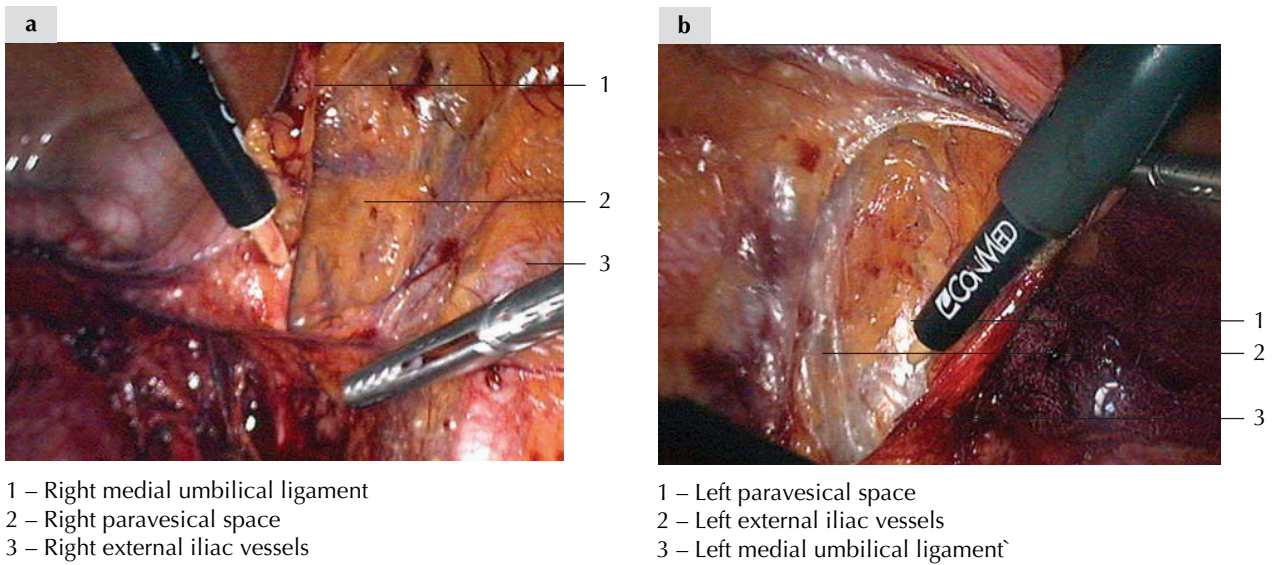

Figure 12.6. Paravesical space.

Incising the peritoneum parallel and lateral to the medial umbilical ligament opens the paravesical space. The medial boundary is the medial umbilical ligament, and the lateral boundary is the external iliac vessels. This avascular space can be bluntly dissected to mobilize the bladder from its lateral attachments. The right (**a**) and left (**b**) paravesical spaces have been partially opened and the relevant landmarks are demonstrated.

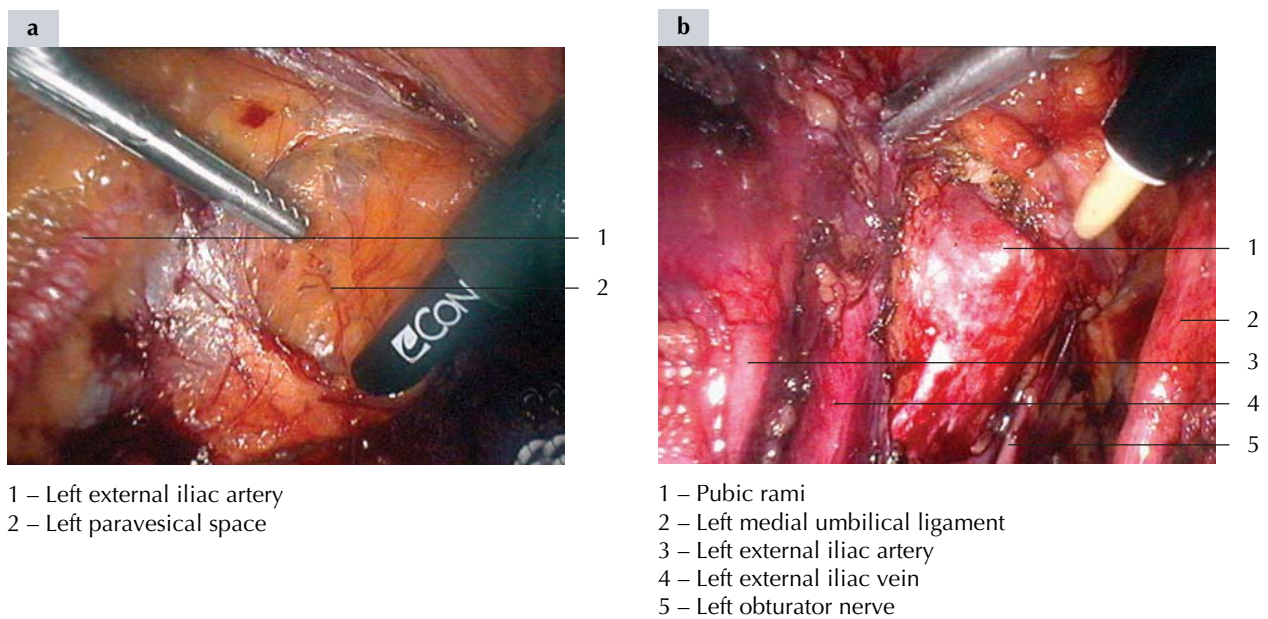

Figure 12.7. Paravesical space.

(**a**) Further dissection delineates the external iliac vessels and the areolar tissue that can be swept medially with the argon-beam coagulator. (**b**) After arriving at the base of the paravesical space, the pubic rami and distal aspect of the obturator nerve are seen. Completely opening the paravesical space facilitates the creation of the bladder flap and the lymph node dissection.



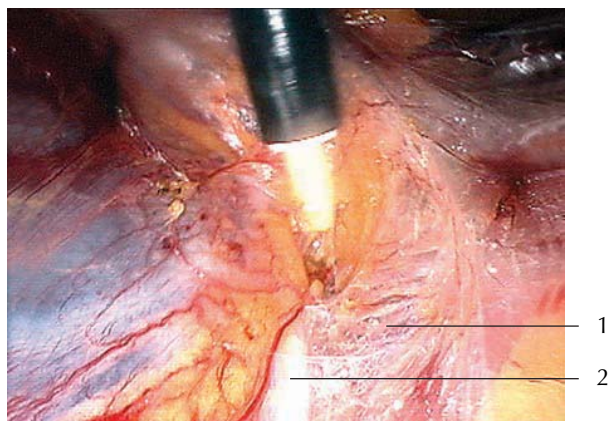

1 – Right pararectal space
2 – Right ureter

Figure 12.8. Pararectal space.

The pararectal space is opened by dissecting from the medial aspect of the infundibulopelvic ligament toward the obturator fossa. The areolar tissue is bluntly dissected with the argon-beam coagulator. The medial aspect of the pararectal space is the ureter, and the lateral boundary is the internal iliac vessels. Care should be taken not to injure the internal iliac vein, as this can be difficult to control laparoscopically. Once the paravesical and pararectal spaces are open, the parametria is isolated between these two areas of dissection.

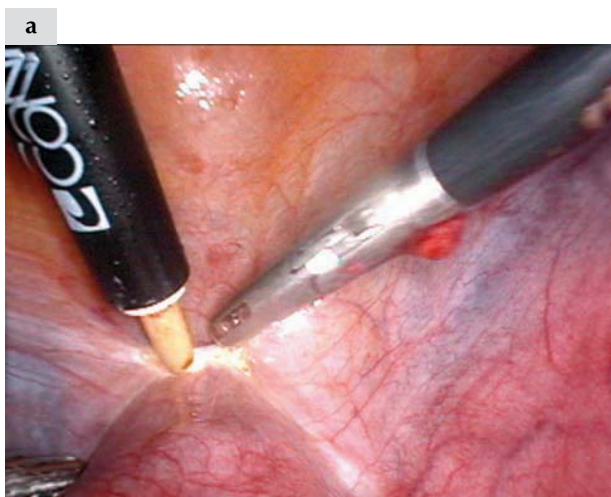

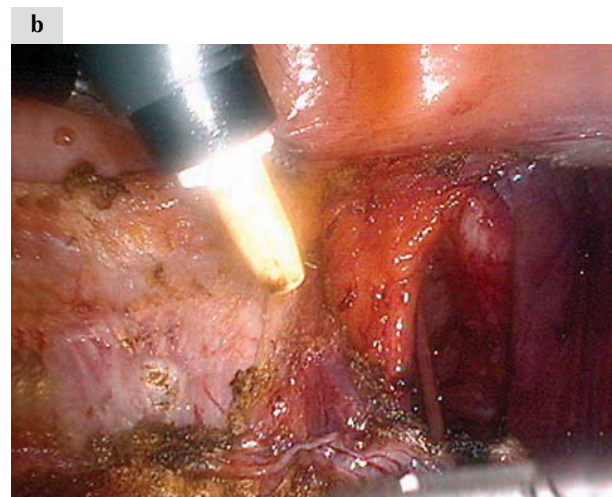

Figure 12.9. Vesicouterine peritoneum.

After opening the pelvic spaces, the next step in the procedure is to incise the vesicouterine peritoneum to ensure that the bladder has sufficient mobility. (a) The bladder peritoneum is grasped with an atraumatic forceps and elevated to delineate the junction of the bladder and the uterus. The peritoneum is incised just superior to this area. The vesicouterine incision will span the distance between the cut edges of the peritoneum. (b) After incising the peritoneum, the relatively avascular areolar tissue is dissected bluntly with the argon-beam coagulator or similar instrument. Cautery is applied as needed for hemostasis. When the bladder has been completely mobilized, the pelvic surface of the vagina will appear white and uniform.

Pelvic lymphadenectomy

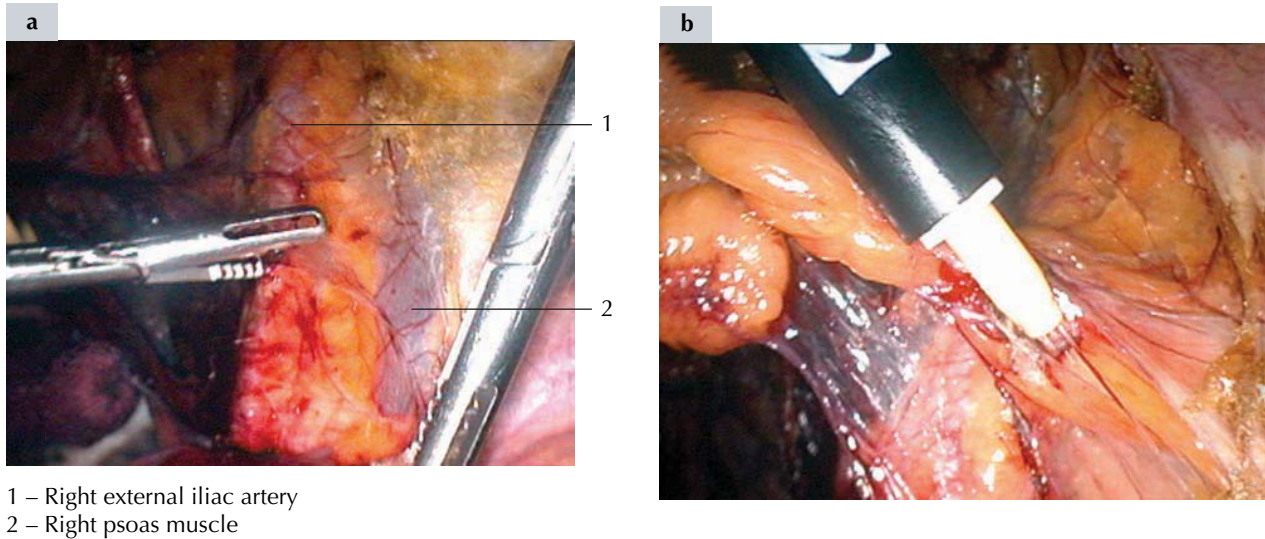

Figure 12.10. Identifying the external iliac vessels.

The external iliac lymph nodes are removed first in order to gain additional exposure and access to the pelvic sidewall.

(a) After opening the retroperitoneum, the external iliac vessels still remain covered with a cohesive layer of areolar tissue.

(b) Often adipose tissues that may not contain lymph nodes need to be removed in order to adequately visualize the vessels. These tissues should all be sent for routine pathologic evaluation, as the difference between lymph-node-bearing tissue and adipose can be difficult to discern with the naked eye.

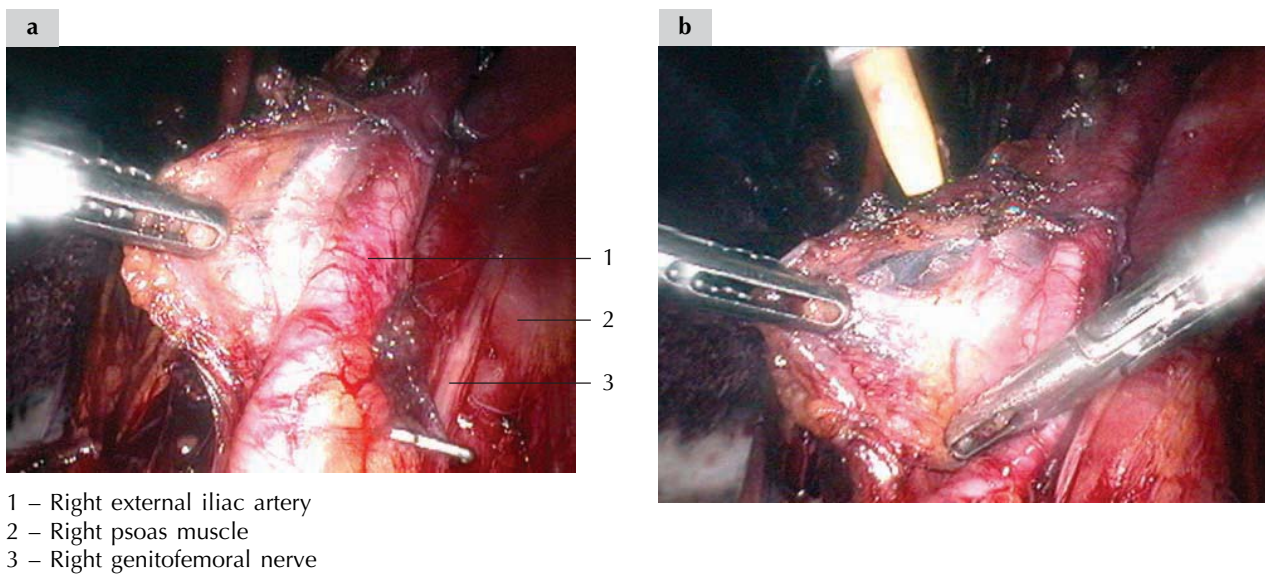

Figure 12.11. Removing lymph nodes.

The lymphatic tissue is adherent to the vessels as lymph node channels run parallel to arteries and veins. Larger vessels will contain a greater amount of lymphatic tissue. (a) The lymph nodes are grasped with a toothed forceps and retracted away from the external iliac artery. (b) The argon-beam coagulator is then used to transect the pedicle from its attachment to the artery with both cautery and blunt dissection. Care is taken not to injure the genitofemoral nerve, which runs over the psoas muscle, parallel and lateral to the external iliac artery.

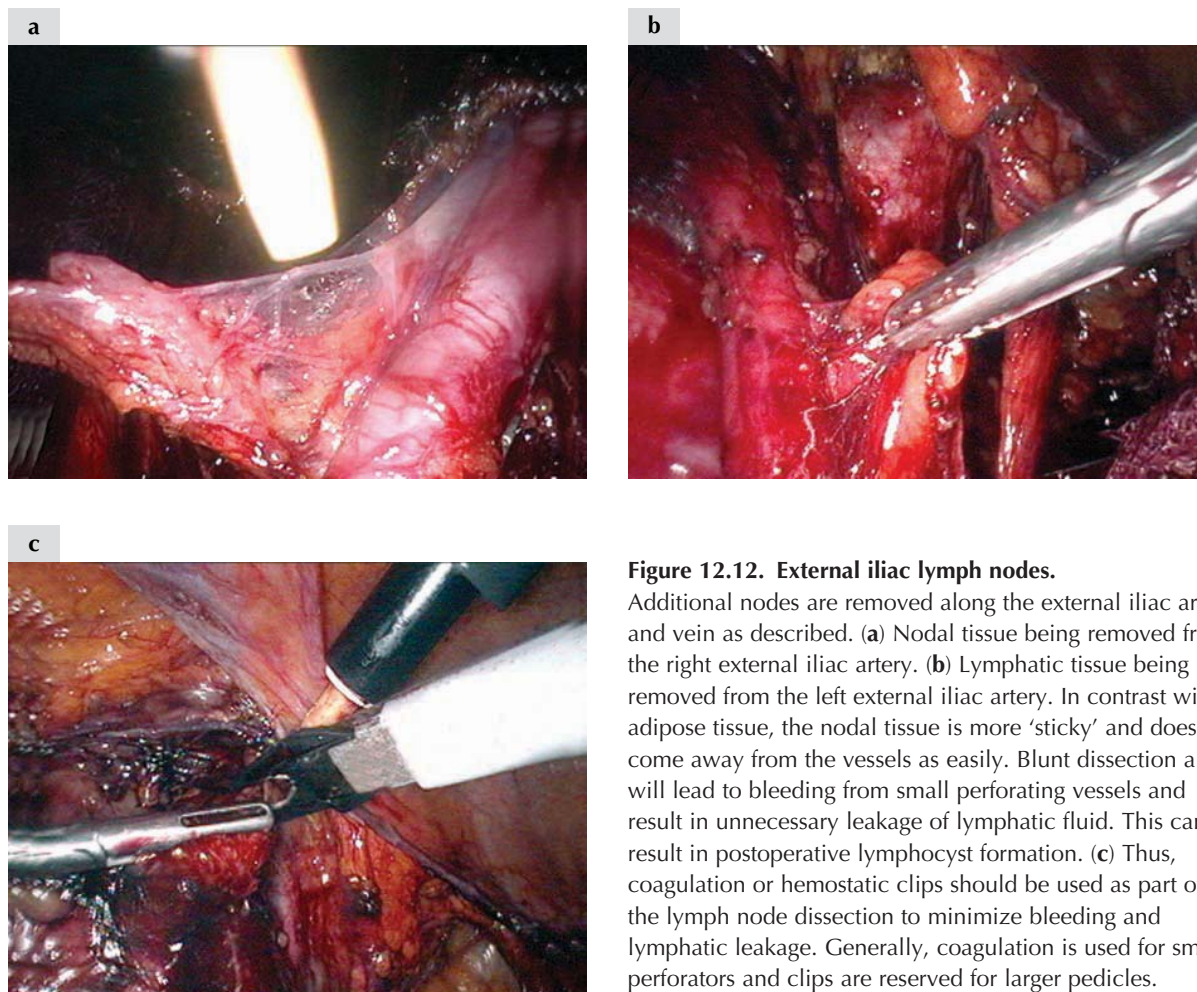

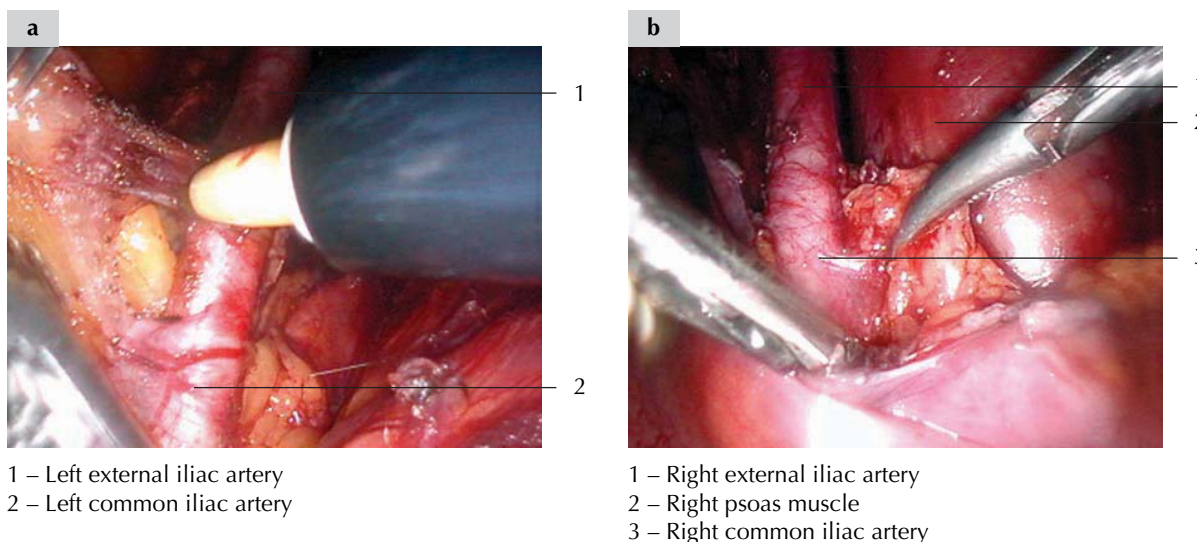

Figure 12.13a, b. Common iliac lymph nodes.

The proximal extent of the lymph node dissection is the common iliac lymph nodes that overlie the common iliac artery. In certain high-risk lesions (large primary tumor, unfavorable histology, etc.), paraaortic nodes are sampled as well. Care should be taken to avoid injury to the ureter, which crosses over the common iliac artery in proximity to the common iliac lymph nodes. Some practitioners send the common iliac lymph nodes for intraoperative pathologic evaluation prior to performing the radical hysterectomy. This may be warranted if it would result in either abandoning the procedure or altering the extent of the lymph node dissection. It is operator dependent and beyond the scope of this text. Nonetheless, the common iliac nodes should be sent separately from the rest of the pelvic lymph nodes.

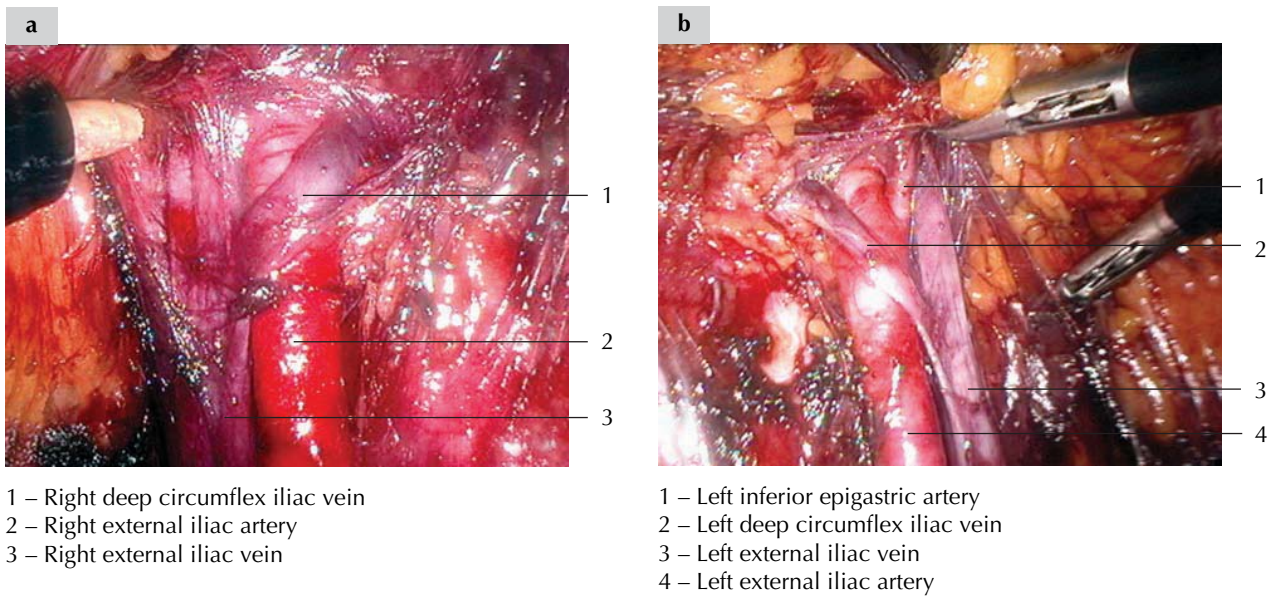

Figure 12.14. Deep circumflex iliac vein.

The distal extent of the pelvic lymphadenectomy is the point where the deep circumflex iliac vein crosses over (or under, in certain cases) the external iliac artery. This vein should be carefully dissected to ensure that an adequate lymphadenectomy has been performed. **(a)** The right deep circumflex iliac vein is seen crossing over the right external iliac artery. **(b)** In addition to the left deep circumflex iliac vein, the origin of the left inferior epigastric artery is also clearly demonstrated.

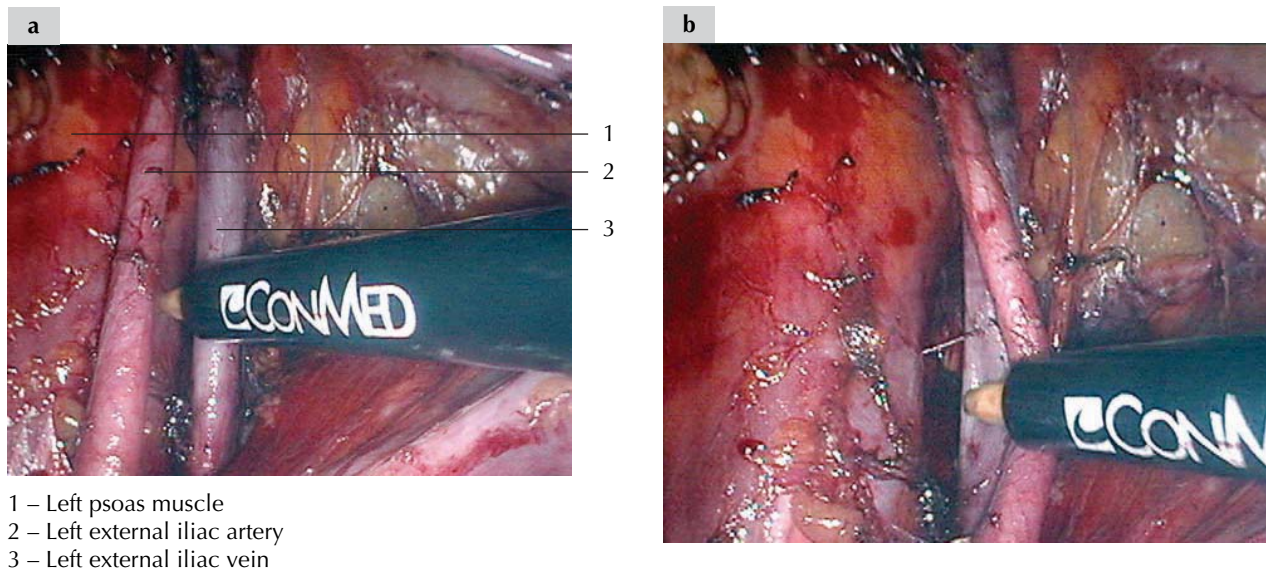

Figure 12.15. Completed external iliac lymphadenectomy.

It is important to dissect between the artery and vein in order to completely remove all lymphatic tissue. **(a)** The lymph node tissue between the artery and vein has been completely removed. **(b)** Nodal tissue will also be found lateral to the external iliac artery and should be completely removed as well. At the conclusion of the external iliac lymphadenectomy, both the artery and the vein should be freely mobile from the common iliac bifurcation to the deep circumflex iliac vein.

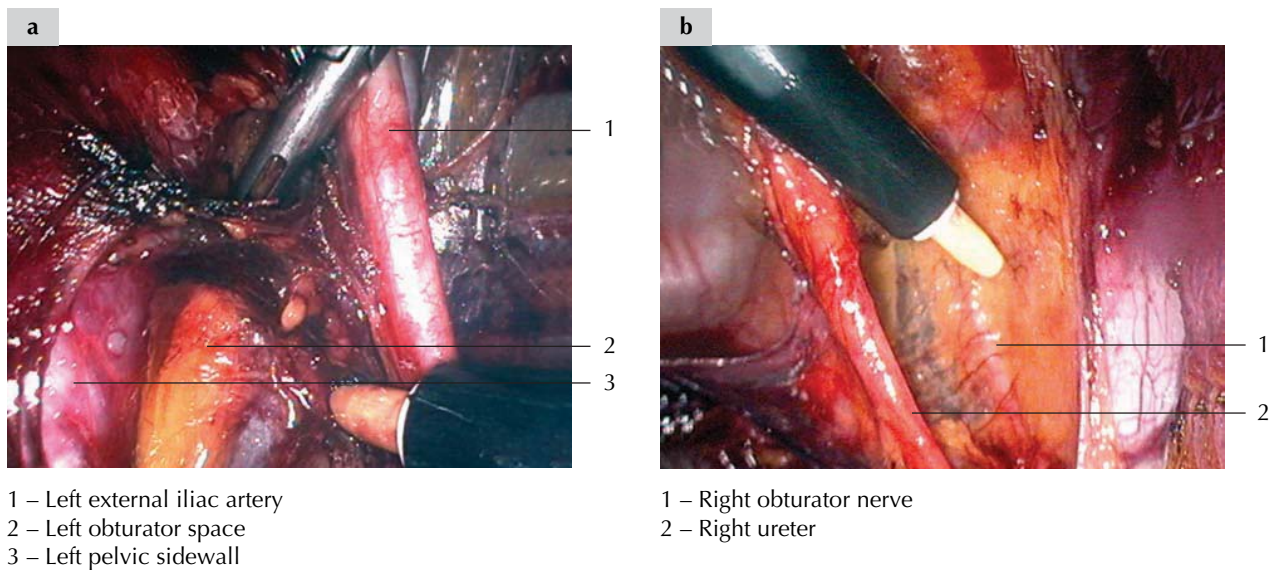

Figure 12.16. Entering the obturator space.

The obturator space can be entered either laterally or medially to the external iliac vessels. **(a)** The left external iliac vessels are retracted medially, and the lymphatic tissue is seen in the left obturator space inferior to the psoas muscle. Perforating vessels and lymphatics, which travel between the external iliac vein and the psoas muscle, should be clipped or cauterized. **(b)** The right ureter is retracted medially, and right obturator lymph nodes are seen overlying the right obturator nerve, which has not yet been dissected.

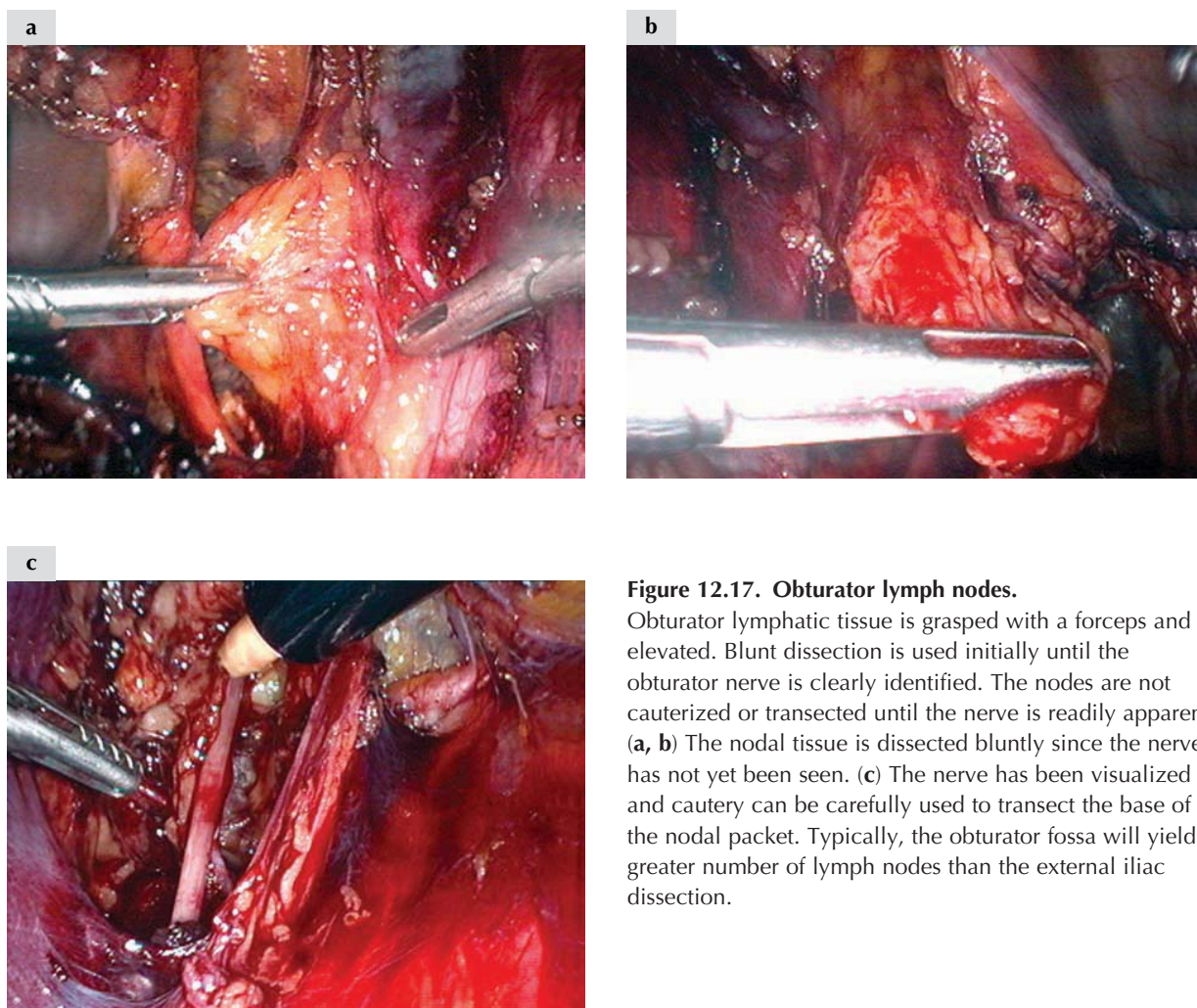

Figure 12.17. Obturator lymph nodes.

Obturator lymphatic tissue is grasped with a forceps and elevated. Blunt dissection is used initially until the obturator nerve is clearly identified. The nodes are not cauterized or transected until the nerve is readily apparent. **(a, b)** The nodal tissue is dissected bluntly since the nerve has not yet been seen. **(c)** The nerve has been visualized and cautery can be carefully used to transect the base of the nodal packet. Typically, the obturator fossa will yield a greater number of lymph nodes than the external iliac dissection.

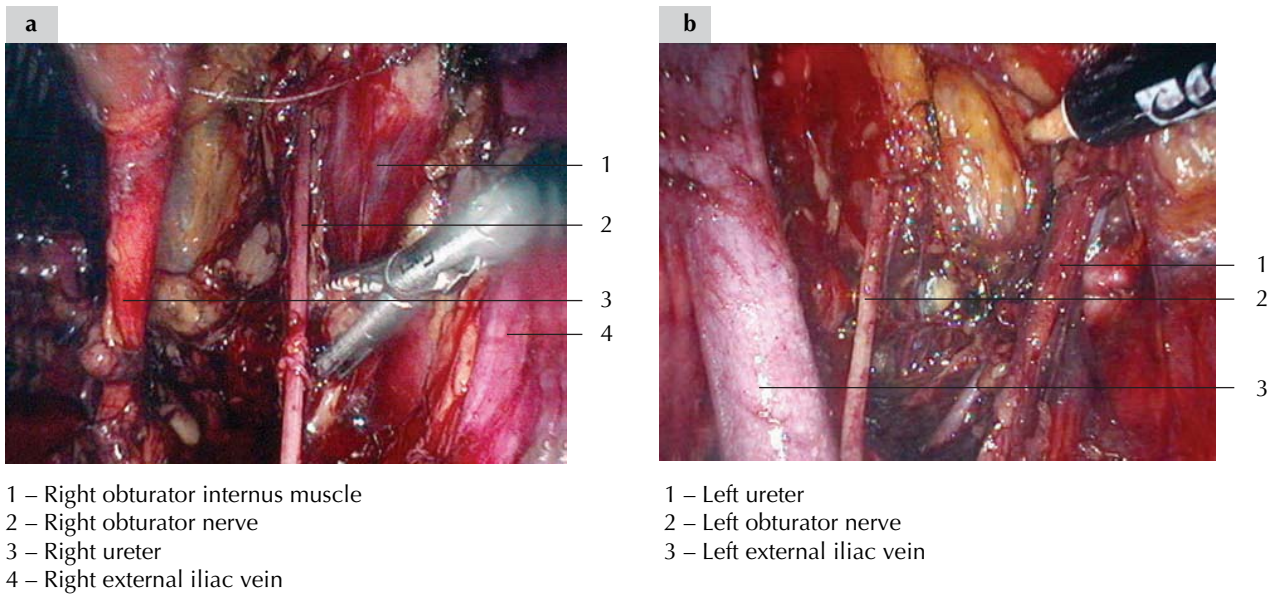

Figure 12.18. Obturator nerve.

The obturator nerve is plainly visible after the nodal tissue has been removed. It is customary to remove nodal tissue above and below the obturator nerve when performing a lymphadenectomy for cervical cancer, though some practitioners may only remove nodal tissue above the nerve. At the conclusion of the obturator lymphadenectomy, the area between the ureter and the obturator internus muscle should be devoid of nodal tissue. The right (**a**) and left (**b**) obturator fossas are shown; the small amount of remaining tissue is being removed with the toothed forceps (**a**).



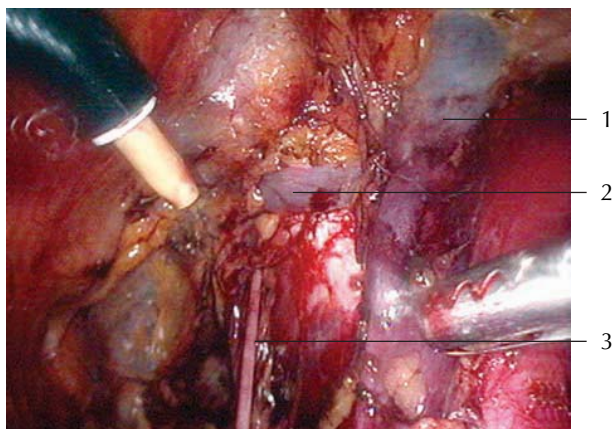

- 1 – Right external iliac vein
2 – Right anastomotic pelvic vein
3 – Right obturator nerve

Figure 12.19. Pelvic vein.

The anastomotic pelvic vein, also referred to as the accessory obturator vein, has a variable course and may drain into the obturator vein or the underside of the external iliac vein. While not uniformly present, it should be kept in mind during the obturator lymphadenectomy as injury to this vein may result in troublesome bleeding. Here, the pelvic vein is seen crossing over the obturator internus fascia and draining into the external iliac vein.

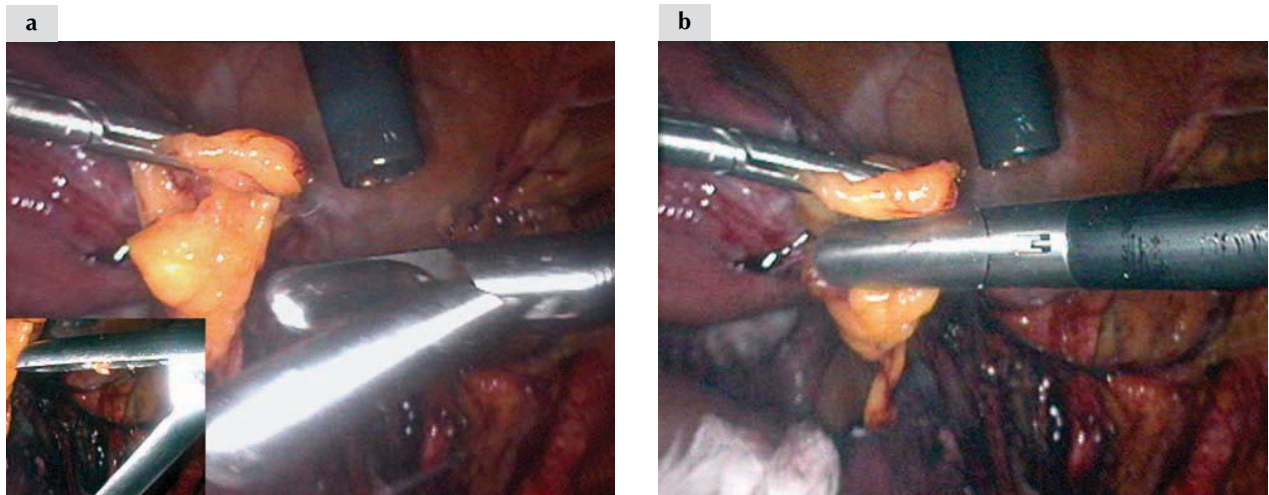

Figure 12.20. Retrieving the nodes.

Large packets of lymph nodes can be difficult to remove through the 10-mm trocars. It is good practice to use a large sturdy grasping device to remove the nodes from the patient. (a) A spoon grasping forceps, which has a wide opening and a concave center to hold and compress the nodal tissue. (b) When grasped firmly, large nodal packets are unlikely to be lost in the trocar during retrieval.

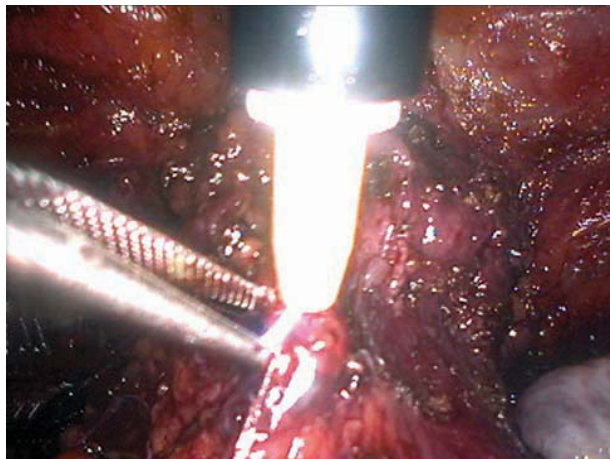

Figure 12.21. Argon-beam coagulator.

The argon-beam coagulator (ABC) is used extensively during this procedure. It has the ability to coagulate and cut simultaneously. Additionally, the tip permits blunt dissection without the need to change instruments. It is highly accurate and, when used properly, has minimal lateral thermal spread. Care should be taken not to use the ABC in close proximity to metal instruments. As shown in the figure, the beam can arch onto the tips of a metal instrument, leading to unintended thermal injury. Typical laparoscopic settings are 70 W of energy and gas flow of 2–4 L/min.

Uterine artery and adnexa

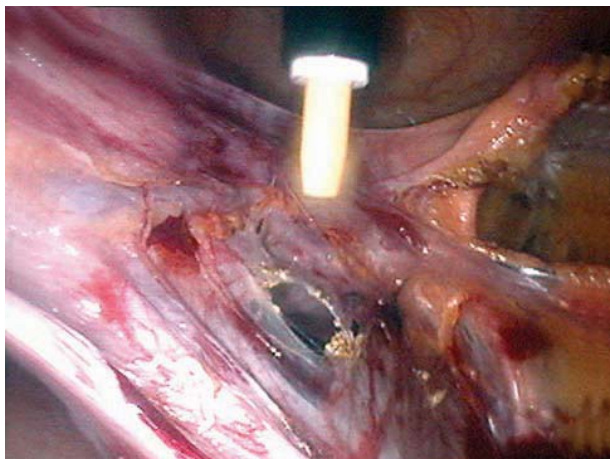

Figure 12.22. Infundibulopelvic ligament.

A window is created beneath the infundibulopelvic (IP) ligament, between it and the ureter. This can be accomplished bluntly, with coagulation, or with endoscopic scissors. The window is then extended in both directions (not shown). In a postmenopausal patient or a patient who does not wish to retain her ovaries, the IP ligament is transected proximally at the pelvic brim, taking care to avoid the ureter and iliac vessels. It is important to completely excise the entire ovary to prevent an ovarian remnant syndrome. In a patient who wishes to retain her ovaries, the utero-ovarian ligament is transected close to the uterine body so that the IP ligament and ovary remain intact.

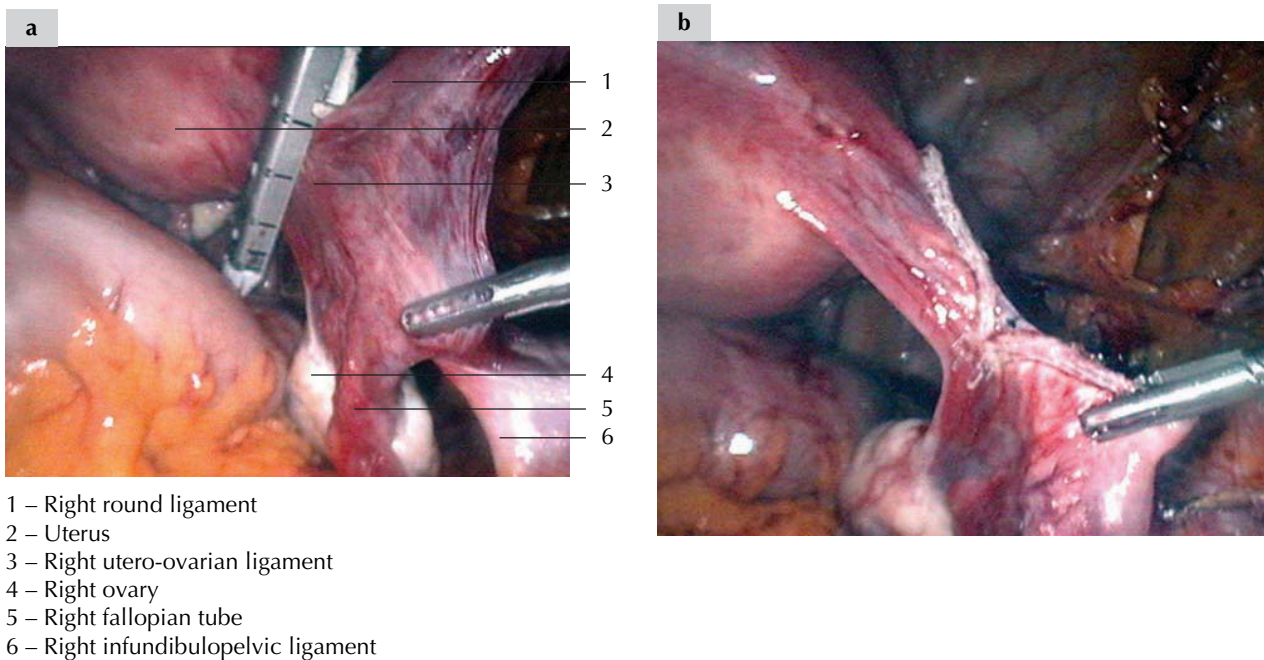

Figure 12.23. Utero-ovarian ligament.

In this patient, the ovaries were not scheduled for removal; therefore, the endoscopic stapler with vascular loads is placed across the utero-ovarian ligament. (a) Care is taken to ensure that all tissue is within the cut line so that the entire ligament will be transected when the stapler is fired. (b) If this is not possible, two fires may be used to accomplish complete transection of the ligament.

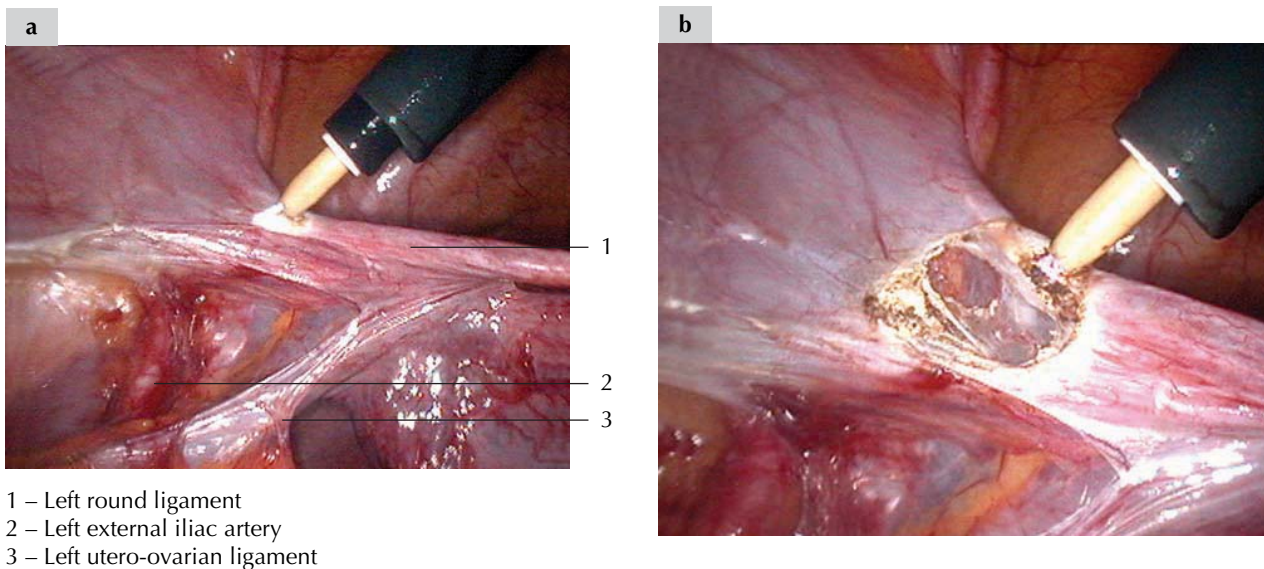

Figure 12.24a,b. Round ligament.

The round ligament is transected after completion of the pelvic lymphadenectomy. It may be transected earlier in the procedure, if need be, but the round ligament can provide useful traction during the lymph node dissection. Unlike a simple hysterectomy, during a radical hysterectomy the round ligament is intentionally transected as close to the pelvic sidewall as possible. This can be accomplished with the argon-beam coagulator, as shown in these images, or with monopolar cautery, bipolar cautery, hemostatic clips, the harmonic scalpel, or an endoscopic stapler.

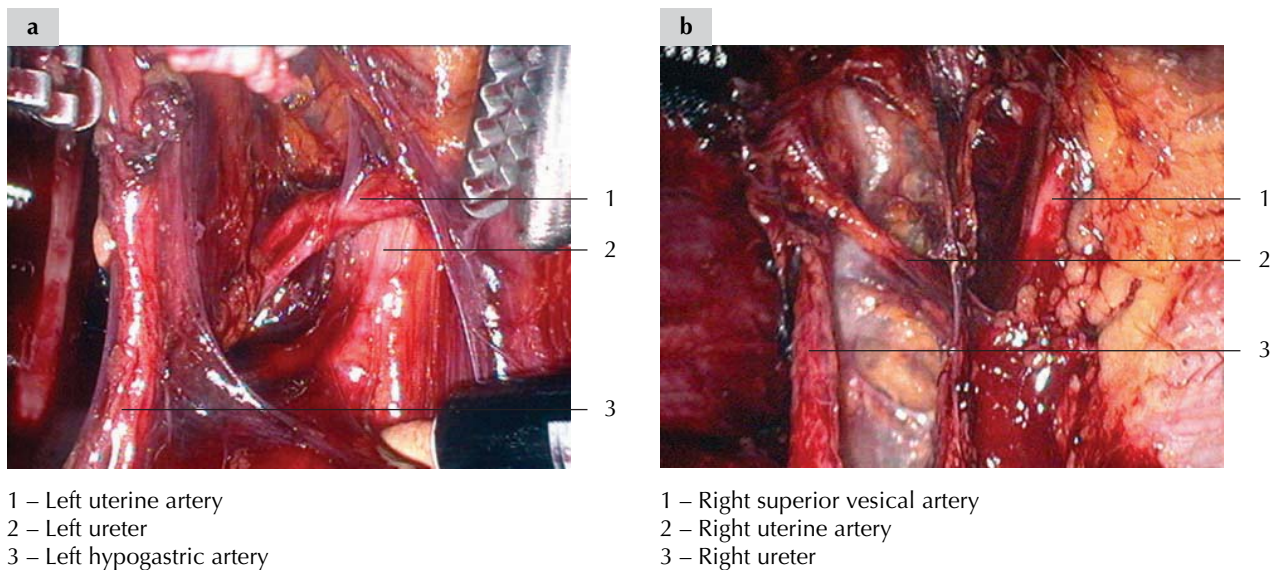

Figure 12.25a, b. Uterine artery.

The uterine artery is carefully dissected at its origin from the hypogastric artery. In a radical hysterectomy the uterine artery is taken at its origin, whereas in a modified radical hysterectomy the uterine artery is transected at the point where it crosses the ureter. The right and left uterine arteries are shown, originating from the hypogastric artery and crossing over the ureter. The uterine artery may be transected after completing the pelvic lymphadenectomy, or during the pelvic lymphadenectomy, depending on exposure and operator preference.

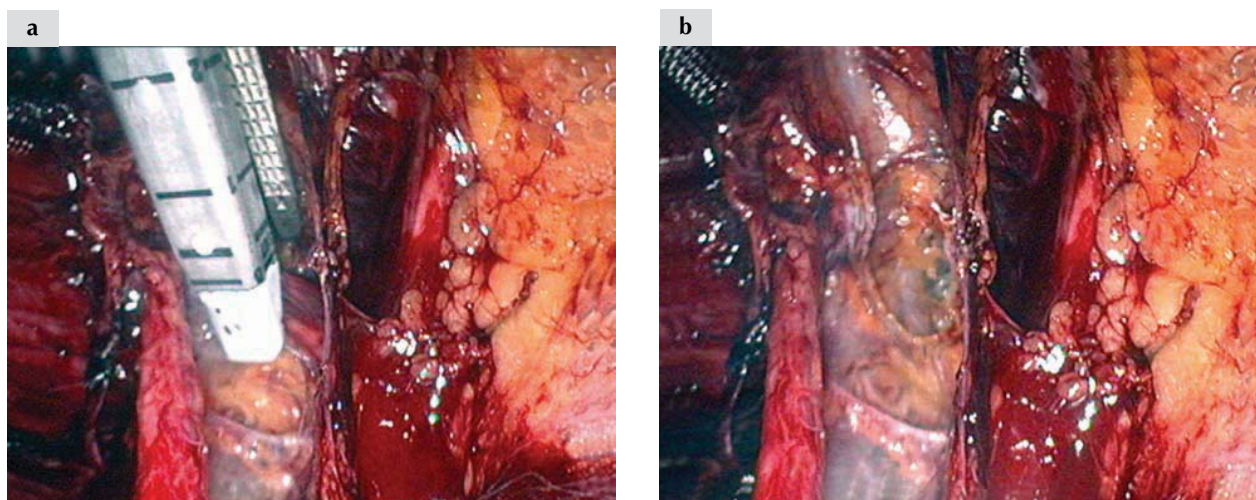

Figure 12.26. Transecting the uterine artery.

The uterine artery may be transected using the endoscopic stapler, the harmonic scalpel, or hemostatic clips. (a) The endoscopic stapler is placed across the uterine artery and vein, which have been dissected free from their surrounding attachments. (b) Staples are seen on the proximal and distal aspects of the transected artery and vein.



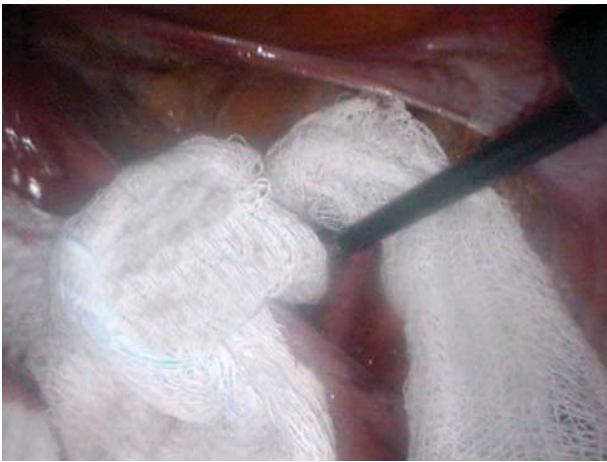

Figure 12.27. Gauze.

A 4 inch $\times$ 4 inch X-ray-detectable gauze is inserted through a 10-mm trocar. A 4 inch $\times$ 8 inch gauze can also be used. This is very effective in cleaning the operative field, and helps to obtain hemostasis. The gauze may be applied to small blood vessels in a manner similar to an open technique. Pressure is held with one of the laparoscopic instruments. Maintaining meticulous hemostasis is a crucial component of advanced laparoscopy for optimal visualization. Irrigation during the procedure should be avoided, as it is difficult to completely suction all infused fluid, and this will also compromise visualization.

Uterosacral ligament



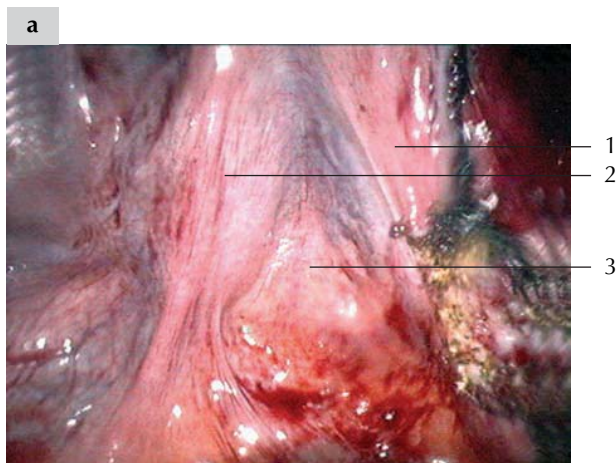

- 1 – Right uterosacral ligament
- 2 – Left uterosacral ligament
- 3 – Pouch of Douglas



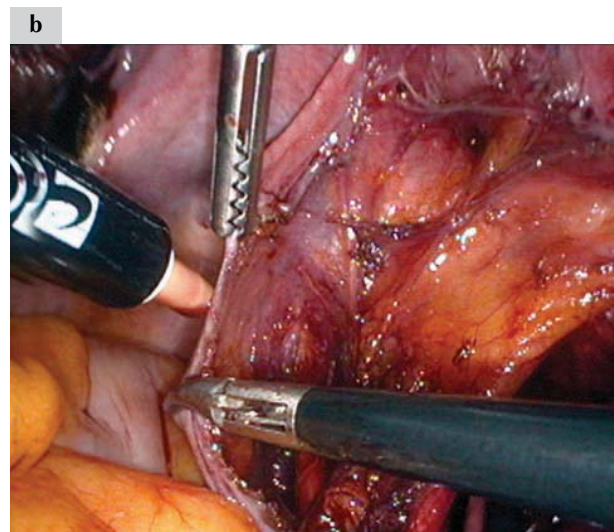

Figure 12.28. Defining the uterosacral ligaments.

(a) The uterus is anteverted while the rectum is retracted out of the pelvis. This defines the uterosacral ligaments and the pouch of Douglas. (b) The peritoneal reflection beneath the transected infundibulopelvic ligament is incised to the level of the uterosacral ligament. The uterosacral ligament is a fibrous band that extends from the lateral rectal pillars to the posterior inferior aspect of the uterus. It is less well defined than other pelvic structures, and normal anatomic relationships can help guide the dissection. Small vessels course through the uterosacral ligament, requiring some form of hemostasis to be used when transecting the ligaments.

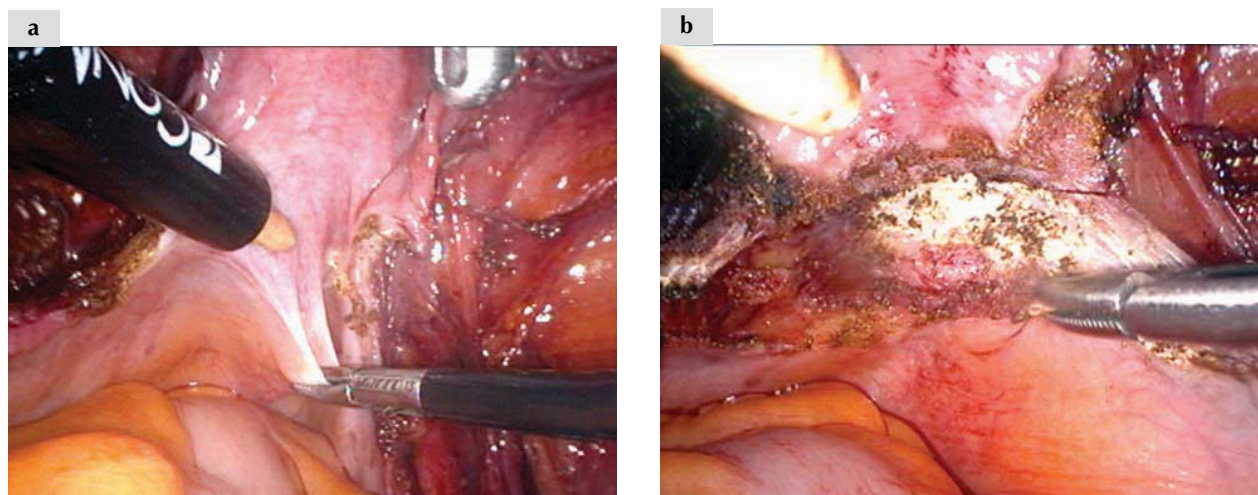

Figure 12.29. Opening the rectovaginal septum.

The rectovaginal septum is entered prior to transecting the uterosacral ligaments. (a) To gain access to this area, the peritoneum above the rectum is first tented outward. It is then incised from each cut edge of peritoneum. (b) Blunt or sharp dissection may also be used to further separate the upper and lower aspects of the peritoneal edges.



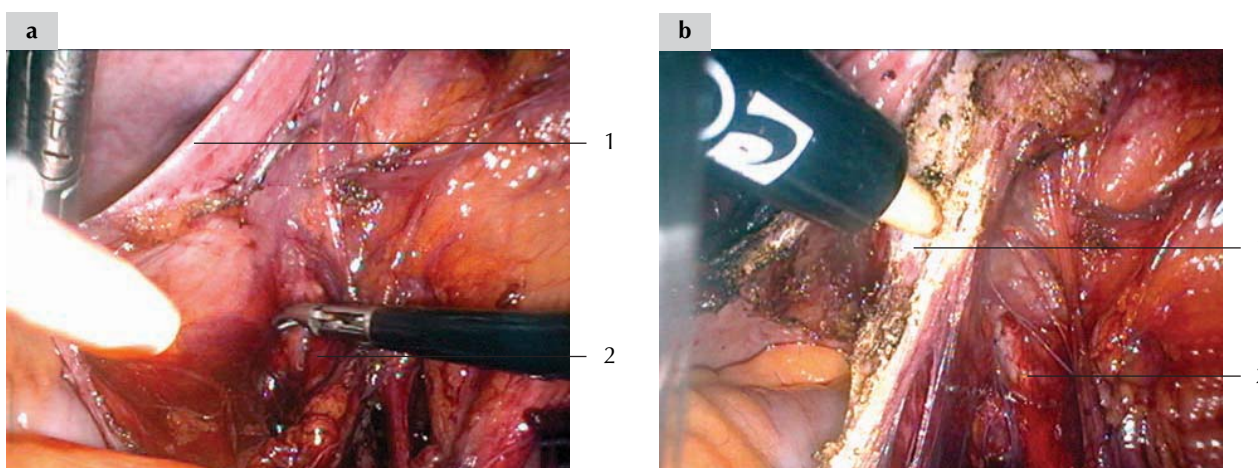

1 – Right uterosacral ligament
2 – Right ureter

1 – Right uterosacral ligament
2 – Right ureter

Figure 12.30. Mobilizing the ureter.

The ureter is reflected laterally to free it from the uterosacral ligament. (a) Careful manipulation with a closed grasping forceps can accomplish lateral mobilization. (b) The uterosacral ligament may be partially or completely transected with cautery, taking care to ensure that the ureter is out of the operative field. Although the argon-beam coagulator is shown here, monopolar and bipolar cautery are also effective methods to transect fibrous tissue.

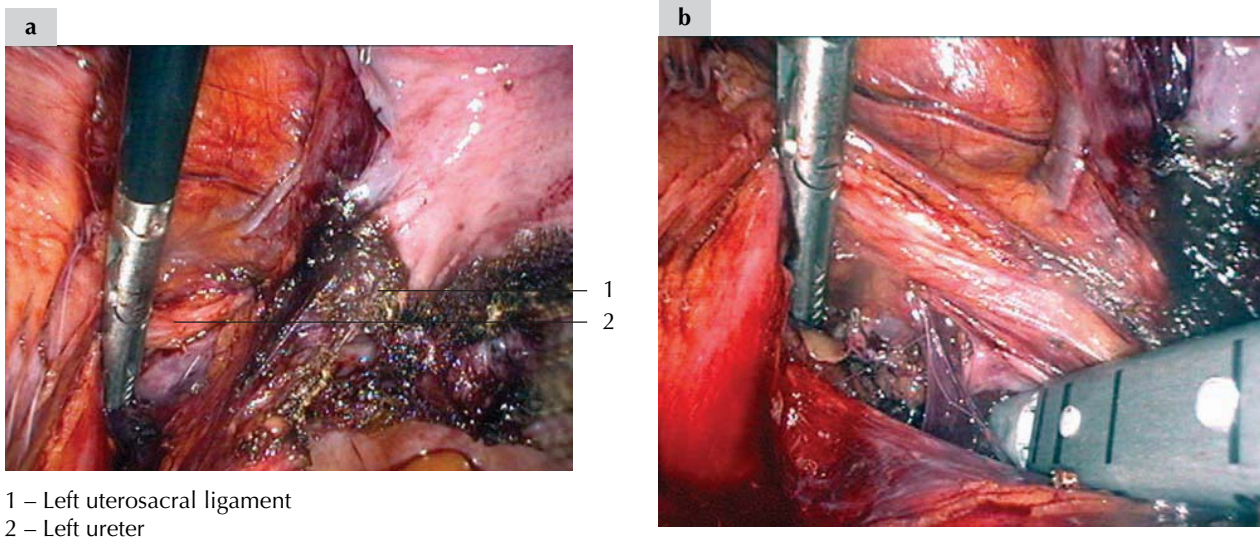

Figure 12.31. Transecting the uterosacral ligament.

(a) The ureter is retracted laterally before transecting the uterosacral ligament. Once the ureter has been sufficiently mobilized, the uterosacral ligament can be transected with cautery (as shown in the previous figure), the harmonic scalpel, LigaSure, or the endoscopic stapler. (b) It is important to ensure that the ureter is completely freed prior to placing any device across the uterosacral ligament.

Parametrial dissection

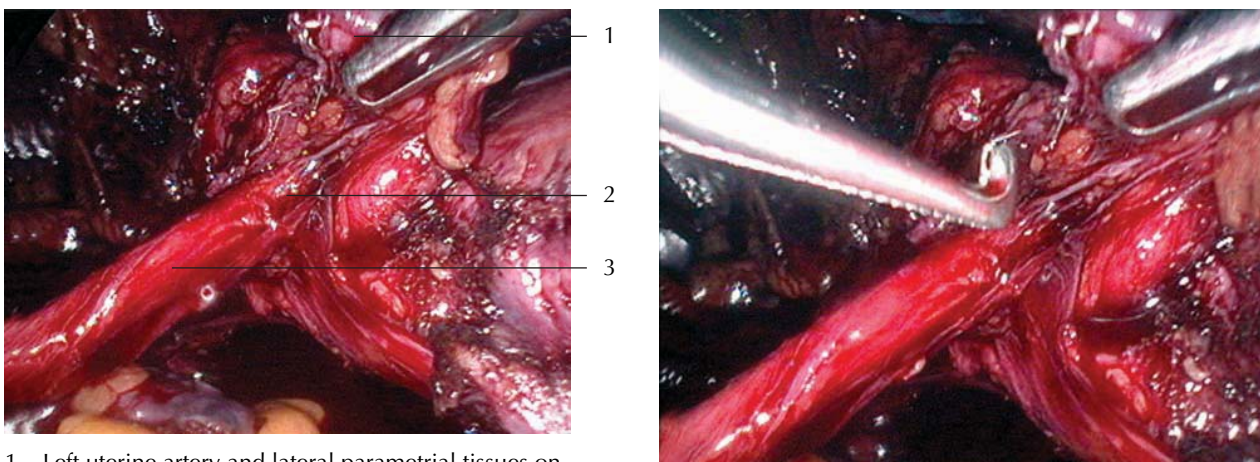

Figure 12.32. Parametrial tunnel.

Figure 12.32. Parametrial tunnel.

At this point in the procedure, the ureter is already partially freed from its surrounding attachments. It has been carefully identified at several points during the procedure thus far – prior to transecting the infundibulopelvic ligament, during the isolation of the uterosacral ligaments, during the pelvic lymphadenectomy, and while ligating the uterine artery. The next step is to release the ureter from the parametrial tunnel and, by so doing, bring the lateral parametrial tissue over the ureter and toward the uterus. This is the most technically complex portion of the procedure. The ligated uterine artery is elevated with a grasping forceps and the ureter is seen heading directly into the parametrium.

Figure 12.33. Instrumentation.

A laparoscopic right-angled clamp (laparoscopic Mixer) is used to dissect the ureter out of the parametrial tunnel, while retracting the lateral parametrial tissue medially over the ureter and toward the uterus. The fine tips of the laparoscopic right-angled clamp are useful during the meticulous dissection that is required during this portion of the procedure.

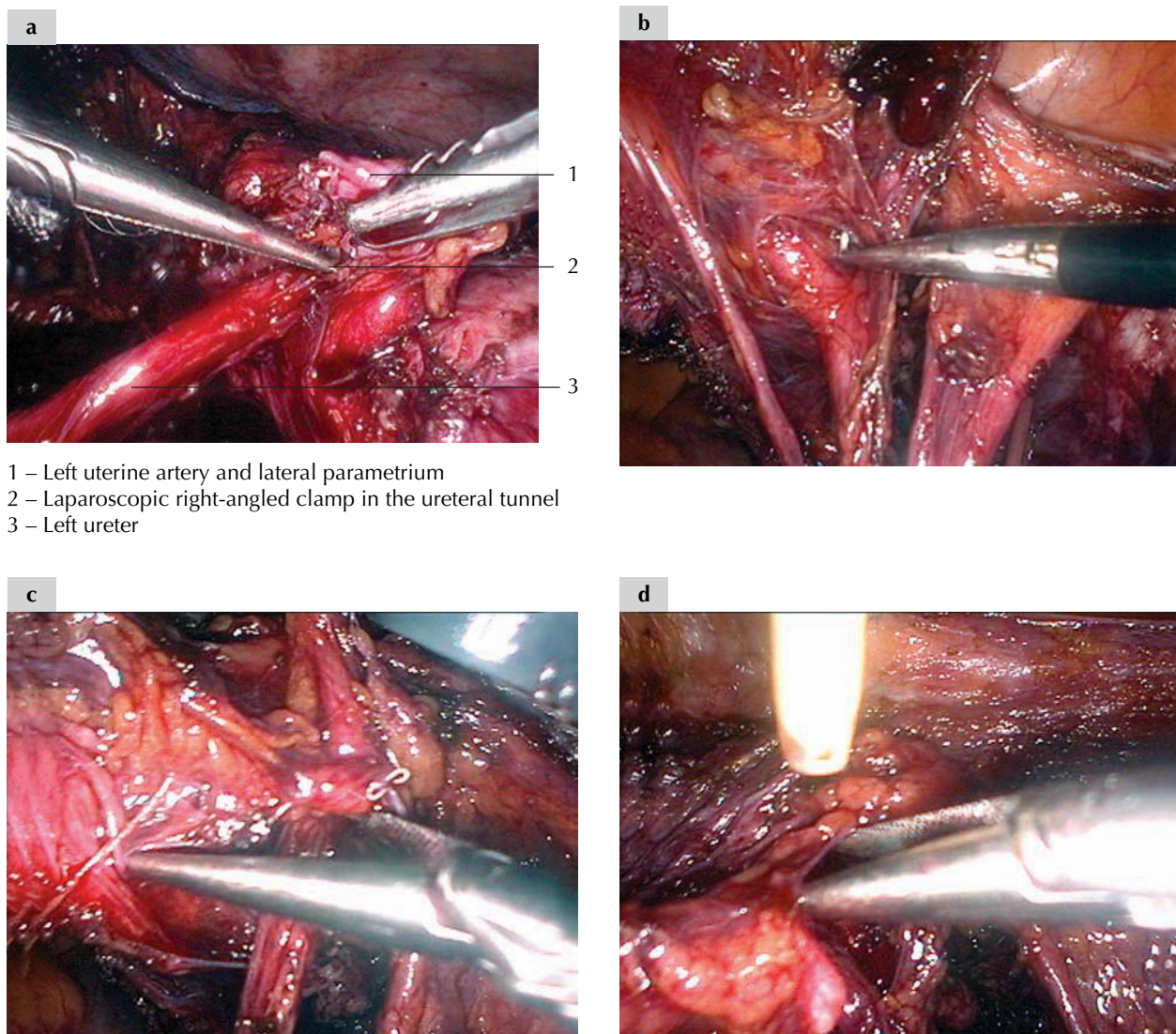

Figure 12.34. Ureteral dissection.

The tip of the laparoscopic right-angled clamp will slide easily on top of the left (a) or right (b) ureter. (c) Opening the tips of the instrument when it is overlying the ureter permits dissection of the parametrial tissues. A variety of instruments can be used to transect the parametrial tissue. Maintaining medial traction is important during this part of the procedure in order to resect as much parametrium as possible. (d) The argon-beam coagulator (ABC) can be activated to transect the parametrial tissue. Other commonly used instruments include the harmonic scalpel, hemostatic clips, or the endoscopic scissors without cautery. The advantage of the ABC and the harmonic scalpel is that thermal spread is minimal, which decreases the likelihood of ureteral injury during this challenging part of the procedure.

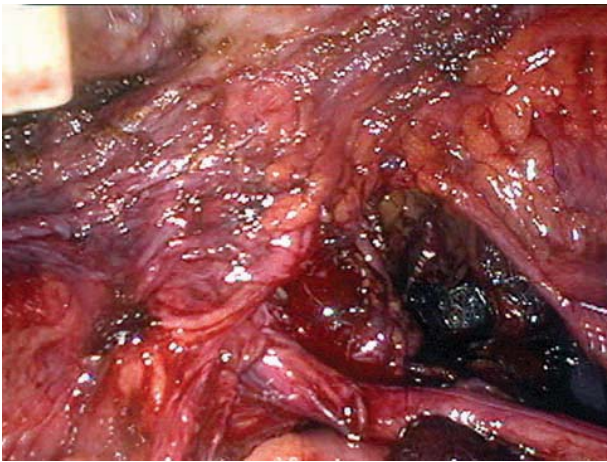

Figure 12.35. Ureteral insertion.

After completely extirpating the ureter from the parametrial tunnel it will insert directly into the urinary bladder. The ureteral dissection can result in devascularization; subsequent complications, such as ureteral stricture or fistula formation; thermal damage; inadvertent ligation; compression; or other unrecognized injury. While the ureter must be freed from the parametrial tunnel as part of the radical hysterectomy, it is not necessary to completely skeletonize the ureter since the vascular supply runs longitudinally along its length. Leaving a bit of areolar tissue on the ureter is advantageous.

Specimen removal

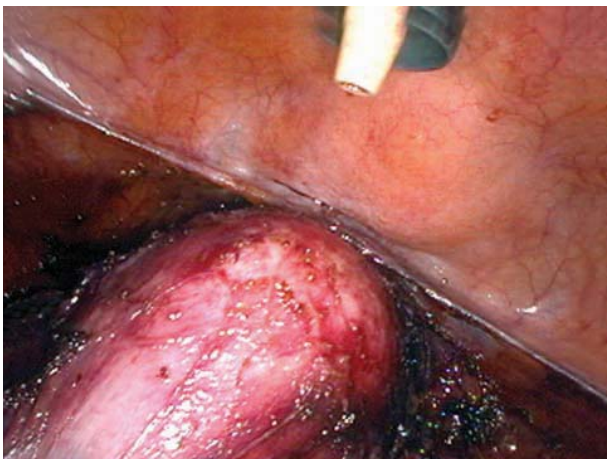

Figure 12.36. Preparing the vagina.

Once the bladder has been fully mobilized and the ureters are directly entering the bladder, the vagina is ready to be incised. A rectal probe or similar device (i.e. sponge stick, ColpoProbe) is placed into the vagina to provide traction and distend the vaginal tube. The anterior wall of the vagina is displaced ventrally with the vaginal/rectal probe in preparation for the vaginal incision.

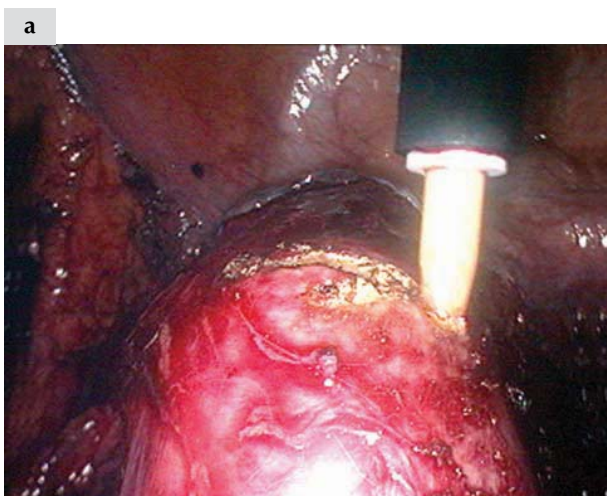

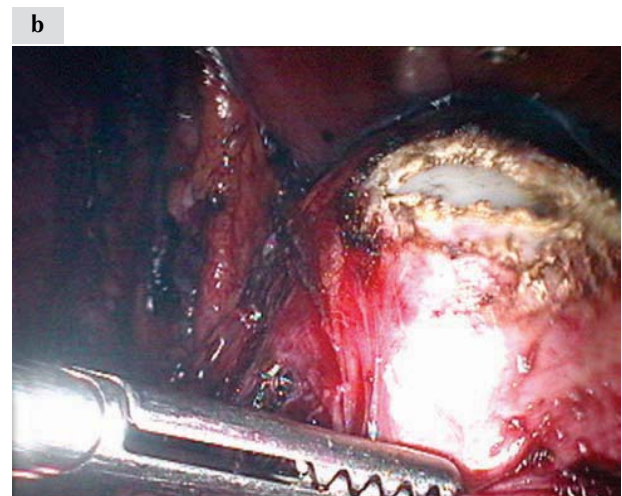

Figure 12.37. Opening the vagina.

(a) The anterior vagina is incised with the argon-beam coagulator. This part of the procedure produces considerable smoke and therefore the trocars should be fully vented. (b) After traversing the full thickness of the vagina, the vaginal/rectal probe appears through the incision.

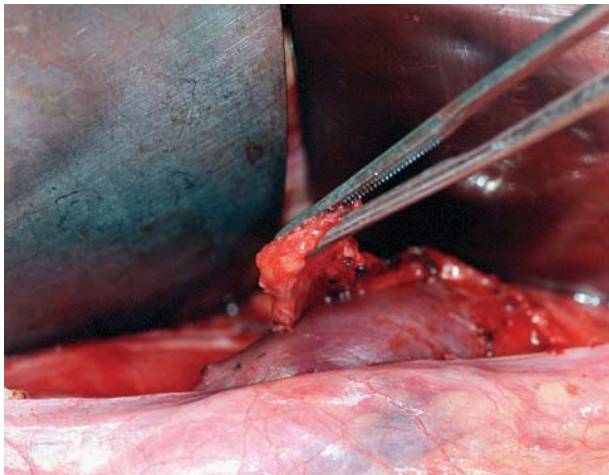

Figure 1.56. Right paracaval dissection.

The dissection is then continued from the bifurcation of the vena cava superiorly. Nodal removal continues in a systematic fashion either from lateral to medial or vice versa, but not directly over the vena cava. Unlike other vascular structures, small perforating vessels can branch directly off the anterior surface of the vena cava. Hemostatic clips are placed on the lateral and medial border of the nodal tissues, and gentle dissection is used to approximate the two edges of the dissection.



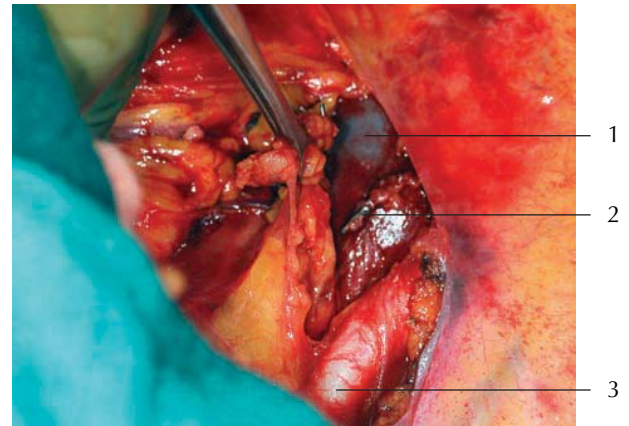

- 1 – Inferior vena cava
- 2 – Ligated 'fellow's vein'
- 3 – Right common iliac artery

Figure 1.57. Vascular pitfalls.

When dissecting the distal vena cava, a constant small perforating vein is often encountered anteriorly and is affectionately referred to as the 'fellow's vein'. Careful dissection will allow this vein to be clipped prior to causing bothersome hemorrhage. More proximally, one must be on the lookout for an accessory renal artery, which may cross the vena cava anteriorly. The intervening aortocaval tissue is removed as well, sparing the lumbar vessels.



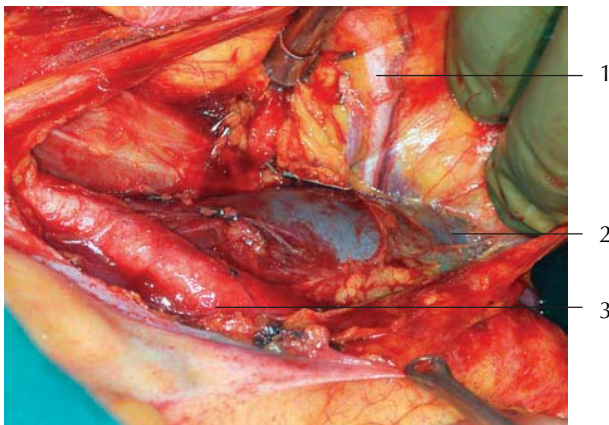

- 1 – Right ureter
- 2 – Inferior vena cava
- 3 – Right common iliac artery

Figure 1.58. Low paraaortic nodal dissection.

The lower right paraaortic nodes have been removed to the level of the inferior mesenteric artery, seen later. This level of dissection provides an adequate sampling for patients with endometrial cancer. For ovarian cancer, the lymphatic drainage follows the course of the ovarian veins, and nodal sampling needs to be continued to the renal vessels. The ureter is retracted laterally from the vena cava and aorta.

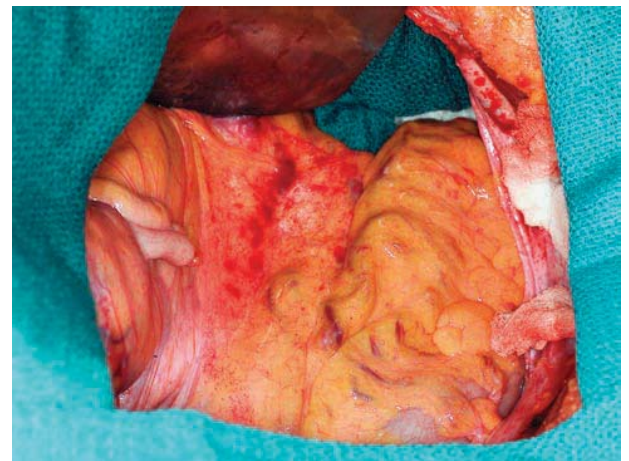

Figure 1.59. Left peritoneal incision.

The left paraaortic lymph nodes can be approached laterally or medially. More commonly in laparoscopy, the left side is approached by extending the peritoneal incision for the right-sided dissection across the midline, superiorly and inferiorly. At laparotomy, a lateral approach is often more simple due to the origin of the inferior mesenteric artery from the left anterior aspect of the aorta. The lateral approach can be performed as a continuation of the left-sided pelvic node dissection or de novo lateral to the sigmoid colon.

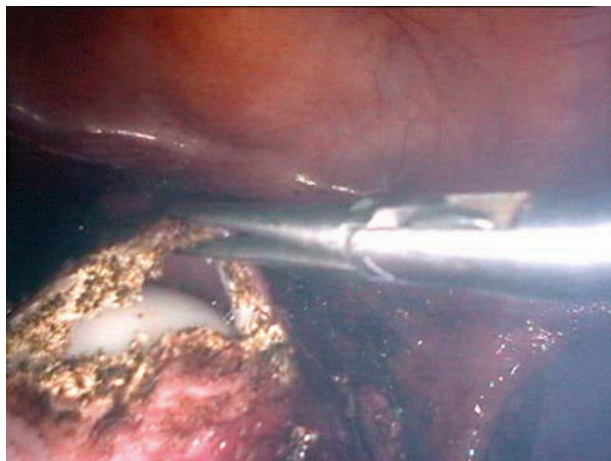

**Figure 12.38. Traction.**

After extending the incision, a strong clamp should be placed on the anterior vaginal wall to provide traction while the remainder of the vagina is opened. In this figure, a laparoscopic tenaculum has been placed on the anterior vaginal wall and the vaginal/rectal probe is still in the vagina. Traction is important to maintain tissue tension while the lower vagina is separated from the specimen.

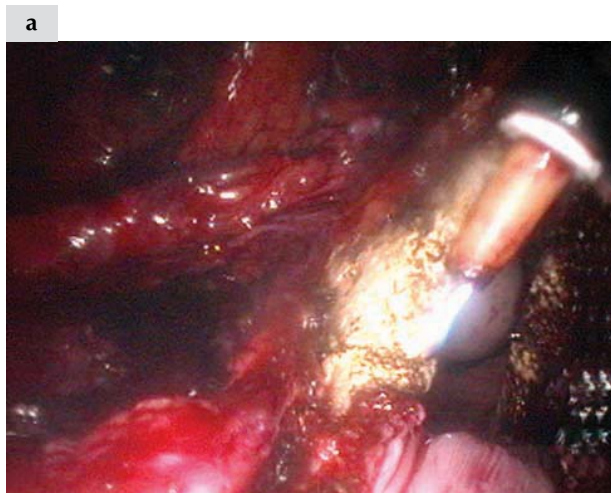

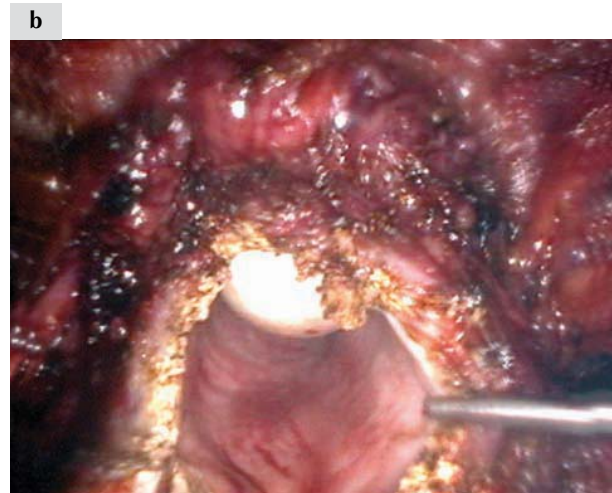

**Figure 12.39a,b. Circumscribing the vagina.**

The vaginal incision is continued in both directions, as shown in these images. The lateral aspects of the vagina are incised before continuing to the posterior side, which is the most difficult area to safely transect. Part of the intricacy stems from the fact that more carbon dioxide escapes as the vagina is opened further. To prevent the escape of carbon dioxide, the rectal/vaginal probe is removed and the second assistant places a moist laparotomy pad into the vagina. This is usually effective in maintaining pneumoperitoneum. Additionally, two carbon dioxide insufflators are used throughout the procedure to preserve stable intraabdominal pressures.

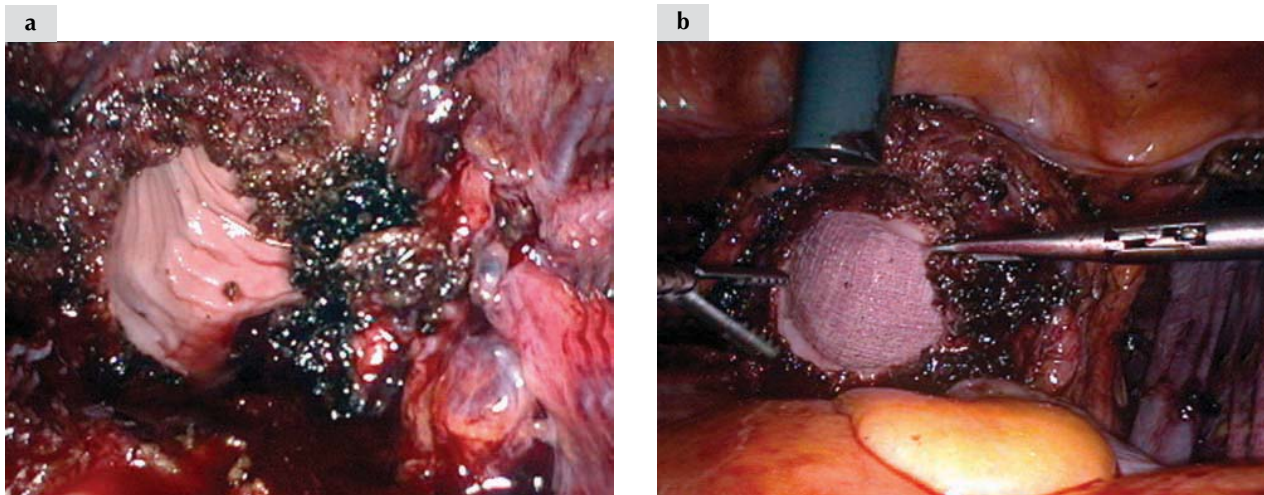

Figure 12.40. Vaginal cuff.

(a) Once the vagina has been completely circumscribed, the specimen is free and the lumen of the vagina can be seen through the pelvis. (b) At this point, if not sooner, the pneumoperitoneum will be lost and the vagina is closed off with a laparotomy pad or large sponge to prevent the egress of carbon dioxide. A laparoscopic grasper is used for traction on the vaginal cuff to maintain patency while the specimen is removed transvaginally.



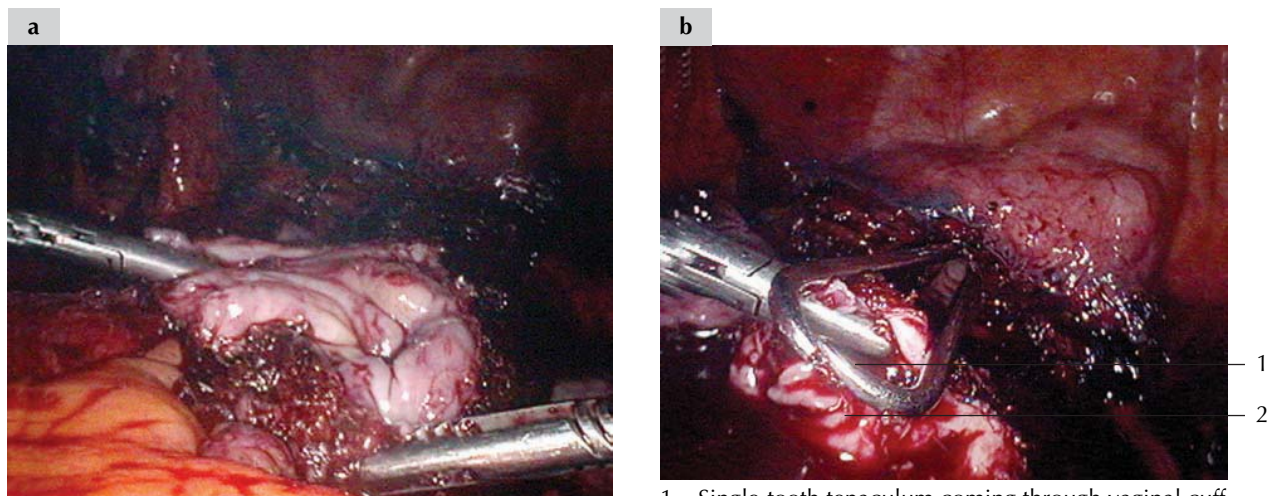

1 – Single-tooth tenaculum coming through vaginal cuff
2 – Cervical os

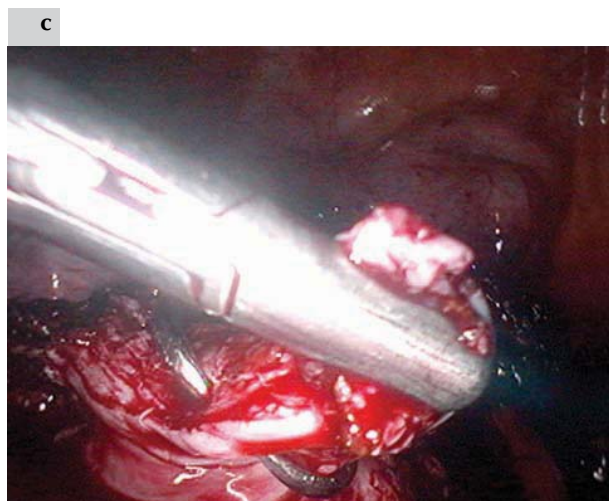

Figure 12.41. Specimen removal.

The specimen is grasped by the cervix or lower uterine segment with a laparoscopic forceps. (a) The cervical os is seen rotated toward the laparoscope. (b) The second assistant, who stands between the patient's legs, places a single-tooth tenaculum through the vagina. (c) The specimen is then grasped at or near the cervix and drawn through the vagina. Once removed, the specimen is sent for routine pathologic analysis. Frozen section is not necessary unless there is concern for a close vaginal margin, and an additional portion of the upper vagina could be resected if need be.

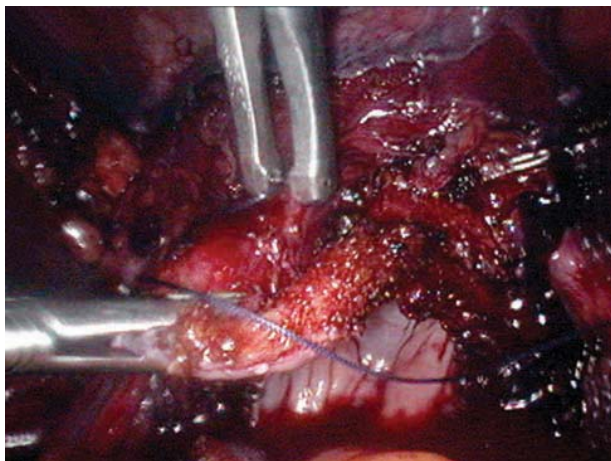

Figure 12.42. Closing the vaginal cuff.

An endoscopic suture device (EndoStitch, US Surgical Corp., Norwalk, CT) is used to close the vaginal cuff. This device features a suture attached to the midportion of a needle that is sharp at both ends. The vaginal cuff is grasped with a forceps and the EndoStitch, in the closed position, is inserted through the suprapubic trocar. A slipknot is tied on the end of the suture and is inserted into the pelvis along with the instrument. It is our practice to close the vaginal cuff from anterior to posterior, although other practitioners may close the cuff from side to side.

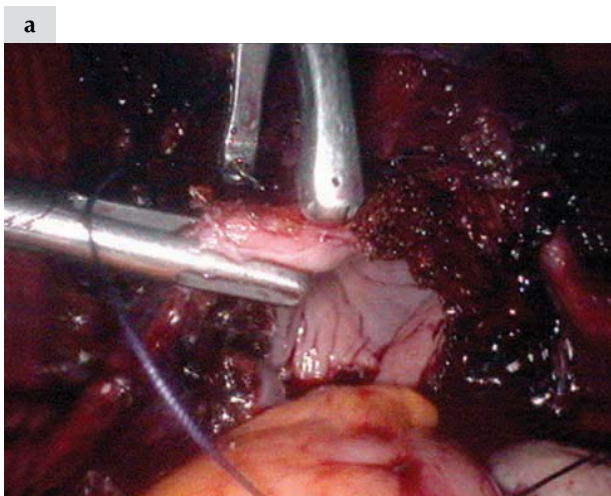

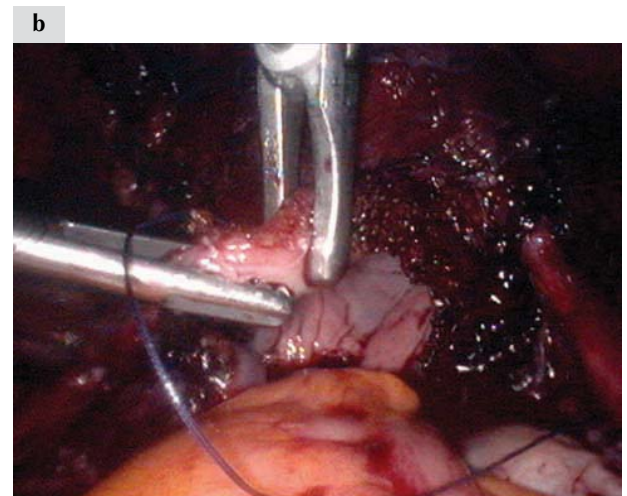

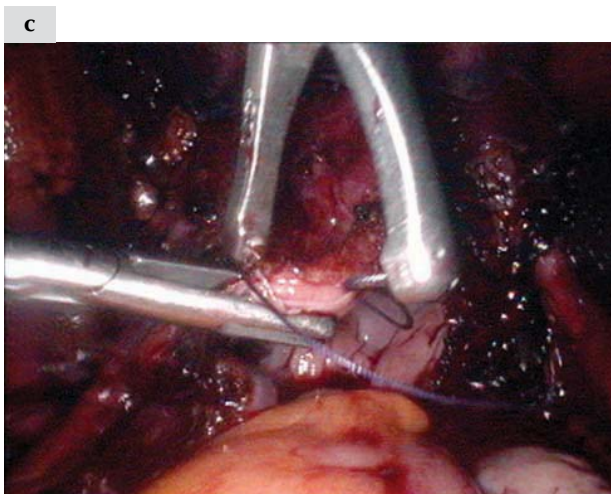

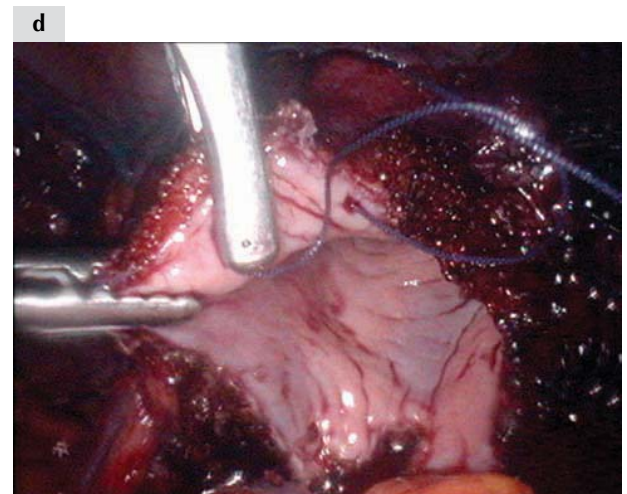

Figure 12.43. Suturing the apex.

The EndoStitch is opened (a) and the needle is placed through the top of the vagina (b) from outside to inside. (c) The needle is transferred to the opposite jaw of the EndoStitch and brought out the other side of the vagina. (d) The needle is then placed directly back through the vaginal cuff from inside to outside at a position a few millimeters away from where it was brought through.

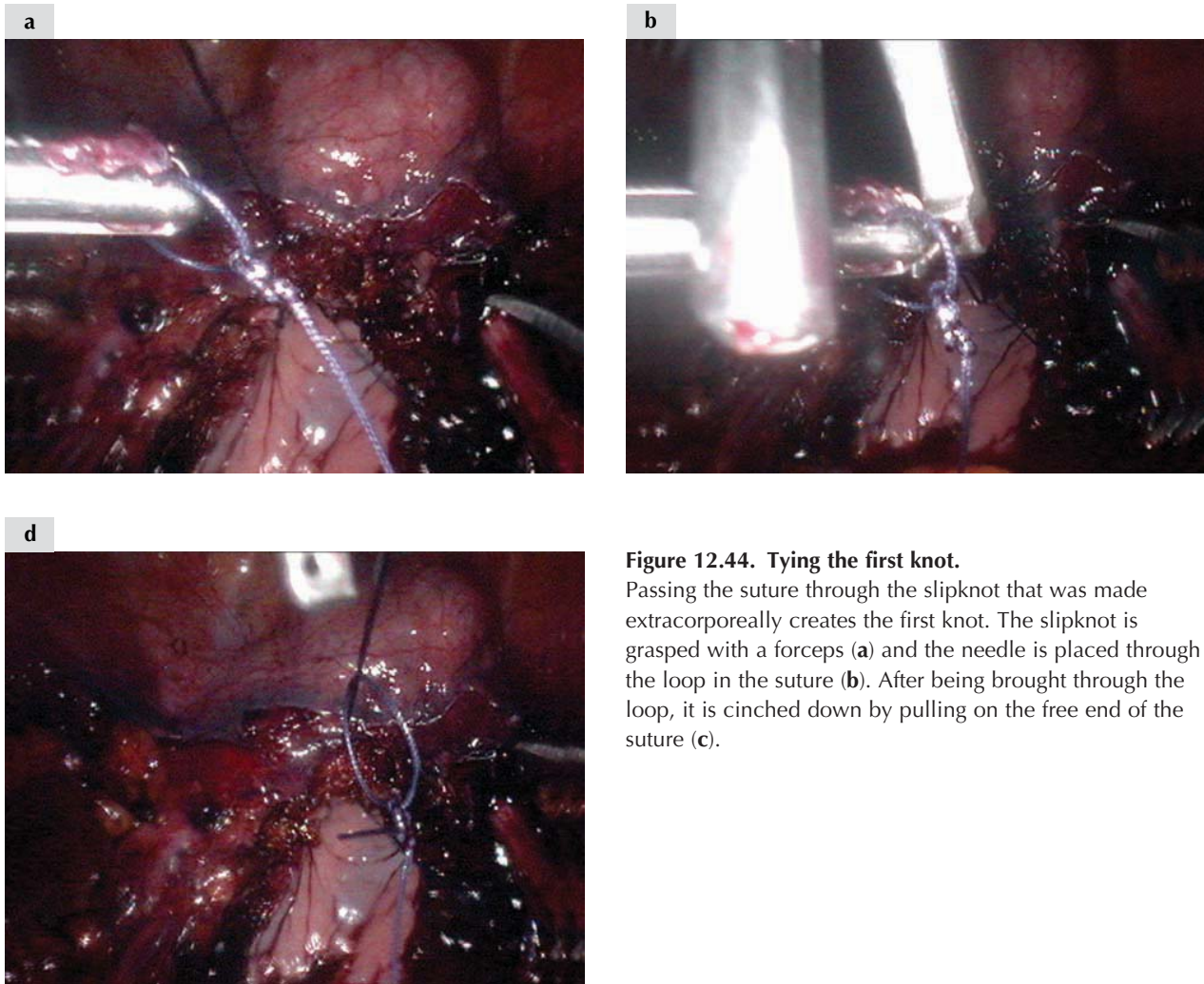

Figure 12.44. Tying the first knot.

Passing the suture through the slipknot that was made extracorporeally creates the first knot. The slipknot is grasped with a forceps (a) and the needle is placed through the loop in the suture (b). After being brought through the loop, it is cinched down by pulling on the free end of the suture (c).

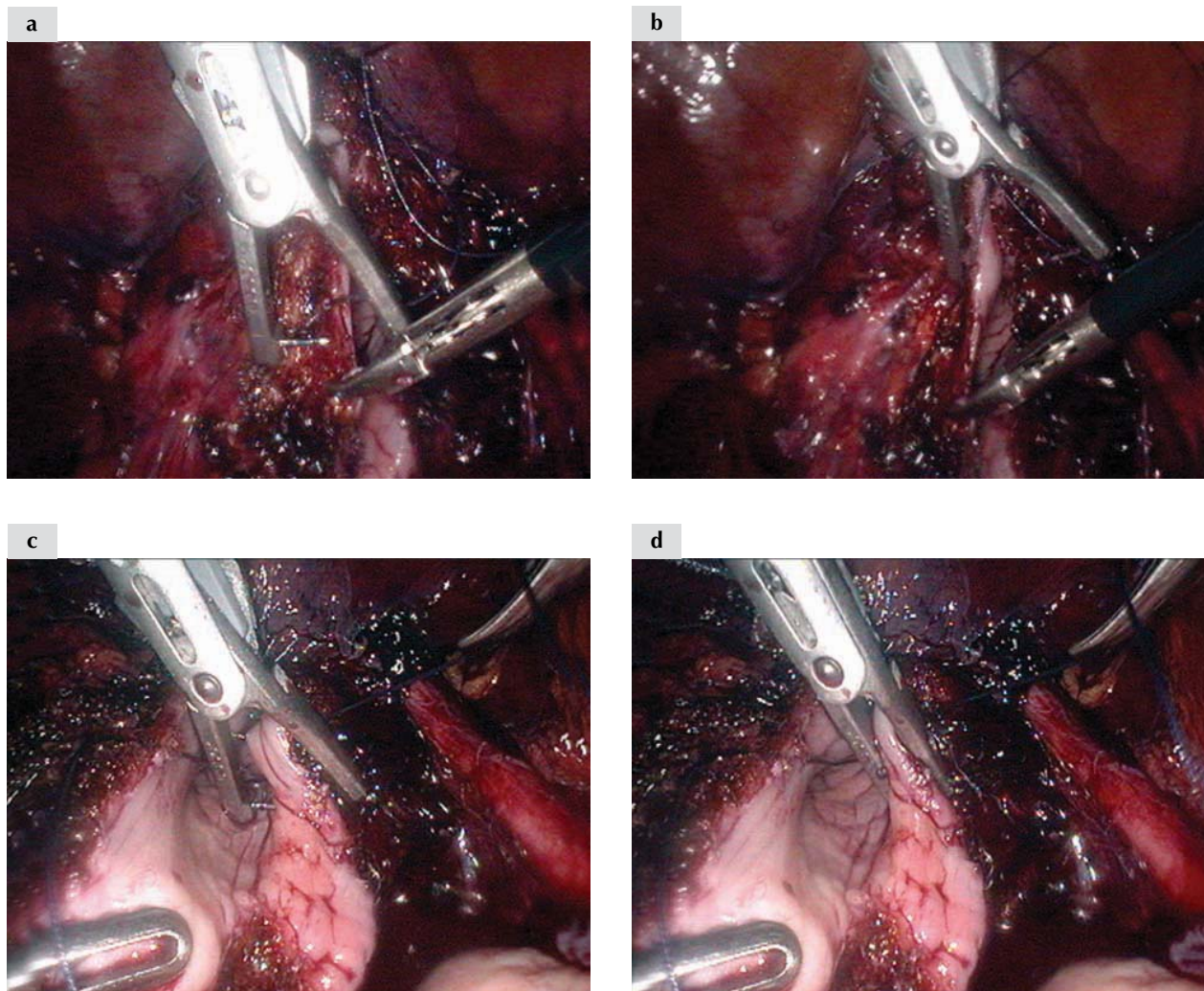

Figure 12.45. Continuing the closure.

Traction is held with the previously placed sutures. Passing the suture from side to side with the EndoStitch closes the midportion of the vaginal cuff. The needle is passed from the peritoneal side of the vagina (a) into the luminal side of the vagina (b). It is then transferred back to the opposite jaw to be ready for placement through the other side of the vagina (c). It is placed into the contralateral vaginal wall and brought out the other side by toggling the needle between the two jaws (d).

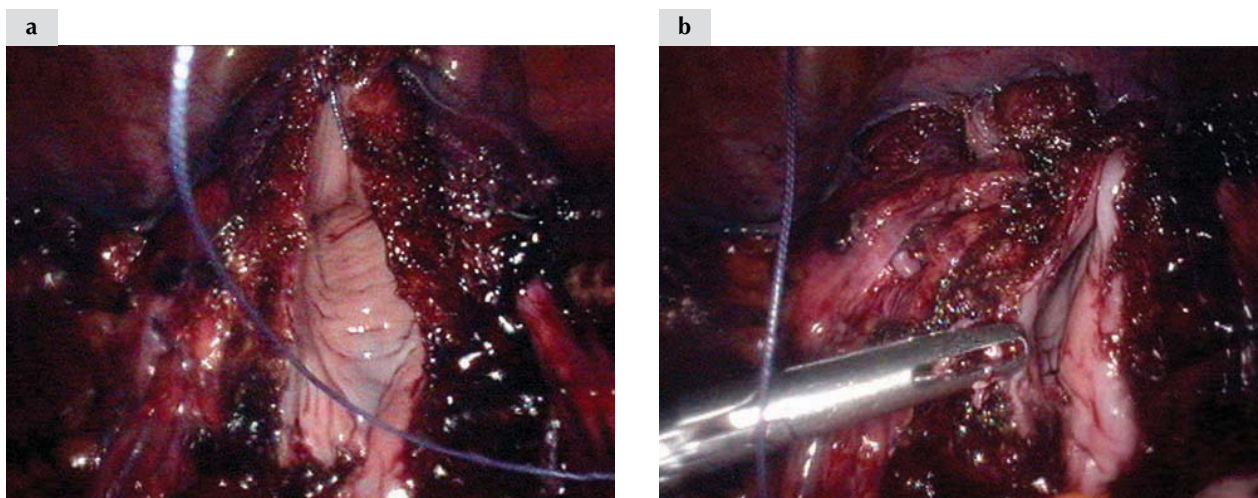

Figure 12.46. Progressive closure.

Using the technique described in the previous figures, the vaginal cuff is progressively closed from anterior to posterior. Contrast (a) and (b) to appreciate the sequential closure of the vaginal cuff.

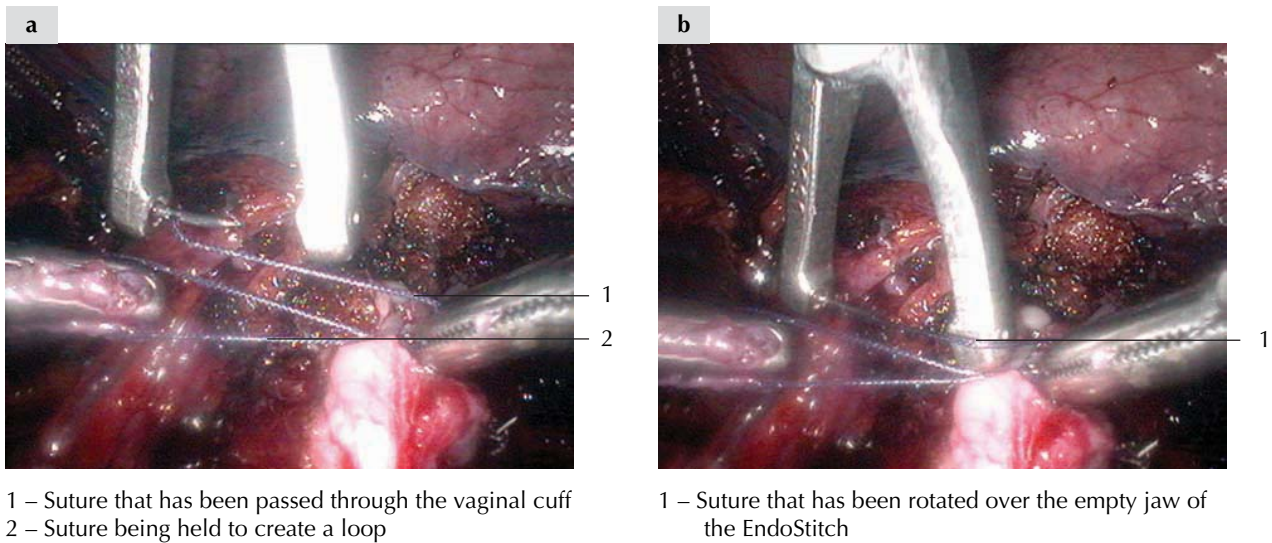

Figure 12.47. Tying the last knot.

(a) The knot at the posterior aspect of the vaginal cuff is created by initially having the first assistant grasp the suture before pulling it completely through the vagina to create a loop. (b) The EndoStitch is then rotated so that the suture crosses over the empty jaw of the instrument.

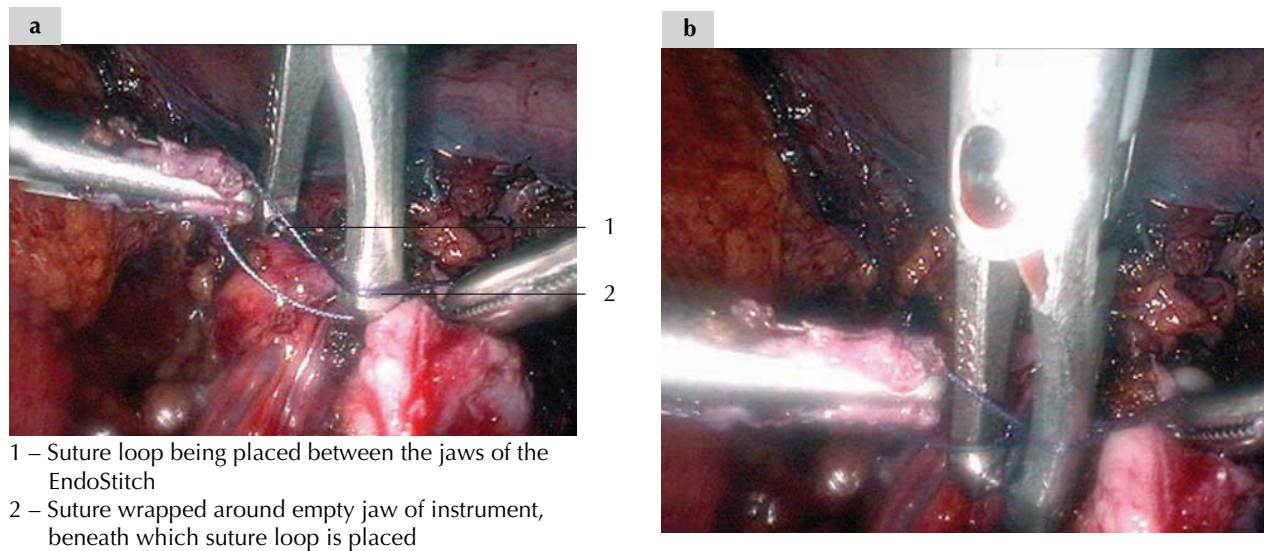

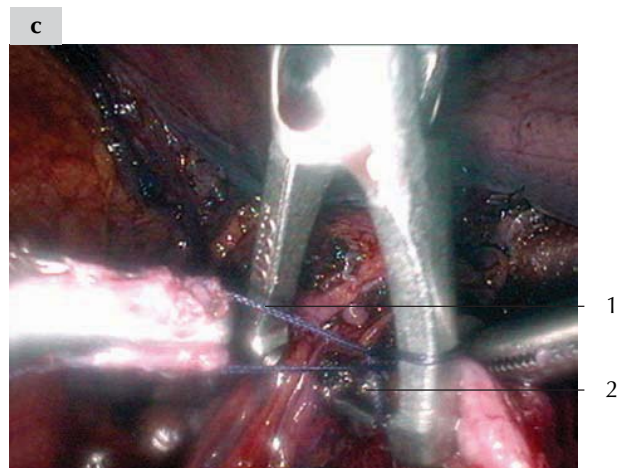

Figure 12.48. Passing the suture.

(a, b) The loop is then brought in between the jaws of the instrument and the needle is passed beneath the suture loop. (c) The needle is then withdrawn on the other side and brought out through an internal loop, which creates a flat knot.

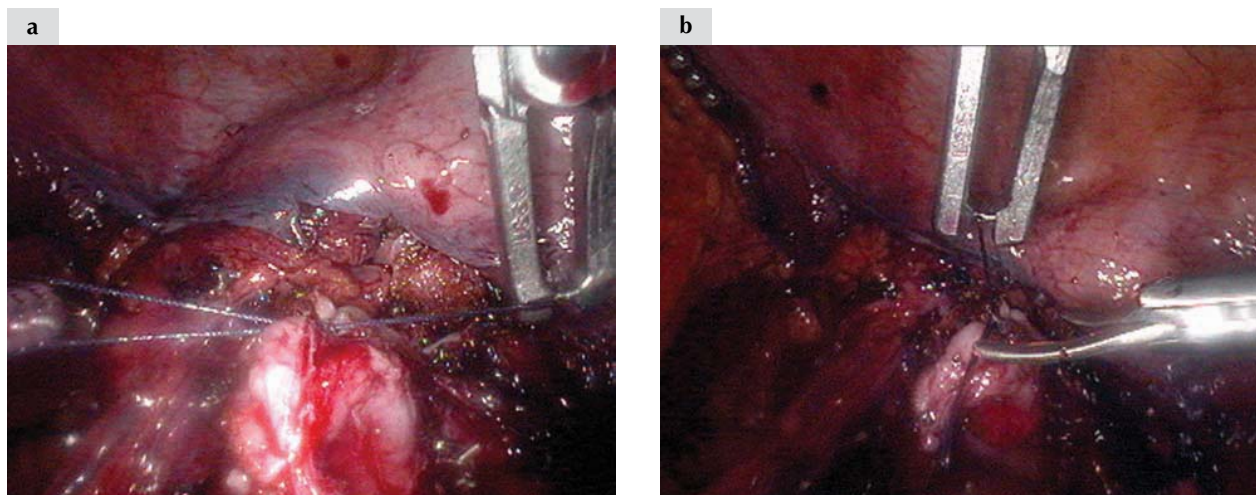

Figure 12.49. Finishing the closure.

(a) After completing the knot, the ends of the suture are pulled in opposite directions to cinch it down. (b) Once three to four intracorporeal knots have been placed, the suture is cut with the endoscopic scissors and the EndoStitch is removed.

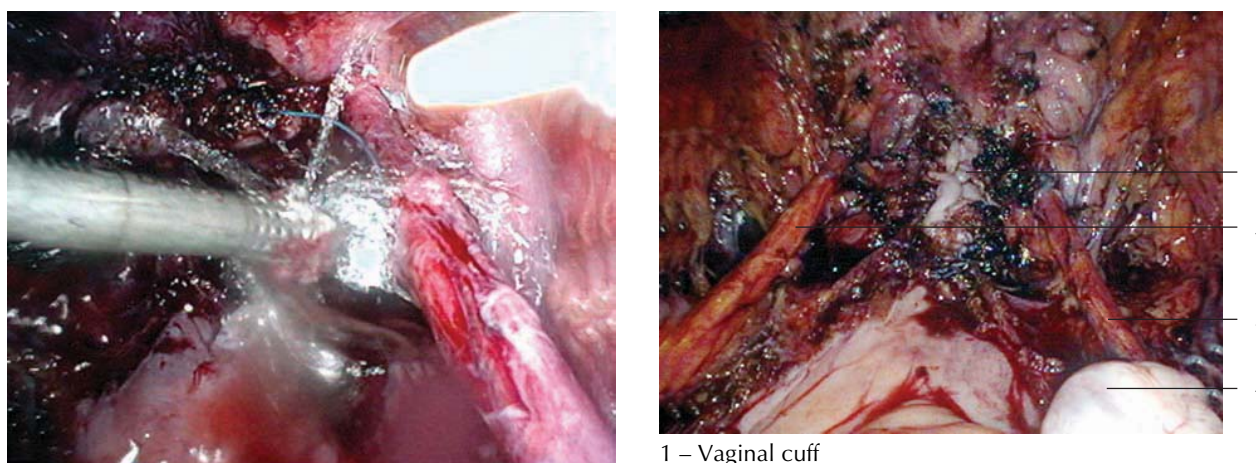

Figure 12.50. Irrigation.

At the completion of the procedure, the pelvis is copiously irrigated and suctioned to assess hemostasis. All vascular pedicles are closely examined and hemostasis may be achieved with a combination of coagulation, hemostatic clips, and sutures as necessary.



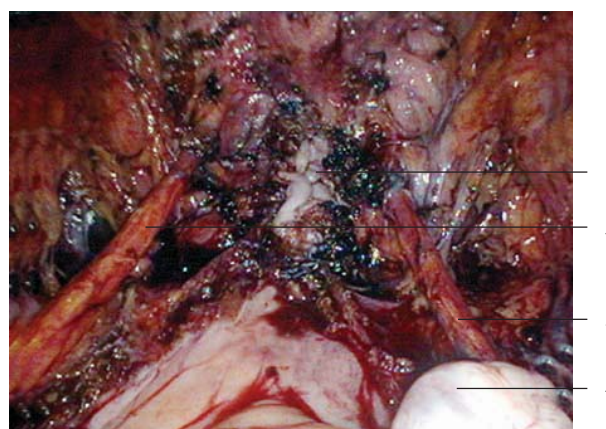

- 1 – Vaginal cuff
- 2 – Left ureter
- 3 – Right ureter
- 4 – Right ovary

Figure 12.51. Completed procedure.

Both ureters can be seen directly entering the urinary bladder, and the vaginal cuff has been closed laparoscopically. If the ovaries have not been removed, they are restored to their normal anatomic location and may be sutured to the pelvic peritoneum at the discretion of the operator. Some practitioners will transpose the ovaries out of the pelvis in a premenopausal patient, but this decision should be individualized as discussed previously.

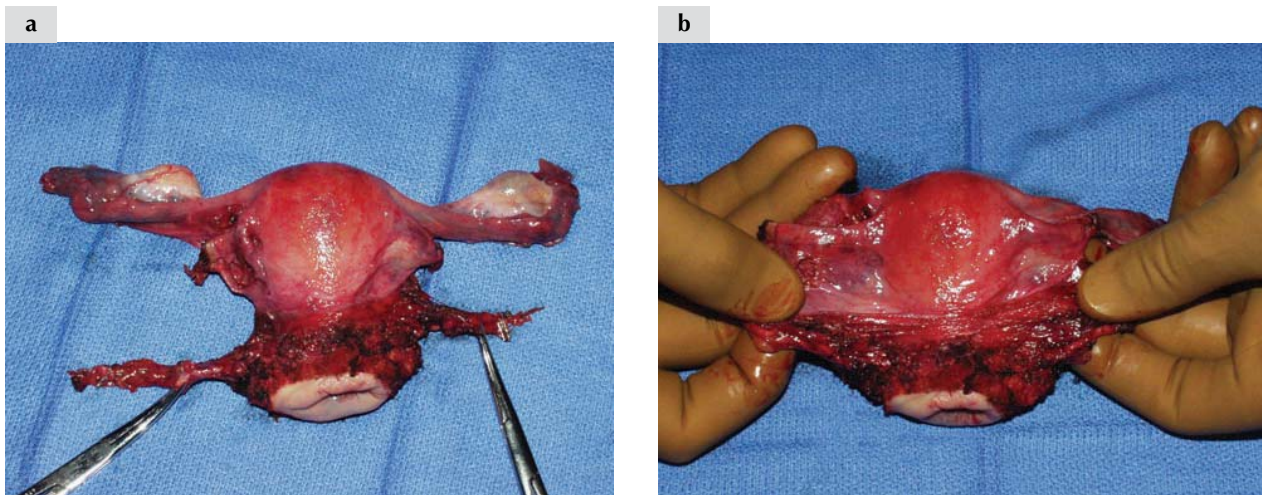

Figure 12.52. Specimen.

This is the laparoscopic radical hysterectomy specimen. The procedure was performed on an older patient and therefore the ovaries were removed along with the main specimen. Contrasting (a) and (b) illustrates the ordinary appearance of the parametrium, which without stretch is very unimpressive. Substantial effort is made in a radical hysterectomy to resect as much of the parametrium as possible. When placed on tension, the resected parametrial tissues become readily apparent.

References

1. Sedlis A, Bundy BN, Rotman MZ et al. A randomized trial of pelvic radiation therapy versus no further therapy in selected patients with stage IB carcinoma of the cervix after radical hysterectomy and pelvic lymphadenectomy: a Gynecologic Oncology Group Study. *Gynecol Oncol* 1999;73:177–83.
2. Peters WA 3rd, Liu PY, Barrett RJ 2nd et al. Concurrent chemotherapy and pelvic radiation therapy compared with pelvic radiation therapy alone as adjuvant therapy after radical surgery in high-risk early-stage cancer of the cervix. *J Clin Oncol* 2000;18:1606–13.
3. Keys HM, Bundy BN, Stehman FB et al. Cisplatin, radiation, and adjuvant hysterectomy compared with radiation and adjuvant hysterectomy for bulky stage IB cervical carcinoma. *N Engl J Med* 1999;340:1154–61.
4. Mariani A, Webb MJ, Keeney GL et al. Role of wide/radical hysterectomy and pelvic lymph node dissection in endometrial cancer with cervical involvement. *Gynecol Oncol* 2001;83:72–80.
5. Sartori E, Gadducci A, Landoni F et al. Clinical behavior of 203 stage II endometrial cancer cases: the impact of primary surgical approach and of adjuvant radiation therapy. *Int J Gynecol Cancer* 2001;11:430–7.
6. Gemignani ML, Curtin JP, Zelmanovich J et al. Laparoscopic-assisted vaginal hysterectomy for endometrial cancer: clinical outcomes and hospital charges. *Gynecol Oncol* 1999;73:5–11.
7. Malur S, Possover M, Michels W, Schneider A. Laparoscopic-assisted vaginal versus abdominal surgery in patients with endometrial cancer – a prospective randomized trial. *Gynecol Oncol* 2001;80:239–44.
8. Nezhat CR, Burrell MO, Nezhat FR et al. Laparoscopic radical hysterectomy with paraaortic and pelvic node dissection. *Am J Obstet Gynecol* 1992;166:864–5.
9. Spirtos NM, Eisenkop SM, Schlaerth JB, Ballon SC. Laparoscopic radical hysterectomy (type III) with aortic and pelvic lymphadenectomy in patients with stage I cervical cancer: surgical morbidity and intermediate follow-up. *Am J Obstet Gynecol* 2002;187:340–8.
10. Xu H, Chen Y, Li Y et al. Complications of laparoscopic radical hysterectomy and lymphadenectomy for invasive cervical cancer: experience based on 317 procedures. *Surg Endosc* 2007;21:960–4.
11. Sutton GP, Bundy BN, Delgado G et al. Ovarian metastases in stage IB carcinoma of the cervix: a Gynecologic Oncology Group study. *Am J Obstet Gynecol* 1992;166:50–3.
12. Natsume N, Aoki Y, Kase H et al. Ovarian metastasis in stage IB and II cervical adenocarcinoma. *Gynecol Oncol* 1999;74:255–8.
13. Landoni F, Zanagnolo V, Lovato-Diaz L et al; Cooperative Task Force. Ovarian metastases in early-stage cervical cancer (IA2-IIA): a multicenter retrospective study of 1965 patients (a Cooperative Task Force study). *Int J Gynecol Cancer* 2007;17:623–8.
14. Shimada M, Kigawa J, Nishimura R et al. Ovarian metastasis in carcinoma of the uterine cervix. *Gynecol Oncol* 2006; 101:234–7.
15. Feeney DD, Moore DH, Look KY et al. The fate of the ovaries after radical hysterectomy and ovarian transposition. *Gynecol Oncol* 1995;56:3–7.

16. Buekers TE, Anderson B, Sorosky JI, Buller RE. Ovarian function after surgical treatment for cervical cancer. *Gynecol Oncol* 2001;80:85–8.
17. Chambers SK, Chambers JT, Holm C et al. Sequelae of lateral ovarian transposition in unirradiated cervical cancer patients. *Gynecol Oncol* 1990;39:155–9.
18. Anderson B, LaPolla J, Turner D et al. Ovarian transposition in cervical cancer. *Gynecol Oncol* 1993;49:206–14.
19. Jensen JK, Lucci JA 3rd, DiSaia PJ et al. To drain or not to drain: a retrospective study of closed-suction drainage following radical hysterectomy with pelvic lymphadenectomy. *Gynecol Oncol* 1993; 51:46–9.
20. Lopes AD, Hall JR, Monaghan JM. Drainage following radical hysterectomy and pelvic lymphadenectomy: dogma or need? *Obstet Gynecol* 1995;86:960–3.

13 Laparoscopically assisted vaginal radical hysterectomy

Michel Roy, Marie Plante, and Marie-Claude Renaud

The vaginal radical hysterectomy was first described by Schauta¹ at the beginning of the 20th century. It had the advantage of a significantly lower mortality rate than the abdominal radical hysterectomy championed by Wertheim; however, a few years later, Wertheim² reported a better survival rate with his abdominal approach. Thus, the vaginal route fell into disfavor. In the 1940s, pelvic lymphadenectomy became part of the standard of care in the surgical treatment of cervical cancer. Obviously, the vaginal approach alone could not accommodate that new standard. This changed when Mitra³ proposed the use of bilateral flank incisions to perform a retroperitoneal lymph node dissection, followed by the vaginal radical hysterectomy. However, the technique was more complicated than the abdominal approach alone and was not esthetically appealing; therefore, it did not gain popularity in North America. With the subsequent development of laparoscopic techniques to perform a complete pelvic and paraaortic lymph node dissection,⁴ and the experience of vaginal surgery specialists, particularly Professor Daniel Dargent in France, the Schauta operation suddenly enjoys a renewed interest in the gynecologic oncology community and has regained acceptance as an attractive and efficient alternative to the standard abdominal approach.

Advantages of the laparoscopically assisted vaginal radical hysterectomy (LAVRH) include the absence of

an abdominal incision, shorter hospital stay, and lower morbidity.⁵ Studies have shown that the specimen removed after an LAVRH is satisfactory. Furthermore, if positive lymph nodes are identified at laparoscopy, one has the option of offering patients combined chemotherapy and radiation therapy without having submitted them to a major laparotomy. Lastly, and perhaps more importantly, since there is a definite learning curve before one becomes comfortable with vaginal radical surgery,⁶ the skills gained in LAVRH help the surgeon to offer selected young patients the more conservative fertility-preserving vaginal radical trachelectomy,^{7,8} which is a modification of the Schauta–Amreich procedure (see Chapter 14). In this chapter, we will review the technique for LAVRH.

Vaginal radical surgery requires the surgeon to master laparoscopic surgery in order to conduct a complete laparoscopic lymph node dissection. At the completion of the lymphadenectomy, the paravesical and pararectal spaces are defined laparoscopically. This dissection is helpful to facilitate the transection of the uterine artery, after clipping or cauterization, at its origin from the internal iliac artery. The distal parametrial tissue, potentially bearing lymph nodes, is also removed to reduce the extent of the parametrectomy required vaginally.

Laparoscopic preparation



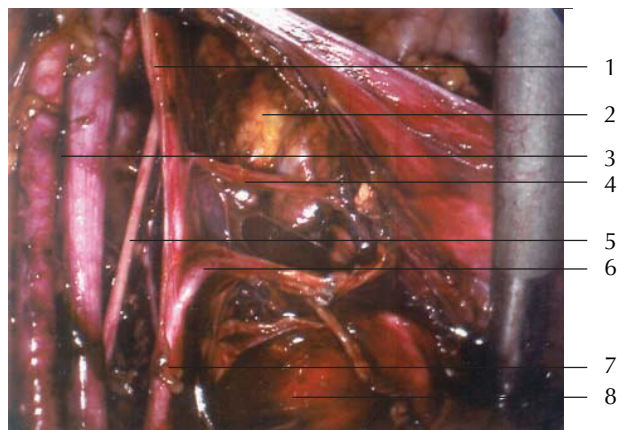

- 1 – Obliterated left umbilical artery
- 2 – Left paravesical space
- 3 – Left external iliac vessels
- 4 – Left superior vesical artery
- 5 – Left obturator nerve
- 6 – Left uterine artery
- 7 – Left internal iliac artery
- 8 – Left pararectal space

Figure 13.1. Laparoscopic preparation of the spaces.

After a complete pelvic lymphadenectomy, the pararectal and the paravesical spaces are opened laparoscopically. Shown here are the pelvic spaces in relation to the normal anatomic pelvic structures. The paravesical space is opened between the obliterated umbilical artery and the pelvic sidewall. Blunt dissection can then be used to gain access more medially. The pararectal space is opened between the ureter and the hypogastric artery.



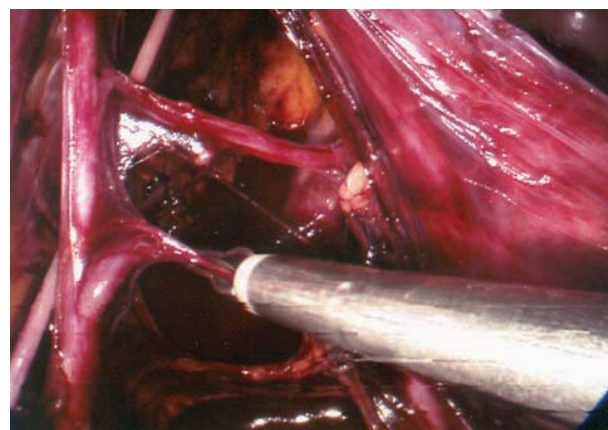

Figure 13.2. Laparoscopic ligation of the uterine artery.

The uterine artery is transected at its origin from the internal iliac artery. This can be performed with bipolar electrocautery (as shown in the figure), hemoclips, staplers, or suture ligatures.



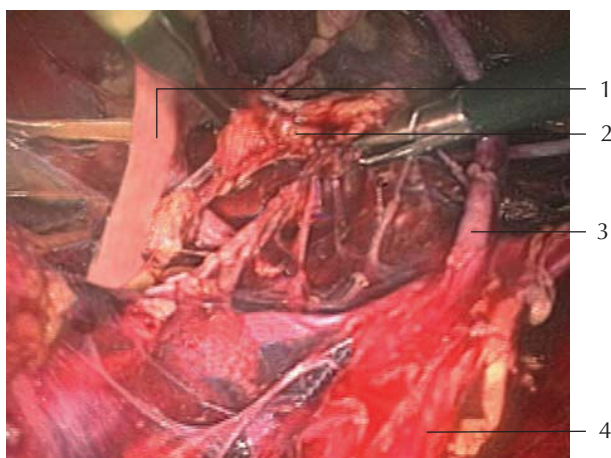

- 1 – Left obturator nerve
- 2 – Parametrium
- 3 – Left obturator artery
- 4 – Left internal iliac artery, retracted medially

Figure 13.3. Laparoscopic parametrectomy.

The connective tissue of the parametrium, potentially containing lymph nodes, is gently dissected and removed using mostly blunt dissection with electrocautery as needed.

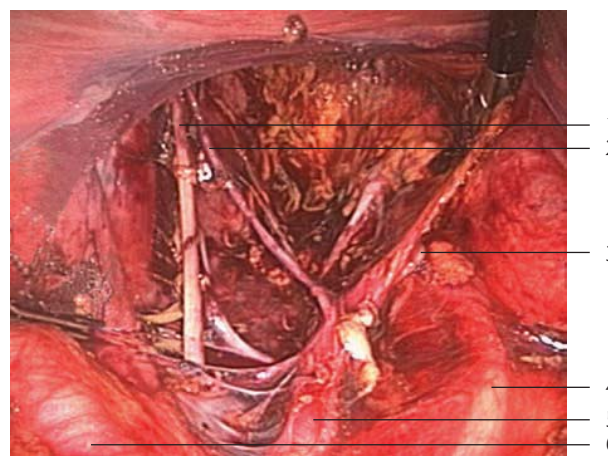

- 1 – Left obturator nerve
- 2 – Left obturator artery
- 3 – Left uterine artery
- 4 – Left ureter
- 5 – Left internal iliac artery
- 6 – Left external iliac artery

Figure 13.4. Left pelvic sidewall.

Once the parametrium is removed, only vessels and nerves are left between the pelvic sidewall and the proximal parametrium.

Vaginal portion – anatomical relationships



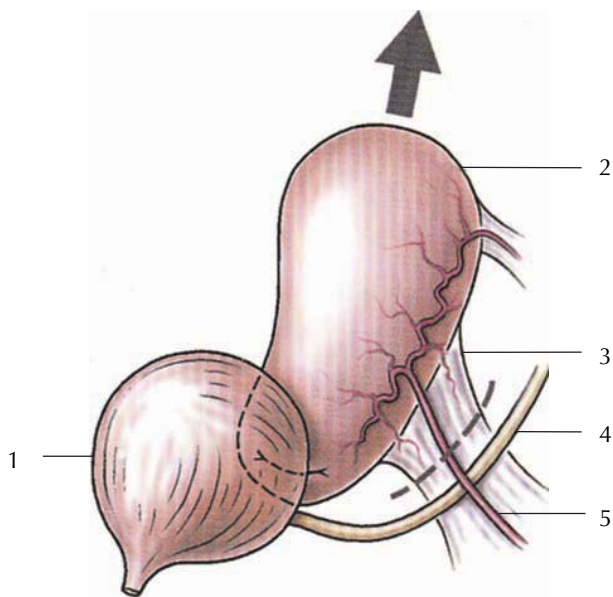

- 1 – Bladder
- 2 – Uterus
- 3 – Parametrium
- 4 – Ureter
- 5 – Uterine artery

Figure 13.5. Abdominal radical hysterectomy: anatomic relationship.

When a radical hysterectomy is performed abdominally, the uterus is pulled upwards, bringing with it the parametrium and the uterine vessels, while the bladder base is mobilized downwards. Therefore, the uterine vessels lie above the concavity of the ureters as the ureters course into the parametrial tunnel to enter the bladder base. Thus, after mobilization, the ureters are brought lateral and below the parametrium before it is divided. (From Plante and Roy⁹ with permission.)

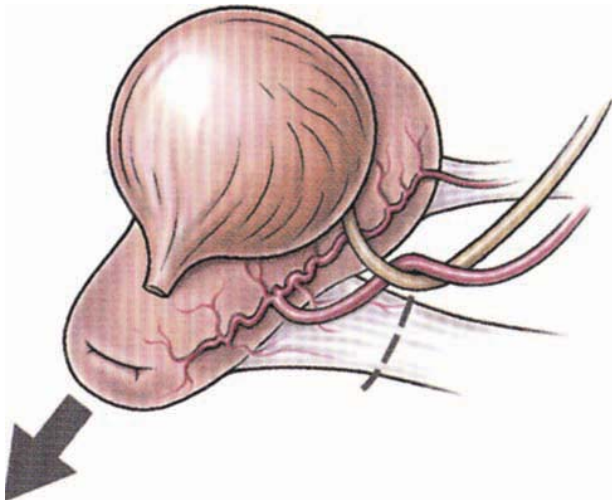

Figure 13.6. Vaginal radical hysterectomy: anatomic relationships.

Conversely, when the radical hysterectomy is done vaginally, the relationship between the structures is completely opposite to that when performed abdominally. The uterus is pulled downwards and the bladder base, along with the ureters, is mobilized upwards. As such, the uterine vessels end up below the concavity, or the 'knee', of the ureter. After mobilization, the ureters course above the parametrium when it is clamped. The radical vaginal surgical approach requires the surgeon to clearly understand the relationship between the ureter, the uterine artery, and the cardinal ligament (parametrium), as well as the relationship between the bladder base and the lower uterine segment. (From Plante and Roy⁹ with permission.)

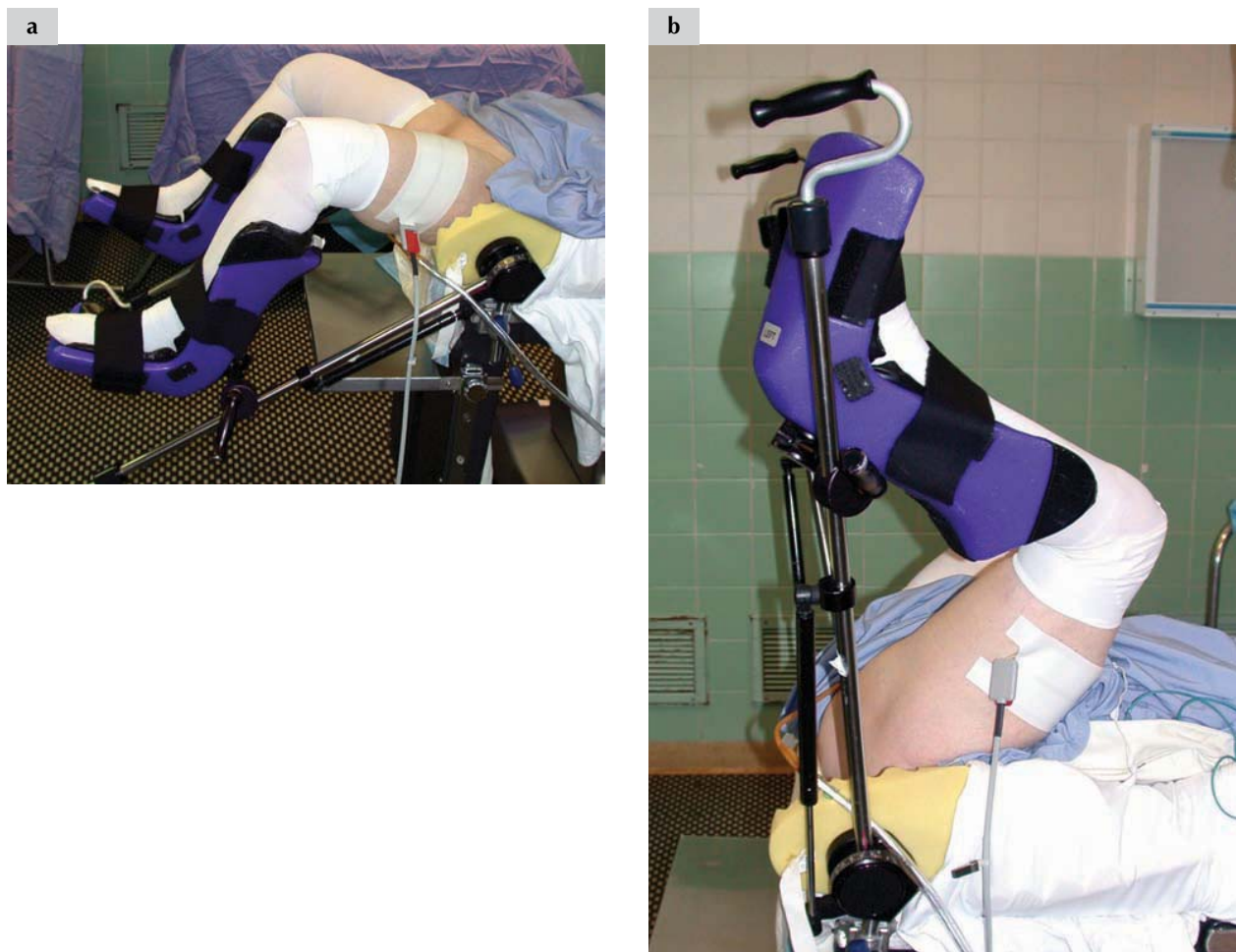

Figure 13.7. Positioning of the patient.

In order to facilitate the vaginal approach, the patient's legs are slightly extended, but the thighs are hyperflexed onto the abdomen. To avoid having to redrape after the laparoscopic lymphadenectomy and parametrectomy, hydraulic leg holders are very useful. (a) The legs are down for laparoscopy and (b) are moved up in order to attain a vertical line between the feet and the buttocks for the vaginal surgery.

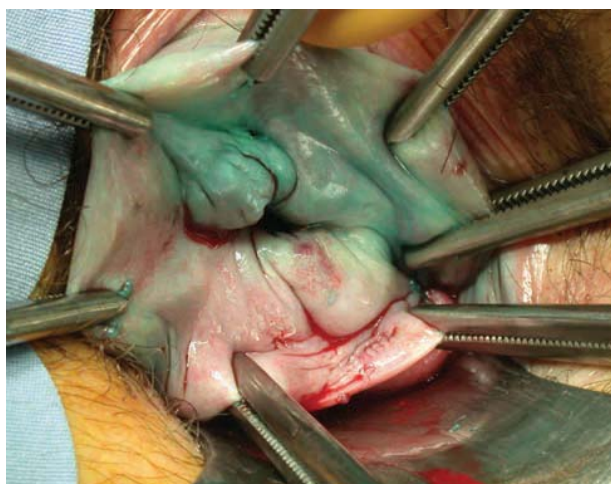

Figure 13.8. Defining the vaginal cuff.

The size and location of the cervical tumor are considered when determining the amount of vaginal tissue to be removed. Usually, 1–2 cm of vaginal cuff is scheduled for removal. The vaginal mucosa around the cervix is grasped circumferentially with six or seven Kocher clamps.

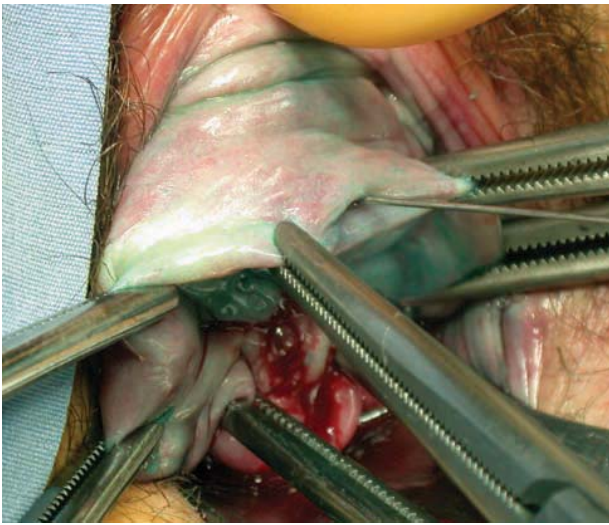

Figure 13.9. Injection of the vaginal mucosa.
A 10–20 ml solution of 1% lidocaine mixed with epinephrine 1:100 000 is injected between each Kocher clamp. This separates the mucosa from the underlying tissue and causes vasoconstriction, which will reduce bleeding.

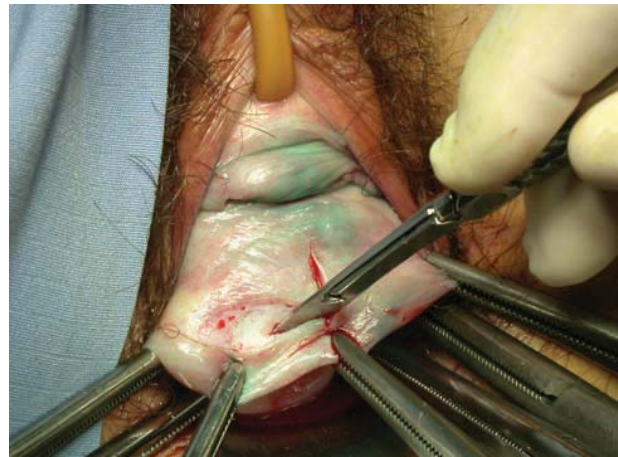

Figure 13.10. Incision of the vaginal mucosa – marking the midline.

A small vertical incision to mark the midline and another incision is made with the scalpel just above the Kocher clamps. It is carried through the vaginal mucosa anteriorly and posteriorly, but only superficially laterally. The mark in the midline helps to maintain orientation throughout the procedure.

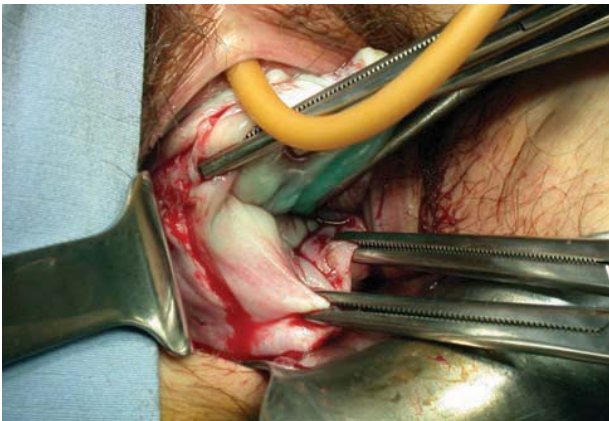

Figure 13.11. Incision of the vaginal mucosa – lateral incision.

The incision is made only superficially through the lateral vaginal mucosa, so as not to enter the underlying tissues. A sidewall retractor toed in laterally is useful to retract the vaginal mucosa as it is incised.

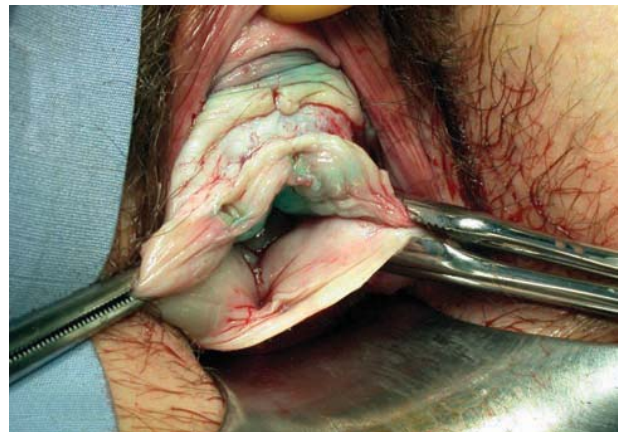

Figure 13.12. Closing the vaginal cuff.

Chrobak clamps (Lépine, France), applied side by side, are used to close the vaginal cuff in front of the cervix. This maintains important anatomic relationships and assists with the en-bloc removal of the specimen.

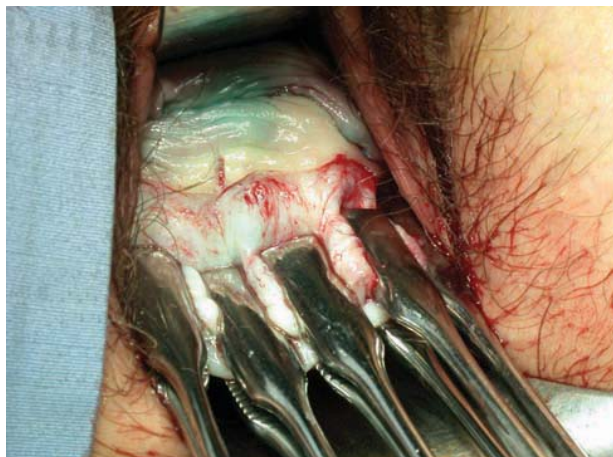

Figure 13.13. Uterine traction.

When all clamps are applied, the vaginal cuff is closed over the cervix. This provides an organized fulcrum that is strong enough to give a good traction on the uterus throughout the procedure.

Pelvic spaces



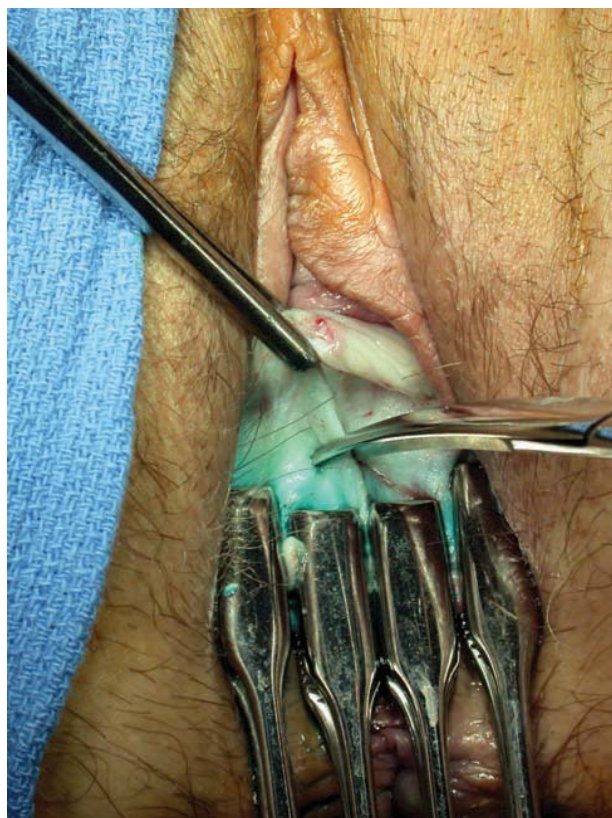

Figure 13.14. Dissection of the vesicouterine space – area of incision.

The specimen is pulled downward and the anterior vaginal mucosa is held upwards. This allows stretching of the connective tissue, which is incised with scissors held perpendicular to the cervix.



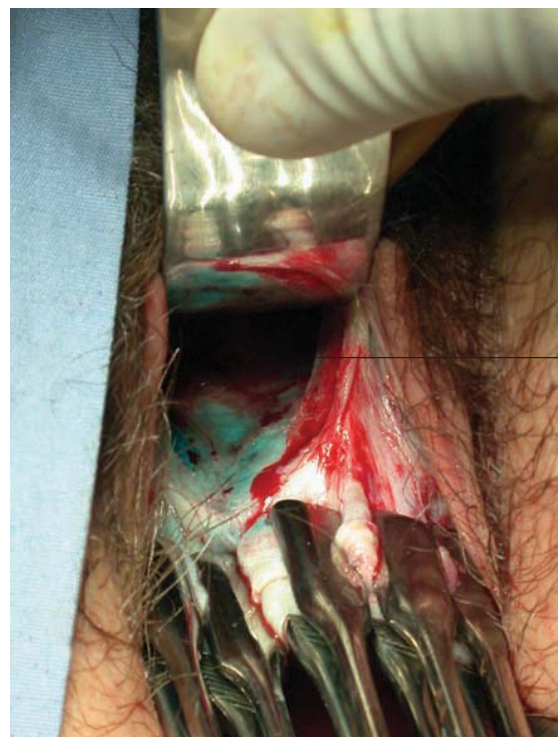

1 – Vesicouterine space

Figure 13.15. Dissection of the vesicouterine space – base of the bladder.

The index finger is also used to push the tissue until the anterior peritoneum is felt, or visualized. It is important to stay in the midline to avoid bleeding and injury to the ureter and the base of the bladder. Once the vesicouterine space is dissected, the bladder is retracted anteriorly, defining the bladder pillars on each side to the cervix.



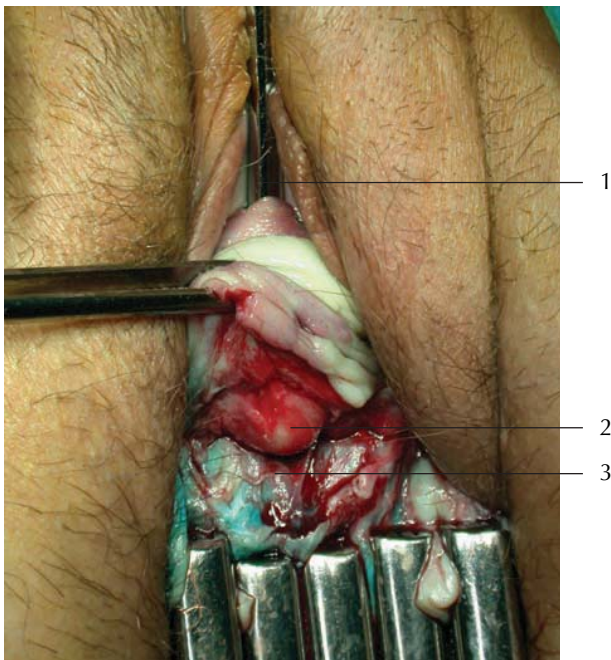

- 1 – Metal catheter
- 2 – Base of bladder pushed by metal catheter
- 3 – Vesicouterine space

Figure 13.16. Dissection of the vesicouterine space – identifying the bladder base.

When dissection of the bladder is difficult, a metal catheter can be introduced through the urethra to localize the base of the bladder. This can help to identify the anatomic relationships that may be distorted due to prior surgery or other factors.



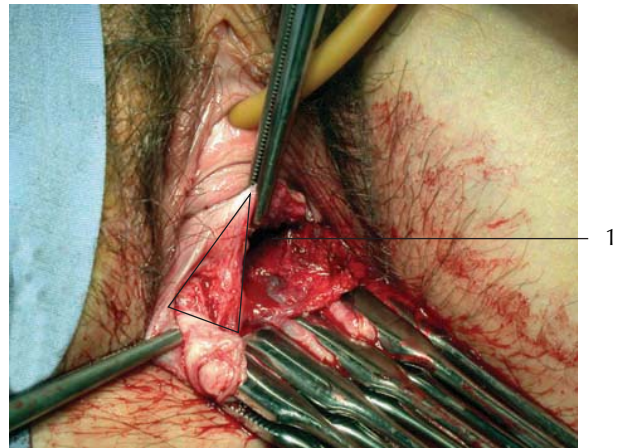

- 1 – Vesicouterine space
- Triangle – Area of entry

Figure 13.17. Right paravesical space.

Using clamps, the anterior vaginal mucosa is grasped at 9 o'clock and 11 o'clock, and stretched. This forms a triangle where the space should be entered.



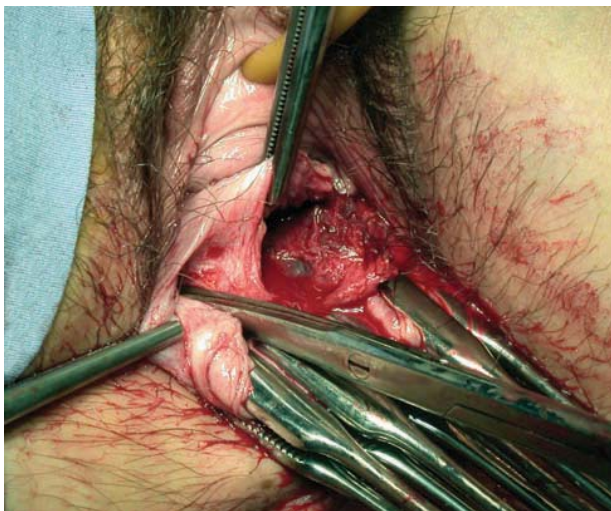

Figure 13.18. Opening of the right paravesical space.

With the scissors directed upwards and outwards, the connective tissue of the triangle is blindly separated, making possible the junction with the same space already dissected laparoscopically. A rotating movement toward the midline, under the pubic bone, then enlarges the space.



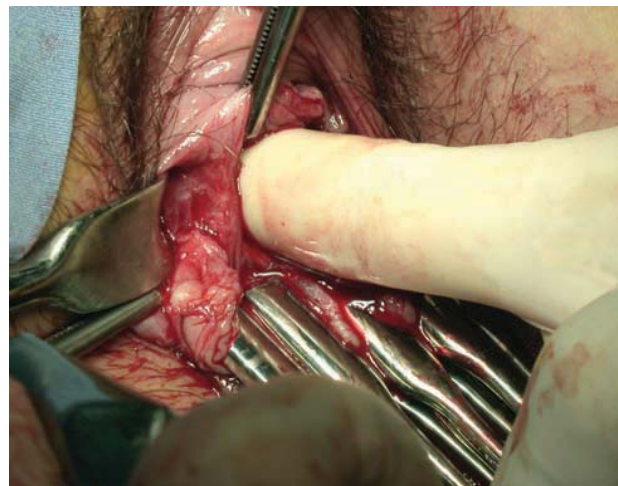

Figure 13.19. Palpation of the right ureter.

A Breisky retractor is introduced into the right paravesical space. The location of the ureter is verified by palpating the tissue between the surgeon's right index finger, introduced in the vesicouterine space, and the retractor in the paravesical space. The typical feeling and sound of the ureter indicates if the ureter is high or low in the septum between these spaces.

Dissection of the right ureter



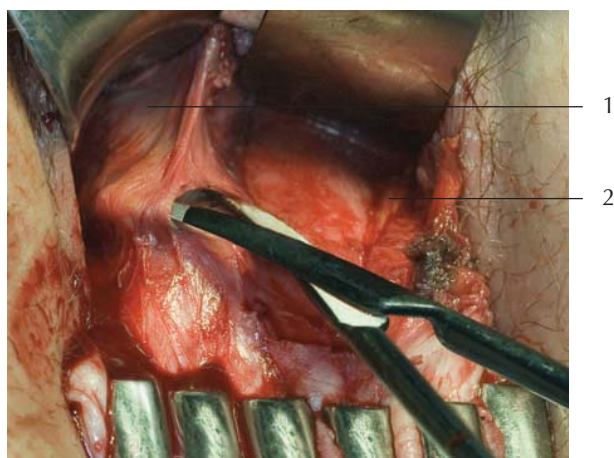

- 1 – Right paravesical space
2 – Vesicouterine space

Figure 13.20. Dissection of the bladder pillars.

The bladder pillars are identified between the vesicouterine space and the right paravesical space. To visually identify the ureter, the bladder pillars are transected midway between the base of the bladder and the cervix. Before cutting, the surgeon should always palpate the tissue to confirm that the ureter is still above the site of incision.



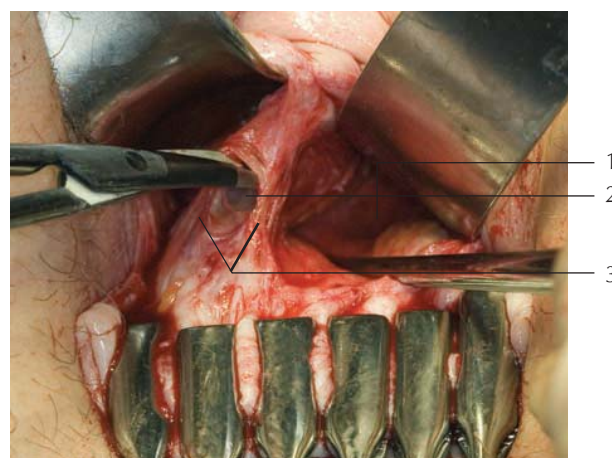

- 1 – Vesicouterine space
2 – Right ureter
3 – Bladder pillars

Figure 13.21. Visualization of the ureter.

After cutting the anterior bladder pillars, the ureter is visualized medially and superiorly to the paravesical space.



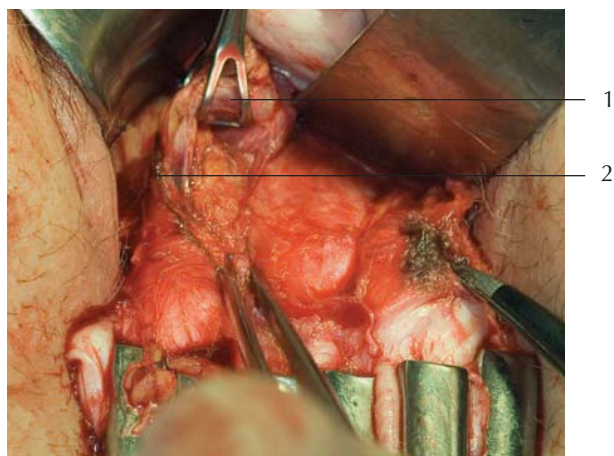

- 1 – Right ureter
2 – Posterior bladder pillars

Figure 13.22. Mobilization of the ureter.

Mobilization upwards of the ureter is accomplished by grabbing the base of the bladder and the distal portion of the ureter with a Babcock clamp. Placing this connective tissue on tension exposes the posterior bladder pillars. Without releasing these attachments, further mobility of the ureter is limited.

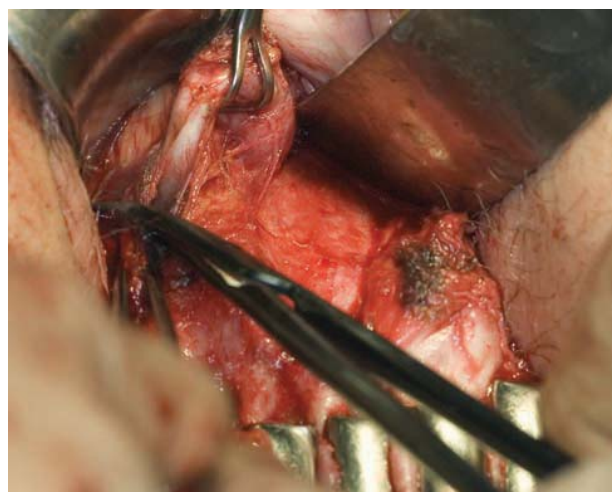

Figure 13.23. Posterior bladder pillars.

The remaining posterior and anterior attachments are transected, enabling the surgeon to elevate the ureter outside the parametrium. Medial and superior dissection of the ureter should be avoided because of the risk of injury to the bladder base.



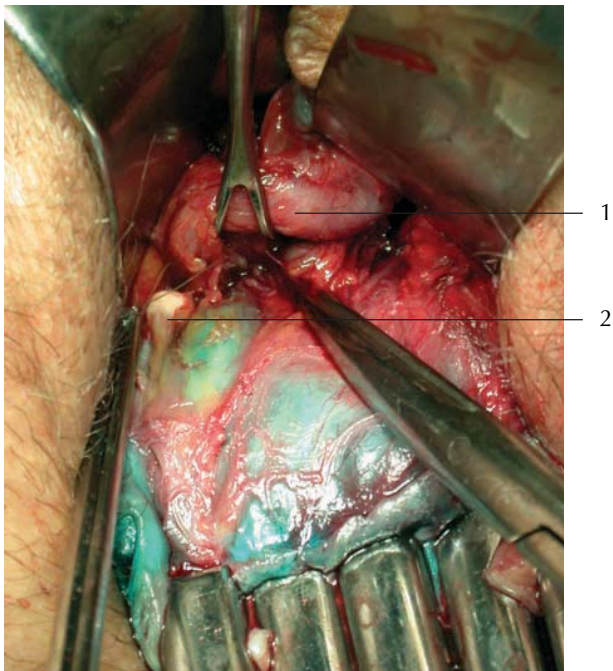

1 – Right ureter
2 – Right uterine artery

Figure 13.24. Identification of the uterine artery.

After the posterior fibers are fully transected, the uterine artery can be visualized beneath the knee of the ureter.



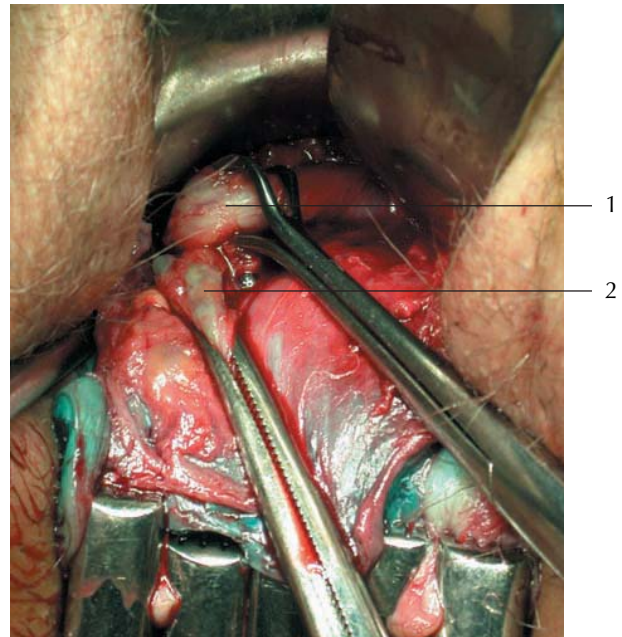

1 – Right ureter
2 – Right uterine artery

Figure 13.25. Manipulation of the uterine artery.

Gentle traction can be placed on the uterine artery with a small clamp or other instrument in order to gain additional mobility. This will help to ultimately transect the uterine artery as close to its origin as possible. Often, remaining fibers between the ureter and the parametria can be identified and transected.



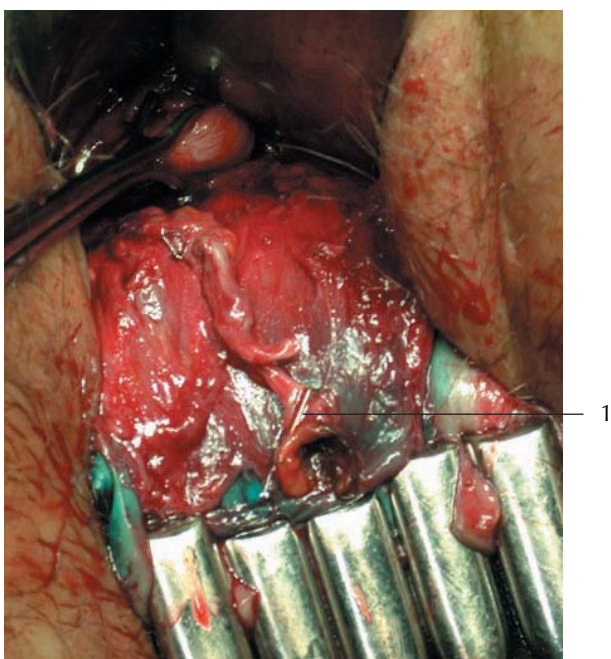

1 – Clip on right uterine artery

Figure 13.26. Retrieval of the uterine artery.

The entire uterine artery is removed from its origin at the hypogastric artery. The ligation of the uterine artery has been previously performed laparoscopically. The proximal portion of the vessel is identified by the clip or cautery burn that had been placed laparoscopically. An identical procedure is performed on the contralateral side.

Parametrium

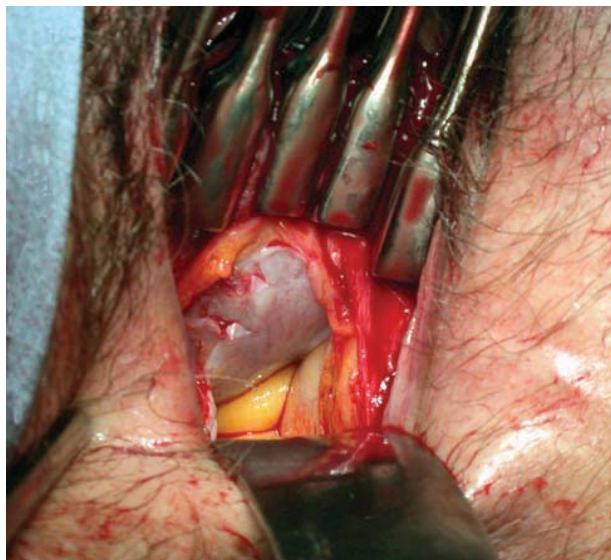

Figure 13.27. Opening of the pouch of Douglas.
After both ureters have been dissected and pushed up, the peritoneum is entered by opening the posterior cul-de-sac with scissors while the uterus is pulled upwards.

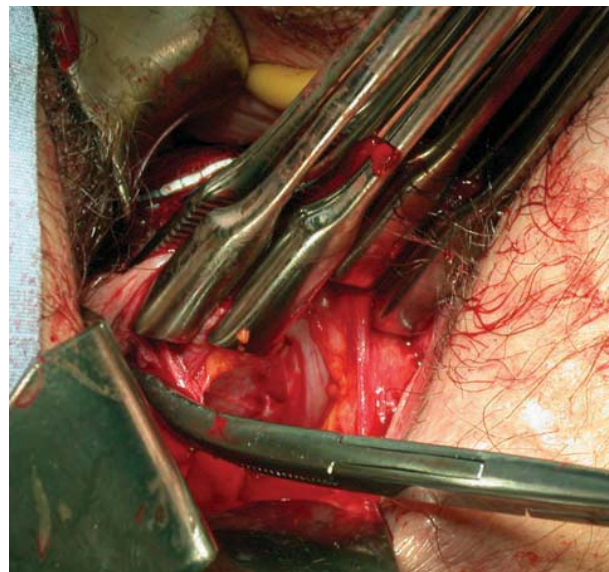

Figure 13.28. Excision of the paracolpos.
The connective tissue between the vaginal mucosa and lower part of the cervix, the paracolpos, is clamped, transected, and suture ligated.



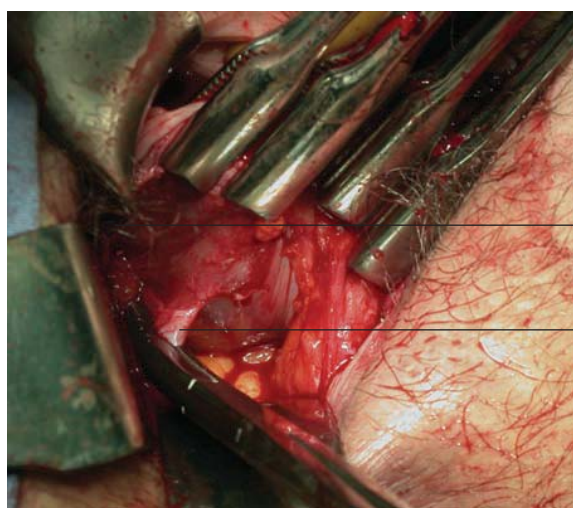

1 – Right pararectal space
2 – Right uterosacral ligament

Figure 13.29. Excision of the right uterosacral ligament.
The pararectal space, which was prepared laparoscopically, is widened by inserting scissors between the uterosacral ligament and the pelvic sidewall. This minimizes the risk to the ureter when transecting the ligament. The contralateral paracolpos and uterosacral ligament are then transected and suture ligated.



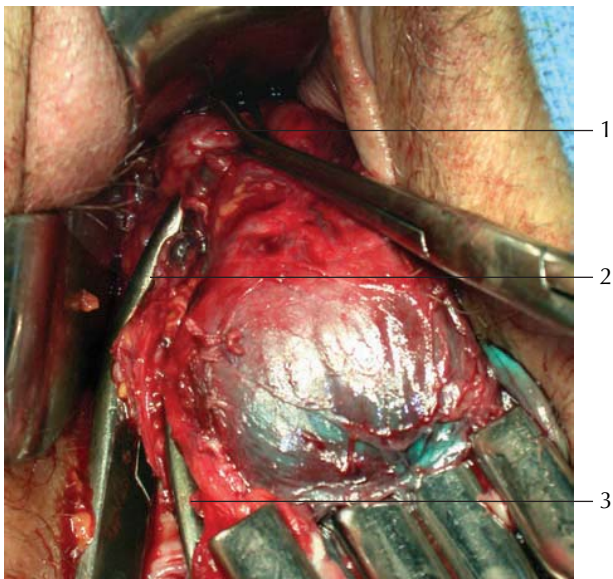

- 1 – Right ureter
- 2 – Second clamp
- 3 – First clamp

Figure 13.30. Resection of the right parametrium.

With the Breisky retractor placed in the paravesical space and a second one placed posteriorly, the ureter can be easily visualized. A curved clamp (Heaney or similar) is placed on the parametrial tissue and adjusted according to the amount of parametria scheduled for removal. A second clamp (Jean-Louis Faure or similar) is placed in contact with the ureter and lateral to the first clamp. Care must be taken not to injure the ureter when suturing the parametrium. It is important to always be able to visualize the ureter. The parametrium on the other side is grasped, transected, and ligated in a similar fashion.



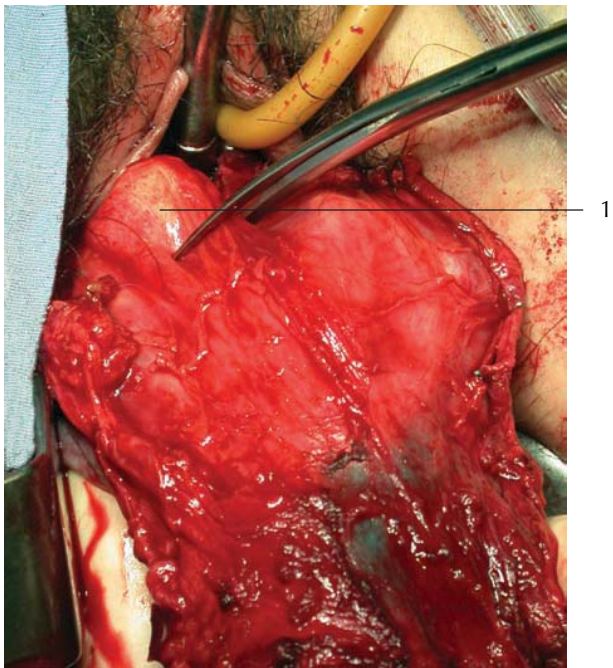

- 1 – Anterior peritoneum

Figure 13.31. Entering the anterior cul-de-sac.

Once the parametria are excised, the fundus of the uterus is flipped backwards to delineate the anterior cul-de-sac. This is opened with the operator's finger serving as a guide to identify the point of incision. The anterior cul-de-sac is then incised laterally in both directions.

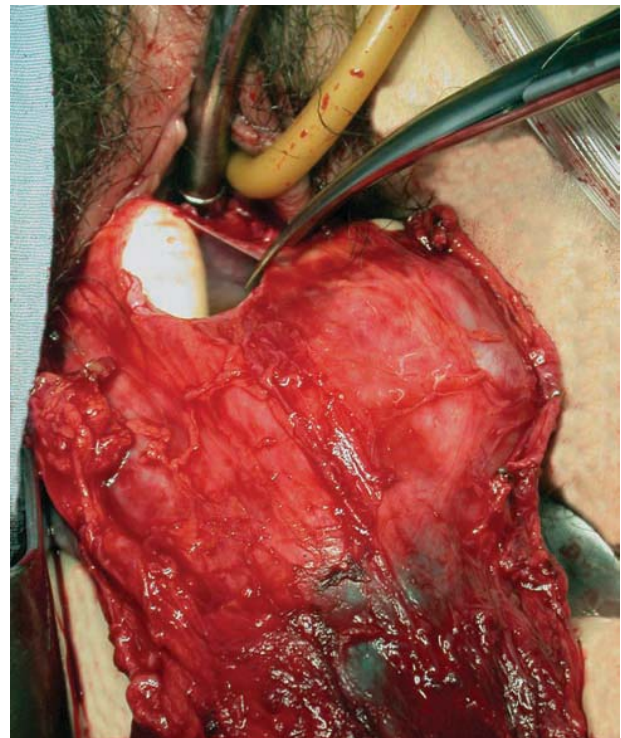

Figure 13.32. Removal of the uterus.

After opening the anterior cul-de-sac, the procedure is completed by removing the adnexa, as appropriate. If the adnexa are to be preserved, the utero-ovarian ligaments are clamped, transected, and suture ligated from below. If the adnexa were to be removed, the infundibulopelvic ligaments would have been ligated, cauterized, or stapled laparoscopically.

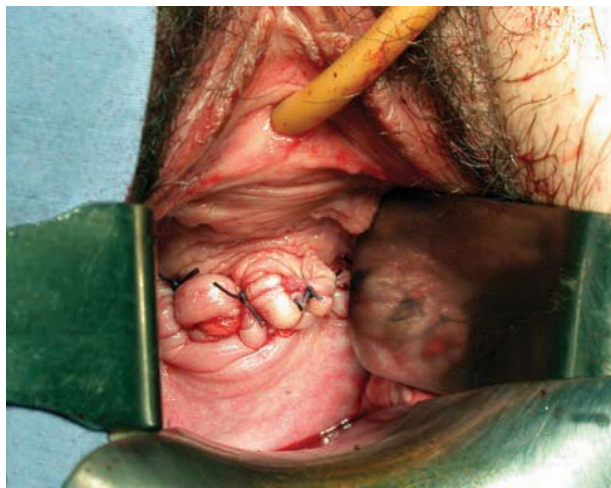

Figure 13.33. Closure of the vagina.

The vaginal vault is closed with interrupted delayed absorbable (i.e. polyglactin) sutures in a transverse fashion. The peritoneum is not routinely closed and drains are not used.



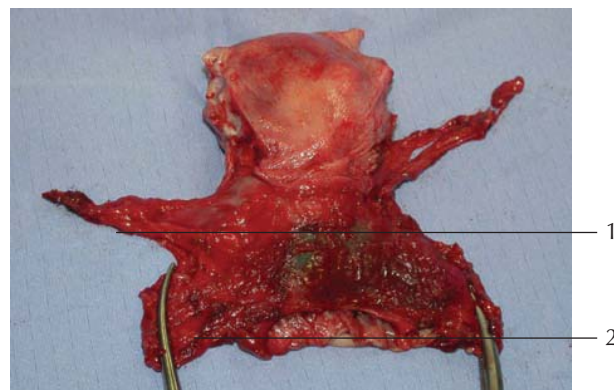

1 – Right uterine artery
2 – Right parametrium

Figure 13.34. Schauta specimen.

The specimen obtained is oncologically satisfactory with a 3–4 cm parametrium on each side, both uterine arteries attached to the specimen, and a 1–2 cm vaginal cuff. At the conclusion of the procedure, a re-evaluation of the pelvis is conducted laparoscopically to ensure hemostasis at the surgical sites.

References

1. Schauta F. Die erweiterte vaginale totalexstirpation des uterus beim kolumkarzinome. Vienna-Leipzig: J. Safar, 1908.
2. Wertheim E. Die erweiterte abdominale Operation bei Carcinoma Colli Uteri. Berlin: Urban and Schwarzenberg, 1911.
3. Mitra S. Extraperitoneal lymphadenectomy and radical vaginal hysterectomy for cancer of the cervix (Mitra technique). Am J Obstet Gynecol 1959;78:191–6.
4. Possover M, Krause N, Plaul K et al. Laparoscopic paraaortic and pelvic lymphadenectomy: experience with 150 patients and review of the literature. Gynecol Oncol 1998;71:19–28.
5. Dargent D, Kouakou F, Adeleine P. L'opération de Schauta 90 ans après. Lyon Chir 1991;87:323–9.
6. Sardi J, Vidaurreta J, Bermudez A, Di Paola G. Laparoscopically assisted Schauta operation: learning experience at the Gynecologic Oncology Unit, Buenos Aires University Hospital. Gynecol Oncol 1999;75:361–5.
7. Roy M, Plante M, Renaud MC, Tetu B. Vaginal radical hysterectomy versus abdominal radical hysterectomy in the treatment of early-stage cervical cancer. Gynecol Oncol 1996;62:336–9.
8. Roy M, Plante M. Pregnancies after radical vaginal trachelectomy for early-stage cervical cancer. Am J Obstet Gynecol 1998;179:1491–6.
9. Plante M, Roy M. Radical vaginal trachelectomy. In: Smith JR, Del Priore G, Curtin J, Monaghan JM (eds). An atlas of gynecologic oncology, investigation and surgery. London: Martin Dunitz, 2001.

14 Vaginal radical trachelectomy

Marie Plante, Marie-Claude Renaud, Yukio Sonoda, and Michel Roy

Introduction

There is a growing interest in minimally invasive surgical procedures and a growing emphasis on fertility preservation in oncology.¹ In the last decade, the vaginal radical trachelectomy (VRT) procedure has emerged as a major breakthrough in the management of young women with early-stage cervical cancer. The concept of the VRT procedure is to actually preserve the body of the uterus, which in turn allows preservation of childbearing potential. The surgery was described by Professor Daniel Dargent from Lyon, France in 1987,² and the procedure has recently been renamed the ‘Dargent operation’ to honor his exceptional contribution.

Since then, well over 500 cases have been published in the literature. The recurrence rate remains low (<5%), and the obstetrical outcome is also encouraging. More than 220 babies have been born following this procedure so far. The second-trimester losses and premature births remain a concern, but, overall, two-thirds of the pregnant women can expect to reach the third trimester of pregnancy; and of those, the majority will deliver beyond 32 weeks of gestation.

In this chapter the surgical technique for the radical trachelectomy will be reviewed step-by-step. First, the procedure requires the surgeon to conduct a complete laparoscopic lymph node dissection, which is fully illustrated in Chapter 12 on laparoscopic radical hysterectomy. Next, the paravesical space is defined laparoscopically, and as much lateral parametrium as possible is removed laparoscopically to reduce the extent of the dissection to be done vaginally (see Chapter 13 on laparoscopically assisted vaginal radical hysterectomy). With regards to the vaginal part of the surgery, the procedure can be divided into six phases: (1) the preparatory phase, which includes vaginal cuff preparation; (2) the anterior phase, which includes opening the vesicovaginal

and paravesical spaces, and mobilization of the ureter; (3) the posterior phase, including opening of the cul-de-sac and pararectal space; (4) the lateral phase, including excision of the parametrium and the descending branch of the uterine artery; (5) the excision of the trachelectomy specimen; and (6) the reconstruction phase, which includes closure of the cul-de-sac, placement of the cerclage, and suturing of the vaginal mucosa.

Indications

The indications for this procedure have essentially remained unchanged. The eligibility criteria most commonly used are as follows:

1. Desire to preserve fertility.
2. No clinical evidence of impaired fertility (relative contraindication).
3. Lesion size <2.0 cm.
4. FIGO Stage IA1 with the presence of lymphovascular space invasion (LVSI) or FIGO Stage IA2–IB1.
5. Squamous cell carcinoma or adenocarcinoma histologic subtypes.
6. No involvement of the upper endocervical canal as determined by colposcopy and magnetic resonance imaging (MRI).
7. No metastasis to regional lymph nodes.

The use of MRI is critical in the preoperative patient selection as it allows a precise estimation of the endocervical extension of the neoplasia in relation to the internal os.³ As mentioned above, the procedure is usually reserved for patients with small-volume disease (i.e. <2 cm), although recent data on the use of neoadjuvant chemotherapy followed by the fertility-preserving radical trachelectomy procedure appear to offer interesting results in patients with larger lesions.⁴

Oncologic outcome

There are now five large series, totaling 544 cases, on the radical trachelectomy procedure. From these series from experienced groups of investigators, the recurrence rate is <5% and the death rate is 2.8% (Table 14.1),⁵⁻⁹ which are reassuring and comparable to the recurrence rate following standard treatment with a radical hysterectomy (for similarly sized lesions). The data suggest that size of the lesion and presence of LVSI appear to be risk factors for recurrence.^{6,7} For instance, in the series of Marchiole et al, 6 of the 7 patients who recurred had lesion size >2 cm ($p < 0.05$).⁶

Table 14.1 Recurrence rate following radical trachelectomy.

Authors/group (ref.)	Recurrences (%)	Death (%)
Shepherd et al/London ⁵	3/112 (2.7)	2/112 (1.8)
Marchiole et al/Lyon ⁶	7/118 (5.9)	5/118 (4.2)
Plante et al/Quebec ⁷	3/110 (2.7)	2/110 (1.8)
Hertel et al/Germany ⁸	4/100 (4.0)	2/100 (2.0)
Covens et al/Toronto ⁹	7/93 (7.5)	4/93 (4.3)
Total	24/544 (4.4)	15/544 (2.8)

At the present time, histologic subtype does not appear to be associated with a higher risk of recurrence despite the concern that adenocarcinomas may be multifocal and recur in the residual endocervical canal. The VRT is also associated with less operative and short-term morbidity compared with the conventional radical hysterectomy.¹⁰

Obstetrical outcome

From these five large series, a total of 231 pregnancies have been reported (Table 14.2). As can be seen, the rate of first-trimester loss (19%) is comparable to that of the general population. The rate of second-trimester loss, higher than in the general population (8 vs 4%), is possibly related to some degree of cervical incompetence despite the placement of a prophylactic cerclage. Chronic low-grade chorioamnionitis probably also contributes to premature rupture of the membranes and premature deliveries in the third trimester. Close monitoring of the cervical length and signs of premature labor are thus of utmost importance. Nevertheless, two-thirds of the pregnancies following VRT will reach the third trimester. Of those, the majority (85%) will carry on beyond 32 weeks of gestation, at which point significant neonatal morbidity is unusual.

Table 14.2 Obstetrical outcome following radical trachelectomy.

Author	Pregnancy	T-1 miscarriage	TAB	T-2 miscarriage	T-3 deliveries	Delivery <32 weeks	Delivery >32 weeks
Plante ¹¹	73	15 (20%)	4 (5%)	3 (4%)	51 (70%)	3 (6%)	48 (94%)
Marchiole ^a	56	11 (19%)	3 (5%)	8 (14%)	34 (61%)	5 (15%)	29 (85%)
Covens ⁹	45	8 (17%)	0	3 (7%)	34 (76%)	6 (18%)	28 (82%)
Shepherd ⁵	43	11 (25%)	2 (5%)	4 (9%)	26 (60%)	6 (23%)	20 (77%)
Hertel ^a	14	1 (7%)	2 (14%)	0	11 (78%)	3 (27%)	8 (73%)
Total	231	46 (19%)	11 (5%)	18 (8%)	156 (67%)	23 (15%)	133 (85%)

^aPersonal communication.

T-1, first trimester; T-2, second trimester; T-3, third trimester; TAB, therapeutic abortion.

Preparatory phase – vaginal cuff preparation



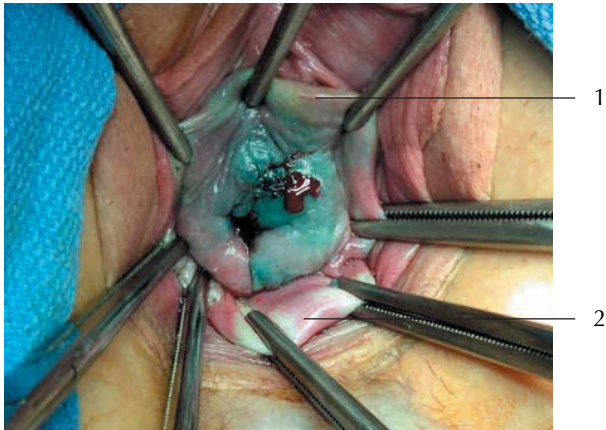

1 – Anterior vaginal mucosa
2 – Posterior vaginal mucosa

Figure 14.1. Defining the vaginal mucosa.

A rim of vaginal mucosa is delineated circumferentially and clockwise using eight straight Kocher clamps placed at regular intervals, about 1 cm distal to the cervix. The bluish coloration is secondary to the subcutaneous injection of Lymphazurin (isosulfan blue) for localization of the sentinel node (see Chapter 13). Note that the patient has had a diagnostic conization, so there is no visible residual lesion and the cervix has therefore been shortened.



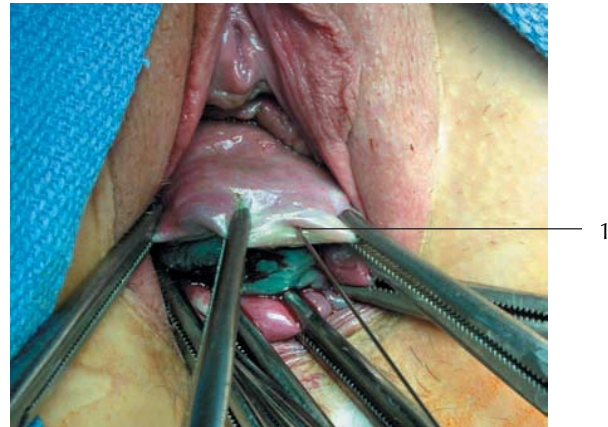

1 – Subcutaneous injection

Figure 14.2. Injection of the vaginal mucosa.

A 10–20 ml solution of 1% Xylocaine (lidocaine) mixed with epinephrine 1:100 000 is injected between each Kocher clamp to reduce bleeding and separate the mucosa from the underlying tissue. Blanching of the overlying anterior vaginal mucosa can be seen.

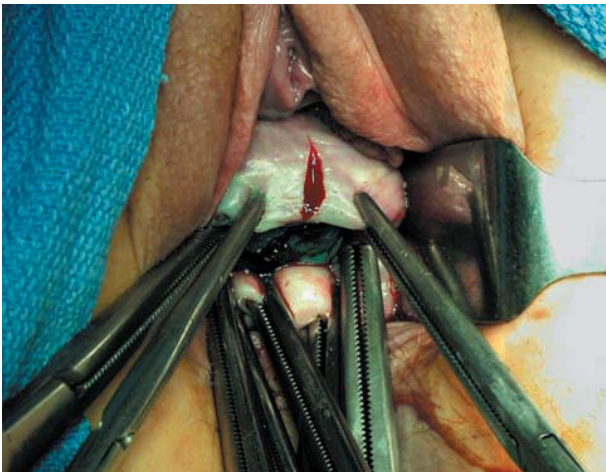

Figure 14.3. Marking of 12 o'clock.

A small vertical incision is made with the scalpel at 12 o'clock as a landmark for future reference. This helps to maintain proper orientation throughout the procedure.

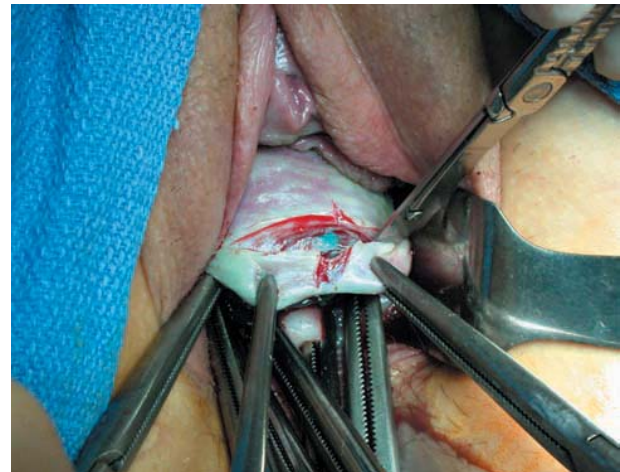

Figure 14.4. Incision of the vaginal mucosa.

A circumferential incision is made with the scalpel just above the Kocher clamps. The mucosa and submucosal layers are incised, but care is taken not to go too deep to avoid tearing the mucosa.



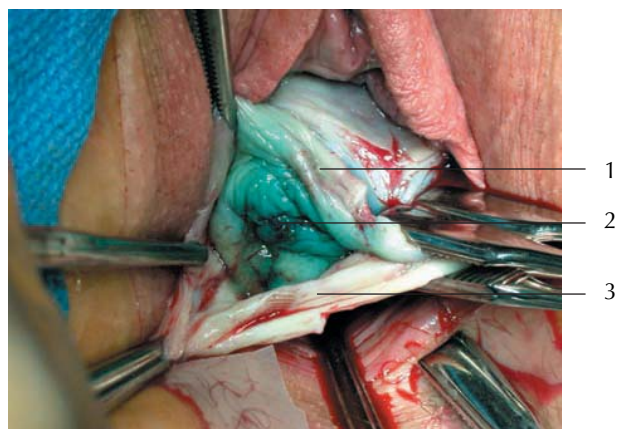

- 1 – Anterior vaginal mucosa
- 2 – Cervix
- 3 – Posterior vaginal mucosa

Figure 14.5. Covering of the cervix.

The anterior and posterior edges of the vaginal mucosa are grasped with Chrobak clamps in order to cover the cervix.

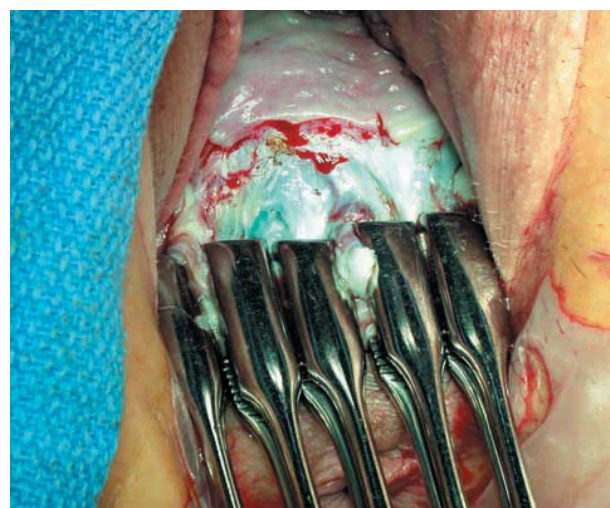

Figure 14.6. Completion of the preparatory phase.

The vaginal cuff preparation is now completed using four to six Chrobak clamps to completely cover the cervix. This allows good traction on the specimen while avoiding potential tumor spillage.

Anterior phase – opening of the spaces, identification, and mobilization of the ureter



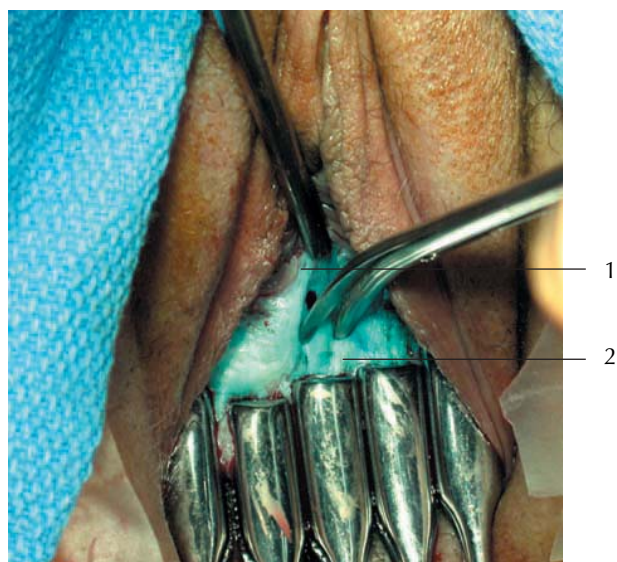

- 1 – Anterior vaginal mucosa
- 2 – Cervix

Figure 14.7. Defining the vesicovaginal space.

While maintaining slight downward traction on the specimen, the vesicovaginal space is defined with the Metzenbaum scissors held **perpendicular** to the cervix in the midline. A single-tooth forceps is used to hold and retract the anterior vaginal mucosa. Avoid erring laterally because of bleeding from the bladder pillars. Care is taken not to enter the anterior peritoneum as would be done in a simple vaginal hysterectomy.



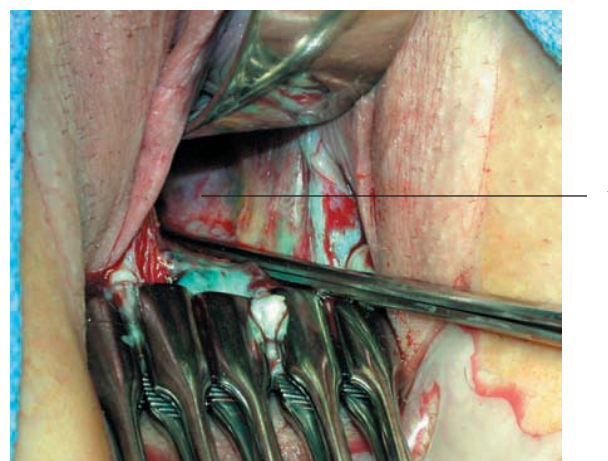

- 1 – Vesicovaginal space

Figure 14.8. Entering the vesicovaginal space.

If entered correctly, the space should be avascular and allows one to easily palpate the anterior surface of the endocervix and uterine isthmus and see the whitish coloration of the uterine isthmus. The space is stretched upwards with a narrow Deaver retractor.



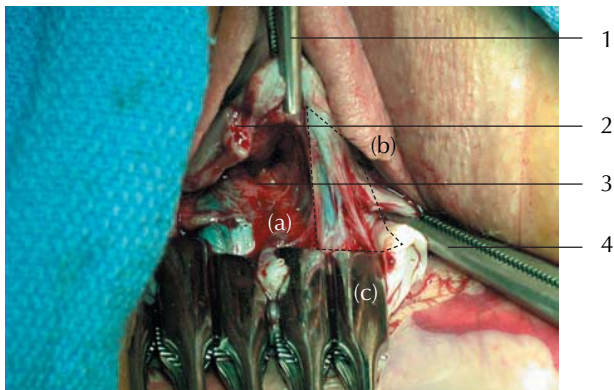

- 1 – Straight Kocher at 1 o'clock
 - 2 – 12 o'clock mark
 - 3 – Vesicovaginal space
 - 4 – Straight Kocher at 3 o'clock
- Triangle – (a) bladder pillars, (b) vaginal mucosa, (c) Chrobak clamps

Figure 14.9. Defining the left paravesical space.

The Chrobak clamps are pulled slightly towards the patient's right side. Straight Kocher clamps are placed onto the vaginal mucosa at 1 and 3 o'clock and stretched out (this is where the 12 o'clock mark made earlier is useful). This maneuver defines a triangle between the bladder pillars, the vaginal mucosa, and the Chrobak clamps. An areolar opening is seen just medial and slightly anterior to the 3 o'clock clamp, indicating where to enter in order to define the paravesical space.



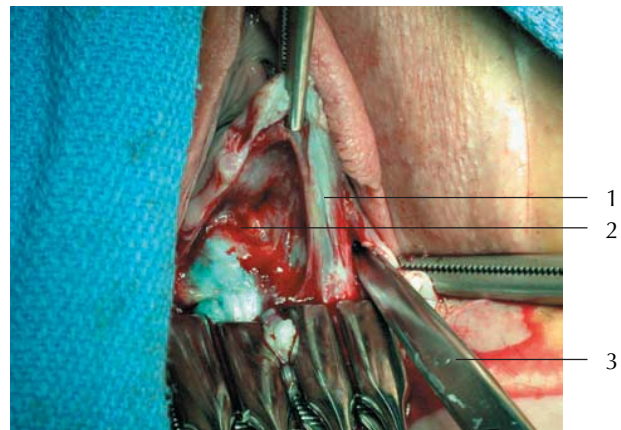

- 1 – Bladder pillars
- 2 – Vesicovaginal space
- 3 – Metzenbaum scissors entering the left paravesical space

Figure 14.10. Entering the left paravesical space.

The left paravesical space is entered **blindly** by opening and closing the Metzenbaum scissors, with the tips pointing **upwards** and **outwards**. When entering the space, aim laterally with the scissors to avoid bleeding from the lateral aspect of the bladder.



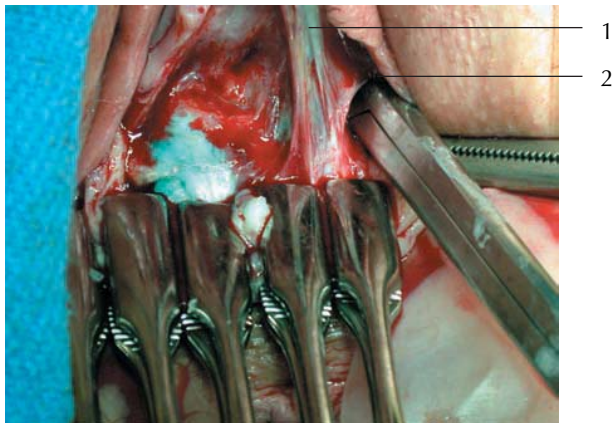

- 1 – Bladder pillars
- 2 – Left paravesical space

Figure 14.11. Opening the left paravesical space.

If entered correctly, the space should be avascular and the scissors should slide inside easily. Once entered, the space is widened by rotating the scissors under the pubic bone in a semicircular rotating motion to the patient's contralateral side (not shown).

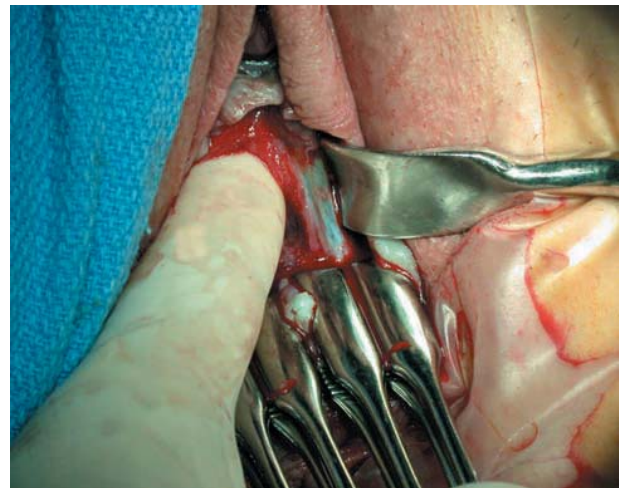

Figure 14.12. Palpation of the left ureter.

Pulling the Chrobak clamps to the right side of the patient, the surgeon's left index finger is placed in the vesicovaginal space while a Breisky retractor (or the back of a forceps) is placed in the left paravesical space. By pulling downward and pressing the finger and instrument together, the surgeon should feel the characteristic snap of the ureter rolling under the finger. This maneuver orients the surgeon to the location of the ureter in relation to the bladder pillars.



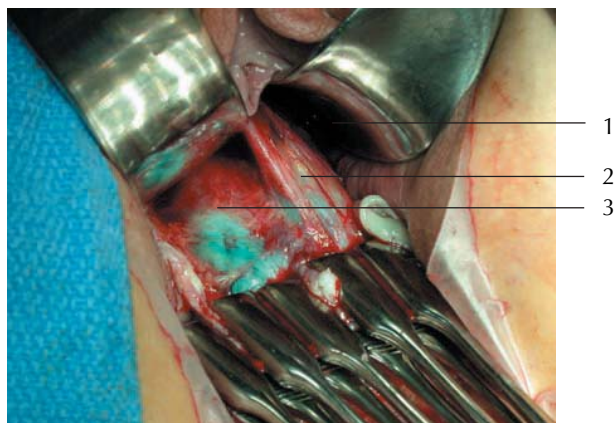

- 1 – Left paravesical space
- 2 – Bladder pillars
- 3 – Vesicovaginal space

Figure 14.13. Identification of the spaces.

A Breisky retractor is placed into the left paravesical space and a narrow Deaver retractor is placed in the vesicovaginal space. The bladder pillars lie between the two retractors. The knee of the ureter is normally located on the lateral aspect of the bladder pillars and will be identified later in the procedure.

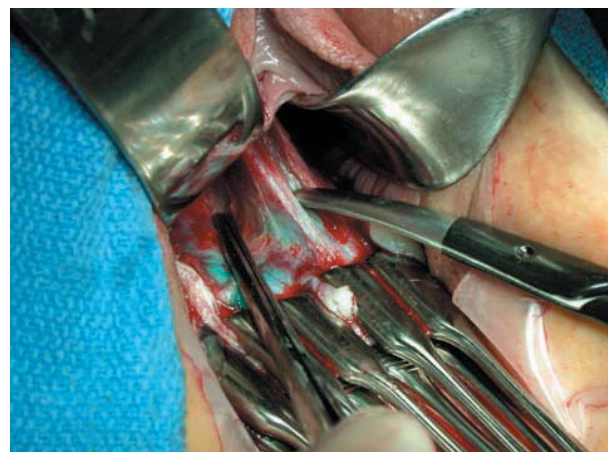

Figure 14.14. Transection of the bladder pillars.

Once the ureter has been located by palpation, the bladder pillars are transected midway between the bladder base and the anterior aspect of the specimen. One can use a bipolar scissors to minimize bleeding or a standard Metzenbaum scissors.



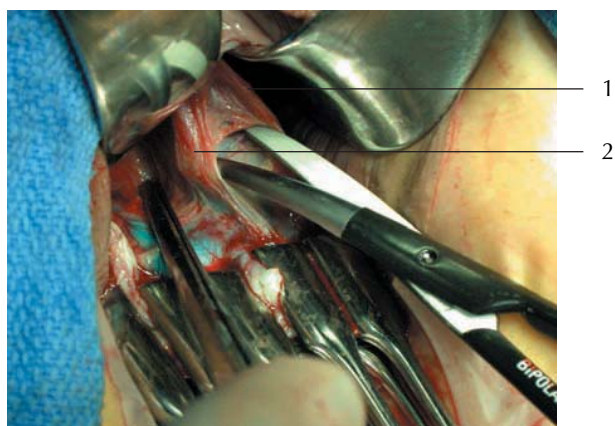

- 1 – Posterior bladder pillars
- 2 – Anterior bladder pillars

Figure 14.15. Separating the bladder pillars.

It is recommended to stretch open the bladder pillars with the scissors before cutting in order to separate the anterior and posterior pillars. The most distal fibers of the pillars can then be excised.



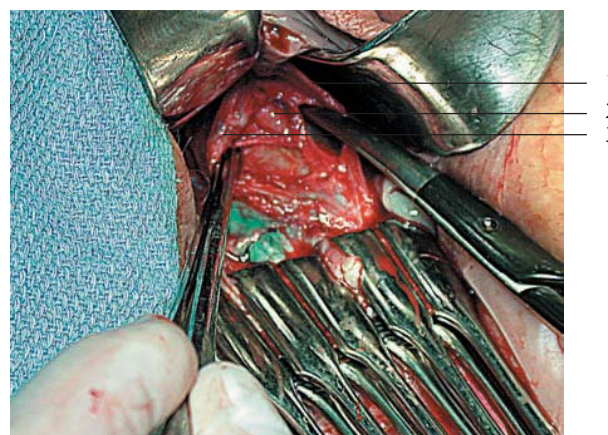

- 1 – Posterior bladder pillars
- 2 – Left ureter
- 3 – Anterior bladder pillars

Figure 14.16. Identification of the left ureter.

The pillars are stretched open again and, usually, the knee of the ureter should appear anteriorly. The anterior and posterior pillars can then be further excised safely. If the ureter is not unequivocally seen, it should be palpated again to relocate its position before cutting the bladder pillars.



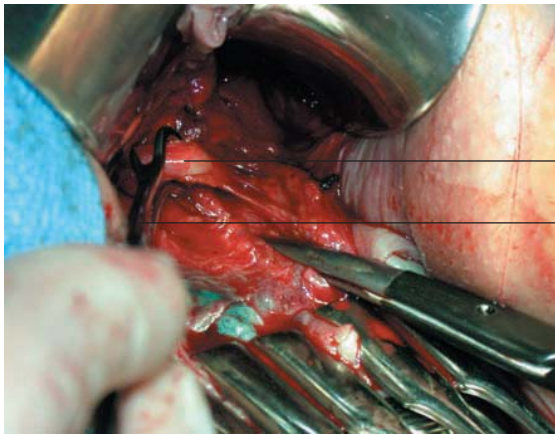

1 – Left ureter
2 – Babcock clamp

Figure 14.17. Completion of the anterior phase.

Once the bladder pillars have been excised, a Babcock clamp is used to elevate the left ureter in order to facilitate transection of the most lateral and posterior fibers. The Babcock clamp is very useful in this step of the procedure. Medial dissection of the ureter should be avoided because of the risk of injury to the bladder base.

Posterior phase – opening of the cul-de-sac and pararectal space and excision of the paracolpos and uterosacral ligaments

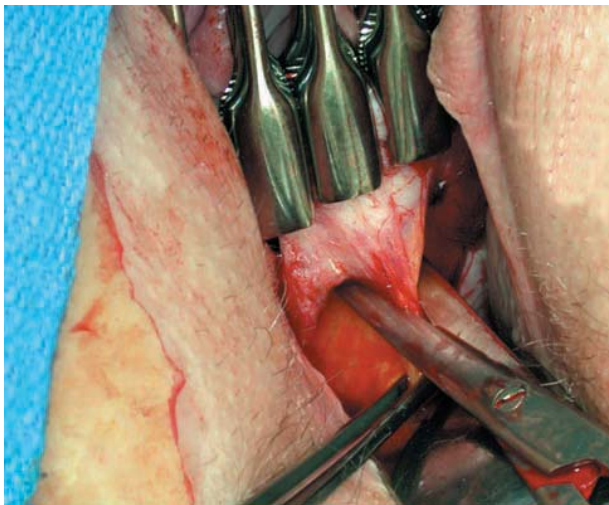

Figure 14.18. Opening the posterior cul-de-sac.

The Chrobak clamps are sharply angulated anteriorly and the posterior cul-de-sac is opened using Metzenbaum scissors.



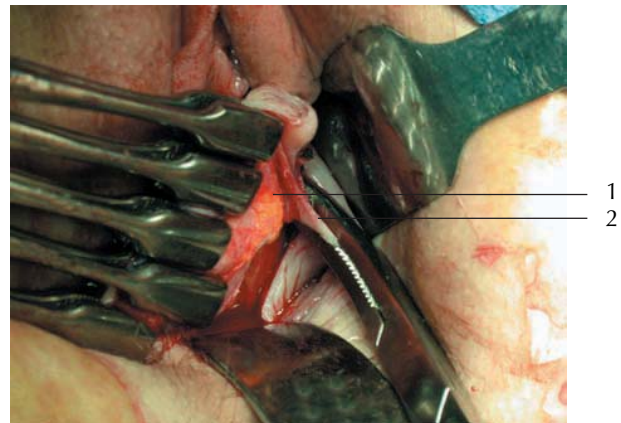

1 – Cervix
2 – Left paracolpos

Figure 14.19. Excision of the left paracolpos.

With the Chrobak clamps rotated to the right, the left paracolpos is clamped using a curved Heaney clamp, excised and suture ligated with 2-0 Vicryl (polyglactin 910).



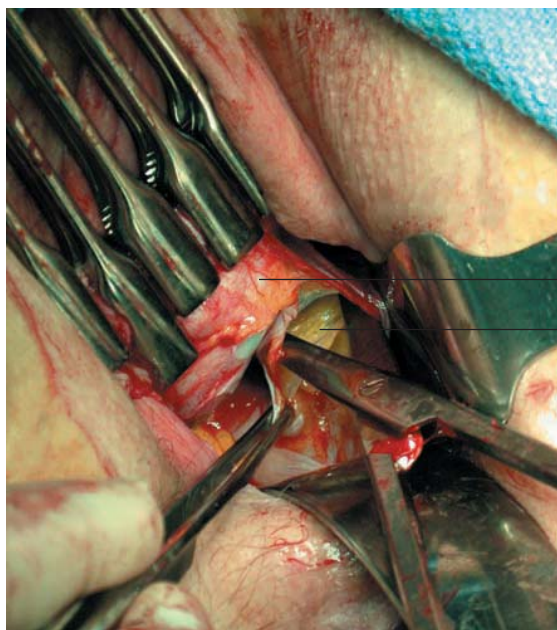

- 1 – Cervix
2 – Left pararectal space

Figure 14.20. Opening the left pararectal space.

Metzenbaum scissors are used to open the left pararectal space, which is located lateral to the peritoneum and medial to the uterosacral ligament, not yet seen.

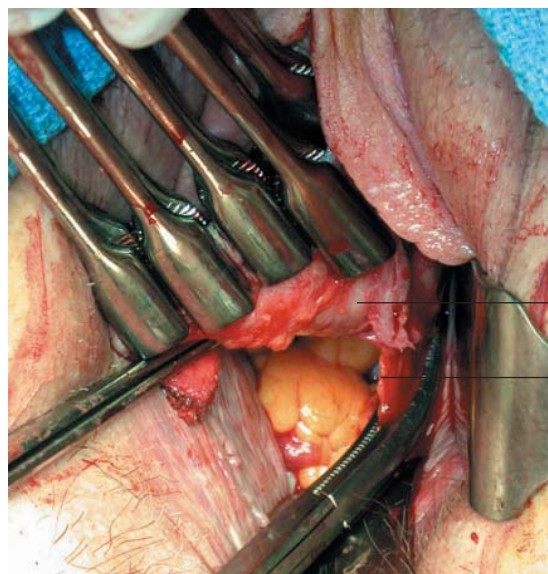

- 1 – Cervix
2 – Left uterosacral ligament

Figure 14.21. Excision of the left uterosacral ligament.

The proximal part of the left uterosacral ligament is clamped with a curved Heaney clamp, excised, and suture ligated with 2-0 Vicryl (polyglactin 910). The identical procedure is then performed on the patient's right side.

Lateral phase – excision of the parametrium and cervicovaginal artery



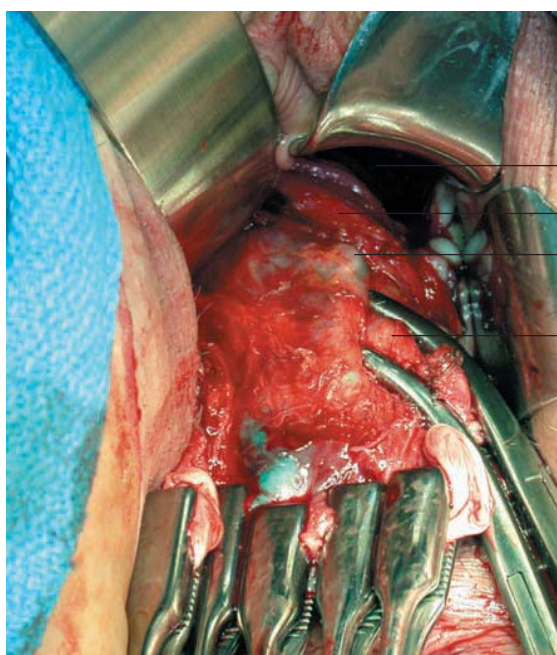

- 1 – Left paravesical space
2 – Left ureter
3 – Left uterine artery
4 – Left parametrium

Figure 14.22. Excision of the left parametrium.

Before clamping the left parametrium, the spaces should be redefined by replacing the Breisky retractor into the paravesical space and the narrow Deaver into the vesicovaginal space. While the Chrobak clamps are pulled and rotated to the patient's right side, a curved Heaney clamp is placed proximally and then a second clamp is placed higher and more lateral to obtain wider parametrium. Note the ureter coursing above the parametrium, which can be further dissected if needed, and the bulge of the uterine artery next to the Heaney clamp. The parametrial tissue is excised and suture ligated with 2-0 Vicryl (polyglactin 910).



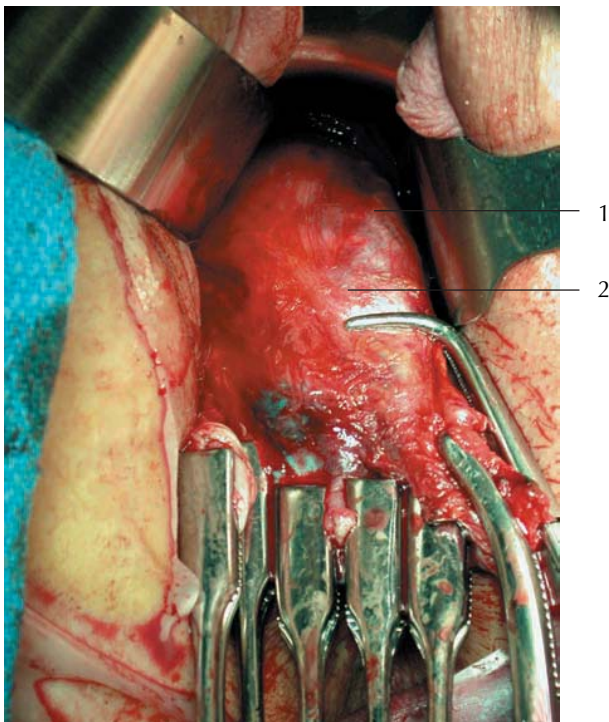

- 1 – Uterine body
2 – Uterine isthmus

Figure 14.23. Identification of the left cervicovaginal artery.

After precise localization of the isthmus and the cross of the uterine artery, the descending branch of the left uterine artery (the cervicovaginal artery) is clamped with a right-angled clamp placed at 90° to the isthmus.

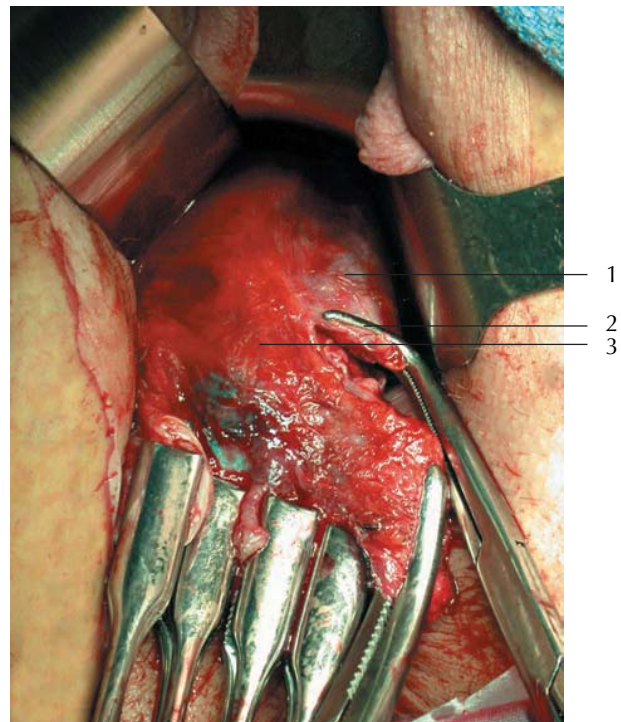

- 1 – Left uterine artery
2 – Left cervicovaginal artery
3 – Uterine isthmus

Figure 14.24. Excision of the left cervicovaginal artery.

The left cervicovaginal artery is now excised and suture ligated with 2-0 Vicryl (polyglactin 910). Note the bulge of the cross of the uterine artery above the right-angled clamp. Again, the identical procedure is performed on the patient's right side.

Excision of the specimen



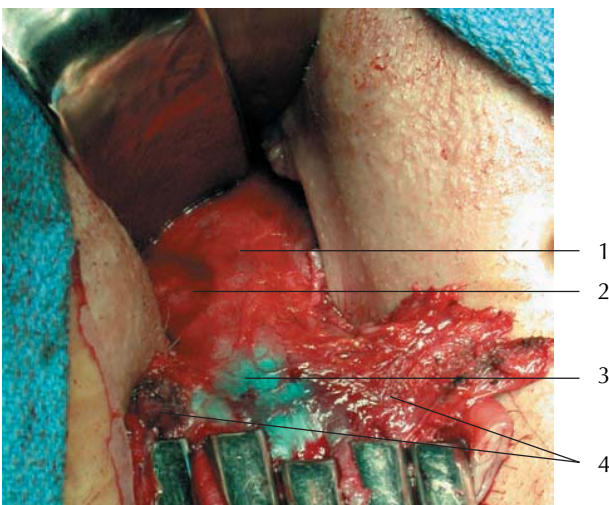

- 1 – Uterine isthmus
2 – Right uterine artery
3 – Endocervix
4 – Right and left parametrium

Figure 14.25. Identification of the uterine isthmus.

The uterine isthmus and endocervix are precisely located by palpating the uterus anteriorly and posteriorly. In this case, the narrowing of the uterine isthmus is easily visible. Note again the cross of the uterine artery on the patient's right side.



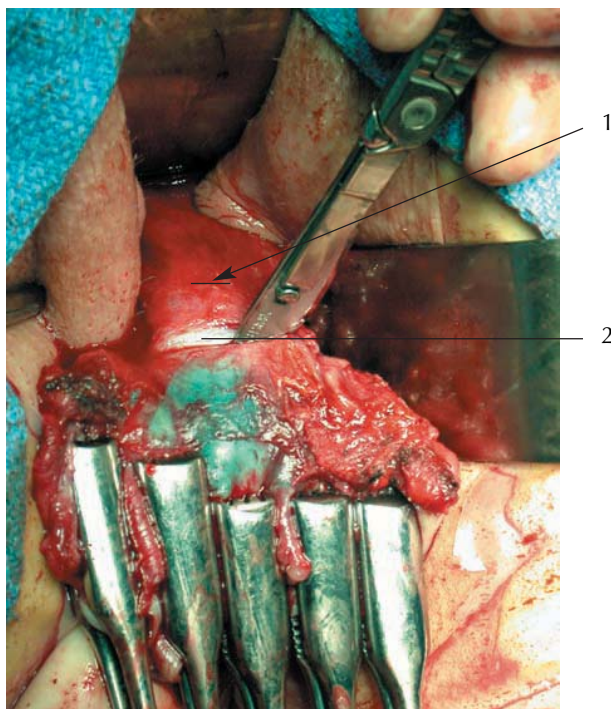

- 1 – Uterine isthmus
- 2 – Cervix

Figure 14.26. Transection of the cervix.

The cervix is amputated with a scalpel held perpendicular to the specimen about 1 cm distal to the isthmus.



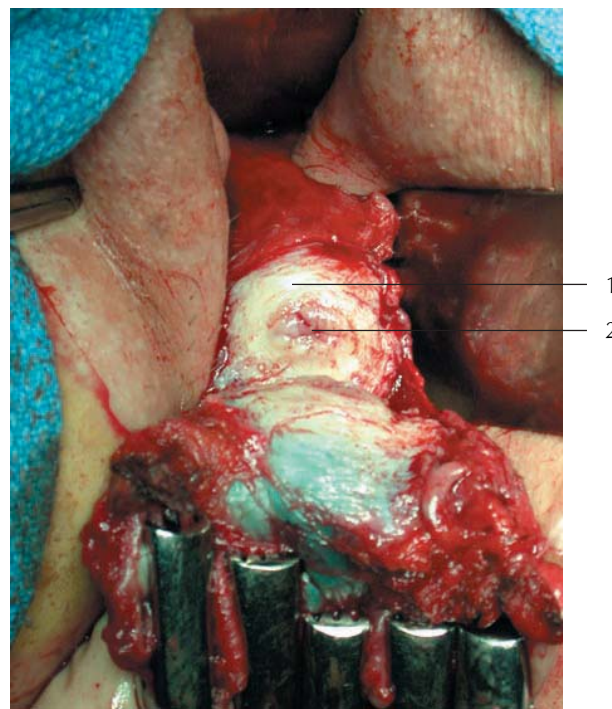

- 1 – Cervix
- 2 – Cervical os

Figure 14.27. Excision of the trachelectomy specimen.

As the specimen is excised, the cervical os appears. Care is taken not to angulate the scalpel in order to avoid removing too much cervix posteriorly.



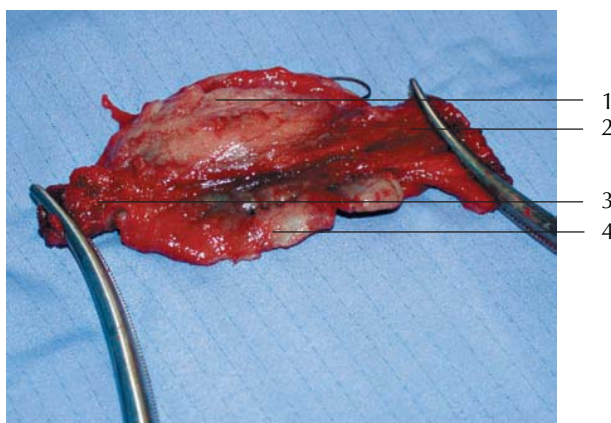

- 1 – Endocervix
- 2 – Left parametrium
- 3 – Right parametrium
- 4 – Vaginal mucosa

Figure 14.28. Trachelectomy specimen.

Ideally, the specimen should be at least 1–2 cm wide, with 1 cm of vaginal mucosa and 1–2 cm of parametrium. In this case, the specimen is shorter because of the prior conization. The endocervical cut surface appears normal. Since there is no evidence of residual tumor, a frozen section is not performed in this case. The specimen is kept intact for final analysis and will be processed as a cervical cone specimen.

Reconstruction phase – closure of the cul-de-sac, placement of the cerclage, and suturing of the vaginal mucosa

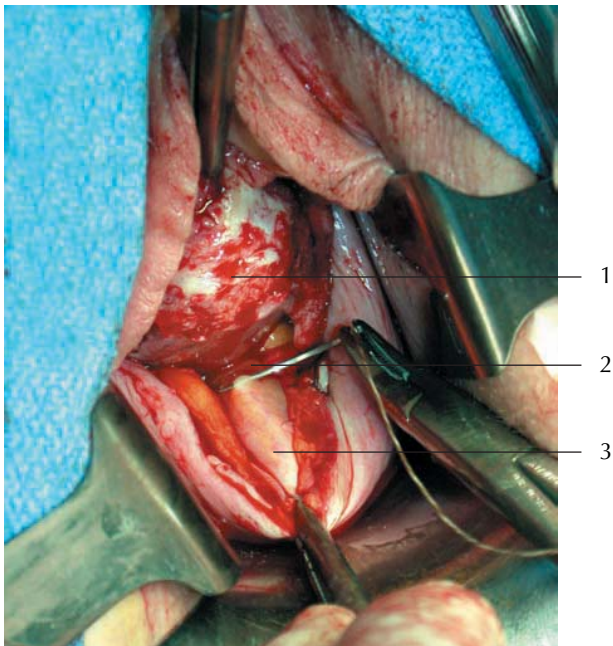

Figure 14.29. Closure of the posterior cul-de-sac.

The posterior peritoneum is first closed with a purse-string suture of 2-0 chromic. A straight Kocher clamp is used to lift the cervix anteriorly.

- 1 – Cervix
- 2 – Posterior cul-de-sac
- 3 – Posterior peritoneum



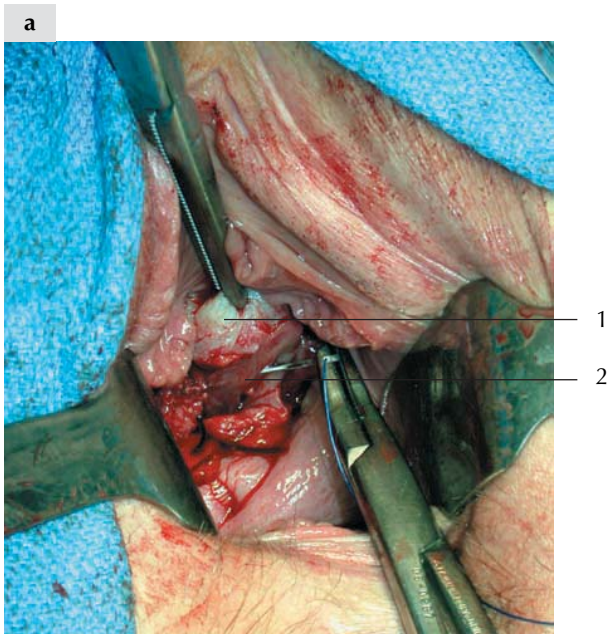

- 1 – Cervix
- 2 – Posterior isthmus

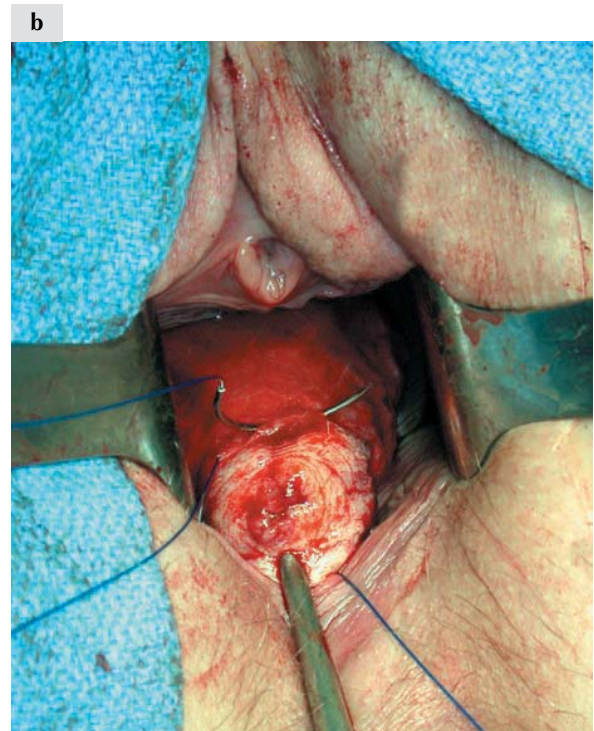

Figure 14.30. Placement of the cervical cerclage.

(a) A permanent cerclage is placed at the level of the isthmus using a non-resorbable 0 Prolene (polypropylene) suture, starting posteriorly at 6 o'clock to tie the knot posteriorly. A straight Kocher clamp is again used to lift the cervix upwards. The cerclage is continued circumferentially in a counter-clockwise manner. (b) The cerclage is continued anteriorly. Ideally, sutures should be placed at the level of the uterine isthmus and not too deeply within the cervical stroma.



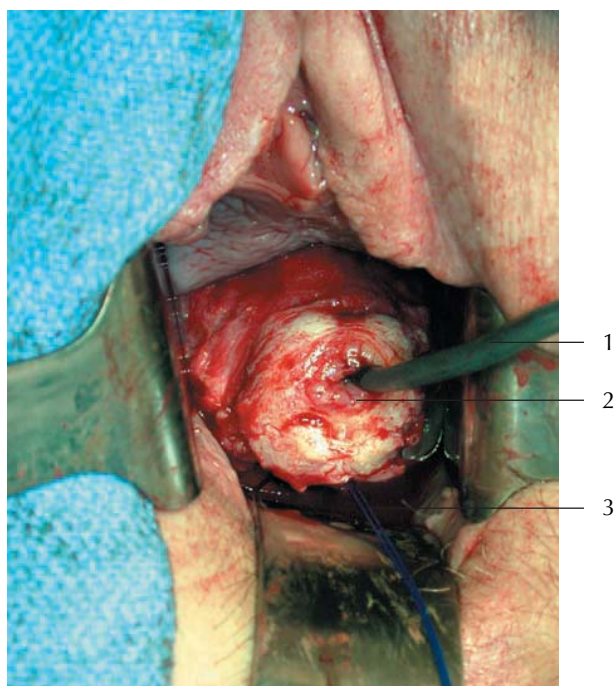

- 1 – Uterine probe
- 2 – Cervical os
- 3 – Cerclage suture

Figure 14.31. Completing the cerclage.

When tying the cerclage knot posteriorly, a uterine probe is left in the cervical os to avoid overtightening the knot, as this may cause cervical stenosis. The probe is also used to measure the length of the residual endocervix.

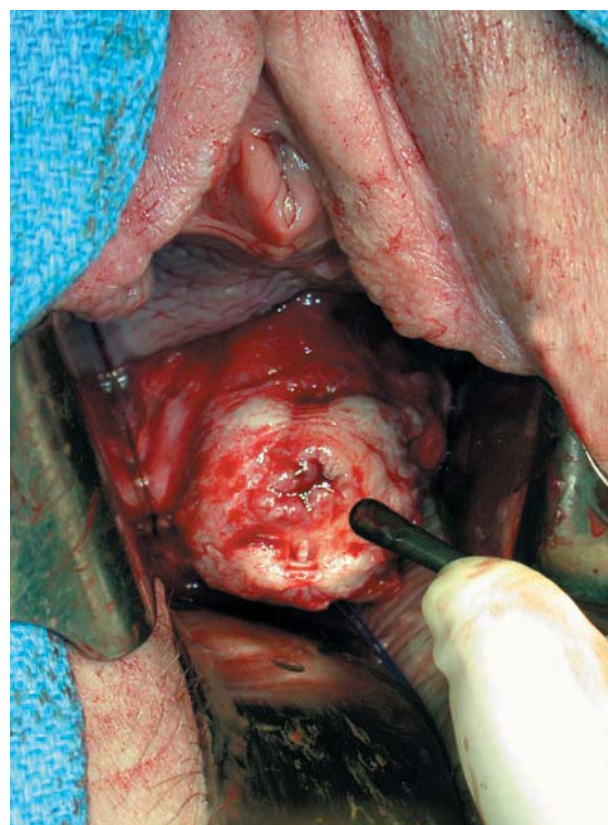

Figure 14.32. Length of residual endocervix.

The length of residual endocervix is measured by introducing a uterine probe inside the endocervical canal. Ideally, there should be about 1 cm of residual endocervix remaining.



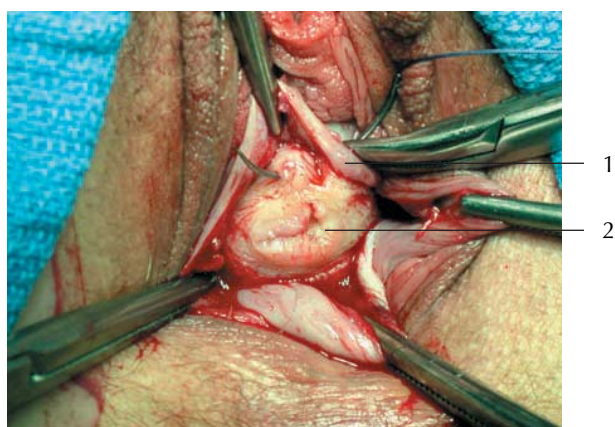

- 1 – Vaginal mucosa
- 2 – Cervix

Figure 14.33. Anterior vaginal closure.

Starting anteriorly, the edges of the vaginal mucosa are sutured to the residual exocervical stroma with interrupted figures-of-eight sutures using 2-0 Vicryl (polyglactin 910). Sutures should not be placed too close to the new cervical os in order to avoid burying the cervix, which may make follow-up examinations more difficult.



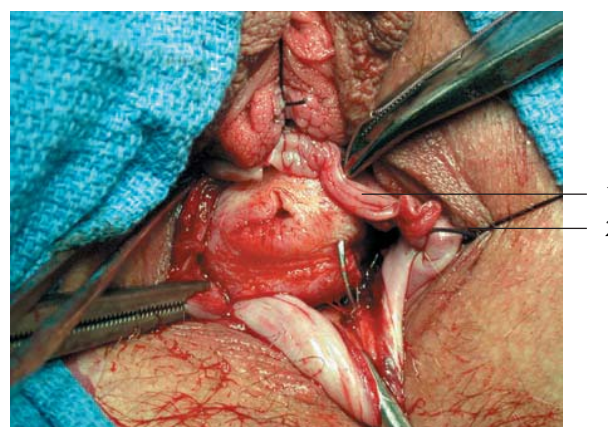

- 1 – Vaginal mucosa
- 2 – Lateral vaginal suture

Figure 14.34. Lateral vaginal closure.

Laterally, due to the excess vaginal mucosa, it is preferable to place a separate figure-of-eight suture through the vaginal mucosa only. Then, a separate suture is placed to reapproximate the vaginal mucosa to the new exocervix.



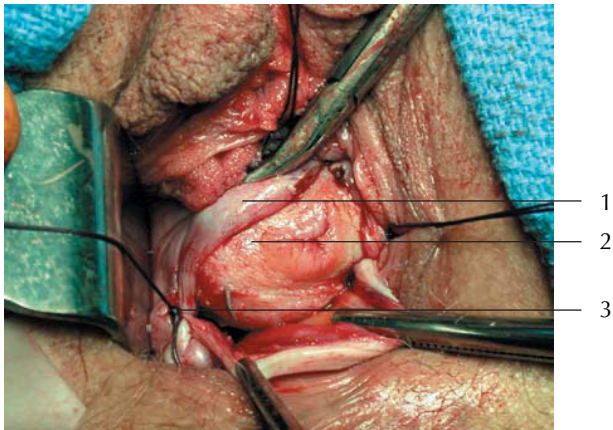

- 1 – Vaginal mucosa
- 2 – Cervix
- 3 – Lateral vaginal suture

Figure 14.35. Contralateral vaginal closure.

An identical procedure is performed on the opposite side. Beginning laterally, the vaginal mucosal sutures are placed. The anterior vaginal mucosa is then sutured to the new exocervix.

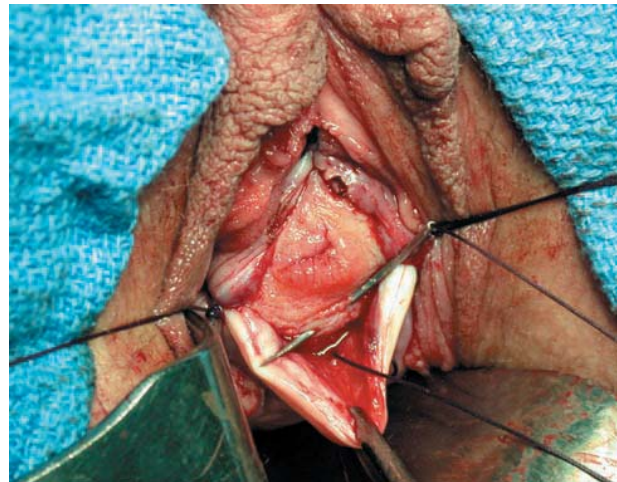

Figure 14.36. Posterior vaginal closure.

The vaginal closure is completed posteriorly in a similar fashion. If needed, additional sutures can be placed in between the previous ones. Sometimes, excess vaginal mucosa may need to be removed with cautery to facilitate the closure (not shown here).

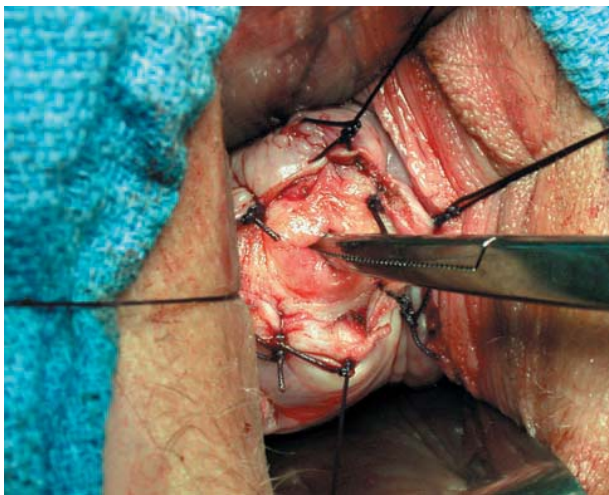

Figure 14.37. Completed vaginal closure.

The cervix is obviously shorter than before the operation, but retains normal anatomic relationships. The new exocervix should remain accessible for monitoring with colposcopic examinations and cytology. At the completion of the vaginal trachelectomy, a laparoscopic re-evaluation of the abdomen and pelvis is performed to verify hemostasis and confirm the integrity of the pelvic structures.

Patient with a macroscopic lesion

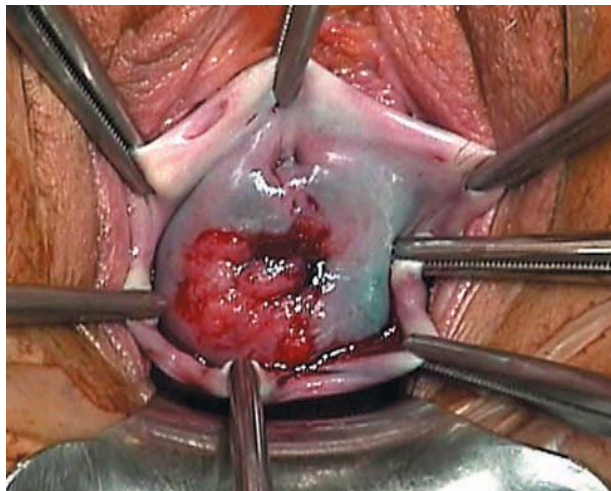

Figure 14.38. Trachelectomy procedure.

The procedure is conducted in a similar fashion for the patient with a macroscopic lesion. Here, it is equally important to completely cover the cervix during the preparatory phase in order to minimize the risk of tumor dissemination. The cervix of a patient with a macroscopic exocervical squamous lesion confirmed by a cervical biopsy is shown.



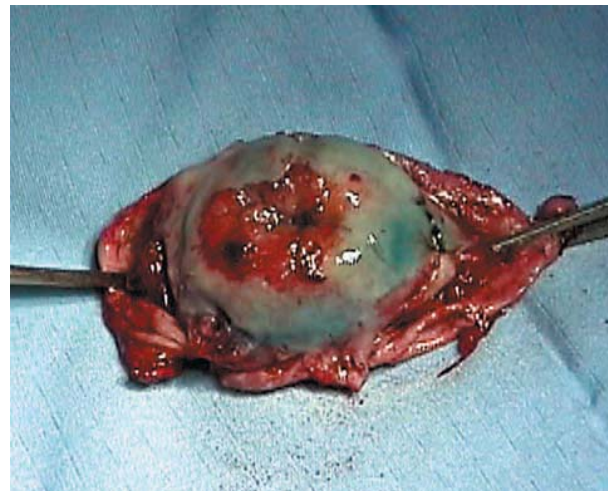

Figure 14.39. Trachelectomy specimen – anterior view.

The anterior/exocervical aspect of the specimen demonstrates the cervix with an exophytic lesion and a rim of vaginal mucosa.



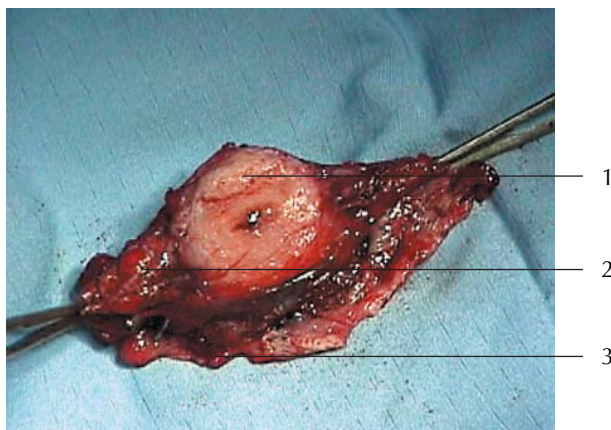

- 1 – Endocervix
- 2 – Right parametrium
- 3 – Vaginal mucosa

Figure 14.40. Trachelectomy specimen – posterior view.

The posterior/endocervical aspect of the specimen demonstrates the endocervical resection margin and the proximal parametrium.



- 1 – Exocervical squamous epithelium
- 2 – Cervical cancer
- 3 – Endocervical glands
- 4 – Endocervical margin

Figure 14.41. Frozen section.

When residual tumor is seen or suspected, the trachelectomy specimen is sent for immediate intraoperative frozen section to assess the distance from the tumor to the endocervical resection margin. At least 8–10 mm of tumor-free tissue should be present between the tumor and the endocervical resection margin. If less than an adequate endocervical margin is present, additional endocervix should be removed or the trachelectomy should be aborted and a vaginal radical hysterectomy performed instead.



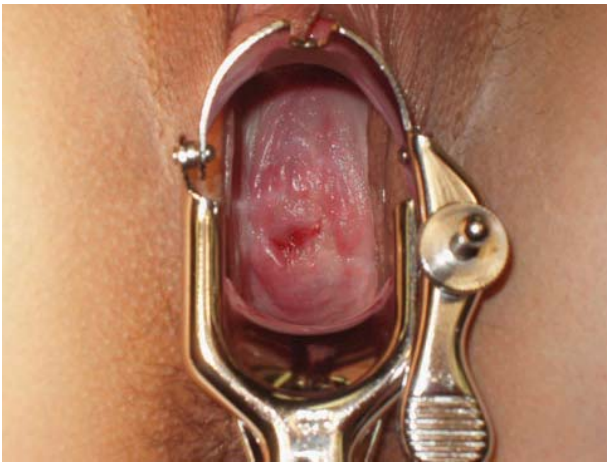

Figure 14.42. Healed trachelectomy.

After complete healing of the trachelectomy, the cervix is now flush with the vaginal apex. The cervical os is visualized. Occasionally, the vaginal mucosa can cover the os and make it difficult to obtain an adequate cytology and endocervical curettage sample. In such cases, cervical dilation may be required. Examining the patient during a menses may aid in the localization of a very small cervical os.

Conclusion

Based on the available oncologic and obstetrical outcomes, the vaginal radical trachelectomy procedure is considered a valuable fertility-preserving alternative for young women with early-stage cervical cancer.

References

1. Plante M. Fertility preservation in the management of gynecologic cancers. *Curr Opin Oncol* 2000;12:497–507.
2. Dargent D, Brun JL, Roy M, Mathevet P, Remy I. La trachélectomie élargie (T.E.). Une alternative à l'hystérectomie radicale dans le traitement des cancers infiltrants développés sur la face externe du col utérin. *J Obstet Gynecol* 1994;2:285–92.
3. Sahdev A, Sohaib SA, Wenaden AE, Shepherd JH, Reznick RH. The performance of magnetic resonance imaging in early cervical carcinoma: a long-term experience. *Int J Gynecol Cancer* 2007;17:629–36.
4. Plante M, Lau S, Brydon L et al. Neoadjuvant chemotherapy followed by vaginal radical trachelectomy in bulky stage IB1 cervical cancer: case report. *Gynecol Oncol* 2006;101:367–70.
5. Shepherd JH, Spencer C, Herod J, Ind TE. Radical vaginal trachelectomy as a fertility-sparing procedure in women with early-stage cervical cancer-cumulative pregnancy rate in a series of 123 women. *BJOG* 2006;113:719–24.
6. Marchiole P, Benchaib M, Buenerd A et al. Oncological safety of laparoscopic-assisted vaginal radical trachelectomy (LARVT or Dargent's operation): a comparative study with laparoscopic-assisted vaginal radical hysterectomy (LARVH). *Gynecol Oncol* 2007;106:132–41.
7. Plante M, Renaud MC, Harel F, Roy M. Vaginal radical trachelectomy: an oncologically safe fertility-preserving surgery. An updated series of 72 cases and review of the literature. *Gynecol Oncol* 2004;94:614–23.
8. Hertel H, Köhler C, Grund D et al; German Association of Gynecologic Oncologists (AGO). Radical vaginal trachelectomy (RVT) combined with laparoscopic pelvic lymphadenectomy: prospective multicenter study of 100 patients with early cervical cancer. *Gynecol Oncol* 2006;103:506–11.
9. Covens A. Preserving fertility in early cervical cancer with radical trachelectomy. *Contemp Ob Gyn* 2004;2:460–6.
10. Alexander-Sefre F, Chee N, Spencer C, Menon U, Shepherd JH. Surgical morbidity associated with radical trachelectomy and radical hysterectomy. *Gynecol Oncol* 2006;101:450–4.
11. Plante M, Renaud MC, Hoskins IA, Roy M. Vaginal radical trachelectomy: a valuable fertility-preserving option in the management of early-stage cervical cancer. A series of 50 pregnancies and review of the literature. *Gynecol Oncol* 2005;98:3–10.

15 Second-look laparoscopy with intraperitoneal catheter placement

Christopher S Awtrey and Nadeem R Abu-Rustum

A common approach to the patient with advanced epithelial ovarian cancer involves initial staging and attempted optimal cytoreduction followed by platinum-based chemotherapy. For most patients with advanced-stage epithelial ovarian cancer this approach leads to a period of clinical remission or, for a minority, complete cure of disease. Physicians monitor patients for disease recurrence by clinical examination, imaging studies, and tumor markers. Even in combination, these are not always highly sensitive for disease persistence or recurrence. The ability to detect tumor deposits <1 cm with currently utilized techniques, such as computed tomography (CT), sonography, and magnetic resonance imaging (MRI), are limited.¹ Furthermore, tumor markers that are initially elevated and normalize after primary therapy do not always guarantee a biopsy-proven remission. In patients with no clinical evidence of tumor after primary surgery and adjuvant chemotherapy, persistent disease is noted in 60% of surgically evaluated patients.² A secondary surgical evaluation is the most accurate method for assessing the status of disease.

A second-look laparotomy is defined as a comprehensive diagnostic surgical evaluation performed in patients with a history of epithelial ovarian cancer who are deemed clinically free of disease by physical examination, imaging studies, and tumor markers. The procedure consists of a thorough evaluation of the peritoneal cavity and obtaining biopsies of any suspicious nodules or adhesions. In the absence of gross disease, biopsies and washings of normal-appearing surfaces are taken in a systematic manner to be evaluated for microscopic involvement. The procedure also permits resection of any gross disease and the placement of an intraperitoneal catheter to infuse chemotherapy as consolidation treatment in patients who have no evidence or microscopic evidence of

disease. Hoskins et al reported that complete resection of visible disease at the time of second-look laparotomy was associated with an improved survival.³ Laparoscopy appears to be an acceptable alternative to laparotomy and is associated with less morbidity, shorter operating time, shorter hospital stay, and lower hospital charges.⁴ With current technology, laparoscopy should not be associated with a decreased sensitivity of the procedure.^{4,5}

The second-look procedure can be divided into three separate components. As with the initial surgical evaluation, the first step is abdominal entry, restoration of normal anatomy, and evaluation of the peritoneal cavity. Unlike primary evaluation, adhesions often markedly hinder this process. Indeed, in some cases the adhesions can be so dense that incidental enterotomy may occur upon attempted abdominal entry. Adhesions can be due to either postoperative changes or to microscopic tumor deposits. Biopsies should be taken from the adhesions and sent for pathologic evaluation. Upon abdominal entry, washings are also taken to be assessed for microscopic cytologic evidence of disease.

Evaluation of the abdominal cavity involves visualizing and palpating the bowel and its mesentery, the liver edge and diaphragmatic surfaces, as well as the pelvic peritoneal surfaces. If there is no evidence of disease, the second portion of the procedure is to obtain multiple random biopsies from these peritoneal surfaces. The paracolic gutters, diaphragmatic surfaces, entire abdominopelvic peritoneum, and remaining omentum are all biopsied. The third portion of the procedure is to evaluate the nodal basins. Again, this is done by palpation and biopsy from the pelvic and paraaortic regions. In general, patients who had advanced disease and did not undergo lymph node sampling at the time of initial

cytoreductive surgery are candidates for lymph node sampling at the time of second-look laparoscopy.

The substitution of video laparoscopy for laparotomy clearly benefits the patient with respect to postoperative recovery; however, it does present the surgical team with a unique set of challenges. Due to the high frequency of intestinal adhesions to the previous midline abdominal incision, blind introduction of a Veress needle in the periumbilical area is dangerous. The preferred method of abdominal entry is an open laparoscopic technique, away from the prior incision site. This reduces, but does not eliminate, the risk of bowel injury upon entry. A shortcoming with the application of minimally invasive techniques to this procedure is the limited tactile sensation available to palpate the peritoneal and diaphragmatic surfaces and nodal basins. To a certain extent, this can be overcome by close visual inspection with the laparoscope and use of a straight, blunt probe. For the patient needing nodal sampling, this is performed in the same manner as in an open procedure. Laparoscopic lymph node sampling is described elsewhere in this text.

Since approximately half of the patients found to be disease free at second-look evaluation go on to develop

recurrent disease, several consolidation strategies have been designed to improve survival. Intraperitoneal (IP) chemotherapy offers many theoretical advantages over intravenously administered agents, including the ability to deliver extremely high concentrations of drug to the IP compartment. Barakat et al recently described the long-term follow-up of patients treated at Memorial Hospital with IP chemotherapy.⁶ Patients treated with IP therapy after a negative second-look evaluation had a median survival of 8.7 years, and in those with microscopic disease the median survival was 4.8 years. Although never studied in a prospective randomized manner, the use of IP chemotherapy as a consolidation technique appears promising. Placement of the IP catheter at the time of second-look laparoscopy is simple and safe. The criteria for placing an IP port at the time of second look include a lack of significant adhesions, so as not to interfere with IP drug distribution, and disease of no greater than 5 mm in any dimension. The use of laparoscopy in second-look procedures is likely to expand as gynecologic oncologists become more familiar and comfortable with these techniques. Moreover, minimally invasive technology continues to advance, and operative gynecologic oncology will benefit from these developments.

Survey and biopsies

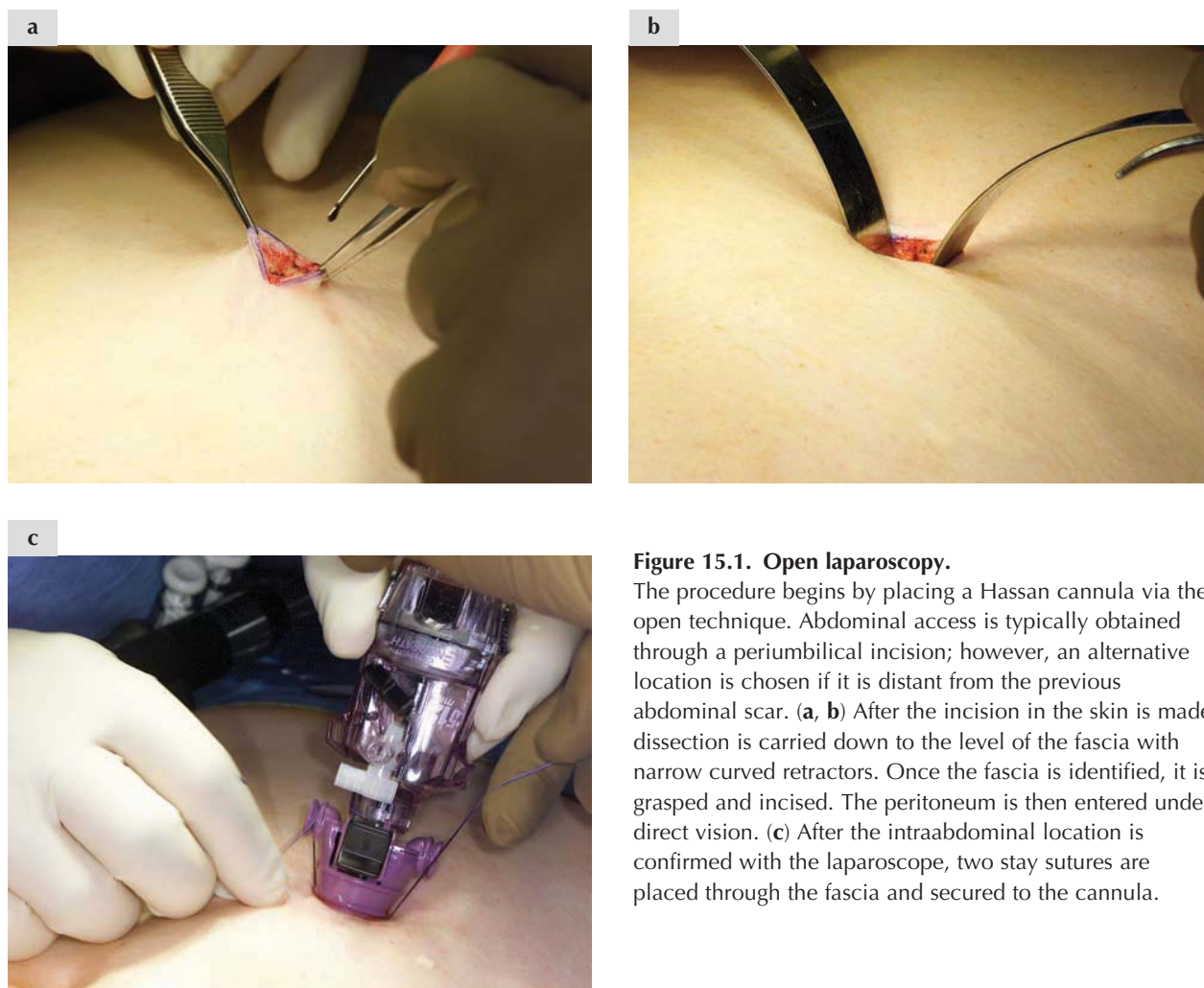

Figure 15.1. Open laparoscopy.

The procedure begins by placing a Hassan cannula via the open technique. Abdominal access is typically obtained through a periumbilical incision; however, an alternative location is chosen if it is distant from the previous abdominal scar. (a, b) After the incision in the skin is made, dissection is carried down to the level of the fascia with narrow curved retractors. Once the fascia is identified, it is grasped and incised. The peritoneum is then entered under direct vision. (c) After the intraabdominal location is confirmed with the laparoscope, two stay sutures are placed through the fascia and secured to the cannula.

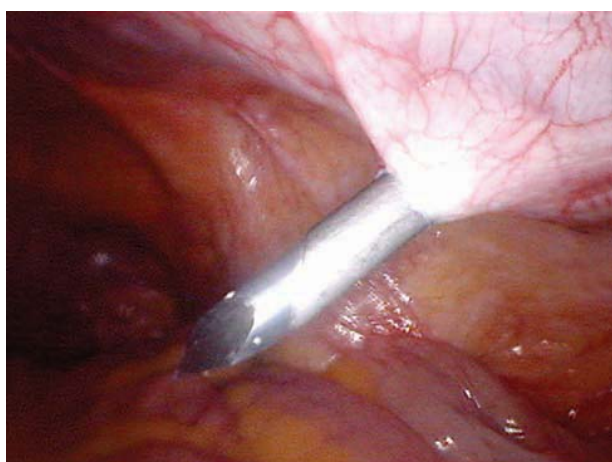

Figure 15.2. Placement of additional trocars.

Once pneumoperitoneum has been obtained, additional trocars are inserted through the lower quadrants. Under direct visualization, the lower quadrant trocars are introduced with care to avoid the inferior epigastric vessels. They are placed 1–2 cm medial and superior to the anterior superior iliac crests. Extensive adhesions, when present, should be taken down prior to inserting the lower quadrant trocars. If this is not possible (i.e. bilateral or extremely dense adhesions), the trocars are placed in alternative sites where direct entry can be observed with the laparoscope.

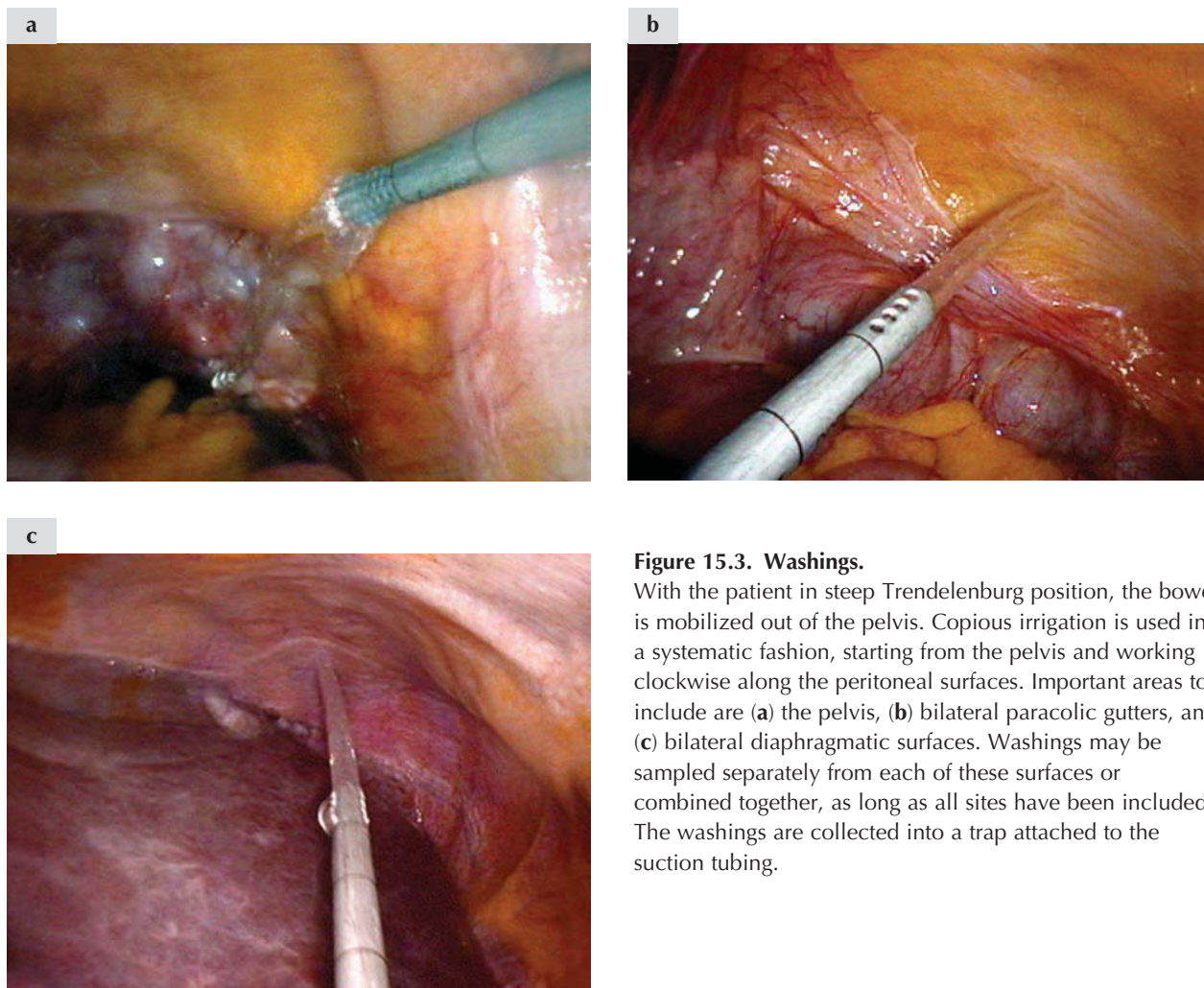

Figure 15.3. Washings.

With the patient in steep Trendelenburg position, the bowel is mobilized out of the pelvis. Copious irrigation is used in a systematic fashion, starting from the pelvis and working clockwise along the peritoneal surfaces. Important areas to include are (a) the pelvis, (b) bilateral paracolic gutters, and (c) bilateral diaphragmatic surfaces. Washings may be sampled separately from each of these surfaces or combined together, as long as all sites have been included. The washings are collected into a trap attached to the suction tubing.



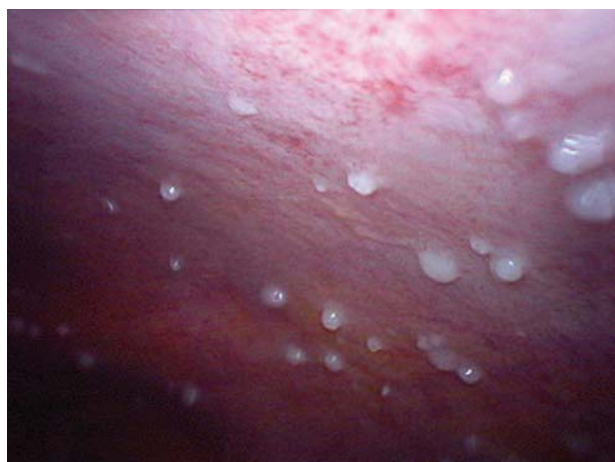

Figure 15.4. Peritoneal nodules.

Although patients undergoing a second-look laparoscopy have no clinical evidence of disease, tumor is often discovered intraoperatively. Isolated small tumor nodules, carcinomatosis, or substantial masses may be found. Shown here is peritoneal carcinomatosis discovered at the time of a second-look laparoscopy. Frozen-section biopsies should be obtained from any suspicious areas. If a positive biopsy is returned, the diagnostic portion of the procedure is complete. A careful survey should continue to determine the extent of disease and the need for resection.

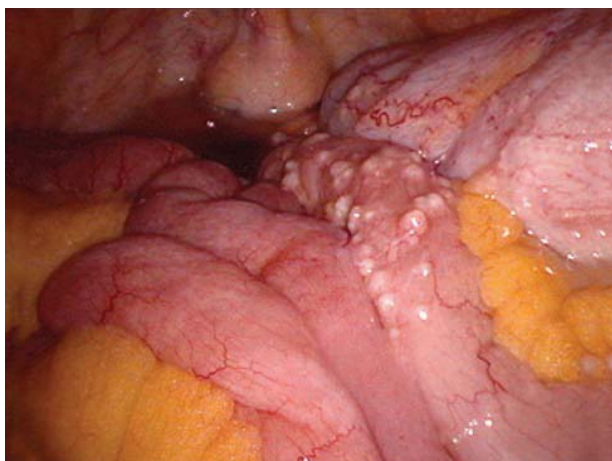

Figure 15.5. Bowel nodules.

Tumor nodules can be diffuse or localized. In this patient, tumor nodules were found in a segmental manner along the small bowel serosa. This underscores the need for systematic evaluation of the entire small bowel to search for unanticipated disease.

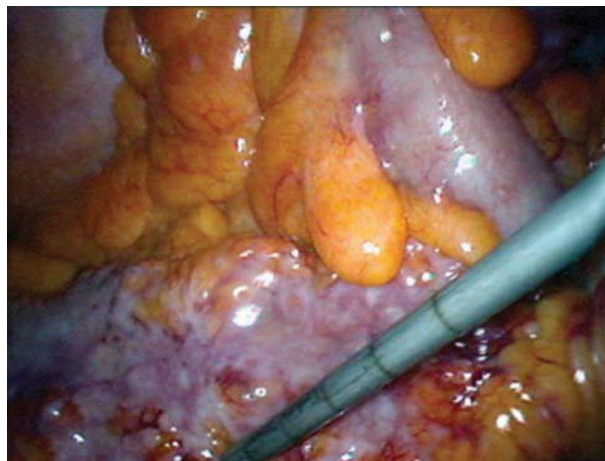

Figure 15.6. Large tumor mass.

Occasionally, a large tumor mass will be found at the time of a second-look laparoscopy. Care should be taken to evaluate the mass and the rest of the peritoneal cavity. Isolated sites of disease should be considered for resectability. Patients who have complete gross resection of tumor at the time of the second look have a better overall prognosis. Laparotomy or hand-assisted laparoscopy are considerations for tumor resection at the time of the second-look procedure.

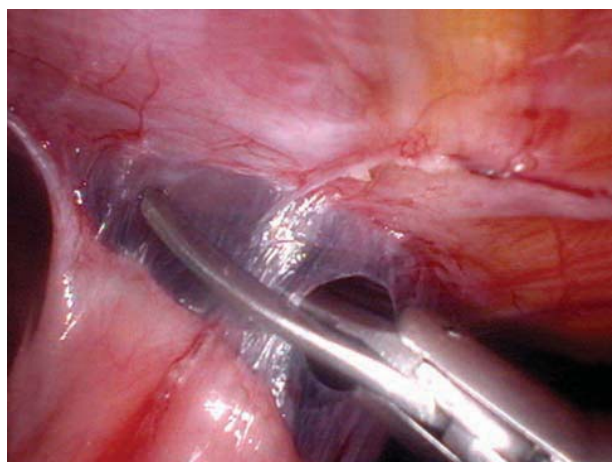

Figure 15.7. Adhesions.

Adhesions are frequently noted at the time of re-exploration. The adhesions should be lysed and biopsied, as tumor deposits are often discovered microscopically at the site of adhesions. Filmy adhesion can easily be released by cutting through the clear, avascular portion with the endoscopic scissors. Use of monopolar cautery should be limited as thermal injuries may occur. Patients suffering unrecognized bowel injuries may present several days later with signs of intestinal perforation.

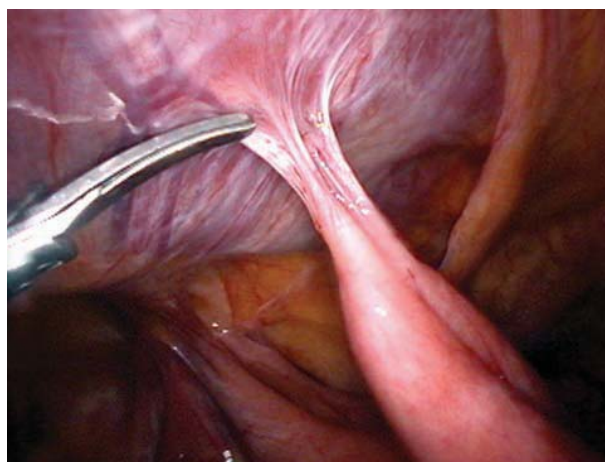

Figure 15.8. Dense adhesions.

Dense intestinal adhesions can present a challenging problem. The adhesions should be transected close to the anterior abdominal wall in order to minimize the risk of enterotomy. However, if too much anterior abdominal wall is incised, the dissection may track into the retroperitoneum. Care should be taken to identify the occasional patient who has herniated tissue through the previous laparotomy scar.

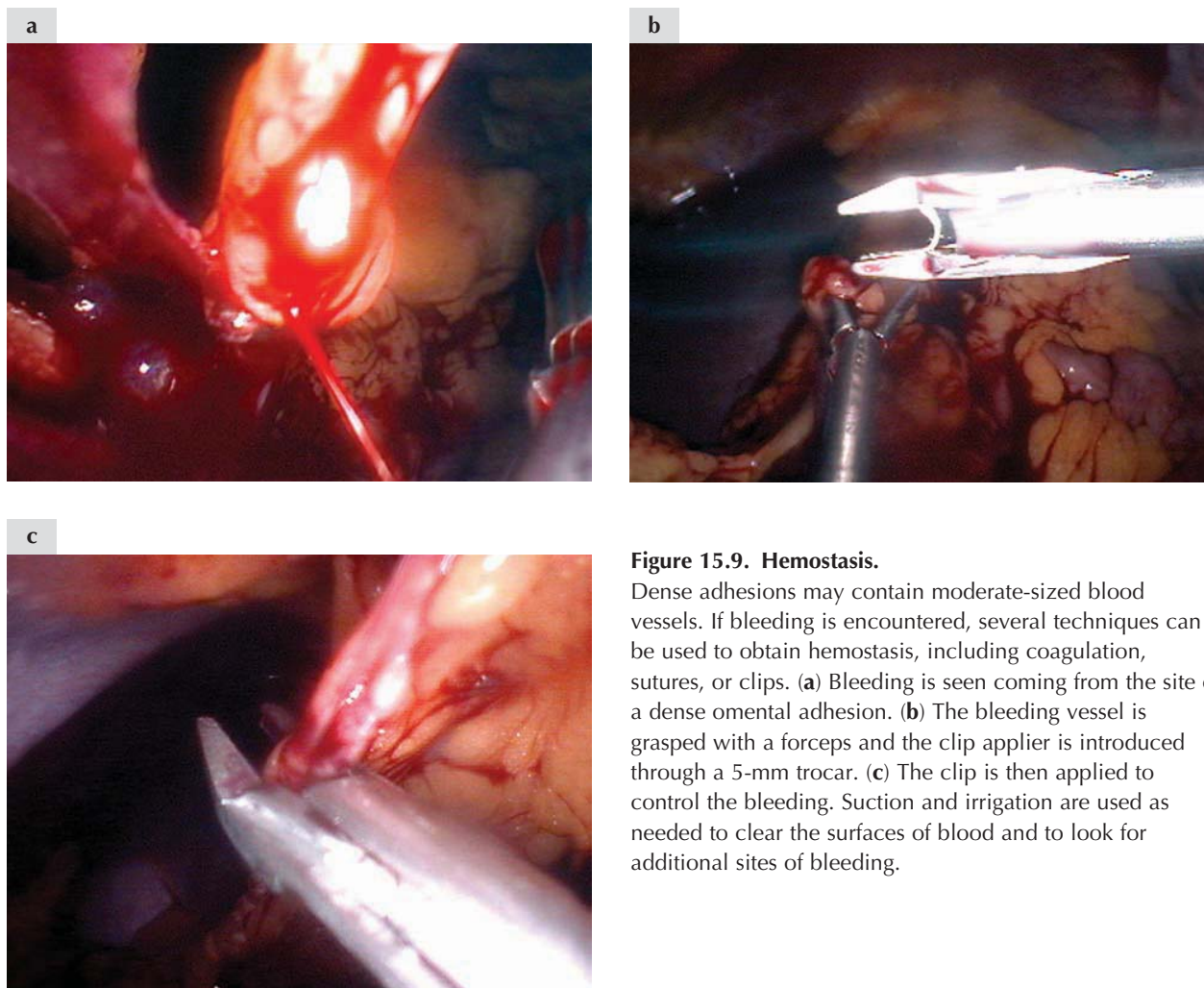

Figure 15.9. Hemostasis.

Dense adhesions may contain moderate-sized blood vessels. If bleeding is encountered, several techniques can be used to obtain hemostasis, including coagulation, sutures, or clips. (a) Bleeding is seen coming from the site of a dense omental adhesion. (b) The bleeding vessel is grasped with a forceps and the clip applicator is introduced through a 5-mm trocar. (c) The clip is then applied to control the bleeding. Suction and irrigation are used as needed to clear the surfaces of blood and to look for additional sites of bleeding.

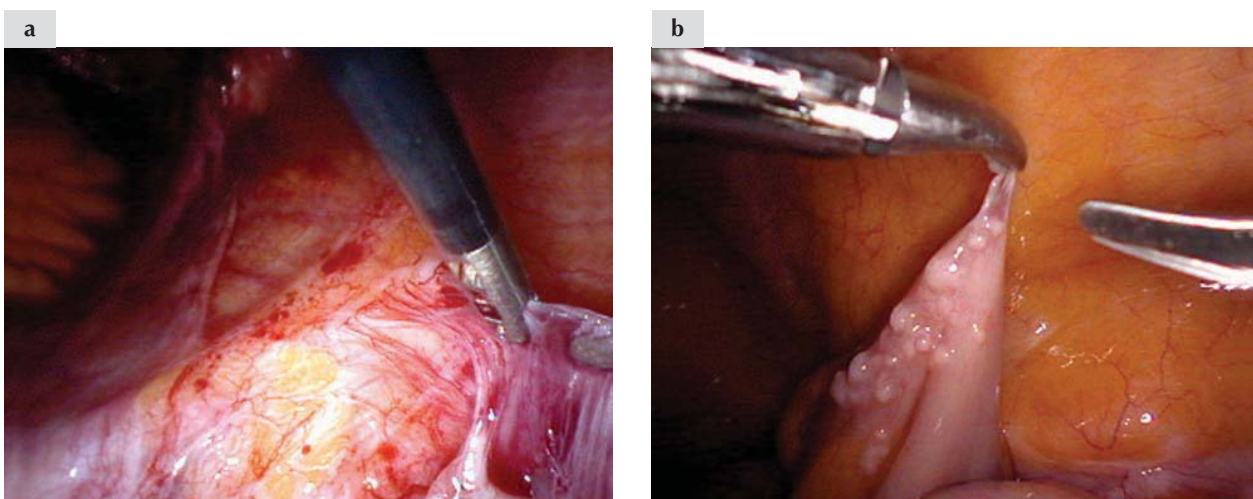

Figure 15.10. Targeted biopsies.

Biopsies are taken from all suspicious areas, adhesions, and normal surfaces. (a) In this case, a biopsy forceps is used to take a biopsy through the thin, avascular portion of an adhesion. Once the biopsy is taken, the adhesion should be inspected for hemostasis. Small perforating vessels may bleed once tension is released. (b) Excisional biopsies of suspected tumor nodules may be taken with the scissors after placing the specimen on traction to define a clear, avascular plane.

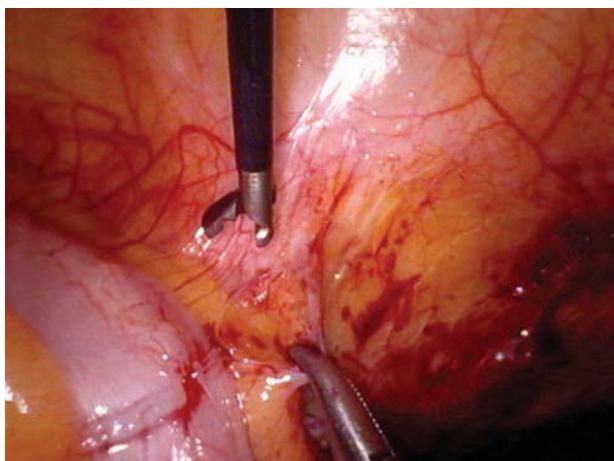

Figure 15.11. Random biopsies.

Random biopsies are taken from the pelvic peritoneum, left and right paracolic gutters, the diaphragmatic surfaces, and anterior peritoneal surfaces. This is in addition to any suspicious sites and areas of adhesions, which should be sampled as well. If a positive biopsy is found on frozen section, additional random biopsies are unnecessary.



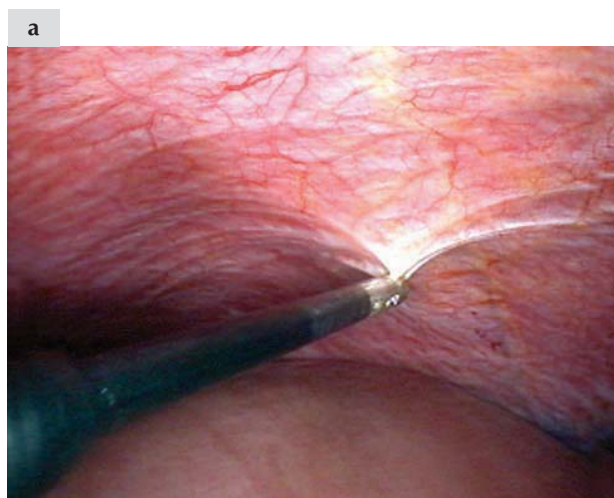

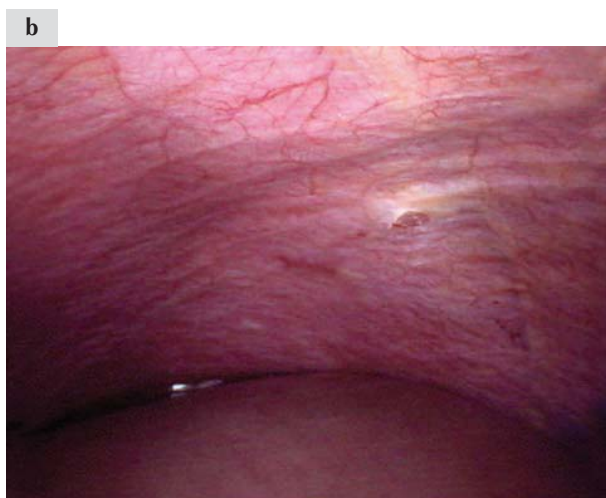

Figure 15.12. Diaphragm biopsy.

The biopsy forceps is used for most of the random biopsies. (a) The peritoneum is pulled inferiorly to obtain the biopsy. The biopsy is obtained by using a short jerking motion to remove the tissue while the jaws of the instrument remain closed. This instrument has a sharp cutting edge that facilitates specimen retrieval. If bleeding is encountered, electrocautery is used to achieve hemostasis. (b) While a generous biopsy specimen is desired, overzealous sampling could lead to inadvertent perforation of the diaphragm. The diaphragm is seen here before and after biopsy.

Intraperitoneal catheter placement

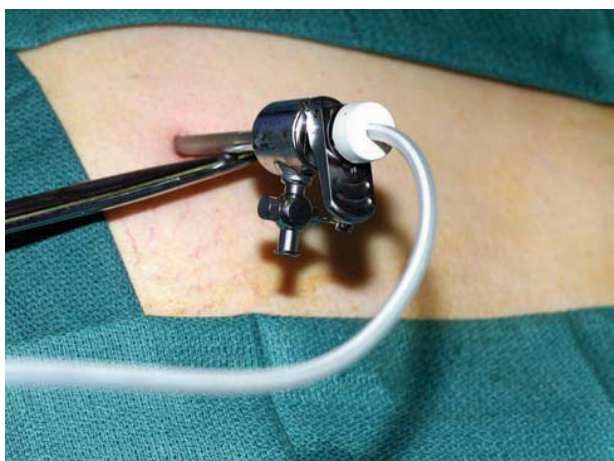

Figure 15.13. Introducing the catheter.

Once the examination, washings, and biopsies have all been completed, the intraperitoneal (IP) catheter is placed. All operative sites should be re-examined for hemostasis. The IP catheter is inserted through the 5-mm left lower quadrant trocar. IP catheters are placed in patients who are found to have no gross residual disease or only small-volume disease, making them candidates to receive IP chemotherapy.

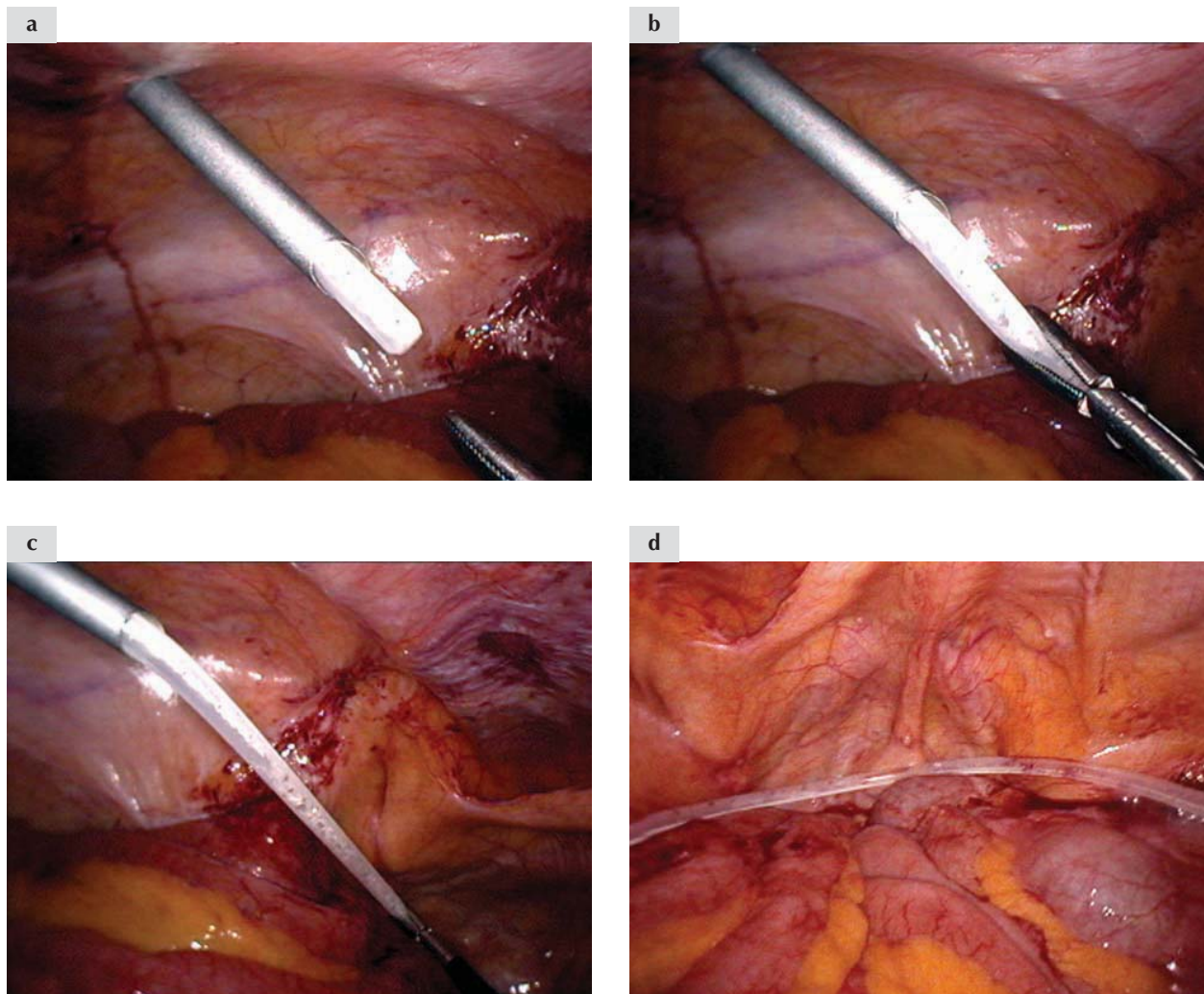

Figure 15.14. Manipulating the catheter.

(a) Once introduced through the trocar, further manipulation of the catheter is accomplished under direct visualization with the assistance of an atraumatic grasper. (b, c) The intraperitoneal (IP) catheter is guided into the pelvis using the grasper. (d) The catheter should curve through the base of the pelvis and the tip should reside on the contralateral side, still within the true pelvis. It extends from the left lower quadrant port site down into the pelvis and ends in the right lower quadrant to allow for dispersion of the infused agents across all of these areas. The trocar through which the catheter was inserted is now removed.



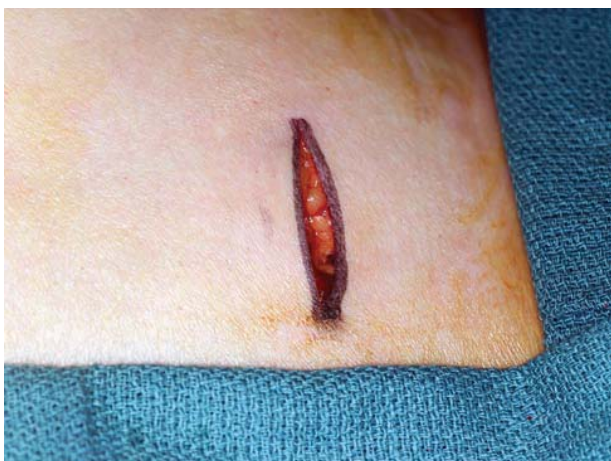

Figure 15.15. Port site location.

The port is placed in the midclavicular line over the second lowest ipsilateral rib. A small horizontal incision is made to accommodate the diameter of the port, which is approximately 4 cm. The incision is carried down to, but not through, the level of the fascia. If the port is not placed over the ribs, it may invert, rendering the reservoir inaccessible.

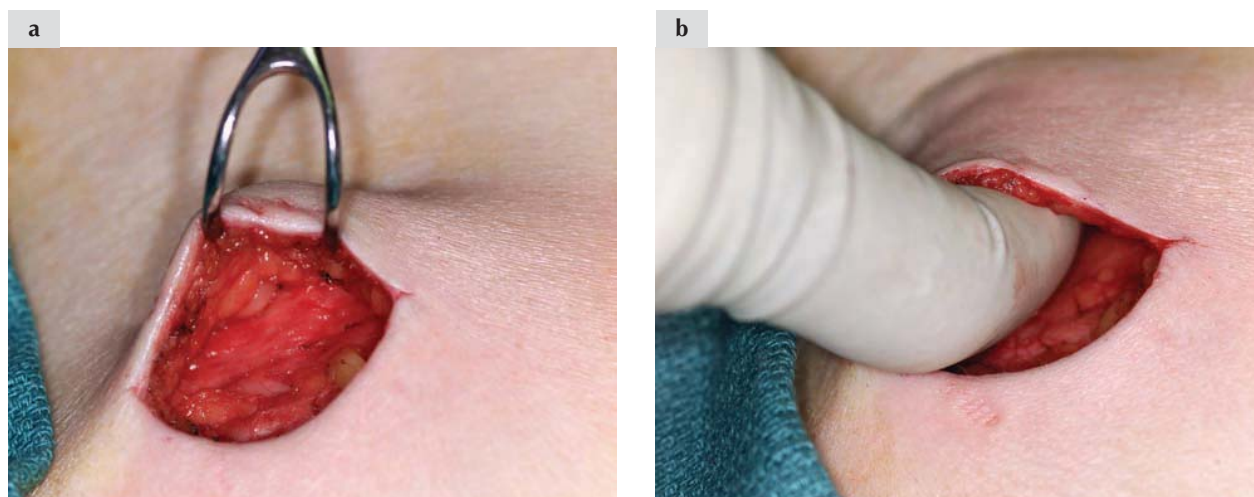

Figure 15.16. Developing the pocket.

(a) The inferior edge of the incision is elevated and undermined with electrocautery. (b) Blunt dissection is also used to mobilize the subcutaneous tissues and create a pocket for the intraperitoneal (IP) port. The reservoir is inserted to assess the size of the pocket. The reservoir should have limited mobility when placed into the pocket so that it rests firmly on the chest wall, providing the necessary support to facilitate access. Once the pocket is the correct size, hemostasis should be achieved, as it can be difficult to obtain once the port is in situ.

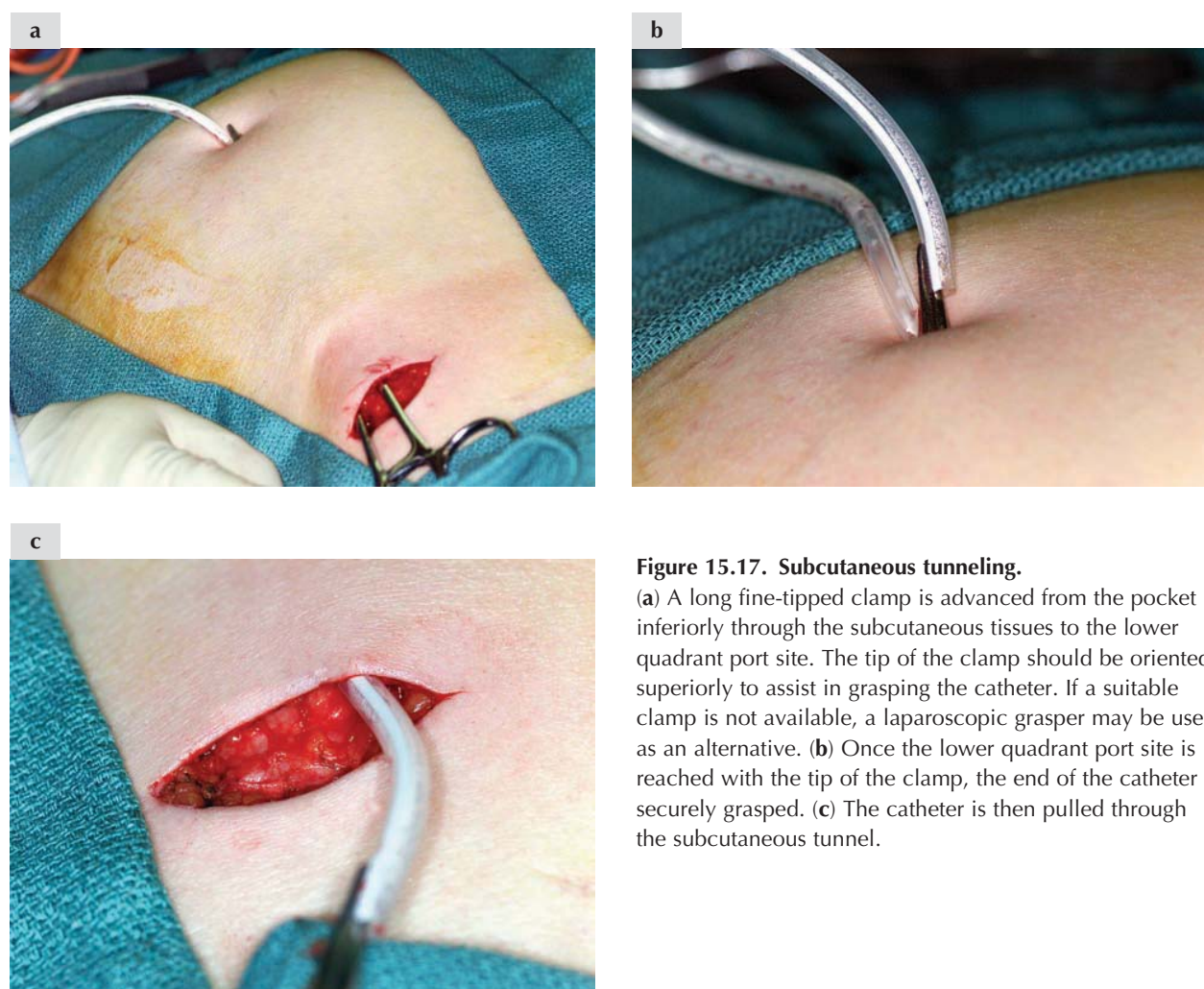

Figure 15.17. Subcutaneous tunneling.

(a) A long fine-tipped clamp is advanced from the pocket inferiorly through the subcutaneous tissues to the lower quadrant port site. The tip of the clamp should be oriented superiorly to assist in grasping the catheter. If a suitable clamp is not available, a laparoscopic grasper may be used as an alternative. (b) Once the lower quadrant port site is reached with the tip of the clamp, the end of the catheter is securely grasped. (c) The catheter is then pulled through the subcutaneous tunnel.



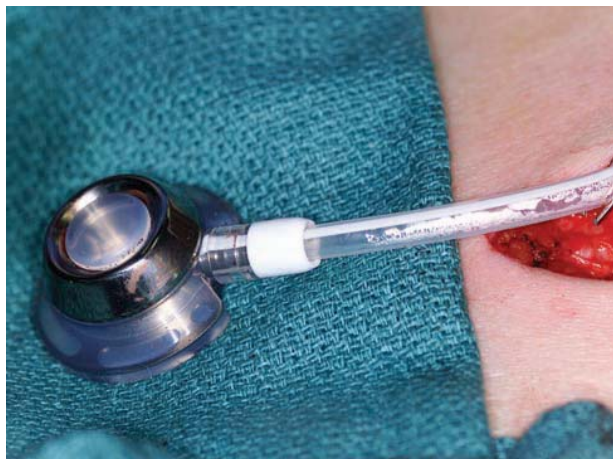

Figure 15.18. Connecting the reservoir.

The catheter tubing is connected to the port and the catheter lock is applied; the clear end of the lock is placed against the hub. Once attached, heparinized saline is infused through the catheter. The attachment between the tubing and the port must be secure to prevent inadvertent infusion of chemotherapeutic agents into the subcutaneous tissues.

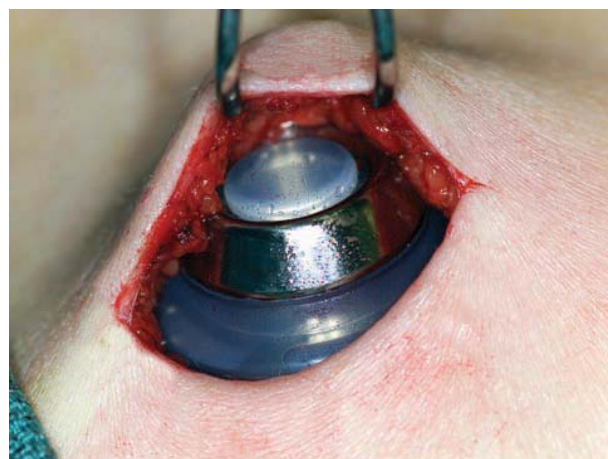

Figure 15.19. Inserting the port.

The port is then advanced into the pocket to ensure that it will fit correctly. Adjustments can be made at this point if the pocket is not the correct size.

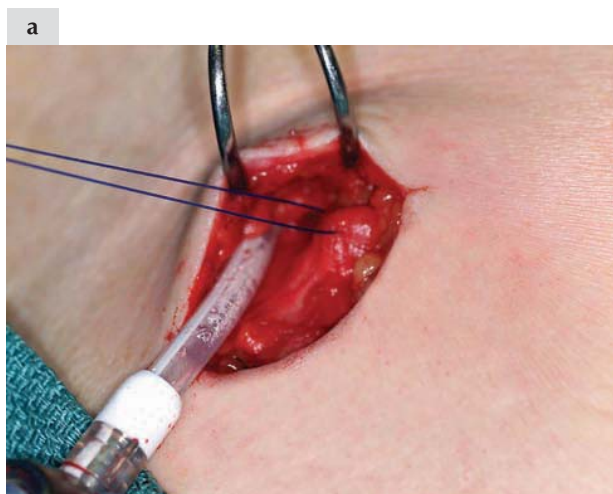

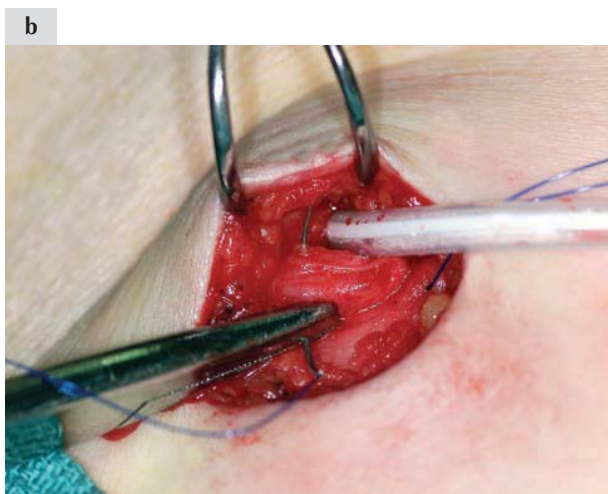

Figure 15.20. Placing the sutures.

3–0 Polypropylene sutures are used to anchor the port in place. Three sutures are placed to prevent rotation of the reservoir. (a) All the sutures are inserted through the fascia before placing any of them through the port. (b) Care is taken to ensure that the catheter is not damaged during placement of the sutures. An inadvertent needle stick through the catheter can cause leakage of chemotherapeutic agents.

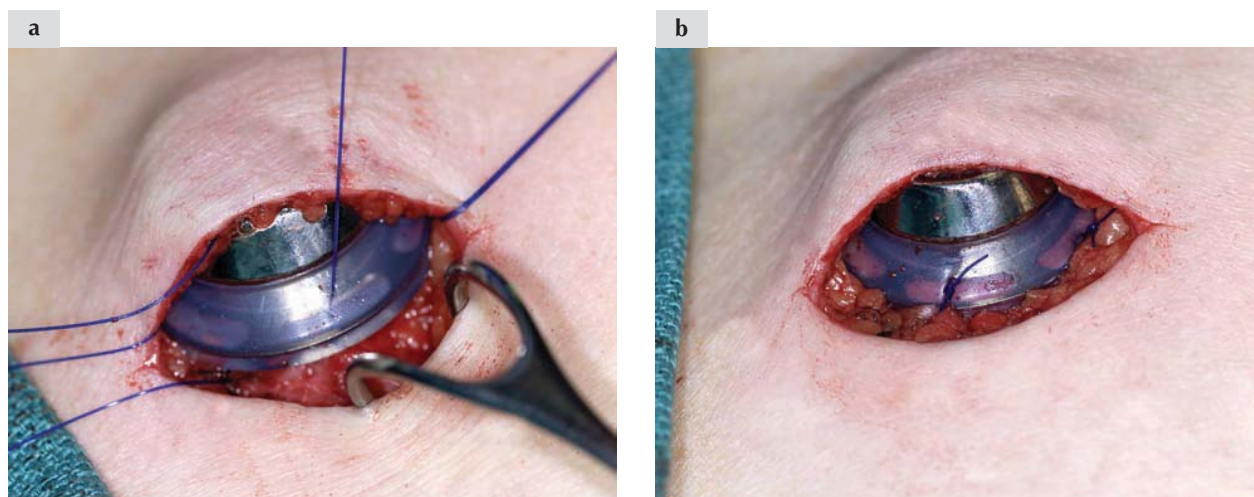

Figure 15.21. Suturing the port.

(a) After all the sutures have been placed through the fascia, they are then placed through the port; the sutures are inserted through openings provided at the port edges. Once all sutures have been placed, the port is tied down, starting first with the most distal suture. (b) When all the sutures have been tied, the port should be correctly oriented within the pocket, with the infusion site close to the skin surface.



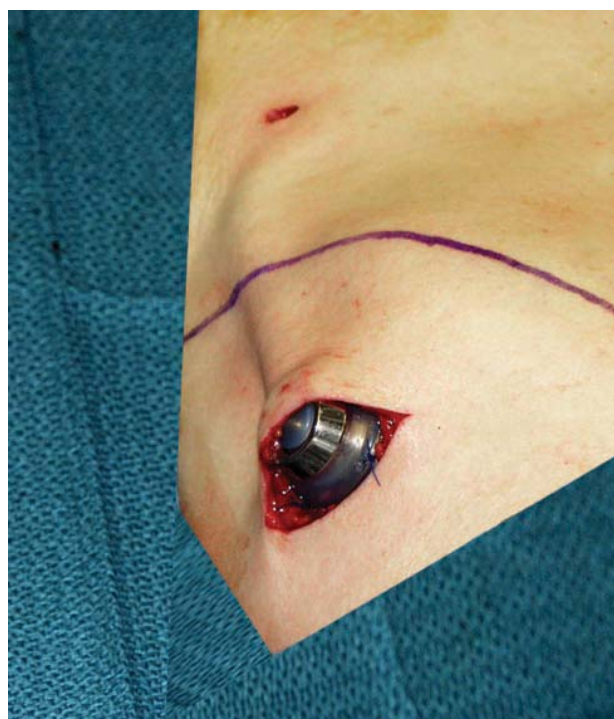

Figure 15.22. Port in situ.

In this particularly thin patient, the course of the catheter can be seen as it passes from the reservoir to the left lower quadrant port site. The outlined costal margin demonstrates the proper placement of the port in relation to the lower ribs.



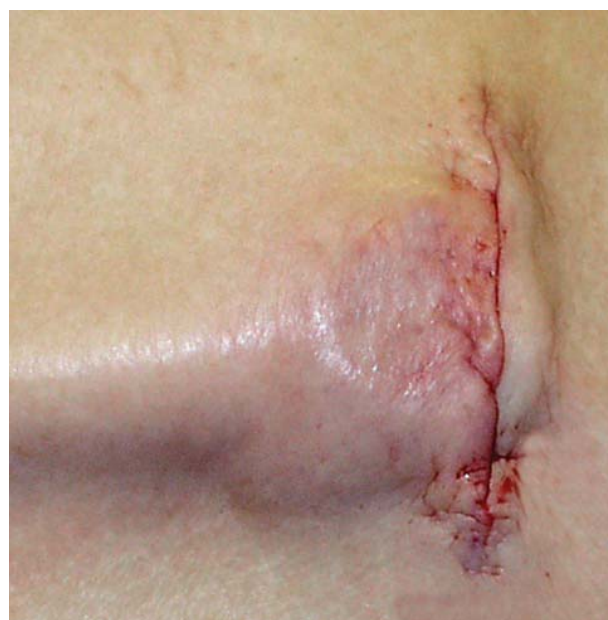

Figure 15.23. Closing the incision.

The skin incision is closed in two layers. Interrupted delayed absorbable sutures are used to approximate the subcutaneous tissue and to take tension off the skin sutures. The skin is closed in a running subcuticular fashion with 4-0 poliglecaprone sutures.

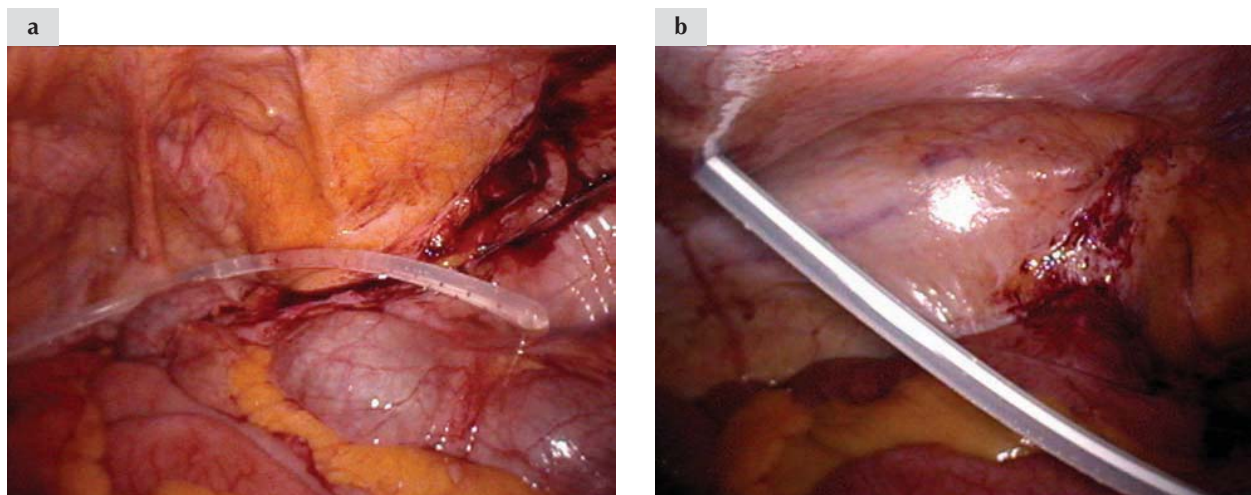

Figure 15.24. Flushing the catheter.

The peritoneum is re-examined laparoscopically for hemostasis and to assess placement of the catheter. (a) The catheter is repositioned as needed and then flushed transcutaneously with heparinized saline to ensure patency. (b) The course of the catheter through the subcutaneous tunnel is examined, and any slack is removed laparoscopically by gently tugging on the catheter. The remaining trocars are removed under direct visualization, and the port sites are closed in the standard fashion.

References

1. Ozols RF, Rubin SC, Thomas G, Robboy S. Epithelial ovarian cancer. In: Hoskins WJ, Perez CA, Young RC (eds). Principles and practice of gynecologic oncology, 3rd edn. Philadelphia: Lippincott-Raven, 2000: 1025.
2. Rubin SC, Hoskins WJ, Hakes TB et al. Serum CA 125 levels and surgical findings in patients undergoing secondary operations for epithelial ovarian cancer. Am J Obstet Gynecol 1989;160:667–71.
3. Hoskins WJ, Rubin SC, Dulaney E et al. Influence of cytoreductive surgery at the time of second look laparotomy on survival of patients with epithelial ovarian cancer. Gynecol Oncol 1989;34:365–71.
4. Abu-Rustum NR, Barakat RR, Siegel PL et al. Second-look operation for epithelial ovarian cancer: laparoscopy or laparotomy? Obstet Gynecol 1996;88:549–53.
5. Hussain A, Chi DS, Prasad M et al. The role of laparoscopy in second-look evaluations for ovarian cancer. Gynecol Oncol 2001;80:44–7.
6. Barakat RR, Sabbatini P, Bhaskaran D et al. Intraperitoneal chemotherapy for ovarian carcinoma: results of long-term follow-up. J Clin Oncol 2002;20:694–8.

16 Extrapерitoneal lymph node dissection

Yukio Sonoda, Denis Querleu, and Eric Leblanc

The laparoscopic extraperitoneal approach for dissecting the paraaortic nodes combines the benefits of laparoscopy with those of an extraperitoneal dissection. It has been most commonly used for the surgical staging of patients with locally advanced cervical cancer, but can be applied to other circumstances when the paraaortic nodes require thorough evaluation. For patients who are going to be treated with radiation, traditional transperitoneal paraaortic lymph node sampling via laparotomy has been associated with increased radiation-induced gastrointestinal toxicity secondary to resulting bowel adhesions. An extraperitoneal approach has been shown to decrease toxicity, owing to the decreased incidence of bowel adhesions. Transperitoneal laparoscopy has also been employed, with good success, to sample the paraaortic nodes. Benefits of the laparoscopic extraperitoneal approach compared to a laparoscopic transperitoneal approach include operative feasibility in spite of previous abdominal surgery, decreased risk of direct bowel injury, and decreased bowel adhesion formation. Benefits over an extraperitoneal laparotomy include decreased wound complications and possibly decreased hospital stay and treatment delays.

When this procedure is used in the management of patients with advanced cervical cancer who are about to undergo radiation therapy, it may lead to an alteration of the radiation fields in a significant portion of patients. Thus, we and others routinely perform this procedure on all patients with FIGO Stages IB2–IVA with no clinical or radiological evidence of distant spread.

Laparoscopic anatomy of the retroperitoneum via a left-sided extraperitoneal view may initially be difficult to interpret; however, knowledge of such a view is crucial for this procedure, as the dissection takes place around major vascular structures. Additionally, surgeons working in this region should

be comfortable managing possible vascular injuries either by laparoscopy or by laparotomy.

Prior to undertaking the procedure, the surgeon should obtain a radiological study – i.e. a computed tomography (CT) scan – to evaluate the retroperitoneal structures and rule out any vascular abnormalities. Careful identification of the major landmarks is crucial for the success of this dissection. The remainder of this chapter illustrates the technical steps for this procedure.

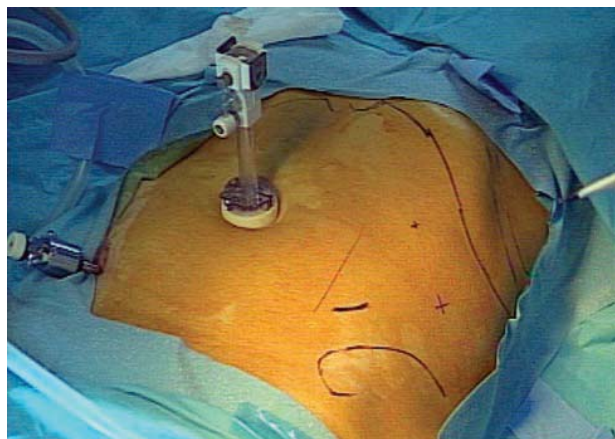

Figure 16.1. Diagnostic laparoscopy and trocar placement.

Diagnostic laparoscopy is performed prior to the extraperitoneal dissection to inspect the peritoneal cavity and rule out carcinomatosis. This is carried out using an umbilical port and a right lower quadrant port. During this step, the pelvis can be inspected for bulky lymphadenopathy. Trocar placement for the extraperitoneal dissection is illustrated in this photograph. A 15-mm incision for the finger dissection is made 3–4 cm medial to the left iliac spine. Two accessory trocars are used: a 10-mm trocar is placed in the left mid-axillary line and a 5-mm trocar is placed in the anterior axillary line approximately 5 cm below the rib cage.

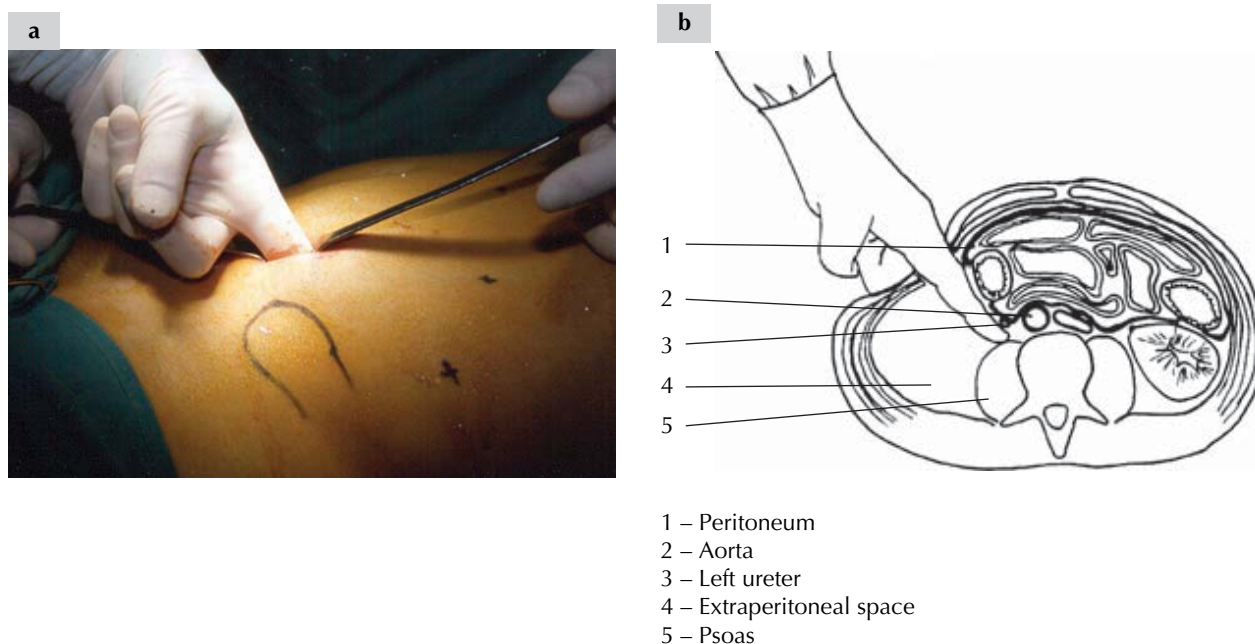

Figure 16.2a,b. Finger dissection.

The opening of the extraperitoneal space begins with a finger dissection. Using the incision medial to the iliac spine, the surgeon introduces an index finger through the abdominal fascia and muscles, being careful not to perforate the peritoneum. The dissection begins by first identifying the psoas muscle followed by the left common iliac artery. After identifying these two landmarks, the peritoneum is freed in the cephalic direction off the abdominal wall muscles. The finger dissection can be done under laparoscopic guidance using the umbilical port or blindly after carefully dissecting through the various layers of the abdominal wall to identify the preperitoneal space.

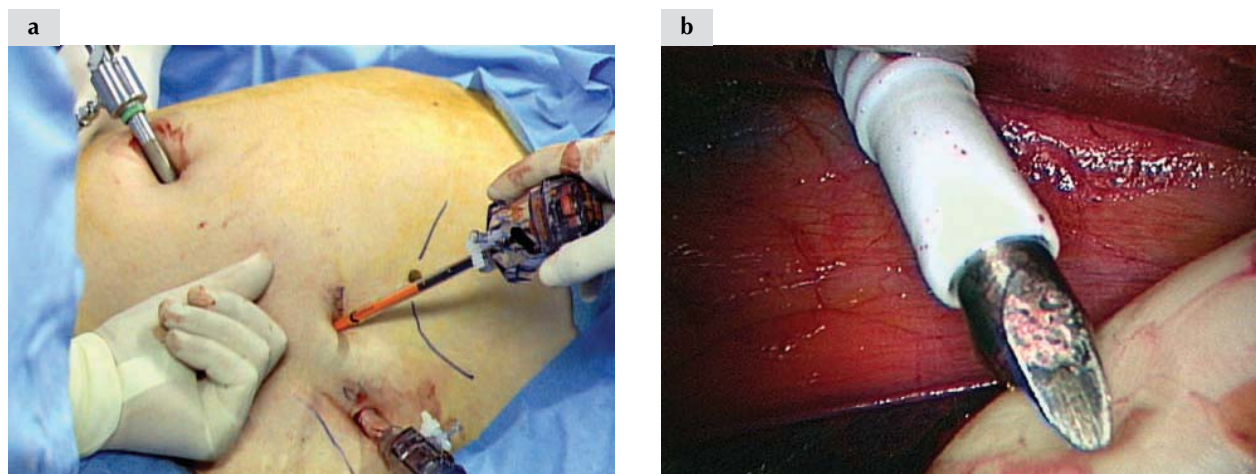

Figure 16.3. Additional trocar.

(a) After the separation of the peritoneal sac from the abdominal wall, accessory trocars can be placed under finger guidance. The surgeon must be sure to have separated the peritoneum off the abdominal wall at the points where the accessory ports are to be placed. (b) The operator should ensure that the trocar does not accidentally pierce the peritoneal reflection, which would make insufflation of the retroperitoneal space difficult. This photograph illustrates how the accessory trocar is introduced into the extraperitoneal space at a point where the peritoneal sac has been separated from the abdominal wall.

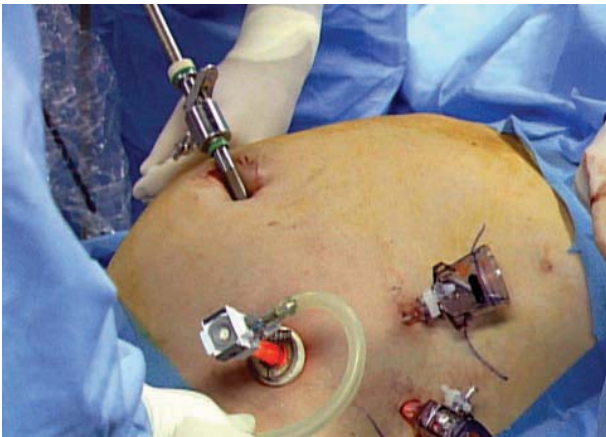

Figure 16.4. Final port placement.

Once the additional two trocars have been placed, the surgeon's index finger is removed; a balloon trocar is placed into the extraperitoneal space under laparoscopic guidance. To ensure pneumostasis, the laparoscope is placed through the balloon trocar. This photograph illustrates the three ports that are required for this procedure.

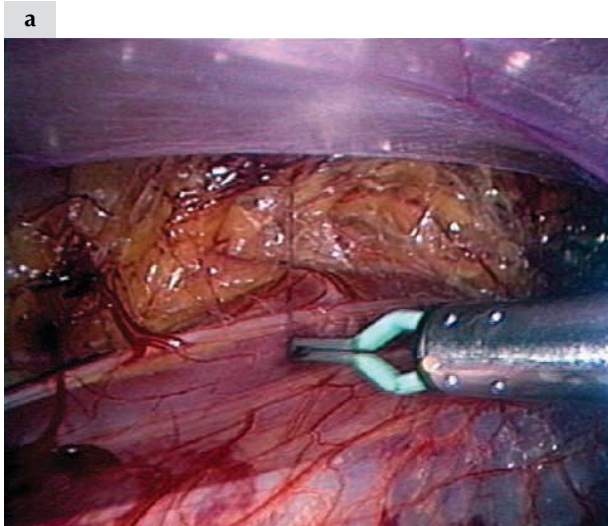

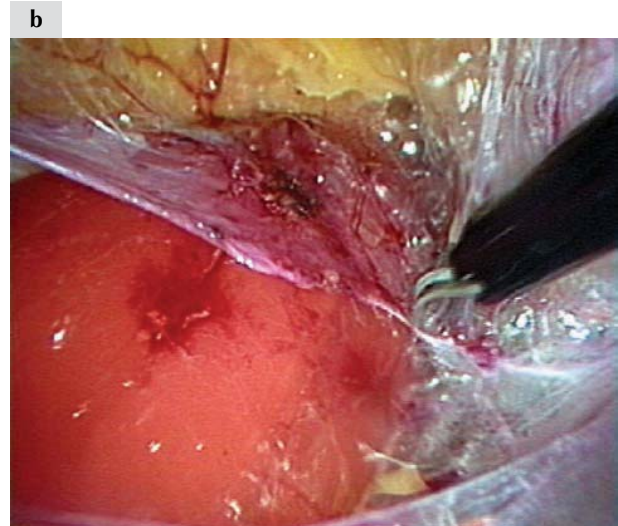

Figure 16.5. Psoas muscle.

(a) The psoas muscle is the first landmark that is identified. The peritoneal sac has been partially released off the psoas muscle with the finger dissection; however, occasionally this must be completed under visual guidance using the laparoscopic instruments. (b) Using both blunt and sharp dissection, the psoas can be released from the overlying tissue. The psoas is released up to the fascia of the kidney, which may need to be elevated off the psoas to provide adequate room to operate. Additionally, this creation of space allows for the pooling of both blood and irrigation fluid away from the operative field.

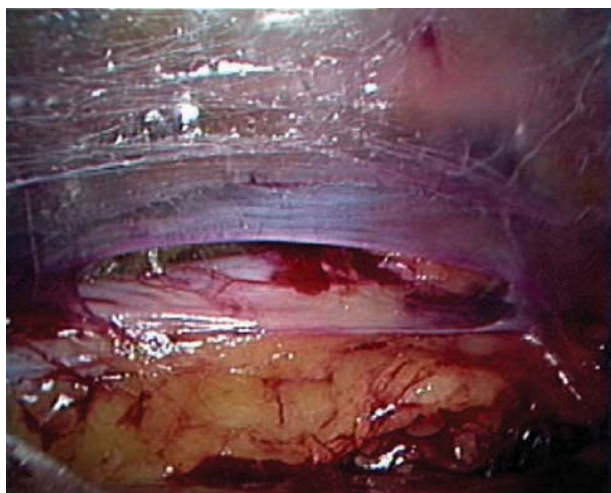

Figure 16.6. Identifying the left common iliac artery.

Once the peritoneal sac has been freed off the psoas, attention is now turned to identifying the left common iliac artery, which is done by careful blunt dissection. The left ureter and ovarian vessels are attached to the peritoneal sac and elevated off the psoas and common iliac artery. This photograph illustrates the appearance of the left common iliac artery as it is first identified.



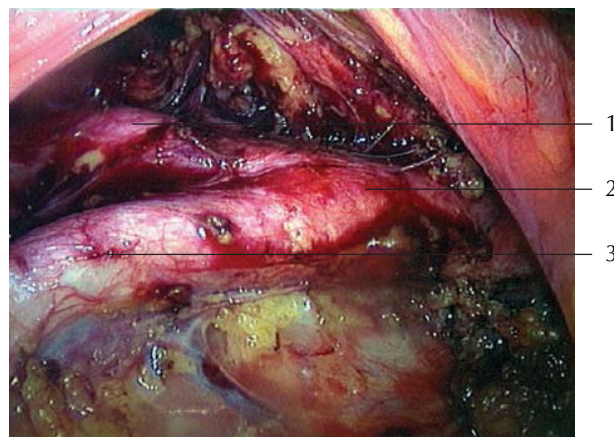

1 – Right common iliac artery

2 – Aorta

3 – Left common iliac artery

Figure 16.7. Aortic bifurcation.

Once the left common iliac artery is identified, it can be traced to the aortic bifurcation and the right common iliac artery. This is done using both blunt and sharp dissection to open the areolar tissue and elevate the peritoneal sac.



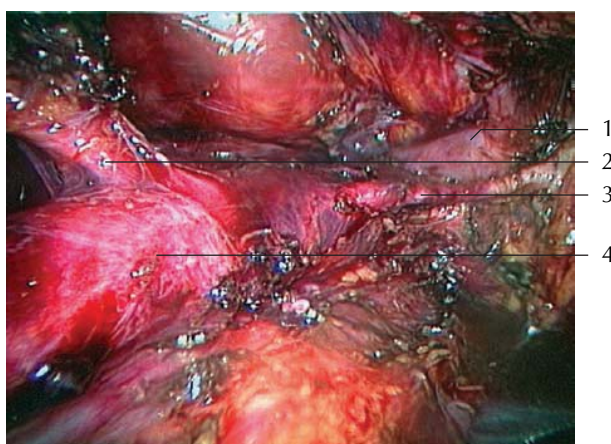

1 – Left renal vein

2 – Inferior mesenteric artery

3 – Left renal artery

4 – Aorta

Figure 16.8. Inferior mesenteric artery and left renal vein.

The inferior mesenteric artery is the next structure identified, by tracing the aorta cranially. Postganglionic sympathetic fibers usually converge in this region and may provide the surgeon with clues as to its whereabouts. The left renal vein can then be found by continuing up the aorta cranially to the crossing of the left renal vein.



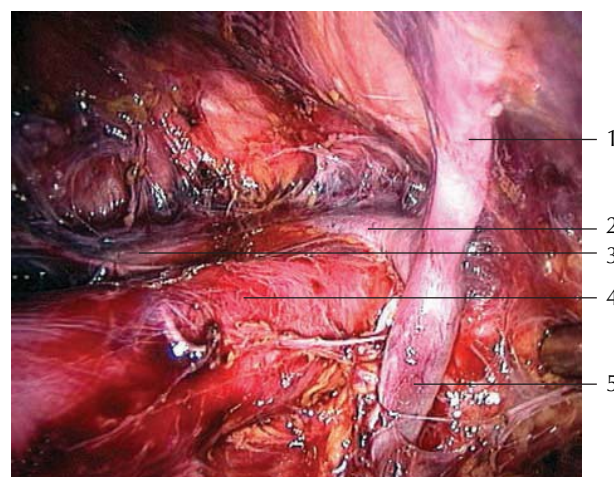

1 – Left ovarian vein

2 – Left renal vein

3 – Inferior vena cava

4 – Aorta

5 – Azygos vein

Figure 16.9. Left renal vein.

An alternative approach is to identify the left ovarian vein and trace it to the left renal vein. Dissection of the left renal vein and removal of the lymph nodes in this region must be done with caution so as not to injure the azygos vein. One of the reasons we prefer a left-sided approach is the complexity of the left infrarenal dissection.

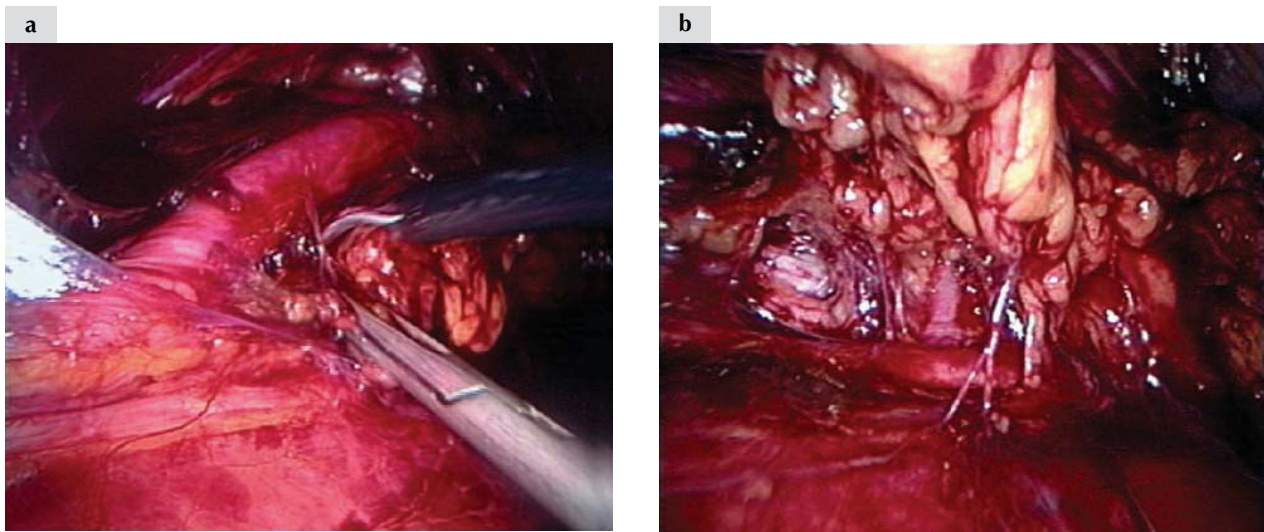

Figure 16.10. Removal of the lateral aortic nodes.

(a) The lateral aortic nodes and the left common iliac nodes can be easily detached from the large vessels using sharp and blunt dissection. Cephalad to the inferior mesenteric artery is the origin of the left ovarian artery. This artery is not easily seen and can be avulsed, which may result in excessive bleeding. (b) Posteriorly, the lateral aortic nodes should be removed above the sympathetic chain. Below this level lie the lumbar vessels, which can cause significant bleeding if injured. The postganglionic fibers can be cut at their origin.



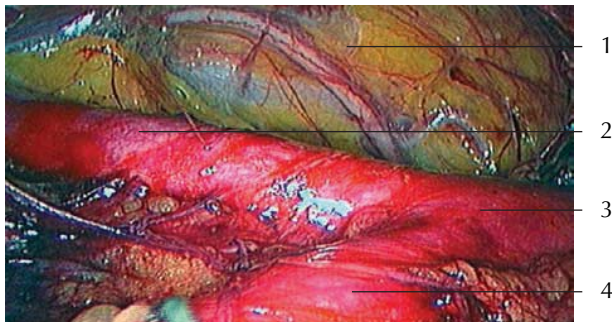

- 1 – Right ureter
- 2 – Right common iliac artery
- 3 – Aorta
- 4 – Left common iliac artery

Figure 16.11. Right common iliac artery.

Prior to removing the lymph nodes from the right common iliac artery, the right ureter should be visualized. As it is still attached to the peritoneum, it can be swept laterally and away from the dissection.



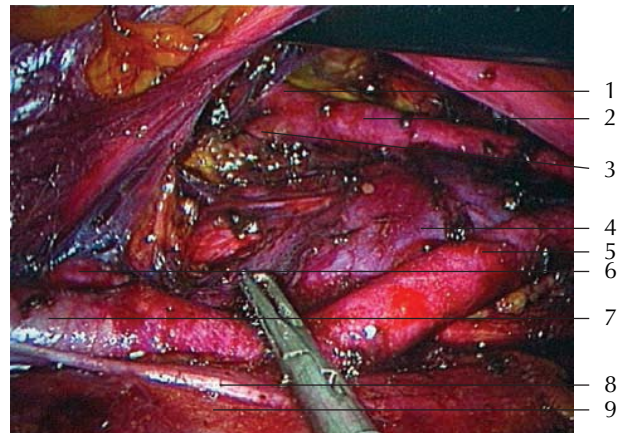

- 1 – Right external iliac artery
- 2 – Right common iliac artery
- 3 – Right internal iliac artery
- 4 – Left common iliac vein
- 5 – Left common iliac artery
- 6 – Left internal iliac artery
- 7 – Left external iliac artery
- 8 – Left genitofemoral nerve
- 9 – Left psoas muscle

Figure 16.12. Subaortic and right common iliac artery.

The left common iliac vein and both of the common iliac arteries are illustrated in this photograph. The lymph nodes can be removed from the common iliac arteries to the level of the iliac bifurcation. The subaortic lymph nodes have been removed, but the surgeon must be aware of the middle sacral vein.



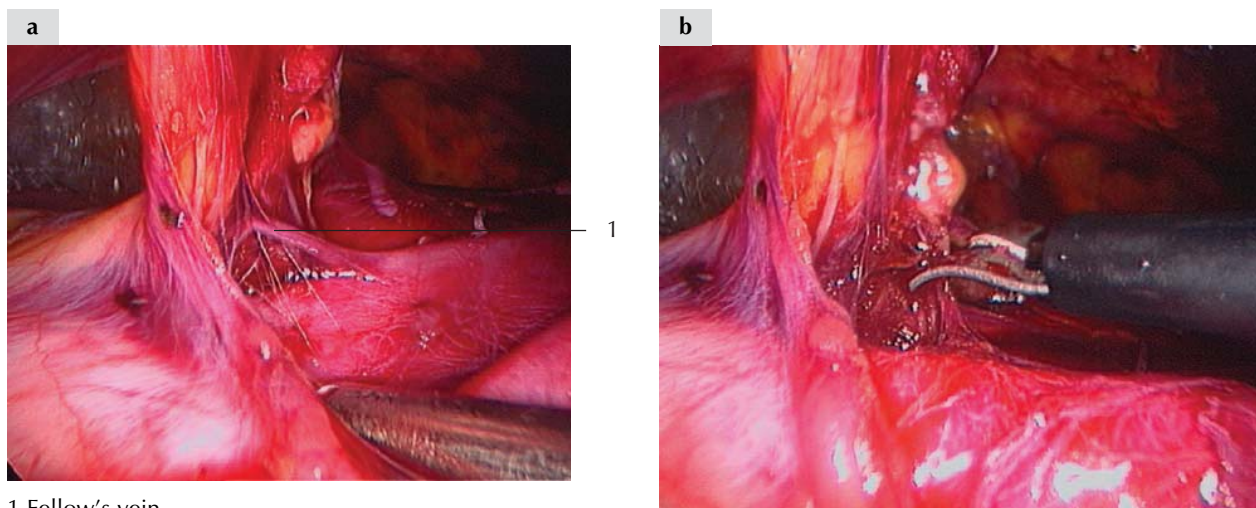

1 Fellow's vein

Figure 16.13. Precaval lymph nodes.

Precaval and lateral caval lymph nodes can be removed from a left-sided approach. The nodes must be grasped firmly and dissected from the vena cava. Small perforating vessels from the vena cava to the nodal package should be identified (a), coagulated, and cut (b). Avulsing these vessels may cause severe hemorrhage.



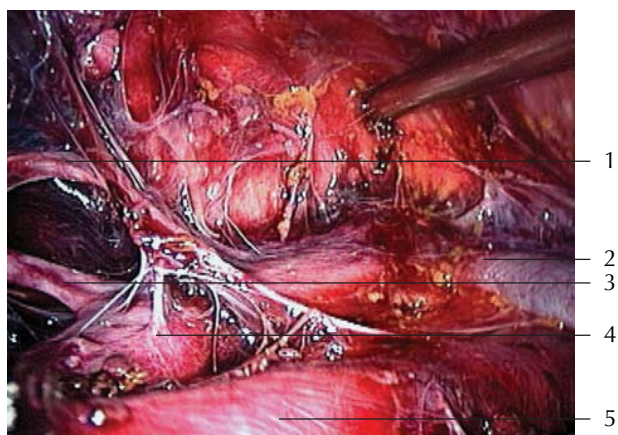

- 1 – Right ovarian artery
- 2 – Left renal vein
- 3 – Right ovarian vein
- 4 – Inferior vena cava
- 5 – Aorta

Figure 16.14. Right ovarian vessels.

The high preaortic and interaortocaval nodes are removed with careful attention to the right ovarian artery, which may be difficult to identify. These should be coagulated and cut prior to removing the nodal package. The duodenum should be freed from the left renal vein to access this area.

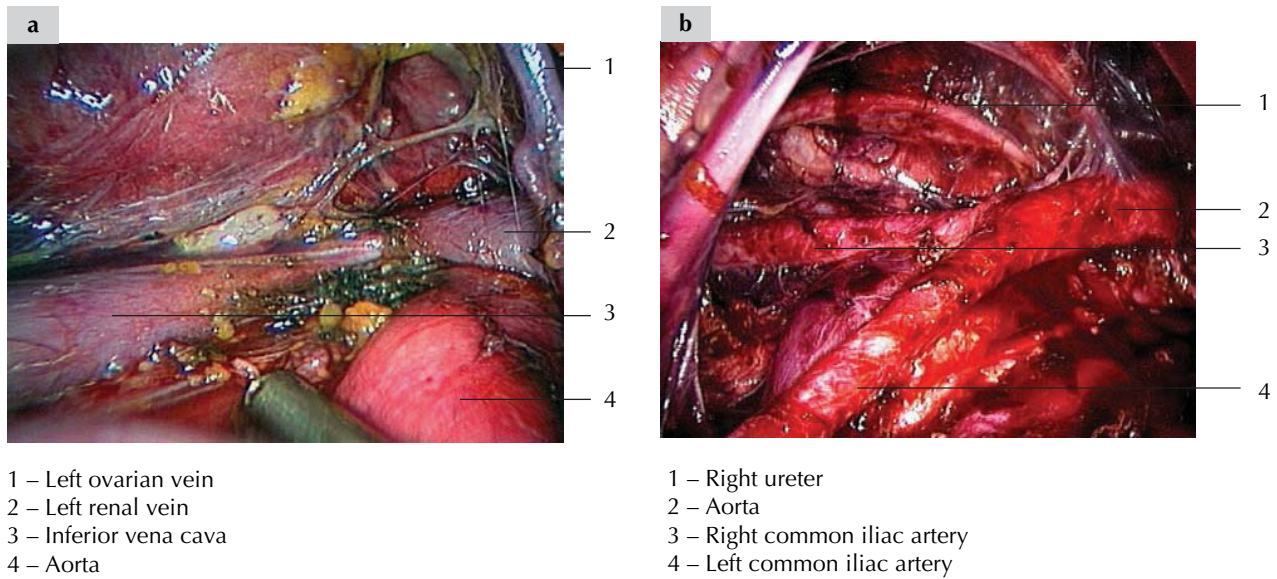

Figure 16.15. Extent of dissection.

(a) The superior limit of the dissection is the left renal vein as it inserts into the vena cava. The interaortocaval and high precaval nodes have been removed. This area is rich in lymphatics and these channels should be thoroughly coagulated.
(b) This photograph demonstrates the finished dissection below the inferior mesenteric artery. The common iliac, subaortic, precaval, and paraaortic nodes have been removed.

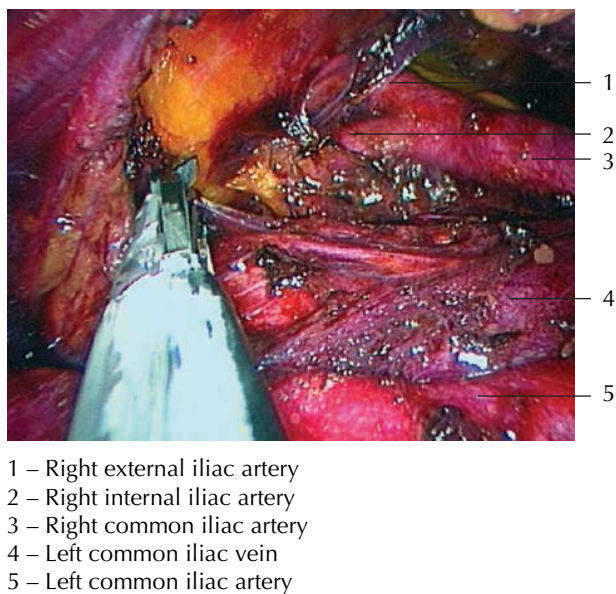

Figure 16.16. Marking lower limits.

The inferior limits of the dissection are marked with clips at the level of the bifurcation of the common iliac artery. This allows the radiation oncologist to accurately design the radiation fields.

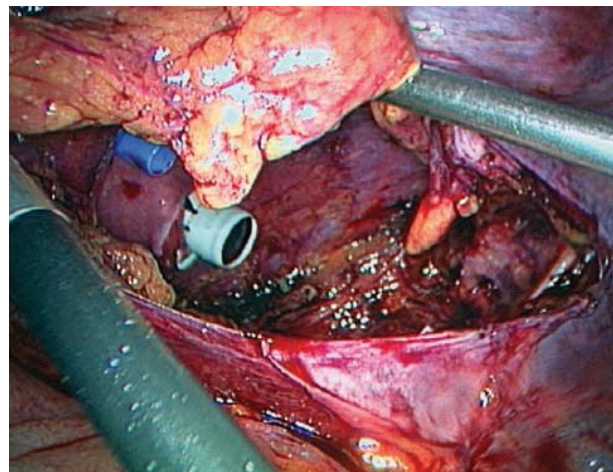

Figure 16.17. Marsupialization.

Symptomatic lymphoceles constituted the majority of postoperative complications in our early experience. Thus, we began routinely to marsupialize the peritoneum in the left paracolic gutter using the initial transperitoneal approach initiated for the diagnostic step.

17 Chest tube placement and video-assisted thoracoscopic surgery

Siobhan M Kehoe and Raja M Flores

Tube thoracostomy refers to the placement of a tube into either hemithoracic cavity for drainage purposes. Drainage can be of blood (hemothorax), pus (empyema), air (pneumothorax), or fluid (pleural effusion). In gynecologic oncology, some patients with advanced ovarian cancer will present with pleural effusions, some of which may contain cancer cells and are termed malignant effusions. Malignant pleural

effusions develop as a result of tumor metastasis to the parietal or visceral pleura, which then hinders the normal reabsorption of the fluid. Patients who present with pulmonary complaints, including dyspnea on exertion and pleuritic chest pain, should have a chest radiograph performed to include the posteroanterior as well as upright and lateral decubitus views.

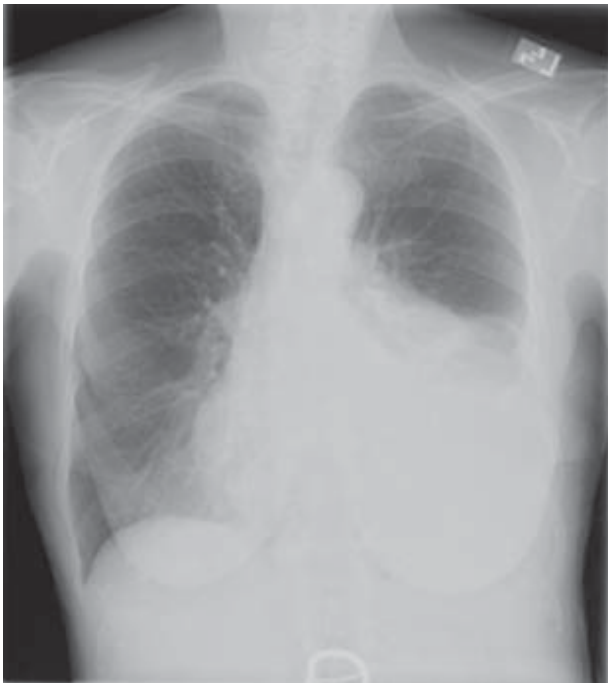

Figure 17.1. Chest radiograph – posteroanterior view.

Posteroanterior chest radiograph of a 47-year-old woman with a history of carcinoma of the ovary who presented with the gradual onset of dyspnea on exertion. A left pleural effusion is present, demonstrated by partial opacity of the left hemithorax with a meniscus.



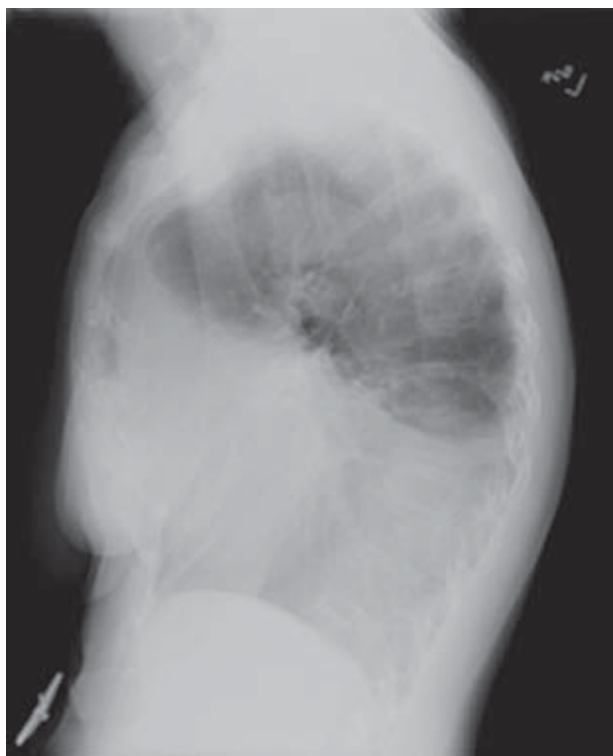

Figure 17.2. Upright lateral view.

Upright lateral chest radiograph clearly demonstrating the partial opacity with a meniscus, implying that pleural fluid is present.

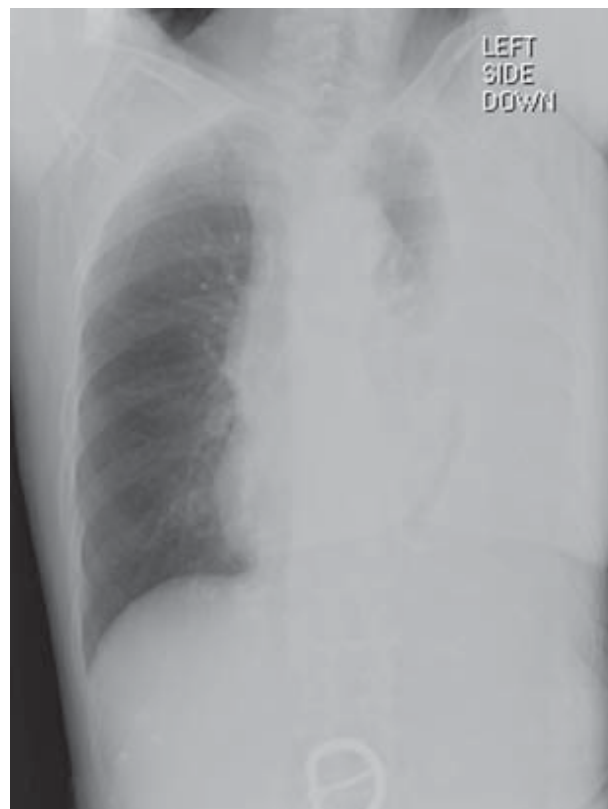

Figure 17.3. Lateral decubitus view.

Lateral decubitus radiograph demonstrating that the pleural fluid is freely mobile and layers out. This view should be performed prior to chest tube placement to differentiate between free pleural fluid and other abnormalities, including atelectatic lung or an intrathoracic mass lesion, both of which are contraindications to tube thoracostomy. If freely mobile fluid is not appreciated on the lateral decubitus radiograph, or the involved hemithorax is completely opacified, computer tomography of the chest with intravenous contrast should be performed to definitively characterize the intrathoracic pathology.



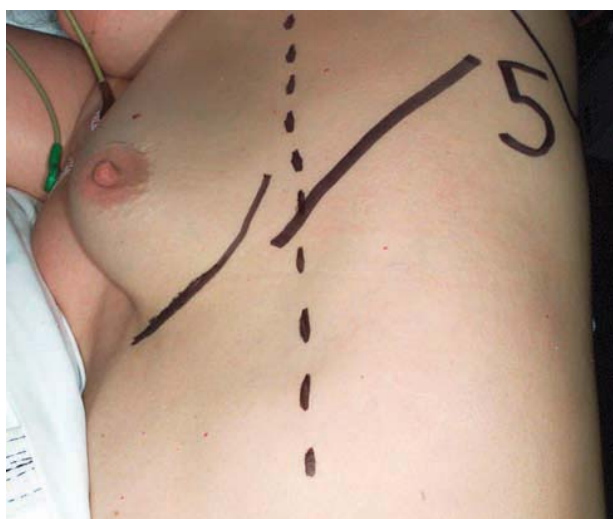

Figure 17.4. Patient position and landmarks.

Tube thoracostomy can be performed pre- and postoperatively at the bedside using a combination of local anesthesia and intravenous sedation. Proper set-up is important before placement of the chest tube. The patient is placed in the lateral decubitus position with the affected side up. A marking pen is used to outline the landmarks: the anterior axillary line can be marked with a dashed line; and the inframammary crease and the fifth intercostal space can be marked with a solid line. A common site for tube placement is at the intersection of the anterior axillary line and the fifth intercostal space. It is important to realize that in patients with significant abdominal ascites, the diaphragm and rib cage may be slightly elevated.

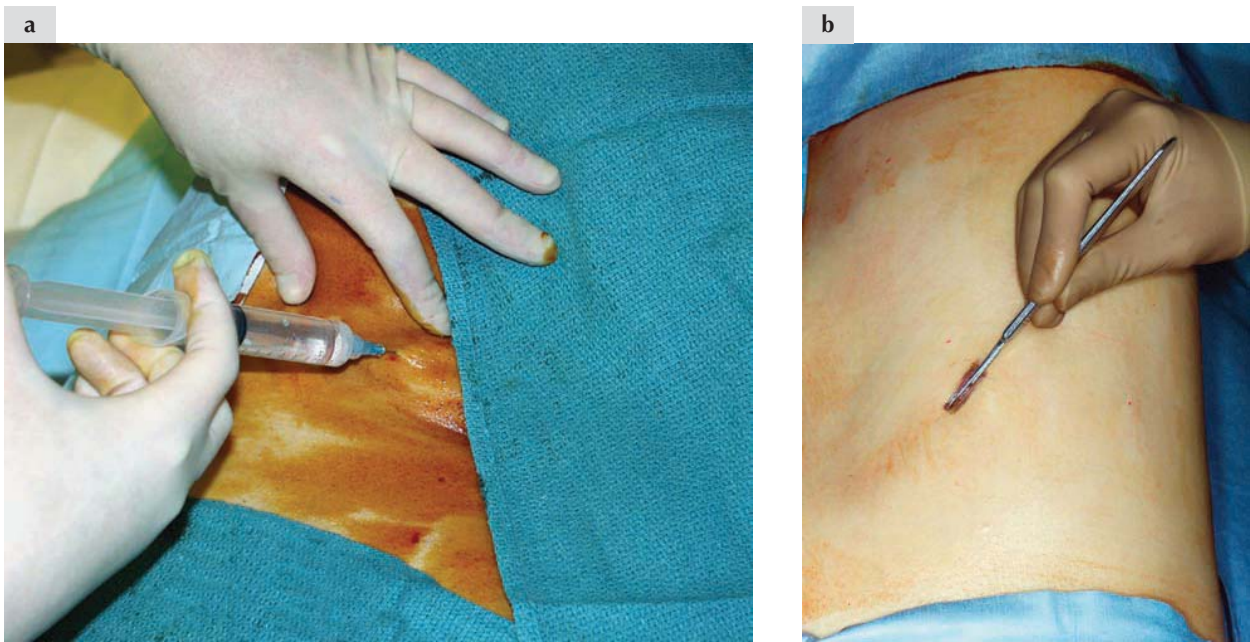

Figure 17.5. Local anesthesia and incision.

Once the incision site is marked, and the patient is prepared and draped in a sterile fashion, 1% lidocaine (without epinephrine) is injected, aimed at anesthetizing three specific sites: (1) the skin; (2) the periosteum of the rib, inferior to the desired intercostal space; and (3) the parietal pleura. In an adult, typically 30 ml of 1% lidocaine is necessary to effectively anesthetize all of these areas. The parietal pleura is anesthetized by inserting the needle (while aspirating) into the chest. When fluid return is obtained, lidocaine is injected while slowly withdrawing the needle (a). Local anesthetic will then dissect directly into the extrapleural plane, thereby anesthetizing the pleura. If one is unable to aspirate fluid from the chest, a new site for tube placement should be chosen or the presence of pleural fluid should be questioned. Typically, a #11- or #15-blade scalpel is used to incise the skin (b).



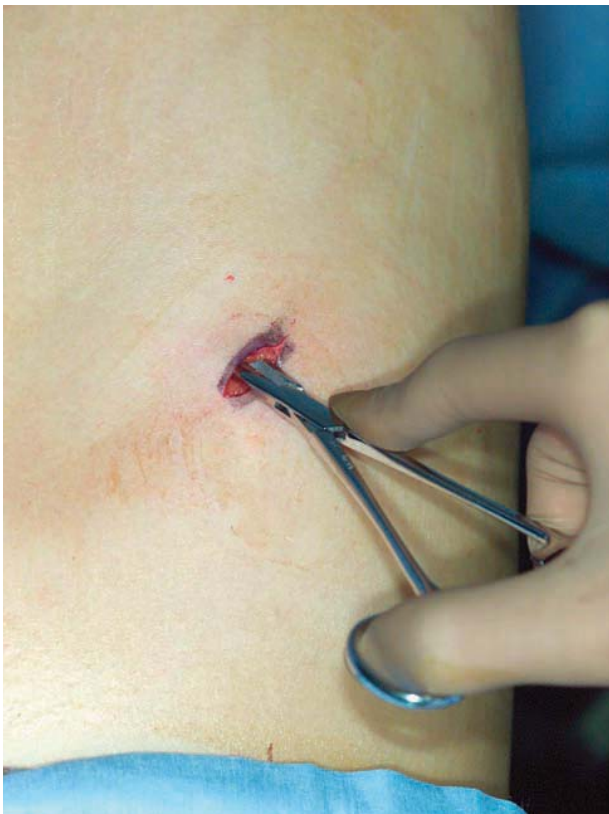

Figure 17.6. Entering the chest.

A blunt-tipped clamp can be used to spread the subcutaneous tissue and muscle down to the periosteum of the rib below the intercostal space to be used for the tube placement. A Bovie tip can also be used to cut through this tissue. Once down to the inferior rib, the intercostal muscle immediately above this rib is gently spread open and the pleural cavity is entered. The intercostal bundle with the vessels is located on the inferior portion of the rib; therefore, entrance into the chest should be made above the rib to avoid bleeding or excessive pain. Note that the tube should not be inserted posteriorly since this will cause discomfort and impaired drainage.

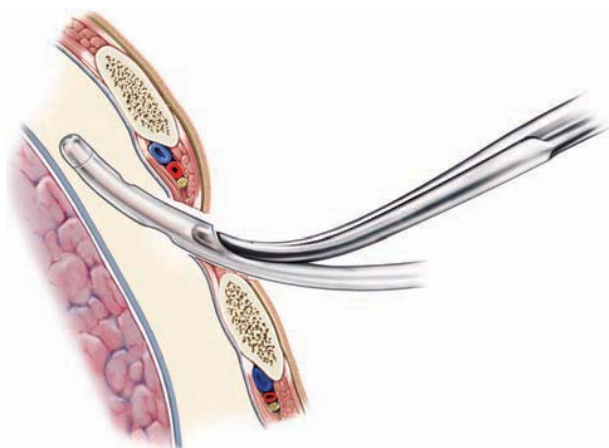

Figure 17.7. Curved clamp used to insert a chest tube.

Once entrance into the pleural cavity occurs, air enters into this space and causes slight collapse of the lung. The chest tube can then be inserted with the aid of a curved clamp. Again, it is important to insert the clamp and tube above the rib in order to avoid the neurovascular bundle. For the sake of simplicity, the extrathoracic musculature is not depicted. (Reproduced with permission from Memorial Sloan-Kettering Cancer Center, 2001.)



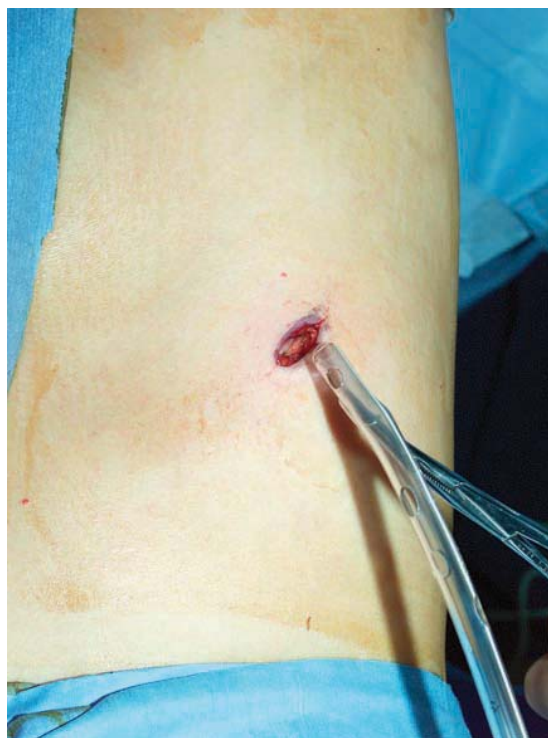

Figure 17.8. Insertion of chest tube – clamp technique.

One technique used for insertion of the tube into the chest involves directing the tube into the chest using the blunt-tipped, curved clamp. The tube is grasped with the clamp at one of the side holes, as shown. Once the tube is in the thoracic cavity, it is gently placed in the desired position (posteriorly for fluid, anteriorly for pneumothorax). All side holes should be well within the chest – tubes are typically numbered in centimeters from the last side hole.



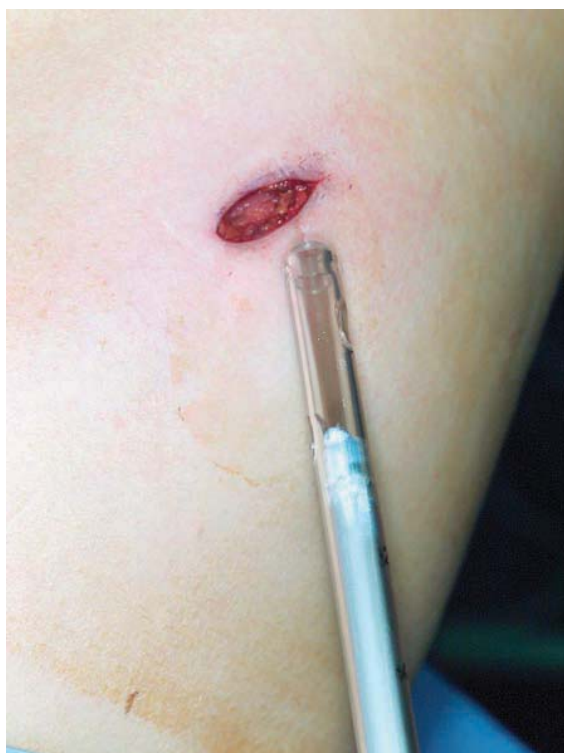

Figure 17.9. Insertion of chest tube – trocar technique.

Another technique that may be used to insert the tube involves using a tube with a trocar that passes through the tube. The sharp tip is backed out approximately 1–2 cm from the end of the tube, and is used as a stent to help guide the tube into the chest. The potential advantage of this technique is that the tube can be guided more effectively once inside the thoracic cavity. To prevent lung laceration, care must be taken to ensure that the trocar tip does not protrude from the end of the tube.

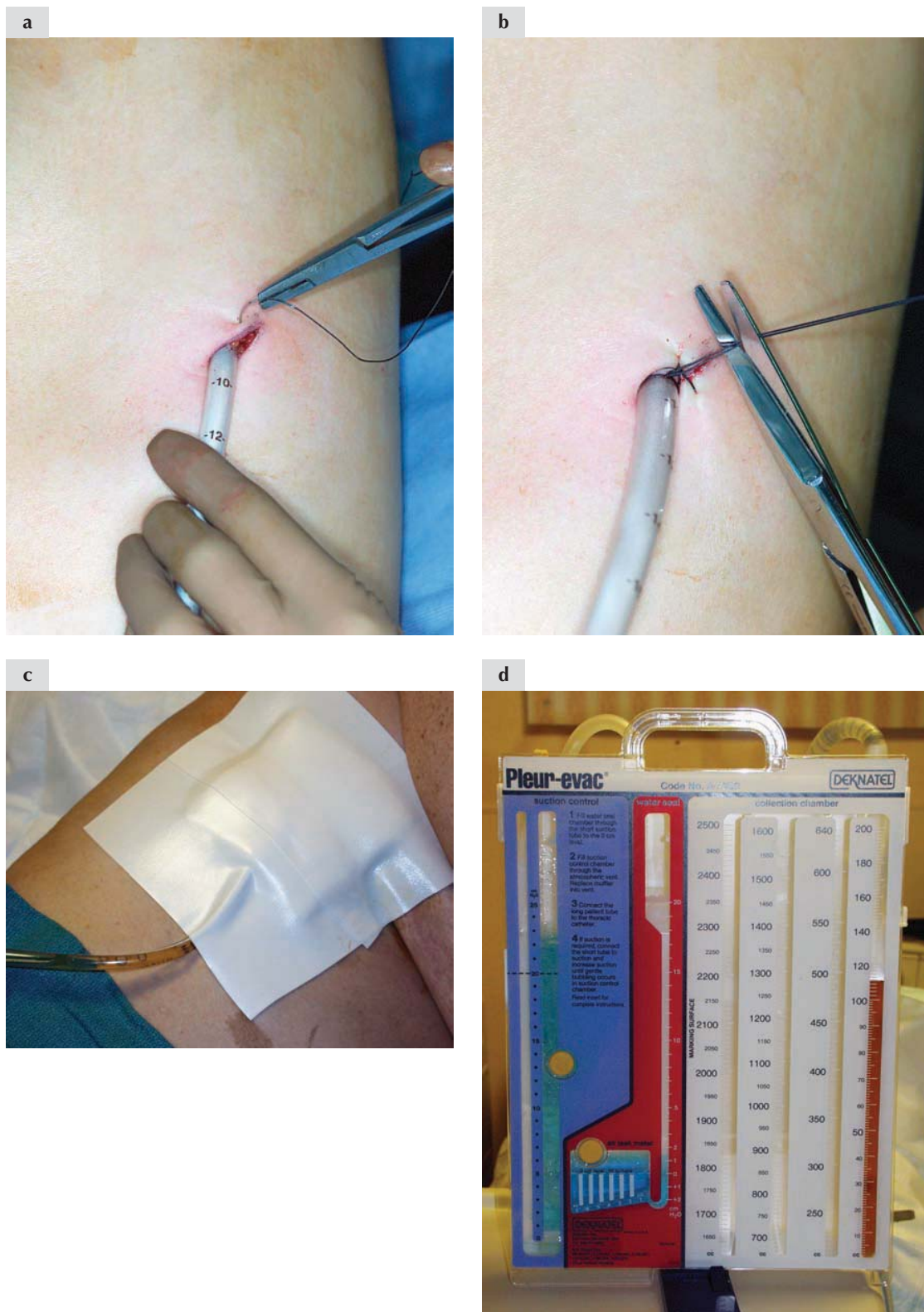

Figure 17.10. Securing the tube.

Once the tube has been inserted and advanced to the desired position, a non-absorbable suture is used to secure the tube in place. (a) The suture is placed through the skin adjacent to the tube as an anchoring stitch and tied loosely.

(b) The suture is then wrapped around the tube and tied relatively tightly to secure the tube in place. (c) The tube is covered with an occlusive dressing. (d) The tube is then attached to an available thoracic underwater drainage unit (ex Pleur-evac). The tube is often initially placed on continuous suction to aid in the drainage of the fluid.



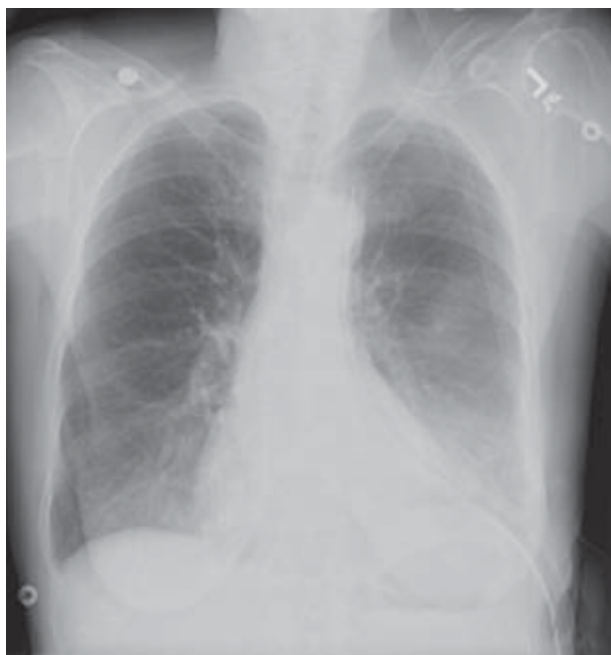

Figure 17.11. Successful drainage.

A post-procedure posteroanterior chest radiograph is performed to check the chest tube placement and to assess for a pneumothorax. This post-procedure chest radiograph shows the chest tube in place with successful drainage of the fluid. After successful drainage has taken place, a sclerosing material, such as talc or doxycycline, can be instilled into the chest cavity for pleurodesis to prevent reaccumulation of the fluid. If the chest tube was initially placed for a pneumothorax, the tube can be removed when the air leak has resolved.

Chest tube management

Chest tubes are connected to a drainage system. Wall suction is used in the immediate postoperative period. Wall suction is created by placing the chest tubes to an external drainage system and attaching this drainage system to the wall suction. After monitoring of the output, the chest tubes are then taken off suction and placed on water seal. Water seal is defined by removing the pressure suction and placing the chest tubes to the underwater seal that is within the external drainage system.¹ Chest radiographs are performed daily. If patients become symptomatic with shortness of breath or hypoxia or if there is an increase in a pneumothorax, the chest tube is placed back on suction.

Women diagnosed with Stage IV disease by a pleural effusion with positive cytology may have a thoracentesis or tube thoracostomy (chest tube placement) to remove this fluid. The inspection of the pleural cavity to assess for gross large-volume disease is not usually performed. The findings of gross intrathoracic disease may alter treatment response and thereby change initial management. If larger-volume macroscopic disease is present in the thoracic cavity, an attempt to remove this disease can be performed. Chi et al reported that video-assisted thoracoscopic surgery (VATS) can be performed safely in patients with moderate to large pleural effusions to assess the extent of thoracic cavity disease and assist in treatment

planning.² If resection of the lung disease is not achievable, the planned abdominal procedure can be rescheduled and neoadjuvant chemotherapy given prior to the major abdominal debulking procedure.

Video-assisted thoracoscopic surgery, also termed thoracoscopy or pleuroscopy, is a minimally invasive approach used to diagnose lung or chest disease. It can be used to examine the chest cavity as well as to perform procedures such as pleural biopsies or resection of pleural tumors. The benefit of using VATS rather than the traditional surgical approach, thoracotomy, is the smaller incision, less postoperative pain, and faster recovery.

The question arises as to which patients with Stage IV ovarian cancer by pleural effusions should undergo a VATS procedure. In a study by Juretzka et al, 65% of patients with moderate to large pleural effusions had macroscopic intrathoracic disease.³ VATS can be used not only to diagnose disease but also to attempt to cytoreduce the intrathoracic disease. For those patients who would go on to have complete intra-abdominal cytoreduction, removing the intrathoracic disease can be beneficial. At the same time, VATS can also be used to help determine which patients should receive neoadjuvant chemotherapy prior to any surgical intervention.



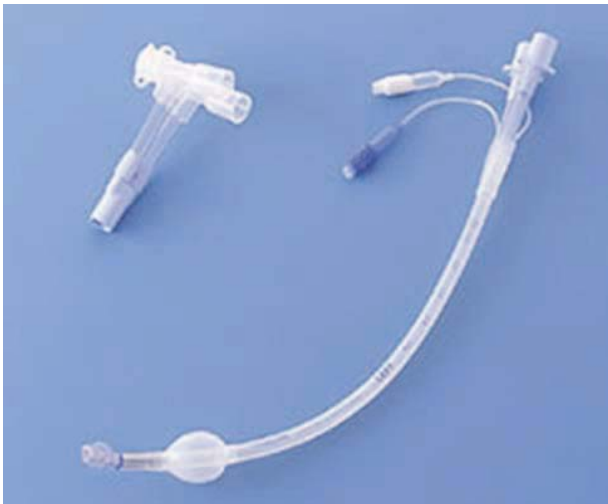

Figure 17.12. Double-lumen endotracheal tube.

For a VATS procedure, a double-lumen endotracheal tube is placed by the anesthesia team. This allows for one lung to remain ventilated while the other lung is deflated so that the pleural cavity can be thoroughly inspected.



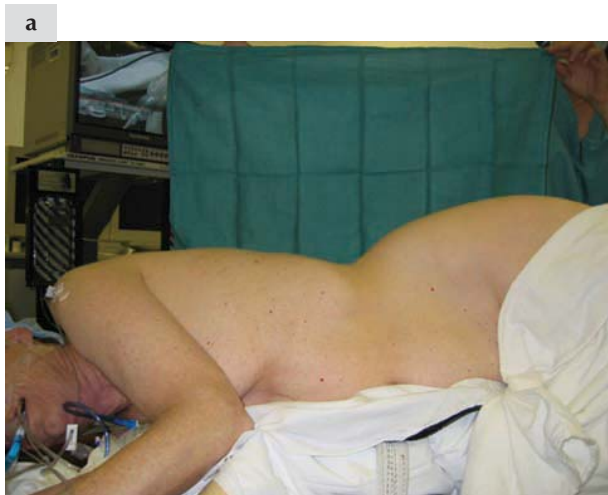

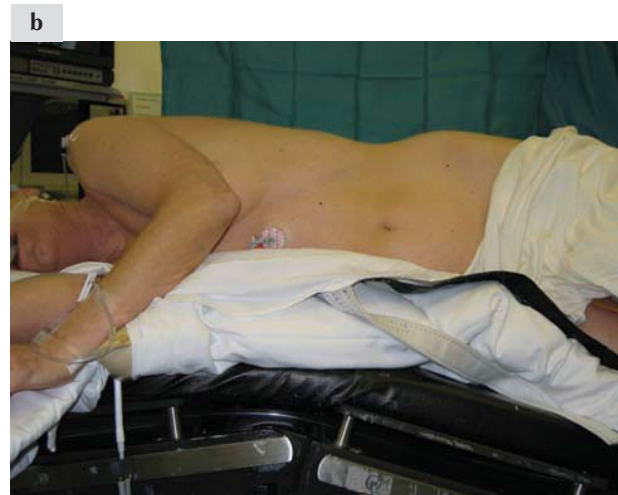

Figure 17.13a,b. Patient positioning.

(a) Appropriate positioning of the patient is important. The patient is positioned in the lateral decubitus position. The lower edge of the ribs can be palpated. The patient's ipsilateral arm is brought across and in front of the chest. (b) In order to open the area through which the thoracoscope will be placed, the shoulders and hips are lowered by altering the position of the bed. The camera within the thoracoscope will transmit the picture to a video screen, giving the surgeon a complete view.



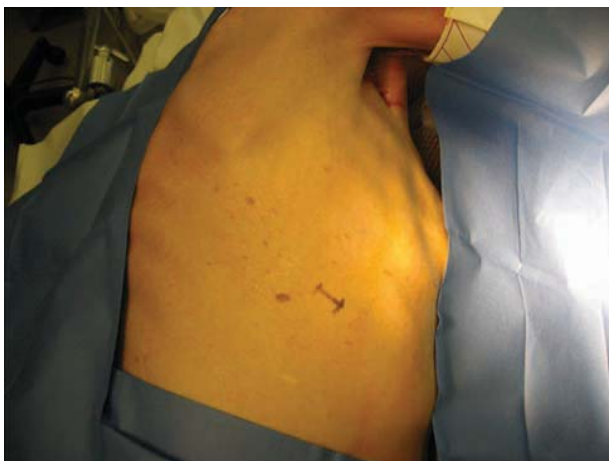

Figure 17.14. Placement of the incision.

The incision will be made near the fifth intercostal space. The same landmarks outlined for the chest tube placement are used to determine where the incision for the VATS should be made. The lower edge of the ribs is palpated and the fifth intercostal space determined. A 2-cm incision is made in the chest wall using a #11- or #15-blade scalpel. The incision is carried down to the periosteum of the rib with blunt dissection or cautery with the Bovie to separate the muscle. The chest cavity should be entered above the rib to avoid the intercostal vessels and neurovascular bundle that run below each rib.



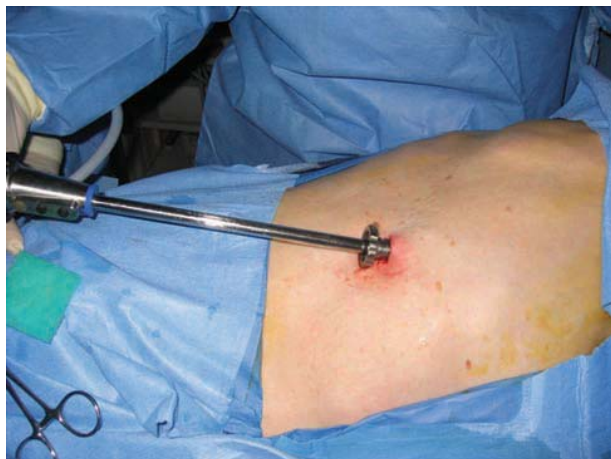

Figure 17.15. Introducing the thoracoscope.

Once the chest cavity is entered, the thoracoscope can be introduced. The scope, with the video, allows the lung and pleura to be explored by the surgeon.



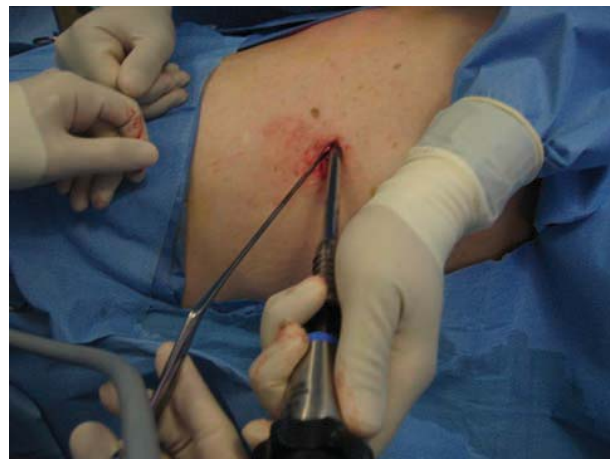

Figure 17.16. One port site technique.

Additional ports can be used to insert instruments into the chest in order to proceed with the biopsy or resection. However, removing the trocar in the initial incision allows for a second instrument to be inserted adjacent to the thoracoscope, eliminating the need for a second incision.

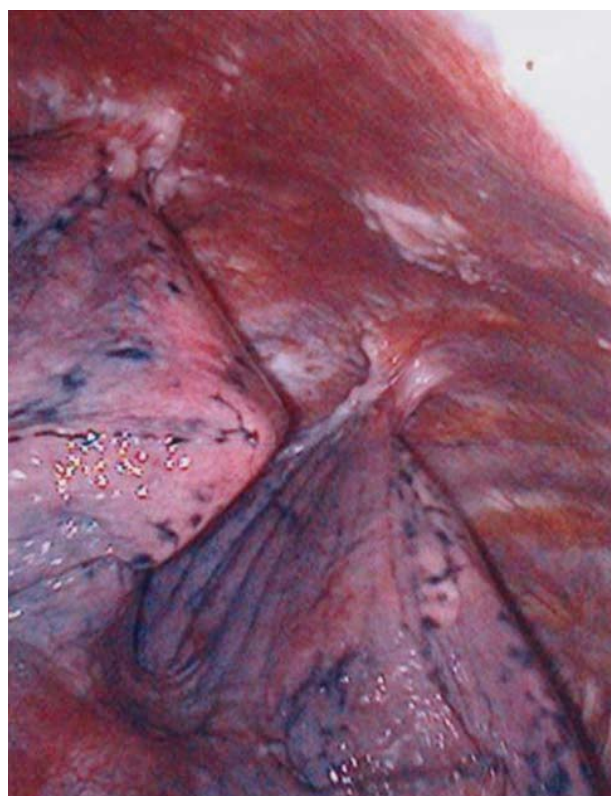

Figure 17.17. Inspection of the entire lung and pleural cavity.

With the lung deflated, the parietal and pleural layers can be inspected for disease.

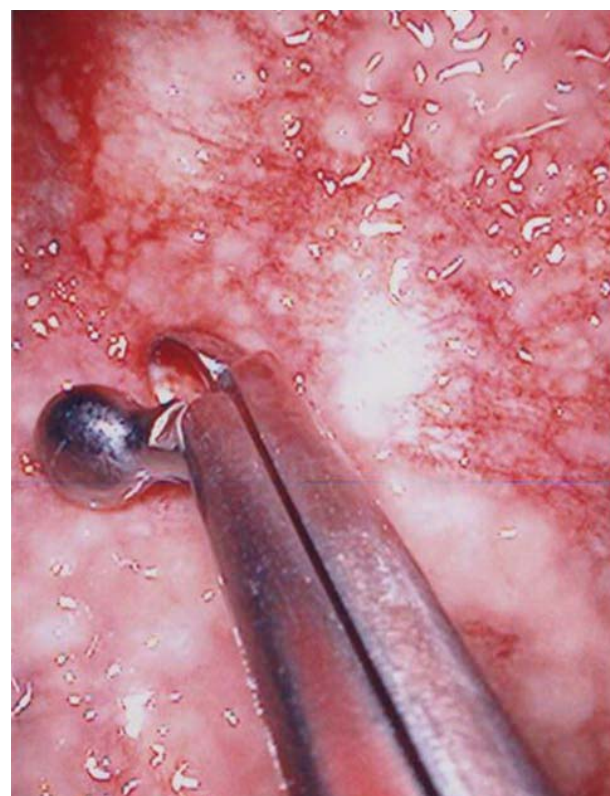

Figure 17.18. Biopsy of pleural lesions.

All suspicious lesions can be biopsied. A pleurodesis can be performed through the scope by inserting talcum powder or doxycycline into the chest. These materials cause an inflammatory reaction and cause the lung to adhere to the pleural wall. The goal of the pleurodesis is to prevent future reaccumulation of fluid into this space. At the end of the procedure, a chest tube is placed, as described above for continued drainage.

References

1. Cerfolio RJ, Bryant AS, Singh S, Bass CS, Bartolucci AA. The management of chest tubes in patients with a pneumothorax and an air leak after pulmonary resection. *Chest* 2005;128:816–20.
2. Chi DS, Abu-Rustum NR, Sonoda Y et al. The benefit of video-assisted thoracoscopic surgery before planned abdominal exploration in patients with suspected advanced ovarian cancer and moderate to large pleural effusions. *Gynecol Oncol* 2004;94:307–11.
3. Juretzka MM, Abu-Rustum NR, Sonoda Y et al. The impact of video-assisted thoracic surgery (VATS) in patients with suspected advanced ovarian malignancies and pleural effusions. *Gynecol Oncol* 2007;104(3):670–4.

18 Hand-assisted laparoscopic splenectomy

John P Diaz and Dennis S Chi

Introduction

The majority of patients with advanced ovarian cancer will recur. In selected cases, surgery for isolated recurrences, especially those involving the spleen, has been reported to be associated with prolonged survival.¹ Minimally invasive surgery has gained increasing recognition for its value as a diagnostic tool at the time of second-look surgery and in the primary staging of ovarian cancer.^{2,3} The application of hand-assisted laparoscopic surgical principles has enabled us to expand the limits of minimally invasive surgery. Despite these advances, the use of minimally invasive surgery in the recurrent setting has not been frequently described. We previously reported our experience with six patients who underwent laparoscopy or hand-assisted laparoscopy for presumed ovarian cancer involving the spleen.⁴ Our series demonstrated that this approach is safe and feasible in the management of select patients.

Immunizations

The spleen is the dominant site for the production of immunoglobulin M (IgM) antibodies required for opsonizing encapsulated pathogens. Thus, whenever elective splenectomy is considered, patients should undergo preoperative immunization against *Streptococcus pneumoniae*, *Neisseria meningitidis*, and *Haemophilus influenzae* type b.

The vaccinations should be administered at least 14 days prior to surgery. If this is not possible, the immunizations may be given on the fourteenth postoperative day.⁵ In patients undergoing postoperative chemotherapy who did not receive their preoperative immunizations, vaccinations should be delayed 3 months.

Anatomy

The spleen is found lying against the diaphragm and ribs 9–11 in the left hypochondriac region. It is developed in the dorsal mesogastrium and supported by the lienogastric and lienorenal ligaments. The spleen is supplied by the splenic artery, the largest branch of the celiac trunk. It runs a tortuous course along the superior border of the pancreas and enters the lineorenal ligament. The splenic artery gives rise to a number of pancreatic branches, including the dorsal pancreatic artery. It also supplies a few short gastric arteries, which pass through the lineogastric ligament to reach the fundus of the stomach. The left gastroepiploic artery, a division of the splenic artery, passes through the lienogastric ligament to reach the greater omentum and runs along the greater curvature of the stomach to distribute to the stomach and greater omentum.

The spleen is drained by the splenic vein, which is formed by the union of tributaries from the spleen and receives the short gastrics, left gastroepiploic, and pancreatic veins. The splenic vein joins the superior mesenteric vein posterior to the neck of the pancreas, thereby forming the portal vein.

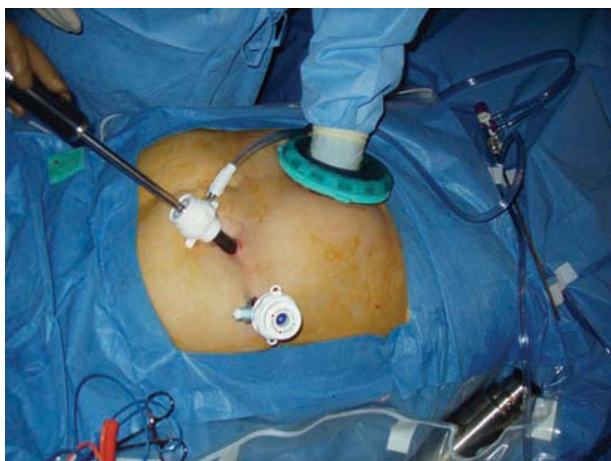

Figure 18.1. Exposure and retraction.

The patient is positioned in the dorsolithotomy position and prepped and draped in the normal sterile fashion.

Laparoscopy may be performed prior to the insertion of the hand port or afterwards. A midline incision in centimeters that corresponds to the glove size of the surgeon (i.e. 7 cm incision for size 7 gloves) is made above the umbilicus, and the hand port is inserted. Depending on the hand access device used, the laparoscope may be placed through the hand port and under direct visualization. Two or three additional ports may be placed on the patient's left side at the level of the umbilicus. One port will be used for the laparoscope, the other ports for the operative instruments.



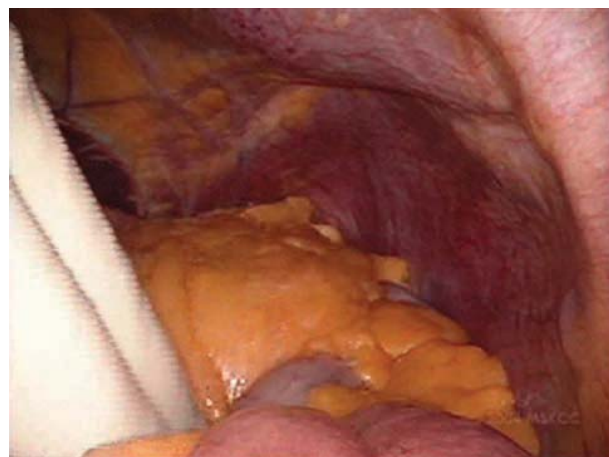

Figure 18.2. Initial evaluation.

The anatomy of the upper abdomen is fully assessed using both laparoscopic visualization and palpation with the surgeon's intraabdominal hand. The splenic flexure of the colon and the spleen itself are assessed for adhesions posteriorly, and accessibility to the splenic hilum is determined.

Procedure

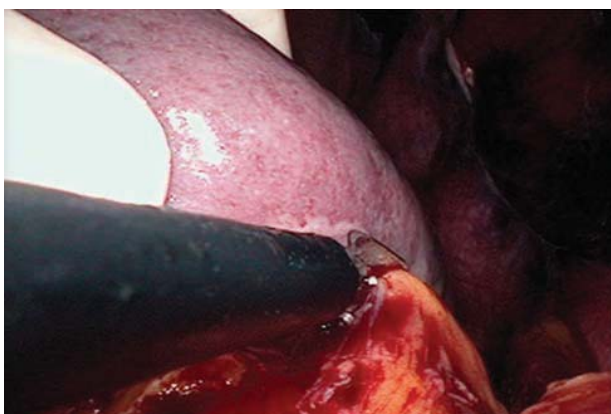

Figure 18.3. Mobilization of the splenic flexure.

Traditional laparoscopic instruments are used to mobilize the splenic flexure of the colon from the spleen. Division of these attachments allows the spleen to now be retracted medially, exposing the lienorenal ligament. The ligament is then divided with the aid of the Ligasure. The ligament is divided only as far as it can be clearly seen, leaving the rest until after division of the vessels in the splenic hilum.

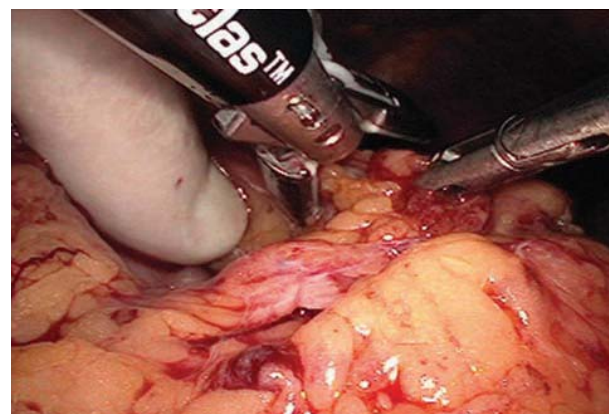

Figure 18.4. Exposure of the lesser sac.

A nasogastric tube inserted into the stomach can be used as a handle to lift the stomach up while using the hand inserted through the hand port to assist in dividing the greater omentum to expose the lesser sac.

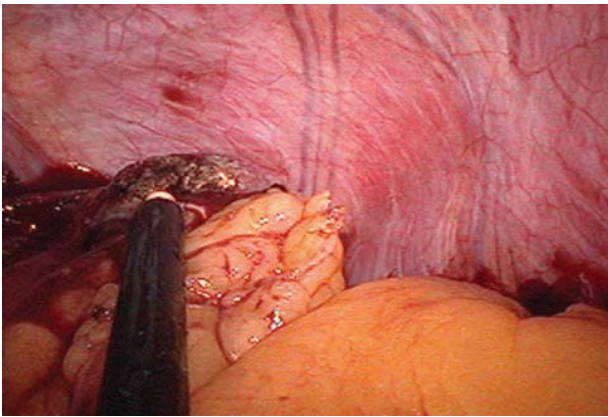

Figure 18.5. Division of the omental branches and short gastric vessels.

The omental branches of the gastroepiploic artery are divided and then the short gastric vessels are identified and divided. We favor using the Ligasure for this portion of the procedure; however, other devices that coagulate and cut are also acceptable, such as staplers, ultrasonic energy devices, or other electro-surgical instruments.

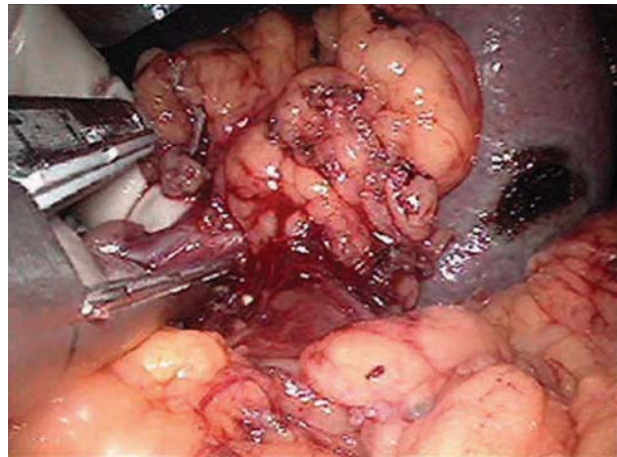

Figure 18.6. Ligation of the splenic artery and vein.

The hand in the abdomen mobilizes the spleen medially, so that the posterior and lateral attachments of the spleen can be divided. With the spleen mobilized medially, the hilum of the spleen is exposed and the tail of the pancreas is identified. The splenic artery is dissected free and then divided using an endoscopic vascular stapler. The splenic vein is divided in a similar manner.



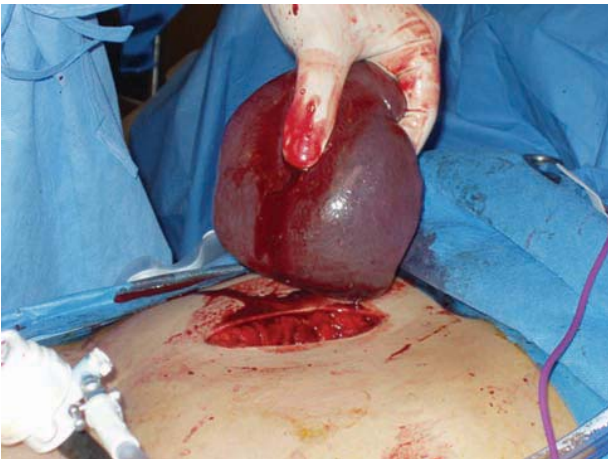

Figure 18.7. Delivery of the spleen and hemostasis.

Any remaining attachments to the spleen are divided at this time and the spleen is removed via the hand port. Any residual bleeding is controlled using an endoscopic argon-beam coagulator or other cautery device. Pneumoperitoneum may be released for several minutes to ensure adequate hemostasis.

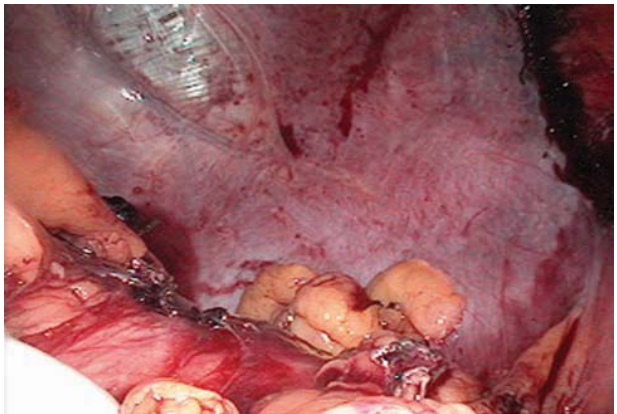

Figure 18.8. Closure.

The splenic bed is then irrigated, the ports are removed, and the port sites are irrigated with saline and closed. All trocar sites >5 mm are closed at the peritoneal, fascial, and skin levels. The 5-mm trocar incisions are closed at the skin level only. Drains are not routinely placed.

References

1. Gemignani ML, Chi DS, Gurin CC, Curtin JP, Barakat RR. Splenectomy in recurrent epithelial ovarian cancer. *Gynecol Oncol* 1999; 72:407–10.
2. Abu-Rustum NR, Barakat RR, Siegel PL et al. Second-look operation for epithelial ovarian cancer: laparoscopy or laparotomy? *Obstet Gynecol* 1996; 88:549–53.
3. Chi DS, Abu-Rustum NR, Sonoda Y et al. The safety and efficacy of laparoscopic surgical staging of apparent stage I ovarian and fallopian tube cancers. *Am J Obstet Gynecol* 2005;192:1614–19.
4. Chi DS, Abu-Rustum NR, Sonoda Y et al. Laparoscopic and hand-assisted laparoscopic splenectomy for recurrent and persistent ovarian cancer. *Gynecol Oncol* 2006;101:224–7.
5. Howdieshell TR, Heffernan D, Dipiro JT. Surgical infection society guidelines for vaccination after traumatic injury. *Surg Infect (Larchmt)* 2006;7:275–303.

19 Robotically assisted laparoscopic surgery for gynecologic malignancies

Mario M Leitao Jr and Ginger J Gardner

Surgery is the cornerstone of treatment for most patients diagnosed with gynecologic malignancies. Surgery has traditionally involved large laparotomy incisions that are associated with significant pain and prolonged recovery periods. The advent of minimally invasive procedures has allowed gynecologic oncologists to perform the same procedures through 3–5 small incisions, all less than 1 inch (2.5 cm), using laparoscopic techniques. This has resulted in much less postoperative pain, improved cosmetic results, and faster recovery for patients. Advanced laparoscopic procedures have not been uniformly adopted by all gynecologic oncologists, and only a limited number routinely perform advanced procedures.¹ This is probably owing to the need to acquire new surgical skill sets, the non-complementary movements of the laparoscopic instruments compared to the surgeon's movements, and the limited range of motion of the currently available instruments. Furthermore, traditional laparoscopy only provides the surgeon with two-dimensional images, limited ergonomics for lengthy procedures, and on many occasions requires both an abdominal and vaginal approach. Complex procedures can therefore be difficult to complete in a minimally invasive fashion. The advent of robotic technology has addressed and overcome many of these limitations.

The *American Heritage Dictionary* defines 'robot' as 'a mechanical device that sometimes resembles a human and is capable of performing a variety of often complex human tasks on command or by being programmed in advance'.² The word 'robot' comes from the Czech word '*robota*,' a derivative of '*rab*' (slave), which is defined as servitude or forced labor.² Robots are often associated with popular science fiction novels and thus sound futuristic and exciting. In reality, robotic technology has been used in a variety of industries for many years, most notably in the

car-building industry. The use of robotic technology in surgery, however, is relatively new. Rather than resembling the human form or being programmed in advance, robotic technology in medicine is a tool entirely under the real-time, continuous control of the primary operating surgeon. The design of the robot allows the surgeon to complete a broad range of surgical procedures with a minimally invasive approach, while avoiding many of the challenges of a traditional laparoscopic technique.

The only commercially available robotic system in the world is the daVinci Surgical System manufactured by Intuitive Surgical in Sunnyvale, California, with the most recent updated platform, the da Vinci S Surgical System. It consists of a patient cart, which is often referred to as the 'robot.' This cart has one arm dedicated for the camera and three additional arms to which various surgical instruments are attached. The surgeon controls the patient cart ('robot') from the console. The console is positioned away from the patient, and the surgeon is unscrubbed during this time. The surgeon places his hands in the console controls and the instruments on the 'robot' move in the exact manner that the surgeon's hands move. The complete system also consists of a video tower, so that the entire procedure can be visualized by the other members of the surgical team in the operating room.

The robotic system provides the surgeon with a three-dimensional view of the operative field in the surgical console. During procedures, the movements of the robotic instruments complement the movement of the surgeon's hands and are therefore similar to the steps and motions used during open surgery. Furthermore, the robotic instruments have a wrist-like movement that allows for a broader range of motion and easier suturing compared with traditional

laparoscopy. All of these technical advancements have made it much easier for surgeons to adapt minimally invasive approaches from their open approaches in a much more ergonomic surgical setting. The robotic techniques enable both novice and expert laparoscopic surgeons to complete simple and complex skills much faster.³

Trocar placement for robotically assisted procedures differs from traditional laparoscopy and is described below. All procedures can be completed using 4–5 trocars. The need for a vaginal approach is also eliminated, except to remove the specimen after colpotomy is completed abdominally. Proper positioning of the patient is important. Steep Trendelenburg position is necessary, so the patient must be secured to the operating table using various methods. We routinely place the patient into steep Trendelenburg position prior to scrubbing to ensure that there is no upward slippage of the patient and to test the patient's ability to withstand this position. The robotic system is a fixed system that does not have a feedback mechanism to alert the surgeon that the patient has moved against the patient cart. Such movement may result in damage to the abdominal wall.

Uterine manipulators of the surgeon's preference are placed, except in cases of gross cervical malignancies. We prefer the use of the ZUMI with the KOH Colpotomizer system and Colpo-Pneumo Occluder, or the VCare Uterine Manipulator. These manipulators allow for excellent delineation of the vaginal fornices and facilitate the colpotomy and maintenance of the pneumoperitoneum during a total laparoscopic hysterectomy whether using traditional or robotic technique. For patients with gross cervical malignancies, a blunt vaginal probe may be used.

To begin the procedure, abdominal entry is performed in the surgeon's preferred manner for laparoscopy. An extra long 12-mm trocar should be used for the camera site. Abdominal inspection is performed using the robotic camera free from the robot. Alternatively, a laparoscope can be used. The additional trocars are then placed under direct visualization – three 8-mm robotic trocars and one assistant 10–12 mm trocar in the left or right upper quadrant. This assistant trocar

is often placed on the side opposite to the fourth robotic arm.

The first report of robotically assisted surgery in humans for a gynecologic indication was of a tubal reanastomosis in 1999.⁴ The first series of robotically assisted hysterectomies was published in 2002.⁵ Additional gynecologic reports have described successful completion of robotically assisted ovarian transposition, myomectomies, vesicovaginal fistula repair, and sacrocolpopexy.^{6–10} These studies do not directly compare their outcomes to laparoscopic approaches, but provide acceptable results. The first robotically assisted gynecologic oncology procedures were reported in 2005, with the first radical hysterectomy reported in 2006.^{11,12}

The largest series in gynecologic oncology have only been presented in abstract form at the Society of Gynecologic Oncology's 38th Annual Meeting on Women's Cancer in 2007.^{13,14} This single institution's experience demonstrates similar operative times for robotically assisted radical hysterectomies compared with laparotomies, with significantly less blood loss and length of hospital stay.¹³ In addition, shorter mean operative times were seen for robotically assisted endometrial staging procedures compared with traditional laparoscopic staging procedures.¹⁴ Higher mean lymph node counts were also seen in patients who had undergone a robotically assisted procedure compared with a traditional laparoscopic approach.¹⁴ Both series demonstrated lower complication rates for robotically assisted procedures compared with both laparotomy and laparoscopy.

The field of robotics in gynecology is new and will require additional investigation. The advent of robotics must not lead to the performance of unindicated procedures simply because they can now be performed with smaller incisions by more surgeons. However, robotics holds great promise. Robotics has many of the technical advantages of traditional laparoscopy and is the natural evolution of minimally invasive surgery. Some of the key aspects of robotically assisted procedures are shown below. The described techniques may be different or modified based on individual surgeon experience and robotic platform version.



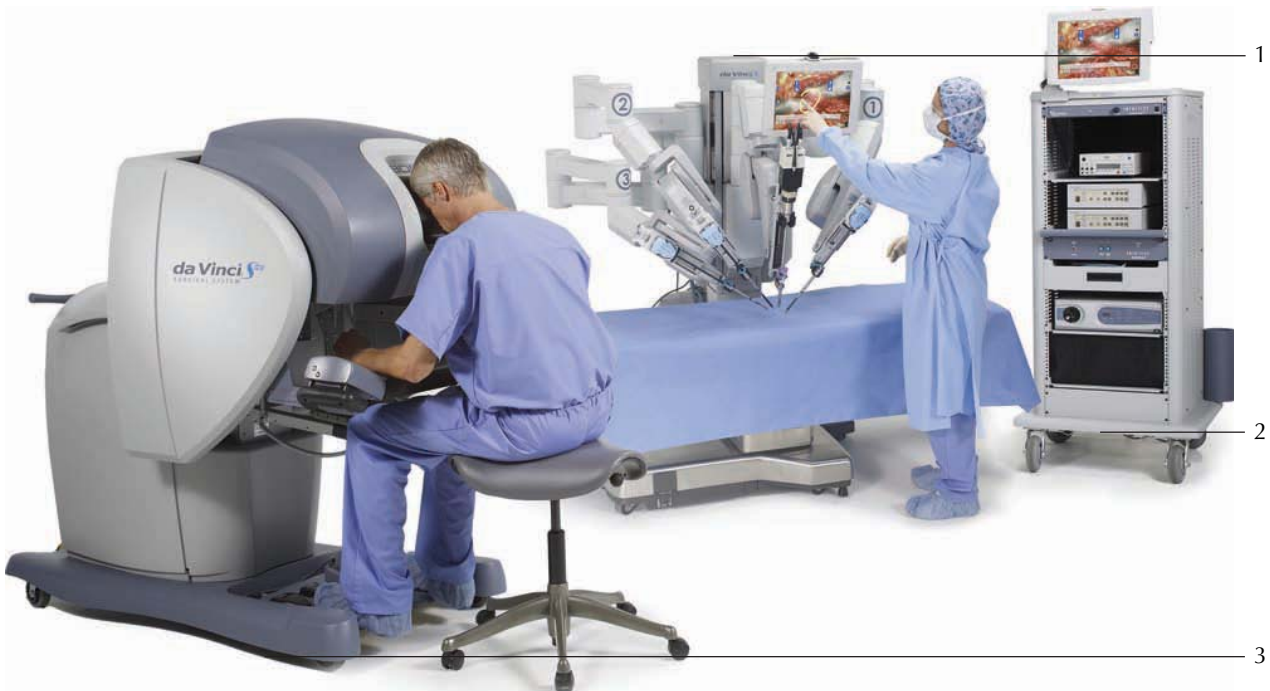

- 1 – Patient cart ('Robot')
- 2 – Video tower
- 3 – Surgeon console

Figure 19.1. da Vinci S Surgical System.

The robotic surgical system is composed of the surgeon console, patient cart, and a video tower. The patient cart is attached to the trocars that were placed laparoscopically. The surgeon controls the cart remotely from the console. (Courtesy of Intuitive Surgical, Sunnyvale, CA.)



Figure 19.2. Robotic endoscope.

The endoscope is unique to the robotic system. It consists of two digital video sources that provide video data into two separate cameras. The system then processes these two images into a three-dimensional image that the surgeon sees through the console. The assistants see a two-dimensional image on the operating room monitors from video captured from one of the endoscope cameras. The light source is hotter than a traditional laparoscope. Antifog solutions should be avoided, as they may damage the scope. These scopes are available in both 0° and 30° types (Courtesy of Intuitive Surgical, Sunnyvale, CA.)

Figure 19.3. Robotic instrument.

The unique design of the robotic instruments allows for a greater degree of freedom and allows the instrument tips to articulate much like a human wrist. The instruments will mimic the movement of the surgeon's hands and fingers while he manipulates the console controls. Robotic instruments are currently available in both 8-mm and 5-mm sizes. The instruments most useful for gynecologic procedures include the Mega needle driver and SutureCut needle driver. These needle drivers are better suited for handling larger needles, which are commonly used to close the vaginal cuff. The SutureCut also allows the surgeon to cut suture with the same driver. There are various forceps and graspers for tissue handling, and many can be supplied with bipolar cautery. A monopolar scissor is also attached. Some surgeons find the available PK Dissecting Forceps and Harmonic curved shears useful. Many more instruments are available and further development is expected. (Courtesy of Intuitive Surgical, Sunnyvale, CA)



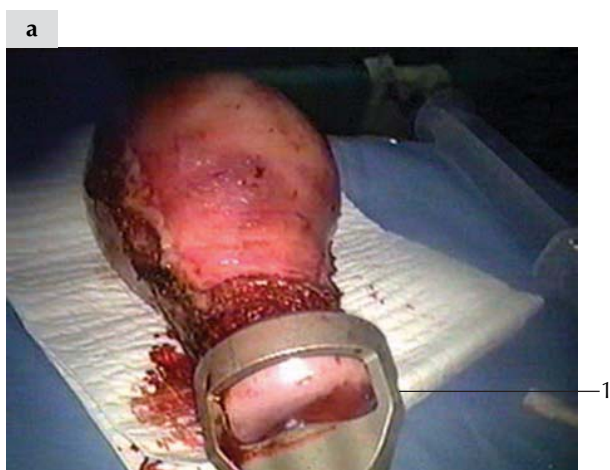

1 – KOH Cup



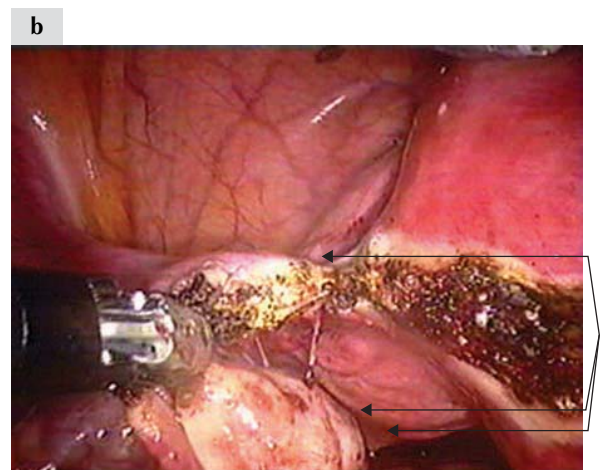

1 – Vaginal fornices delineated with KOH ring

Figure 19.4. Uterine manipulation.

Uterine manipulation is essential to successfully complete a robotic hysterectomy. A transcervical/intrauterine manipulator should be avoided in patients with gross cervical malignancies, as this may lead to excessive bleeding and tumor fracture. Uterine manipulation can be accomplished with direct grasping of the uterus robotically for patients with gross cervical malignancies. A vaginal probe can then be used to delineate the vagina and assist with the colpotomy in these situations. Transcervical/intrauterine manipulation may be used for patients without gross cervical malignancies. We prefer the uterine manipulation system seen in this figure. The KOH Colpotomizer System (CooperSurgical, Trumbull, CT) is useful and practical. (a) It provides clear delineation of the vaginal fornices. (b) The KOH Cups are sterilizable and reusable and available in either stainless steel or as a polymeric resin. There are three available sizes – 3.0 cm, 3.5 cm, and 4.0 cm. The cups are fitted onto a uterine manipulator and then introduced into the uterus with the cervix sitting within the cup. A Colpo-Pneumo Occluder is placed onto the manipulator before placing the cup. This occluder will maintain the pneumoperitoneum after the colpotomy is made.



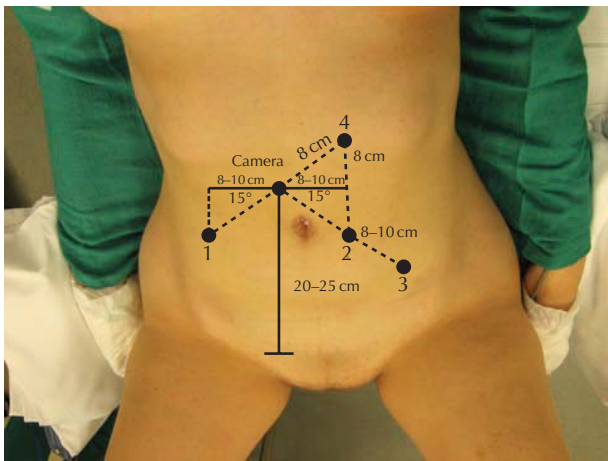

Trocar positions are 1 – 4

Figure 19.5. Patient positioning and trocar setup.

The proper positioning of the patient is essential. The steep Trendelenburg position in dorsal lithotomy is critical in getting the bowel out of the surgical field. The patient must be positioned and secured properly to prevent upward slippage on the table. The robotic system, which is a fixed system, does not have a feedback mechanism to sense patient movement. If the patient slips upward after the robotic system is docked, damage to the anterior abdominal wall and loss of pneumoperitoneum is possible. The woman's arms are tucked slightly beneath her body, and she is secured to the table using soft shoulder pads and tape across the chest. The hands and the knees are also protected with padding. The steep Trendelenburg positioning is tested to ensure the patient cannot move and can tolerate the position. Positive pressure ventilation is almost always required. The patient is prepped and draped in a normal fashion. A catheter is placed into the bladder and the uterus then sounded and dilated normally. The uterine manipulation system is then placed, if desired. The peritoneal cavity is then entered according to the surgeon's preferred technique for laparoscopic entry. The camera trocar is placed approximately 20–25 cm cephalad to the symphysis pubis and just to the right of the midline. The exact distance will depend on the planned procedure. If paraaortic lymphadenectomy is not planned, 20–22 cm is sufficient; otherwise, the trocars must be placed higher, at 23–25 cm. An extra long 12-mm trocar is recommended. Trocar sites 1 and 2 are the robotic-specific trocars. Trocar 3 is also a robotic trocar if using the fourth arm of the system. This site can also be used as an assistant port instead of robotic port, if desired. Trocar 4, if needed, is an assistant port, and any commonly used 12-mm laparoscopic port is placed. Trocars 1 and 2 are placed 8–10 cm lateral to the camera port and approximately 15° caudad. Trocar 3 can be placed either on the left or right side, depending on where the assistant stands. It should be placed opposite to the assistant. All of the ports are placed prior to docking the robot and under direct endoscopic visualization. Care must be taken to ensure the skin and fascial defects are snug enough to maintain pneumoperitoneum.



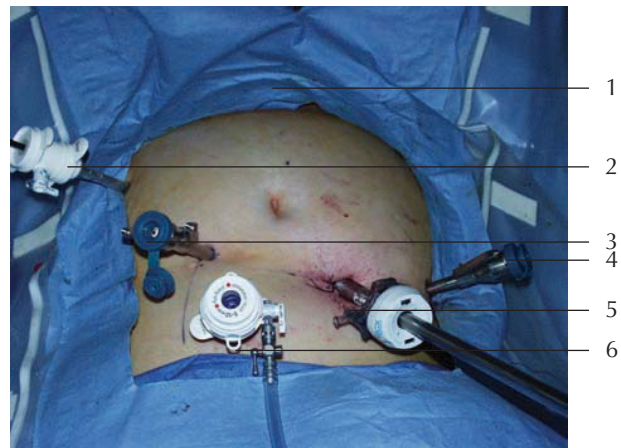

- 1 – Symphysis pubis
- 2 – Trocar # 3
- 3 – Trocar # 2
- 4 – Trocar # 1
- 5 – Camera trocar
- 6 – Trocar # 4

Figure 19.6. Trocars placed and ready for docking.

The trocars have all been placed. This patient was undergoing surgical staging, as well as hysterectomy, for endometrial adenocarcinoma. The camera trocar is set at approximately 25 cm cephalad to the symphysis pubis. The camera site is marked after the patient is draped. The other trocar sites are only measured and marked after the patient's abdomen has inflated with carbon dioxide. Trocars 1 and 2, in this case, are the robotic-specific trocars. Trocar 3 is a 5-mm assistant port and Trocar 4 is a 5–12-mm assistant port. The carbon dioxide inflow tubing is moved to this port to help avoid fogging of the endoscope. Trocar 4 is critical for passing sutures, laparotomy pads, and for removing specimens, if necessary. The patient cart ('robot') is then brought into position between the patient's legs and docked onto the trocars.

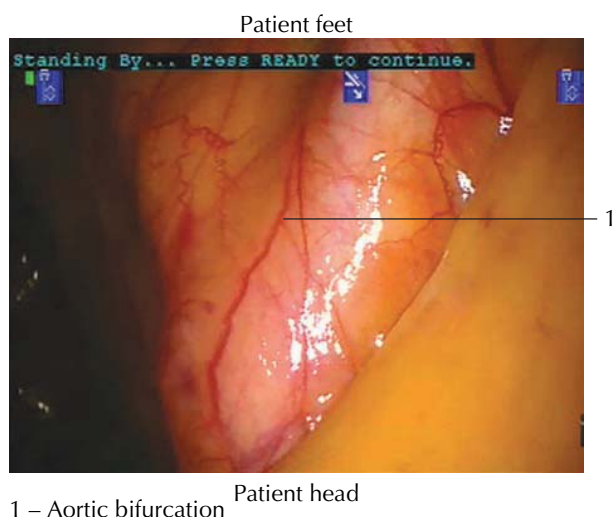

Figure 19.7. Initial view of the aorta.

The approach to a paraaortic dissection is different from the approach described commonly for laparoscopic paraaortic lymphadenectomy. Typically, the camera is placed through a suprapubic port, and the view is from the feet cephalad for a traditional laparoscopic approach. Here, the paraaortic region is approached slightly above and to the right of the aorta.



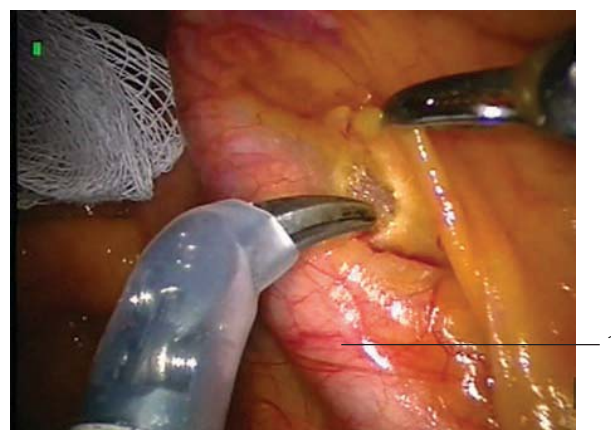

1 – Right external iliac artery

Figure 19.8. Right paraaortic lymphadenectomy.

The right paraaortic lymphadenectomy is initiated by incising the peritoneum just lateral to the midpoint of the external iliac artery. The paraaortic lymphadenectomy is performed using a monopolar curved scissors in the left arm and a bipolar Maryland grasper in the right arm. The third arm can hold an additional grasper to help with reflection and retraction of the peritoneum. This dissection is also facilitated by using a 30° scope. The dissection is extremely precise and minimal bleeding is encountered. A sponge can be used to maintain a clear surgical field. Irrigation should not be used, as this will blur the surgical field. Robotic-assisted procedures are reliant on the surgeon's ability to see clearly and recognize all anatomic structures visually.



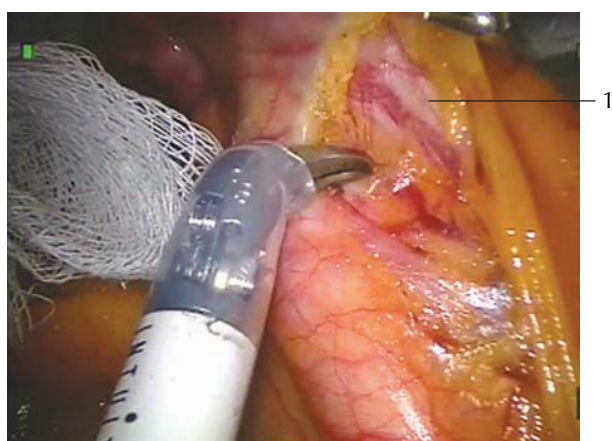

1 – Ureter

Figure 19.9. Right ureter during lymphadenectomy.

The ureter is clearly seen here. The ability to see smaller vessels is tremendously enhanced. These small vessels can be easily cauterized. The periureteral vessels within the adventitia of the ureter can be easily preserved.



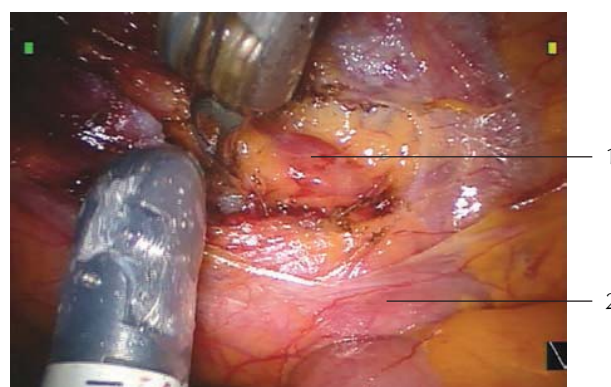

1 – Paraortic lymph node
2 – Duodenum

Figure 19.10. Right paraaortic lymphadenectomy (continued).

The peritoneal incision is extended cephalad to the duodenum and then inferior and parallel to the duodenum. This will allow for the mobilization of the duodenum and adequate exposure to the nodal tissue. The duodenum can be seen transperitoneally here; a lymph node is also seen.

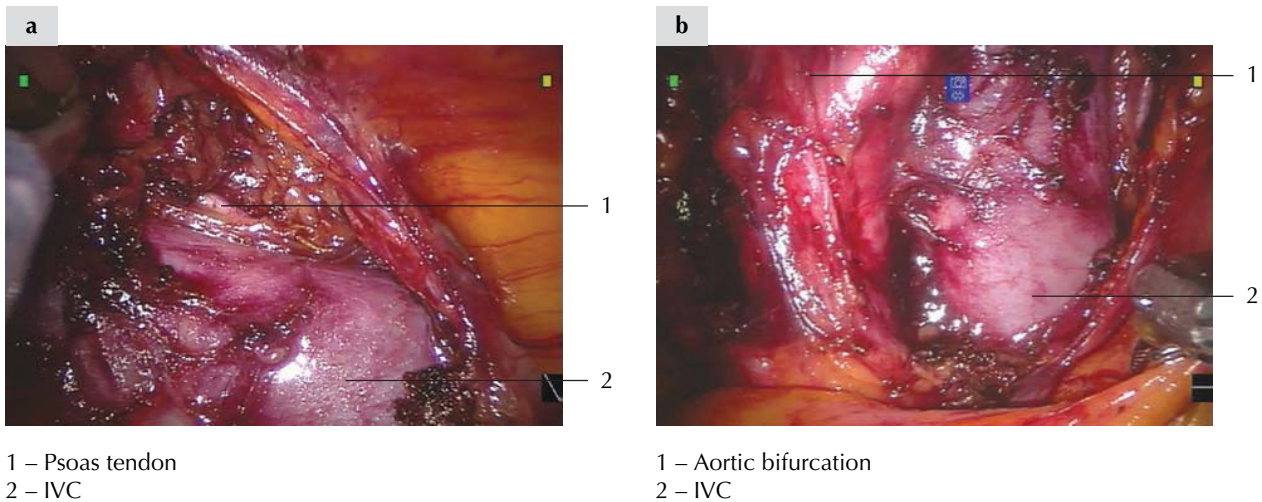

Figure 19.11. Complete right paraaortic lymphadenectomy.

The right paraaortic dissection can be easily taken to the lateral edge and around the inferior vena cava (IVC). (a) The psoas is clearly seen. The lymphatic tissue has been cleared to the right of the aorta. (b) The aortic bifurcation is seen from above. The nodal tissue can be extracted from the peritoneal cavity using various methods. We prefer the use of a large spoon forceps. Laparoscopic specimen retrieval bags may also be used but will require the use of multiple disposable items.

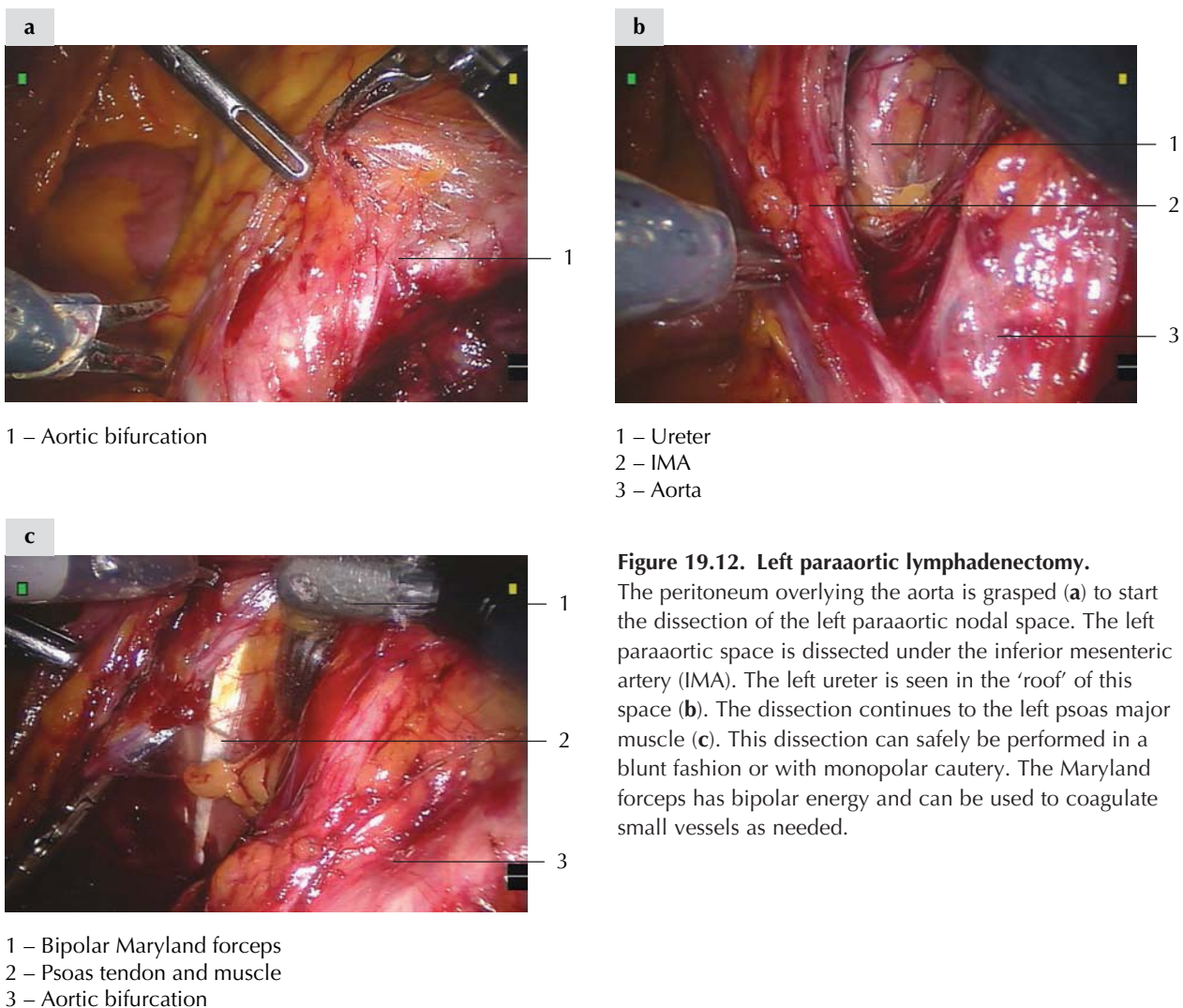

Figure 19.12. Left paraaortic lymphadenectomy.

The peritoneum overlying the aorta is grasped (a) to start the dissection of the left paraaortic nodal space. The left paraaortic space is dissected under the inferior mesenteric artery (IMA). The left ureter is seen in the 'roof' of this space (b). The dissection continues to the left psoas major muscle (c). This dissection can safely be performed in a blunt fashion or with monopolar cautery. The Maryland forceps has bipolar energy and can be used to coagulate small vessels as needed.



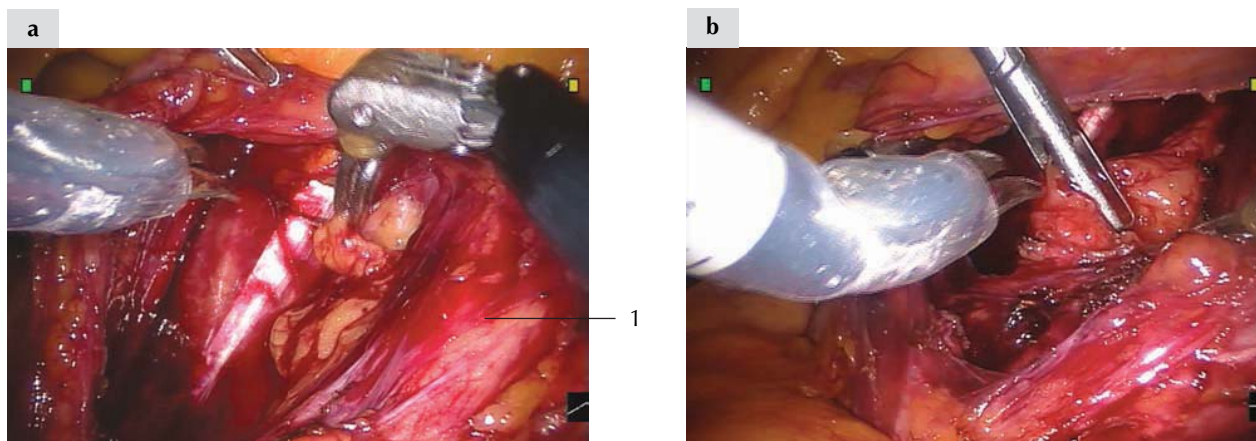

1 – Aortic bifurcation

Figure 19.13. Left paraaortic lymphadenectomy (continued).

(a) The left paraaortic lymph nodes can be easily grasped with the robotic instruments. (b) An assistant or the fourth arm of the robot can help with the retraction of the nodal bundle, if necessary. This dissection is completed by combining blunt dissection with monopolar and bipolar cautery as needed.

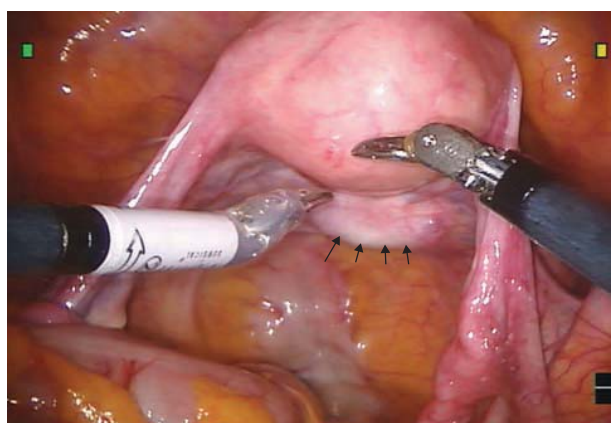

Figure 19.14. Uterus and KOH ring.

The hysterectomy is often performed after the completion of a paraaortic lymphadenectomy, if one is performed. This is convenient, since the remainder of the procedure will be in the pelvis, and the endoscope is now switched to a 0° scope. The paraaortic dissection also tends to be the most challenging part of the procedure. We prefer to perform the paraaortic lymphadenectomy first for these reasons, but this is not mandatory. The uterus is seen here. The posterior vaginal fornix is nicely delineated by the KOH ring (arrows) that was placed at the start of the procedure.



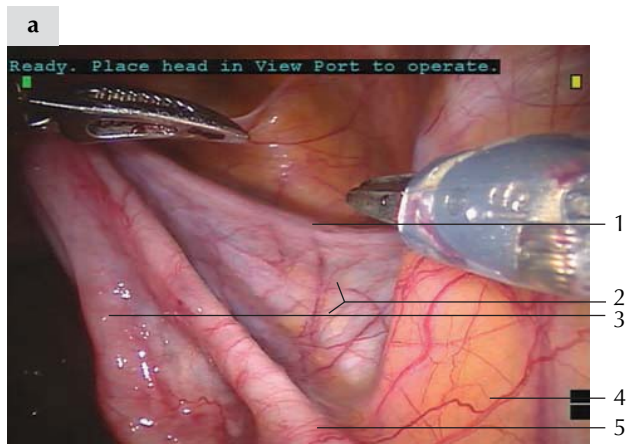

- 1 – Round ligament
- 2 – Broad ligament
- 3 – Fallopian tube
- 4 – External iliac artery
- 5 – IP ligament

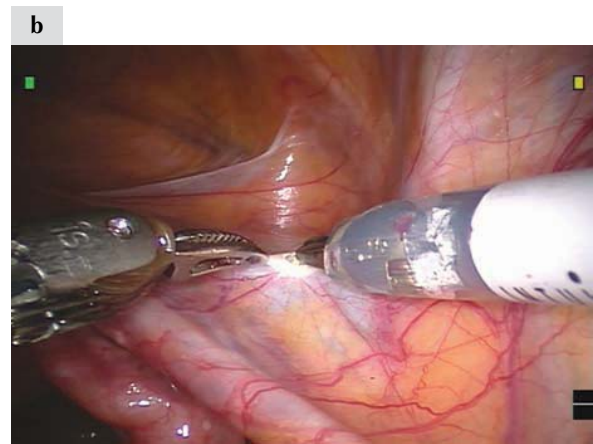

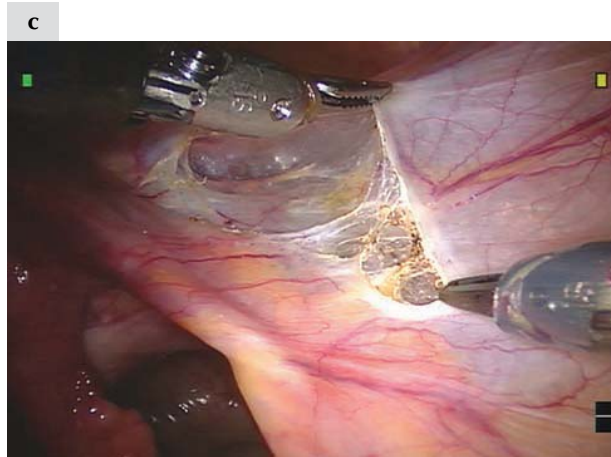

Figure 19.15. Start of the hysterectomy.

The hysterectomy is initiated by entering and developing the retroperitoneal space. (a) The pertinent anatomic structures are identified. (b) The retroperitoneum is entered by starting the peritoneal incision in an avascular area of the anterior leaf of the broad ligament. (c) This incision is then carried cephalad and parallel to the infundibulopelvic (IP) ligament.



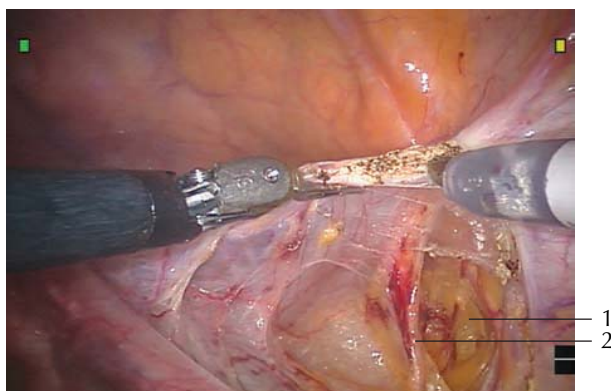

- 1 – Paravesical space
- 2 – Obliterated umbilical artery

Figure 19.16. Transection of the round ligament.

The round ligament can be transected with the monopolar hot shears. The obliterated umbilical artery and paravesical space can be seen here.



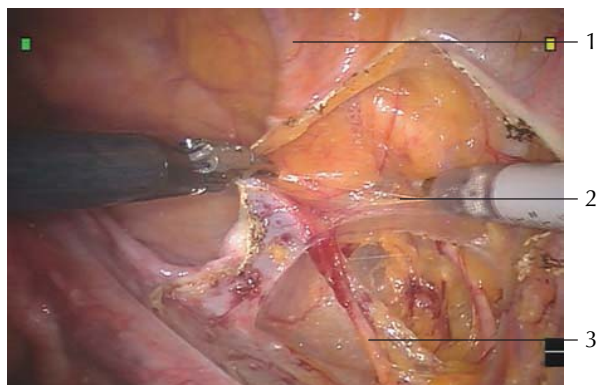

- 1 – Medial umbilical ligament
- 2 – Paravesical space
- 3 – Obliterated umbilical artery

Figure 19.17. Development of the paravesical space.

The paravesical space is an avascular space that can easily be dissected bluntly. This space is defined by the obliterated umbilical artery medially, the pubis symphysis anteriorly, the cardinal ligament posteriorly, and the external iliac vessels and sidewall laterally. This space must be dissected in order to facilitate the pelvic nodal dissection as well as clearly develop the parametrium if a radical hysterectomy is planned.



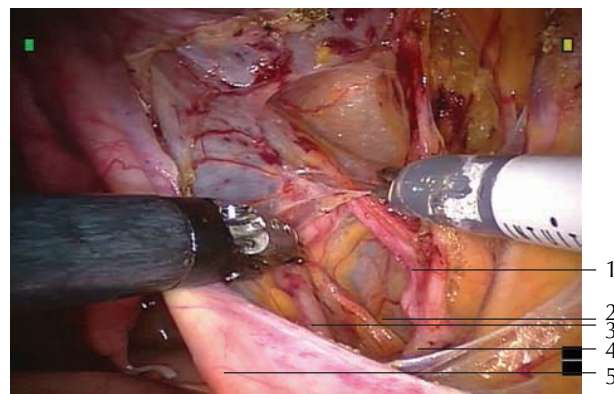

- 1 – Uterine artery
- 2 – Pararectal space
- 3 – Ureter
- 4 – Internal iliac artery
- 5 – IP ligament

Figure 19.18. Development of the pararectal space.

The pararectal space is also an avascular space that must be developed as part of the procedure for a radical hysterectomy or if pelvic nodal dissection is planned. This space is defined by the cardinal ligament anteriorly, the ureter and posterior broad ligament medially, and the internal iliac artery laterally. The pararectal space has been developed bluntly in this image. The ureter and its relation to the uterine artery can be clearly seen. The uterine artery can be easily transected at its origin from the internal iliac artery if a radical hysterectomy is planned.



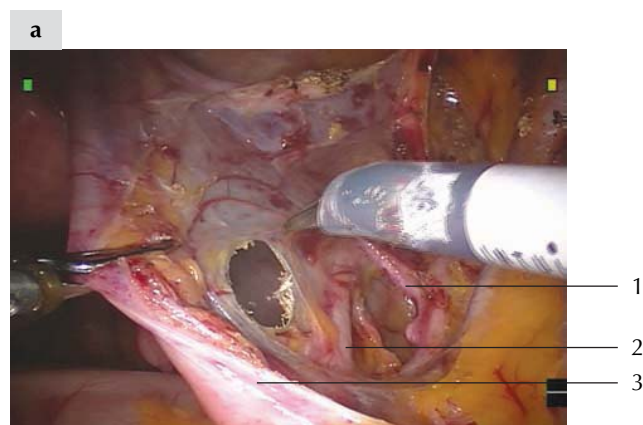

- 1 – Uterine artery
- 2 – Ureter
- 3 – IP ligament

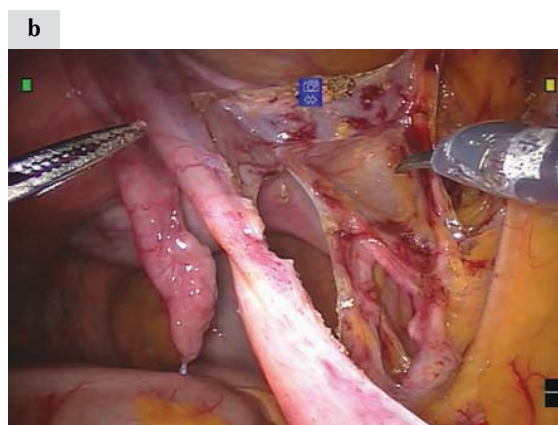

Figure 19.19a,b. Isolation of the infundibulopelvic ligament.

The infundibulopelvic (IP) ligament is isolated from the ureter by incising the posterior leaf of the broad ligament using the monopolar hot shears.

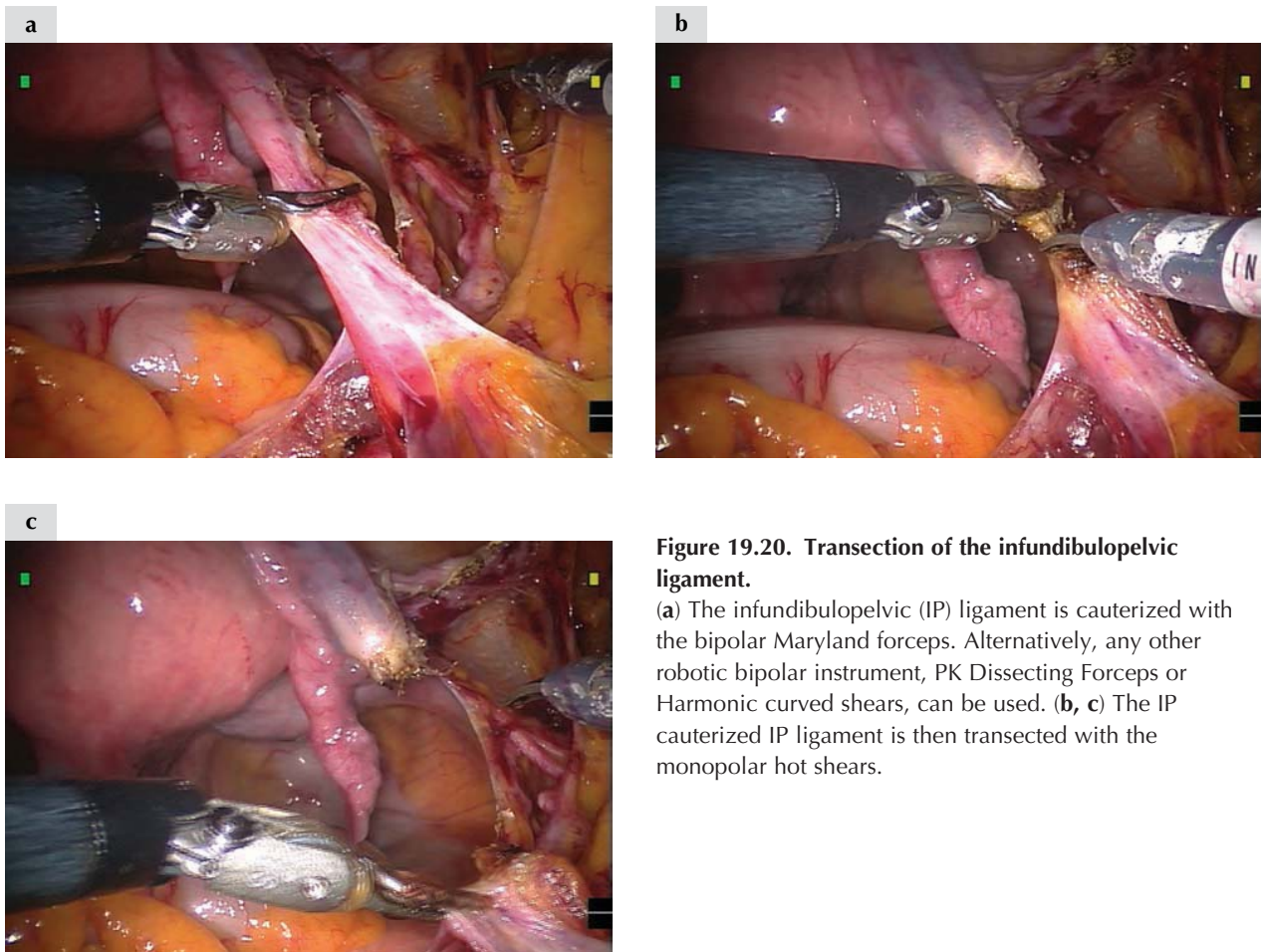

Figure 19.20. Transection of the infundibulopelvic ligament.

(a) The infundibulopelvic (IP) ligament is cauterized with the bipolar Maryland forceps. Alternatively, any other robotic bipolar instrument, PK Dissecting Forceps or Harmonic curved shears, can be used. (b, c) The IP cauterized IP ligament is then transected with the monopolar hot shears.

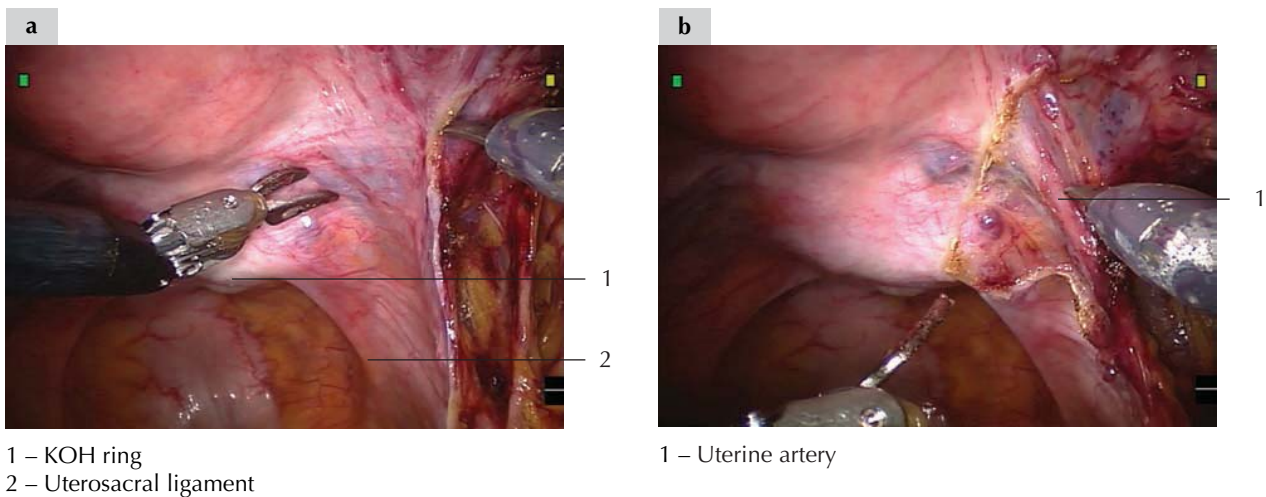

Figure 19.21. Extension of the posterior broad ligament.

The posterior broad ligament incision (a) is extended to the uterosacral ligament, where it inserts into the uterus (b). This helps to further skeletonize the uterine vessels and facilitate cauterization of these vessels. This is also necessary to isolate the uterosacral ligaments and further identify the intended incision line for the colpotomy. The incision can be taken further back on the uterosacrals if a radical hysterectomy is planned.



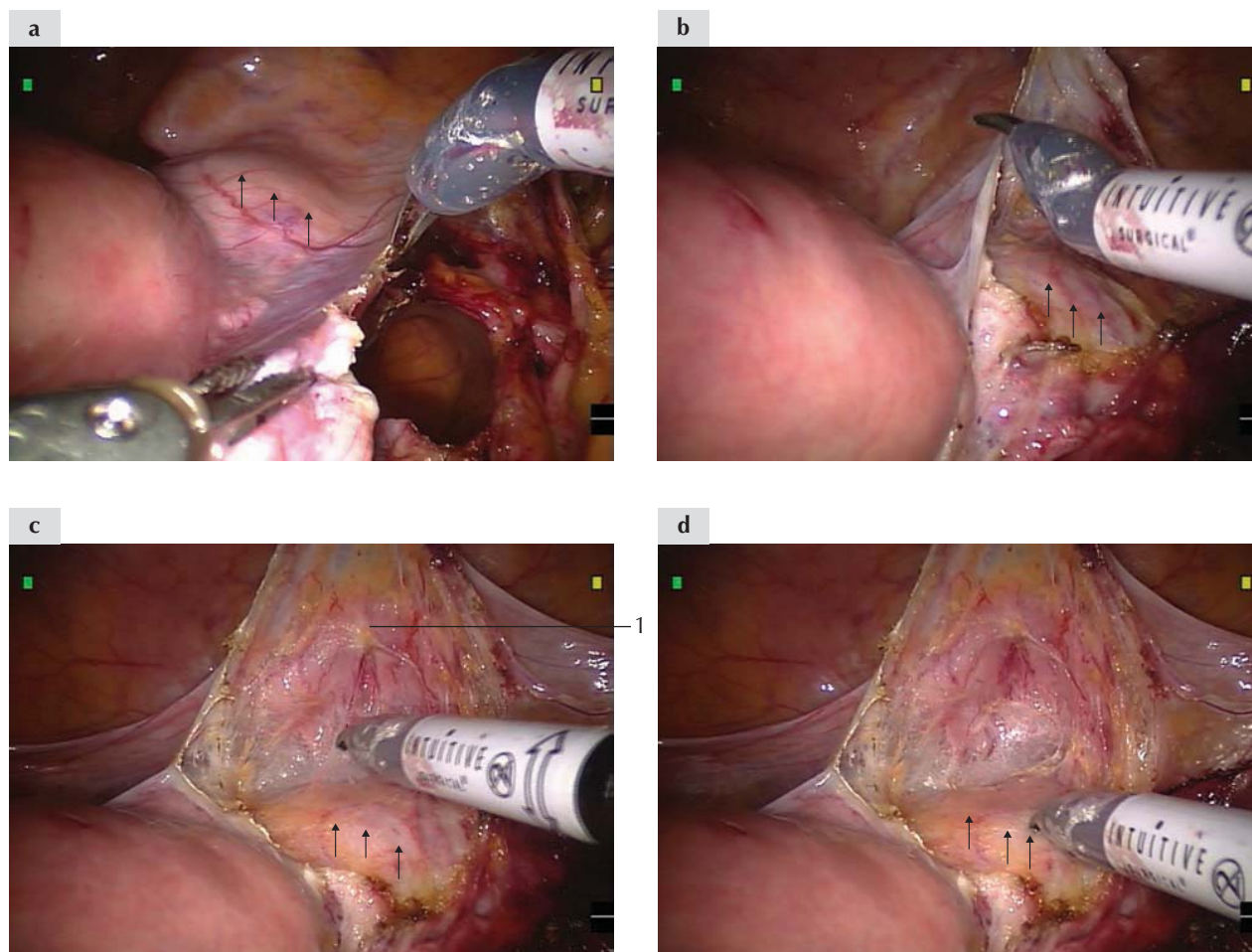

1 – Tip of Foley catheter balloon

Figure 19.22a–d. Development of the bladder flap.

The bladder flap is easily developed using the monopolar hot shears and blunt dissection. The anterior vaginal fornix is delineated well by the KOH ring (arrows).

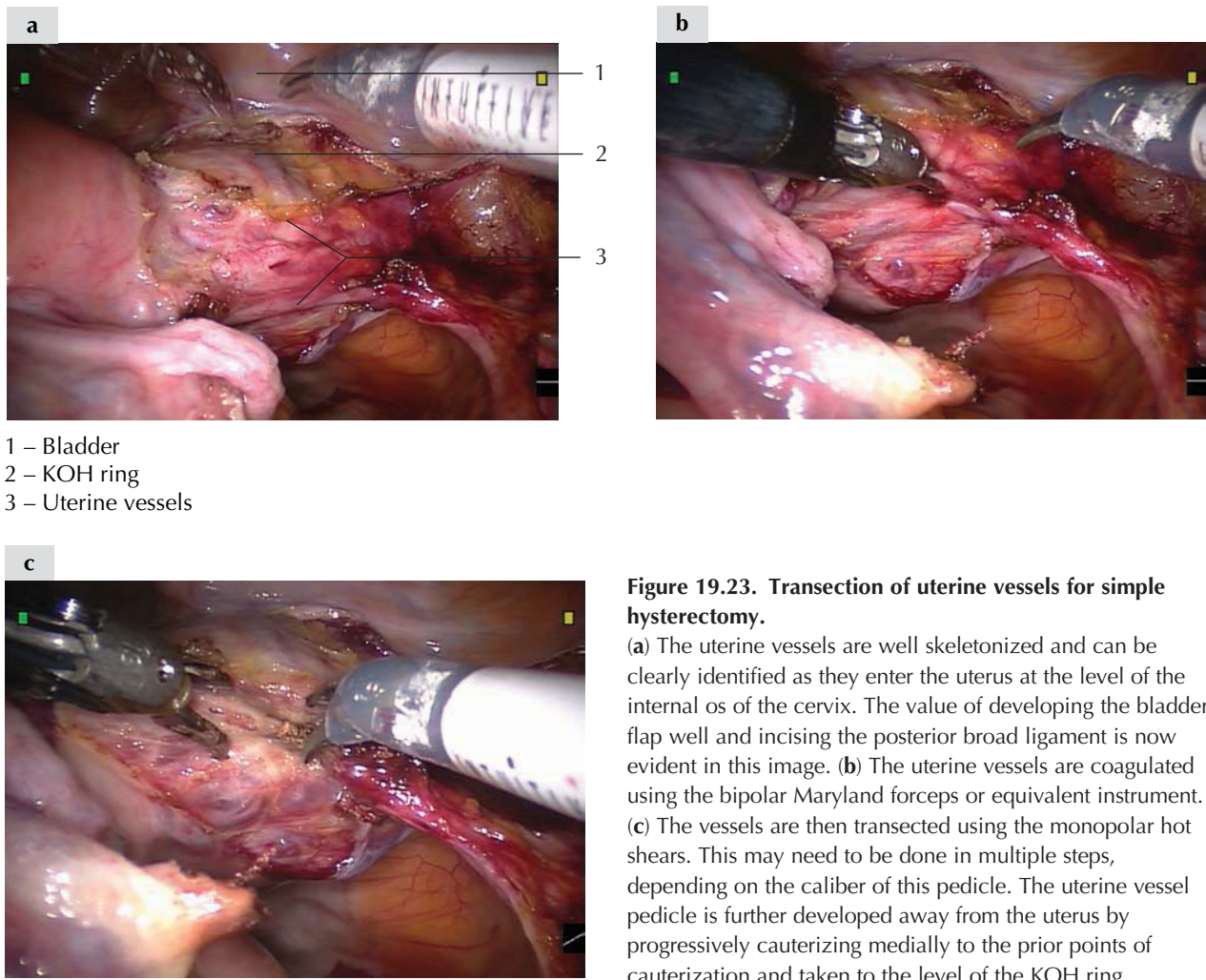

Figure 19.23. Transection of uterine vessels for simple hysterectomy.

(a) The uterine vessels are well skeletonized and can be clearly identified as they enter the uterus at the level of the internal os of the cervix. The value of developing the bladder flap well and incising the posterior broad ligament is now evident in this image. (b) The uterine vessels are coagulated using the bipolar Maryland forceps or equivalent instrument. (c) The vessels are then transected using the monopolar hot shears. This may need to be done in multiple steps, depending on the caliber of this pedicle. The uterine vessel pedicle is further developed away from the uterus by progressively cauterizing medially to the prior points of cauterization and taken to the level of the KOH ring.

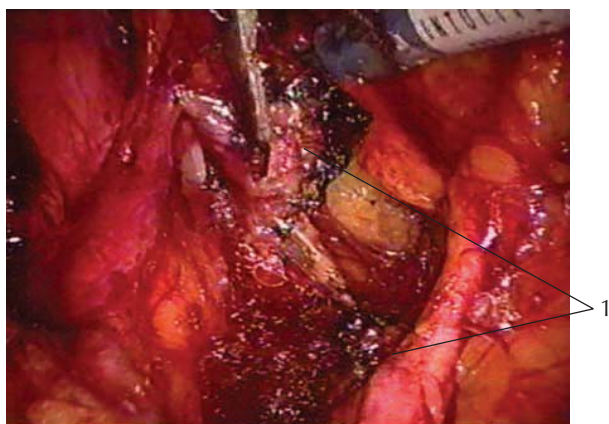

Figure 19.24. Transecting uterine artery for radical hysterectomy.

The uterine artery is coagulated at its origin for a radical hysterectomy. It is then transected with the monopolar hot shears.

1 – Transected ends of uterine artery

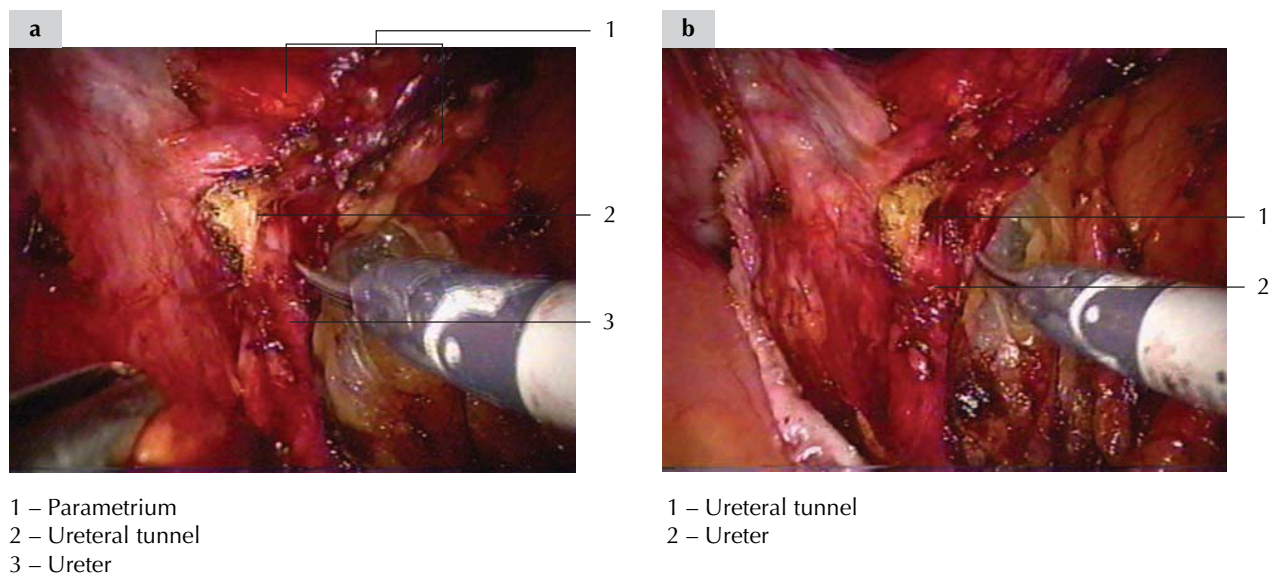

Figure 19.25a,b. Development of the parametrium and ureteral mobilization.

A radical hysterectomy is performed robotically as it would be via laparotomy (this is described in greater detail in an earlier chapter). These images depict the development of the parametrium and the unroofing of the ureter. This can be completed much easier using robotic assistance compared to traditional laparoscopy due to the articulation of the wristed robotic instruments. The robotic instruments allow for better control of small vessels, and blood loss is significantly reduced during this portion of a radical hysterectomy.



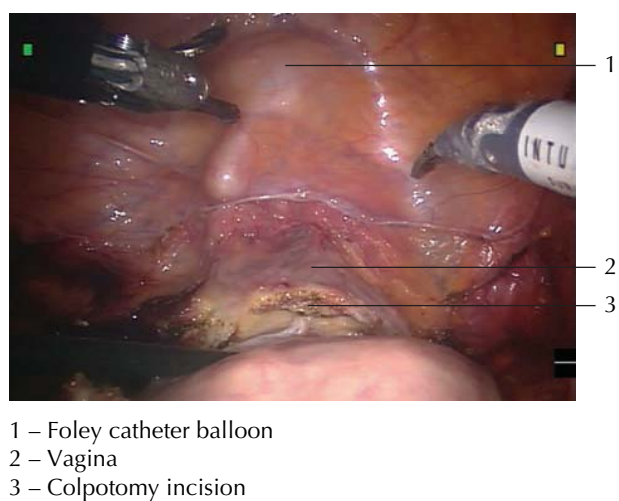

Figure 19.26. Initiation of the colpotomy.

The previously placed pneumo-occluder is inflated using 60 ml of saline prior to starting the colpotomy. The colpotomy is started after complete ligation and transection of the uterine vessels bilaterally. The incision is started at the superior edge of the KOH ring for a simple hysterectomy. The colpotomy should be started 2–3 cm lower for a radical hysterectomy. The colpotomy is performed using the monopolar hot shears.

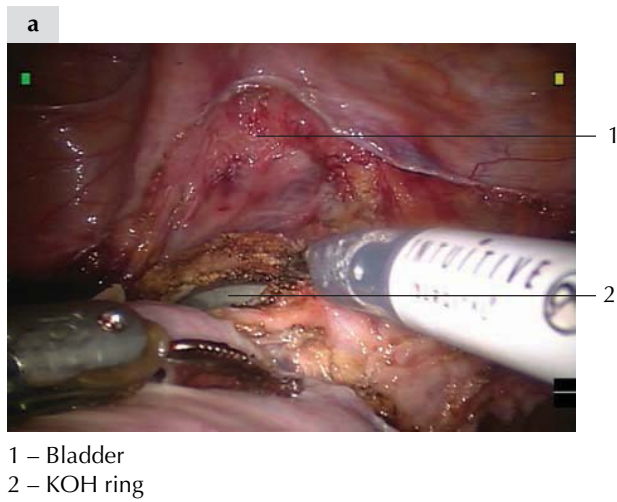

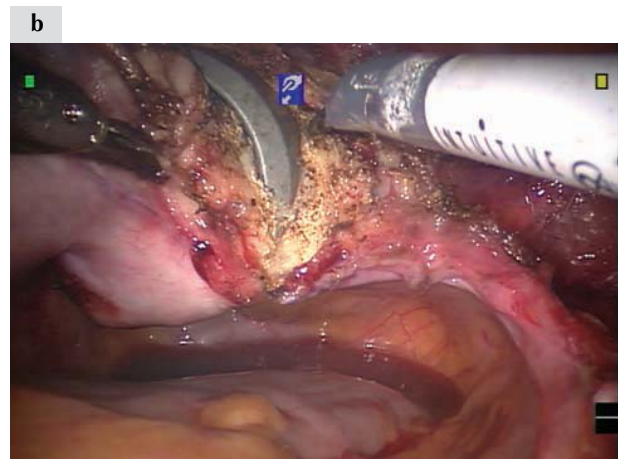

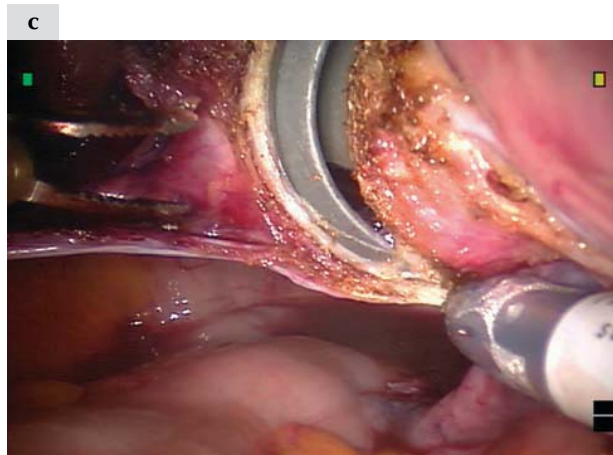

Figure 19.27. Continuation of colpotomy.

The colpotomy incision is continued to the right (a,b) and left (c) circumferentially using the KOH ring as a guide.

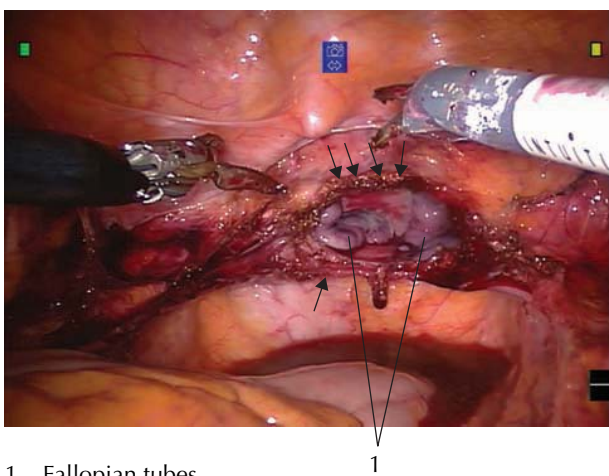

Figure 19.28. Delivery of the specimen.

The specimen is then delivered through the vagina after the colpotomy is completed by placing traction on the previously placed ZUMI. The fallopian tubes are seen within the vagina in this image. The vaginal cuff is also clearly demonstrated (arrows). The specimen may be left in the vagina in order to maintain the pneumoperitoneum until the vaginal cuff is closed. Alternatively, the pneumo-occluder may be removed from the ZUMI and replaced in the vagina.

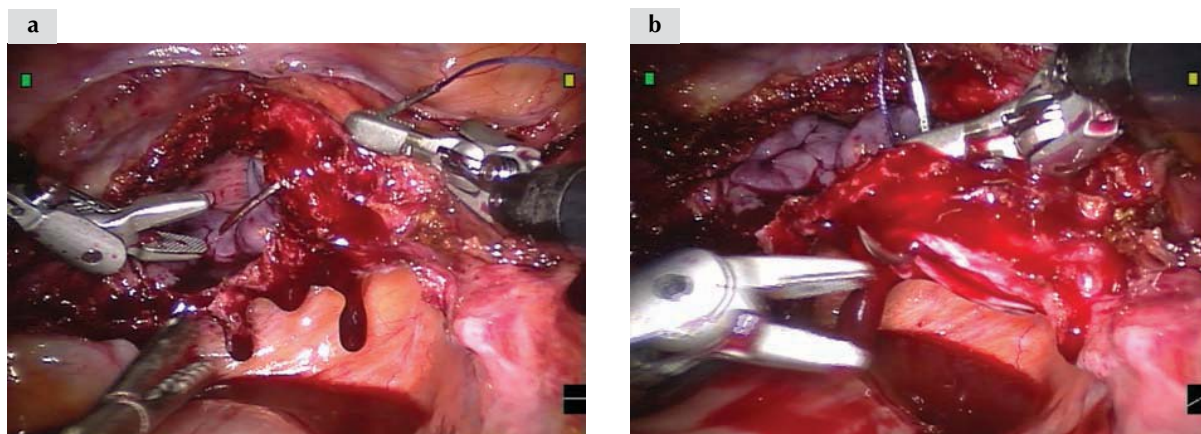

Figure 19.29. Start of vaginal cuff closure.

Suturing is much easier using the robotic system compared to traditional laparoscopy because it is very similar to open suturing and instrument tying techniques. A Mega needle driver is placed on the left arm and a SutureCut needle driver on the right arm. The vaginal cuff is re-approximated in a running locked fashion. We prefer to use a 0 Vicryl (polyglactin 910) suture on a CT-1 needle cut to 13 inches in length. This provides sufficient length to close the cuff using one suture. The needle is passed through the 12-mm assistant trocar. We have found it easier to start the closure at the right vaginal angle and run from right to left. The needle is passed anteriorly (a) and then posteriorly (b). The wristed robotic instruments greatly facilitate the passage of a needle through tissue.

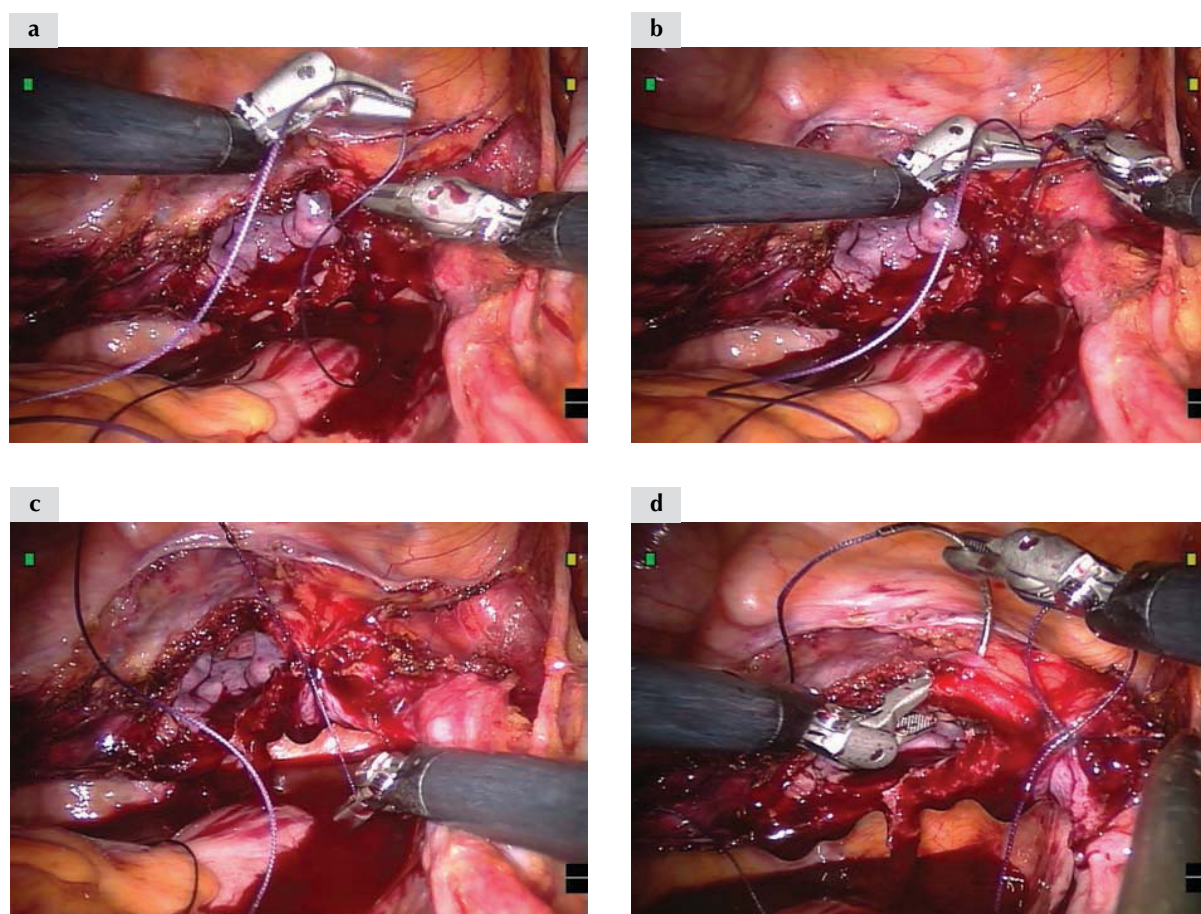

Figure 19.30. Suture tying and continuation of the vaginal cuff closure.

The tail is kept short after the suture is placed at the right vaginal angle. This will ensure that there is enough suture to complete the closure. The suture is wrapped twice around the right arm using the left arm (a). The tail is then grasped with the right arm (b), pulled through, and secured (c). There is no feedback on the robotic system, and the suture can be easily broken if pulled too tight. The closure is then continued in a running manner and locking each time (d).

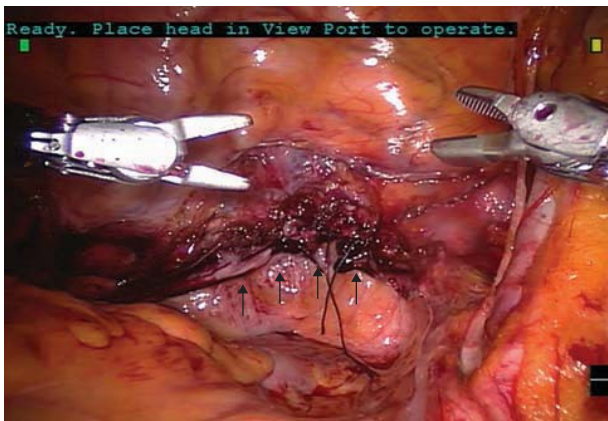

Figure 19.31. Completed vaginal cuff closure.

The vaginal cuff has been closed (arrows). The needle is removed by the assistant through the 12-mm trocar. Care must be taken not to lose the needle within the peritoneal cavity.



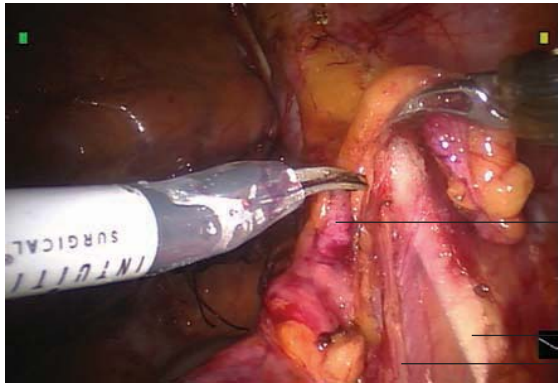

- 1 – Right external iliac artery
- 2 – Psoas tendon
- 3 – Genitofemoral nerve



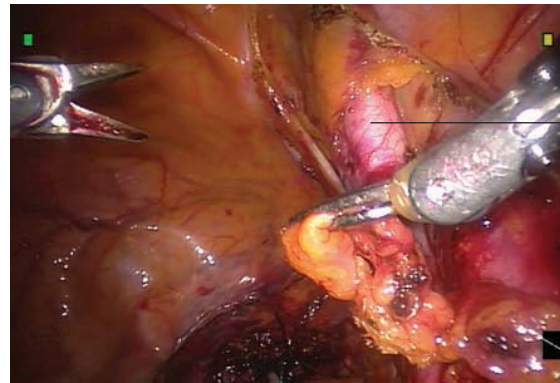

- 1 – External iliac artery

Figure 19.32a,b. Pelvic lymphadenectomy.

A pelvic lymphadenectomy, if indicated, may be performed at any time. We prefer to do this after completion of the hysterectomy and vaginal cuff closure as the spaces are all well developed. The external iliac lymph nodes are seen being grasped by the Maryland forceps and the important anatomic structures are well demonstrated. The wristed robotic instruments make this dissection much easier. The pelvic nodal dissection is performed in the exact manner as described elsewhere.

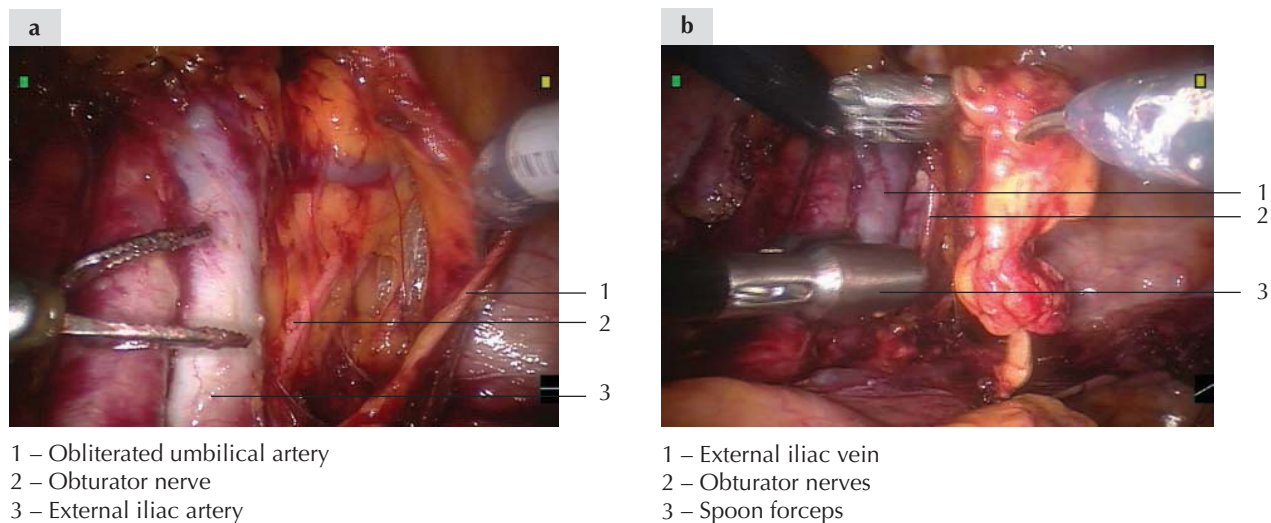

Figure 19.33. Pelvic lymphadenectomy (continued).

The obturator nodal package is located inferior to the external iliac vein and superior to the obturator nerve. This nodal tissue can also be easily dissected and removed with the wristed robotic instruments (**a**). The nodal tissue around the internal iliac is also removed. The pelvic lymphadenectomy is complete once the obturator and internal iliac nodes are removed as well as the external iliac nodes from the circumflex iliac vein distally to the mid-common iliac artery proximally. A spoon forceps is a useful instrument in retrieving the nodal packages (**b**).

References

1. Frumovitz M, Ramirez PT, Greer M et al. Laparoscopic training and practice in gynecologic oncology among Society of Gynecologic Oncologists members and fellows-in-training. *Gynecol Oncol* 2004;94:746–53.
2. The American Heritage Dictionary of the English Language, 4th edn. Boston: Houghton Mifflin Company, 2004. <http://dictionary.reference.com/browse/robot> (accessed: August 1, 2007).
3. Sarle R, Tewari A, Shrivastava A et al. Surgical robotics and laparoscopic training drills. *J Endourol* 2004;18: 63–7.
4. Falcone T, Goldberg J, Garcia-Ruiz A et al. Full robotic assistance for laparoscopic tubal anastomosis: a case report. *J Laparoendosc Adv Surg Tech A* 1999;9:107–13.
5. Diaz-Arrastia C, Jurnalov C, Gomez G, Townsend C Jr. Laparoscopic hysterectomy using computer-enhanced surgical robot. *Surg Endosc* 2002;16:1271–3.
6. Molpus KL, Wedergren JS, Carlson MA. Robotically assisted endoscopic ovarian transposition. *JSLs* 2003;7: 59–62.
7. Advincula AP, Song A, Burke W, Reynolds RK. Preliminary experience with robot-assisted laparoscopic myomectomy. *J Am Assoc Gynecol Laparosc* 2004;11: 511–18.
8. Melamud O, Eichel L, Turbow B, Shanberg A. Laparoscopic vesicovaginal fistula repair with robotic reconstruction. *Urology* 2005;65:163–6.
9. Elliott DS, Krambeck AE, Chow GK. Long-term results of robotic assisted laparoscopic sacrocolpopexy for the treatment of high grade vaginal vault prolapse. *J Urol* 2006;176:655–9.
10. Sundaram BM, Kalidasan G, Hemal AK. Robotic repair of vesicovaginal fistula: case series of five patients. *Urology* 2006;67:970–3.
11. Reynolds RK, Burke WM, Advincula AP. Preliminary experience with robotic-assisted laparoscopic staging of gynecologic malignancies. *JSLs* 2005;9:149–58.
12. Sert BM, Abeler VM. Robotic-assisted laparoscopic radical hysterectomy (Piver type III) with pelvic node dissection – case report. *Eur J Gynaec Oncol* 2006;27:531–3.
13. Shafer A, Boggess JF, Gehrig P et al. Type III radical hysterectomy for obese women with cervical carcinoma: robotic versus open. *Gynecol Oncol* 2007;104:S14 (abstract).
14. Boggess JF, Fowler WC Jr, Gehrig P et al. Robotic assistance improves minimally invasive surgery for endometrial cancer. *Gynecol Oncol* 2007;104:S52 (abstract).

20 Sentinel lymph node identification for early-stage cervical and uterine cancer

Nadeem R Abu-Rustum and Mary L Gemignani

SENTINEL LYMPH NODE (SLN) MAPPING FOR CERVICAL CANCER

Lymphoscintigraphy

This procedure requires a cervical injection of 0.1–0.5 mCi radiolabeled filtered Tc 99m microsulfur colloid in 0.1–0.5 ml volume after a speculum examination is performed. The injection is given directly into the cervix using a Potocky needle (Cooper Surgical, Inc., Trumbull, CT) or spinal needle in the four quadrants closest to the area of normal cervix–tumor interface; alternatively, injections at the 3 and 9 o'clock positions can be made. In patients who have undergone a prior cone biopsy, the injection is given into the bed of the cone. The injection is given into the stroma of the cervix. The radiolabeled injection and disposal of syringes and other materials should be done by the Nuclear Medicine Department.

Blue dye



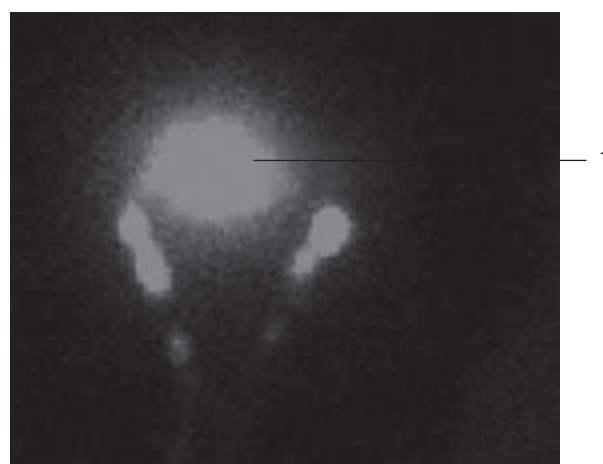

1 – Injection site

Figure 20.1. Lymphoscintigraphy.

A preoperative lymphoscintigram is obtained after the injection. Two series of pictures are obtained – immediate ‘dynamic images’ and subsequent ‘static images’ to localize the nodes. The localizing scan usually accompanies the patient to the operating room. The patient will spend approximately 1 hour in the Nuclear Medicine Department. Injection of the radioisotope may be performed the day prior to surgery or the morning of surgery. In this figure, bilateral external iliac sentinel nodes were identified in a patient undergoing a radical trachelectomy.

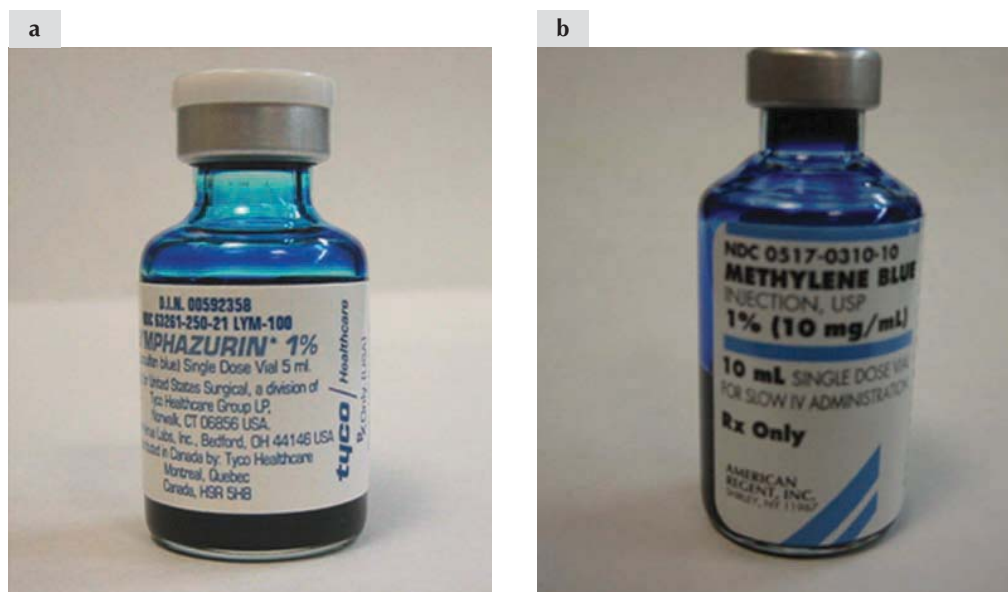

Figure 20.2. Isosulfan blue 1% and methylene blue 1%.

The injection of isosulfan blue (Lymphazurin) (a) or methylene blue (b) is given in the operating room at the time of the examination while the patient is under anesthesia. Isosulfan blue is a sterile aqueous solution packaged in 5 ml vials. No preparation is needed, and it can be stored at room temperature.



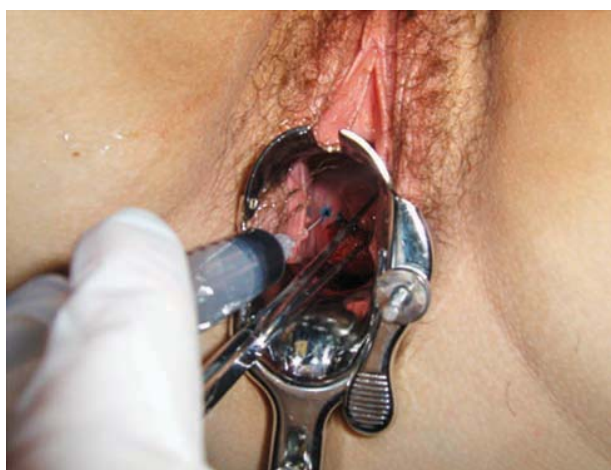

Figure 20.3. Injection of blue dye.

A spinal needle or Potocky needle is used to inject a total of 4 ml of blue dye directly into the cervical stroma. The injection of blue dye is given into the cervix next to the lesion. A tenaculum can be used to assist in the stromal injection.

The 4 ml of blue dye can be divided into four separate injections, one into each quadrant of the cervix (1 ml each). Alternatively, the injections can be given at the 3 and 9 o'clock positions, which correspond more to the parametria and avoid blue dye staining of the bladder flap secondary to the 12 o'clock injection. After the injection, the patient is prepped and draped in the usual sterile fashion. The procedure continues as planned, either through laparoscopy or laparotomy. The sentinel node identification and removal is performed first. If no blue nodes are noted, a second injection of 2 ml of blue dye can be injected directly into the cervix.

Adverse effects of isosulfan blue include allergic reactions (<1% of patients) such as localized swelling and pruritus of the hands, feet, abdomen, and neck. Severe reactions, including edema of the face and glottis, respiratory distress, and shock, have been occasionally reported with other similar compounds. In rare instances, isosulfan blue can cause a transient drop in oxygen saturation, as measured by pulse oximetry. Isosulfan blue will turn the urine blue-green for up to 24 hours following injection. Contraindications include known hypersensitivity to phenylethane compounds.

Intraoperative identification of the sentinel node

Figure 20.4. Sentinel lymph node probes.

The pelvic and paraaortic sentinel node(s) that are identified will be labeled as 'hot' and/or 'blue'. The location of the node should be recorded. Laparoscopic or open surgery gamma probes are used to detect hot nodes. Shown are the C-Trak laparoscopic sentinel lymph node probe (a) and a handheld open-procedure sentinel lymph node gamma probe (b).

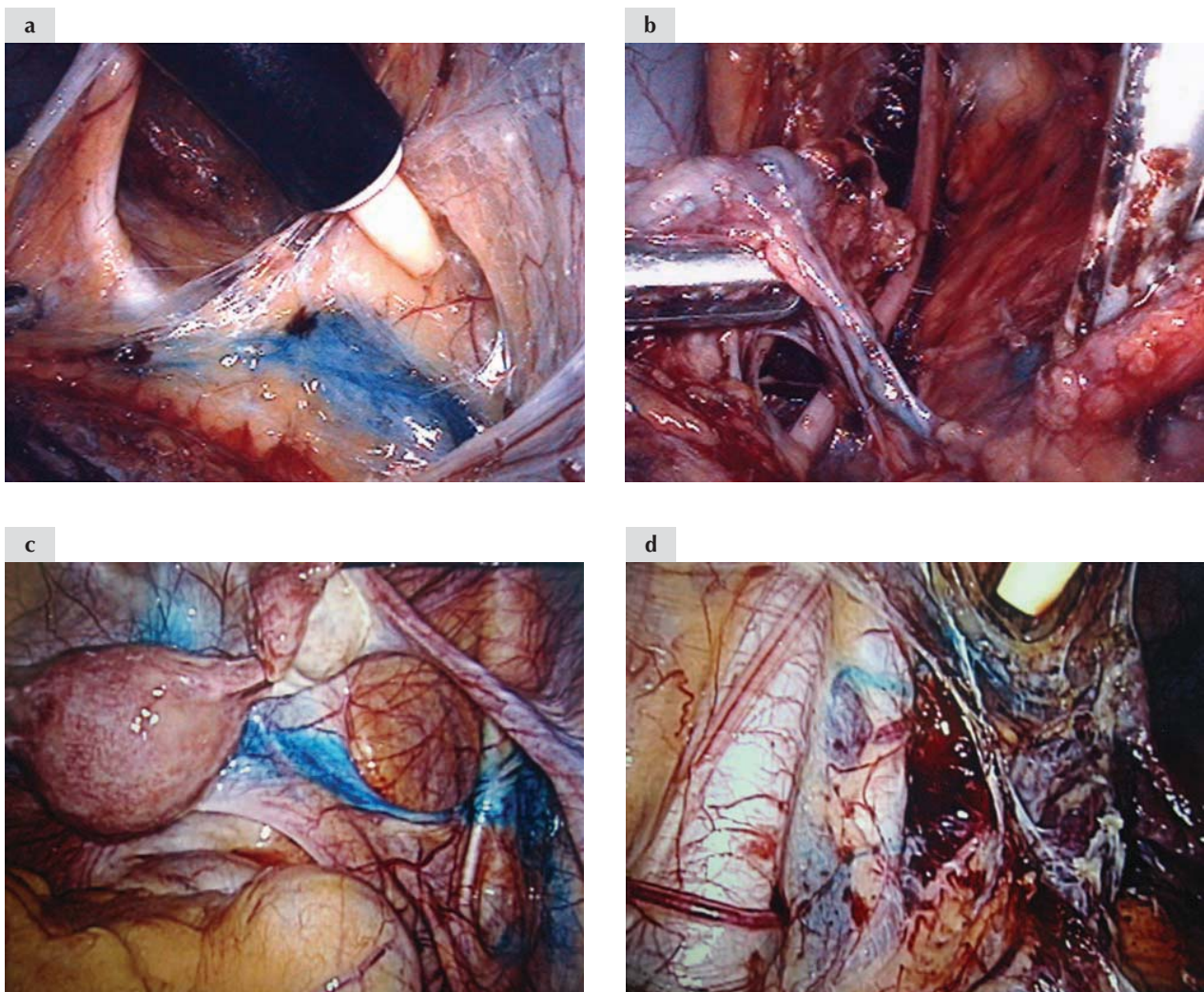

Figure 20.5. Removing the blue or hot nodes. (Continued on next page)

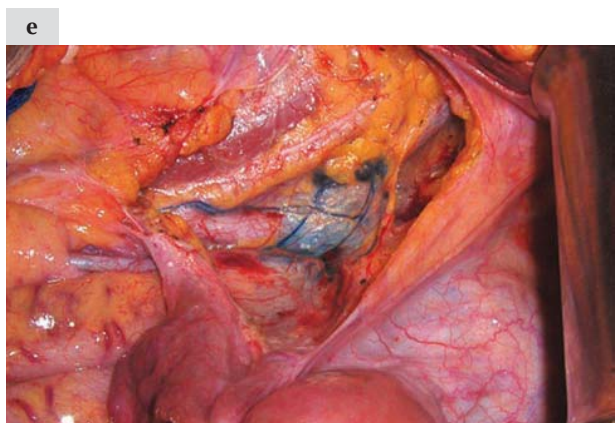

Figure 20.5. *Continued*

A post-excision bed count of each lymphatic basin should be recorded after removal of the sentinel node(s) in each basin. The retroperitoneum is fully exposed and the blue nodes are identified. All hot nodes will be removed and labeled according to anatomic location. (a) A blue right sentinel hypogastric lymph node; blue channels can be seen leading to the lymph node. (b) A blue right obturator lymph node being removed. (c) Blue lymphatic channels and a blue right external iliac sentinel lymph node in a patient undergoing a radical trachelectomy (this figure corresponds with the lymphoscintigraphy in Figure 20.1). (d) Blue lymphatic channels with two blue left external iliac lymph nodes in a patient undergoing a radical trachelectomy (this figure corresponds with the lymphoscintigraphy in Figure 20.1). (e) Blue lymphatic channels with two blue left external iliac lymph nodes in a patient undergoing a radical abdominal trachelectomy. (Methylene blue injection into the cervix.)



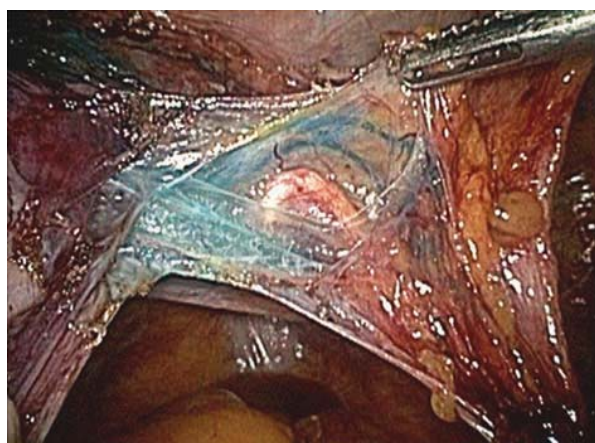

Figure 20.6. **Detecting parametrial sentinel lymph nodes.**

Detecting parametrial sentinel lymph nodes by lymphoscintigraphy or blue dye is challenging. The gamma probe will detect cervical injection site activity (which is usually very hot) and will make it impossible to distinguish parametrial uptake of Tc 99m from injection site uptake; in addition, blue dye commonly dissipates in the paracervical tissue and makes the isolation of blue parametrial lymph nodes very difficult. This figure represents an example of blue channels in the right parametria surrounding the right uterine artery; the uterus is located to the left side of the figure.

SENTINEL LYMPH NODE MAPPING FOR UTERINE CANCER

Both a cervical and a fundal injection can be utilized; in addition, an endometrial injection technique via hysteroscopy may be performed. The cervical injection is described above, and although it may not seem logical to only inject the cervix when dealing with uterine cancer, a deep injection in the uterine cervix can provide excellent dye penetration to the region of the uterine vessels in many cases.



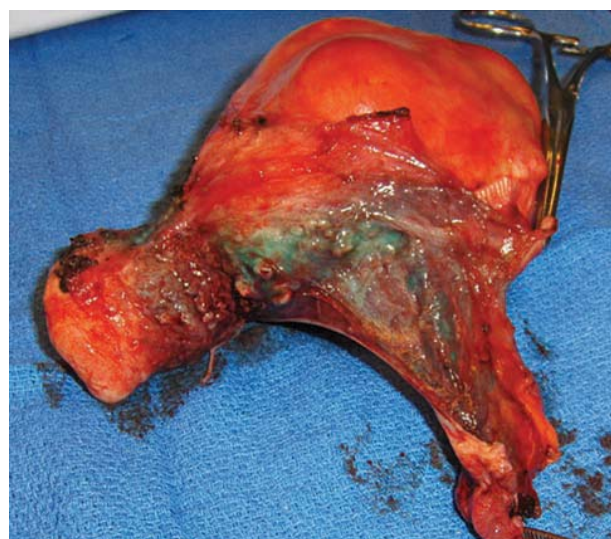

Figure 20.7. **Cervical injection in endometrial cancer patient.**

Deep cervical stromal injection of blue dye with excellent distribution of dye to parametria and lymphatics surrounding the uterine artery noted on hysterectomy in a patient with endometrial cancer.

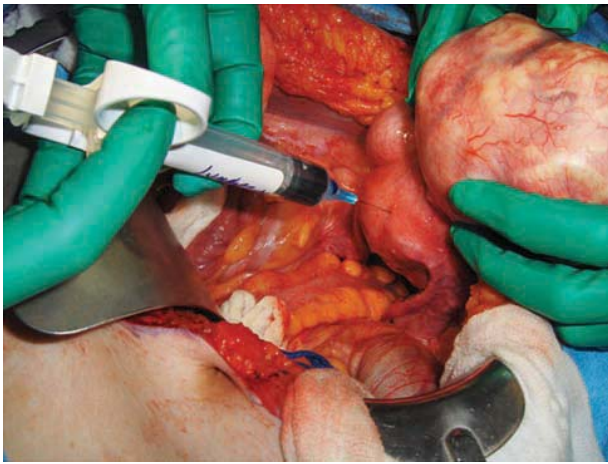

Figure 20.8. Cervical and fundal injection.

A combination of a cervical and fundal injection can be utilized. This figure shows a fundal injection of 2 ml of Lymphazurin (isosulfan blue) given to a patient with endometrial cancer; the patient also has a large fundal myoma.

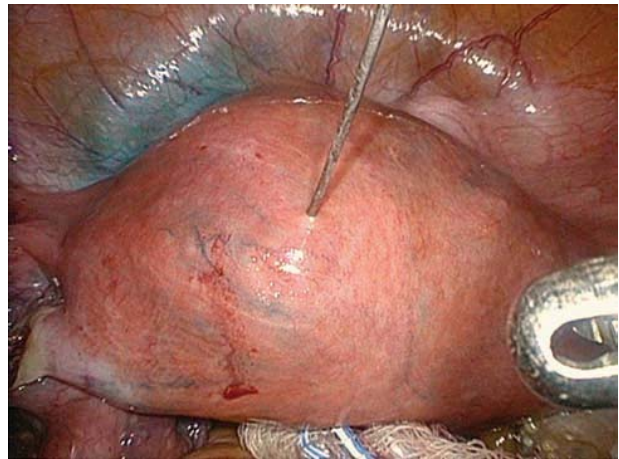

Figure 20.9. Laparoscopic fundal injection.

The fundal injection of Lymphazurin (isosulfan blue) can also be performed via laparoscopy, using a long needle. Here, the blue dye can be seen immediately dissipating in the subserosal lymphatics.

21 Paracentesis

Douglas A Levine

Both gynecologic oncologists and medical oncologists frequently perform paracentesis in the management of patients with ovarian cancer. This simple bedside or office procedure can be employed for diagnostic or therapeutic purposes (Table 21.1). It is usually associated with minimal discomfort and a low rate of complications. Among the many indications for a paracentesis, the most common are to confirm the diagnosis of cancer prior to definitive treatment or to relieve symptoms related to increased intraabdominal pressure. While seeding of the paracentesis tract has been reported in the literature,¹ and is a potential concern, no impact on survival has been shown. This may be due to the high response rate seen with currently available combination chemotherapy. Nonetheless, unnecessary paracentesis should be avoided. In general, if a patient has clinical and radiographic signs of advanced ovarian cancer, a paracentesis for the sole purpose of confirming a cancer diagnosis is not required prior to surgery. A more appropriate indication for paracentesis would be to confirm a cancer diagnosis prior to initiating neoadjuvant chemotherapy in a patient medically unfit to tolerate surgery. In this setting, definitive surgery would be delayed until several courses of cytotoxic chemotherapy had been given.

On the whole, the most common reason to perform a therapeutic paracentesis is to remove symptomatic ascites. This will relieve dyspnea, increase total lung capacity and preload, and diminish nausea, vomiting, and abdominal pain. Occasionally, large-volume ascites may interfere with respiratory function to such an extent that preoperative paracentesis is required to allow for the safe induction of general anesthesia. Complications associated with the procedure are relatively uncommon and mainly consist of injury to the bowel or bladder, inadvertent puncture of blood

vessels (most seriously the inferior epigastric vessels), or the introduction of infection. If a large volume of ascites is removed, hemodynamic parameters should be closely monitored. Usually, large-volume paracentesis is well tolerated in patients without significant pre-existing cardiac or pulmonary disease. Intravenous fluids should be given throughout the procedure and colloids can be added for symptomatic management as needed. Rarely does hemodynamic instability result, even when >10 L of ascites are removed.²

Table 21.1 Indications for paracentesis in gynecologic malignancies.

	Diagnostic	Therapeutic
Advantages	Confirm cancer diagnosis	Relief of symptomatic ascites
	Differentiate from benign ascites	Improve cardio-pulmonary function
	Determine general histologic subtype	Reduce intra-abdominal pressure
	Provide symptomatic relief prior to surgery	Alleviate gastrointestinal symptoms
Disadvantages	May cause tumor dissemination to abdominal wall	Ascites will recur without further therapy
	Primary site of disease usually not identifiable	Large-volume drainage could lead to hemodynamic instability



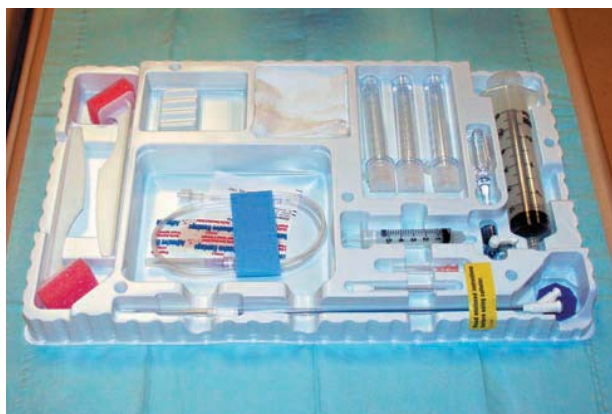

Figure 21.1. Commercial kits.

There are many commercial paracentesis kits available on the market. Most include a tray with all the disposable items needed to perform the procedure, including a local anesthetic, small and large needles, syringes, sterile tubing, and a paracentesis catheter. Usually, sterile gloves, Betadine (povidone-iodine) or another antiseptic solution, and collection bottles must be obtained from hospital supplies. Nowadays, most kits are also prepared latex-free, due to the rising number of patients who report latex allergies. The kit shown here is manufactured by Allegiance Healthcare (McGaw Park, IL). It is also possible to perform the procedure by using readily available hospital supplies, such as a long intravenous angiocatheter, sterile intravenous or other tubing, and an appropriate collection device. While this may offer cost savings, the convenience, completeness, and efficiency of prepackaged kits should be a consideration for a busy gynecologic oncology service. Separate paracentesis needles are also available.



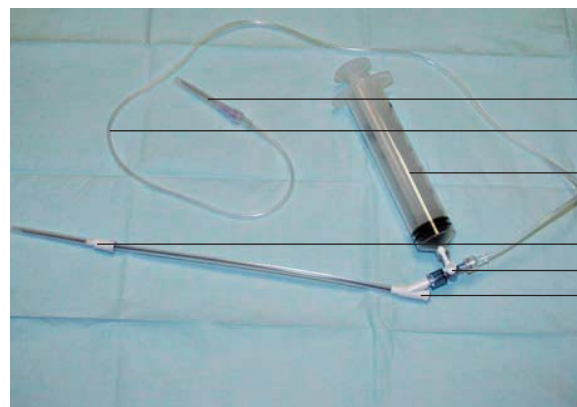

- 1 – Needle to puncture collection container
- 2 – Drainage tubing
- 3 – Aspiration syringe
- 4 – Paracentesis needle
- 5 – Three-way stopcock
- 6 – Paracentesis catheter sheath

Figure 21.2. Assembly.

When properly assembled, the paracentesis catheter attached to sterile tubing provides a sealed system for ascites removal. The tip of the 14-gauge, 5-cm long paracentesis needle is fixed to an 18-cm catheter that has a hub to attach a three-way stopcock, also supplied. An aspiration syringe can be placed onto the stopcock to regulate flow during the procedure and to obtain samples for laboratory analyses. The distal end of the stopcock is connected to a drainage tube with a needle that can be used to puncture sterile collection bottles.



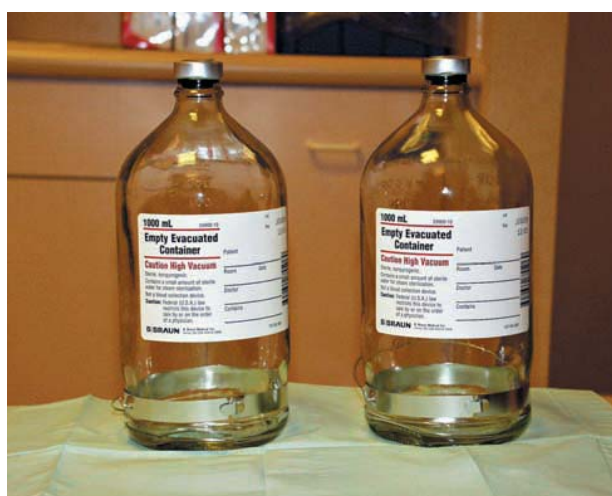

Figure 21.3. Collection bottles.

Ascites can be collected in a number of various collection bags that act by gravity drainage. In this manner the drainage catheter is attached to the collection bag for a period of time (often overnight) and securely affixed to the patient. Shown here are empty glass collection containers with a high-pressure vacuum capable of removing 1 L of fluid in approximately 5 minutes. In this manner, even large-volume ascites can be removed in a relatively short period of time, obviating the need to leave an indwelling catheter in place. The lid of the sterile bottle has a tear-away metal covering through which a large-bore needle can easily be passed. This particular bottle is manufactured by B. Braun Medical, Inc. (Irvine, CA). Bottles come in a variety of volumes.



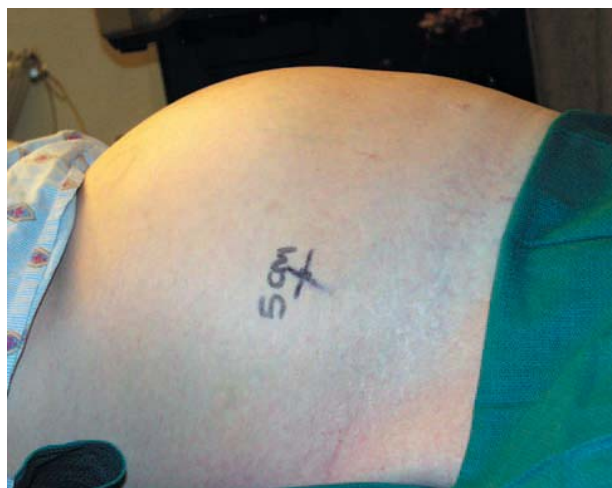

Figure 21.4. Site selection.

In choosing the optimal site to perform the paracentesis, the operator should attempt to minimize the risk of encountering blood vessels, intestines, or tumor. Choosing a site in the lateral quarter of the abdomen should minimize the risk of puncturing the inferior epigastric vessels. Many patients with large tumor burdens will have venous networks in the dermis that can be readily seen and avoided. Typically, when large-volume ascites is present, the bowels will not interfere with site selection in either of the lower quadrants. Tumor location can be assessed by palpating the abdomen or by reviewing a recent computed tomography (CT) scan. Most patients who are candidates for this procedure will usually have undergone a recent imaging study as part of their clinical care that can be used for reference. If site selection based upon physical examination appears difficult and no recent imaging studies are available, a limited abdominal ultrasound can be performed to determine the best location for the procedure. An ultrasound can determine the area of clear passage into the fluid pocket, as well as pocket depth. While many patients have markedly distended abdomens due to ascites, ultrasound can be particularly useful in the morbidly obese patient in whom it may be difficult to distinguish tumor and adipose tissue from fluid. In general, ultrasound marking is not necessary except in the most difficult cases or when an unguided attempt has failed. The patient shown here has been marked by ultrasound, and a depth of 5 cm to the fluid pocket is clearly noted.



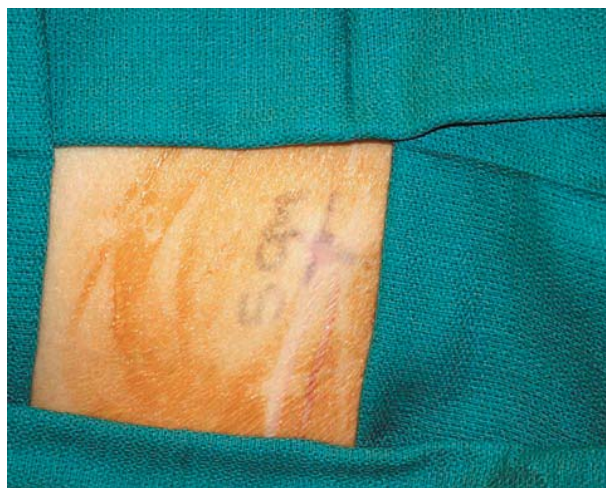

Figure 21.5. Preparation.

After determining the best site for the procedure, the abdomen is prepped and draped in the usual sterile fashion. Draping material is often included in commercially available kits, though sterile towels can be readily found in most hospitals. While the risk of infection associated with the procedure is quite low when performed properly, careful attention to aseptic technique is important.

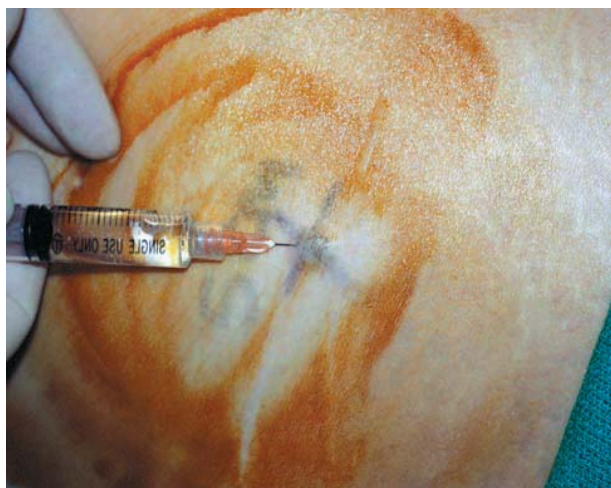

Figure 21.6. Local anesthetic.

One percent local lidocaine without epinephrine is used to anesthetize the skin. This is usually part of the commercially available prepackaged kits. A wheal is created with a short 1.6-cm 25-gauge needle at the site of intended puncture. Several minutes are allowed for the lidocaine to take effect. The tip of the needle is used to ensure that the skin is adequately numb. Usually, only 1–2 ml of local anesthetic is needed to provide sufficient loss of sensation.



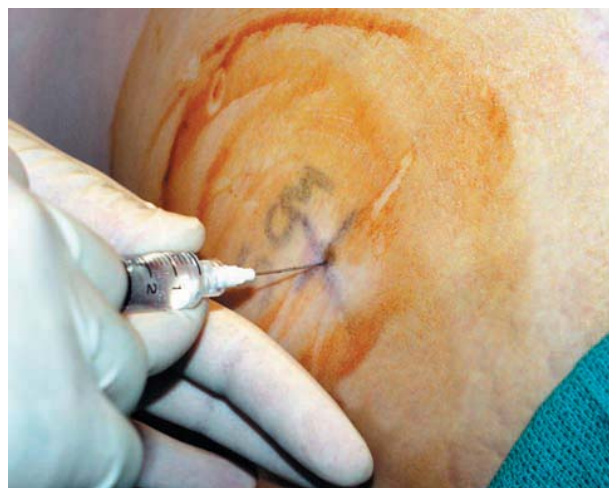

Figure 21.7. Finder needle.

The first needle is then exchanged for a longer 5.1-cm 22-gauge needle to anesthetize the subcutaneous tissue down to and through the peritoneum. This is accomplished by advancing the needle slowly in a direction perpendicular to the abdominal wall while aspirating and injecting 0.5–1 ml of lidocaine every 5–10 mm. If the needle placement is correct, as soon as the peritoneal cavity is entered, ascitic fluid will return into the syringe. This will serve as a mental picture when placing the larger paracentesis needle. Additionally, if blood vessels are encountered, it will be noted by the discoloration of the remaining lidocaine. Pressure can then be applied and a decision made whether or not to attempt the procedure at a different location. The two most sensitive parts of the procedure for the patient are numbing the skin and puncturing the peritoneum. It is a good idea to give a little extra local anesthetic around the time when the peritoneum is likely to be traversed.



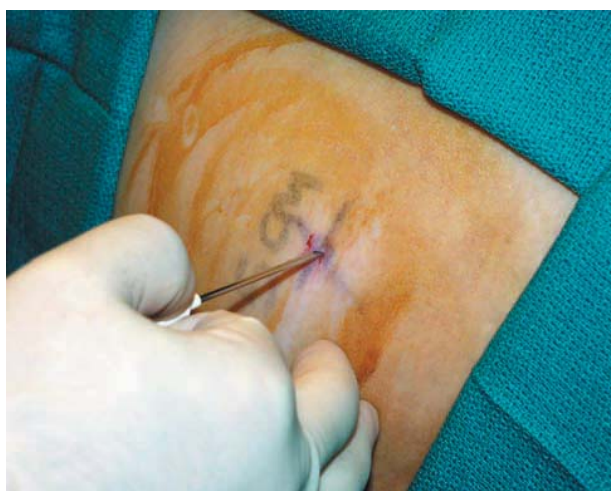

Figure 21.8. Paracentesis needle.

The paracentesis needle is inserted perpendicular to the abdominal wall. The depth of insertion should be slightly more than was required to obtain ascites with the finder needle. It should be placed with slight force, as it is a larger needle (14-gauge) and will meet some resistance when passing through the subcutaneous tissues.

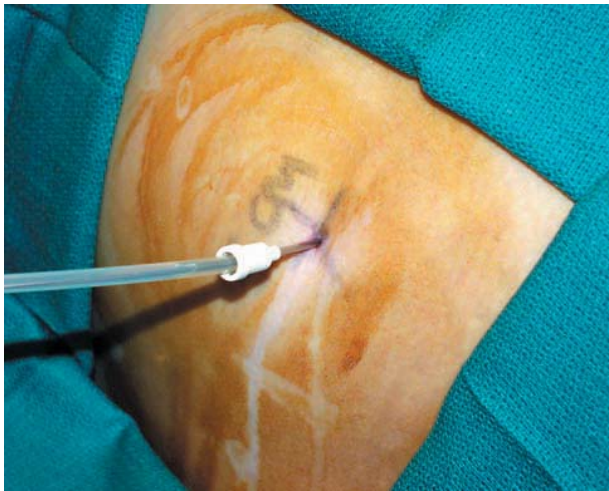

Figure 21.9. Fluid return.

Once the needle is placed at the proper depth, ascites will reflux into the plastic chamber attached to the hub of the needle. This plastic sheath envelops a catheter that will subsequently be exchanged for the needle. The needle is only 5.1-cm long and, for morbidly obese patients, pressure will need to be applied in order to allow the tip to reach into the peritoneum. The paracentesis catheter has previously been attached to a three-way stopcock and sterile tubing. At this point, the needle at the end of the drainage tube (see Fig. 21.2) is inserted into the collection bottle (see Fig. 21.3). A small amount of ascites and the paracentesis catheter can both be seen through the plastic catheter sheath.



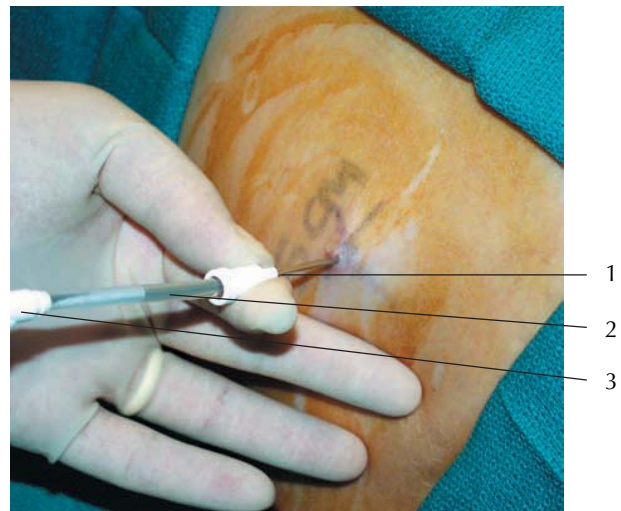

- 1 – Paracentesis needle
- 2 – Paracentesis catheter sheath
- 3 – Hub of paracentesis catheter (see also Fig. 21.2).

Figure 21.10. Catheter exchange.

The catheter is introduced by advancing the plastic sheath while at the same time holding the needle firmly in place. The distal hub of the paracentesis catheter, just proximal to the stopcock, is moved toward the paracentesis needle (see also Fig. 21.2), which will advance the catheter into the peritoneum. During this period, ascites is draining into the collection bottles.



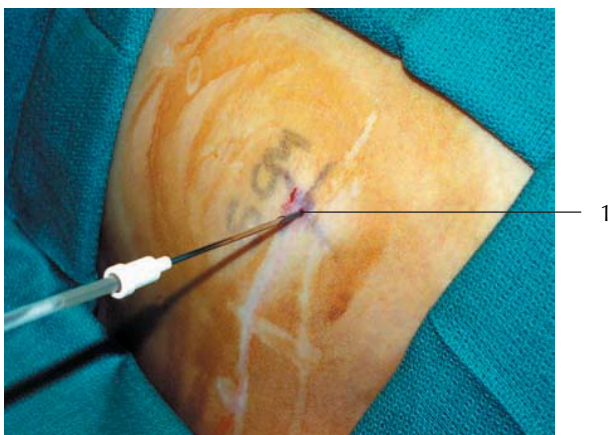

- 1 – Catheter passing through tip of needle

Figure 21.11. Needle removal.

Once the catheter has been advanced, the needle can be withdrawn until it is no longer in the patient. In this figure, the catheter can be seen coming through the tip of the paracentesis needle. It is very important to never withdraw the catheter through the needle, as this can shear the catheter and result in potential loss within the abdomen. If flow should stop while advancing the catheter, slight readjustment will usually result in continued drainage. The catheter, which is on continuous suction from the high-pressure vacuum within the collection bottle, can get lodged against tissues within the abdomen.



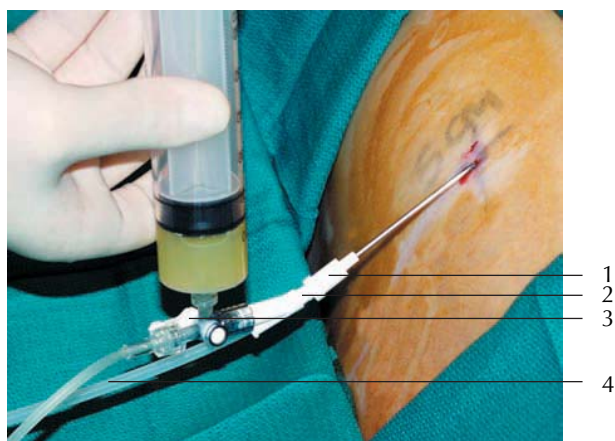

- 1 – Hub of paracentesis needle
- 2 – Catheter hub in opposition with needle hub
- 3 – Valve rotated to stop flow to collection bottles
- 4 – Catheter sheath now empty

Figure 21.12. Aspiration port.

In this figure the stopcock valve has been turned toward the collection bottles in order to stop the flow and open the channel in the direction of a 60-ml syringe. Ascites is aspirated into the syringe, which can then be sent to the laboratory for cytologic, biochemical, or microbiologic analysis, as indicated. The valve can then be returned to the upright position in order to restore flow to the collection bottle. The aspiration syringe can also be used to regulate flow during catheter repositioning if drainage should cease earlier than expected. Also shown in this figure, the catheter has been completely advanced so that the hub of the catheter (white plastic) is in complete opposition with the hub of the paracentesis needle. The plastic sheath protrudes, but no longer contains the catheter within (contrast with Figs 21.2 and 21.9).



Figure 21.13. Ascites.

This patient had 10.5 L of ascites removed. She was given 1 L of intravenous crystalloid and 500 ml of colloid in order to temporarily compensate for potential fluid shifts. Typically, colloid is not required unless an unusually large amount of ascites has been removed or if the patient has cardiovascular disease that may render her particularly sensitive to fluid shifts. In such a case, the ascites should also be removed over a longer period of time. The patient is also requested to remain at bedrest for up to 2 hours if a large volume of ascites is removed. These collection bottles must be disposed of in accordance with local regulations for biohazardous material. Universal precautions, in addition to sterile technique, should be observed throughout this and other surgical procedures.



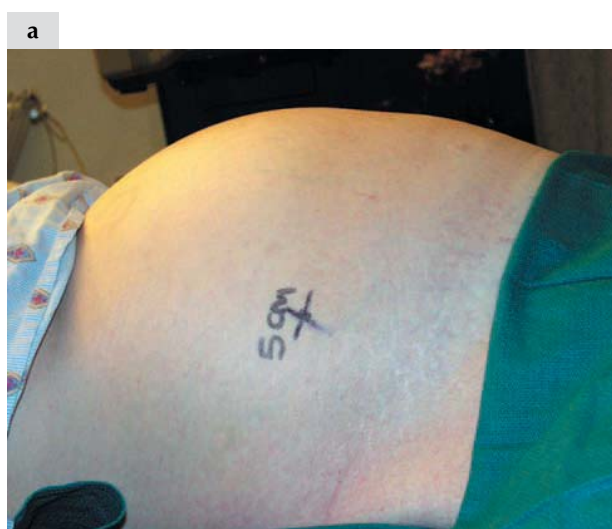

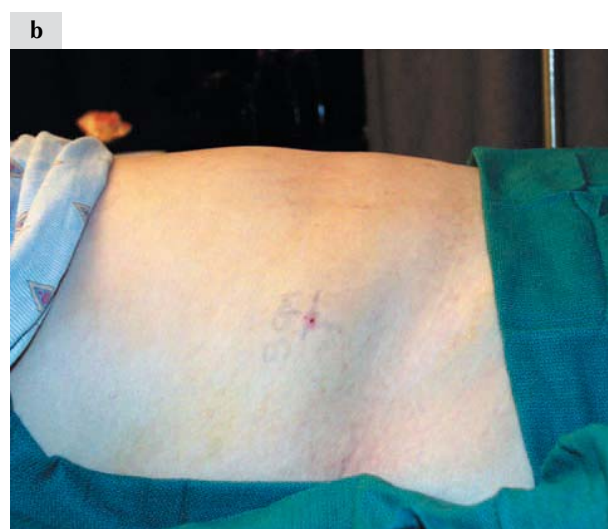

Figure 21.14. Abdominal change.

(a) The patient's abdomen is markedly distended with ascites prior to the procedure. (b) After removing a large volume of ascites, the abdomen is significantly less protuberant and the patient experienced immediate relief of her symptoms. This patient's ascites reaccumulated approximately 3 weeks later, and she underwent a subsequent paracentesis.

References

1. Kruitwagen RF, Swinkels BM, Keyser KG et al. Incidence and effect on survival of abdominal wall metastases at trocar or puncture sites following laparoscopy or paracentesis in women with ovarian cancer. *Gynecol Oncol* 1996;60:233–7.
2. Gotlieb WH, Feldman B, Feldman-Moran O et al. Intraperitoneal pressures and clinical parameters of total paracentesis for palliation of symptomatic ascites in ovarian cancer. *Gynecol Oncol* 1998;71:381–5.

22 Percutaneous endoscopic gastrostomy tube placement

Mark Schattner and Moshe Shike

In patients with advanced gynecologic malignancies, bowel obstruction is a cause of significant morbidity and mortality. Often, there is complete intestinal obstruction involving multiple segments of bowel, making surgical correction difficult or impossible. Palliation of nausea, vomiting, and abdominal pain in inoperable patients requires gastric decompression. A modification of the percutaneous endoscopic gastrostomy (PEG) tube can safely provide effective drainage of gastrointestinal contents.

The PEG tube was first described as a means to gain access to the gastrointestinal tract for enteral nutrition support. Modification of this technique by using larger (28 French [F]) tubes, with a longer intragastric segment and additional drainage ports, allows effective drainage of gastric contents and palliation of obstructive symptoms. Placement of the tube requires 15–30 minutes and can be done under monitored sedation. This chapter describes the ‘pull’ technique for PEG placement. In this method, a trocar is placed through the skin and into the stomach. A thread is then passed into the stomach and grasped by the endoscopist. This thread is then pulled out of the patient’s mouth where it is connected to the PEG tube. The PEG tube can then be pulled into position in the stomach.

A review¹ reported success rates of gastrostomy tube placement of 83–100% in patients with inoperable bowel obstruction. Post-procedure survival in this series ranged from 2 to 600 days. After PEG placement, 88% of patients are able to drink and eat soft foods, which are then drained through the PEG.² Care of the PEG is easy and requires only flushing of the tube, care of the ostomy site, and emptying of the drainage bag.

PEG placement is a safe procedure, with a mortality rate of 1% and a major complication rate of 3%.³ Major complications include peritonitis due to inadvertent tube removal prior to maturation of the fistulous tract or hemorrhage. Traversing a tumor, the colon, or even the liver by PEG tubes being placed for drainage has not resulted in clinically significant difficulties.^{4,5}

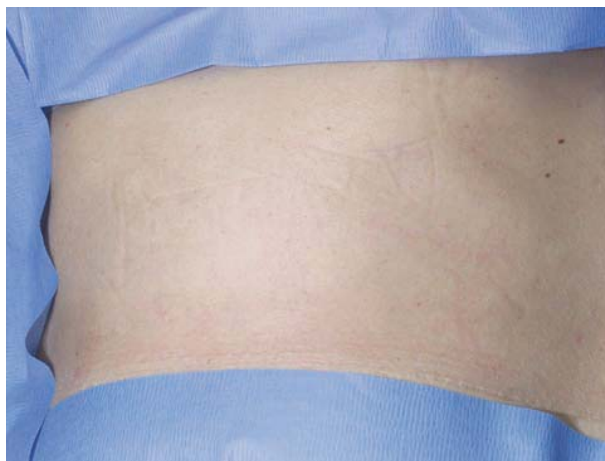

Figure 22.1. Preparing the abdomen.

Ascites is not a contraindication to percutaneous endoscopic gastrostomy placement; however, it may make transillumination from the stomach more difficult and therefore as much ascites as possible should be removed. The abdomen is then cleaned in the usual sterile fashion, after which the Betadine (povidone-iodine) solution is removed with an alcohol wash to facilitate transillumination.



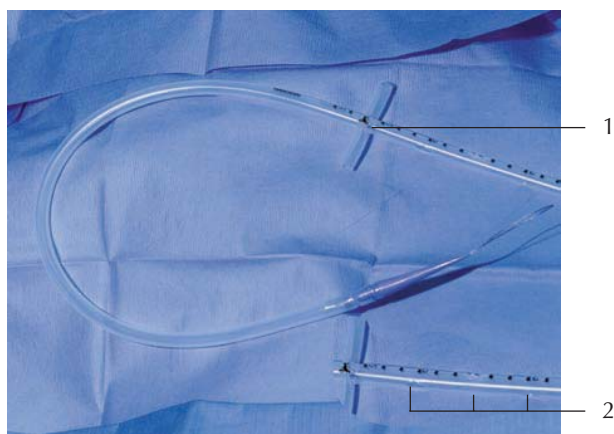

- 1 – Nonabsorbable suture fused to attach crossbar
2 – Side holes cut in intragastric portion of tube

Figure 22.2. Performing the endoscopy.

Endoscopy is performed using a standard upper endoscope. Monitored sedation is typically administered; however, the procedure can also be done with topical anesthesia to the hypopharynx and local anesthesia to the abdominal wall if the patient is unable to tolerate monitored sedation. When the endoscope is in the stomach, the stomach should be fully insufflated with air to help move the liver, spleen, and colon away from the tube site.



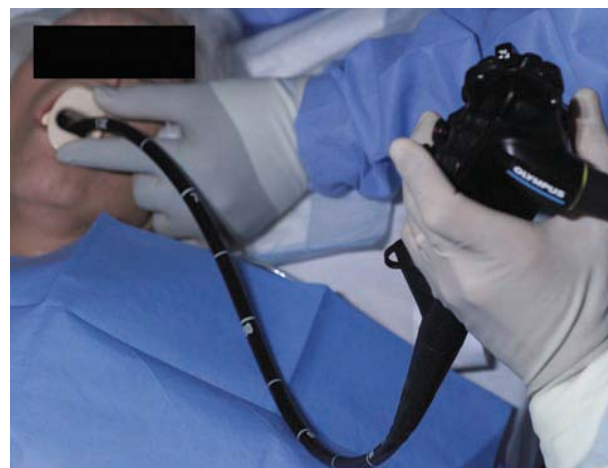

Figure 22.3. Modifying the tube.

To allow for better drainage and less clogging, the standard 28F percutaneous endoscopic gastrostomy tube is modified to create a longer intragastric portion and additional drainage ports. The factory-supplied internal bumper is removed and replaced with a 4-cm crossbar that is positioned to allow 10 cm of the tube to remain within the stomach. The crossbar is attached to the tube using non-absorbable suture, and three to four side holes are then cut into the intragastric portion of the tube.

- 1 – Non-absorbable suture used to attach crossbar
2 – Side holes cut in intragastric portion of tube



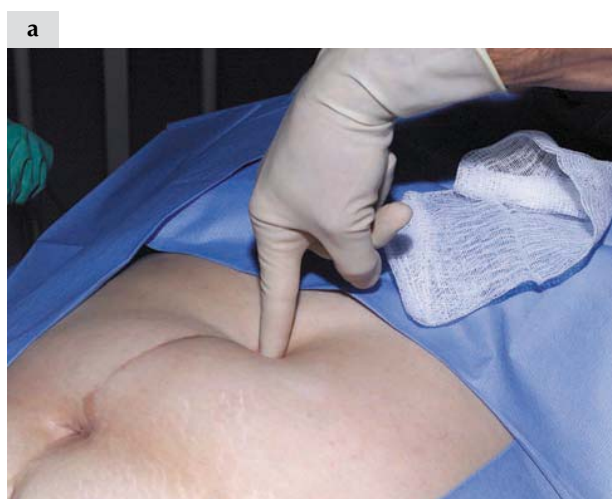

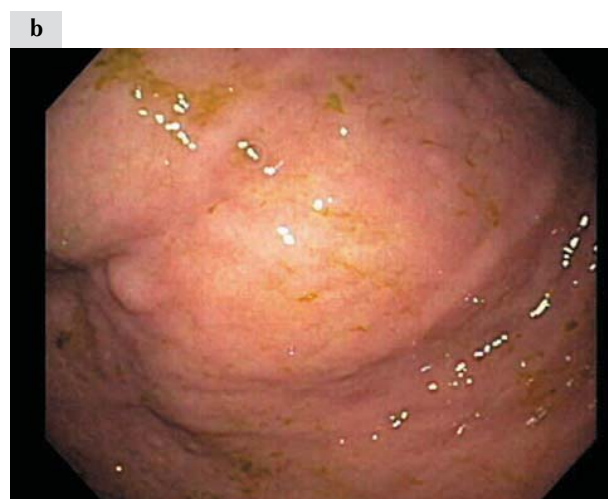

Figure 22.4. Localizing the site for tube placement.

The site for tube placement is determined by finding a discrete point on the skin (a) that has been transilluminated by the endoscope while the scope is in the distal body of the stomach (b). This area **must** correlate with an area of endoscopically visible indentation when pressure is applied to the site with a finger.



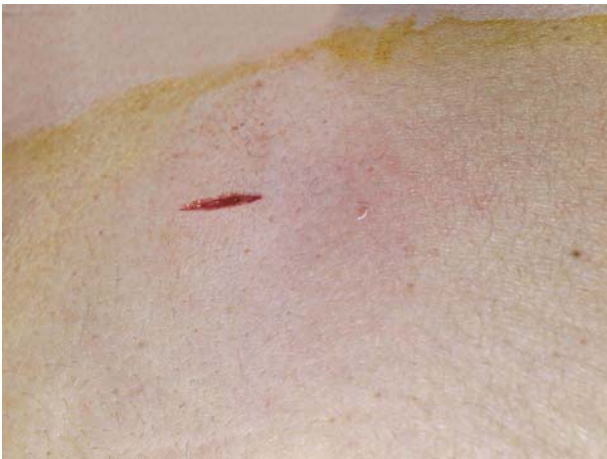

Figure 22.5. Making the incision.

One percent Xylocaine (lidocaine) is injected at the skin site identified by transillumination and compression above; then a 1-cm incision is made.



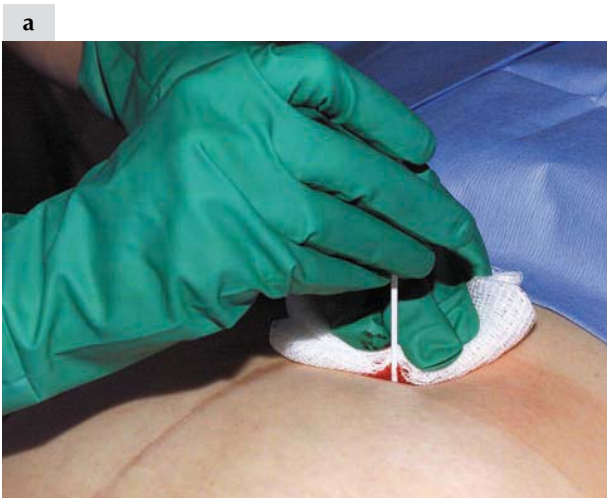

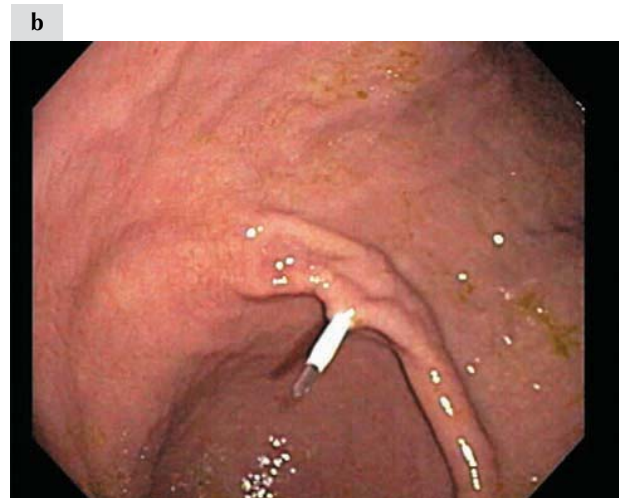

Figure 22.6. Passing the trocar.

(a) A 16-gauge trocar is passed through the incision and into the stomach. This must be done with a quick motion in order to pierce all the tissue layers without pushing the stomach out of the way. (b) It is important for the endoscopist to ensure that the stomach is fully insufflated as the trocar is passed, and that the endoscope is positioned in such a way that the entry of the trocar into the stomach can be directly visualized.

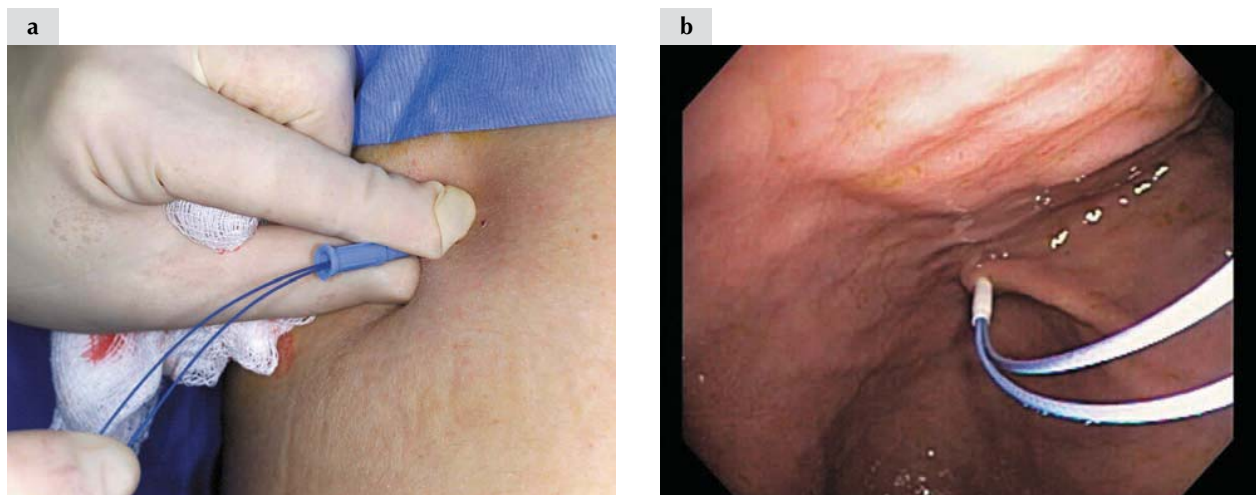

Figure 22.7. Passing the thread.

A thread is passed through the trocar from the skin (a) into the stomach (b).

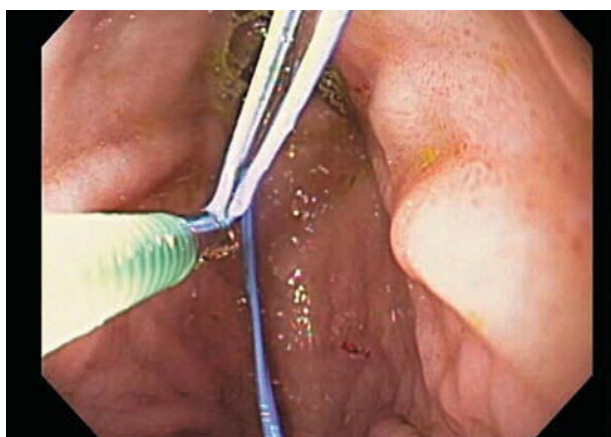

Figure 22.8. Grasping the thread.

The endoscopist grasps the thread in the stomach with standard endoscopic biopsy forceps.

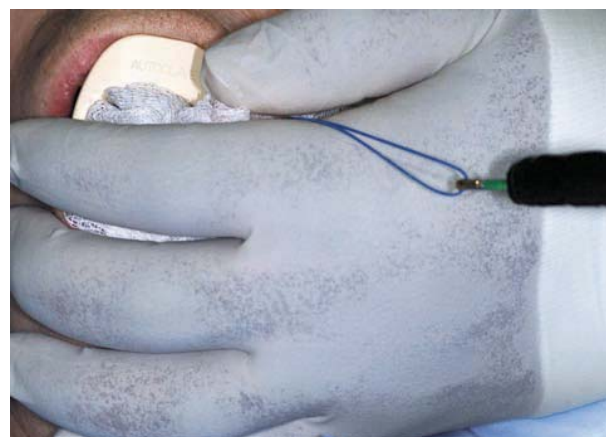

Figure 22.9. Retrieving the thread.

While maintaining a firm grip on the thread, the endoscope is withdrawn out of the patient. As the thread exits the patient's mouth, an assistant grabs it.



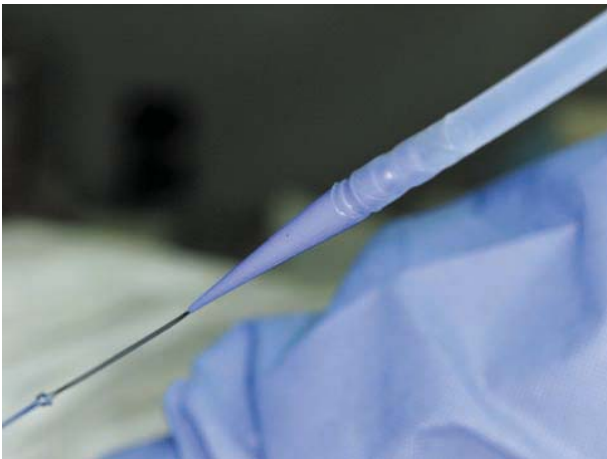

Figure 22.10. Attaching the PEG tube.

The wire loop at the tapered end of the PEG tube is connected to the loop of thread that was pulled out of the patient's mouth.

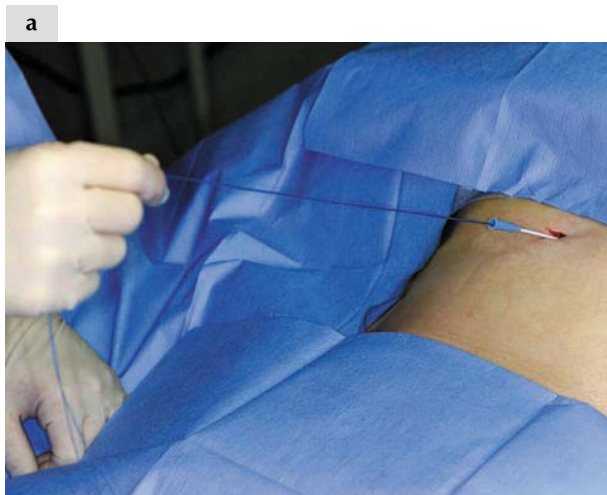

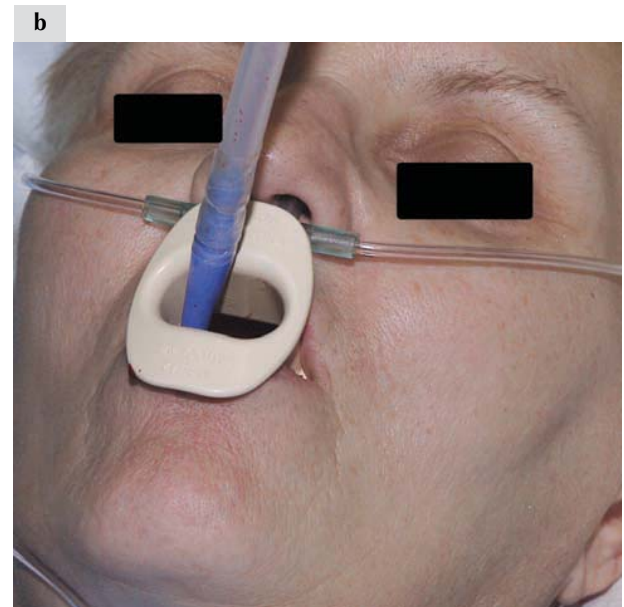

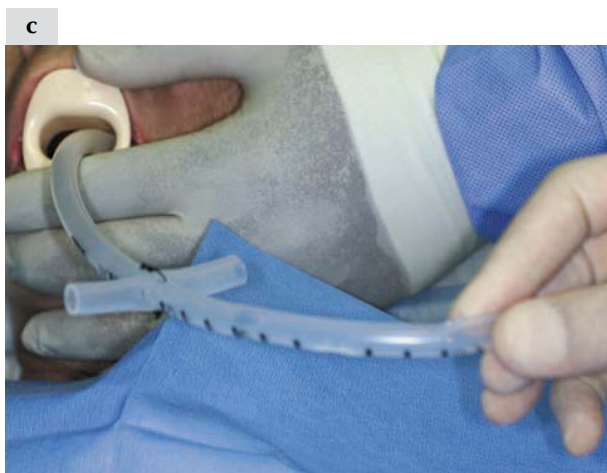

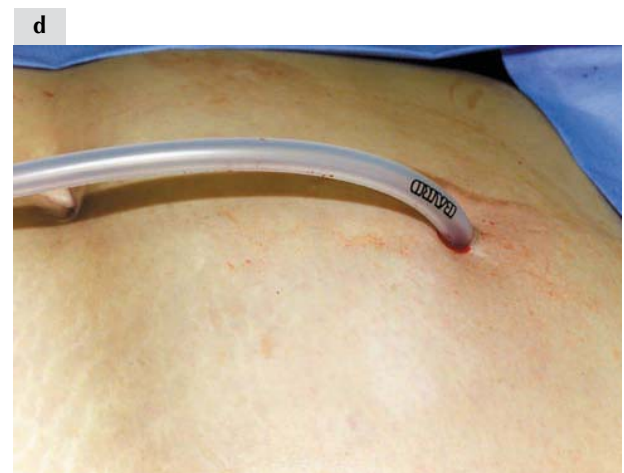

Figure 22.11. Pulling the PEG tube into place.

Using steady, gentle pressure, the free end of the thread is pulled (a); this pulls the PEG tube into the patient's mouth (b), down the esophagus (c), and into place in the stomach (d).



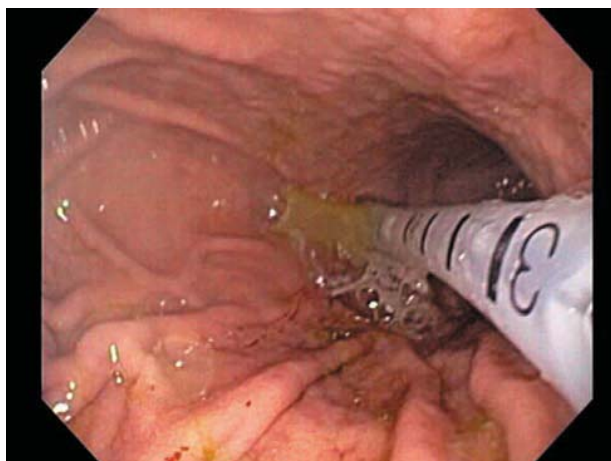

Figure 22.12. Confirming placement.

A repeat endoscopy is performed to confirm the position of the tube and the internal bumper.

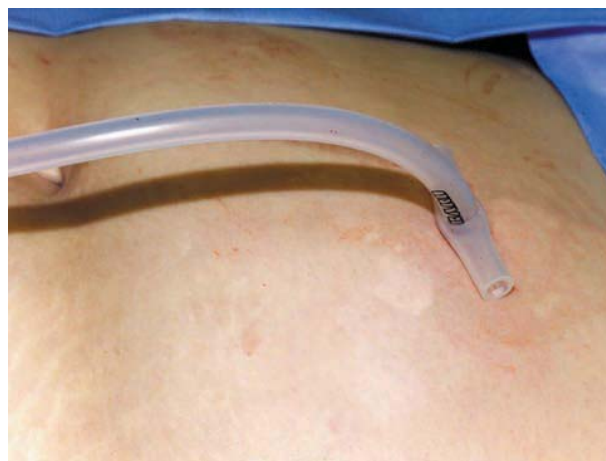

Figure 22.13. Applying the external bumper.

An external bumper is passed over the tapered end of the PEG tube and into position against the skin wall. The bumper should be left 0.5–1.0 cm above the skin to avoid placing excessive pressure on the mucosa under the internal bumper. If the external bumper is pulled tightly against the skin, it will cause the internal bumper to erode through the gastric wall and cause a 'buried-bumper syndrome'. The tapered end of the PEG tube should now be cut off and that end attached to a drainage bag. The patient can now drink and eat soft foods, which will be drained out of the tube.

References

1. Campagnutta E, Cannizzaro R. Percutaneous endoscopic gastrostomy (PEG) in palliative treatment of non-operable intestinal obstruction due to gynecologic cancer: a review. *Eur J Gynaecol Oncol* 2000;21:397–402.
2. Herman LL, Hoskins WJ, Shike M. Percutaneous endoscopic gastrostomy for decompression of the stomach and small bowel. *Gastrointest Endosc* 1992;38:314–18.
3. Ponsky J, Dunkin B. Percutaneous endoscopic gastrostomy. In: Yamada T, Alpers DH, Laine L et al (eds). *Textbook of gastroenterology*, 3rd edn. New York: Lippincott, Williams & Wilkins, 1999:2825–33.
4. Stellato TA, Gauderer MW. Percutaneous endoscopic gastrostomy for gastrointestinal decompression. *Ann Surg* 1987;205:119–22.
5. Picus D, Marx MV, Weyman PJ. Chronic intestinal obstruction: value of percutaneous gastrostomy tube placement. *AJR Am J Roentgenol* 1988;150: 295–7.

23 Central venous catheter placement

Michelle Montemarano and Douglas A Levine

Central venous catheter placement plays an important role in the diagnosis, management, and treatment of the patient with a gynecologic malignancy. Central venous catheter monitoring is frequently employed in the perioperative setting. Indications for central venous catheter placement include pressure monitoring, infusion of large-volume or hypertonic solutions, inaccessible peripheral veins, or hemodialysis. Central venous catheters are placed in the superior vena cava, inferior vena cava, or one of their major branches. The subclavian, internal jugular, and external jugular veins are frequently employed when access to the central venous circulation is required, or when peripheral sites are unavailable.

The risks associated with central venous access include pneumothorax, puncture of arteries or lymphatics, air embolus, infection, or thrombus formation. The subclavian and internal jugular veins lie close to the carotid and subclavian arteries, the apical lung, nerves, and other key structures. These structures must be recognized as one is accessing the central venous system. The most commonly recognized risk, pneumothorax, is apparent when air, instead of blood, is aspirated during location of the vessel. For this reason, all patients undergo a post-procedure chest radiograph to rule out pneumothorax and evaluate line placement. While advantages and disadvantages of the various approaches to central venous access exist, the clinician should choose the technique based on clinical considerations and familiarity with the approach (see Table 23.1). Some patients may have had prior head and neck surgery, or venous thrombi, making certain

approaches less desirable. Relative contraindications to central venous catheter placement include marked coagulopathy, patient refusal, and bacteremia. Of note, in coagulopathic states, femoral vein cannulization can result in fewer bleeding complications.

The figures in this chapter illustrate the technique of central venous catheterization via the left internal jugular (IJ) vein. The IJ approach is common because of its well-defined landmarks. The three common approaches for cannulation of the IJ vein are posterior, central, and anterior. Here, the left IJ vein via the central approach (between the two heads of the sternocleidomastoid muscle belly) is depicted, but the figures are applicable to all central venous access approaches. The IJ runs medial to the sternocleidomastoid (SCM) muscle in its upper part, posterior to it in the triangle between the two inferior heads of the SCM in its middle part, and behind the anterior portion of the clavicular head of the muscle in its lower part, terminating above the medial clavicle where it enters the subclavian vein.

The Seldinger technique is frequently used in the placement of central venous catheters. This technique involves puncturing the vein with a small-bore needle through which a guidewire is introduced into the vein. The needle is then withdrawn and a catheter is introduced over the guidewire, which is subsequently removed. Most commercially available central venous access trays provide all of the equipment necessary to place a central venous catheter, including needles, guidewires, and dilators (Figure 23.1).

Table 23.1 Advantages and disadvantages to various central access approaches.

Approach	Advantage	Disadvantage
Right internal jugular vein	Well-defined landmarks Dome of right lung and pleura lower on the right than on the left Relatively straight line to SVC	Patient discomfort due to fixation of line in mobile portion of neck
Left internal jugular vein	Well-defined landmarks	Patient discomfort Greater potential to injure the left brachiocephalic vein, SVC, or thoracic duct
Right subclavian vein	Patient comfort due to line location outside of mobile areas of body	Higher risk of pleural puncture Sharp vessel curvature at junction of right subclavian vein and brachiocephalic vein, making improper line placement more likely
Left subclavian vein	Patient comfort Lowest risk of infection Lack of sharp vessel curvature; greater likelihood of correct catheter-tip location	Higher risk of pleural puncture

SVC, Superior vena cava.

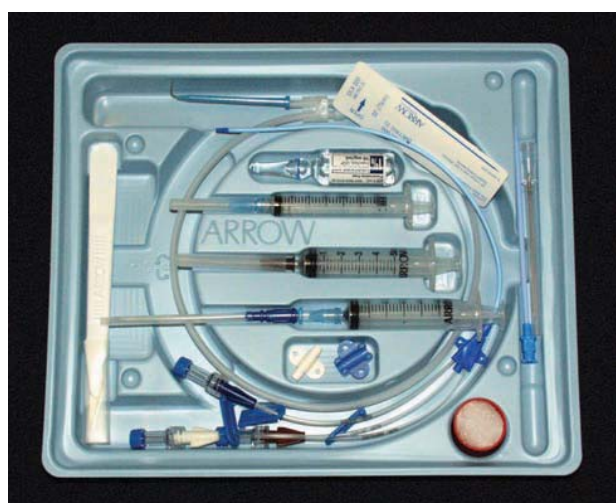

**Figure 23.1. Commercially available central venous catheter kit.**

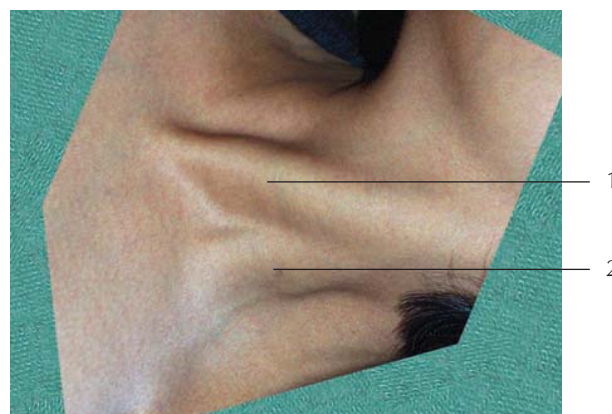

1 – Sternal head of the sternocleidomastoid muscle
2 – Clavicular head of the sternocleidomastoid muscle

Figure 23.2. Positioning the patient.

The patient is supine in the Trendelenburg position, at an angle of at least 15° to reduce the risk of air embolism. The head is rotated to the contralateral side to allow optimal exposure for venipuncture, but not beyond 45°. The sternal head and clavicular head of the sternocleidomastoid (SCM) muscle are demonstrated. Sterile gown, gloves, and mask should be worn.



Figure 23.3. Prepping the neck.

The area around the puncture site is prepped and draped in the usual sterile manner. If the patient is awake, the skin should be infiltrated with approximately 5 ml of 1% lidocaine, using a 25-gauge needle.



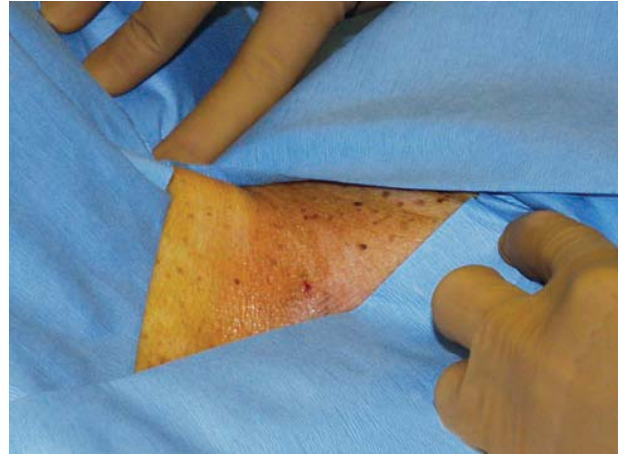

Figure 23.4. Palpation of the suprasternal notch.

The triangle formed by the two heads of the sternocleidomastoid muscle and the clavicle can be found by palpating the suprasternal notch and moving laterally over the sternal head of the muscle. In the conscious patient, it may help to have the patient lift her head up off the bed to visualize the triangle. This can be more difficult in the obese patient.



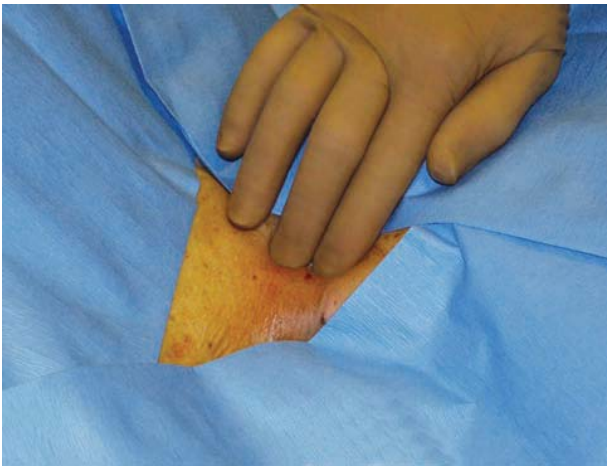

Figure 23.5. Carotid artery.

The carotid pulse can be palpated within the sternocleidomastoid triangle as shown; the internal jugular vein will be found lateral to the artery.

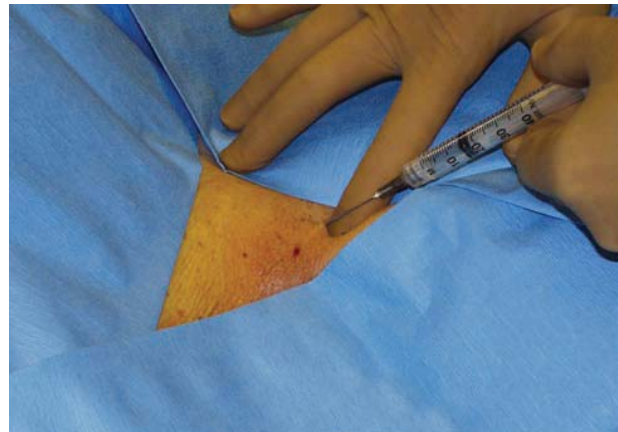

Figure 23.6. Venipuncture.

The needle is directed caudally at an angle of 45° to the frontal plane using negative pressure at all times. The needle is placed laterally and parallel to the carotid artery; it is directed toward the ipsilateral nipple. The vessel is normally entered at a depth of about 2 cm.

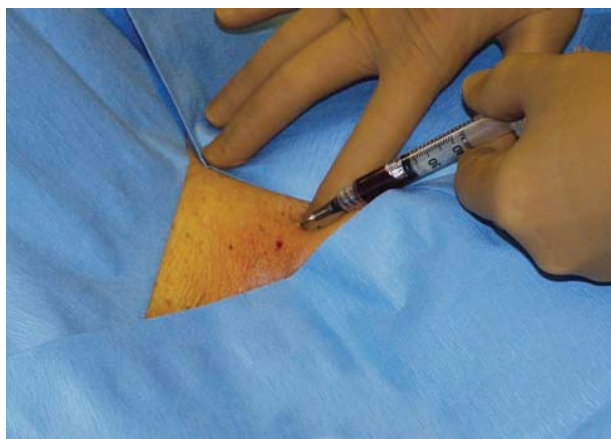

Figure 23.7. Locating the vessel.

Once the lumen of the vessel is penetrated, blood will return; the needle should be advanced a few millimeters to obtain free flow of blood. If bright red blood is noted with rapid and pulsatile filling of the syringe, the carotid artery has most likely been entered. The needle should be removed immediately and pressure applied for at least 10 minutes to ensure hemostasis.

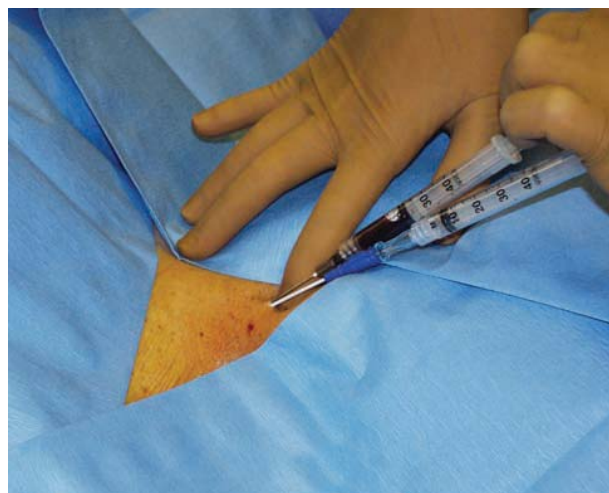

Figure 23.8. Catheter insertion.

Once the vein is located, a 10-ml syringe with an 18-gauge catheter or introducer needle is inserted parallel to the location of the finder needle under negative pressure.

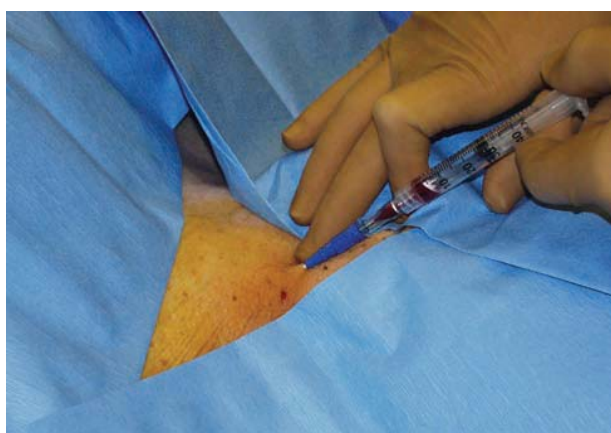

Figure 23.9. Entry of vein.

Once the catheter punctures the vein, return of blood is noted in the syringe. At this point, the syringe and needle are removed from the catheter. The catheter must not be pulled backwards over the needle due to potential shearing of the catheter tip and resultant catheter embolus. The catheter is occluded with a finger to prevent air embolism.



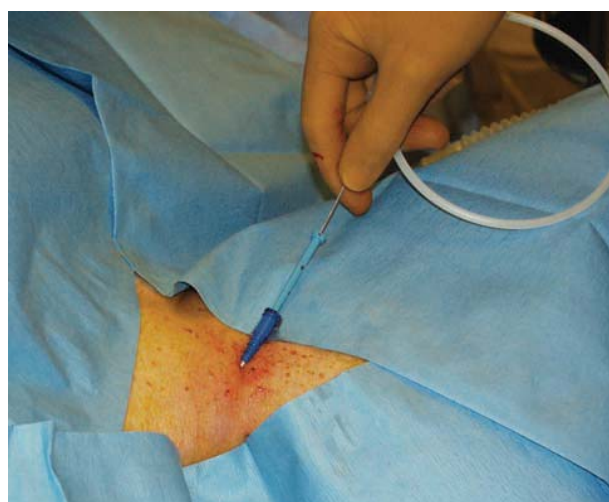

Figure 23.10. Guidewire insertion.

A J-tipped flexible guidewire is advanced through the plastic catheter with the aid of an introducer to straighten the tip. The guidewire should pass freely into the vein; if it does not, the syringe, without the needle, should be reattached to the catheter and blood aspirated to confirm the patency and position of the catheter within the vessel. It is inserted slowly using the introducer to provide stability to the wire as it enters the catheter. The plastic shell provides control of the distal end of the wire. A firm grip on the guidewire must be maintained at all times.

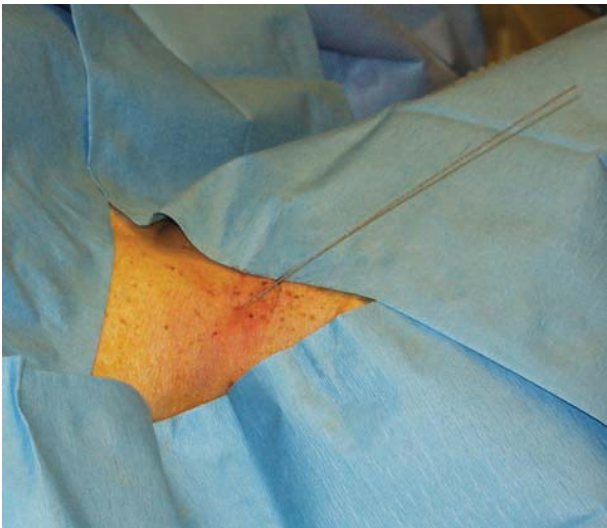

Figure 23.11. Length of guidewire.

The guidewire is usually inserted for most of its length, allowing enough outside of the patient to prevent slippage. If the patient is connected to cardiac monitoring, ventricular ectopy will occur when the right atrium is entered. The catheter is removed from the vessel when the guidewire has been inserted to the appropriate length.



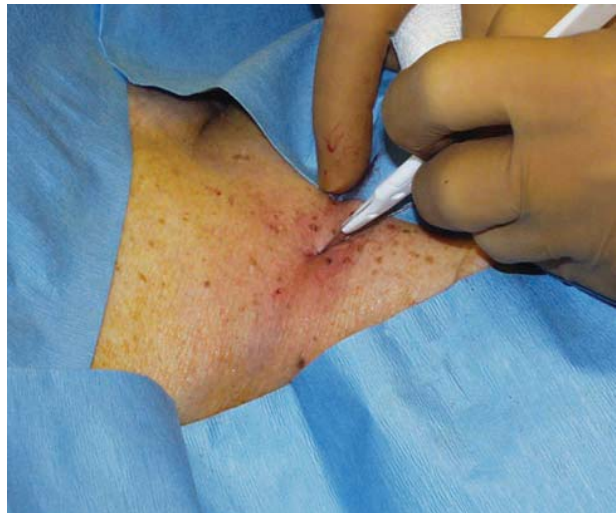

Figure 23.12. Skin incision.

A superficial incision is made in the skin overlying the guidewire with a #11 scalpel blade, to permit access of the catheter through the skin and into the vessel. If the incision is too big, bleeding will occur and the catheter will not be secure.



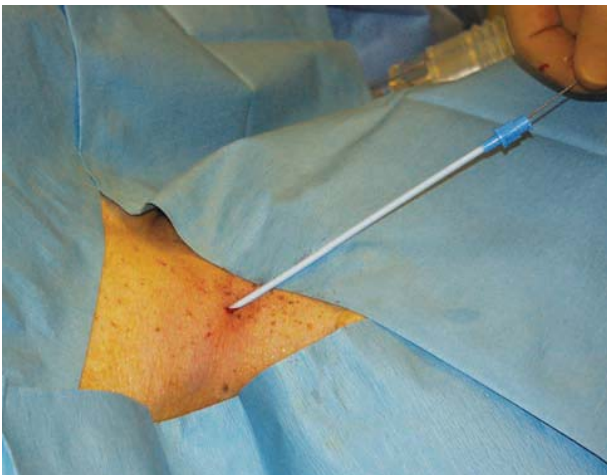

Figure 23.13. Vessel dilator.

A vessel dilator is passed over the wire, through the skin, and into the vessel; this allows the skin and subcutaneous tissues to be dilated for easy passage of the catheter. In addition, the vessel, which can contract around the guidewire, will be dilated to allow unrestricted entry of the catheter. Care is taken not to pull out the guidewire while passing the dilator.

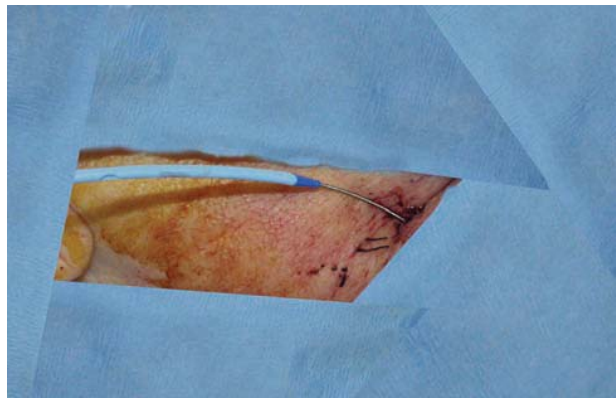

Figure 23.14. Passage of central catheter.

The central venous catheter is passed over the guidewire and advanced into the vein. Large-bore catheters can be passed over the dilator and the wire to provide additional stabilization during catheter placement. The guidewire must be passed through the catheter prior to advancing the catheter into the patient. In this manner, the wire will not be lost in either the patient or the catheter.



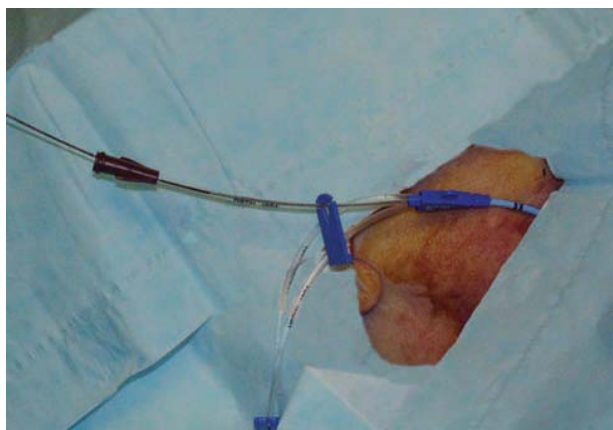

Figure 23.15. Withdrawing the guidewire.

Once the catheter is in place, the guidewire is withdrawn through the largest port; in a standard triple-lumen central venous catheter this is usually the brown port. Blood is aspirated from each port and then each is flushed with approximately 5 ml of normal saline.



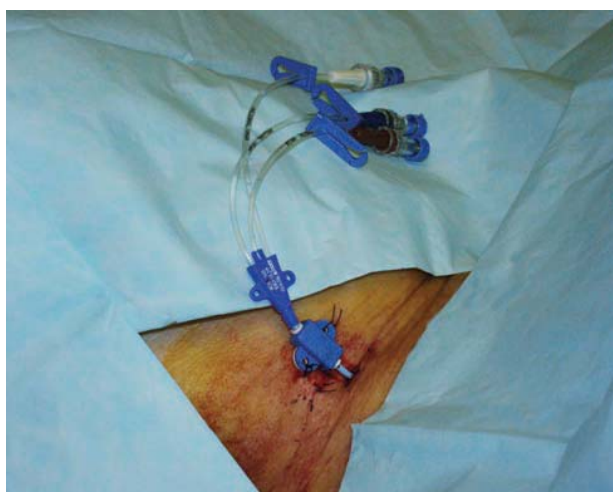

Figure 23.16. Skin sutures.

The catheter is sutured to the skin with a permanent suture and connected to intravenous tubing (suture material is provided in most standard kits). If the patient is awake, 1% lidocaine is infiltrated into the skin prior to placing the sutures. The puncture site is then covered with a dry sterile dressing.



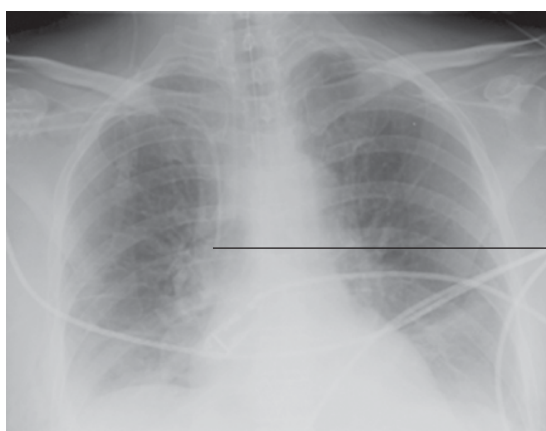

Figure 23.17. Post-procedure radiograph.

A chest radiograph is obtained to verify placement of the catheter tip and to rule out pneumothorax. Ideally, the catheter tip should lie in the superior vena cava or the right atrium at about the level of the fifth thoracic vertebra. Shown here is a central venous catheter with its tip terminating in the distal superior vena cava.

1 – Tip in distal superior vena cava

24 Mediport placement

Anne Covey and George I Getrajdman

Long-term venous access is important in the treatment and management of patients with gynecologic malignancies. There are several central venous access devices to choose from, which are characterized by catheter size, type (implantable versus external), number of lumens, and longevity ('permanent' versus temporary).

In determining the type of catheter to place in a given patient, several factors should be considered, including the intended use of the catheter, frequency of access, physician preferences, and patient lifestyle.

Implantable ports are ideal for long-term, intermittent central venous access. Compared to external tunneled central venous catheters, implantable ports require less maintenance and have a lower rate of infection. Because implantable ports are completely contained under the skin when not accessed, there is no limitation on range of motion or patient lifestyle. This is an important feature for patients who swim, lift weights, or have small children at home (who may pull on external catheters.)

Implantable ports are most often titanium or plastic, both of which are magnetic resonance imaging (MRI)

compatible, and connect to valved or open-ended silicone or polyurethane catheters (Figure 24.1). Routine maintenance requires only that the port be flushed with heparinized saline (normal saline for valved catheters) every 4–6 weeks, and after each use.

Like many medical devices, implantable ports continue to evolve. Power-injectable ports, when accessed with power-injectable Huber needles, can be used for computed tomography (CT) arteriography, including pulmonary arteriography. Ports with an antibiotic or heparin coating of the catheter, which promise to further decrease infection rates, will be available in the near future.

The role of the interventional radiologist in the placement of central venous access has increased dramatically in the past decade. By using ultrasound, fluoroscopy, intravenous contrast, and specialized catheters with guidewires, interventional radiologists are able to negotiate venous occlusions, deal with vascular anomalies, and provide alternative puncture sites not previously accessible. The lower complication rate and almost 100% success rate may fuel the movement of venous access into the angiography suite.

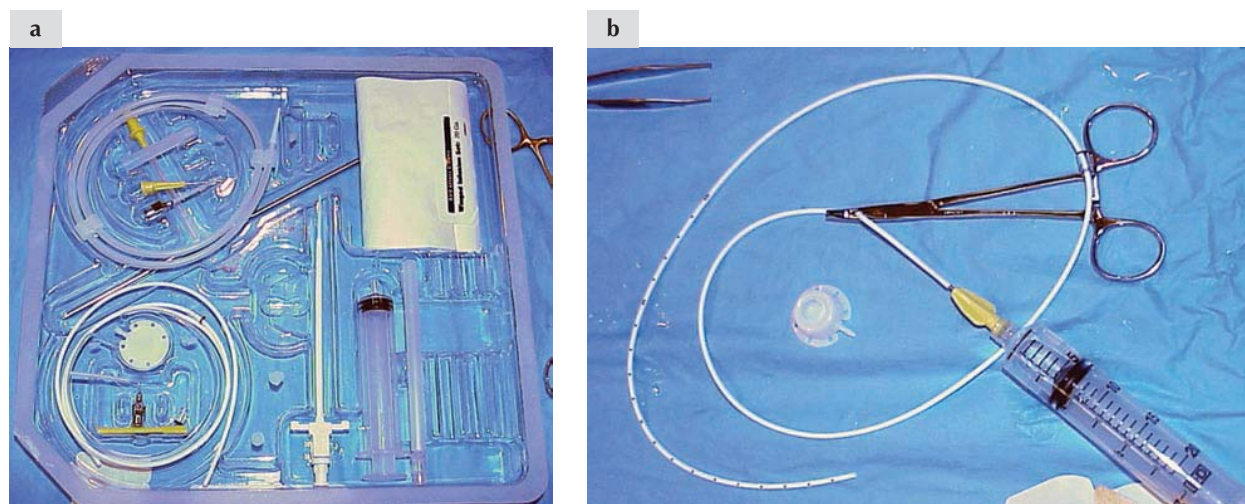

Figure 24.1a, b. Implantable port.



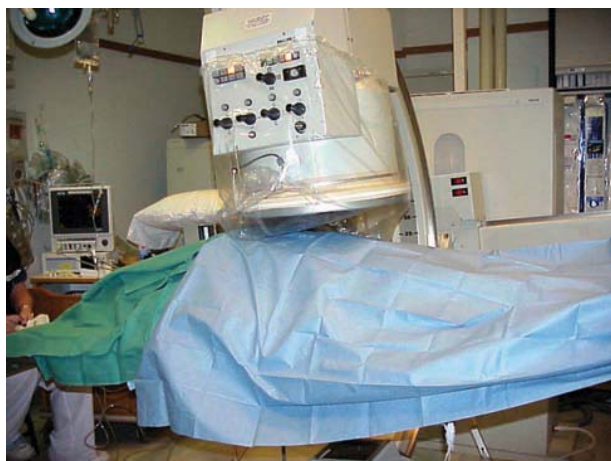

Figure 24.2. Preparation.

Our preferred approach is via the right internal jugular vein, because this eliminates the risk of pneumothorax and subclavian stenosis or thrombosis. The right neck and chest are prepped and draped in usual sterile fashion. A nurse administers conscious sedation that consists of meperidine or fentanyl and midazolam. The patient is placed in the Trendelenburg position to distend the vein and minimize the risk of air embolism. In this figure, the patient's head is to the left.



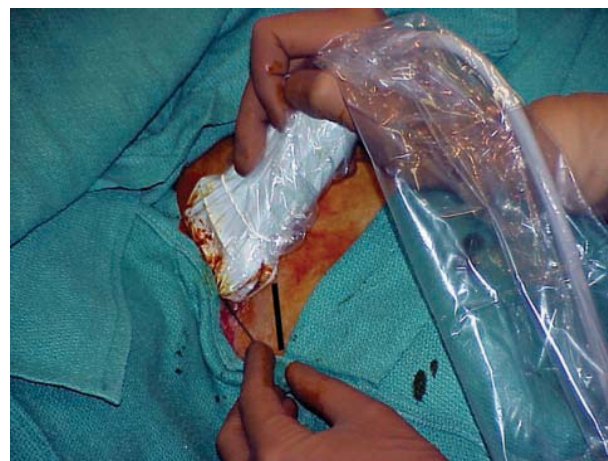

Figure 24.3. Venous puncture.

Using ultrasound for real-time guidance, the internal jugular vein is punctured from a **low posterior** approach. Puncturing just above the clavicle (**low**) and posterior to the posterior belly of the sternocleidomastoid muscle (**posterior**) allows for a transverse needle course parallel to the clavicle, minimizing the risk of pneumothorax and eventually providing for a smooth catheter course. The head of the patient is to the left, and the black line represents the approximate location of the clavicle.

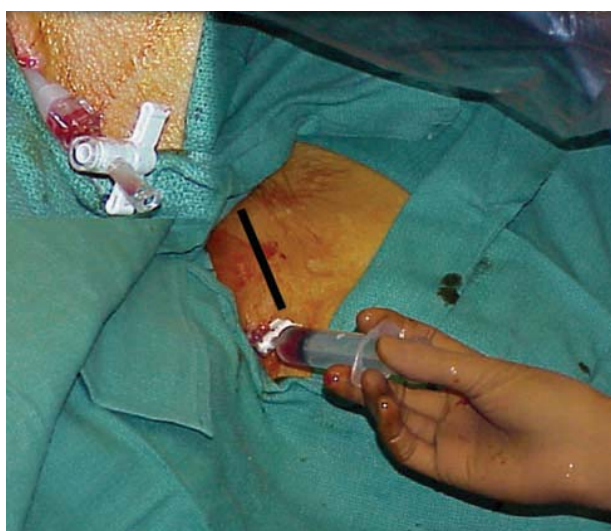

Figure 24.4. Needle exchange.

The needle is then exchanged over a wire for a coaxial dilator. The dilator is flushed and closed with a flow switch (inset) while the port pocket and tunnel are created. The head of the patient is toward the lower left corner of the figure, and the black line represents the approximate location of the clavicle.

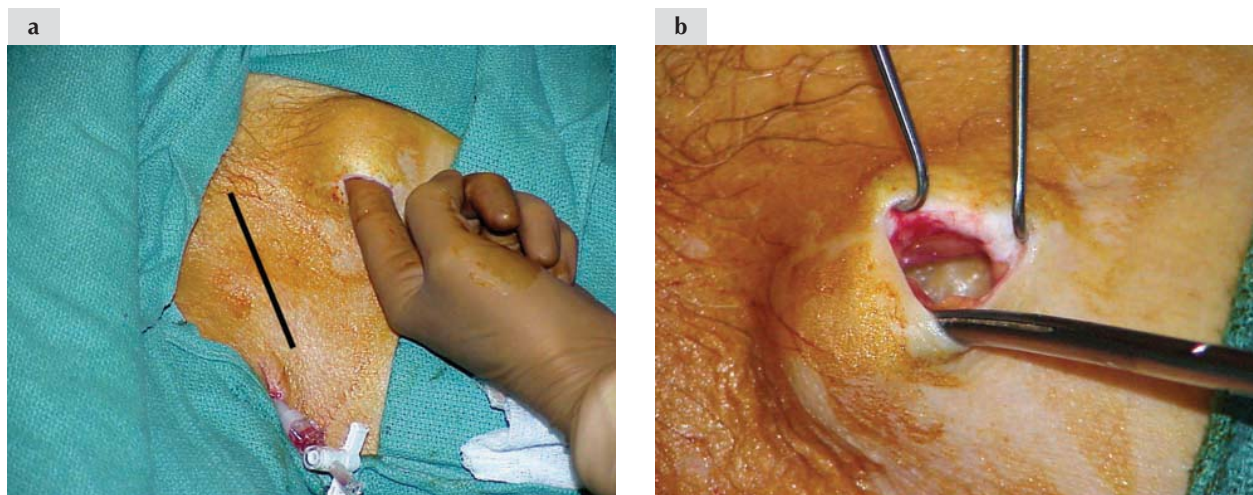

Figure 24.5. Site selection.

Choosing the site of the port pocket is important because it must be both comfortable for the patient and easily accessible. An incision in the subclavicular anterior chest over the ribs is made to fit the port. (a) A pocket is created to fit the port using blunt and sharp dissection. (b) In thin patients, the pocket may be to the fascia, whereas in patients with more subcutaneous tissue, the pocket can be made approximately 5 mm deep so that the port may be easily palpable and accessible in the future. Electrocautery is used occasionally for hemostasis. The head of the patient is toward the lower left corner of the figure, and the black line in (a) represents the approximate location of the clavicle.

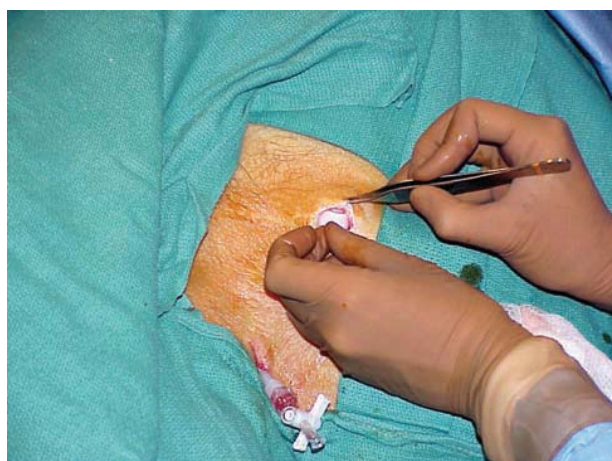

Figure 24.6. Pocket size.

The pocket is flushed with sterile saline and checked to ensure that the selected port fits into the pocket without being directly under the incision. The port is then removed from the pocket and flushed.

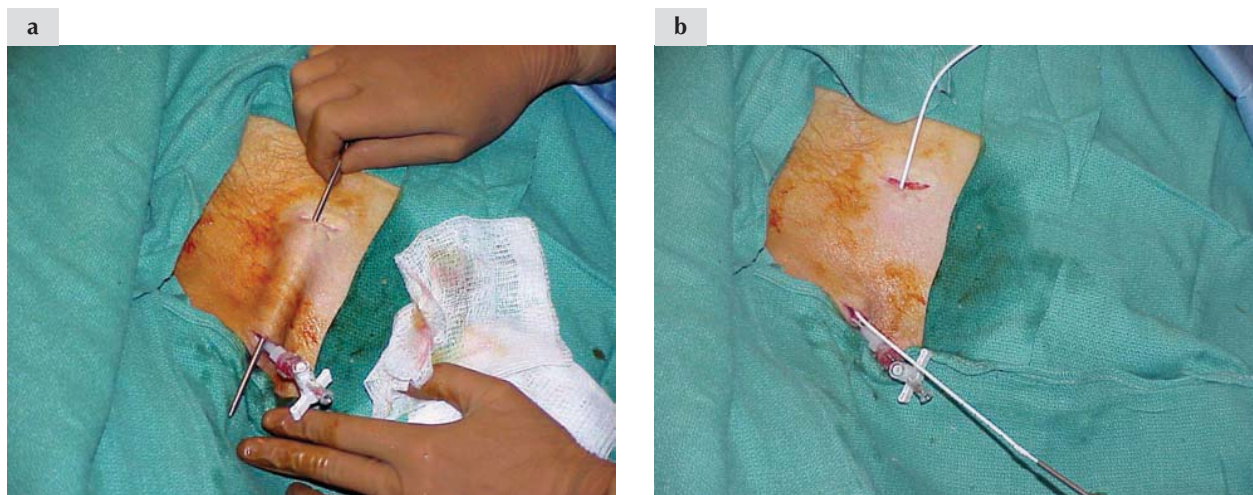

Figure 24.7. Catheter tunneling.

(a) The catheter is tunneled from the pocket to the venipuncture site using a metal or plastic tunneler, and the tip of the catheter is cut. (b) The back end of the catheter is clamped to prevent air embolism after intravenous placement of the front end.

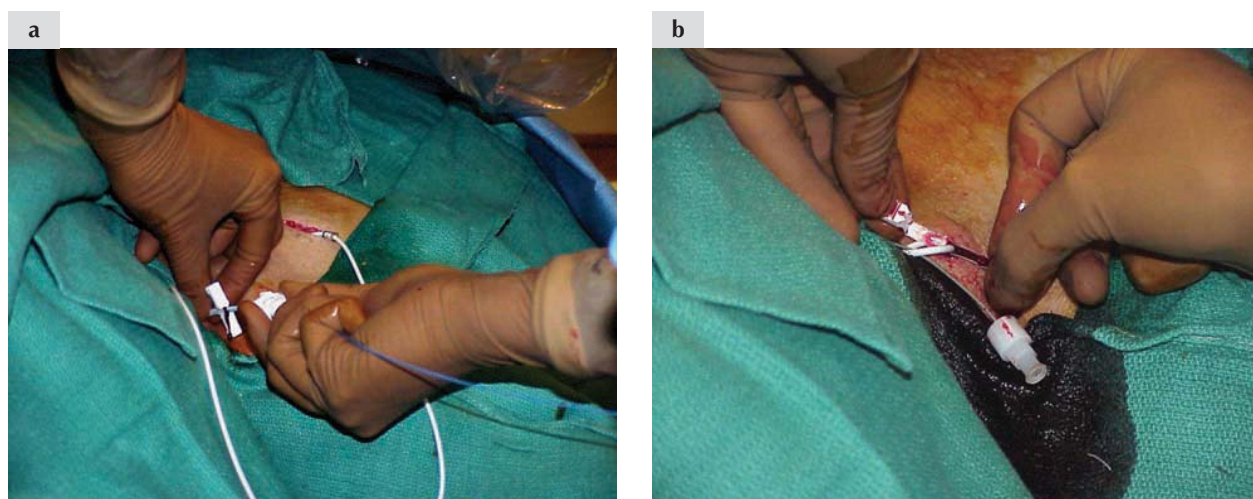

Figure 24.8a,b. Dilator exchange.

At the venipuncture site, the coaxial dilator is exchanged over a stiff wire for an appropriately sized peel-away sheath with the patient in the Trendelenburg position. The dilator and wire are removed, and the catheter is advanced through the sheath until the tip is in the right atrium. This is the ideal position, but the position of the catheter may change by 1–2 cm, depending on patient body habitus. This may be accounted for in the next step.



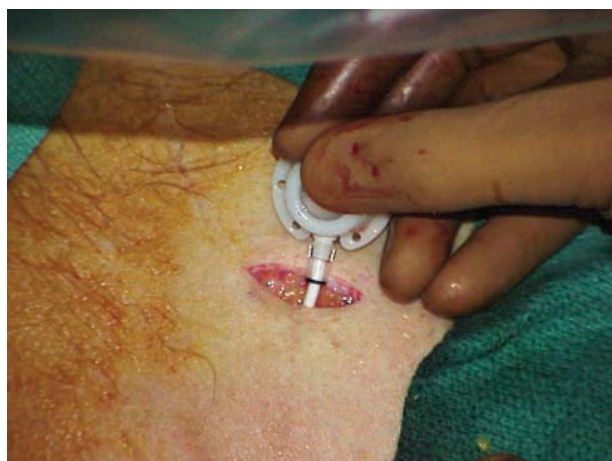

Figure 24.9. Length adjustment.

The back end of the catheter is cut to the desired length and then affixed and locked to the port stem.



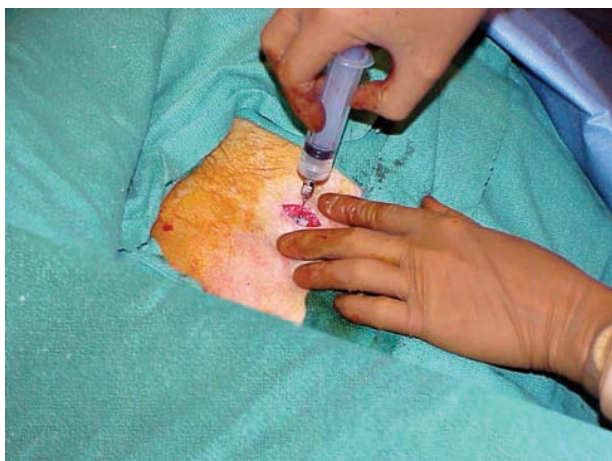

Figure 24.10. Initial flush.

The port is accessed and flushed with sterile saline to check function and to look for any leak at the attachment site.



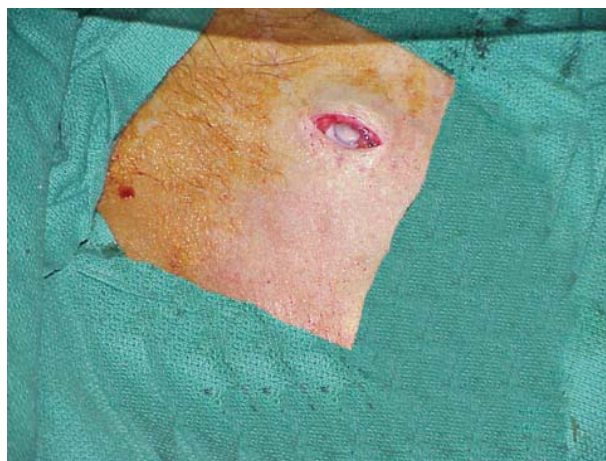

Figure 24.11. Placement into pocket.

The port is placed into the pocket and any slack is pulled from the catheter, providing a gentle course from the port to the right atrium; this is documented fluoroscopically.

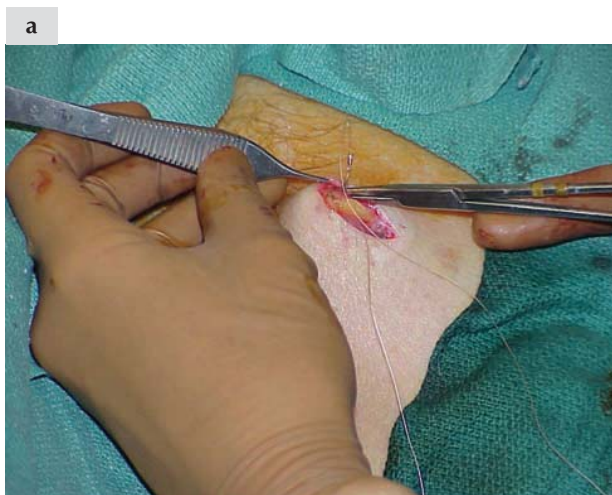

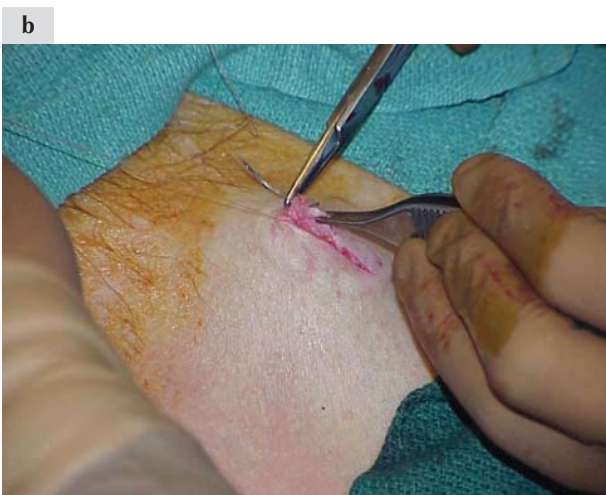

Figure 24.12. Incision closure.

(a) The port pocket is closed with interrupted absorbable sutures that serve to limit port mobility and hematoma formation.
(b) The skin is closed with a running subcuticular monofilament or Dermabond. The venipuncture site is closed with an inverted absorbable stitch, with care not to nick the catheter or Dermabond.



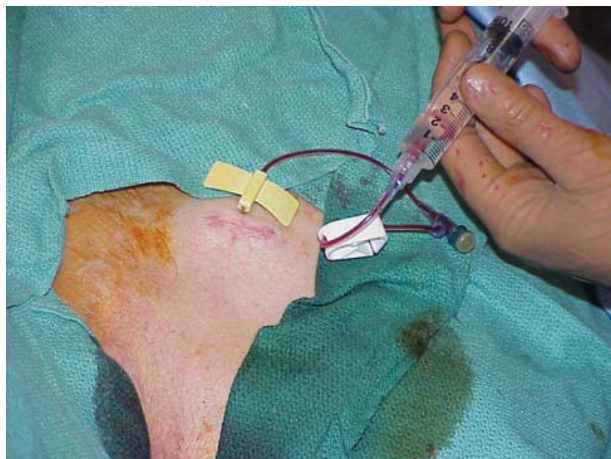

Figure 24.13. Final flush.

At the end of the procedure, the port is accessed with a non-coring needle and flushed with heparinized saline. If the port is to be used the same day, the access may be left in place; otherwise, the needle is removed.



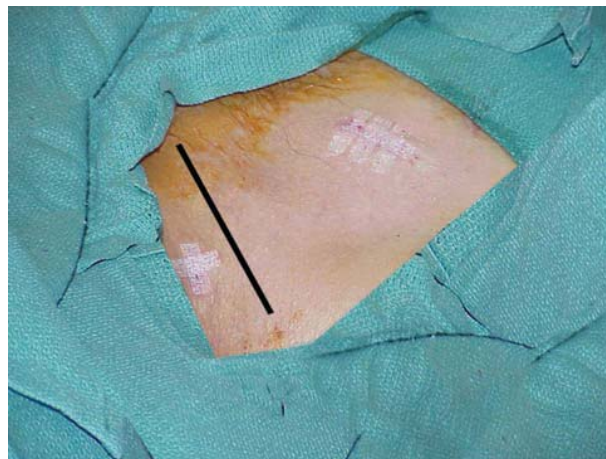

Figure 24.14. Dressing application.

Steri-Strips and a sterile dressing are applied. A frontal chest radiograph is obtained. The patient is given a port maintenance booklet and instructed to keep the wound dry for 3 days (1 day for Dermabond) and to call her doctor for pain, erythema, or fever. Each time the port is accessed, the site must be prepped with Betadine (povidone-iodine) or an equivalent. The patient's head is toward the lower left corner of the figure, and the black line represents the approximate location of the clavicle.

25 Brachytherapy

Sang E Sim and Kaled M Alektiar

Radiation therapy has a place in the treatment of almost all gynecologic malignancies, although a more limited role in ovarian and fallopian tube carcinomas. Varied modalities are employed in the complete management of an individual patient over time. While external-beam therapy alone is used for certain patients, often, radiation treatment of gynecologic malignancies requires high doses to be delivered for tumor control. Frequently, these doses surpass the safe limits for surrounding normal tissues and so cannot be delivered using conventional external-beam techniques. Therefore, brachytherapy has been routinely utilized to treat gynecologic malignancies with high radiation doses without exceeding critical normal tissue limits. The most common brachytherapy techniques used to treat cervical, vaginal, endometrial, and recurrent tumors will be discussed in this chapter.

In the adjuvant treatment of endometrial cancer after initial surgery, intravaginal brachytherapy (intravaginal radiation therapy [IVRT]) is used to deliver a prescribed dose to the vaginal mucosa. This has been shown to reduce the likelihood of vaginal recurrences. In the management of cervical cancer, intracavitary, as well as interstitial implants, are frequently employed. Tandem and ovoids or tandem and ring are used in patients with relatively normal vaginal architectures; interstitial implants are reserved for patients with particularly exophytic tumors or vaginal fibrosis/stenosis. Interstitial implants are also used to treat patients with large vaginal tumors from both primary vaginal cancer and, more commonly, recurrent endometrial or cervical cancer after primary surgical therapy.

For recurrent tumors of a number of primary sites, surgical resection is often chosen as the treatment of choice. This may encompass an exenterative procedure, described elsewhere, or local radical resection of an isolated recurrence. In either situation, intraoperative radiation therapy (IORT) is currently being used to reduce the likelihood of recurrence from residual microscopic disease. Applicators are flexible in order to conform to pelvic anatomy and are discussed in detail below.

Intravaginal brachytherapy

The use of IVRT is generally limited to the treatment of the vaginal mucosa when the depth of treatment required is <5 mm beyond the vaginal surface. Tumors that extend to a greater depth should be treated with alternative methods such as an interstitial implant. This technique is most commonly used in the postoperative treatment of the vaginal cuff for endometrial cancer; however, it may be applicable to other gynecologic malignancies. IVRT can be delivered using either low-dose- or high-dose-rate techniques.



Figure 25.1. Intravaginal cylinders.

These intravaginal cylinders are used for high-dose-rate brachytherapy. Shown are cylinders of 3.5, 3.0, 2.6, 2.3, and 2.0 cm diameters. The patient is placed in the dorsal lithotomy position on the procedure table. Following examination, the length of the vagina is measured. The intravaginal cylinder is placed into the vagina and advanced to the apex. Typically, the largest-diameter cylinder that will reasonably fit in the vaginal canal should be utilized. Using a smaller cylinder instead of a larger cylinder will result in a higher relative dose to the vaginal surface than to the prescription point, which is 0.5 cm from the surface.

Figure 25.2a,b. Intravaginal cylinder positioning.

The intravaginal cylinder is secured in position by connecting it to a bracket that is fixed to the table, which prevents it from moving once satisfactorily placed. Care should be taken to verify that the cylinder is advanced properly to the vaginal apex without deviating to either side of midline. In addition, the cylinder should not be secured in a position that pushes the vaginal mucosa downwards towards the rectum or upwards towards the bladder.

Figure 25.3. Set-up.

(a) The procedure table, with leg holders for placement of the patient in the dorsal lithotomy position. The bracket, which is fixed to the procedure table, secures the intravaginal cylinder in the correct location for the duration of the treatment. The cylinder is then connected to the high-dose-rate (HDR) unit with a flexible catheter. Shown at the far right is an HDR afterloading unit. (b) The C-arm of the fluoroscope is used for obtaining radiographic images to verify correct positioning of the cylinder prior to treatment.



Figure 25.4. High-dose-rate (HDR) unit.

The HDR afterloading unit delivers its radiation utilizing a single, high-activity iridium-192 (Ir-192) source. While only one channel is needed for intravaginal radiation therapy, up to 24 channels can be attached to the unit for other purposes, including tandem and ovoid/ring and interstitial brachytherapy.



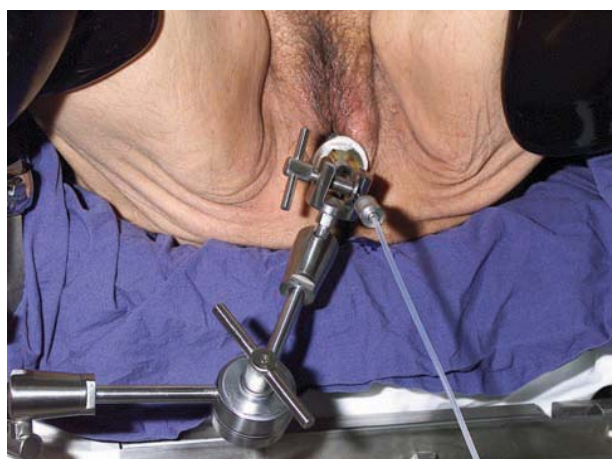

Figure 25.5. Treatment.

The patient is positioned in the dorsal lithotomy position with her legs supported and immobilized with leg holders. After pelvic examination, the vaginal cylinder is inserted and secured in the correct position, as previously discussed.

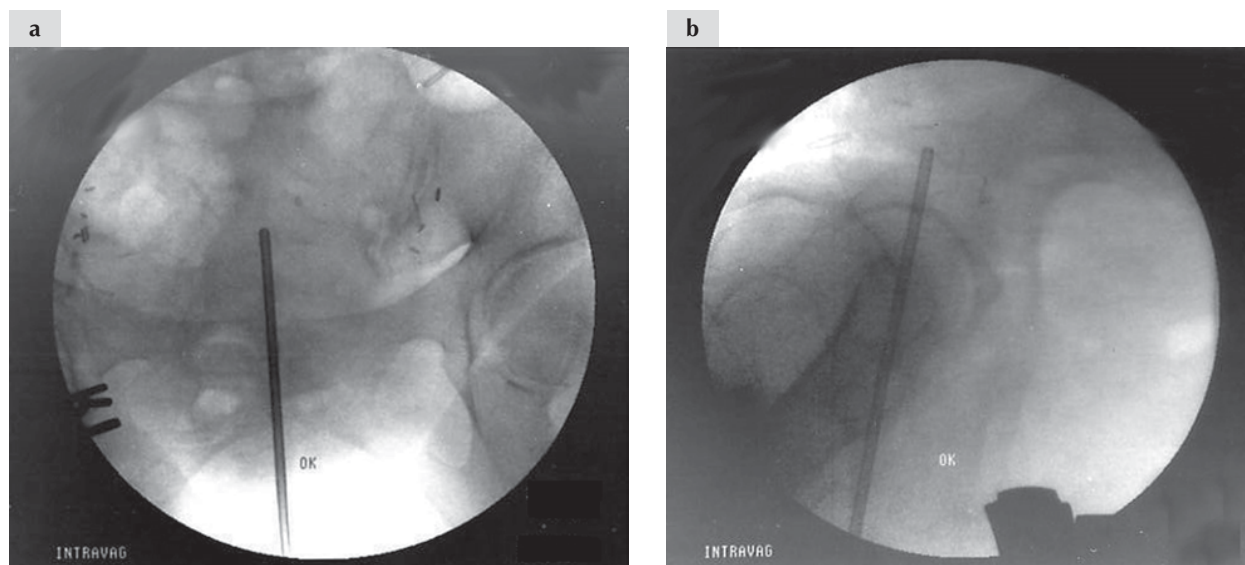

Figure 25.6. Fluoroscopy.

Anterior/posterior (AP) and lateral images are taken prior to the first treatment to confirm the satisfactory position of the cylinder in reference to the bony anatomy. (a) The AP view shows the cylinder correctly positioned in the midline without deviating to either side. (b) The lateral view confirms that the cylinder does not deviate posteriorly towards the rectum or anteriorly towards the bladder. Treatment is delivered over an approximately 10-minute period using the high-activity Ir-192 source. Following completion of treatment, the cylinder is removed and the patient is discharged. The treatment is usually repeated every 1–2 weeks for a total of three fractions. The total dose delivered is approximately 2100 cGy to a depth of 5 mm below the surface of the vaginal mucosa when used alone and 1500 cGy to a depth of 5 mm below the surface of the vaginal mucosa when used in combination with external-beam radiation therapy.

Tandem intracavitary brachytherapy

Tandem-based brachytherapy is typically used in the treatment of cervical and endometrial cancers. These can be used as sole therapy with small lesions in situations where treatment of draining pelvic lymph nodes is unnecessary (e.g. Stage IA1 cervical tumors). However, more commonly this mode of treatment is used in conjunction with external-beam therapy. Its most common usage is in the definitive treatment of cervical cancer.

Low-dose-rate (LDR) brachytherapy

Classically, there are two common types of tandem and ovoids: the Fletcher–Suit and the Henschke applicator. Differences exist between the two; however, the basic uses and principles of placement and delivery are the same. The tandem is placed through the cervical os into the endometrial canal of an intact uterus. The ovoids are placed snugly into the lateral fornices. Both the tandem and the ovoids are loaded

with radioactive sources to deliver the dose to the tumor volume. Cesium-137 (Cs-137) sources are typically utilized for treatment using an LDR technique. Usually, one source is placed into each ovoid, and an additional three to four sources are placed into the tandem. The standard dwell time ranges from 36 to 72 hours, throughout which time the patient is hospitalized and remains at bedrest.

High-dose-rate (HDR) brachytherapy

Alternatively, an HDR technique may be utilized, which is our preferred approach. The common applicators described above have been adapted for HDR therapy, and newer applicators have been developed, including a tandem and ring applicator in which, in lieu of ovoids, a ring-shaped applicator is placed along the outer aspects of the ectocervix along the vaginal fornix with the same dose delivery goals in mind. Treatment is delivered using an HDR afterloader, which administers its dose using an Ir-192 radioactive source. As its name implies, a high dose of radiation is administered in minutes. Treatments are delivered on an outpatient basis without requiring

hospitalization or radiation precautions. Typically, four to seven treatments are delivered at one or two fractions per week, either during external radiation or following. In view of the multiple fractions and the outpatient nature, an indwelling cervical sleeve is

typically placed at the time of first fraction and sutured in place for use with subsequent fractions. This obviates the need for subsequent cervical dilations in order to place the tandem, allowing ease in multiple outpatient placements.



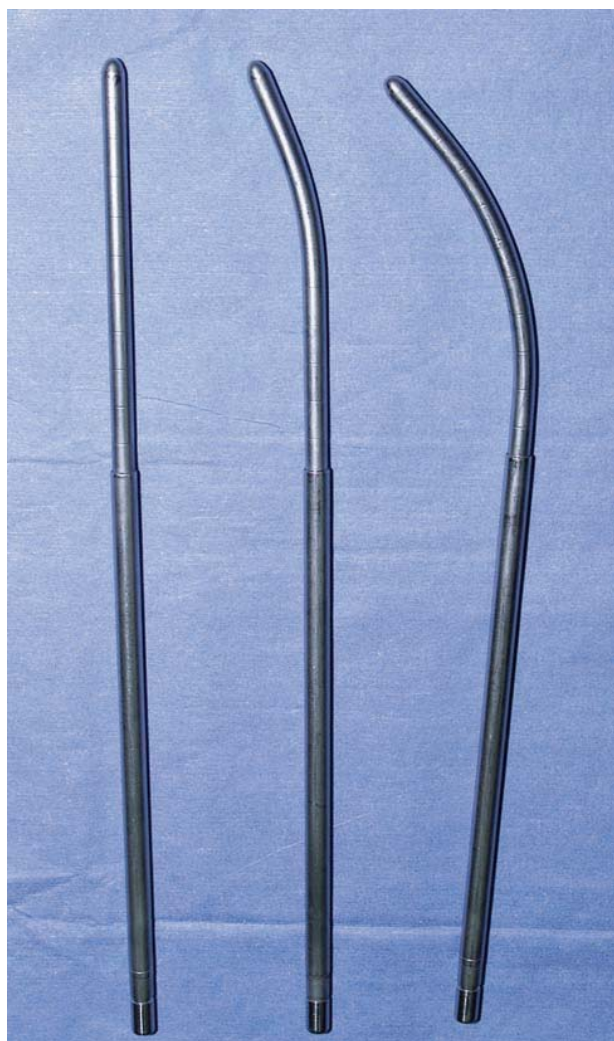

Figure 25.7. Tandems.

Different curvature tandems are available for insertion. The curvature is selected to accommodate the natural flexure of the uterus, as well as to displace the uterus away from either the rectum or the bladder to limit dose to either structure, if necessary.

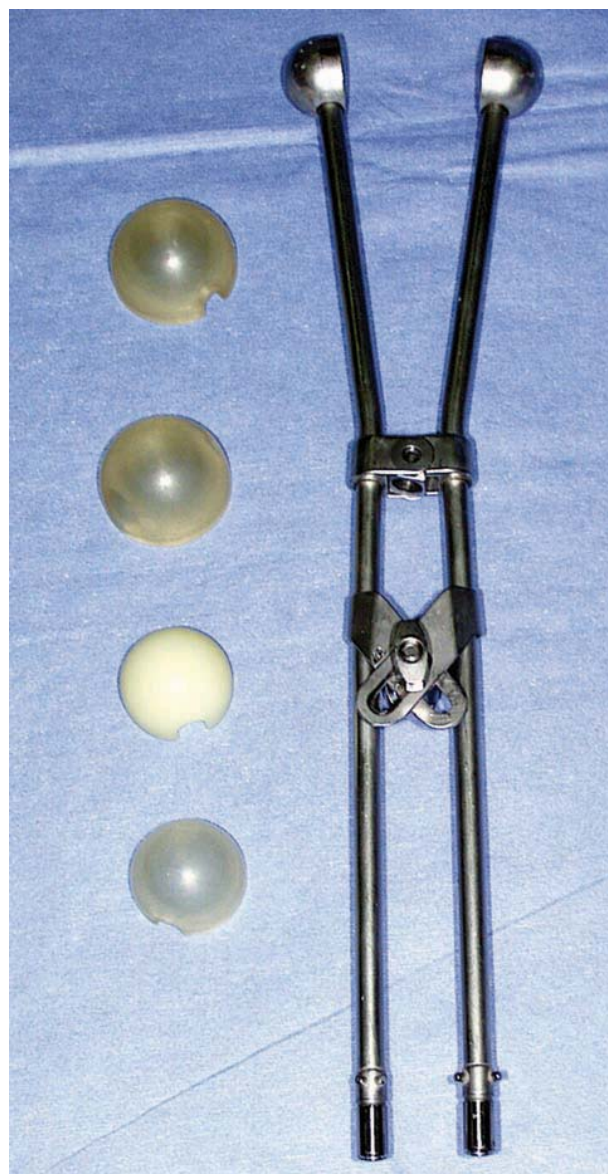

Figure 25.8. Ovoids and caps.

The ovoids are placed into the right and left vaginal fornices. The largest-diameter ovoids are utilized in order to minimize the dose to the adjacent vaginal surfaces while also contributing dose to point A (see Fig. 25.18).



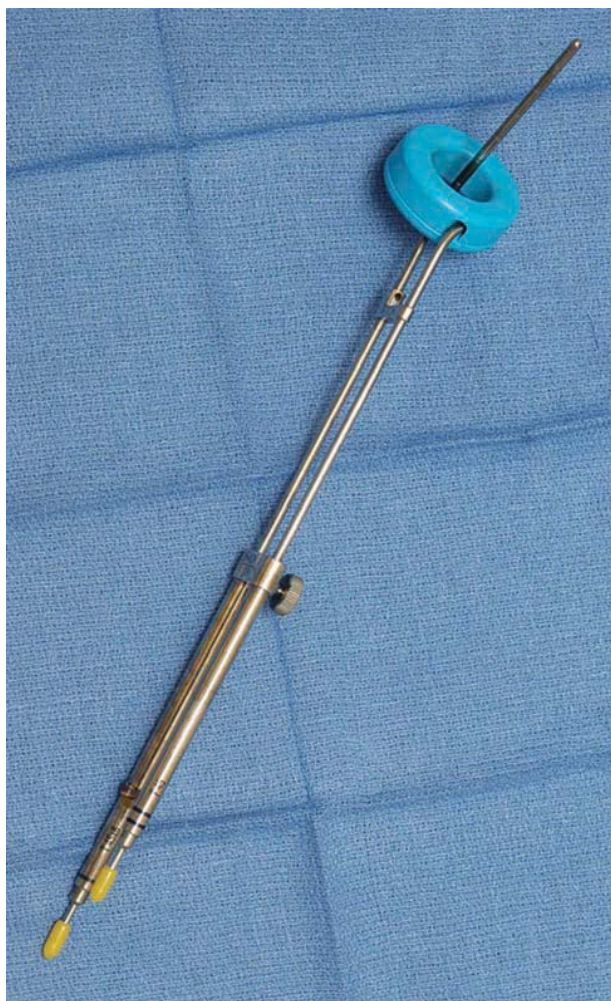

Figure 25.9. Tandem and ring.

An alternative to using ovoids is using a ring applicator in conjunction with the central tandem.



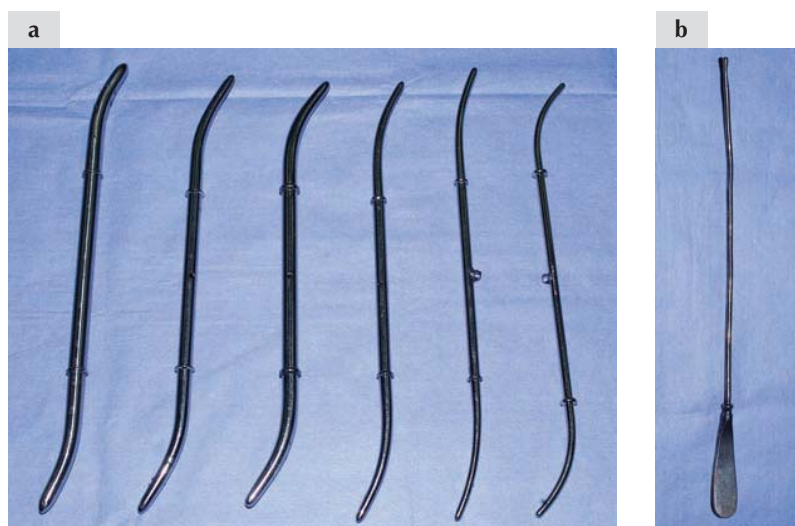

Figure 25.10. Dilators and sound.

(a) The cervix is normally grasped with a single-tooth tenaculum; dilators are sequentially used to dilate the cervical os to accommodate the tandem applicator (or cervical sleeve used in HDR applications). (b) The sound is gently passed through the cervical os and into the endometrial cavity in order to measure the length of the uterus. This assessment of uterine length is essential so that proper placement of the tandem can be accomplished. If the tandem is placed in too deeply, uterine perforation can occur; if it is too shallow, the dose distribution will be affected. With an HDR technique, a cervical sleeve with the appropriate length measured with the sound is then inserted and sutured into place.



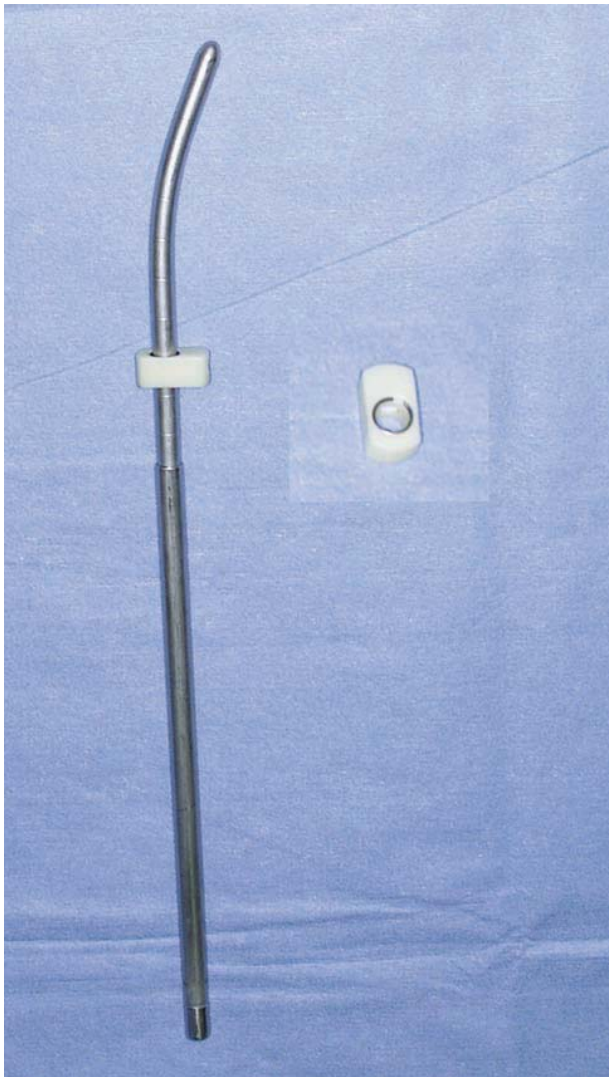

Figure 25.11. Tandem and flange.

The central tandem is inserted through the cervical os. The external os can be identified on radiographs by various means. One option, a flange, seen in white, is placed on the tandem and secured at a distance from the tip that is equal to the length of the uterine cavity (as measured with the sound). Therefore, once the tandem is fully inserted through the cervical os and into the uterine canal, the flange should sit flush against the external os. A metal ring is present on one side of the flange (inset) and should lie directly against the os, which allows visualization on radiographs. Alternatively, use of a ring applicator placed against the ectocervix may delineate the position of the external os. Two inert seeds are inserted into the cervix, one on the anterior right or left side and an additional one on the contralateral side along the posterior aspect (not shown). These seeds serve as another marker delineating the position of the cervical os.

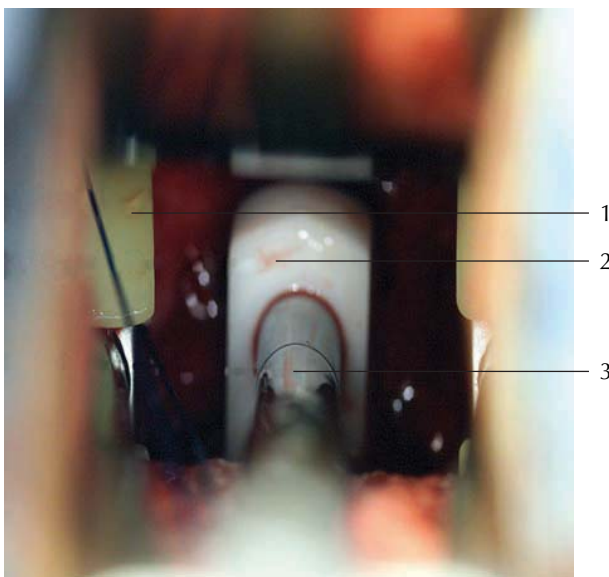

Figure 25.12. Tandem and ovoids in situ.

The tandem is inserted through the cervical os; the flange is seen flush against the external os. The tandem lies centrally. On either side of the tandem are ovoids that lie in the right and left vaginal fornices. The ovoids are spread apart symmetrically from the tandem, typically 4 cm.

- 1 – Right ovoid
- 2 – Flange
- 3 – Tandem



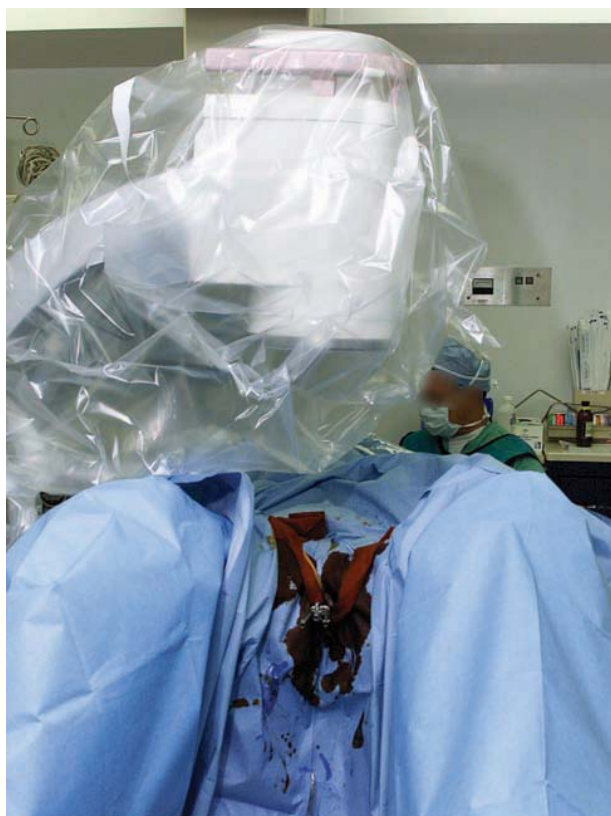

Figure 25.13. Fluoroscopy.

The vaginal canal is then packed anteriorly and posteriorly. This secures the tandem and ovoids in place, while displacing the bladder and rectum away from the apparatus to decrease dose to these structures. Alternatively, with an HDR insertion, a rectal retractor, which is placed posterior to the tandem, may be utilized to limit dose. Fluoroscopy may be utilized to ensure proper positioning. If repositioning is needed, it can be accomplished while the patient is still under anesthesia. The anterior and posterior packing soaked with Betadine (povidone-iodine), above and below the intracavitary device, has been preliminarily packed into position.



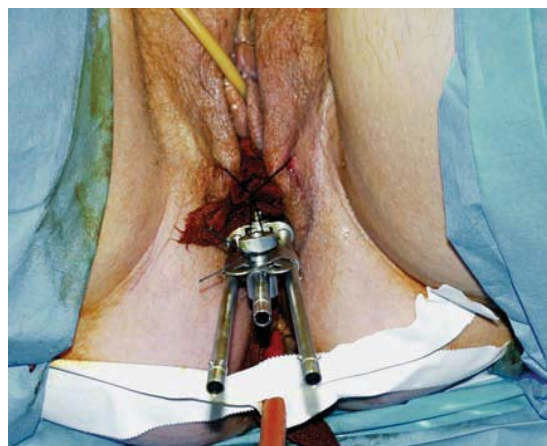

Figure 25.14. Henschke applicator in situ.

Anterior and posterior packing has been placed in position. A rectal catheter, seen here, or another rectal marker, is used to facilitate dosimetry. These are removed at the time of afterloading.



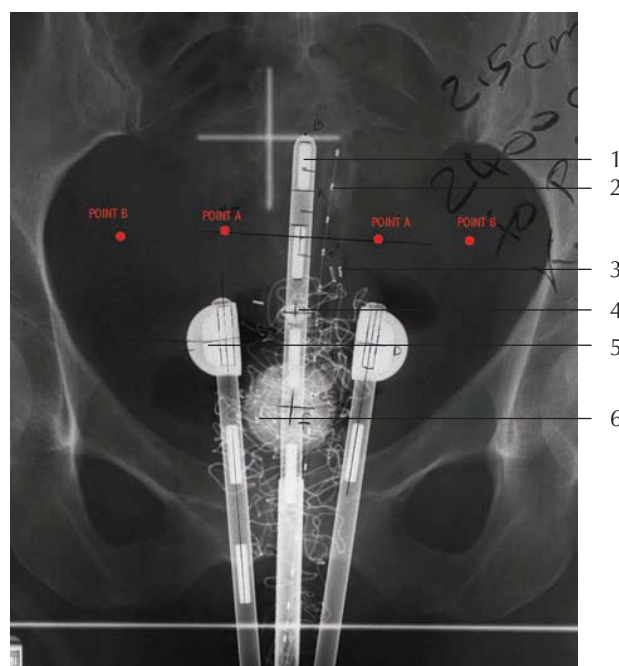

- 1 – Tandem
- 2 – Rectal marker
- 3 – Marker seeds
- 4 – Flange
- 5 – Right ovoid
- 6 – Urinary catheter balloon

Figure 25.15. Anterior/posterior (AP) localization film.

With two-dimensional treatment planning, once the patient has recovered from the procedure, localization films are taken to plan the radiation treatments. The tandem should be in the midline along the vertical axis of the patient and ideally not rotated. The tandem should also be equidistant to each ovoid. The two marker seeds in the cervical os should sit just above the flange or ring, which marks the external os. The Foley balloon, vaginal packing, and rectal marker are also visualized.



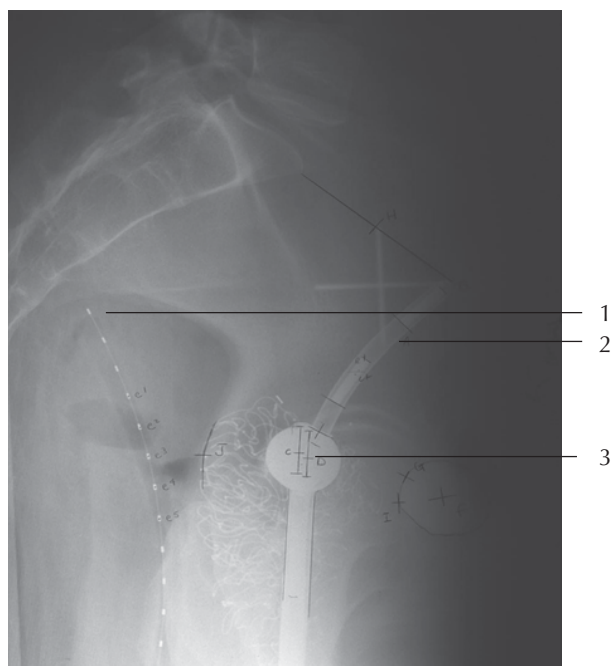

- 1 – Rectal marker
- 2 – Tandem
- 3 – Ovoids

Figure 25.16. Lateral localization film.

The ovoids should overlap each other and bisect the tandem. The Foley balloon should be visualized in addition to a rectal marker, both being used to define various points for dose measurements.



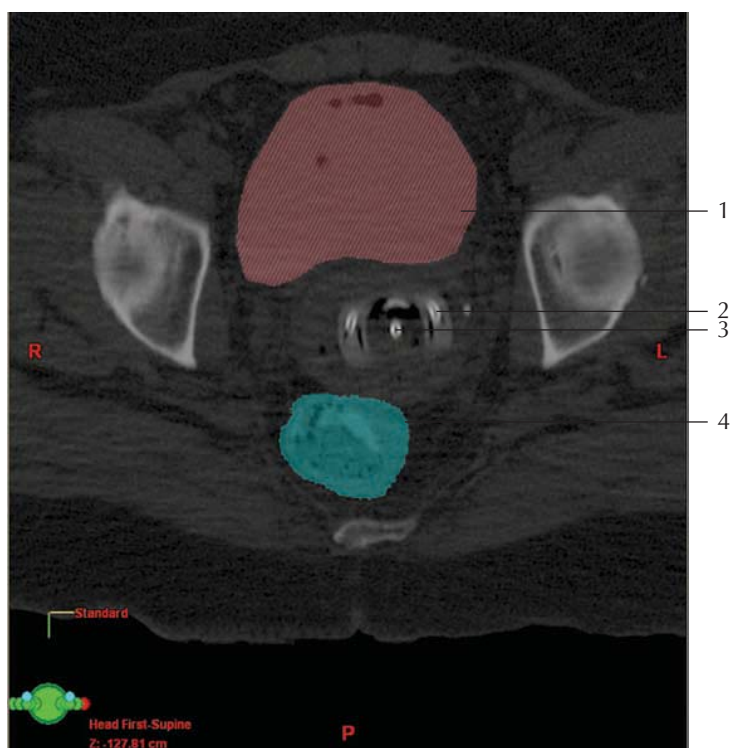

- 1 – Bladder
- 2 – Ring
- 3 – Tandem
- 4 – Rectum

Figure 25.17. Three-dimensional treatment planning.

A newer technique of treatment planning involves acquisition of axial computed tomography (CT) images with implant in place. Treatment volume and target points as well as critical normal tissues are delineated in three dimensions. With a high-dose-rate technique, dwell times along tandem and ovoids/ring are optimized to ensure adequate tumoricidal doses to treatment volume and sparing of normal tissue.

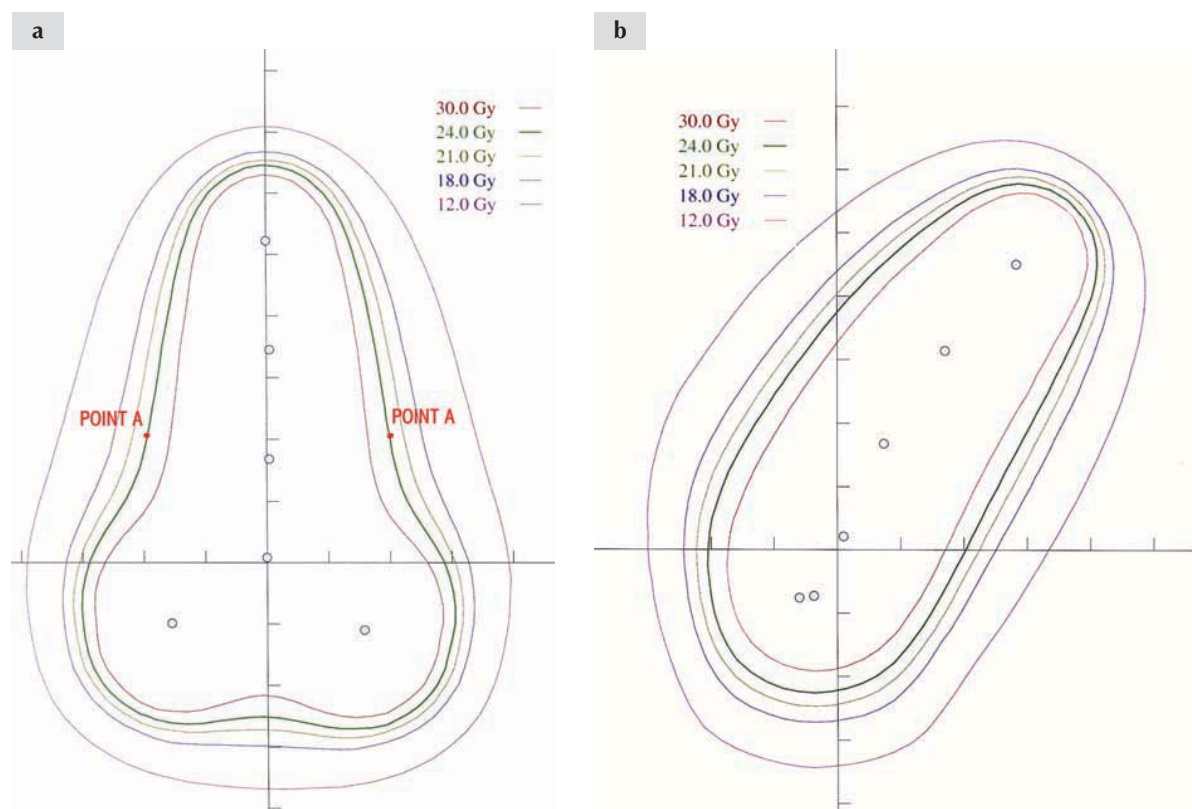

Figure 25.18. Isodose curves.

(a) The anterior/posterior view of the isodose line for prescription dose in this patient is noted in green; the isodose is typically described as 'pear-shaped'. (b) The lateral view of the isodose line for prescription dose in the same patient is again noted in green. Point A is most often the point of prescription. Two common definitions exist for point A. The classic definition is 2 cm above and 2 cm lateral to a point defined superiorly by the top of the ovoids, and horizontally, at the midpoint of the tandem.¹ A second definition states that point A lies 2 cm above and lateral to the external os marked by the flange.² Both definitions define point A in reference to the tandem such that if the flange is tilted, point A moves with its orientation. Point B (see Figure 25.15) is defined classically as the location of the obturator nodes, defined as 2 cm above and 5 cm lateral to the points as defined for point A. However, point B is defined in reference to the patient's axis and, therefore, is independent of the tandem orientation.

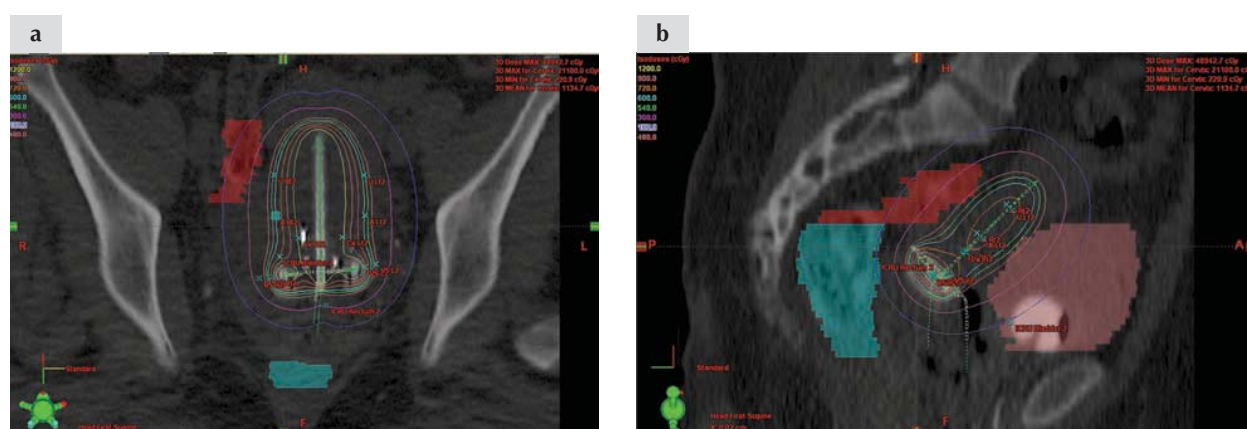

Figure 25.19. High-dose-rate tandem-based brachytherapy.

Three-dimensional computed tomography (CT)-based treatment planning enables the high-dose-rate unit to cover target volumes with better optimization techniques. Shown here are (a) anterior and (b) lateral views of isodose distributions using a tandem and ring along the plane of the applicator.

Interstitial brachytherapy

If the vaginal fornices are replaced by tumor or fibrosed, an interstitial implant may be more appropriate than tandem and ovoids. If significant vaginal extension is apparent, the tandem may still be utilized in conjunction with a vaginal cylinder; alternatively, for vaginal disease that is deeply penetrant, an interstitial implant may be used.

An interstitial implant may be used in cases of gross disease involving the vagina, where the treatment

depth would be too great to allow effective coverage using an intravaginal cylinder, and the geometry would preclude adequate treatment with a tandem and ovoids. Interstitial implants are commonly performed in cases of vaginal cancers and recurrent vaginal tumors of the endometrium and cervix.

Several types of interstitial brachytherapy templates are utilized in the treatment of these tumors. The most classic are the Syed–Neblett and the MUPITT templates. While the overall design is different, the treatment principles are the same. The Syed–Neblett template will be described in this section.



Figure 25.20. Syed–Neblett template and obturator.

The Syed–Neblett template lies against the perineum, and a central obturator is inserted into the vagina. After placement of a Foley catheter, its balloon filled with 7 ml of a 30% Renografin solution, the obturator is inserted into the vaginal canal. The template is then attached to the obturator and placed against the perineum.



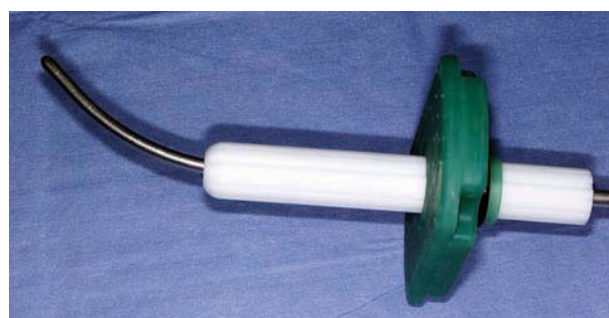

Figure 25.21. Template with tandem.

The obturator has a central opening to accommodate a tandem, which may be utilized with an intact uterus. The placement of a tandem is described above.

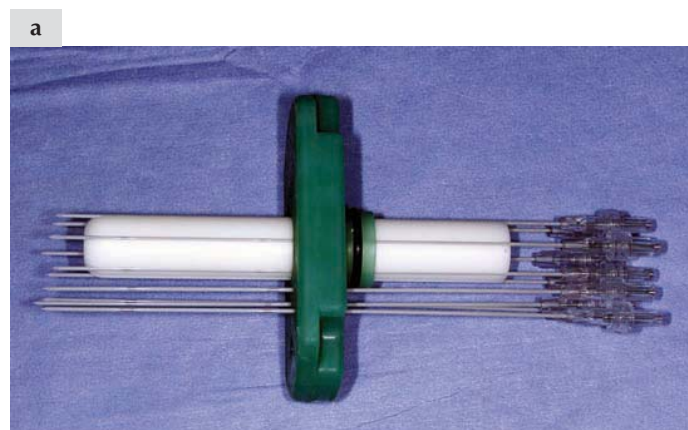

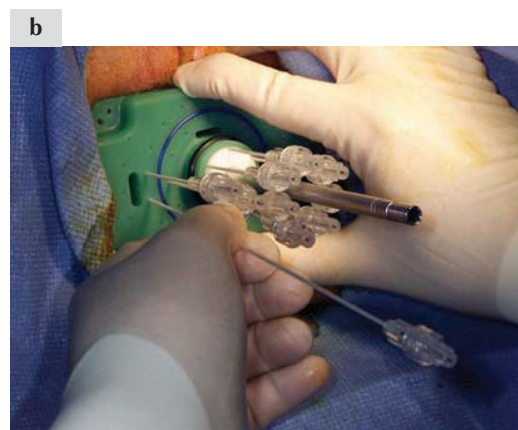

Figure 25.22. Placement of needles.

(a) The Syed–Neblett template consists of circumferential positions for placement of needles to implant into the paravaginal space. The placement of needles into these positions is tailored to the particular volume of tumor to be treated. (b) The Syed–Neblett template is visualized in position. A central obturator with a central tandem is in place. Needles are placed circumferentially around this obturator to treat the paravaginal region. Needle placement is customized for each patient to treat the particular tumor volume.

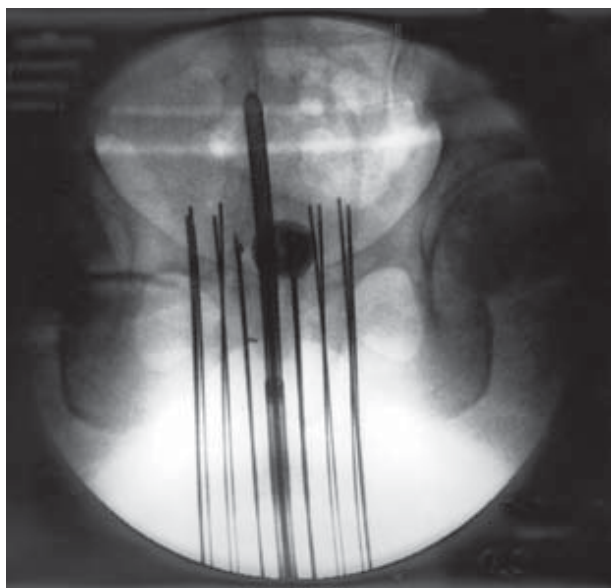

Figure 25.23. Intraoperative fluoroscopy.

Fluoroscopy may be performed in the operating room to verify satisfactory placement of the interstitial needles. The needles should cover the tumor volume; they should be relatively parallel in relation to each other and should not deviate towards the rectum or vagina. Shown here is the anterior/posterior fluoroscopy film obtained at the time of needle insertion.



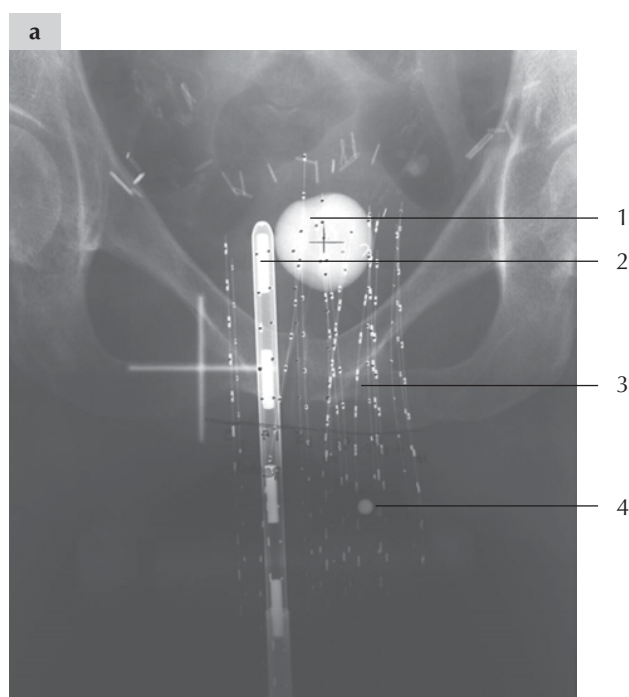

- 1 – Urinary catheter balloon
- 2 – Tandem
- 3 – Interstitial needles
- 4 – Marker



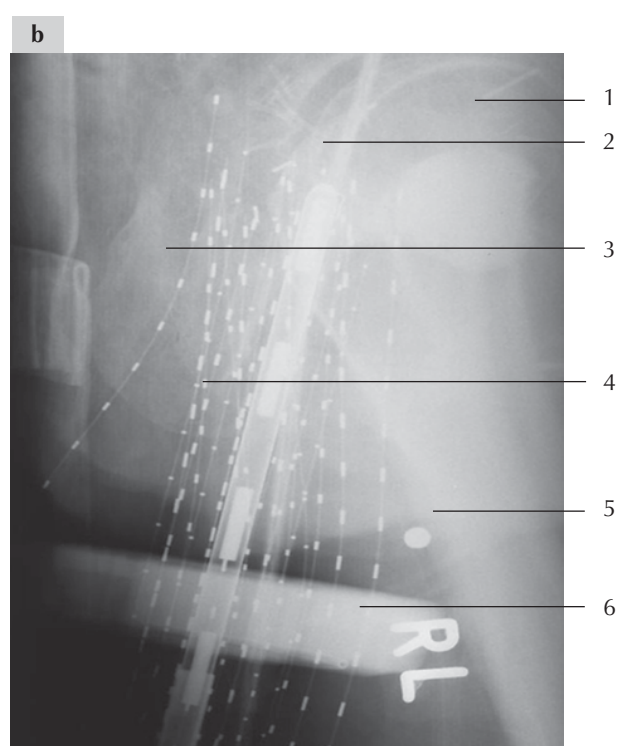

- 1 – Urinary catheter balloon
- 2 – Tandem
- 3 – Rectal marker
- 4 – Interstitial needles
- 5 – Marker
- 6 – Template

Figure 25.24. Localization films.

(a) Anterior/posterior and (b) lateral localization films are obtained for treatment planning. Dose is prescribed to the minimum peripheral dose line of the treatment volume. Dose to the bladder in relation to the urinary catheter balloon, as well as dose to various points along the rectum delineated by a marker wire, are calculated. A metal marker is placed at the vaginal introitus for visualization on a radiograph. Also seen are the central tandem, interstitial needles with dummy iridium wires inserted, and the template.



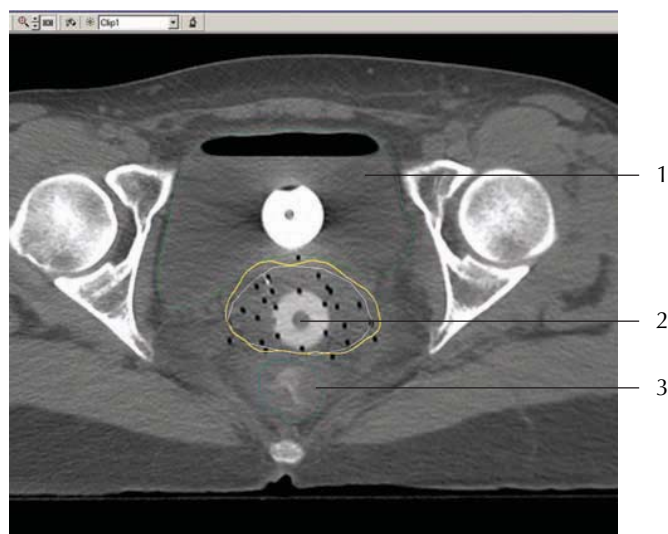

- 1 – Bladder with Foley catheter in place
 2 – Interstitial implant with central obturator
 3 – Rectum

Figure 25.25. Three-dimensional treatment planning.

Like the tandem-based brachytherapy techniques, an interstitial implant may be adapted for use with a high-dose-rate afterloader. Computed tomography (CT)-based treatment planning provides better definition of tumor volume and will allow precise calculation of dose to critical normal tissues. High-dose-rate techniques allow for three-dimensional optimization of dwell times within each catheter to maximize coverage of target volumes.

Intraoperative radiation therapy

IORT is utilized for a variety of different sites and malignancies. Typically, IORT is used to deliver focal high doses of radiation to patients who have previously received treatment or to supplement the dose beyond that which would be safely permissible using external-beam therapy alone. The use of IORT allows delivery of high doses of radiation to an operative tumor bed while sparing the adjacent normal tissues. The purpose of IORT is to improve the local control following a surgical resection. In gynecologic malignancies, it is typically used in the recurrent setting. Overall, IORT has had acceptable tolerance with favorable local control rates in patients with recurrent disease following complete surgical resection. There are two methods for delivering IORT.

The first method provides treatment delivery using electrons produced by a linear accelerator. This treatment is undertaken either with a dedicated linear accelerator in the operating room or by transferring the patient from the operating room to a radiation treatment room. The electron beam is focused on the tumor bed, and the field shape and size is adjusted to encompass the treatment field. The critical normal structures are moved away from the field and the patient is subsequently treated. This technique allows delivery of radiation to a prescribed superficial depth, which can be varied by utilizing different energies of

electron beams. Care must be taken when administering radiation using this method. The treatment field must be well exposed, with the adjacent structures moved out of the path of the electron beam. This may not be possible with tumors that are deep seated in the pelvis or retroperitoneum, for example. In addition, the electron cone should be set up so that the head of the treatment machine is perpendicular to the surface of the tumor bed. When an electron delivers radiation over a sloped or irregular surface, the dose delivery would be inhomogeneous with varying treatment depths. In addition, larger fields may require that it be split and treated with two separate abutting electron fields, which must be matched carefully.

A second method of administering IORT is with a high-dose-rate brachytherapy unit. A Harrison–Anderson–Mick (HAM) applicator, composed of flexible silastic material with catheters running parallel through it and spaced 1 cm apart, is used to deliver treatment. The distance from each catheter to the treating surface is 0.5 cm. The number of catheters and the length along each catheter that is employed to treat a field can be tailored to the size and dimensions of the tumor bed. The advantage of this form of IORT over that of electrons is seen when treating deep-seated tumors in the pelvis or in regions where the normal tissues cannot be moved easily away from the path of an electron beam. With the use of a HAM applicator, small lead blocks can be placed directly against critical adjacent structures to block them from the intraoperative treatment.

Figure 25.26. Harrison-Anderson-Mick (HAM) applicator. The HAM applicator is manufactured with a varied number of catheters. Shown here is the 12-channel HAM applicator. Each catheter, colored in green, lies within the silastic material, and they are equally spaced 1 cm apart. As demonstrated, the applicator is flexible and, therefore, can conform to the slope/contour of the operative bed. The silastic applicator can also be cut lengthwise to tailor the width to the required number of channels.

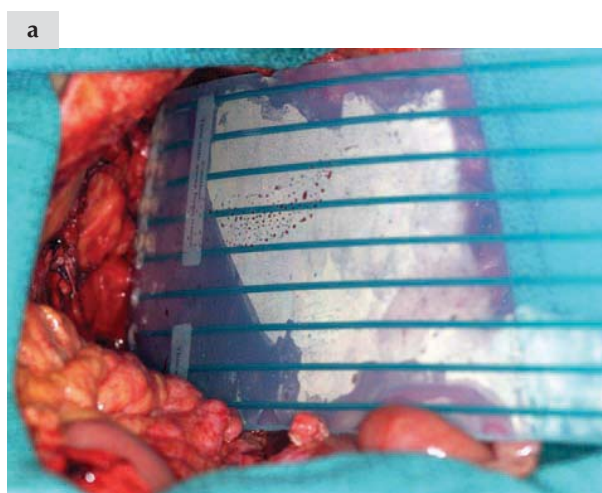

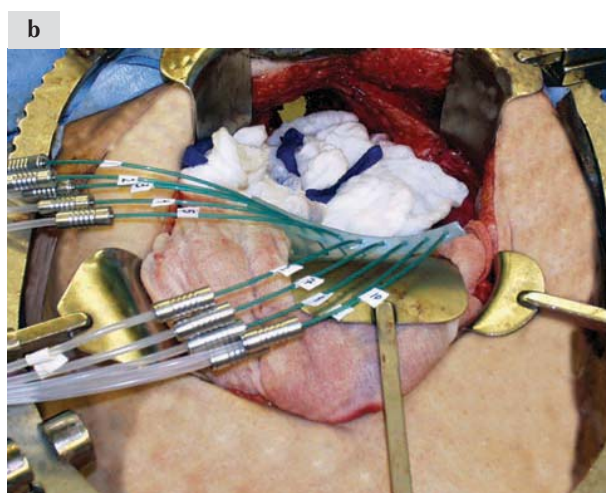

Figure 25.27. HAM applicator positioning.

The HAM applicator is placed directly over the tumor bed. The number of catheters used depends on the treatment area. (a) A nine-channel HAM applicator placed along a pelvic sidewall for treatment. The applicator should lie flat and directly on top of the treatment volume. (b) Positioning for treatment of the anterior surface of the sacrum is demonstrated with a 10-channel applicator.

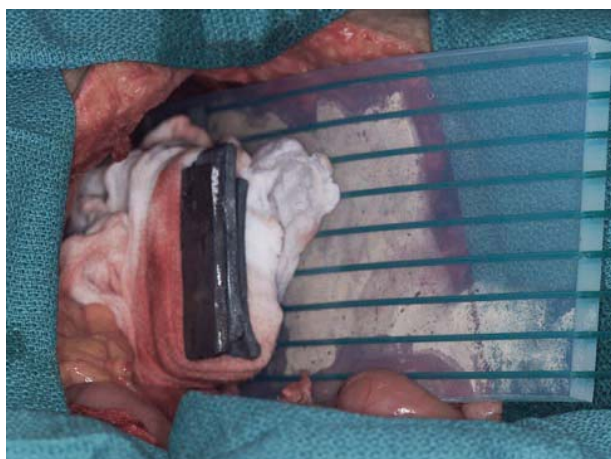

Figure 25.28. Shielding.

The HAM applicator is seen in position along the pelvic sidewall. Lap pads are placed to secure it in position. Lead blocks are also used to shield the adjacent normal structures.



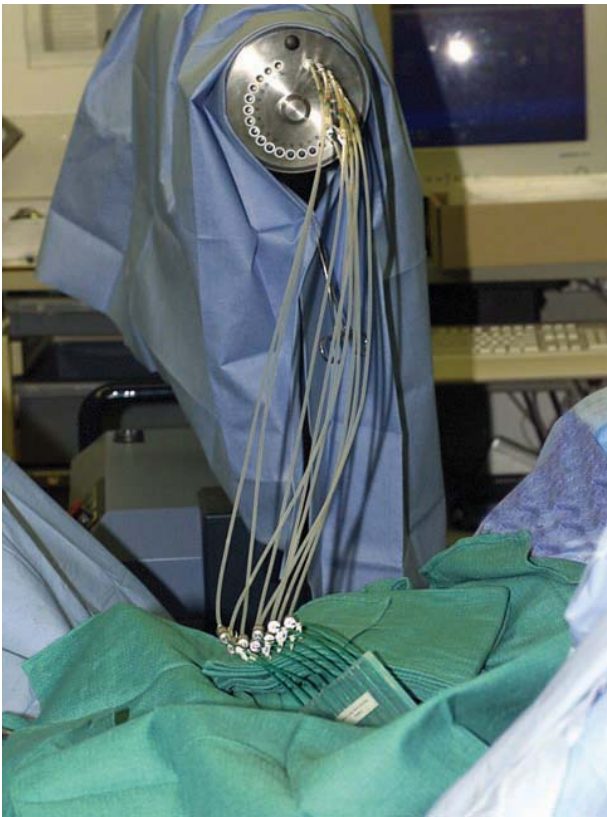

Figure 25.29. High-dose-rate (HDR) unit.

The applicator is then connected to an HDR unit. Shown is the Gamma-med 12i remote afterloading HDR unit. Sterile catheters are handed off the operative field to a radiation oncology technician, who connects them to the HDR unit. These catheters are then attached to the HAM applicator with a series of interlocking spring-loaded metal components.



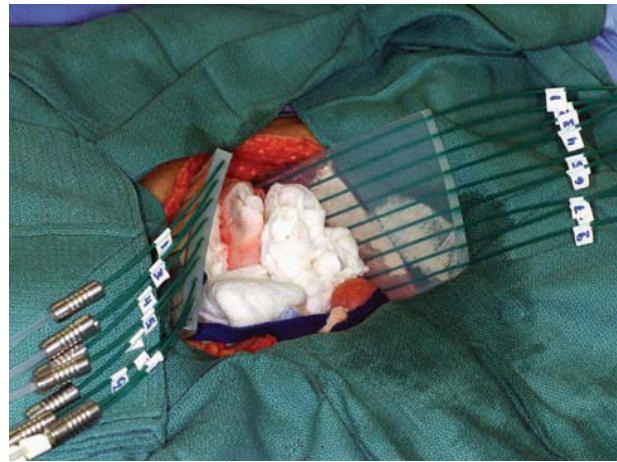

Figure 25.30. Multiple sites.

This system may be used to treat more than one site concurrently. As shown, more than one HAM applicator may be placed and secured in position at a given time. However, the treatments are given sequentially as there is only one source. Treatment times may vary depending on the activity of the source and size of the treatment field. Typical doses of IORT vary depending on the clinical situation; however, they should not exceed 20 Gy in order to avoid excess toxicity to the surrounding previously irradiated tissues.

References

1. Tod M, Meredith W. A dosage system for use in the treatment of cancer of the uterine cervix. *Br J Radiol* 1938;11:809-24.
2. Tod M, Meredith W. Treatment of cancer of the cervix uteri – a revised ‘Manchester method’. *Br J Radiol* 1953;26:252-7.

26 Cystourethroscopy and ureteral catheterization

Siobhan M Kehoe and Nadeem R Abu-Rustum

Cystourethroscopy is often used in gynecologic oncology for staging to assess the extent of disease progression into the bladder. In most gynecologic malignancies, bladder involvement will upstage the disease and will often change the treatment plan. At the same time, cystoscopy can be used intraoperatively for ureteral catheter or stent placement to aid in identifying the pelvic ureter in advanced dissection. Cystoscopy can also be used to evaluate for bladder or ureteral injury that may occur during a difficult dissection, allowing for early identification of injury and immediate repair.

The patient is placed in the dorsal lithotomy position, and preparation and draping is performed in the same fashion as for gynecologic procedures. A rigid cystourethroscope is made up of a sheath, a bridge, and a telescope. The lubricated curved sheath is placed over the cystoscope. It is introduced into the urethra and passed through into the bladder under direct visualization while inspecting the urethra. A light source attaches to the scope to allow for visibility. The telescope that is placed into the sheath has an ocular lens that magnifies the image. The common viewing angles of the telescope are 0°, 30°, and 70°. For gynecologic applications, a 30° rigid cystoscope is most often used for diagnostic procedures.

With a 30° scope, the urethra, which is approximately 4 cm in women, can be inspected as the cystoscope is being passed into the bladder. The size range of the cystoscope for gynecologic procedures is from 17 to 24F. Initially, the telescope can be removed, and urine drained and collected from the sheath and sent for cytology. It is often better to drain the bladder, as concentrated urine can hinder the view. The sheath has inflow and outflow ports. Irrigation fluid is also attached to the cystoscope and used to fill and distend the bladder. The fluid can be normal saline or a non-conductive fluid such as glycine when electrocautery is being used. The bladder should only be

filled with approximately 200–250 ml of fluid to avoid overdistention. Patients who have received prior radiation may have less elasticity of their bladder; therefore, less fluid should be used to distend the bladder.

The bladder is inspected in a uniform fashion. A non-distended bladder wall has rugae, whereas the distended bladder is smooth and has a grid pattern due to the detrusor muscle fibers. We recommend to start with identifying the trigone, which is directly above the urethra. The ureteral orifices, which are small slit-like openings, are located on the inter-ureteric ridge at the lateral corners of the trigone. They can be visualized by gently rotating the cystoscope. The flow from the ureteral orifices can be visualized easier by using indigo carmine: 5 ml of indigo carmine is injected intravenously and, as this dye is excreted into the urine, flow from the ureteral orifice can be confirmed. Lack of flow from one ureteral orifice after several minutes may suggest ureteral obstruction. Flow will still be present if there is partial obstruction, but comparing the ureteral jets between the two orifices may help determine if there is ureteral compromise on one side.

After identifying both ureteral orifices, the rest of the bladder can be inspected. Cystoscopy is often performed to detect direct invasion of malignant disease into the bladder. With the rotation of the scope, the lateral walls can be inspected. The dome of the bladder is then visualized. The dome may be identified by the air bubbles within the bladder. The scope is then rotated 90° to visualize completely the anterior wall. The normal urothelium of the bladder is yellow and submucosal blood vessels are visible. The bladder walls are inspected for gross lesions or for areas of irregularity in the wall. Invasive malignant tumors appear usually sessile or nodular. Invasive cancers can also cause ulceration of the mucosa. Superficial primary bladder tumors are more exophytic. A biopsy of the irregular lesion should be performed. With a

non-conducting solution, cautery can be used to obtain hemostasis at the biopsy site, if needed.

Cystoscopy is also used for intraoperative catheter or stent placement before certain procedures. These procedures include laparoscopic radical hysterectomy,

trachelectomy, and radical parametrectomy. Ureteral stent placement prior to a laparoscopic or vaginal radical hysterectomy can facilitate the dissection of the ureter and may decrease the rate of ureteral injury. The cystoscopic bridge has ports to allow for the introduction of a catheter or forceps.

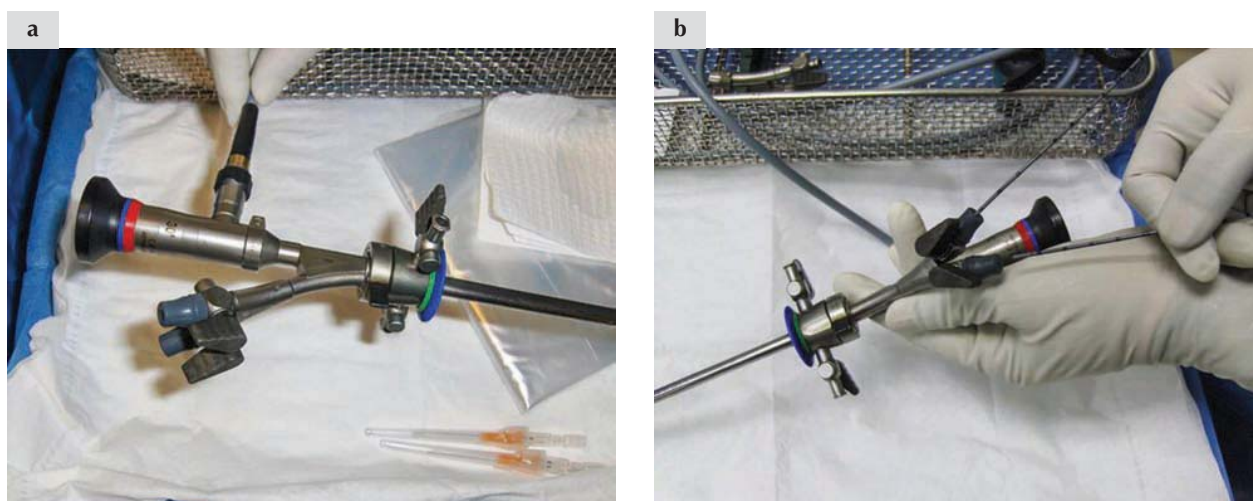

Figure 26.1. Cystoscopes.

Flexible cystoscopes can be used, particularly when procedures such as biopsy or fulguration are being performed. However, when cystoscopy is being performed for diagnosis or ureteral catheter placement, a rigid scope is adequate (a). The double loading channel for ureteral catheters facilitates loading both catheters at the same time (b).



Figure 26.2. Whistle-tip and open-ended catheters.

A 5F whistle-tip (gray) or open-ended (yellow) catheter is used to catheterize the ureters.



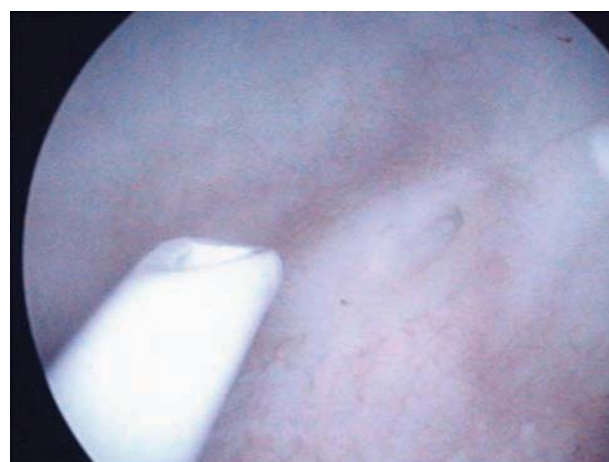

Figure 26.3. Ureteral orifice.

The catheter is directed into the ureteral orifice, which is a small slit-like opening.



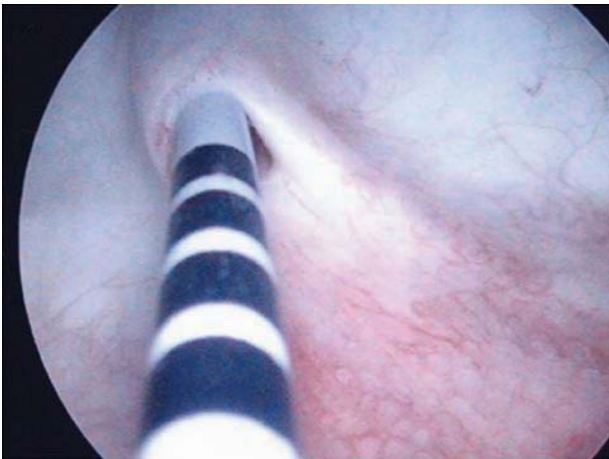

Figure 26.4. Ureteral orifice.

Once placed into the opening, the catheter can be advanced up the ureter usually to the 20-cm mark at the ureteral orifice. Markings on the catheter usually represent 1 cm of length, with each 5 cm marked by a thicker band; therefore, for a 20-cm insertion, the catheter will be advanced to four bands. The catheter should be placed slowly to decrease ureteral irritation and bleeding and postoperative hematuria. If an indwelling ureteral stent is used, a 20-cm stent is used in women ≤ 62 inches and a 30-cm stent in women ≥ 72 inches. The following formula can be used as a guide for determining stent length: height (inches) minus 42. Stents are measured in even number length; therefore, an odd number result should be rounded up to the closest even number.

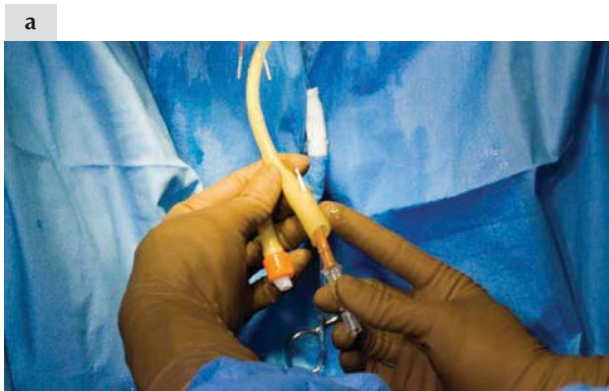

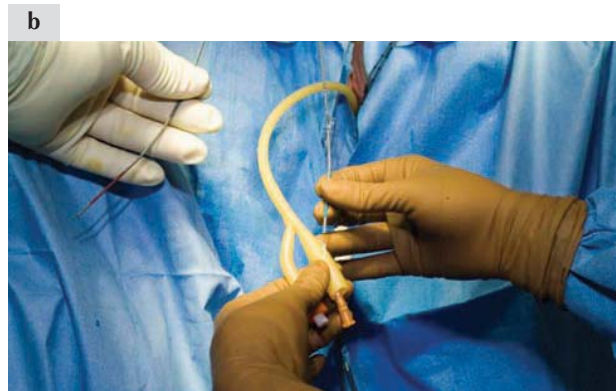

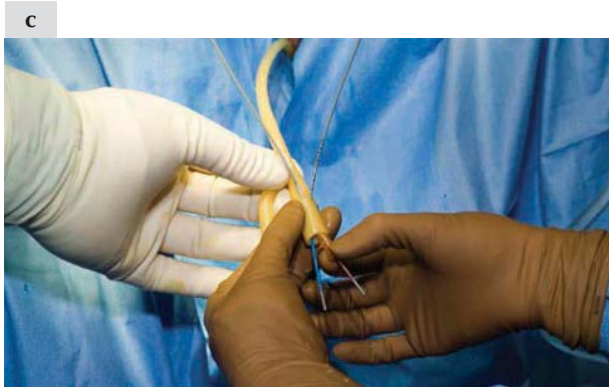

Figure 26.5. Technique of tunneling the ureteral catheter into the same opening of the Foley catheter.

The ends of the ureteral catheters extend out through the urethra. A transurethral Foley catheter is inserted into the bladder, with the ureteral catheters lying adjacent to the Foley catheter. The ends of the ureteral catheters can be tunneled into the end of the Foley catheter tube to allow for only one drainage bag. A 14G angiocath vascular access device can be inserted into the Foley tube from inside to out. The needle is removed, leaving the catheter through the tube, which is then used to guide the ureteral catheter into the urine drainage bag. A separate 14G angiocath vascular access device should be used for the right and left ureteral catheter. The ureteral catheters are removed at the end of the operative case while leaving the Foley catheter in place. At the end of the procedure, the irrigating fluid should be removed from the bladder through the cystoscope. The cystoscope is then removed slowly, with care not to damage the urethra.

Appendix: staging systems

FIGO staging classification: vulva

- 0 Carcinoma in situ; preinvasive carcinoma
- I Tumor confined to vulva or vulva and perineum; 2 cm or less in greatest dimension; nodes are negative
 - IA Stromal invasion no greater than 1 mm
 - IB Stromal invasion greater than 1 mm
- II Tumor confined to vulva or vulva and perineum; more than 2 cm in greatest dimension; nodes are negative
- III Tumor of any size with adjacent spread to the lower urethra, vagina, or the anus and/or with unilateral regional lymph node metastasis
- IVA Tumor invades upper urethra, bladder mucosa, rectal mucosa, or pelvic bone and/or bilateral regional node metastases
- IVB Distant metastasis
- IA1 Stromal invasion no greater than 3 mm in depth and 7 mm or less in horizontal spread
- IA2 Stromal invasion more than 3 mm and not more than 5 mm in depth, with a horizontal spread of 7 mm or less
- IB Clinically visible lesion confined to the cervix or microscopic lesion greater than IA2
- IB1 Clinically visible lesion 4 cm or less in greatest dimension
- IB2 Clinically visible lesion more than 4 cm in greatest dimension
- II Tumor invades beyond cervix but not to pelvic wall or to lower third of the vagina
 - IIA Without parametrial invasion
 - IIB With parametrial invasion
- III Tumor extends to pelvic wall and/or involves the lower third of the vagina and/or causes hydronephrosis or nonfunctioning kidney
- IIIA Tumor involves lower third of vagina; no extension to pelvic wall
- IIIB Tumor extends to pelvic wall and/or causes hydronephrosis or nonfunctioning kidney
- IV Carcinoma has extended beyond the true pelvis or has clinically involved the mucosa of the bladder or rectum
- IVA Tumor invades mucosa of bladder or rectum and/or extends to adjacent organs
- IVB Distant metastasis

FIGO staging classification: vagina

- 0 Carcinoma in situ; intraepithelial carcinoma
- I Tumor confined to vaginal wall
- II Tumor involves subvaginal tissues but does not extend to pelvic wall
- III Tumor extends to pelvic wall
- IVA Tumor invades mucosa of bladder or rectum and/or extends beyond the true pelvis
- IVB Distant metastasis

FIGO staging classification: cervix uteri

- 0 Carcinoma in situ; intraepithelial carcinoma
- I Carcinoma confined to the cervix (extension to corpus should be disregarded)
- IA Invasive carcinoma diagnosed only by microscopy (all macroscopically visible lesions—even with superficial invasion—are Stage IB)
- I Tumor confined to corpus uteri
- IA Tumor limited to endometrium
- IB Tumor invades up to or less than one half of the myometrium
- IC Tumor invades more than one half of the myometrium
- II Tumor invades cervix but does not extend beyond uterus
- IIA Endocervical glandular involvement only
- IIB Cervical stromal invasion

- III Local and/or regional spread
- IIIA Tumor involves serosa and/or adnexa (direct extension or metastasis) and/or cancer cells in ascites or peritoneal washings
- IIIB Vaginal involvement (direct extension or metastasis)
- IIIC Metastasis to pelvic and/or paraaortic lymph nodes
- IVA Tumor invades bladder mucosa and/or bowel mucosa
- IVB Distant metastasis (including intraabdominal and/or inguinal lymph nodes)

FIGO staging classification: fallopian tube

- 0 Carcinoma in situ
- I Tumor confined to fallopian tube(s)
- IA Tumor limited to one tube, without penetrating the serosal surface
- IB Tumor limited to both tubes, without penetrating the serosal surface
- IC Tumor limited to one or both tube(s) with extension onto or through the tubal serosa, or with malignant cells in ascites or peritoneal washings
- II Tumor involves one or both fallopian tube(s) with pelvic extension
- IIA Extension and/or metastases to uterus and/or ovaries
- IIB Extension to other pelvic structures
- IIC Pelvic extension with malignant cells in ascites or peritoneal washings
- III Tumor involves one or both fallopian tube(s) with peritoneal implants outside the pelvis and/or positive retroperitoneal or inguinal nodes
- IIIA Microscopic peritoneal metastasis outside the pelvis
- IIIB Macroscopic peritoneal metastasis outside the pelvis 2 cm or less in greatest dimension
- IIIC Peritoneal metastasis more than 2 cm in greatest dimension and/or positive retroperitoneal or inguinal lymph nodes
- IV Distant metastasis (excludes peritoneal metastasis) including liver parenchyma or malignant pleural effusion, which must be cytologically positive

FIGO staging classification: ovary

- I Growth limited to the ovaries
- IA Tumor limited to one ovary; capsule intact, no tumor on ovarian surface; no malignant cells in ascites or peritoneal washings

- IB Tumor limited to both ovaries; capsule intact, no tumor on ovarian surface; no malignant cells in ascites or peritoneal washings
- IC Tumor limited to one or both ovaries with any of the following: capsule ruptured, tumor on ovarian surface; malignant cells in ascites or peritoneal washings
- II Tumor involves one or both ovaries with pelvic extension
- IIA Extension and/or implants on uterus and/or tube(s)
- IIB Extension to other pelvic tissues
- IIC Pelvic extension with any of the following: capsule ruptured, tumor on ovarian surface; malignant cells in ascites or peritoneal washings
- III Tumor involves one or both ovaries with peritoneal metastasis outside the pelvis and/or retroperitoneal or inguinal lymph node metastasis
- IIIA Microscopic peritoneal metastasis beyond pelvis
- IIIB Macroscopic peritoneal metastasis beyond pelvis 2 cm or less in greatest dimension
- IIIC Peritoneal metastasis beyond pelvis more than 2 cm in greatest dimension and/or positive retroperitoneal or inguinal lymph nodes
- IV Distant metastasis (excludes peritoneal metastasis) including liver parenchyma or malignant pleural effusion, which must be cytologically positive

FIGO staging classification: gestational trophoblastic disease

- I Disease confined to uterus
- II Disease outside of uterus but is limited to the genital structures—vagina, ovary, broad ligament, and fallopian tube—by metastasis or direct extension
- III Disease extends to the lungs with or without known genital tract involvement
- IV All other metastatic sites

Substages assigned for each stage as follows:

- A. No risk factors present
- B. One risk factor
- C. Both risk factors

Risk factors used to assign substages:

1. Pretherapy serum hCG >100,000 mIU/ml
2. Duration of disease >6 months

World Health Organization prognostic index score for GTD

Prognostic factor	Score			
	0	1	2	4
Age (years)	≤39	>39	–	–
Antecedent pregnancy	Hydatidiform mole	Abortion	Term	–
Interval from index pregnancy (months)	<4	4–6	7–12	>12
Pretreatment hCG (mIU/ml)	<10 ³	10 ³ –10 ⁴	10 ⁴ –10 ⁵	>10 ⁵
Largest tumor, including uterine tumor	–	3–5 cm	>5 cm	–
Sites of metastasis	–	Spleen, kidney	Gastrointestinal tract, liver	Brain
Number of metastases identified	–	1–4	5–8	>8
Prior chemotherapy	–	–	Single drug	Two or more

Note: The identification of an individual patient's stage and risk score will be expressed by allotting a Roman numeral to the stage and an Arabic numeral to the risk score, separated by a colon. Total score is interpreted as follows: low risk, 0–4; intermediate risk, 5–7; high risk, ≥8.

Index

- ABC *see* argon-beam coagulator
- abdominal distention 62, 297
- abdominal inspection
- laparoscopic procedures 156, 240–1, 272
 - open surgical procedures 2–4, 59–62
- abdominal sacral resection 141, 142
- accessory obturator vein (anastomotic pelvic vein) 18, 168, 191
- adductor longus muscle 50
- adhesions
- advanced ovarian cancer 61
 - second-look laparoscopy 237, 241–2
 - sigmoid, laparoscopic lysis 162, 184
- anastomotic pelvic vein 18, 168, 191
- anterior exenteration 93
- anterior longitudinal ligament 122
- anterior rectus fascia 76
- anterior spinous ligament 88, 121
- antibiotic prophylaxis,
- panniculectomy 126, 127
- aorta 117, 118
- extraperitoneal lymph node dissection 252, 255
 - retroperitoneal lymph node dissection 120, 121, 122
 - robotically assisted lymph node dissection 275, 276, 277
 - see also* paraaortic lymph node dissection
- appendectomy 1, 28–32
- appendiceal artery 29
- appendix 28
- continent urinary conduit 109, 111–15
 - tunneling 112
- argon-beam coagulator (ABC) 181
- laparoscopic radical hysterectomy 184, 186, 192, 193, 198
 - laparoscopic staging 160, 162, 163, 164, 166, 167
- ascending colon, continent urinary diversion 109, 113–14
- ascites 62–3
- abdominal distention 62, 297
 - drainage at laparotomy 63
 - paracentesis 295, 295–300
 - PEG tube placement 303
- Avitene 91
- azygos vein 252
- Balfour retractor 4
- biopsies
- second-look procedures 237, 240–3
 - staging procedures 27, 171
 - video-assisted thoracoscopic surgery 264
- bladder
- cystoscopic inspection 337–8
 - laparoscopic radical hysterectomy 185, 186
 - laparoscopic staging 174–5
 - pelvic exenteration 100
 - radical abdominal hysterectomy 33, 39
 - robotically assisted laparoscopic surgery 282
 - surgical staging 8
 - vaginal radical hysterectomy 214–15, 216
 - vaginal radical trachelectomy 225–7
- blue dye lymph node mapping
- cervical cancer 290, 290
 - vulvar cancer 54, 55
- Bookwalter retractor 4, 125
- bowel
- adhesions *see* adhesions
 - anastomosis 72–3, 82–3, 138
 - carcinomatosis 61
 - distention 59
 - nodules, second-look laparoscopy 241
 - obstruction *see* intestinal obstruction
 - resection 57, 60, 61, 67–86
 - see also* large intestine; small intestine
- brachytherapy 321–35
- high-dose-rate (HDR) 323, 324–5, 330, 335
 - interstitial 321, 331, 331–3
 - intravaginal (IVRT) 321, 321–4
 - low-dose-rate (LDR) 324
 - tandem intracavitary 321, 324–5, 325–30
- broad ligament
- laparoscopic staging 163, 172, 173, 179
 - robotically assisted laparoscopic surgery 279, 281
- Brunschwig, Alexander 93
- Camper's fascia 50
- carcinomatosis 61, 240
- carcinosarcoma, endometrial 1
- cardinal ligaments 10, 179
- carotid artery 311
- cecum, continent urinary diversion 110–11
- central venous access, long-term 315, 315–20
- central venous catheter placement 309, 310–14
- cerclage, cervical 133, 231–2
- cervical cancer
- brachytherapy 321, 324, 331
 - chemoradiation 33, 181
 - extended pelvic resection 137
 - extraperitoneal lymph node dissection 249–55
 - laparoscopic radical hysterectomy 181–208
 - pelvic exenteration 93–4, 94
 - radical abdominal hysterectomy 33–43
 - radical abdominal trachelectomy 129–35
 - radiotherapy 33, 34, 181, 249
 - robotically assisted laparoscopic surgery 272, 273
 - sentinel lymph node mapping 130, 289–90, 289–92
 - staging 153, 341
 - vaginal radical hysterectomy 209–20
 - vaginal radical trachelectomy 221–35
- cervicovaginal artery, vaginal radical trachelectomy 229
- cervix
- dilators 326
 - injection, vaginal hysterectomy 175
 - posttrachelectomy 235
 - vaginal radical trachelectomy 224, 230
- chemoradiation, cervical carcinoma 33, 181
- chemotherapy
- intraperitoneal 237, 238, 243–8
 - surgical cytoreduction and 57
- chest radiographs
- central venous catheters 309, 314
 - chest tube drainage 262, 262
 - malignant pleural effusions 257–8
- chest tube 257–62
- management 262, 262
 - placement 258–60
- securing 261
- clitoris, base of 46
- colon
- mobilization 75
 - opening 72, 78, 113
 - transection 75, 98
 - see also* sigmoid colon; transverse colon
- colorectal anastomosis 72–3, 138
- colostomy, end 74–9, 138
- completion 79
 - fashioning 76–8
 - site positioning 62, 74, 76
 - sizing 77
- Colpo-Pneumo Occluder 272, 274
- colpotomy
- laparoscopic staging 177
 - radical abdominal trachelectomy 131–2
 - robotically assisted laparoscopic surgery 284–5
- common femoral vein 51
- common iliac artery 117
- extraperitoneal lymph node dissection 252, 253, 255
 - radical abdominal hysterectomy 37
 - retroperitoneal lymph node dissection 120
 - staging procedures 19, 157, 162
- common iliac lymph nodes 96, 118
- common iliac node dissection
- extraperitoneal laparoscopy 253
 - laparoscopic radical hysterectomy 188
 - surgical staging 18, 19
- common iliac vein
- extraperitoneal lymph node dissection 253
 - laparoscopic staging 161
 - surgical staging 19, 23
- computed tomography (CT) 249, 329, 333
- cribriform fascia 51
- C-Trak laparoscopic sentinel lymph node probe 291
- cul-de-sac *see* pouch of Douglas
- cystoscopes 337, 338
- cystourethroscopy (cystoscopy) 337–8, 338
- laparoscopic radical hysterectomy 183–4
 - ureteral catheterization 338, 338–9
- cytoreduction
- intrathoracic 262
 - surgical *see* surgical cytoreduction
- Dargent, Daniel 129, 153, 209, 221
- Dargent operation *see* vaginal radical trachelectomy
- daVinci S Surgical System 271, 273
- deep circumflex iliac vein
- pelvic exenteration 96
 - radical hysterectomy 37, 38, 189
 - staging procedures 18, 165
- descending colon, reflection 21
- diaphragm
- biopsy, second-look laparoscopy 243
 - ovarian tumor implants 62, 64
 - stripping 64–6
- dilators, cervical 326
- dorsal pancreatic artery 267
- ‘doughnuts’ 73
- drains, surgical
- laparoscopic radical hysterectomy 182
 - panniculectomy 126, 127
 - radical abdominal hysterectomy 34
- duodenum, mobilization 120, 276

- endocervix, length of residual 232
 endometrial carcinoma
 brachytherapy 321, 324, 331
 laparoscopic radical hysterectomy 181
 laparoscopic staging 153
 panniculectomy for morbid obesity 123
 pelvic exenteration 94
 radical abdominal hysterectomy 33
 robotically assisted laparoscopic surgery 275
 sentinel lymph node mapping 292, 292–3
 staging classification 341–2
 surgical cytoreduction for recurrent 58
 surgical staging 1, 2–32
 endometrium
 assessing, uterine specimen 13
 curettage 133
 endoscope, robotic 273
 endoscopy, gastrostomy tube
 placement 304
 EndoStitch device 202–6
 endotracheal tube, double lumen 263
 end-to-end anastomosis (EEA) stapler 73
 enteromesenterotomy 80
 enterotomy 106
 epinephrine 124, 213, 223
 exenteration, pelvic *see* pelvic exenteration
 extended pelvic resection 137–43
 abdominal sacral resection 141, 142
 iliacus muscle and femoral nerve 139
 superior pubic rami resection 139–41, 139–41
 external iliac artery
 extraperitoneal lymph node dissection 253
 laparoscopic radical hysterectomy 185, 187
 laparoscopic staging 164, 165, 167, 168
 pelvic exenteration 96, 98
 robotically assisted laparoscopic surgery 279, 287, 288
 vaginal radical hysterectomy 210
 external iliac lymph node dissection
 laparoscopic radical hysterectomy 187–9
 laparoscopic staging 164–6
 radical abdominal hysterectomy 37
 surgical staging 14–15
 external iliac lymph nodes 118
 sentinel 291–2
 external iliac vein
 laparoscopic radical hysterectomy 185
 laparoscopic staging 165–6, 167, 168
 pelvic exenteration 96, 98
 external oblique aponeurosis 50
 external pudendal artery 51
 extraperitoneal lymph node
 dissection 249–55
 marking lower limits 255
 marsupialization of peritoneum 255
 paraortic nodes 252–5
 psoas muscle 251
 trocar/port placement 249–51
 falciform ligament 119
 fallopian tube
 cancer, staging classification 342
 laparoscopic radical hysterectomy 193
 laparoscopic staging 163, 172, 173
 robotically assisted laparoscopic surgery 279, 285
 ‘fellow’s vein’ 20, 120, 159
 femoral artery 51, 52
 femoral nerve 51, 139
 femoral triangle 52
 femoral vein 51, 52
 fertility-sparing surgery
 radical abdominal trachelectomy 129–35
 radical vaginal trachelectomy 34, 129, 221–35
 FIGO staging systems 341–2
 Fletcher–Suit applicator 324
 fluid administration, during
 paracentesis 295, 300
 fluoroscopy, during brachytherapy 322, 324, 328, 332
 free tissue transfer 145
 frozen section, trachelectomy specimen 234
 gamma probe 53, 291
 gastrocolic ligament
 ovarian cancer involving 60
 splenectomy 88
 transection 25, 170
 gastroepiploic artery 26, 267, 269
 gastrointestinal anastomosis (GIA)
 stapler 75
 gastrosplenic ligament 89
 gastrostomy (PEG) tube placement 303–8, 303–8
 gauze sponge, laparoscopic procedures 157, 195
 genitofemoral nerve
 laparoscopic procedures 187, 253, 287
 laparotomy procedures 15, 37
 Gerota’s fascia 66
 gestational trophoblastic disease (GTD)
 staging classification 342
 WHO prognostic index score 343
 gluteus maximus muscle 142
 gracilis myocutaneous flap 145
 indications 102, 145
 technique 146, 146–7
 great saphenous vein 51, 52
 GTD *see* gestational trophoblastic disease
 hand-assisted laparoscopic
 splenectomy 267–70, 268–9
 Harrison–Anderson–Mick (HAM)
 applicator 333, 334–5
 Hartmann pouch 77
 hemoclips 40, 181
 Henschke applicator 324, 328
 hepatectomy, partial 58
 hepatorenal recess 66
 high-dose-rate (HDR) brachytherapy 323, 324–5, 330, 335
 hypogastric lymph nodes, sentinel 291–2
 hypogastric vessels 97, 194
 hysterectomy
 classification 34
 class II (modified radical) 33, 34, 41
 class III (radical) 33, 34, 41
 laparoscopic *see* laparoscopic hysterectomy
 laparoscopic radical *see* laparoscopic radical hysterectomy
 modified posterior exenteration 67–73
 panniculectomy to facilitate 123, 125
 radical abdominal *see* radical abdominal hysterectomy
 robotically assisted 272, 278–85
 surgical staging 5–13
 ileal conduit 93, 94, 105–8
 ileocecal valve, continent urinary diversion 109
 ileostomy 79–86
 checking stoma patency 86
 completed 85
 creation 84–5
 ileum
 continent urinary diversion 109, 114
 defunctionalized segment 105
 opening 106
 iliac muscle, resection 139
 immunizations 267
 implantable venous access ports,
 placement 315, 315–20
 incisions
 hand-assisted laparoscopic
 splenectomy 268
 inguinofemoral lymphadenectomy 50
 panniculectomy 124
 pelvic exenteration 101
 radical abdominal hysterectomy 33
 retroperitoneal lymph node
 dissection 119
 second-look laparoscopy 239
 stoma site 76
 surgical cytoreduction 58, 62–3, 74
 surgical staging 2
 vaginal hysterectomy 176
 vaginal radical hysterectomy 213
 vaginal radical trachelectomy 223
 video-assisted thoracoscopic surgery 263
 vulvectomy 45, 48
 Indiana pouch 93, 109
 indigo carmine 337
 inferior epigastric artery 149, 154, 189
 inferior gluteal vessels 142
 inferior mesenteric artery (IMA)
 extraperitoneal lymph node
 dissection 252
 laparoscopic staging 160, 161, 162
 retroperitoneal lymph node
 dissection 117, 119, 120, 121–2
 robotically assisted laparoscopic
 surgery 277
 surgical cytoreduction 67
 surgical staging 20, 21, 23
 inferior vena cava (IVC)
 anatomy 117
 duplicated 18, 37
 extraperitoneal lymph node
 dissection 254, 255
 laparoscopic staging 158–9
 retroperitoneal lymph node
 dissection 120
 robotically assisted laparoscopic
 surgery 277
 surgical cytoreduction 66
 surgical staging 20
 vascular pitfalls 20
 infundibulopelvic (IP) ligament
 extended pelvic resection 137–8
 laparoscopic radical hysterectomy
 192, 193
 laparoscopic staging 163, 172–3
 radical abdominal trachelectomy 131
 robotically assisted laparoscopic
 surgery 279, 280–1
 surgical staging 5, 6, 7
 inguinofemoral lymphadenectomy 45, 50–2
 inguinofemoral lymph nodes, sentinel
 biopsy 53–6
 interaortocaval lymph node dissection
 88, 121
 extraperitoneal approach 254
 laparoscopic 160
 intercaval lymph nodes 118
 internal iliac artery
 extraperitoneal lymph node
 dissection 253
 robotically assisted laparoscopic
 surgery 280
 vaginal radical hysterectomy 210
 internal iliac node sampling 18
 internal iliac vein, laparoscopic radical
 hysterectomy 186
 internal iliac vessels
 extended pelvic resection 138

- pelvic exenteration 96, 97
 radical abdominal hysterectomy 39
 internal jugular (IJ) vein
 central venous catheter placement 309, 310–14
 Mediport placement 315–20
 internal pudendal vessels 46
 intestinal obstruction
 end colostomy 74, 79
 gastrostomy tube placement 303
 recurrent ovarian cancer 58, 59, 61
 intestine *see* bowel
 intraoperative radiation therapy (IORT) 321, 333
 intraperitoneal (IP) catheter placement 237, 238, 243–8
 intravaginal brachytherapy (IVRT) 321, 321–4
 intravenous fluids, during paracentesis 295, 300
 ischiorectal fossa 138
 isodose curves 330
 isosulfan blue
 adverse effects 290
 cervical cancer 290, 290
 vulvar cancer 54, 55
 KOH Colpotomizer System 272, 274, 278
 laparoscopically assisted vaginal radical hysterectomy (LAVRH) 209–20
 anatomical relationships 211
 dissection of right ureter 216–17
 laparoscopic preparation 210
 parametrium 218–19
 pelvic spaces 210, 214–15
 specimen 220
 specimen removal and closure 219–20
 vaginal portion 211–14
 laparoscopic extraperitoneal lymph node dissection 249–55
 laparoscopic hysterectomy
 robotically assisted 272, 278–85
 surgical staging 171–80
 laparoscopic radical hysterectomy 34, 181–208
 cystoscopy 183–4
 opening the spaces 184–6
 parametrial dissection 197–9
 pelvic lymphadenectomy 187–92
 robotically assisted 272, 283–4
 specimen 207
 specimen removal 199–201
 uterine artery and adnexa 192–5
 uterosacral ligament 195–7
 vaginal cuff closure 202–6
 laparoscopic splenectomy, hand-assisted 267–70, 268–9
 laparoscopic staging 153–80
 entering abdomen, survey and washings 154–6
 laparoscopic portion of hysterectomy 171–5
 paraaortic lymphadenectomy 153, 154, 157–62
 pelvic lymph node dissection 163–8
 robotically assisted 275
 vaginal portion of hysterectomy 175–80
 laparotomy
 cytoreduction *see* surgical cytoreduction
 second look 237
 surgical staging *see* surgical staging
 large intestine
 carcinomatosis 61
 obstruction 74
 resection 67–79
 see also rectum; sigmoid colon; transverse colon
 lateral aortic lymph nodes 117, 118
 extraperitoneal approach 253
 lateral caval lymph nodes 159, 254
 laterally extended endopelvic resection (LEER) 137–8
 LAVRH *see* laparoscopically assisted vaginal radical hysterectomy
 left colic artery 67, 98
 lesser sac 268
 lidocaine 259
 lienorenal ligament 268
 LigaSure device 26, 102
 linear accelerator 333
 liver, mobilization 64, 66
 local anesthesia
 chest tube placement 259
 paracentesis 298
 PEG tube placement 305
 low anterior resection 67–73
 low-dose-rate (LDR) brachytherapy 324
 lower uterine segment, measuring 132
 lumbar arteries 117, 118, 121
 lumbar veins 117, 118, 120
 Lymphazurin *see* isosulfan blue
 lymph node disease
 radical abdominal trachelectomy 130
 recurrent 86–8
 lymph node dissection
 extraperitoneal 249–55
 laparoscopic staging 153, 154, 157–68
 radical abdominal hysterectomy 34, 37–8
 recurrent ovarian cancer 86–8
 retroperitoneal 117–22
 second-look laparoscopy 237–8
 surgical staging 1, 13–23
 vulvar cancer 45, 50–2
 see also paraaortic lymph node dissection; pelvic lymphadenectomy
 lymphoceles 255
 lymphoscintigraphy
 cervical cancer 289, 289
 vulvar cancer 53–6
 magnetic resonance imaging (MRI) 221
 marsupialization, peritoneal 255
 medial circumflex femoral artery 146
 medial umbilical ligament 185, 280
 Mediport placement 315, 315–20
 Mega needle driver 273
 mesentery
 appendiceal 28
 colonic 75
 small bowel 80, 81
 mesh, delayed absorbable 108
 mesorectal excision 99
 methylene blue 290, 290
 Miami pouch 93, 109
 middle sacral artery 117
 mucinous ovarian tumors, appendectomy 1, 28–32
 mucous fistula 77, 79
 myocutaneous flap reconstruction 102, 145–51
 needle drivers 273
 neovagina construction *see* vaginal reconstruction
 obesity, morbid 123, 182
 obstetric outcome, vaginal radical trachelectomy 221, 222, 222
 obturator artery 167, 210
 obturator internus muscle 95, 138, 167, 168, 191
 obturator lymph node dissection
 laparoscopic radical hysterectomy 190–1
 laparoscopic staging 167–8
 radical abdominal hysterectomy 38
 robotically assisted laparoscopic 288
 surgical staging 16–17
 obturator lymph nodes, sentinel 291–2
 obturator nerve
 laparoscopic radical hysterectomy 185, 190, 191
 laparoscopic staging 167, 168
 laparotomy procedures 16, 38
 robotically assisted laparoscopic surgery 288
 vaginal radical hysterectomy 210
 obturator space 16, 17, 166–8, 190
 obturator vein 167
 omental ‘cake’ 59, 60
 omental pedicle flap 108, 138
 omentectomy 24–7
 gastrocolic 59
 infracolic 24–6
 laparoscopic 153–4, 169–71
 omentum
 infracolic 24
 ovarian cancer involving 59–60
 oophorectomy *see* salpingo-oophorectomy
 osteotome 140
 ovarian arteries 117
 extraperitoneal lymph node dissection 253, 254
 retroperitoneal lymph node dissection 120, 121
 ovarian cancer
 abdominal survey 59–62
 chest tube placement 257, 258–62
 hand-assisted laparoscopic splenectomy 267–70, 268–9
 intraperitoneal catheter placement 237, 238, 243–8
 laparoscopic staging 153
 malignant pleural effusions 257, 257–8, 262
 mucinous tumors 1
 palliation of persistent/recurrent 58
 paracentesis 295, 295–300
 pelvic mass 2
 second-look laparoscopy 237–8, 239–43
 staging classification 342
 surgical cytoreduction 57–8, 59–91
 surgical staging 1, 2–32
 video-assisted thoracoscopic surgery (VATS) 262, 263–4
 ovarian veins
 anatomy 117, 118
 extraperitoneal lymph node dissection 255
 laparoscopic staging 159
 lymph nodes 118
 retroperitoneal lymph node dissection 121
 surgical staging 20, 22, 23
 ovaries
 laparoscopic radical hysterectomy 182, 192–3, 206
 laparoscopic staging 173
 surgical removal *see* salpingo-oophorectomy
 transposition out of pelvis 34, 182, 206
 Paget’s disease of vulva 48
 palliative surgery 58, 93
 pancreas, retroperitoneal lymph node dissection 120
 pancreatectomy, distal 90, 91
 panniculectomy 123–7
 infraumbilical 124
 supraumbilical 124

- paraortic lymph node dissection 117, 120–2
 - extraperitoneal (laparoscopic) 249–55
 - laparoscopic staging 153, 157–62
 - radical abdominal trachelectomy 130
 - recurrent ovarian cancer 87–8
 - robotically assisted laparoscopic 276–8
 - surgical staging 1, 19–23
- paraortic lymph nodes
 - anatomy 117, 118
 - inspection/sampling 33, 96
 - recurrent disease 86–7
- paracaval lymph nodes 20, 118
- paracentesis 295–301
 - equipment/kits 296
 - indications 295, 295
 - technique 297–300
- paracolpos
 - radical abdominal trachelectomy 131
 - vaginal radical hysterectomy 218
 - vaginal radical trachelectomy 227
- parametrium
 - hysterectomy classification and 33, 34
 - laparoscopic radical hysterectomy 197–9, 207
 - radical abdominal hysterectomy 33, 35, 41, 42
 - radical abdominal trachelectomy 131, 132
 - robotically assisted laparoscopic surgery 284
 - sentinel lymph node mapping 292
 - vaginal radical hysterectomy 210, 218–20
 - vaginal radical trachelectomy 228, 229
- pararectal space
 - laparoscopic radical hysterectomy 186
 - pelvic exenteration 96, 97
 - radical abdominal hysterectomy 35, 36
 - radical abdominal trachelectomy 131
 - robotically assisted laparoscopic surgery 280
 - vaginal radical hysterectomy 210, 215
 - vaginal radical trachelectomy 225, 228
- paravesical space
 - laparoscopic radical hysterectomy 185
 - pelvic exenteration 96, 97
 - radical abdominal hysterectomy 35–6
 - radical abdominal trachelectomy 131
 - robotically assisted laparoscopic surgery 279, 280
 - vaginal radical hysterectomy 210, 215
 - vaginal radical trachelectomy 225, 228
- PEG *see* percutaneous endoscopic gastrostomy
- pelvic exenteration 93–115, 137
 - anterior 93
 - continent urinary diversion 93, 109–15
 - indications 93, 94
 - infralevator 93
 - lateral approach 95
 - non-continent urinary diversion 93, 105–8
 - pelvic defect 103
 - pelvic phase 96–100
 - perineal phase 101–3
 - posterior 67–73, 93
 - reconstruction after 93, 102, 145–51
 - specimen 104
 - supralevator 93, 99
 - total 93
 - see also* extended pelvic resection
- pelvic floor reconstruction 102, 145–51
 - extended pelvic resection 138
 - gracilis flap 146, 146–7
 - vertical rectus abdominis flap 148–51
- pelvic lymphadenectomy
 - laparoscopic radical hysterectomy 187–92
 - laparoscopic staging 163–8
 - radical abdominal hysterectomy 34, 37
 - radical abdominal trachelectomy 130
 - robotically assisted laparoscopic 287–8
 - surgical staging 13–18
- pelvic mass
 - pelvic exenteration 95
 - surgical cytoreduction 61, 74
 - surgical staging 2, 4–5
- pelvic sidewall
 - extended pelvic resection 137, 138
 - pelvic exenteration 94, 95, 96
 - surgical staging 5
 - vaginal radical hysterectomy 210
- pelvic spaces
 - laparoscopic radical hysterectomy 184–6
 - pelvic exenteration 96
 - radical abdominal hysterectomy 33, 35–6
 - robotically assisted laparoscopic surgery 280
 - vaginal radical hysterectomy 210, 214–15
 - vaginal radical trachelectomy 224–6
- pelvic vein, anastomotic 18, 168, 191
- pelvis, laparoscopic inspection 155
- Penn pouch, modified 93, 94, 109–15
- percutaneous endoscopic gastrostomy (PEG) tube placement 303–8, 303–8
- perineum
 - pelvic exenteration 101–3
 - reconstruction *see* pelvic floor reconstruction
- peritoneal carcinomatosis 240
- peritoneal washings
 - second-look procedures 237, 240
 - staging procedures 3, 156
- peritonectomy, diaphragm 64
- peritoneum
 - laparoscopic entry 157
 - marsupialization 255
 - nodules, second-look laparoscopy 240
 - pelvic 6, 13
 - rectovaginal 40
 - surgical entry 63
 - vesicouterine *see* vesicouterine peritoneum
- pleural effusions, malignant 257
 - chest radiographs 257–8
 - chest tube drainage 257, 258–62
 - video-assisted thoracoscopic surgery (VATS) 262, 263–4
- pleurodesis 262, 264
- pleuroscopy *see* video-assisted thoracoscopic surgery
- pneumothorax 262, 309
- positioning, patient
 - brachytherapy 323
 - central venous catheter placement 310
 - hand-assisted laparoscopic splenectomy 268
 - inguinofemoral lymphadenectomy 50
 - radical vaginal hysterectomy 212
 - retroperitoneal lymph node dissection 119
 - robotically assisted laparoscopic surgery 272, 275
 - surgical cytoreduction 58
 - video-assisted thoracoscopic surgery 263
- posterior exenteration 93
 - modified 67–73
- posterior femoral cutaneous nerve 95
- pouch of Douglas (cul-de-sac)
 - laparoscopic radical hysterectomy 195
 - vaginal hysterectomy 177
 - vaginal radical hysterectomy 218
- vaginal radical trachelectomy 227, 231
- paraortic lymph nodes 117, 118, 254
- precaval lymph nodes 118, 159, 254
- pregnancy, after vaginal radical trachelectomy 221, 222, 222
- presacral lymph nodes 118
- presacral space
 - pelvic exenteration 99, 100
 - surgical cytoreduction 67, 68
- psoas muscle
 - extraperitoneal lymph node dissection 251, 253
 - laparoscopic radical hysterectomy 187
 - robotically assisted laparoscopic surgery 277
 - staging procedures 18, 168
- pubic bone, resection 139–41, 139–41
- radiation therapy 321
 - cervical carcinoma 33, 34, 181, 249
 - extraperitoneal lymph node dissection and 249
 - intraoperative (IORT) 321, 333, 334–5
 - pelvic exenteration and 94
 - see also* brachytherapy
- radical abdominal hysterectomy 33–43
 - advanced ovarian cancer 61
 - alternatives to 34, 129, 209
 - anatomic relationships 211
 - bladder mobilization 33, 39
 - developing pelvic spaces 33, 35–6
 - division of vagina 41
 - incisions 33
 - lymph node dissection 34, 37–8
 - pelvis after specimen removal 42
 - rectovaginal space 40
 - specimen 42
 - unroofing ureter 33, 36, 40
 - uterine artery 33, 36, 39–40, 42
 - uterosacral ligaments 33, 41
- radical abdominal trachelectomy 129–35
 - extent of surgery 130
 - sentinel lymph node mapping 291–2
 - technique 131–4
- radical laparoscopic hysterectomy *see* laparoscopic radical hysterectomy
- radical vaginal hysterectomy *see* vaginal radical hysterectomy
- radical vaginal trachelectomy *see* vaginal radical trachelectomy
- radiographs
 - brachytherapy 328–9, 332
 - see also* chest radiographs; fluoroscopy
- reconstructive procedures *see* pelvic floor reconstruction; vaginal reconstruction
- rectal sizers 72
- rectosigmoid resection
 - pelvic exenteration 98–9
 - surgical cytoreduction 67–73
- rectouterine pouch *see* pouch of Douglas
- rectovaginal septum, laparoscopic radical hysterectomy 196
- rectovaginal space, radical abdominal hysterectomy 40, 41
- rectum
 - distal stump 77
 - extended pelvic resection 138
 - low anterior resection 67–73
- rectus abdominis flap 102, 145, 148–51
- rectus abdominis muscle, stoma creation 76, 108
- renal arteries
 - accessory 20
 - anatomy 117, 119
 - extraperitoneal lymph node dissection 252
 - retroperitoneal lymph node dissection 121, 122

- renal veins
 anatomy 117, 118, 119
 anomalies 87
 extraperitoneal lymph node
 dissection 252, 254, 255
 retroperitoneal lymph node
 dissection 120, 121, 122
 surgical cytoreduction 66
 surgical staging 20, 22
 retroaortic lymph nodes 117, 118
 retroperitoneal entry
 laparoscopic radical hysterectomy 184
 laparoscopic staging 163
 radical abdominal hysterectomy 35
 retroperitoneal lymph node
 dissection 120
 robotically assisted laparoscopic
 surgery 279
 surgical cytoreduction 58, 64
 surgical staging 19
 retroperitoneal lymph node
 dissection 117–22
 retroperitoneum, anatomy 117, 118–19
 Retzius, space of 100
 robotically assisted laparoscopic
 surgery 271–88
 hysterectomy 278–85
 paraaortic lymphadenectomy 276–8
 patient positioning/trocar placement 272, 275
 pelvic lymphadenectomy 287–8
 specimen delivery 285
 system/instruments 271–2, 273–4
 uterine manipulation 272, 274
 vaginal cuff closure 286–7
 ‘rosebud,’ stoma 79, 85, 108
 round ligament
 laparoscopic radical hysterectomy 193
 laparoscopic staging 163, 168, 172, 174
 radical abdominal hysterectomy 35, 36
 robotically assisted laparoscopic
 surgery 279
 surgical staging 5–6
 sacral resection, abdominal 141, 142
 sacral veins 99
 salpingo-oophorectomy
 laparoscopic radical hysterectomy 182, 192
 laparoscopic staging 171–80
 radical abdominal hysterectomy 34, 35, 42
 surgical staging 5–13
 vaginal radical hysterectomy 219
 Samson’s artery 5, 174
 Santorini’s plexus 100, 102
 saphenous vein 51, 52
 sartorius muscle 50, 51, 52
 Schauta operation *see* laparoscopically
 assisted vaginal radical hysterectomy;
 vaginal radical hysterectomy
 sciatic nerve 95
 second-look laparoscopy 237–48
 abdominal entry 238, 239
 intraperitoneal catheter placement 238, 243–8
 survey and biopsies 237–8, 239–43
 second-look laparotomy 237
 sedation, conscious 315
 Seldinger technique 309, 312–14
 sentinel lymph node (SLN)
 mapping 289–93
 cervical cancer 130, 289–90, 289–92
 uterine cancer 292, 292–3
 vulvar cancer 45, 53–6
 serous endometrial cancer 1
 short gastric vessels 89, 267, 269
 sigmoid colon
 adhesiolysis, laparoscopic
 procedures 162, 184
 low anterior resection 67–73
 ovarian cancer involving 60
 transection, pelvic exenteration 98–9
 urinary conduit 106
 small intestine
 anastomosis 82–3
 carcinomatosis 61
 decompression 82
 obstruction 79
 opening 82
 ovarian cancer involving 79, 241
 resection 79–86
 transection 80
see also duodenum; ileum
 sounds, uterine 326
 space of Retzius 100
 spleen 267
 splenectomy
 hand-assisted laparoscopic 267–70, 268–9
 immunizations 267
 surgical cytoreduction 88–91
 splenic artery 89, 267, 269
 splenic flexure 268
 splenic tumor 88–9
 splenic vein 90, 267, 269
 staging
 laparoscopic *see* laparoscopic staging
 surgical *see* surgical staging
 systems 341–3
 staplers
 colorectal anastomosis 72–3
 end colostomy 75
 internal iliac vessel transection 97
 laparoscopic radical hysterectomy 181, 193, 194
 mesorectal excision 99
 rectosigmoid resection 67, 70
 small bowel resection 80, 82–3
 vaginal transection 41
 sternocleidomastoid muscle (SCM) 309, 310, 311
 stoma
 checking patency 79, 86
 end colostomy 76–9
 ileostomy 84–6
 non-continent urinary diversion 108
 positioning 62, 74, 76, 108
 sizing 77
 suturing 78, 85
 subaortic lymph node dissection 23, 161
 extraperitoneal approach 253
 subclavian vein, central venous catheter
 placement 309, 310
 superficial external pudendal artery 51
 superior hemorrhoidal artery 67
 superior mesenteric vein 267
 superior pubic rami, resection 139–41, 139–41
 superior rectal artery 98
 superior vesical artery 39, 40, 194, 210
 suprasternal notch 311
 surgical cytoreduction 57–92
 abdominal survey 59–62
 definition of optimal 57
 diaphragmatic stripping 64–6
 end colostomy 74–9
 entering abdomen 62–3
 low anterior resection/modified
 posterior exenteration 67–73
 recurrent disease 58
 recurrent nodal disease 86–8
 small bowel resection/ileostomy 79–86
 splenectomy 88–91
 surgical staging 1–32, 153
 abdominal exploration/specimen
 removal 2–5
 appendectomy 1, 28–32
 hysterectomy and salpingo-
 oophorectomy 5–13
 laparoscopic *see* laparoscopic staging
 omentectomy and biopsies 24–7
 paraaortic lymph node dissection 1, 19–23
 pelvic lymph node dissection 1, 13–18
 SutureCut needle driver 273
 Syed–Neblett template 331
 sympathetic fibers, postganglionic 252, 253
 taenia coli 110
 thoracoscopic surgery, video-assisted
 (VATS) 262, 263–4
 thoracostomy, tube *see* chest tube
 trachelectomy
 radical abdominal 129–35
 radical vaginal *see* vaginal radical
 trachelectomy
 transverse colon
 laparoscopic omentectomy 169
 ovarian cancer involving 60
 surgical omentectomy 24–5, 27
 urinary conduit 106
 Trendelenburg position
 central venous catheter placement 310
 Mediport placement 315
 robotically assisted laparoscopic
 surgery 275
 trocar placement
 extraperitoneal lymph node
 dissection 249–51
 hand-assisted laparoscopic
 splenectomy 268
 laparoscopic staging 154–5
 open laparoscopy 239
 robotically assisted laparoscopic
 surgery 272, 275
 trophoblastic disease, gestational *see*
 gestational trophoblastic disease
 tube thoracostomy *see* chest tube
 ultrasound guidance, paracentesis 297
 umbilical artery, obliterated 36, 210, 279, 280
 ureteral orifices 337, 338–9
 ureteral stents/catheters 338
 laparoscopic radical hysterectomy 183–4
 pelvic exenteration 105, 106, 108
 placement 338, 338–9
 radical abdominal trachelectomy 135
 uretero-ileal anastomosis 107, 114
 ureters
 continent urinary diversion 109, 114
 extended pelvic resection 137–8
 extraperitoneal lymph node
 dissection 253, 255
 laparoscopic radical hysterectomy 186, 196–9
 laparoscopic staging 158, 160, 171, 173
 pelvic exenteration 96, 97, 98, 100
 radical abdominal hysterectomy 33, 36, 40
 radical abdominal trachelectomy 131
 radical vaginal hysterectomy 211
 retroperitoneal lymph node
 dissection 120
 robotically assisted laparoscopic
 surgery 276, 280, 284
 surgical staging 6, 14, 19, 23
 urinary conduits 93, 105
 vaginal radical hysterectomy 215–17, 219
 vaginal radical trachelectomy 225–6, 228

- urethra
 - endoscopic inspection 337
 - extended pelvic resection 138
 - pelvic exenteration 100
- urinary catheterization
 - pelvic exenteration 100
 - radical abdominal hysterectomy 34
 - vaginal radical hysterectomy 215
- urinary diversion 93, 94, 138
 - continent 93, 109–15
 - non-continent 93, 105–8
- urogenital diaphragm, deep fascia 46
- uterine arteries
 - anomalous origins 39
 - laparoscopic radical hysterectomy 192–5, 198
 - laparoscopic staging 179
 - radical abdominal hysterectomy 33, 36, 39–40, 42
 - radical abdominal trachelectomy 131
 - robotically assisted laparoscopic surgery 280, 281, 283
 - surgical staging 9
 - vaginal radical hysterectomy 210, 217
 - vaginal radical trachelectomy 228, 229
- uterine isthmus, vaginal radical trachelectomy 229–30
- uterine manipulators, robotic 272, 273
- utero-ovarian ligaments 132, 192, 193
- uterosacral ligaments
 - laparoscopic radical hysterectomy 195–7
 - laparoscopic staging 178
 - radical abdominal hysterectomy 33, 41
 - radical abdominal trachelectomy 131
 - robotically assisted laparoscopic surgery 281
 - vaginal radical hysterectomy 218
 - vaginal radical trachelectomy 228
- uterus
 - cancer of corpus *see* endometrial carcinoma
 - laparoscopic staging 179
 - lower segment, measuring 132
 - radical abdominal hysterectomy 42
 - radical abdominal trachelectomy 131, 133–4
 - sounds 326
 - surgical staging 12, 13
 - traction, vaginal procedures 214, 224
- vaccinations 267
- vagina
 - extended pelvic resection 138
 - laparoscopic radical hysterectomy 199–201
 - radical abdominal hysterectomy 41
 - radical abdominal trachelectomy 131–2, 134
 - surgical staging 11
- vaginal cancer
 - brachytherapy 321, 331
 - radical abdominal hysterectomy 33
 - staging classification 341
- vaginal cuff
 - laparoscopic radical hysterectomy 201, 202–6
 - laparoscopic staging 179–80
 - radical abdominal hysterectomy 42
 - radical vaginal hysterectomy 212, 213
 - robotically assisted laparoscopic surgery 286–7
 - surgical staging 12
 - vaginal radical trachelectomy 223–4
- vaginal cylinder, radical abdominal trachelectomy 131
- vaginal hysterectomy, laparoscopic 175–80
- vaginal radical hysterectomy (Schauta) 34, 209–20
 - anatomic relationships 211
 - see also* laparoscopically assisted vaginal radical hysterectomy
- vaginal radical trachelectomy (VRT) 34, 129, 221–35
 - anterior phase 224–7
 - excision of specimen 229–30
 - healed 235
 - indications 221
 - lateral phase 228–9
 - macroscopic lesions 234
 - outcomes 222, 222
 - posterior phase 227–8
 - preparatory phase 223–4
 - reconstruction phase 231–3
- vaginal reconstruction 93, 145–51
 - gracilis flap 146, 146–7
 - rectus abdominis flap 145, 148–51
- vascular anomalies 18, 37, 87
- vascular perforators, panniculectomy 124
- vasopressin 175
- VATS *see* video-assisted thoracoscopic surgery
- venipuncture, internal jugular 311–12
- venous thrombosis prophylaxis 58
- vertical rectus abdominis flap (VRAM) 102, 145, 148–51
- vesicouterine peritoneum
 - laparoscopic radical hysterectomy 186
 - laparoscopic staging 174, 177
 - radical abdominal hysterectomy 39
 - surgical staging 8
- vesicouterine space 177, 214–15
- vesicovaginal space, vaginal radical trachelectomy 224–5, 226
- video-assisted thoracoscopic surgery (VATS) 262, 263–4
- vulvar cancer
 - inguinofemoral lymphadenectomy 45, 50–2
 - pelvic exenteration 94
 - radical vulvectomy 45, 45–7
 - sentinel lymph node mapping 45, 53–6
 - skinning vulvectomy 48–9
 - staging classification 341
 - surgery 45–56
- vulvar intraepithelial neoplasia (VIN) 48
- vulvectomy
 - radical 45, 45–7
 - skinning 48–9
 - specimens 47, 49
- Wertheim clamp 41, 132
- Wertheim hysterectomy *see* radical abdominal hysterectomy
- windows of Deaver 111
- World Health Organization prognostic index score for GTD 343
- wound closure
 - continent urinary diversion 115
 - inguinofemoral sentinel node biopsy 56
 - intraoperative (IP) catheter 247
 - panniculectomy 126
 - pelvic exenteration 102, 103
 - radical vulvectomy 47
 - skinning vulvectomy 49
 - vaginal radical hysterectomy 220
 - vaginal radical trachelectomy 232–3
- Zeppelin clamps 41

with DVD

ATLAS OF PROCEDURES IN GYNECOLOGIC ONCOLOGY



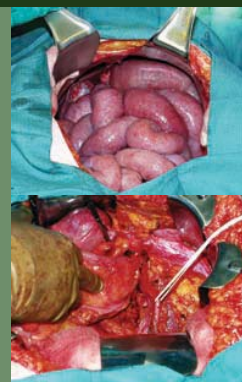

SECOND EDITION

The staff at one of the world's leading cancer centers have collaborated on a practical guide to the procedures involved in gynecologic oncology, covering the latest developments in both open and minimally invasive surgery.

Atlas of Procedures in Gynecologic Oncology, Second Edition has been updated to keep abreast of the latest developments in the field, with each chapter purposely presented in great detail to give the reader a complete working knowledge of each procedure. The procedures are explained step by step and fully illustrated, with color photographs used throughout, a third of which are updated or are brand new for this edition. The accompanying DVD has been extensively updated and provides video clips with spoken commentary.

PART I OPEN PROCEDURES:

1. Surgical staging of gynecologic malignancies
2. Radical abdominal hysterectomy
3. Surgery for carcinoma of the vulva
4. Surgical cytoreduction
5. Pelvic exenteration
6. Retroperitoneal lymph node dissection
7. Panniculectomy to facilitate pelvic surgery
8. Fertility-sparing radical abdominal trachelectomy for cervical cancer
9. Extended pelvic resection
10. Myocutaneous flap reconstruction

PART II MINIMALLY INVASIVE PROCEDURES:

11. Laparoscopic staging procedures
12. Laparoscopic radical hysterectomy
13. Laparoscopically assisted vaginal radical hysterectomy
14. Vaginal radical trachelectomy
15. Second-look laparoscopy with intraperitoneal catheter placement
16. Extraperitoneal lymph node dissection
17. Chest tube placement and video-assisted thoracoscopic surgery
18. Hand-assisted laparoscopic splenectomy
19. Robotically assisted laparoscopic surgery for gynecologic malignancies
20. Sentinel lymph node identification for early-stage cervical and uterine cancer

PART III RELATED SURGICAL PROCEDURES:

21. Paracentesis
22. Percutaneous endoscopic gastrostomy tube placement
23. Central venous catheter placement
24. Mediport placement
25. Brachytherapy
26. Cystourethroscopy and ureteral catheterization

ABOUT THE EDITORS:

DOUGLAS A LEVINE MD is an Assistant Attending Surgeon and also Head of the Gynecology Research Laboratory at Memorial Sloan-Kettering Cancer Center, New York, USA. He serves on the editorial board of *Gynecologic Oncology* and is the author or co-author of more than 30 peer-reviewed publications. Dr Levine's clinical interests include ovarian cancer cytoreduction and advanced laparoscopic surgery. His laboratory work focuses on genetic variation and oncogenomics as it relates to ovarian and uterine malignancies.

RICHARD R BARAKAT MD is Chief of the Gynecology Service at Memorial Sloan-Kettering Cancer Center, and a nationally and internationally known surgeon and clinical investigator in the field of Gynecologic Oncology. Dr Barakat is an NCI-funded clinical investigator who served as project leader in the Gynecology Service Program Project in Ovarian Cancer. He is a member and examiner for the American Board of Obstetrics and Gynecology and is a member of many societies and colleges, serving on a number of committees. He has authored or co-authored more than 190 journal articles and 34 book chapters, and is one of the editors of the 5th edition of *Principles and Practice of Gynecologic Oncology* – one of the leading textbooks in the field.

NADEEM R ABU-RUSTUM MD is an Associate Attending Surgeon in the Department of Surgery, Gynecology Service, and Director of Minimally Invasive Surgery, and Resident and Medical Student Education, at Memorial Sloan-Kettering Cancer Center. He is also an Associate Professor of Obstetrics and Gynecology at the Weill Medical College of Cornell University. He completed his residency in Obstetrics and Gynecology at the Greater Baltimore Medical Center in Baltimore, Maryland and a fellowship in Gynecologic Oncology at Memorial Sloan-Kettering Cancer Center. He has authored or co-authored more than 100 publications and is co-author of numerous book chapters including a patient-oriented-textbook *100 Questions and Answers about Ovarian Cancer*, which is currently in its second edition.

informa
healthcare

www.informahhealthcare.com

